# NTP Nonneoplastic Lesion Atlas

## *Liver, Hepatocyte – Necrosis, single cell*



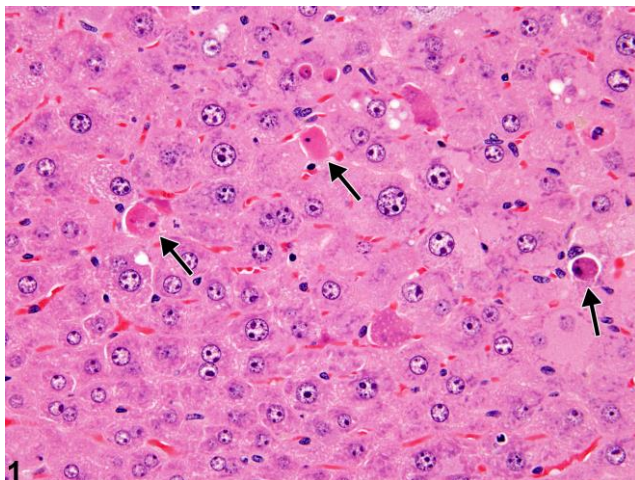

**Figure Legend:** **Figure 1** Single-cell necrosis (arrows) in a male B6C3F1 mouse from subchronic study.

**Comment:** Single-cell necrosis (Figure 1, arrows) represents one form of cell death, and some consider it synonymous with apoptosis. Necrosis of individual nonconfluent hepatocytes occurs spontaneously or following exposure to hepatotoxic xenobiotics. Affected cells have condensed, deeply eosinophilic cytoplasm in contrast to adjacent normal hepatocytes and may contain pyknotic nuclei or fragmented nuclear material. When affected, hepatocytes may be rounded and surrounded by a clear halo (Figure 1). This change is morphologically compatible with an apoptotic body. The more angular profiles of hypereosinophilic hepatocytes represent early stages of single-cell necrosis prior to development of more classical features of apoptosis. Apoptosis is considered a form of single-cell necrosis, but a diagnosis of apoptosis requires definitive identification using specific immunohistochemical staining or electron microscopy. Single-cell necrosis can also be found at the peripheral edges of some regions of confluent coagulation necrosis. The example of single-cell necrosis in Figure 1 is associated with microsomal enzyme induction and has a centrilobular pattern of distribution.

**Recommendation:** It is necessary to distinguish single-cell necrosis from examples of confluent necrosis when comparing studies and characterizing response to treatment. A potential exception would be when frank confluent necrosis occurs at high doses but single-cell necrosis with a similar lobular distribution pattern is seen at low doses with the same xenobiotic



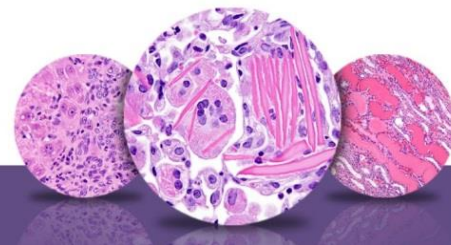

# NTP Nonneoplastic Lesion Atlas

## *Liver, Hepatocyte – Necrosis, single cell*

and within the same study. In such a case, it is likely that the process is the same and using separate diagnoses would inappropriately misrepresent the continuum of that process. Such a scenario would require clear explanation in the pathology narrative. It is recommended that single-cell necrosis be given a severity grade based on its frequency of occurrence.

### References:

Amenta J, Brocher S, Mehta J, Manjunath D, Baccino F. 1986. Evidence for a special relationship between proteolysis and single cell necrosis. *Toxicol Pathol* 14(3):335–341.  
Abstract: <http://www.ncbi.nlm.nih.gov/pubmed/3787116>

Evans JG, Lake BG. 1998. The digestive system II. Hepatobiliary system. In: *Target Organ Pathology* (Turton J, Hooson J, eds). Taylor and Francis, London, 61–98.  
Abstract: <http://www.amazon.com/Target-Organ-Pathology-Basic-Text/dp/0748401571>

Gujral JS, Knight TR, Farhood A, Bajt ML, Jaeschke H. 2002. Mode of cell death after acetaminophen overdose in mice: Apoptosis or oncotic necrosis? *Toxicol Sci* 67:322–328.  
Full-Text: <http://toxsci.oxfordjournals.org/content/67/2/322.full.pdf>

Hardisty JF, Brix AE. 2005. Comparative hepatic toxicity: Prechronic/chronic liver toxicity in rodents. *Toxicol Pathol* 33:35–40.  
Full-Text: <http://tpx.sagepub.com/content/33/1/35.full.pdf>

Haschek WM, Rousseaux CG, Wallig MA. 2010. *Fundamentals of Toxicologic Pathology*, 2nd ed. Academic Press, San Diego, 691.  
Abstract: <http://www.sciencedirect.com/science/book/9780123704696>

Levin S. 1999. Commentary: Implementation of the STP recommendations on the nomenclature of cell death. Society of Toxicologic Pathologists. *Toxicol Pathol* 27:491.  
Full-Text: <http://tpx.sagepub.com/content/27/4/491.full.pdf>

Levin S, Bucci TJ, Cohen SM, Fix AS, Hardisty JF, LeGrand EK, Maronpot RR, Trump BF. 1999. The nomenclature of cell death: Recommendations of an ad hoc committee of the Society of Toxicologic Pathologists. *Toxicol Pathol* 27:484–490.  
Abstract: <http://www.ncbi.nlm.nih.gov/pubmed/10485836>

Thoolen B, Maronpot RR, Harada T, Nyska A, Rousseaux C, Nolte T, Malarkey D, Kaufmann W, Kutter K, Deschl U, Nakae D, Gregson R, Winlove M, Brix A, Singl B, Belpoggi F, Ward JM. 2010. Hepatobiliary lesion nomenclature and diagnostic criteria for lesions in rats and mice (INHAND). *Toxicol Pathol* 38:5S–81S.  
Full-Text: [http://tpx.sagepub.com/content/38/7\\_suppl/5S.full](http://tpx.sagepub.com/content/38/7_suppl/5S.full)



National Toxicology Program  
U.S. Department of Health and Human Services



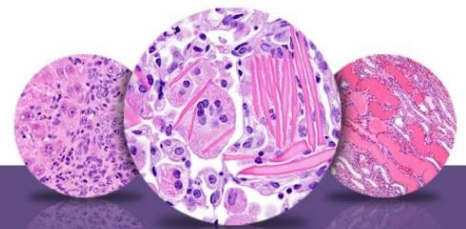

# NTP Nonneoplastic Lesion Atlas

## *Liver, Hepatocyte – Necrosis, single cell*

### **Author:**

Robert R. Maronpot, DVM, MS, MPH, DACVP, DABT, FIATP  
Senior Pathologist  
Experimental Pathology Laboratories, Inc.  
Research Triangle Park, NC