



NTP Nonneoplastic Lesion Atlas

Epididymis, Duct – Dilation

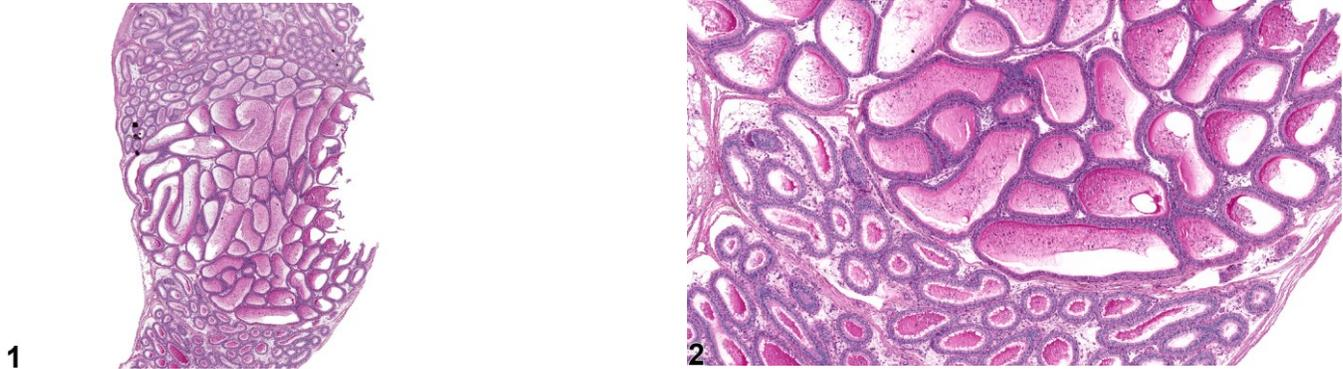

Figure Legend: **Figure 1** Epididymis, Duct - Dilation. Segmental dilation of ducts in the epididymis of a rat. (Photograph courtesy of D. Creasy.) **Figure 2.** Epididymis, Duct - Dilation. Higher magnification of Figure 1 showing dilated ducts in the epididymis of a rat. (Photograph courtesy of D. Creasy.)

Comment: Dilation of the epididymal ducts is an uncommon finding. The luminal diameter of the ducts varies significantly in different parts of the epididymis, and this must be taken into account when evaluating the change. The change is usually restricted to a specific segment of the epididymis. It can be test article related (Figure 1 and Figure 2) or can be seen as an occasional cystic background finding in aging rats.

Recommendation: Ductal dilation should be recorded and graded and should be discussed in the pathology narrative if the incidence and/or severity appears to be related to chemical administration. If both epididymides are involved, the diagnosis should indicate bilateral and severity based on the more severely affected epididymis.

References:

Creasy D, Bube A, de Rijk E, Kandori H, Kuwahara M, Masson R, Nolte T, Reams R, Regan K, Rehm S, Rogerson P, Whitney K. 2012. Proliferative and nonproliferative lesions of the rat and mouse male reproductive system. *Toxicol Pathol* 40:40S-121S.

Abstract: <http://www.ncbi.nlm.nih.gov/pubmed/22949412>

Reid BL, Cleland KW. 1957. The structure and function of the epididymis: The histology of the rat epididymis. *Aust J Zool* 5:223-246.



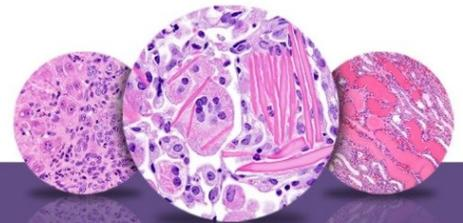

NTP Nonneoplastic Lesion Atlas

Epididymis, Duct – Dilation

Authors:

Dianne M. Creasy, PhD, Dip RCPATH, FRCPath
Dianne Creasy Consulting LLC
Pipersville, PA

Robert R. Maronpot, DVM, MS, MPH, DACVP, DABT, FIATP
Senior Pathologist
Experimental Pathology Laboratories, Inc.
Research Triangle Park, NC

Dipak K. Giri, DVM, PHD, DACVP
Toxicologic Pathologist
Integrated Laboratory Systems, Inc.
Research Triangle Park, NC