

NTP Nonneoplastic Lesion Atlas

Lung – Introduction

Information on the following lesions is available in this section:

Lung, Alveolar/Bronchiolar Epithelium - Hyperplasia

Lung - Amyloid

Lung - Atypia, Cellular

Lung - Bronchiectasis

Lung - Crystals

Lung - Emphysema

Lung, Epithelium - Degeneration

Lung, Epithelium - Necrosis

Lung, Epithelium, Alveolus - Hyperplasia

Lung - Fibrosis

Lung - Foreign Body

Lung - Foreign Material

Lung, Glands - Cyst

Lung - Hemorrhage

Lung - Hypertrophy, Smooth Muscle

Lung - Infiltration Cellular, Histiocyte

Lung - Inflammation

Lung - Keratinizing Cyst

Lung - Metaplasia, Goblet Cell

Lung - Metaplasia, Osseous

Lung - Metaplasia, Squamous

Lung - Mineral

Lung - Pigment

Lung - Proteinosis

Lung - Regeneration

Lung - Ulceration

Lung - Vacuolization, Cytoplasmic



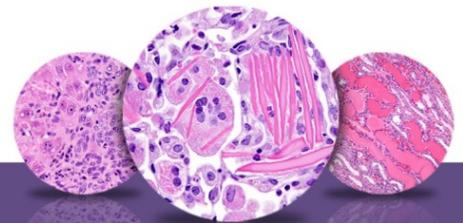

NTP Nonneoplastic Lesion Atlas

Lung – Introduction

Click the tabs in the left-hand column.

Authors:

Mark F. Cesta, DVM, PhD, DACVP
Staff Scientist/NTP Pathologist
NTP Pathology Group
National Toxicology Program
National Institute of Environmental Health Sciences
Research Triangle Park, NC

Darlene Dixon, DVM, PhD, DACVP
Group Leader
Molecular Pathogenesis Group
National Toxicology Program
National Institute of Environmental Health Sciences
Research Triangle Park, NC

Ronald A. Herbert, DVM, PhD
Group Leader/NTP Pathologist
Pathology Support Group
National Toxicology Program
National Institute of Environmental Health Sciences
Research Triangle Park, NC

Lauren M. Staska, DVM, PhD, DACVP
Senior Pathologist
WIL Research
Hillsborough, NC