



NTP Nonneoplastic Lesion Atlas

Stomach, Glandular Stomach, Epithelium – Vacuolation, Cytoplasmic

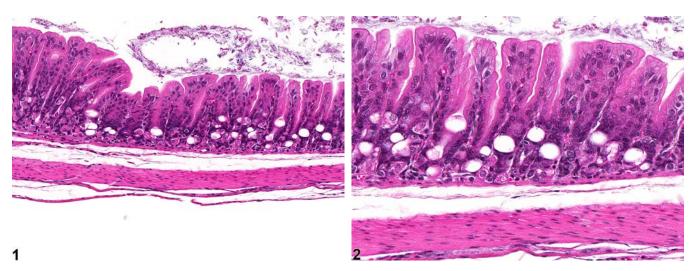

Figure Legend: Figure 1 Stomach, Glandular stomach, Epithelium - Vacuolation, Cytoplasmic in a male F344/N rat from a subchronic study. There is vacuolation of epithelial cells in the mucosal glands. **Figure 2** Stomach, Glandular stomach, Epithelium - Vacuolation, Cytoplasmic in a male F344/N rat from a subchronic study (higher magnification of Figure 1). There is vacuolation of epithelial cells in the mucosal glands.

Comment: Cytoplasmic vacuolation is generally considered to be an early form of degeneration. Cytoplasmic vacuolization (Figure 1 and Figure 2) manifests as increased cell size and volume resulting from an overload of fluid caused by a failure of the cell to maintain normal homeostasis and regulate the ingress and excretion of fluid. Histologically, cells are enlarged, and the cytoplasm of affected cells contains translucent vacuoles. The vacuoles may represent distended endoplasmic reticulum or Golgi or swollen mitochondria, indicative of cell injury. In some cases, the vacuoles may represent small lipid droplets. Electron microscopy is required to definitively identify the true nature of the vacuoles.

Recommendation: Whenever present, this change should be diagnosed as "stomach, glandular stomach, epithelium - vacuolation, cytoplasmic" and graded based on the degree of cellular swelling and extent and number of areas affected. If there is other evidence of degeneration (e.g., sloughing or loss of cells, or nuclear changes), the lesion may be diagnosed as degeneration. If two or more lesions (e.g., cytoplasmic vacuolation, vesicles, bulla, necrosis, ulcers, inflammation) are considered different manifestations of the same lesion, the study pathologist should explain this in detail in the narrative. If



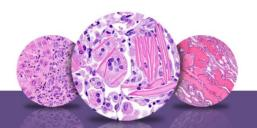

NTP Nonneoplastic Lesion Atlas

Stomach, Glandular Stomach, Epithelium – Vacuolation, Cytoplasmic

inflammation is a prominent component of the lesion, then it should be diagnosed and graded

separately.

References:

Haggerty HG, Warner WA, Comereski CR, Peden WM, Mezza LE, Damle BD, Siegall CB, Davidson TJ. 1999. BR96 sFv-PE40 immunotoxin: Nonclinical safety assessment. Toxicol Pathol 27:87-94. Full-text: <u>http://tpx.sagepub.com/content/27/1/87.full.pdf</u>

Myers RK, McGavin MD. 2007. Cellular and tissue responses to injury. In: Pathologic Basis of Veterinary Disease, 4th ed (McGavin MD, Zachary JF, eds). Mosby, St Louis, MO, 3-62.

National Toxicology Program. 2007. NTP TR-72. NTP Technical Report on the Toxicity of Sodium Dichromate Dihydrate (CAS No. 7789-12-0) Administered in Drinking Water to Male and Female F344/N Rats and B6C3F1 Mice and Male BALB/c and am3-C57BL/6 Mice. NTP, Research Triangle Park, NC.

Abstract: http://ntp.niehs.nih.gov/go/11170

Authors:

Linda H. Kooistra, DVM, PhD, DACVP Pathologist Charles River Laboratories, Inc. Research Triangle Park, NC

Abraham Nyska, DVM, Diplomate ECVP, Fellow IATP Expert in Toxicologic Pathology Visiting Full Professor of Pathology Sackler School of Medicine, Tel Aviv University Timrat Israel