

NTP Nonneoplastic Lesion Atlas

Parathyroid Gland – Syncytial Giant Cell

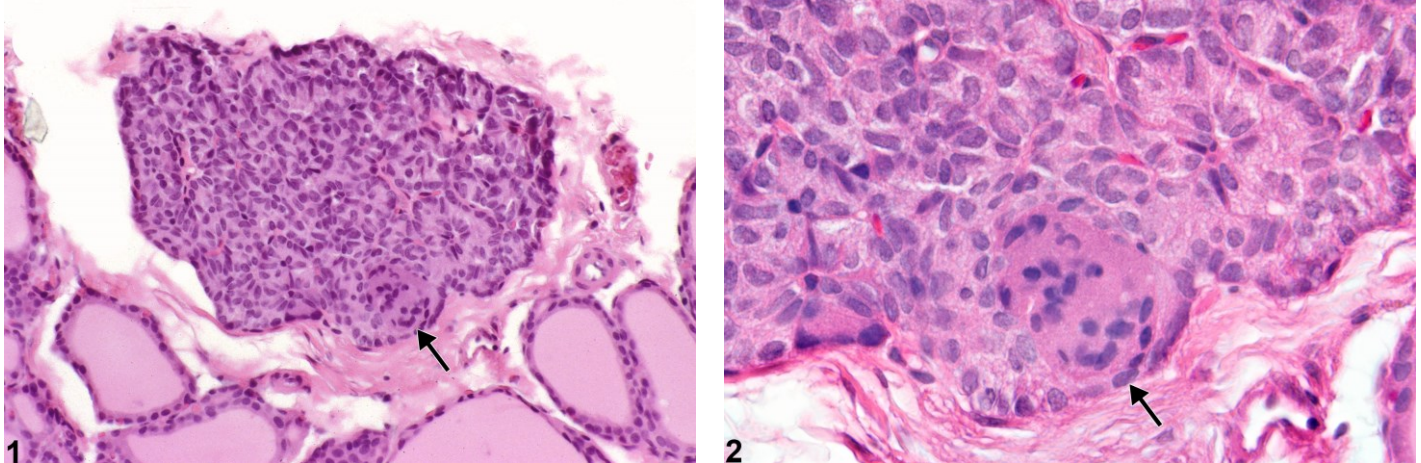

Figure Legend: **Figure 1** Parathyroid Gland - Syncytial giant cell in a male F344/N rat from a subchronic study. A syncytial cell formed by fusion of adjacent chief cells is recognized by multiple nuclei and eosinophilic cytoplasm (arrow). **Figure 2** Parathyroid Gland - Syncytial giant cell in a male F344/N rat from a subchronic study. Higher magnification of Figure 1 showing the multinucleated syncytial cell with eosinophilic cytoplasm formed by fusion of adjacent chief cells (arrow).

Comment: Multinucleated syncytial cells occur in the parathyroid of rats. Their number varies, but these giant cells may occupy up to one-half of the gland. They are formed by cytoplasmic fusion of adjacent chief cells. The cytoplasm may be densely eosinophilic. Syncytial giant cells are not believed to interfere with parathyroid function. There is no consensus that this is an antemortem change. Some scientists consider this a postmortem artifact.

Recommendation: Diagnosis of syncytial giant cell formation in the parathyroid is recommended. A severity grade is not needed. If both parathyroids are involved, the diagnosis should be qualified as bilateral.

References:

Capen CC, Rosol TJ. 1989. Recent advances in the structure and function of the parathyroid gland in animals and the effects of xenobiotics. *Toxicol Pathol* 17:333-345.
Abstract: <http://www.ncbi.nlm.nih.gov/pubmed/2675284>



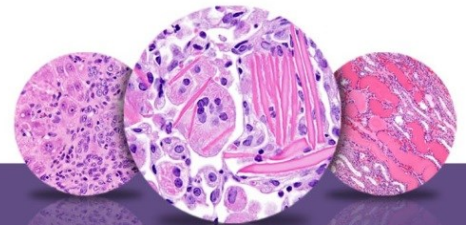

NTP Nonneoplastic Lesion Atlas

Parathyroid Gland – Syncytial Giant Cell

References:

Capen CC, DeLellis RA, Yarrington JT. 2002. Endocrine system. In: Handbook of Toxicologic Pathology, Vol 2 (Haschek WM, Rousseaux CG, Wallig MA, eds). Academic Press, New York, 681-783.

Abstract: <http://www.sciencedirect.com/science/book/9780123302151>

Greaves P. 2007. Histopathology of Preclinical Toxicity Studies: Interpretation and Relevance in Drug Safety Evaluation, 3rd ed. Academic Press, Amsterdam, 839-842.

Abstract: <http://www.sciencedirect.com/science/book/9780444527714>

Rosol TJ, Capen CC. 1989. Tumors of the parathyroid gland and circulating parathyroid hormone-related protein associated with persistent hypercalcemia. Toxicol Pathol 17:346-356.

Full-text: <http://tpx.sagepub.com/content/17/2/346.full.pdf>

Seely JC, Hildebrandt PK.. 1990. Parathyroid gland. In: Pathology of the Fischer Rat: Reference and Atlas (Boorman GA, Eustis SL, Elwell MR, Montgomery CA, MacKenzie WF, eds). Academic Press, San Diego, 537-543.

Abstract: <http://www.ncbi.nlm.nih.gov/nlmcatalog/9002563>

Authors:

Robert R. Maronpot, DVM, MS, MPH, DACVP, DABT, FIATP
Senior Pathologist
Experimental Pathology Laboratories, Inc.
Research Triangle Park, NC

Georgette D. Hill, DVM. PhD
Toxicologic Pathologist/Assistant Pathology Program Manager
Integrated Laboratory Systems, Inc.
Research Triangle Park, NC