



NTP Nonneoplastic Lesion Atlas

Spleen - Accessory Spleen

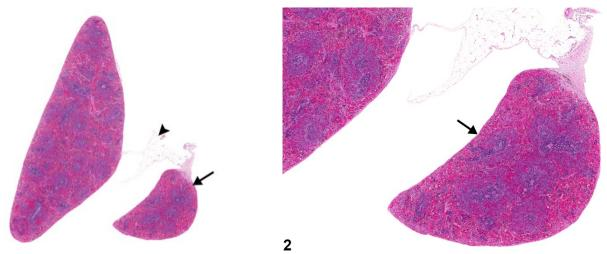

Figure Legend: Figure 1 Spleen - Accessory in a male B6C3F1/N mouse from a chronic study. A nodule of splenic tissue (accessory spleen) (arrow) is connected to the spleen via a mesenteric attachment (arrowhead). **Figure 2** Spleen - Accessory in a male B6C3F1 mouse from a chronic study (higher magnification of Figure 1). The accessory spleen (arrow) contains red pulp and white pulp components.

Comment: Accessory spleens (Figure 1, arrow) are rare findings in rodents and may be congenital, acquired following splenectomy, or a consequence of traumatic injury. When observed grossly in the peritoneal cavity, an accessory spleen may appear as one or more dark red to black nodules that have a smooth surface and range from less than a millimeter to several millimeters in diameter. These small nodules of splenic tissue have been observed in the mesenteric attachment of the spleen (Figure 1, arrowhead), pancreas, and elsewhere in the abdominal cavity. Histologically, accessory spleens may have all or some splenic components, such as the capsule, trabeculae, red pulp, and/or white pulp (Figure 2).

Recommendation: Accessory spleen should be diagnosed but not graded.

References:

National Toxicology Program. 2011. NTP TR-570. Toxicology and Carcinogenesis Studies of α,β -Thujone (CAS No. 76231-76-0) in F344/N Rats and B6C3F1 Mice (Gavage Studies). NTP, Research Triangle Park, NC.

Abstract: http://ntp.niehs.nih.gov/go/36137



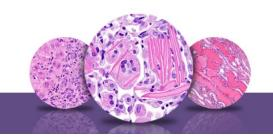

NTP Nonneoplastic Lesion Atlas

Spleen – Accessory Spleen

References:

Stefanski SA, Elwell MR, Stromberg PC. 1990. Spleen, lymph nodes, and thymus. In: Pathology of the Fischer Rat: Reference and Atlas (Boorman GA, Eustis SL, Elwell MR, Montgomery CA, MacKenzie WF, eds). Academic Press, San Diego, 369-394.

Ward JM, Mann PC, Morishima H, Frith CH. 1999. Thymus, spleen, and lymph nodes. In: Pathology of the Mouse (Maronpot RR, ed). Cache River Press, Vienna, IL, 333-360.

Authors:

Kristen Hobbie, DVM, PhD Principal Pathologist Huntingdon Life Sciences Peterborough, UK

Susan A. Elmore, MS, DVM, DACVP, DABT, FIATP Staff Scientist, NTP Pathologist NTP Pathology Group National Toxicology Program National Institute of Environmental Health Sciences Research Triangle Park, NC

Holly M. Kolenda-Roberts, DVM, PhD, DACVP Veterinary Pathologist SNBL USA Everett, WA