



# NTP Nonneoplastic Lesion Atlas

## Spleen - Congestion

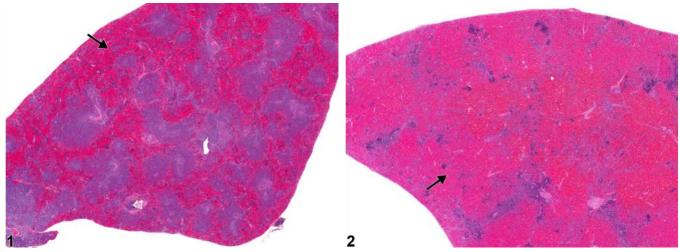

**Figure Legend:** Figure 1 Spleen - Congestion in a female F344/N rat from a chronic study. The red pulp sinusoids are moderately distended by erythrocytes (arrow). **Figure 2** Spleen - congestion in a female F344/N rat from a chronic study. The red pulp sinusoids are markedly distended by erythrocytes (arrow).

Comment: Congestion of the spleen is characterized by excessive distension of sinuses within the red pulp by erythrocytes (Figure 1 and Figure 2, arrows). Splenic congestion is common, although a cause is not always apparent. latrogenic factors affecting the amount of blood within the splenic sinuses in rats and mice include the manner of death, the method of euthanasia, and necropsy procedures. Other causes of splenic congestion include cardiovascular disease, mononuclear cell leukemia in rats, and erythrocyte damage secondary to treatment. Congestion of the spleen should be distinguished from angiectasis, hemorrhage, hemangioma, and hemangiosarcoma. Angiectatic blood vessels in the spleen can be congested, but "splenic congestion" is typically a more generalized lesion involving the red pulp sinuses. Congestion can be difficult to differentiate from hemorrhage in the spleen; however, it is not typically associated with hematomas or neoplasia (see Spleen - Hemorrhage). Splenic hemangiomas and hemangiosarcomas are neoplasms derived from the splenic vascular endothelium. Congestion of neoplastic vascular channels may occur with splenic hemangiomas and hemangiosarcomas; however, the diagnosis "Spleen - Congestion" should be reserved for congestion of the red pulp sinuses.



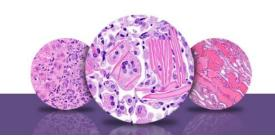

## NTP Nonneoplastic Lesion Atlas

### Spleen - Congestion

**Recommendation:** Whenever congestion in the spleen is believed to be associated with treatment or with a gross lesion, it should be diagnosed and assigned a severity grade.

### References:

National Toxicology Program. 2007. NTP TR-535. Toxicology and Carcinogenesis Studies of 4-Methylimidazole (CAS No. 822-36-6) in F344/N Rats and B6C3F1 Mice (Feed Studies). NTP, Research Triangle Park, NC.

Abstract: http://ntp.niehs.nih.gov/go/13651

National Toxicology Program. 2010. NTP TR-557. Toxicology and Carcinogenesis Studies of  $\beta$ -Myrcene (CAS No. 123-35-3) in F344/N Rats and B6C3F1 Mice (Gavage Studies). NTP, Research Triangle Park, NC.

Abstract: http://ntp.niehs.nih.gov/go/33584

Stefanski SA, Elwell MR, Stromberg PC. 1990. Spleen, lymph nodes, and thymus. In: Pathology of the Fischer Rat: Reference and Atlas (Boorman GA, Eustis SL, Elwell MR, Montgomery CA, MacKenzie WF, eds). Academic Press, San Diego, 369-394.

Ward JM, Mann PC, Morishima H, Frith CH. 1999. Thymus, spleen, and lymph nodes. In: Pathology of the Mouse (Maronpot RR, ed). Cache River Press, Vienna, IL, 333-360.

### **Authors:**

Kristen Hobbie, DVM, PhD Principal Pathologist Huntingdon Life Sciences Peterborough, UK

Susan A. Elmore, MS, DVM, DACVP, DABT, FIATP Staff Scientist, NTP Pathologist NTP Pathology Group National Toxicology Program National Institute of Environmental Health Sciences Research Triangle Park, NC

Holly M. Kolenda-Roberts, DVM, PhD, DACVP Veterinary Pathologist SNBL USA Everett, WA