



NTP Nonneoplastic Lesion Atlas

Spleen – Fibrosis

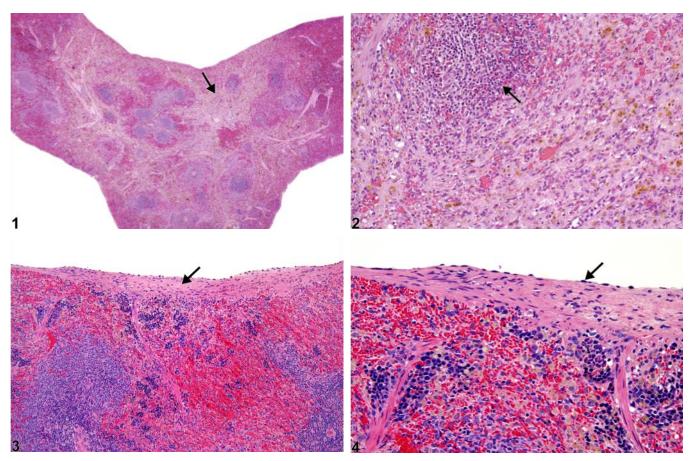

Figure Legend: Figure 1 Spleen, Parenchyma - Fibrosis in a male F344/N rat from a chronic study. The splenic red pulp is contracted by fibrous connective tissue (arrow). Figure 2 Spleen, Parenchyma -Fibrosis in a male F344/N rat from a chronic study (higher magnification of Figure 1). The splenic white pulp is atrophied (arrow), and there is pigment within the surrounding fibrous connective tissue. Figure 3 Spleen, Capsule - Fibrosis in a male F344/N rat from a chronic study. The splenic capsule is expanded by fibrous connective tissue (arrow). Figure 4 Spleen, Capsule - Fibrosis in a male F344/N rat from a chronic study (higher magnification of Figure 3). The fibrotic splenic capsule is lined by hypertrophied mesothelial cells (arrow).

Comment: Fibrosis is characterized by increased deposition of collagenous stroma in the spleen. Fibrosis can occur as a reparative process following injury (trauma or toxicity), inflammation, infarction, or neoplasia. It may be limited to the capsule or occur as a focal or diffuse lesion in the parenchyma



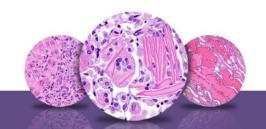

NTP Nonneoplastic Lesion Atlas

Spleen – Fibrosis

and/or subcapsular region. Parenchymal fibrosis can extend into the marginal zone and surround or infiltrate the periarteriolar lymphatic sheaths (Figure 1, arrow); when marked, lymphoid tissue is often atrophied (Figure 2, arrow). Capsular fibrosis is more common and typically occurs as a localized lesion (Figure 3 and Figure 4, arrows), although it can occur concurrently with parenchymal fibrosis. Hemorrhage and/or pigments such as hemosiderin and ceroid/lipofuscin may be present within regions of capsular and/or parenchyma fibrosis (Figure 2). Sinusoids of the red pulp may be narrowed and contain few erythrocytes. Blood vessels may become ectatic (angiectasis). Extensive fibrosis may result in a collapsed or contracted spleen (Figure 1). Mesothelial hyperplasia or hypertrophy may accompany capsular fibrosis (Figure 4). Fibrosis is an uncommon background lesion in the B6C3F1 mouse, but it has been identified in untreated rats. Chemically induced fibrosis may lead to sarcoma formation.

Recommendation: Whenever present, fibrosis of the spleen should be diagnosed and assigned a severity grade. A site modifier (i.e., parenchyma or capsule) should be included in the diagnosis to indicate the location of the fibrosis. Splenic fibrosis that is considered to be secondary to neoplasia or inflammation in the spleen should not be diagnosed separately unless warranted by severity, but should be described in the pathology narrative.

References:

Goodman DG, Ward JM, Reichardt WD. 1984. Splenic fibrosis and sarcomas in F344 rats fed diets containing aniline hydrochloride, *p*-chloroaniline, azobenzene, *o*-toluidine hydrochloride, 4,4'-sulfonyldianiline, or D & C red no. 9. J Natl Cancer Inst 73:265-273. Abstract: <u>http://www.ncbi.nlm.nih.gov/pubmed/6588231</u>

National Toxicology Program. 2000. NTP TR-484. Toxicology and Carcinogenesis Studies of 2-Butoxyethanol (CAS No. 111-76-2) in F344/N Rats and B6C3F1 Mice (Inhalation Studies). NTP, Research Triangle Park, NC. Abstract: http://ntp.niehs.nih.gov/go/9770

National Toxicology Program. 2008. NTP TR-540. Toxicology and Carcinogenesis Studies of Methylene Blue Trihydrate (CAS No. 7220-79-3) in F344/N Rats and B6C3F1 Mice (Gavage Studies). NTP, Research Triangle Park, NC. Abstract: http://ntp.niehs.nih.gov/go/32989



NTP Nonneoplastic Lesion Atlas

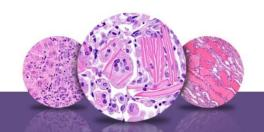

Spleen – Fibrosis

References:

Stefanski SA, Elwell MR, Stromberg PC. 1990. Spleen, lymph nodes, and thymus. In: Pathology of the Fischer Rat: Reference and Atlas (Boorman GA, Eustis SL, Elwell MR, Montgomery CA, MacKenzie WF, eds). Academic Press, San Diego, 369-394.

Suttie AW. 2006. Histopathology of the spleen. Toxicol Pathol 34:466-503. Full Text: <u>http://tpx.sagepub.com/content/34/5/466.full.pdf</u>

Ward JM, Mann PC, Morishima H, Frith CH. 1999. Thymus, spleen, and lymph nodes. In: Pathology of the Mouse (Maronpot RR, ed). Cache River Press, Vienna, IL, 333-360.

Authors:

Kristen Hobbie, DVM, PhD Principal Pathologist Huntingdon Life Sciences Peterborough, UK

Susan A. Elmore, MS, DVM, DACVP, DABT, FIATP Staff Scientist, NTP Pathologist NTP Pathology Group National Toxicology Program National Institute of Environmental Health Sciences Research Triangle Park, NC

Holly M. Kolenda-Roberts, DVM, PhD, DACVP Veterinary Pathologist SNBL USA Everett, WA