

NTP Nonneoplastic Lesion Atlas

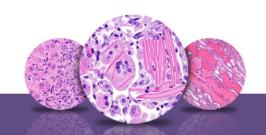

Kidney – Metaplasia, Osseous

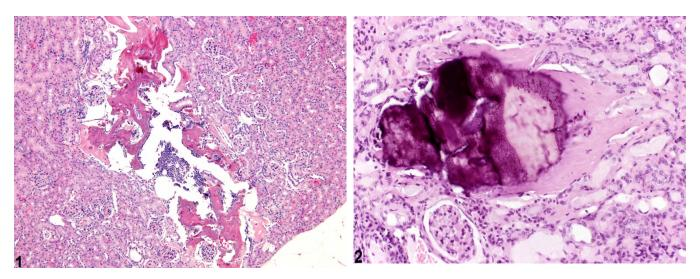

Figure Legend: Figure 1 Kidney - Metaplasia, Osseous in a female B6C3F1 mouse from a chronic study. An area of mature bone and associated hematopoietic cells is present in the renal cortex. Figure 2 Kidney - Metaplasia, Osseous in a male B6C3F1 mouse from a chronic study. An area of mature bone is present in the cortex.

Comment: Osseous metaplasia is characterized by mature-appearing bone in the renal parenchyma. It is usually noted as a focal lesion in the cortex and is regarded as a spontaneous lesion of no pathologic significance. Osseous metaplasia may vary in size, and hematopoietic cells may be present in larger lesions (Figure 1 and Figure 2). Osseous metaplasia needs to be distinguished from mineralization.

Recommendation: Osseous metaplasia should be recorded but need not be graded.

Reference:

Montgomery CA, Seely JC. 1990. Kidney. In: Pathology of the Fischer Rat: Reference and Atlas (Boorman GA, Eustis SL, Elwell MR, Montgomery CA, MacKenzie WF, eds). Academic Press, San Diego, 127-153. Abstract: <u>http://www.ncbi.nlm.nih.gov/nlmcatalog/9002563</u>



NTP Nonneoplastic Lesion Atlas

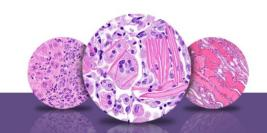

Kidney – Metaplasia, Osseous

Authors:

John Curtis Seely, DVM, DACVP Senior Pathologist Experimental Pathology Laboratories, Inc. Research Triangle Park, NC

Amy Brix, DVM, PhD, DACVP Senior Pathologist Experimental Pathology Laboratories, Inc. Research Triangle Park, NC