NTP TECHNICAL REPORT

ON THE

TOXICOLOGY AND CARCINOGENESIS

STUDIES OF

COBALT SULFATE HEPTAHYDRATE

(CAS NO. 10026-24-1)

IN F344/N RATS AND B6C3F₁ MICE

(INHALATION STUDIES)

NATIONAL TOXICOLOGY PROGRAM P.O. Box 12233 Research Triangle Park, NC 27709

August 1998

NTP TR 471

NIH Publication No. 98-3961

U.S. DEPARTMENT OF HEALTH AND HUMAN SERVICES
Public Health Service
National Institutes of Health

FOREWORD

The National Toxicology Program (NTP) is made up of four charter agencies of the U.S. Department of Health and Human Services (DHHS): the National Cancer Institute (NCI), National Institutes of Health; the National Institute of Environmental Health Sciences (NIEHS), National Institutes of Health; the National Center for Toxicological Research (NCTR), Food and Drug Administration; and the National Institute for Occupational Safety and Health (NIOSH), Centers for Disease Control. In July 1981, the Carcinogenesis Bioassay Testing Program, NCI, was transferred to the NIEHS. The NTP coordinates the relevant programs, staff, and resources from these Public Health Service agencies relating to basic and applied research and to biological assay development and validation.

The NTP develops, evaluates, and disseminates scientific information about potentially toxic and hazardous chemicals. This knowledge is used for protecting the health of the American people and for the primary prevention of disease.

The studies described in this Technical Report were performed under the direction of the NIEHS and were conducted in compliance with NTP laboratory health and safety requirements and must meet or exceed all applicable federal, state, and local health and safety regulations. Animal care and use were in accordance with the Public Health Service Policy on Humane Care and Use of Animals. The prechronic and chronic studies were conducted in compliance with Food and Drug Administration (FDA) Good Laboratory Practice Regulations, and all aspects of the chronic studies were subjected to retrospective quality assurance audits before being presented for public review.

These studies are designed and conducted to characterize and evaluate the toxicologic potential, including carcinogenic activity, of selected chemicals in laboratory animals (usually two species, rats and mice). Chemicals selected for NTP toxicology and carcinogenesis studies are chosen primarily on the bases of human exposure, level of production, and chemical structure. The interpretive conclusions presented in this Technical Report are based only on the results of these NTP studies. Extrapolation of these results to other species and quantitative risk analyses for humans require wider analyses beyond the purview of these studies. Selection *per se* is not an indicator of a chemical's carcinogenic potential.

Listings of all published NTP reports and ongoing studies are available from NTP Central Data Management, NIEHS, P.O. Box 12233, MD E1-02, Research Triangle Park, NC 27709 (919-541-3419). The Abstracts and other study information for 2-year studies are also available at the NTP's World Wide Web site: http://ntp-server.niehs.nih.gov.

NTP TECHNICAL REPORT

ON THE

TOXICOLOGY AND CARCINOGENESIS

STUDIES OF

COBALT SULFATE HEPTAHYDRATE

(CAS NO. 10026-24-1)

IN F344/N RATS AND B6C3F₁ MICE

(INHALATION STUDIES)

NATIONAL TOXICOLOGY PROGRAM P.O. Box 12233 Research Triangle Park, NC 27709

August 1998

NTP TR 471

NIH Publication No. 98-3961

U.S. DEPARTMENT OF HEALTH AND HUMAN SERVICES
Public Health Service
National Institutes of Health

CONTRIBUTORS

National Toxicology Program

Evaluated and interpreted results and reported findings

J.R. Bucher, Ph.D., Study Scientist

D.A. Bridge, B.S.

R.E. Chapin, Ph.D.

J.R. Hailey, D.V.M.

J.K. Haseman, Ph.D.

R.R. Maronpot, D.V.M.

G.N. Rao, D.V.M., Ph.D.

J.H. Roycroft, Ph.D.

C.S. Smith, Ph.D.

G.S. Travlos, D.V.M.

D.B. Walters, Ph.D.

K.L. Witt, M.S., Oak Ridge Associated Universities

Battelle Pacific Northwest Laboratories

Conducted studies, evaluated pathology findings

B.J. Chou, D.V.M., Ph.D., Principal Investigator

J.A. Dill, Ph.D.

S.L. Grumbein, D.V.M., Ph.D.

P.W. Mellick, D.V.M., Ph.D.

S.E. Rowe, D.V.M., M.S.

Experimental Pathology Laboratories, Inc.

Provided pathology quality assurance

J.F. Hardisty, D.V.M., Principal Investigator

M.R. Elwell, D.V.M., Ph.D.

C.C. Shackelford, D.V.M., M.S., Ph.D.

Dynamac Corporation

Prepared quality assurance audits

S. Brecher, Ph.D., Principal Investigator

NTP Pathology Working Group

Evaluated slides, prepared pathology report on rats (26 April 1996)

M.P. Jokinen, D.V.M., Chairperson Pathology Associates International

D. Dixon, D.V.M., Ph.D. National Toxicology Program

J. Everitt, D.V.M.

Chemical Industry Institute of Toxicology

S.L. Grumbein, D.V.M., Ph.D. Battelle Pacific Northwest Laboratories

F.F. Hahn, D.V.M., Ph.D. IIT Research Institute

J.R. Hailey, D.V.M.
National Toxicology Program

R.A. Herbert, D.V.M., Ph.D. National Toxicology Program

R.R. Maronpot, D.V.M. National Toxicology Program

A. Nyska, D.V.M.
National Toxicology Program

C.C. Shackelford, D.V.M., M.S., Ph.D. Experimental Pathology Laboratories, Inc.

Evaluated slides, prepared pathology report on mice (29 February 1996)

M.P. Jokinen, D.V.M., Chairperson Pathology Associates International

D. Dixon, D.V.M., Ph.D.
National Toxicology Program

M.R. Elwell, D.V.M., Ph.D. Experimental Pathology Laboratories, Inc.

J. Everitt, D.V.M.
Chemical Industry Institute of Toxicology

J.R. Hailey, D.V.M.
National Toxicology Program

R.A. Herbert, D.V.M., Ph.D. National Toxicology Program

R.R. Maronpot, D.V.M. National Toxicology Program

A. Nyska, D.V.M.

National Toxicology Program

A. Radovsky, D.V.M., Ph.D. National Toxicology Program

Analytical Sciences, Inc. *Provided statistical analyses*

 $R.W.\ Morris,\ M.S.,\ {\tt Principal\ Investigator}$ S.R. Lloyd, M.S. N.G. Mintz, B.S.

Biotechnical Services, Inc.

Prepared Technical Report

 $S.R.\ Gunnels,\ M.A.,\ {\tt Principal\ Investigator}$ L.M. Harper, B.S. A.M. Macri-Hanson, M.A., M.F.A.

CONTENTS

| ABSTRACT . | | 5 |
|--------------|--|-----|
| EXPLANATIO1 | N OF LEVELS OF EVIDENCE OF CARCINOGENIC ACTIVITY | 10 |
| TECHNICAL R | REPORTS REVIEW SUBCOMMITTEE | 11 |
| SUMMARY OF | TECHNICAL REPORTS REVIEW SUBCOMMITTEE COMMENTS | 12 |
| INTRODUCTIO | ON | 13 |
| MATERIALS A | AND METHODS | 21 |
| RESULTS | | 29 |
| DISCUSSION A | AND CONCLUSIONS | 51 |
| REFERENCES | | 55 |
| Appendix A | Summary of Lesions in Male Rats in the 2-Year Inhalation Study of Cobalt Sulfate Heptahydrate | 63 |
| Appendix B | Summary of Lesions in Female Rats in the 2-Year Inhalation Study of Cobalt Sulfate Heptahydrate | 105 |
| Appendix C | Summary of Lesions in Male Mice in the 2-Year Inhalation Study of Cobalt Sulfate Heptahydrate | 139 |
| Appendix D | Summary of Lesions in Female Mice in the 2-Year Inhalation Study of Cobalt Sulfate Heptahydrate | 173 |
| Appendix E | Genetic Toxicology | 209 |
| Appendix F | Chemical Characterization and Generation of Chamber Concentrations | 213 |
| Appendix G | Ingredients, Nutrient Composition, and Contaminant Levels in NIH-07 Rat and Mouse Ration | 225 |
| Appendix H | Sentinel Animal Program | 229 |
| Appendix I | K-ras Mutation Frequency and Spectra in Lung Neoplasms from B6C3F ₁ Mice Exposed to Cobalt Sulfate Heptahydrate for 2 Years | 233 |
| Appendix J | Impact of Helicobacter Hepaticus Infection in B6C3F ₁ Mice from 12 NTP 2-Year Carcinogenesis Studies | 241 |

ABSTRACT

$CoSO_4 \cdot 7H_2O$

COBALT SULFATE HEPTAHYDRATE

CAS No. 10026-24-1

Molecular Weight: 281.13

Synonyms: Bieberite; cobalt(II) sulfate (1:1) heptahydrate; cobalt monosulfate heptahydrate; cobalt(II) sulphate heptahydrate; sulfuric acid, cobalt(2+) salt (1:1) heptahydrate

Cobalt sulfate is used in the electroplating and electrochemical industries. It is also used as a coloring agent for ceramics and as a drying agent in inks, paints, varnishes, and linoleum. Cobalt sulfate may be added to animal feed as a mineral supplement and has been used as a top dressing on pasture lands. Cobalt sulfate was nominated by the National Cancer Institute for study based on a lack of information on the toxicity of soluble salts. Male and female F344/N rats and B6C3F₁ mice were exposed to cobalt sulfate heptahydrate (approximately 99% pure) by inhalation for 2 years. Genetic toxicology studies were conducted in *Salmonella typhimurium*. The results of prechronic inhalation toxicity studies were reported previously (Bucher *et al.*, 1990; NTP, 1991).

2-YEAR STUDY IN RATS

Groups of 50 male and 50 female rats were exposed to aerosols containing 0, 0.3, 1.0, or 3.0 mg/m^3 cobalt sulfate heptahydrate 6 hours per day, 5 days per week, for 105 weeks.

Survival and Body Weights

Survival of exposed males and females was similar to that of the chamber controls. Mean body weights of exposed male and female rats were similar to those of the chamber controls throughout the study.

Pathology Findings

The incidences and severities of proteinosis, alveolar epithelial metaplasia, granulomatous alveolar inflammation, and interstitial fibrosis were markedly greater in all exposed groups of male and female rats than in the chamber controls. The incidences of alveolar epithelial hyperplasia in all groups of exposed males and in females exposed to 3.0 mg/m³ were significantly greater than those in the chamber control groups, as were the incidences of squamous metaplasia in 1.0 mg/m³ females and atypical alveolar epithelial hyperplasia in 3.0 mg/m³ females. In 3.0 mg/m³ males, the combined incidence of alveolar/bronchiolar neoplasms (adenoma and/or carcinoma) was significantly greater than in the chamber controls. In female rats exposed to 1.0 or 3.0 mg/m³, the

incidences of alveolar/bronchiolar neoplasms were significantly greater than those in the chamber control group and exceeded the NTP historical control ranges. A squamous cell carcinoma was observed in one $1.0~\text{mg/m}^3$ and one $3.0~\text{mg/m}^3$ female.

The incidences of benign, complex, or malignant pheochromocytoma (combined) in $1.0~\text{mg/m}^3$ males and in $3.0~\text{mg/m}^3$ females were significantly greater than those in the chamber controls and exceeded the historical control ranges.

Hyperplasia of the lateral wall of the nose, atrophy of the olfactory epithelium, and squamous metaplasia of the epiglottis were observed in all exposed groups of males and females, and the severities of these lesions increased with increasing exposure concentration. The incidences of squamous metaplasia of the lateral wall of the nose and metaplasia of the olfactory epithelium were increased in 3.0 mg/m³ males and females.

2-YEAR STUDY IN MICE

Groups of 50 male and 50 female mice were exposed to aerosols containing 0, 0.3, 1.0, or 3.0 mg/m³ cobalt sulfate heptahydrate 6 hours per day, 5 days per week, for 105 weeks.

Survival and Body Weights

Survival of exposed males and females was similar to that of the chamber controls. Mean body weights of 3.0 mg/m³ male mice were less than those of the chamber controls from week 96 until the end of the study. The mean body weights of all exposed groups of female mice were generally greater than those of the chamber controls from week 20 until the end of the study.

Pathology Findings

The incidences of diffuse histiocytic cell infiltration in $3.0~\text{mg/m}^3$ males and of focal histiocytic cell infiltration in $3.0~\text{mg/m}^3$ females were significantly greater than those in the chamber controls. The incidences of alveolar/bronchiolar neoplasms in $3.0~\text{mg/m}^3$ males and females were significantly greater than those in the chamber control groups. The combined incidences

of alveolar/bronchiolar adenoma or carcinoma and the incidences of alveolar/bronchiolar carcinoma in $3.0~\text{mg/m}^3$ males and females and the incidence of alveolar/bronchiolar adenoma in $3.0~\text{mg/m}^3$ females exceeded the NTP historical control ranges for inhalation studies.

The incidences of atrophy of the olfactory epithelium in 1.0 and 3.0 mg/m³ males and females and hyperplasia of the olfactory epithelium in 3.0 mg/m³ males and females were significantly greater than in the chamber controls. Squamous metaplasia of the larynx was observed in all exposed groups of males and females.

Male mice had a pattern of nonneoplastic liver lesions along with silver-staining helical organisms within the liver, characteristic of an infection with Helicobacter hepaticus. In NTP studies with H. hepaticus-associated hepatitis, increased incidences of heman-giosarcoma were seen in the liver of male mice. In this study of cobalt sulfate heptahydrate. incidences of hemangiosarcoma were increased in exposed groups of male mice. Because of the above association, interpretation of the increased incidences of hemangiosarcoma in the livers of male mice was confounded. Incidences of lesions at other sites in this study of cobalt sulfate heptahydrate were not considered to have been significantly impacted by the infection with *H. hepaticus* or its associated hepatitis.

GENETIC TOXICOLOGY

Cobalt sulfate heptahydrate was mutagenic in *S. typhimurium* strain TA100 with and without liver S9 metabolic activation enzymes; no mutagenic activity was detected in strain TA98 or TA1535, with or without S9.

CONCLUSIONS

Under the conditions of these 2-year inhalation studies, there was *some evidence of carcinogenic activity** of cobalt sulfate heptahydrate in male F344/N rats based on increased incidences of alveolar/bronchiolar neoplasms. Marginal increases in incidences of pheochromocytomas of the adrenal

medulla may have been related to exposure to cobalt sulfate heptahydrate. There was *clear evidence of carcinogenic activity* in female F344/N rats based on increased incidences of alveolar/bronchiolar neoplasms and pheochromocytomas of the adrenal medulla in groups exposed to cobalt sulfate heptahydrate. There was *clear evidence of carcinogenic activity* of cobalt sulfate heptahydrate in male and female

 $B6C3F_1$ mice based on increased incidences of alveolar/bronchiolar neoplasms.

Exposure to cobalt sulfate heptahydrate caused a spectrum of inflammatory, fibrotic, and proliferative lesions in the respiratory tract of male and female rats and mice.

^{*} Explanation of Levels of Evidence of Carcinogenic Activity is on page 10. A summary of the Technical Reports Review Subcommittee comments and the public discussion on this Technical Report appears on page 12.

Summary of the 2-Year Carcinogenesis and Genetic Toxicology Studies of Cobalt Sulfate Heptahydrate

| | Male F344/N Rats | Female F344/N Rats | Male B6C3F ₁ Mice | Female B6C3F ₁ Mice |
|-----------------------|--|--|---|---|
| Concentrations | Chamber control, 0.3, 1.0, or 3.0 mg/m ³ | Chamber control, 0.3, 1.0, or 3.0 mg/m ³ | Chamber control, 0.3, 1.0, or 3.0 mg/m ³ | Chamber control, 0.3, 1.0, or 3.0 mg/m ³ |
| Body weights | Exposed groups similar to chamber controls | Exposed groups similar to chamber controls | 3.0 mg/m ³ group slightly less than chamber controls | Exposed groups slightly greater than chamber controls |
| Survival rates | 17/50, 15/50, 21/50, 15/50 | 28/50, 25/49, 26/50, 30/50 | 22/50, 31/50, 24/50, 20/50 | 34/50, 37/50, 32/50, 28/50 |
| Nonneoplastic effects | Lung: proteinosis (0/50, 16/50, 40/48, 47/50); alveolar epithelial metaplasia (0/50, 50/50, 48/48, 49/50); granulomatous alveolar inflammation (2/50, 50/50, 48/48, 50/50); interstitial fibrosis (1/50, 50/50, 48/48, 49/50); alveolar epithelial hyperplasia (9/50, 20/50, 20/48, 23/50) Nose: lateral wall hyperplasia (2/50, 14/50, 21/49, 20/50); olfactory epithelial atrophy (8/50, 24/50, 42/49, 48/50); lateral wall squamous metaplasia (1/50, 3/50, 5/49, 8/50); olfactory epithelial metaplasia (5/50, 1/50, 5/49, 30/50) Larynx: epiglottis squamous metaplasia (0/50, 10/49, 37/48, 50/50) | Lung: proteinosis (0/50, 36/49, 49/50); alveolar epithelial metaplasia (2/50, 47/49, 50/50, 49/50); granulomatous alveolar inflammation (9/50, 47/49, 50/50, 49/50); interstitial fibrosis (7/50, 47/49, 50/50, 49/50); alveolar epithelial hyperplasia (15/50, 7/49, 20/50, 33/50); squamous metaplasia (0/50, 1/49, 8/50, 3/50); atypical alveolar epithelial hyperplasia (0/50, 0/49, 3/50, 5/50) Nose: lateral wall hyperplasia (1/50, 8/49, 26/50, 38/50); olfactory epithelial atrophy (5/50, 29/49, 46/50, 47/50); lateral wall squamous metaplasia (1/50, 1/49, 4/50, 10/50); olfactory epithelial metaplasia (2/50, 2/49, 3/50, 40/50) Larynx: epiglottis squamous metaplasia (1/50, 22/49, 39/50, 48/50) | Lung: diffuse histiocytic cell infiltrate (1/50, 2/50, 4/50, 10/50) Nose: olfactory epithelial atrophy (0/50, 0/50, 29/48, 48/49); olfactory epithelial hyperplasia (0/50, 0/50, 0/48, 10/49) Larynx: squamous metaplasia (0/48, 37/49, 48/48, 44/49) | Lung: focal histiocytic cell infiltrate (2/50, 5/50, 7/50, 10/50) Nose: olfactory epithelial atrophy (0/50, 2/50, 12/49, 46/48); olfactory epithelial hyperplasia (0/50, 0/50, 0/49, 30/48) Larynx: squamous metaplasia (0/50, 45/49, 40/47, 50/50) |

Summary of the 2-Year Carcinogenesis and Genetic Toxicology Studies of Cobalt Sulfate Heptahydrate

| | Male F344/N Rats | Female F344/N Rats | Male B6C3F ₁ Mice | Female B6C3F ₁ Mice | |
|--|--|--|--|---|--|
| Neoplastic effects | Lung: alveolar/bronchiolar adenoma (1/50, 4/50, 1/48, 6/50); alveolar/bronchiolar carcinoma (0/50, 0/50, 3/48, 1/50); alveolar/bronchiolar adenoma or carcinoma (1/50, 4/50, 4/48, 7/50) | Lung: alveolar/bronchiolar adenoma (0/50, 1/49, 10/50, 9/50); alveolar/bronchiolar carcinoma (0/50, 2/49, 6/50, 6/50); alveolar/bronchiolar adenoma, alveolar/bronchiolar carcinoma, or squamous cell carcinoma (0/50, 3/49, 16/50, 16/50) | Lung: alveolar/bronchiolar adenoma (9/50, 12/50, 13/50, 18/50); alveolar/bronchiolar carcinoma (4/50, 5/50, 7/50, 11/50); alveolar/bronchiolar adenoma or carcinoma (11/50, 14/50, 19/50, 28/50) | Lung: alveolar/bronchiolar adenoma (3/50, 6/50, 9/50, 10/50); alveolar/bronchiolar carcinoma (1/50, 1/50, 4/50, 9/50); alveolar/bronchiolar adenoma or carcinoma (4/50, 7/50, 13/50, 18/50) | |
| | | Adrenal medulla: benign, complex, or malignant pheochromocytoma (2/48, 1/49, 4/50, 10/48) | | | |
| Uncertain findings | Adrenal medulla: benign, complex, or malignant pheochromocytoma (15/50, 19/50, 25/49, 20/50) | None | None | None | |
| Level of evidence of carcinogenic activity | Some evidence | Clear evidence | Clear evidence | Clear evidence | |
| Genetic toxicology Salmonella typhimu. | rium gene mutations: | | n strain TA100 with and with in strains TA98 and TA1535 | | |

EXPLANATION OF LEVELS OF EVIDENCE OF CARCINOGENIC ACTIVITY

The National Toxicology Program describes the results of individual experiments on a chemical agent and notes the strength of the evidence for conclusions regarding each study. Negative results, in which the study animals do not have a greater incidence of neoplasia than control animals, do not necessarily mean that a chemical is not a carcinogen, inasmuch as the experiments are conducted under a limited set of conditions. Positive results demonstrate that a chemical is carcinogenic for laboratory animals under the conditions of the study and indicate that exposure to the chemical has the potential for hazard to humans. Other organizations, such as the International Agency for Research on Cancer, assign a strength of evidence for conclusions based on an examination of all available evidence, including animal studies such as those conducted by the NTP, epidemiologic studies, and estimates of exposure. Thus, the actual determination of risk to humans from chemicals found to be carcinogenic in laboratory animals requires a wider analysis that extends beyond the purview of these studies.

Five categories of evidence of carcinogenic activity are used in the Technical Report series to summarize the strength of the evidence observed in each experiment: two categories for positive results (**clear evidence** and **some evidence**); one category for uncertain findings (**equivocal evidence**); one category for no observable effects (**no evidence**); and one category for experiments that cannot be evaluated because of major flaws (**inadequate study**). These categories of interpretative conclusions were first adopted in June 1983 and then revised in March 1986 for use in the Technical Report series to incorporate more specifically the concept of actual weight of evidence of carcinogenic activity. For each separate experiment (male rats, female rats, male mice, female mice), one of the following five categories is selected to describe the findings. These categories refer to the strength of the experimental evidence and not to potency or mechanism.

- Clear evidence of carcinogenic activity is demonstrated by studies that are interpreted as showing a dose-related (i) increase of malignant neoplasms, (ii) increase of a combination of malignant and benign neoplasms, or (iii) marked increase of benign neoplasms if there is an indication from this or other studies of the ability of such tumors to progress to malignancy.
- Some evidence of carcinogenic activity is demonstrated by studies that are interpreted as showing a chemical-related increased incidence of neoplasms (malignant, benign, or combined) in which the strength of the response is less than that required for clear evidence.
- Equivocal evidence of carcinogenic activity is demonstrated by studies that are interpreted as showing a marginal increase of neoplasms that may be chemical related.
- No evidence of carcinogenic activity is demonstrated by studies that are interpreted as showing no chemical-related increases in malignant or benign neoplasms.
- Inadequate study of carcinogenic activity is demonstrated by studies that, because of major qualitative or quantitative limitations, cannot be interpreted as valid for showing either the presence or absence of carcinogenic activity.

When a conclusion statement for a particular experiment is selected, consideration must be given to key factors that would extend the actual boundary of an individual category of evidence. Such consideration should allow for incorporation of scientific experience and current understanding of long-term carcinogenesis studies in laboratory animals, especially for those evaluations that may be on the borderline between two adjacent levels. These considerations should include:

- · adequacy of the experimental design and conduct;
- occurrence of common versus uncommon neoplasia;
- progression (or lack thereof) from benign to malignant neoplasia as well as from preneoplastic to neoplastic lesions;
- some benign neoplasms have the capacity to regress but others (of the same morphologic type) progress. At present, it is impossible to identify the difference. Therefore, where progression is known to be a possibility, the most prudent course is to assume that benign neoplasms of those types have the potential to become malignant;
- combining benign and malignant tumor incidence known or thought to represent stages of progression in the same organ or tissue;
- · latency in tumor induction;
- multiplicity in site-specific neoplasia;
- · metastases;
- supporting information from proliferative lesions (hyperplasia) in the same site of neoplasia or in other experiments (same lesion in another sex or species);
- · presence or absence of dose relationships;
- statistical significance of the observed tumor increase;
- · concurrent control tumor incidence as well as the historical control rate and variability for a specific neoplasm;
- survival-adjusted analyses and false positive or false negative concerns;
- · structure-activity correlations; and
- in some cases, genetic toxicology.

NATIONAL TOXICOLOGY PROGRAM BOARD OF SCIENTIFIC COUNSELORS TECHNICAL REPORTS REVIEW SUBCOMMITTEE

The members of the Technical Reports Review Subcommittee who evaluated the draft NTP Technical Report on cobalt sulfate heptahydrate on 11 December 1996 are listed below. Subcommittee members serve as independent scientists, not as representatives of any institution, company, or governmental agency. In this capacity, subcommittee members have five major responsibilities in reviewing the NTP studies:

- · to ascertain that all relevant literature data have been adequately cited and interpreted,
- to determine if the design and conditions of the NTP studies were appropriate,
- · to ensure that the Technical Report presents the experimental results and conclusions fully and clearly,
- · to judge the significance of the experimental results by scientific criteria, and
- to assess the evaluation of the evidence of carcinogenic activity and other observed toxic responses.

Gary P. Carlson, Ph.D., Chairperson

School of Health Sciences Purdue University West Lafayette, IN

Arnold L. Brown, M.D.

University of Wisconsin Medical School Madison, WI

Thomas L. Goldsworthy, Ph.D.*

Department of Experimental Pathology and Toxicology Chemical Industry Institute of Toxicology Research Triangle Park, NC

Robert LeBoeuf, Ph.D.

Corporate Professional and Regulatory Services Human Safety Department The Procter & Gamble Company Cincinnati, OH

Janardan K. Reddy, M.D.

Department of Pathology Northwestern University Medical School Chicago, IL

* Did not attend

Irma Russo, M.D., Principal Reviewer

Fox Chase Cancer Center Philadelphia, PA

Louise Ryan, Ph.D.

Division of Biostatistics Dana-Farber Cancer Institute Boston, MA

Robert E. Taylor, M.D., Ph.D.

Department of Pharmacology Howard University College of Medicine Washington, DC

Frederick L. Tyson, Ph.D., Principal Reviewer

St. Mary's Hospital and Medical Center Cancer Research Institute Grand Junction, CO

Jerrold M. Ward, D.V.M., Ph.D., Principal Reviewer National Cancer Institute

Frederick, MD

SUMMARY OF TECHNICAL REPORTS REVIEW SUBCOMMITTEE COMMENTS

On 11 December 1996, the draft Technical Report on the toxicology and carcinogenesis studies of cobalt sulfate heptahydrate received public review by the National Toxicology Program's Board of Scientific Counselors' Technical Reports Review Subcommittee. The review meeting was held at the National Institute of Environmental Health Sciences, Research Triangle Park, NC.

Dr. J.R. Bucher, NIEHS, introduced the toxicology and carcinogenesis studies of cobalt sulfate heptahydrate by discussing the uses of the chemical and rationale for study, describing the experimental design, reporting on survival and body weight effects, and commenting on the chemical-related neoplastic and nonneoplastic lesions in male and female rats and mice. The proposed conclusions were *some evidence of carcinogenic activity* in male F344/N rats and *clear evidence of carcinogenic activity* in female F344/N rats and male and female B6C3F₁ mice.

Dr. Tyson, a principal reviewer, agreed with the proposed conclusions. Concerning the genetic mechanisms involved in murine lung tumorigenesis, he said that although a comprehensive study of K-ras activation was done in lung neoplasms, other molecular markers could have been assessed as well. Loss of heterozygosity or homozygous deletions on regions of chromosome 4, which are syntenic to regions of human chromosome 9p21 where frequent deletions are observed in human lung cancer, could have been

studied to determine if similar mechanisms are at work in both murine and human lung tumorigenesis via exposure to this chemical. Dr. R.C. Sills, NIEHS, reported that further studies were planned with the next step being to look at loss of heterozygosity not only on chromosome 4, but also to look at chromosomes 6 and 11, where the p53 genes are located.

Dr. Ward, the second principal reviewer, agreed with the proposed conclusions. He agreed with the rationale for the exposure concentrations chosen for the 2-year studies but because there was no concentration-related body weight gain depression, he thought that rats and mice could have tolerated higher concentrations. With regard to the extensive lesions in the nasal cavity and larynx, he stated that this was a classic case showing the association between toxic and regenerative/reparative lesions resulting in no neoplasms.

Dr. Russo, the third principal reviewer, agreed with the proposed conclusions.

Dr. Tyson moved that the Technical Report on cobalt sulfate heptahydrate be accepted with the revisions discussed and with the conclusions as written for male F344/N rats, some evidence of carcinogenic activity and for female F344/N rats and male and female B6C3F $_1$ mice, clear evidence of carcinogenic activity. Dr. Russo seconded the motion, which was accepted unanimously with eight votes.

INTRODUCTION

$CoSO_4 \cdot 7H_2O$

COBALT SULFATE HEPTAHYDRATE

CAS No. 10026-24-1

Molecular Weight: 281.13

Synonyms: Bieberite; cobalt(II) sulfate (1:1) heptahydrate; cobalt monosulfate heptahydrate; cobalt(II) sulphate heptahydrate; sulfuric acid, cobalt(2+) salt (1:1) heptahydrate

CHEMICAL AND PHYSICAL PROPERTIES

Cobalt sulfate is a reddish, crystalline, water-soluble powder. It is usually produced as cobalt(II) sulfate but can also exist in the cobalt(III) sulfate form with a formula of $\text{Co}_2(\text{SO}_4)_3$ • $18\text{H}_2\text{O}$. The heptahydrate salt is reported to have a structure of $[\text{Co}(\text{H}_2\text{O})_6]$ • $[\text{H}_2\text{SO}_5]$ (*Merck Index*, 1983). Cobalt(II) salts are stable to autoxidation in air or in solution (Smith and Carson, 1981).

PRODUCTION, USE, AND HUMAN EXPOSURE

The production of cobalt sulfate in the United States in 1983 was estimated to be 450,000 pounds (204,000 kg) (J.V. Gandhi, Hall Chemical Co., personal communication); more recent production estimates are not available. Seven companies were listed as producing or handling cobalt sulfate at 10 facilities in the United States (USDHHS, 1992). Cobalt sulfate has been widely used in the electroplating and electrochemical industries. It is used as a coloring agent for ceramics and as a drying agent in inks, paints, varnishes, and linoleum. Cobalt sulfate

may be added to animal feed as a mineral supplement and has been used as a top dressing on pasture lands (De Bie and Doyen, 1962).

Cobalt is an essential trace element because it is an integral part of vitamin $B_{12}.$ The human body burden is approximately 1.1 mg, and the daily intake is about 0.3 mg, primarily via food (Hammond and Beliles, 1980). Cobalt is found in urban air (0.5 to 60 ng/m³) (Morgan $\it et al.$, 1970) and has been identified in trace amounts in natural waters; concentrations in excess of 10 $\mu g/L$ are rare (NRC, 1977). Ocean water contains about 0.3 $\mu g/L$ (Hamilton, 1994). Cobalt has been identified in chemical waste dumps (Barrett, 1983).

In the 1960s, several breweries added cobalt sulfate to beer at a level of about 1 ppm to counteract the antifoaming activity of detergent residues left on poorly rinsed glasses (Morin and Daniel, 1967). Soon after this, an epidemic of "beer-drinkers' cardiomyopathy" occurred, and cobalt was identified as the causative agent. The addition of cobalt salts to beer was discontinued, and the epidemic ceased. Doses of cobalt chloride of up to 200 to 300 mg per day were given orally to patients as treatment for various types of anemia in the 1950s (Finch, 1980). This practice

has largely stopped because of associated toxicity (gastrointestinal upset, goiter, cardiomyopathies) and the development of less hazardous therapies.

It has been estimated that over 1 million workers in the United States are exposed to cobalt or cobalt compounds (Jensen and Tüchsen, 1990). Occupational exposure to cobalt occurs principally in refining processes, in the production of alloys, and in the tungsten carbide hard metal industry (Kazantzis, 1981). Exposure under these conditions is primarily dermal or via inhalation of cobalt metal dusts or fumes, often in combination with other elements such as nickel, arsenic, or tungsten; adverse respiratory effects (such as pneumoconiosis) have been reported at cobalt concentrations between 0.1 and 2 mg/m³ (Domingo, 1989). The threshold limit valuetimeweighted average for elemental cobalt is 0.02 mg/m³ (ACGIH, 1996). Airborne levels of cobalt dust from spray painting in a Danish porcelain factory in 1981 were as high as 8.6 mg/m³ (Jensen and Tüschen, 1990).

ABSORPTION, DISTRIBUTION, METABOLISM, AND EXCRETION

The absorption of cobalt salts after oral administration is variable and is influenced by the nature of the salt, the size of the dose, and the presence of food in the gastrointestinal tract (Murdock, 1959; Smith et al., 1972). Clearance of inhaled soluble cobalt salts from the lung has not been studied but is expected to be rapid (Kerfoot et al., 1975). Several processes could contribute to this effect. The water-soluble salts dissolve directly, and certain insoluble salts and cobalt metal powder appear to have an appreciable solubility in protein-containing fluids (Harding, 1950). Clearance by phagocytic alveolar macrophages may also occur (Kerfoot et al., 1975). Cobalt is distributed to all tissues after administration by the oral or inhalation route or by injection (Smith and Carson, 1981). Tissue retention is not marked, but higher concentrations have been noted in the liver, kidney, spleen, and heart than in other organs (Domingo et al., 1984a,b; Llobet et al., 1986).

Experimental Animals

In an unspecified strain of rabbits administered cobalt sulfate at doses of 0.25 mg/kg per day orally or by injection for 2 months, some accumulation of cobalt

occurred in the liver, small intestine, lung, blood, kidney, and stomach (Kichina, 1974). Excretion is primarily via the urine and secondarily via the feces. The cobalt content of bile collected for 2 hours after intravenous administration of [57 Co] cobalt chloride to Sprague-Dawley rats totaled about 2% to 5% of the dose over a thirty-fold dose range (0.03 mg/kg to 1 mg/kg of Co^{2+}) (Gregus and Klaassen, 1986). Several studies have shown that a small portion of cobalt, given in several forms by parenteral or inhalation routes, is retained in tissues with a biological half-time of several years (IARC, 1991). The form of these materials has not been determined, but this could represent uptake into vitamin B_{12} (Edel *et al.*, 1990).

Humans

A recent report has demonstrated significant dermal absorption of cobalt by humans exposed to mixed cobalt-tungsten carbide powders (Scansetti *et al.*, 1994). The concentration of cobalt in the blood and urine of nonoccupationally exposed humans is 0.2 to 2.0 μ g/L (Hamilton, 1994). Cobalt concentrations in the urine of workers in the Italian hard metal industry were between 10 and 100 μ g/L at the beginning of the work shift and increased to between 16 and 210 μ g/L at the end of the work shift (Sabbioni *et al.*, 1994).

TOXICITY

Experimental Animals

Exposure to cobalt results in a wide spectrum of toxicities in mammals. The ionic radius of cobalt is between that of Mg^{2+} and Ca^{2+} , so cobalt can replace or mimic these ions and also may influence reactions normally involving Fe²⁺, Zn²⁺, Cu²⁺, or Mn²⁺ (Jennette, 1981). For example, cobalt can bind to Ca²⁺-binding proteins in or near microtubules (Phillips, 1980) and has been shown to block Ca²⁺ channels in squid axons (Baker et al., 1973). Cobalt promotes aberrant microtubule assembly (Buttlaire et al., 1980) and can alter the activity of metalloenzymes such as carboxypeptidase (Jennette, 1981). Cobalt also inhibits the activity of DNA polymerase I from Micrococcus luteus (Korman et al., 1978). Cobalt binds to sulfhydryl groups, including those of glutathione and cysteine, and through its binding to lipoic acid inhibits pyruvate dehydrogenase and α-ketoglutarate dehydrogenase, effectively stopping oxidative metabolism (Dingle et al., 1962).

A 250 μ mol/kg (approximately 60 mg/kg) dose of cobalt chloride heptahydrate administered by subcutaneous injection to male Sprague-Dawley rats caused a rapid increase in biliary excretion of both reduced and oxidized glutathione, but total hepatic glutathione tended to increase after cobalt exposure (Stelzer and Klaassen, 1985).

A dose of 60 mg cobalt/kg body weight given to an unspecified strain of rats was found to inhibit heme synthesis in the liver (De Matteis and Gibbs, 1977). This apparently results from the formation of cobalt protoporphyrin by ferrochelatase and feedback inhibition of δ -aminolevulinic acid synthetase activity by the abnormal protoporphyrin (Sinclair *et al.*, 1982). Cobalt also induces heme oxygenase (Maines and Kappas, 1976), and the combined effect of these actions is to rapidly decrease the cytochrome $P_{\rm 450}$ concentrations in the liver. Other cytochromes appear to be less affected (Tephly and Hibbeln, 1971).

In contrast to its actions on heme synthesis in the liver, cobalt administration promotes polycythemia. This effect is more pronounced in humans than in rodents (Smith and Carson, 1981) and is the basis for the use of cobalt chloride to treat anemia. The oral administration of 10 mg cobalt/kg body weight given as cobalt chloride to male rats of unspecified strain five times per week for 150 days resulted in an increase in the erythrocyte count, hematocrit value, and hemoglobin concentration of the blood; however, the mean cell volume and hemoglobin concentration per cell were unchanged, indicating a simple polycythemic effect (Murdock, 1959). This response is mediated by an increase in circulating erythropoietin, postulated to be a secondary response to a central nervous system effect of cobalt which results in respiratory alkalosis. Alkalosis increases the affinity of heme for oxygen, which is interpreted by tissue "sensors" as hypoxia (Miller et al., 1974).

A second effect of cobalt administration on the blood is an increase in triglycerides, cholesterol, and free fatty acids (Taylor and Marks, 1978). This may be caused by inhibition of tissue lipoprotein lipase, resulting in failure to clear very low-density lipoprotein (Taylor and Marks, 1978), and perhaps by stimulation of lipoprotein synthesis in the liver (Eaton, 1972).

A single injection of 35 mg/kg cobalt chloride caused degranulation and disintegration of the α cells of the pancreatic islets in rabbits (Telib, 1972). This was followed by degranulation of the β cells.

Although exposure to cobalt affects a wide variety of enzymatic processes, the acute toxicity of cobalt is not as great as might be expected. The oral LD_{50} for anhydrous cobalt sulfate is 420 mg/kg in male and female Wistar rats (Speijers *et al.*, 1982).

Krasovskii and Fridlyand (1971) administered 0.5 or 2.5 mg/kg cobalt chloride by gavage to rats six times per week for 7 months. These investigators found polycythemia and a suppression of leukocyte function. Myocardial histologic changes were seen in 26 of 30 rats given 26 mg/kg cobalt sulfate by gavage once daily for 8 weeks (Grice et al., 1969). This study is representative of a large number of animal studies designed to examine beer-drinkers' cardiomyopathy (cited in Smith and Carson, 1981, and USDHHS, 1992). Overall, these studies indicated that rather large doses of cobalt could mimic the cardiomyopathy caused by cobalt-treated beer, but that cobalt probably acted synergistically in humans with thiamine deficiency and an insufficient intake of sulfur-containing amino acids. Deficits in thyroid function have been shown in l-day-old chicks and guinea pigs but not in young chicks, rats, mice, or rabbits given cobalt (Sederholm et al., 1968).

A variety of cobalt dusts and aerosols have been administered to animals via inhalation. Results of these studies indicate that lung compliance is decreased and that electrical properties of the heart are affected as in beer-drinkers' cardiomyopathy (Kerfoot et al., 1975; Smith, 1980). In general, similar toxicity has been elicited by cobalt whether administered orally or by inhalation. These effects have been seen after exposure of rats to atmospheres containing 0.05 or 0.5 mg/m³ cobalt for 3 months (Popov, 1977). In addition, specific pulmonary effects in male rabbits exposed to 0.5 mg/m³ cobalt (as cobalt chloride) by inhalation for 6 hours per day, 5 days per week, for 4 to 6 weeks included a change in the growth pattern of alveolar type II cells, resulting in clusters of cells projecting into the alveolar lumen, and changes in oxidative metabolism of lung macrophages (Johansson et al., 1984, 1986).

Sixteen-day and 13-week inhalation studies with cobalt sulfate heptahydrate in F344/N rats and B6C3F₁ mice have been reported (Bucher et al., 1990; NTP, 1991). In the 13-week studies, groups of 10 male and 10 female rats and mice were exposed to cobalt sulfate heptahydrate concentrations ranging from 0 to 30 mg/m³, 6 hours per day, 5 days per week. Two male mice exposed to 30 mg/m³ died. All groups at this concentration initially lost weight, but then gained weight at rates similar to controls. At the end of the studies, lung weights were generally increased in rats and mice exposed to 1.0 mg/m³ and higher, and polycythemia was observed in exposed rats but not in mice. Lesions observed in the respiratory tract of rats and mice included degeneration of the olfactory epithelium, squamous metaplasia of the respiratory epithelium, and inflammation in the nose; inflammation, necrosis, squamous metaplasia, ulcers (rats), and inflammatory polyps (rats) of the larynx; squamous metaplasia of the trachea (mice); and histiocytic infiltrates, bronchiolar regeneration, peribronchiolar and septal fibrosis, and epithelial hyperplasia in the alveoli of the lung. A no-observed-adverse-effectlevel (NOAEL) was not reached in these studies as lesions, particularly in the larynx, were observed at the lowest exposure (0.3 mg/m³) used.

In other NTP studies (unpublished, available upon request), cobalt sulfate elicited contact hypersensitivity. Female Hartley guinea pigs received dermal applications of $100~\mu L$ of an aqueous 6% solution once per day for 14 days. A dose-related increase in contact hypersensitivity, as measured by retention of labeled inflammatory cells in the skin, was observed upon challenge application of solutions of 0.3%, 1%, or 3% aqueous cobalt sulfate to a site distant from the induction site 7 days after the last induction dose. Erythema and edema in the ears and paws of rats resulted from the administration of 5 mg cobalt sulfate by injection (Jasmin, 1974).

Humans

Besides myocardial toxicity, as noted above, a second effect of cobalt observed in victims of beer-drinkers' cardiomyopathy was hypothyroidism (Taylor and Marks, 1978). Thyroid function tests, including uptake of [131]iodide, were also depressed in patients receiving 0.17 to 3.9 mg/kg cobalt per day for treatment of anemia (Paley *et al.*, 1958). It has been

proposed that cobalt interferes with binding of inorganic iodide to tyrosine in the thyroid gland.

Hypersensitivity reactions have been observed in patients who received prosthetic implants made of a cobalt alloy and in industrial workers exposed to cobalt dusts (Smith and Carson, 1981). Asthma related to cobalt exposure has also been described (Cirla, 1994).

Most inhalation of cobalt is by workers in the refining and alloy production industries (NIOSH, 1981). The dusts may be in the form of the metal, its alloys, or its salts, but most often the oxide form is present. Consequently, no toxicity studies exist on exposure to pure cobalt metal or to cobalt sulfate. Exposure appears to cause pulmonary fibrosis, splenic enlargement, dermatitis, and losses of appetite and sense of smell (Dorsit et al., 1970). Cobalt is used in the cemented tungsten carbide industry and is thought to be primarily responsible for pulmonary "hard metal disease," consisting of upper respiratory tract irritation. pneumonitis, and pulmonary fibrosis (NIOSH, 1981). However, the actual role of inhaled cobalt versus an interaction of cobalt and other inhaled particles remains a subject of debate (Swennen et al., 1993).

REPRODUCTIVE

AND DEVELOPMENTAL EFFECTS

Experimental Animals

Sprague-Dawley rats maintained on diets containing 265 ppm cobalt for 98 days showed degenerative changes in the testis; these changes were considered secondary to hypoxia (Mollenhaur *et al.*, 1985). Decreases in sperm motility and/or increased abnormal sperm were noted in mice, but not in rats, exposed to 3 mg/m³ or higher in 13-week inhalation studies with cobalt sulfate (NTP, 1991). Following 13 weeks of chronic exposure to 100 to 400 ppm cobalt chloride in drinking water, male CD-1 mice showed marked doserelated decreases in fertility, testicular weight, and sperm concentration and motility, and increases in circulating levels of testosterone (Pedigo *et al.*, 1988).

Cobalt has been shown to cross the placenta; cobalt chloride and nitrite salt solutions induced fetal cleft

palates when injected alone into mouse dams, but inhibited cleft formation caused by cortisone or phenytoin (Kasirsky et al., 1969; Mitala et al., 1978). Oral exposure of rats to cobalt chloride at daily doses of 5.4 or 21.8 mg cobalt/kg body weight from gestation day 14 through lactation day 21 resulted in stunted growth and/or decreased pup survival, although adverse effects were also evident in the dams at both doses (Domingo et al., 1985). In contrast, Paternain et al. (1988) reported that doses of up to 100 mg/kg cobalt chloride administered by gavage to pregnant Sprague-Dawley rats once per day on days 6 to 15 of gestation did not result in significant fetotoxicity or teratogenicity. Similarly, Seidenberg et al. (1986) reported no effect on mouse fetal growth or mortality in dams given daily doses of 81.7 mg cobalt/kg on days 8 to 12 of pregnancy.

Humans

Cobalt has not been shown to cause significant teratogenic or reproductive effects in humans (Smith and Carson, 1981). No clinical effects were noted in the babies of women who had taken cobalt chloride to counter anemia while pregnant (Jacobziner and Raybin, 1961).

CARCINOGENICITY

Experimental Animals

There have been no reports of adequate chronic inhalation toxicity or carcinogenicity studies with soluble or insoluble cobalt salts or metal powders (IARC, 1991). Wehner et al. (1977) found no increase in tumors in Syrian golden hamsters exposed to 10 mg/m³ cobalt oxide dust for 7 hours per day, 5 days per week, for life; however, the study was faulted for poor survival (IARC, 1991). Cobalt oxide has been studied by intratracheal administration to groups of 50 male and 50 female Sprague-Dawley rats (Steinhoff and Mohr, 1991). Doses of 2 or 10 mg/kg were given in 19 treatments at 2-week intervals and in 10 treatments at 4-week intervals over 2 years. Two groups of 50 male and 50 female controls received saline or no treatment. Approximately 80% of the material was within the particle size range of 5 to At the end of the study an unspecified 40 µm. bronchioalveolar proliferation was noted in 51 of 100 low-dose rats (male and females combined), in 70 of 100 high-dose rats, and in no controls. One male and one female from the low-dose groups developed a

benign lung tumor, and one high-dose female had a bronchioalveolar carcinoma. Three adenocarcinomas and two bronchioalveolar adenomas were observed in high-dose males. No lung tumors occurred in the controls. In a similar but smaller study by the same group, cobalt oxide was found to enhance the lung tumor yield of benzo[a]pyrene treatment (Steinhoff and Mohr, 1991).

Sarcomas in rats have been observed at the site of injection of cobalt salts or cobalt metal powder (IARC, 1991). Heath (1956, 1960) gave an unspecified strain of rats a single injection of 0.28 mg cobalt metal powder in fowl serum into the thigh muscle. Within 2 weeks, atypical myoblasts were observed (Heath, 1960), and between 5 and 12 months, malignant neoplasms developed at the injection site in 17 of 30 rats; 11 were rhabdomyosarcomas (Heath, 1956). Gilman (1962) reported a similar neoplastic response to injections of cobalt sulfide and cobalt oxide in an unspecified strain of rats but saw no neoplasms in an unspecified strain of mice. These materials are relatively insoluble, and Abbracchio et al. (1982) suggested that intracellular solubilization of relatively insoluble cobalt salts would favor cellular transformation. Heath and Webb (1967) determined that cobalt is bound intracellularly in primary rhabdomyosarcomas induced by intramuscular injection of metallic cobalt, with 70% to 90% of the bound cobalt found in the nucleus. Further fractionation studies demonstrated that 50% of the nuclear cobalt is bound in the nucleolus (Webb et al., 1972). Similar injection studies have given little evidence of cobalt-induced cancer in mice, hamsters, or guinea pigs (Christensen and Poulsen, 1994).

There is only one report of the formation of neoplasms after injection of a soluble cobalt salt. Shabaan *et al.* (1977) observed fibrosarcomas in 14 of 40 male Wistar rats 8 months to 1 year after administration of 40 mg/kg cobalt chloride by subcutaneous injection once per day for 10 days. Four of these neoplasms were not at the site of injection.

Humans

Cobalt has been used in hundreds of patients as part of an alloy with chromium and molybdenum in prosthetic implants. During the first 14 years of its use for this purpose, no fibrosarcomas were identified in the recipients (McKee, 1971); however, a number of cases of malignant neoplasia have been reported

since that time at the sites of metal-containing fracture plates or joint prostheses, some of which contained cobalt (IARC, 1991).

The IARC (1991) considered the available data inadequate to establish an association between cancer and cobalt exposure to humans. At that time there were two epidemiological studies that were considered adequate for evaluation (Mur et al., 1987; Hogstedt and Alexandersson, 1990). The Mur et al. (1987) cohort study was composed of 1,143 workers who were employed for at least a year between 1950 and 1980 in a French electrochemical plant producing cobalt and sodium. For workers employed only in cobalt production, the standard mortality ratio for lung cancer was 466 (95% confidence interval from 146 to 1,064) based on four cases. Hogstedt and Alexandersson (1990) studied a cohort of 3,163 male Swedish workers with at least 1 year of exposure to cobalt-containing, hard-metal dust ore between 1940 and 1982. There were 17 cases of lung cancer versus 12.7 expected (SMR, 134; 95% CI 77 to 213). Interpretation of both studies was made difficult by concurrent exposures to other substances including arsenic and nickel in the French plant and tungsten carbide in the Swedish facility.

Since the IARC evaluation, a follow-up study of the French electrochemical plant workers was completed which extended the period of observation from 1981 to 1988. No additional lung cancers were observed. Based on this and other factors, the authors concluded that the data no longer supported an association of cobalt exposure with lung cancer (Moulin et al., 1993). In contrast, Lasfargues et al. (1994) reported on a cohort mortality study carried out on workers at a French hard-metal plant. The study specifically addressed lung cancer risks in relation to cobalt exposure and included 709 male workers who had at least 1 year of employment at the plant and who died between the years 1956 and 1989. While overall mortality was not increased, death due to lung cancer was significantly elevated (SMR=213), with 10 cases observed. This excess was associated with high cobalt exposure, but no effect of employment duration was noted. Smoking did not account for the observed incidence of lung cancer.

GENETIC TOXICITY

Genetic toxicity data for cobalt sulfate heptahydrate are limited to a single publication. Zeiger *et al.* (1992) reported the results of a mutagenicity study with cobalt sulfate heptahydrate which showed a weakly positive response in *Salmonella typhimurium* strain TA100 in the absence of exogenous metabolic activation as well as with hamster or rat liver S9; the authors reported no induction of mutations in strain TA98 or TA1535, with or without S9.

Few studies with other cobalt compounds have been reported. The literature on genetic and related effects of cobalt compounds was reviewed by Beyersmann and Hartwig (1992). Most of the bacterial mutagenicity test results included in this review were However, some positive results were negative. reported for mammalian cell DNA damage studies, including the observation of DNA strand breaks in human cells (McLean et al., 1982; Hamilton-Koch et al., 1986; Hartwig et al., 1990) and sister chromatid exchange induction in human (Anderson, 1983) and hamster cells (Hartwig et al., 1991) treated in vitro with cobalt chloride in the absence of exogenous metabolic systems. The authors discussed the possible role of hydroxyl and superoxide radical formation in the generation of DNA breaks (Beyersmann and Hartwig, 1992). Morita et al. (1991) reported a weak response in an in vitro test designed to detect increased frequencies of 6-thioguanine-resistant mutant FM3A cell colonies. At a concentration of 2×10^{-4} M cobalt chloride (which induced a 50% decrease in cell survival), an increased number of mutant colonies (approximately four to five times the control number) was observed. At concentrations higher and lower than 2×10^{-4} M, the mutagenic response was weaker. The authors suggested, based upon results from the testing of other known mutagens in this assay, that metal ions such as cobalt require relatively high concentrations and long exposure periods to induce an effect and that the induced mutagenic response obtained is weak and seen over a narrow dose range. In the Drosophila wing spot test, cobalt chloride was demonstrated to induce a significant, dose-dependent increase in somatic recombination in third instar larvae exposed to cobalt chloride concentrations of 2 to 10 mM during development to the adult stage (Ogawa et al., 1994).

STUDY RATIONALE

Cobalt sulfate was nominated by the National Cancer Institute for study based on a lack of information on the toxicity of soluble cobalt salts. The more common cobalt(II) form and the inhalation route were selected for study to mimic worker exposure. Prechronic studies were previously reported (Bucher *et al.*, 1990;

NTP, 1991) with a spectrum of lesions noted in the respiratory tract of rats and mice. Polycythemia was also observed in rats. A NOAEL was not reached in these studies using doses as low as $0.3~\text{mg/m}^3$. This report documents the findings of 2-year inhalation exposure studies with cobalt sulfate heptahydrate in F344/N rats and B6C3F₁ mice.

MATERIALS AND METHODS

PROCUREMENT AND CHARACTERIZATION OF COBALT SULFATE HEPTAHYDRATE

Cobalt sulfate heptahydrate was obtained from Curtin Matheson Scientific (Kansas City, MO) in one lot (412092). Identity and purity analyses were conducted by the analytical chemistry laboratory, Midwest Research Institute (Kansas City, MO) (Appendix F). Reports on analyses performed in support of the cobalt sulfate heptahydrate studies are on file at the National Institute of Environmental Health Sciences.

The chemical, a red, crystalline solid, was identified as cobalt sulfate heptahydrate by infrared, ultraviolet, and/or visible spectroscopy. The purity of lot 412092 was determined by elemental analysis, Karl Fischer water analysis, and spark source mass spectroscopy. Elemental analyses for sulfur and hydrogen were in agreement with the theoretical values for cobalt sulfate heptahydrate, but results for cobalt were slightly low. Karl Fischer water analysis indicated 44.6% \pm 0.5% water. Spark source mass spectroscopy indicated 140 ppm nickel present as an impurity; all other impurities had a combined total of less than 175 ppm. The overall purity was determined to be approximately 99%.

Literature references indicate that cobalt sulfate heptahydrate is stable as a bulk chemical when stored protected from light at normal temperatures. The heptahydrate dehydrates to the hexahydrate at 41.5° C and to the monohydrate when heated to 71° C, with no further changes expected below the decomposition temperature (708° C). Therefore, an accelerated stability study was not conducted. To ensure stability, the bulk chemical was stored in its original shipping containers, metal cans, at room temperature. Stability was monitored during the studies using elemental analysis by inductively coupled plasma/atomic emission spectroscopy (ICP/AES) normalized against a cobalt standard (National Institute of Standards and

Technology, Gaithersburg, MD); no degradation of the bulk chemical was detected.

AEROSOL GENERATION AND EXPOSURE SYSTEM

Cobalt sulfate heptahydrate was generated and delivered from an aqueous solution by a system composed of three main components: a compressed-air-driven nebulizer (Model PN7002; RETEC Development Laboratory, Portland, OR), an aerosol charge neutralizer, and an aerosol distribution system. Cobalt sulfate heptahydrate in deionized water was siphoned from the bulk reservoir to the nebulizer reservoir and then aspirated into the nebulizer chamber and expelled as a stream. Shear forces broke the stream into droplets that were evaporated to leave dry particles of cobalt sulfate heptahydrate. The aerosol generation and delivery system included primary and secondary compressed-air-driven nebulizers. The aerosol generated by the compressed-air-driven nebulizer was passed through the aerosol charge neutralizer to remove static charge that formed on the aerosol particles during generation. Detailed descriptions of the inhalation chambers and the vapor generation system are provided in Appendix F.

A distribution line carried aerosol to the Hazleton 2000 inhalation exposure chambers (Harford Systems Division of Lab Products, Inc., Aberdeen, MD) on both sides of the exposure room. At each chamber, aerosol moving through the chamber inlet was further diluted with HEPA-filtered air to the appropriate concentration for the chamber.

AEROSOL CONCENTRATION MONITORING

The chamber concentrations of cobalt sulfate heptahydrate were monitored by computer-controlled real-time aerosol monitors (Model RAM-1; MIE, Inc.,

Bedford, MA). Chamber aerosol concentrations were sampled at least once per hour during each exposure day. Throughout the studies, the background concentrations of total suspended particles in the control chambers were less than the limit of detection. The RAM-1 voltage output was calibrated against cobalt sulfate heptahydrate concentrations of chamber filter samples. Solutions of filter samples in 2% nitric acid were analyzed quantitatively for cobalt sulfate heptahydrate by ICP/AES. The ICP/AES was calibrated with a solution of standard cobalt diluted with nitric acid. Stability studies performed with X-ray diffraction analyses of samples from the 0.3 and 3.0 mg/m³ chambers indicated that cobalt sulfate hexahydrate was the primary species delivered to the chambers. Chamber concentration uniformity was maintained throughout the 2-year studies. A summary of chamber concentrations is presented in Table F1.

CHAMBER ATMOSPHERE CHARACTERIZATION

The time required for the chamber concentration to reach 90% of the target value following the beginning of exposure (T_{90}) and the time required for the chamber concentration to reach 10% of the target value following termination of the exposure (T_{10}) were determined for each exposure chamber. Without animals present, T_{90} values ranged from 9 to 11 minutes for rats and from 7 to 12 minutes for mice; T_{10} ranged from 8 to 9 minutes for rats and mice. With animals present, T_{90} values ranged from 11 to 16 minutes for rats and from 8 to 12 minutes for mice; T_{10} ranged from 12 to 13 minutes for rats and from 11 to 12 minutes for mice. A T_{90} of 12 minutes was selected for the 2-year studies.

Aerosol size distribution was determined monthly for each exposure chamber with a Mercer-style seven-stage impactor (In-Tox Products, Albuquerque, NM). Samples were analyzed for cobalt sulfate heptahydrate with ICP/AES. The relative mass on each impactor stage was analyzed by probit analysis; the mass median aerodynamic diameter for the aerosol was within the specified range of 1 to 3 μ m (Tables F2 and F3).

Studies of cobalt sulfate heptahydrate degradation and monitoring for impurities were conducted throughout the 2-year studies with ICP/AES. No degradation of cobalt sulfate heptahydrate was observed during the studies. Cageboards were used after the first 8 weeks of the studies to control ammonia in the exposure chambers.

2-YEAR STUDIES

Study Design

Groups of 50 male and 50 female rats and mice were exposed to aqueous aerosols containing 0, 0.3, 1.0, or 3.0 mg/m^3 cobalt sulfate heptahydrate for 6 hours plus T_{90} (12 minutes) per day, 5 days per week, for 105 weeks.

The exposure concentrations for the 2-year cobalt sulfate heptahydrate studies were based on the findings of 16-day and 13-week studies reported previously (NTP, 1991). The most sensitive tissue was the larynx, with squamous metaplasia observed in rats and mice at the lowest exposure concentration of 0.3 mg/m³. A NOAEL was not reached for this tissue. Inflammatory polyps, some nearly obstructing the esophagus, were observed at 10 and 30 mg/m³ in rats, while these lesions at the 0.3 and 1.0 mg/m³ exposure concentrations were composed of mild or minimal squamous metaplasia and/or chronic inflammation in both rats and mice. The severity of the laryngeal changes and other lesions in the respiratory tract at 3.0 mg/m³ was not considered life threatening, and, therefore, exposure concentrations of 0.3, 1.0, and 3.0 mg/m³ were chosen for the 2-year study with rats and mice.

Source and Specification of Animals

Male and female F344/N rats and B6C3F₁ mice were obtained from Simonsen Laboratories (Gilroy, CA) for use in the 2-year studies. Rats and mice were quarantined for 14 days before the beginning of the studies. Five male and five female rats and mice were selected for parasite evaluation and gross observation of disease. Serology samples were collected for viral screening. Rats and mice were approximately 6 weeks old at the beginning of the studies. The health of the animals was monitored during the studies according to the protocols of the NTP Sentinel Animal Program (Appendix H).

Animal Maintenance

Rats and mice were housed individually. Feed was available *ad libitum* except during exposure periods, and water was available *ad libitum*. Cages and racks

were rotated weekly. Further details of animal maintenance are given in Table 1. Information on feed composition and contaminants is provided in Appendix G.

Clinical Examinations and Pathology

All animals were observed twice daily. Clinical findings and body weights were recorded initially, at weeks 5, 9, and 13 (clinical findings) or weekly for 13 weeks (body weights), monthly through week 92, every 2 weeks thereafter, and at the end of the studies.

A complete necropsy and microscopic examination were performed on all rats and mice. At necropsy, all organs and tissues were examined for grossly visible lesions, and all major tissues were fixed and preserved in 10% neutral buffered formalin, processed and trimmed, embedded in paraffin, sectioned to a thickness of 5 to 6 μm , and stained with hematoxylin and eosin for microscopic examination. For all paired organs (i.e., adrenal gland, kidney, ovary), samples from each organ were examined. Tissues examined microscopically are listed in Table 1.

Microscopic evaluations were completed by the study laboratory pathologist, and the pathology data were entered into the Toxicology Data Management System. The slides, paraffin blocks, and residual wet tissues were sent to the NTP Archives for inventory, slide/block match, and wet tissue audit. The slides, individual animal data records, and pathology tables were evaluated by an independent quality assessment laboratory. The individual animal records and tables were compared for accuracy, the slide and tissue counts were verified, and the histotechnique was evaluated. For the 2-year studies, a quality assessment pathologist evaluated slides from all tumors and all potential target organs which included the adrenal medulla, lung, larynx, nose, and all neoplasms in all

groups except testicular neoplasms for male and female rats. For male and female mice, the quality assessment pathologist evaluated slides from all tumors and all potential target organs which included the larynx, liver, lung, nose, and trachea, and all neoplasms in all organs. Additionally, all thyroid glands were reviewed for incidences of proliferative lesions of the follicular cells. Renal and iliac lymph nodes of male mice were reviewed when the diagnosis of lymphoid hyperplasia occurred. Ovaries of female mice were reviewed when the diagnoses of cyst, bilateral cyst, or corpus luteum cyst occurred.

The quality assessment report and the reviewed slides were submitted to the NTP Pathology Working Group (PWG) chairperson, who reviewed the selected tissues and addressed any inconsistencies in the diagnoses made by the laboratory and quality assessment pathol-Representative histopathology slides containing examples of lesions related to chemical administration, examples of disagreements in diagnoses between the laboratory and quality assessment pathologist, or lesions of general interest were presented by the chairperson to the PWG for review. The PWG consisted of the quality assessment pathologist and other pathologists experienced in rodent toxicologic pathology. This group examined the tissues usually without any knowledge of dose groups or previously When the PWG consensus rendered diagnoses. differed from the opinion of the laboratory pathologist, the diagnosis was changed. Final diagnoses for reviewed lesions represent a consensus between the laboratory pathologist, reviewing pathologist(s), and the PWG. Details of these review procedures have been described, in part, by Maronpot and Boorman (1982) and Boorman et al. (1985). For subsequent analyses of the pathology data, the decision of whether to evaluate the diagnosed lesions for each tissue type separately or combined was generally based on the guidelines of McConnell et al. (1986).

TABLE 1

Experimental Design and Materials and Methods in the 2-Year Inhalation Studies of Cobalt Sulfate Heptahydrate

Study Laboratory

Battelle Pacific Northwest Laboratories (Richland, WA)

Strain and Species

Rats: F344/NMice: $B6C3F_1$

Animal Source

Simonsen Laboratories (Gilroy, CA)

Time Held Before Studies

14 days

Average Age When Studies Began

6 weeks

Date of First Exposure

Rats: 30 August 1990 Mice: 23 August 1990

Duration of Exposure

6 hours plus T_{90} (12 minutes) per day, 5 days per week, for 105 weeks

Date of Last Exposure

Rats: 28 August 1992 Mice: 21 August 1992

Necropsy Dates

Rats: 1-4 September 1992 Mice: 24-27 August 1992

Average Age at Necropsy

111 weeks

Size of Study Groups

50 males and 50 females

Method of Distribution

Animals were distributed randomly into groups of approximately equal initial mean body weights; cages were distributed randomly into groups from another computer-generated list of random numbers.

Animals per Cage

1

TABLE 1

Experimental Design and Materials and Methods in the 2-Year Inhalation Studies of Cobalt Sulfate Heptahydrate

Method of Animal Identification

Tail tattoo

Diet

NIH-07 open formula pellet diet (Zeigler Brothers, Inc., Gardners, PA), available ad libitum except during exposure periods, changed weekly

Water Distribution

Tap water (Richland municipal supply) via automatic watering system (Edstrom Industries, Waterford, WI), available ad libitum

Cages

Stainless-steel wire-bottom (Hazleton System, Inc., Aberdeen, MD), changed weekly

Bedding

Cageboard (Bunzl Cincinnati Paper Co., Cincinnati, OH), changed daily (15 October 1990 to study termination)

Chamber Air Supply Filters

Single HEPA (Flanders Filters, Inc., San Rafael, CA)

Chambers

Stainless-steel with excreta pan suspended below each cage unit (Harford System Division of Lab Products, Inc., Aberdeen, MD), changed weekly

Chamber Environment

Temperature: $21.3^{\circ}-26.6^{\circ}$ C (rats); $19.5^{\circ}-27.1^{\circ}$ C (mice) Relative humidity: 31%-89% (rats); 28%-93% (mice)

Room fluorescent light: 12 hours/day Chamber air changes: 9-23/hour

Exposure Concentrations

0, 0.3, 1.0, or 3.0 mg/m³

Type and Frequency of Observation

Observed twice daily; animals were weighed and clinical findings were recorded initially, at weeks 5, 9, and 13 (clinical findings) or weekly for 13 weeks (body weights), monthly through week 92, every 2 weeks thereafter, and at the end of the studies.

Method of Sacrifice

CO₂ anesthetization

Necropsy

Necropsy performed on all animals

Histopathology

Complete histopathology was performed on all rats and mice. In addition to gross lesions and tissue masses, the tissues examined included: adrenal gland, bone with marrow, brain, clitoral gland, esophagus, gallbladder (mice), harderian gland (rats), heart, large intestine (cecum, colon, rectum), small intestine (duodenum, jejunum, ileum), kidney, larynx, liver, lungs/bronchi, lymph nodes (mandibular, mesenteric, bronchial, mediastinal), mammary gland (except male mice), nose, oral cavity (rats), ovary, pancreas, pancreatic islets, parathyroid gland, pituitary gland, preputial gland, prostate gland, salivary gland, sciatic nerve, seminal vesicle, skin, spinal cord, spleen, stomach (forestomach and glandular), testes/epididymides, thymus, thyroid gland, trachea, urinary bladder, and uterus.

STATISTICAL METHODS

Survival Analyses

The probability of survival was estimated by the product-limit procedure of Kaplan and Meier (1958) and is presented in the form of graphs. Animals found dead of other than natural causes or pregnant were censored from the survival analyses; animals dying from natural causes were not censored. Statistical analyses for possible dose-related effects on survival used Cox's (1972) method for testing two groups for equality and Tarone's (1975) life table test to identify dose-related trends. All reported P values for the survival analyses are two sided.

Calculation of Incidence

The incidences of neoplasms or nonneoplastic lesions as presented in Tables A1, A5, B1, B5, C1, C5, D1, and D5 are given as the number of animals bearing such lesions at a specific anatomic site and the number of animals with that site examined microscopically. For calculation of statistical significance, the incidences of most neoplasms (Tables A3, B3, C3, and D3) and all nonneoplastic lesions are given as the numbers of animals affected at each site examined microscopically. However, when macroscopic examination was required to detect neoplasms in certain tissues (e.g., harderian gland, intestine, mammary gland, and skin) before microscopic evaluation, or when neoplasms had multiple potential sites of occurrence (e.g., leukemia or lymphoma), the denominators consist of the number of animals on which a necropsy was performed. Tables A3, B3, C3, and D3 also give the survival-adjusted neoplasm rate for each group and each site-specific neoplasm, i.e., the Kaplan-Meier estimate of the neoplasm incidence that would have been observed at the end of the study in the absence of mortality from all other competing risks (Kaplan and Meier, 1958).

Analysis of Neoplasm Incidences

The majority of neoplasms in these studies were considered to be incidental to the cause of death or not rapidly lethal. Thus, the primary statistical method used was logistic regression analysis, which assumed that the diagnosed neoplasms were discovered as the result of death from an unrelated cause and thus did not affect the risk of death. In this approach, neoplasm prevalence was modeled as a logistic function

of chemical exposure and time. Both linear and quadratic terms in time were incorporated initially, and the quadratic term was eliminated if the fit of the model was not significantly enhanced. The neoplasm incidences of exposed and control groups were compared on the basis of the likelihood score test for the regression coefficient of dose. This method of adjusting for intercurrent mortality is the prevalence analysis of Dinse and Lagakos (1983), further described and illustrated by Dinse and Haseman (1986). When neoplasms are incidental, this comparison of the time-specific neoplasm prevalences also provides a comparison of the time-specific neoplasm incidences (McKnight and Crowley, 1984).

In addition to logistic regression, other methods of statistical analysis were used, and the results of these tests are summarized in the appendixes. These methods include the life table test (Cox, 1972; Tarone, 1975), appropriate for rapidly lethal neoplasms, and the Fisher exact test and the Cochran-Armitage trend test (Armitage, 1971; Gart *et al.*, 1979), procedures based on the overall proportion of neoplasm-bearing animals.

Tests of significance included pairwise comparisons of each exposed group with controls and a test for an overall dose-related trend. Continuity-corrected tests were used in the analysis of neoplasm incidence, and reported P values are one sided. The procedures described in the preceding paragraphs were also used to evaluate selected nonneoplastic lesions. For further discussion of these statistical methods, refer to Haseman (1984).

Analysis of Nonneoplastic Lesion Incidences

Because all nonneoplastic lesions in this study were considered to be incidental to the cause of death or not rapidly lethal, the primary statistical analysis used was a logistic regression analysis in which nonneoplastic lesion prevalence was modeled as a logistic function of chemical exposure and time.

Analysis of Continuous Variables

Average severity values were analyzed for significance using the Mann-Whitney U test (Hollander and Wolfe, 1973).

Historical Control Data

Although the concurrent control group is always the first and most appropriate control group used for evaluation, historical control data can be helpful in the overall assessment of neoplasm incidence in certain instances. Consequently, neoplasm incidences from the NTP historical control database, which is updated yearly, are included in the NTP reports for neoplasms appearing to show compound-related effects.

QUALITY ASSURANCE METHODS

The studies were conducted in compliance with Food and Drug Administration Good Laboratory Practice Regulations (21 CFR, Part 58). In addition, as records from the studies were submitted to the NTP Archives, these studies were audited retrospectively by an independent quality assurance contractor. Separate audits covering completeness and accuracy of the pathology data, pathology specimens, final pathology tables, and a draft of this NTP Technical Report were conducted. Audit procedures and findings are presented in the reports and are on file at NIEHS. The audit findings were reviewed and assessed by NTP staff, so all comments had been resolved or were otherwise addressed during the preparation of this Technical Report.

GENETIC TOXICOLOGY

The genetic toxicity of cobalt sulfate heptahydrate was assessed by testing the ability of the chemical to induce mutations in various strains of *Salmonella typhimurium*. The protocols for these studies and the results are given in Appendix E.

The genetic toxicity studies of cobalt sulfate heptahydrate are part of a larger effort by the NTP to develop a database that would permit the evaluation of carcinogenicity in experimental animals from the molecular structure and the effects of the chemical in short-term *in vitro* and *in vivo* genetic toxicity tests. These genetic toxicity tests were originally developed to study mechanisms of chemical-induced DNA damage and to predict carcinogenicity in animals, based on the electrophilicity theory of chemical mutagenesis and the somatic mutation theory of cancer (Miller and Miller, 1977; Straus, 1981; Crawford, 1985).

There is a strong correlation between a chemical's potential electrophilicity (structural alert to DNA reactivity), mutagenicity in Salmonella, and carcinogenicity in rodents. The combination of electrophilicity and Salmonella mutagenicity is highly correlated with the induction of carcinogenicity in rats and mice and/or at multiple tissue sites (Ashby and Tennant, 1991). Other in vitro genetic toxicity tests correlate less well with rodent carcinogenicity (Tennant et al., 1987; Zeiger et al., 1990), although these other tests can provide information on the types of DNA and chromosome effects that can be induced by the chemical being investigated. Data from NTP studies show that a positive response in Salmonella is the most predictive in vitro test for rodent carcinogenicity (89% of the Salmonella mutagens are rodent carcinogens), and that there is no complementarity among the in vitro genetic toxicity tests. That is, no battery of tests that included the Salmonella test improved the predictivity of the Salmonella test alone.

RESULTS

RATS Survival

Estimates of 2-year survival probabilities for male and female rats are shown in Table 2 and in the Kaplan-Meier survival curves (Figure 1). Survival of exposed males and females was similar to that of the chamber controls.

Body Weights and Clinical Findings

Mean body weights of exposed male and female rats were similar to those of the chamber controls throughout the study (Figure 2 and Tables 3 and 4). Irregular breathing was observed more frequently in female rats exposed to 3.0 mg/m³ than in the chamber controls or other exposed groups.

TABLE 2
Survival of Rats in the 2-Year Inhalation Study of Cobalt Sulfate Heptahydrate

| Cha | nmber Control | 0.3 mg/m ³ | 1.0 mg/m ³ | 3.0 mg/m ³ |
|---|-----------------|-----------------------|-----------------------|-----------------------|
| Male | | | | |
| Animals initially in study | 50 | 50 | 50 | 50 |
| Moribund | 30 | 34 | 26 | 34 |
| Natural deaths | 3 | 1 | 3 | 1 |
| Animals surviving to study termination | 17 | 15 | 21 | 15 |
| Percent probability of survival at end of study | ^a 34 | 30 | 42 | 30 |
| Mean survival (days) ^b | 648 | 655 | 663 | 643 |
| Survival analysis ^c | P=0.723 | P=1.000N | P=0.292N | P=0.876 |
| Female | | | | |
| Animals initially in study | 50 | 50 | 50 | 50 |
| Moribund | 19 | 20 | 20 | 17 |
| Natural deaths | 3 | 4 | 4 | 3 |
| Pregnant ^d | 0 | 1 | 0 | 0 |
| Animals surviving to study termination | 28 | 25 | 26 | 30 |
| Percent probability of survival at end of study | 56 | 51 | 52 | 60 |
| Mean survival (days) | 699 | 677 | 691 | 684 |
| Survival analysis | P=0.642N | P=0.583 | P=0.756 | P=0.959N |

a Kaplan-Meier determinations

b Mean of all deaths (uncensored, censored, and terminal sacrifice)

The result of the life table trend test (Tarone, 1975) is in the chamber control column, and the results of the life table pairwise comparisons (Cox, 1972) with the chamber controls are in the exposed group columns. A negative trend or lower mortality in an exposure group is indicated by **N**.

d Censored from survival analyses



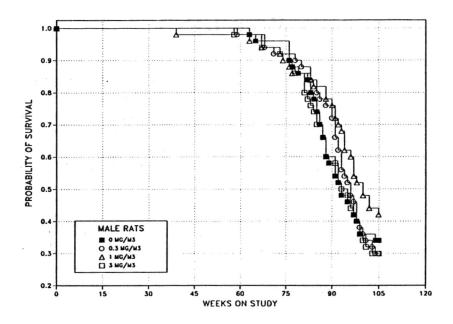

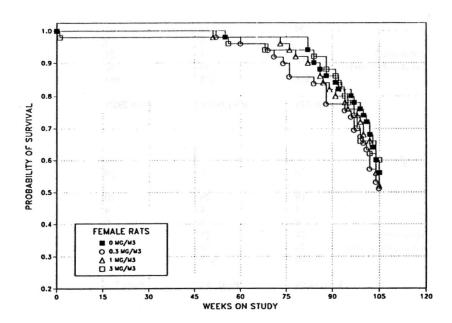

FIGURE 1
Kaplan-Meier Survival Curves for Male and Female Rats
Exposed to Cobalt Sulfate Heptahydrate by Inhalation for 2 Years



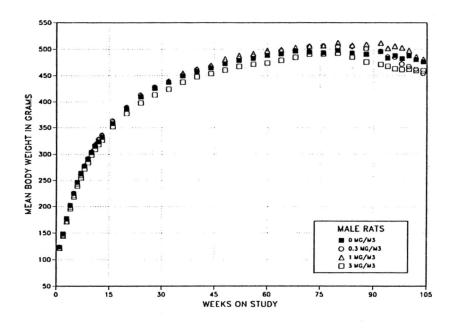

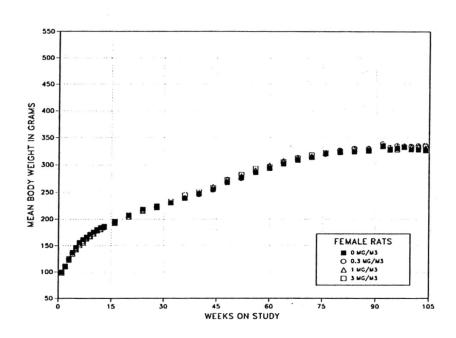

FIGURE 2 Growth Curves for Male and Female Rats Exposed to Cobalt Sulfate Heptahydrate by Inhalation for 2 Years

TABLE 3
Mean Body Weights and Survival of Male Rats in the 2-Year Inhalation Study of Cobalt Sulfate Heptahydrate

| Weeks | eeks Chamber Control | | 0.3 mg/m ³ | | | 1.0 mg/m ³ Av. Wt. Wt. (% of No. of | | | 3.0 mg/m ³ Av. Wt. Wt. (% of No. of | | |
|-------------|----------------------|---------------------|-----------------------|------------|-----------------------|--|------------|---------------------|--|---------------------|---------------------|
| on Study | Av. Wt. (g) | No. of Survivors | Av. Wt (g) | . Wt. (% o | f No. of Survivors | Av. Wt. | | No. of Survivors | Av. Wt. | Wt. (% of controls) | No. of Survivors |
| 1 | 124 | 50 | 124 | 100 | 50 | 122 | 99 | 50 | 122 | 99 | 50 |
| 2 | 149 | 50 | 148 | 100 | 50 | 145 | 97 | 50 | 146 | 98 | 50 |
| 3 | 177 | 50 | 177 | 100 | 50 | 172 | 97 | 50 | 172 | 97 | 50 |
| 4 | 202 | 50 | 202 | 100 | 50 | 200 | 99 | 50 | 196 | 97 | 50 |
| 5 | 225 | 50 | 226 | 101 | 50 | 221 | 99 | 50 | 219 | 97 | 50 |
| 6 | 247 | 50 | 247 | 100 | 50 | 244 | 99 | 50 | 240 | 97 | 50 |
| 7 | 264 | 50 | 263 | 99 | 50 | 260 | 98 | 50 | 255 | 97 | 50 |
| 8 | 277 | 50 | 278 | 100 | 50 | 279 | 101 | 50 | 273 | 98 | 50 |
| 9 | 291 | 50 | 292 | 100 | 50 | 291 | 100 | 50 | 284 | 98 | 50 |
| 10 | 303 | 50 | 304 | 100 | 50 | 306 | 101 | 50 | 299 | 98 | 50 |
| 11 | 315 | 50 | 317 | 101 | 50 | 320 | 102 | 50 | 310 | 98 | 50 |
| 12 | 324 | 50 | 328 | 101 | 50 | 329 | 102 | 50 | 319 | 99 | 50 |
| 13 | 332 | 50 | 336 | 101 | 50 | 336 | 101 | 50 | 327 | 98 | 50 |
| 16 | 358 | 50 | 364 | 102 | 50 | 363 | 101 | 50 | 352 | 98 | 50 |
| 20 | 387 | 50 | 390 | 101 | 50 | 390 | 101 | 50 | 377 | 98 | 50 |
| 24 | 409 | 50 | 413 | 101 | 50 | 412 | 101 | 50 | 398 | 97 | 50 |
| 28 32 | 425 | 50 | 428 | 101 | 50 | 429 | 101 | 50 | 413 | 97 | 50 |
| 32 36 | 437 450 | 50 50 | 439 452 | 100 101 | 50 50 | 440 455 | 101 101 | 50 50 | 424 438 | 97 97 | 50 50 |
| 40 | 450 | 50 50 | 452 | 101 | 50 50 | 463 | 101 | 49 | 438 | 98 | 50 50 |
| 44 | 464 | 50 | 468 | 101 | 50 50 | 470 | 101 | 49 | 454 | 98 | 50 50 |
| 48 | 473 | 50 50 | 476 | 101 | 50 | 482 | 101 | 49 | 461 | 98 | 50 |
| 52 | 479 | 50 | 483 | 101 | 50 | 488 | 102 | 49 | 468 | 98 | 50 |
| 56 | 483 | 50 | 487 | 101 | 50 | 492 | 102 | 49 | 472 | 98 | 50 |
| 60 | 489 | 50 | 493 | 101 | 49 | 498 | 102 | 49 | 474 | 97 | 49 |
| 64 | 491 | 49 | 497 | 101 | 49 | 499 | 102 | 48 | 479 | 98 | 49 |
| 68 | 497 | 48 | 498 | 100 | 49 | 503 | 101 | 47 | 485 | 98 | 47 |
| 72 | 495 | 48 | 505 | 102 | 46 | 506 | 102 | 47 | 491 | 99 | 47 |
| 76 | 493 | 48 | 506 | 103 | 46 | 506 | 103 | 45 | 491 | 100 | 46 |
| 80 | 498 | 43 | 505 | 102 | 45 | 512 | 103 | 43 | 493 | 99 | 43 |
| 84 | 493 | 40 | 505 | 103 | 42 | 507 | 103 | 42 | 485 | 98 | 38 |
| 88 | 490 | 32 | 501 | 102 | 39 | 509 | 104 | 41 | 476 | 97 | 33 |
| 92 | 495 | 27 | 497 | 100 | 33 | 512 | 103 | 36 | 471 | 95 | 29 |
| 94 | 483 | 24 | 486 | 101 | 28 | 502 | 104 | 34 | 468 | 97 | 25 |
| 96 | 488 | 23 | 485 | 99 | 26 | 506 | 104 | 31 | 463 | 95 | 24 |
| 98 | 482 | 21 | 472 | 98 | 23 | 503 | 104 | 27 | 462 | 96 | 21 |
| 100 | 487 | 18 | 467 | 96 | 19 | 498 | 102 | 26 | 462 | 95 | 18 |
| 102 | 481 | 18 | 462 | 96 | 17 | 486 | 101 | 24 | 460 | 96 | 16 |
| 104 | 476 | 18 | 454 | 95 | 16 | 481 | 101 | 22 | 459 | 96 | 15 |
| Mean for | weeks | | | | | | | | | | |
| 1-13 | 248 | | 249 | 100 | | 248 | 100 | | 243 | 98 | |
| 14-52 | 434 | | 438 | 101 | | 439 | 101 | | 423 | 97 | |
| 53-104 | 489 | | 489 | 100 | | 501 | 102 | | 474 | 97 | |

TABLE 4
Mean Body Weights and Survival of Female Rats in the 2-Year Inhalation Study of Cobalt Sulfate Heptahydrate

| Weeks | | | | | | 1.0 mg/m ³ | | | $3.0~\mathrm{mg/m}^3$ | | |
|-------------|------------|---------------------|------------|------------|-----------------------|-----------------------|-------------|---------------------|-----------------------|------------|---------------------|
| on Stude | Av. Wt. | No. of Survivors | | . Wt. (% o | f No. of Survivors | | . Wt. (% of | No. of Survivors | | Wt. (% of | No. of Survivors |
| Study | (g) | Survivors | (g) | controls | Survivors | (g) | controis) | Survivors | (g) | controls) | Survivors |
| 1 | 100 | 50 | 100 | 100 | 50 | 99 | 98 | 50 | 99 | 98 | 50 |
| 2 | 112 | 50 | 112 | 100 | 50 | 110 | 99 | 50 | 111 | 99 | 49 |
| 3 | 126 | 50 | 125 | 99 | 50 | 123 | 98 | 50 | 123 | 98 | 49 |
| 4 | 138 | 50 | 136 | 99 | 50 | 134 | 98 | 50 | 134 | 98 | 49 |
| 5 | 147 | 50 | 145 | 99 | 50 | 143 | 97 | 50 | 144 | 98 | 49 |
| 6 | 156 | 50 | 154 | 99 | 50 | 151 | 97 | 50 | 154 | 99 | 49 |
| 7 | 162 | 50 | 158 | 98 | 50 | 156 | 97 | 50 | 158 | 98 | 49 |
| 8 | 166 | 50 | 164 | 99 | 50 | 163 | 98 | 50 | 166 | 100 | 49 |
| 9 | 171 | 50 | 168 | 98 | 50 | 168 | 98 | 50 | 170 | 99 | 49 |
| 10 | 176 | 50 | 173 | 98 | 50 | 173 | 98 | 50 | 176 | 100 | 49 |
| 11 | 179 | 50 | 178 | 99 | 50 | 179 | 100 | 50 | 181 | 101 | 49 |
| 12 | 184 | 50 | 181 | 99 | 49 | 181 | 99 | 50 | 184 | 100 | 49 |
| 13 | 186 | 50 | 184 | 99 | 49 | 186 | 100 | 50 | 187 | 100 | 49 |
| 16 | 195 | 50 | 193 | 99 99 | 49 | 193 | 99 | 50 | 196 | 101 | 49 |
| 20 | 207 219 | 50 50 | 204 216 | 99 99 | 49 49 | 205 215 | 99 99 | 50 50 | 208 219 | 101 100 | 49 49 |
| 24 28 | 219 | 50 50 | 223 | 99 | 49 49 | 222 | 99 | 50 50 | 219 | 100 | 49 |
| 32 | 230 | 50 50 | 230 | 100 | 49 49 | 231 | 100 | 50 50 | 233 | 100 | 49 |
| 36 | 238 | 50 50 | 240 | 100 | 49 | 241 | 100 | 50 | 233 244 | 101 | 49 |
| 40 | 247 | 50 | 246 | 100 | 49 | 249 | 101 | 50 | 251 | 103 | 49 |
| 44 | 255 | 50 | 254 | 100 | 49 | 260 | 102 | 50 | 259 | 101 | 49 |
| 48 | 267 | 50 | 269 | 101 | 49 | 273 | 102 | 50 | 273 | 102 | 49 |
| 52 | 276 | 50 | 275 | 100 | 49 | 279 | 101 | 49 | 282 | 102 | 49 |
| 56 | 286 | 49 | 288 | 101 | 48 | 290 | 102 | 49 | 293 | 103 | 49 |
| 60 | 293 | 49 | 294 | 100 | 48 | 299 | 102 | 49 | 297 | 101 | 48 |
| 64 | 302 | 49 | 304 | 101 | 47 | 307 | 102 | 49 | 306 | 101 | 48 |
| 68 | 308 | 49 | 310 | 100 | 47 | 313 | 102 | 49 | 312 | 101 | 48 |
| 72 | 314 | 49 | 314 | 100 | 45 | 316 | 101 | 49 | 318 | 102 | 47 |
| 76 | 321 | 49 | 320 | 100 | 44 | 322 | 100 | 48 | 323 | 101 | 47 |
| 80 | 323 | 49 | 328 | 102 | 42 | 326 | 101 | 46 | 325 | 101 | 47 |
| 84 | 324 | 47 | 331 | 102 | 42 | 329 | 101 | 45 | 329 | 102 | 47 |
| 88 | 326 | 44 | 331 | 102 | 41 | 331 | 102 | 42 | 327 | 101 | 46 |
| 92 | 334 | 42 | 339 | 102 | 38 | 337 | 101 | 40 | 335 | 100 | 43 |
| 94 | 327 | 41 | 333 | 102 | 38 | 331 | 101 | 40 | 328 | 100 | 41 |
| 96 | 330 | 41 | 336 | 102 | 37 | 334 | 101 | 38 | 328 | 99 | 39 |
| 98 | 333 | 39 | 336 | 101 | 34 | 334 | 100 | 38 | 333 | 100 | 37 |
| 100 | 328 | 38 | 335 | 102 | 33 | 333 | 102 | 36 | 333 | 102 | 33 |
| 102 | 328 | 36 | 336 | 103 | 31 | 334 | 102 | 34 | 333 | 102 | 33 |
| 104 | 326 | 32 | 337 | 103 | 27 | 331 | 102 | 32 | 334 | 102 | 31 |
| Mean for | weeks | | | | | | | | | | |
| 1-13 | 154 | | 152 | 99 | | 151 | 98 | | 153 | 99 | |
| 14-52 | 236 | | 235 | 100 | | 237 | 100 | | 239 | 101 | |
| 53-104 | 319 | | 323 | 101 | | 323 | 101 | | 322 | 101 | |
| | | | | | | | | | | | |

Pathology and Statistical Analyses

This section describes the statistically significant or biologically noteworthy changes in the incidences of neoplasms and/or nonneoplastic lesions of the lung, adrenal medulla, nose, and larynx. Summaries of the incidences of neoplasms and nonneoplastic lesions, individual animal tumor diagnoses, statistical analyses of primary neoplasms that occurred with an incidence of at least 5% in at least one animal group, and historical incidences for the neoplasms mentioned in this section are presented in Appendix A for male rats and Appendix B for female rats.

Lung: In all exposed groups of male and female rats, the incidences of proteinosis, alveolar epithelial metaplasia, granulomatous alveolar inflammation, and interstitial fibrosis were significantly greater than those in the chamber controls (Tables 5, A5, and B5). In general, these lung lesions increased in incidence and severity with increased exposure to cobalt sulfate heptahydrate. The incidence of squamous metaplasia in 1.0 mg/m³ females was significantly greater than in the chamber control group. Multifocally, throughout the lungs, pulmonary architecture was distorted by a combination of inflammatory cells, fibrosis, and epithelial metaplasia. Lesions tended to be subpleural, peripheral, and/or along larger blood vessels and Granulomatous inflammation was characterized by accumulations of alveolar macrophages with foamy cytoplasm, occasional multinucleated giant cells and cholesterol clefts, cell debris and few neutrophils. In these areas, the alveolar interstitium and occasionally the overlying pleura were variably thickened by dense fibrous connective tissue which often effaced alveoli (Plates 1 and 2). Although a diffuse change, aggregates of homogeneous to granular eosinophilic material within alveolar lumens (alveolar proteinosis) were often pronounced within the areas of chronic inflammation. Metaplasia of the alveolar epithelium in alveoli within and at the periphery of foci of inflammation was characterized by replacement of normal Type I epithelial cells with plump cuboidal or ciliated columnar epithelial cells. The incidences of alveolar epithelial hyperplasia in all groups of exposed males and in females exposed to 3.0 mg/m³ and atypical alveolar epithelial hyperplasia in 3.0 mg/m³ females were significantly greater than those in the chamber control groups.

The combined incidence of alveolar/bronchiolar neoplasms (adenoma and/or carcinoma) was significantly greater in 3.0 mg/m³ males than that in the chamber controls and exceeded the historical control range (Tables 5 and A3). In females exposed to 1.0 or 3.0 mg/m³, the incidences of alveolar/bronchiolar neoplasms were significantly greater than those in the chamber control group and exceeded the historical control ranges (Tables 5, B3, and B4a). Although the incidences of alveolar/bronchiolar adenoma in 3.0 mg/m³ males and alveolar/bronchiolar carcinoma in 1.0 mg/m³ males were not significantly increased, they exceeded the historical control ranges for inhalation studies (Tables 5, A3, and A4a).

The spectrum of alveolar/bronchiolar neoplasms and nonneoplastic proliferative lesions observed within the lungs of exposed rats was broad. While many of these lesions were highly cellular and morphologically similar to those observed spontaneously, others were predominantly fibrotic, squamous, or mixtures of alveolar/bronchiolar epithelium and squamous or fibrous components. Hyperplasia generally represented an increase in numbers of epithelial cells along alveolar walls with maintenance of normal alveolar architecture (Plates 3 and 4). Multiple hyperplastic lesions were often observed in animals receiving higher concentrations of cobalt sulfate heptahydrate. The benign neoplasms typical of those observed spontaneously were generally distinct masses that often compressed surrounding tissue (Plates 5 and 6). Component epithelial cells were often arranged in acinar and/or irregular papillary structures and occasionally in a solid cellular pattern. These epithelial cells were typically uniform and similar to hyperplastic counterparts. Malignant alveolar/bronchiolar neoplasms had similar cellular patterns but were generally larger and had one or more of the following histologic heterogeneous growth pattern, cellular pleomorphism and/or atypia, and local invasion or metastasis (Plate 7).

In addition to these more typical proliferative lesions, there were "fibroproliferative" lesions ranging from less than 1 mm to greater than 1 cm in diameter. Generally, these lesions had a rounded outline and a central fibrous core containing dispersed glandular (alveolar) structures lined by uniformly cuboidal epithelial cells. Aggregates of mostly necrotic

TABLE 5 Incidences of Neoplasms and Nonneoplastic Lesions of the Lung in Rats in the 2-Year Inhalation Study of Cobalt Sulfate Heptahydrate

| | Chamber Control | 0.3 mg/m ³ | 1.0 mg/m ³ | 3.0 mg/m ³ |
|---|----------------------|-----------------------|-----------------------|-----------------------|
| Male | | | | |
| Number Examined Microscopically | 50 , | 50 | 48 | 50 |
| Alveolar Epithelium, Hyperplasia ^a Alveolar Epithelium, Hyperplasia, Atypical | 9 (1.8) ^b | 20* (2.0) 1 (2.0) | 20* (2.1) 2 (3.0) | 23**(2.0) 2 (4.0) |
| Metaplasia, Squamous | 0 | 1 (1.0) | 4 (2.0) | 2 (3.0) |
| Alveolar Epithelium, Metaplasia | 0 | 50**(1.9) | 48**(3.1) | 49**(3.7) |
| Inflammation, Granulomatous | 2 (1.0) | 50**(1.9) | 48**(3.1) | 50**(3.7) |
| Interstitium, Fibrosis | 1 (1.0) | 50**(1.9) | 48**(3.1) | 49**(3.7) |
| Proteinosis | 0 | 16**(1.4) | 40**(2.3) | 47**(3.4) |
| Cyst | 0 | 0 | 0 | 1 (4.0) |
| Alveolar/broncḥiolar Adenoma ^c | | | | |
| Overall rate ^d | 1/50 (2%) | 4/50 (8%) | 1/48 (2%) | 6/50 (12%) |
| Adjusted rate ^e | 2.3% | 17.7% | 2.4% | 28.4% |
| Terminal rate ¹ | 0/17 (0%) | 2/15 (13%) | 0/21 (0%) | 2/15 (13%) |
| First incidence (days) | 568 | 589 | 611 | 638 |
| Logistic regression test ^g | P=0.051 | P=0.179 | P=0.753 | P=0.055 |
| Alveolar/bronchiolar Carcinoma ^h | | | | |
| Overall rate | 0/50 (0%) | 0/50 (0%) | 3/48 (6%) | 1/50 (2%) |
| Adjusted rate | 0.0% | 0.0% | 11.3% | 6.7% |
| Terminal rate | 0/17 (0%) | 0/15 (0%) | 1/21 (5%) | 1/15 (7%) |
| First incidence (days) | _i | _ | 652 | 734 (T) |
| Logistic regression test | P=0.360 | _ | P=0.136 | P=0.475 |
| Alveolar/bronchiolar Adenoma or Carcinom | _{la} j | | | |
| Overall rate | 1/50 (2%) | 4/50 (8%) | 4/48 (8%) | 7/50 (14%) |
| Adjusted rate | 2.3% | 17.7% | 13.4% | 33.9% |
| Terminal rate | 0/17 (0%) | 2/15 (13%) | 1/21 (5%) | 3/15 (20%) |
| First incidence (days) | 568 | 589 | 611 | 638 |
| Logistic regression test | P=0.032 | P=0.179 | P=0.163 | P=0.029 |
| Female | | | | |
| Number Examined Microscopically | 50 | 49 | 50 | 50 |
| Alveolar Epithelium, Hyperplasia | 15 (1.4) | 7 (1.6) | 20 (1.8) | 33**(2.0) |
| Alveolar Epithelium, Hyperplasia, Atypical | 0 | 0 | 3 (3.7) | 5* (3.2) |
| Metaplasia, Squamous | 0 | 1 (2.0) | 8**(2.3) | 3 (1.7) |
| Alveolar Epithelium, Metaplasia | 2 (1.0) | 47**(2.0) | 50**(3.6) | 49**(3.9) |
| Inflammation, Granulomatous | 9 (1.0) | 47**(2.0) | 50**(3.6) | 49**(3.9) |
| Interstitium. Fibrosis | 7 (1.0) | 47**(2.0) | 50**(3.6) | 49**(3.9) |
| Proteinosis | 0 | 36**(1.2) | 49**(2.8) | 49**(3.9) |
| Cyst | 0 | 0 | 1 (4.0) | 0 |
| Alveolar/bronchiolar Adenoma ^k | | | | |
| Overall rate | 0/50 (0%) | 1/49 (2%) | 10/50 (20%) | 9/50 (18%) |
| Adjusted rate | 0.0% | 3.4% | 36.4% | 30.0% |
| Terminal rate | 0/28 (0%) | 0/25 (0%) | 9/26 (35%) | 9/30 (30%) |
| First incidence (days) | _ | 714 | 692 | 735 (T) |
| Logistic regression test | P=0.001 | P=0.480 | P< 0.001 | P=0.003 |

TABLE 5 Incidences of Neoplasms and Nonneoplastic Lesions of the Lung in Rats in the 2-Year Inhalation Study of Cobalt Sulfate Heptahydrate

| | Chamber Control | 0.3 mg/m^3 | 1.0 mg/m ³ | 3.0 mg/m ³ |
|---|--------------------------------|----------------------|-----------------------|-----------------------|
| emale (continued) | | | | |
| Alveolar/bronchiolar Carcinoma ^l | | | | |
| Overall rate | 0/50 (0%) | 2/49 (4%) | 6/50 (12%) | 6/50 (12%) |
| Adjusted rate | 0.0% | 8.0% | 20.2% | 17.5% |
| Terminal rate | 0/28 (0%) | 2/25 (8%) | 4/26 (15%) | 4/30 (13%) |
| First incidence (days) | _ ` ' | 735 (T) | 694 | 610 |
| Logistic regression test | P=0.023 | P=0.213 | P=0.015 | P=0.017 |
| Alveolar/bronchiolar Adenoma or C | arcinoma ^m | | | |
| Overall rate | 0/50 (0%) | 3/49 (6%) | 15/50 (30%) | 15/50 (30%) |
| Adjusted rate | 0.0% | 11.2% | 50.6% | 46.1% |
| Terminal rate | 0/28 (0%) | 2/25 (8%) | 12/26 (46%) | 13/30 (43%) |
| First incidence (days) | _ | 714 | 692 | 610 |
| Logistic regression test | P< 0.001 | P=0.096 | P< 0.001 | P< 0.001 |
| Squamous Cell Carcinoma | | | | |
| Overall rate | 0/50 (0%) | 0/49 (0%) | 1/50 (2%) | 1/50 (2%) |
| Alveolar/bronchiolar Adenoma, Alv | eolar/bronchiolar Carcinoma, o | r Squamous Cell Ca | rcinoma | |
| Overall rate | 0/50 (0%) | 3/49 (6%) | 16/50 (32%) | 16/50 (32%) |
| Adjusted rate | 0.0% | 11.2% | 54.1% | 49.2% |
| Terminal rate | 0/28 (0%) | 2/25 (8%) | 13/26 (50%) | 14/30 (47%) |
| First incidence (days) | | 714 | 692 | 610 |
| Logistic regression test | P< 0.001 | P=0.096 | P< 0.001 | P< 0.001 |

Significantly different ($P \le 0.05$) from the chamber control by the logistic regression test

(T)Terminal sacrifice

Number of animals with lesion

^{**} $P \leq 0.01$

Average severity grade of lesions in affected animals: 1 = minimal, 2 = mild, 3 = moderate, 4 = marked

Historical incidence for 2-year inhalation studies with chamber controls (mean ± standard deviation): 17/654 (2.6% ± 3.6%); range

Number of animals with neoplasm per number of animals with lung examined microscopically

Kaplan-Meier estimated neoplasm incidence at the end of the study after adjustment for intercurrent mortality

Observed incidence in animals surviving until the end of the study

In the chamber control column are the P values associated with the trend test. In the exposed group columns are the P values corresponding to the pairwise comparisons between the chamber controls and that exposed group. The logistic regression test regards lesions in animals dying prior to terminal kill as nonfatal.

Historical incidence: $6/654 (0.9\% \pm 1.0\%)$; range 0%-2%

Not applicable; no neoplasms in animal group

Historical incidence: $23/654~(3.5\% \pm 3.7\%)$; range 0%-10% Historical incidence: $7/650~(1.1\% \pm 1.6\%)$; range 0%-4%

Historical incidence: 0/650

Historical incidence: 7/650 (1.1% \pm 1.6%); range 0%-4%

inflammatory cells were also present in adjacent alveoli and often within the glandular structures. Peripherally, the fibroproliferative lesions had one to several layers of epithelium which coursed along and often extended into adjacent alveoli, frequently forming papillary projections (Plates 8, 9, and 10). These epithelial cells were often slightly pleomorphic with occasional mitotic figures. The smallest of these lesions were usually observed adjacent to areas of chronic inflammation. Small lesions with modest amounts of peripheral epithelial proliferation were diagnosed as atypical hyperplasia, while larger lesions with florid epithelial proliferation, marked cellular pleomorphism, and/or local invasion were diagnosed as alveolar/bronchiolar carcinomas (Plate 11).

While squamous epithelium is not normally observed within the lung, squamous metaplasia of alveolar/ bronchiolar epithelium is a relatively common response to pulmonary injury and occurred in a number of rats in this study (Table 5). Squamous metaplasia was a minor change consisting of a small cluster of alveoli in which the normal epithelium was replaced by multiple layers of flattened squamous epithelial cells (Plate 12) that occasionally formed keratin. One 3.0 mg/m³ male and one 1.0 mg/m³ female had a large cystic squamous lesion rimmed by a variably thick (a few to many cell layers) band of viable squamous epithelium with a large central core of keratin (Plate 13). These were diagnosed as cysts. In one 1.0 mg/m³ and one 3.0 mg/m³ female, proliferative squamous lesions had cystic areas but also more solid areas of pleomorphic cells and invasion into the adjacent lung; these lesions were considered to be squamous cell carcinomas (Plate 14). In general, diagnoses of squamous lesions were made only when the lesion composition was almost entirely squamous epithelium. However, squamous metaplasia/ differentiation was a variable component of other alveolar/bronchiolar proliferative lesions (Plate 15). including the fibroproliferative lesions, and was clearly a part of the spectrum of lesions resulting from exposure to cobalt sulfate heptahydrate.

Adrenal Medulla: The incidence of benign pheochromocytoma in 3.0 mg/m³ females was significantly greater than that in the chamber controls and exceeded the historical range for inhalation studies (Tables 6, B3, and B4b). The incidences of benign, complex, or malignant pheochromocytoma (combined) in 1.0 mg/m³ males and in 3.0 mg/m³ females were significantly greater than those in the chamber controls and exceeded the historical control ranges (Tables 6, A3, A4b, B3, and B4b).

The incidences of bilateral pheochromocytoma in exposed males slightly exceeded that in the chamber control group. The incidence of hyperplasia was not significantly increased in exposed males or females. Focal hyperplasia and pheochromocytoma are considered to constitute a morphological continuum in the Focal hyperplasia consisted of adrenal medulla. irregular, small foci of small- to normal-sized medullary cells arranged in packets or solid clusters slightly larger than normal; compression of surrounding parenchyma was minimal or absent. Benign pheochromocytomas were well-delineated masses often with altered architecture and variable compression of surrounding parenchyma. Neoplastic cells were arranged in variably sized aggregates, clusters, and/or variably thick trabecular cords. Larger neoplasms usually exhibited greater cellular pleomorphism and atypia than smaller neoplasms. Malignant pheochromocytomas were identified when there was invasion of or beyond the adrenal capsule or when distant metastases were observed. Although a very common spontaneous neoplasm in male F344/N rats, pheochromocytomas have a lower spontaneous occurrence in females. In this study, the incidence of pheochromocytoma in 3.0 mg/m³ females was considered related to the administration of cobalt sulfate heptahydrate. The marginally increased incidence of pheochromocytoma in males was considered an uncertain finding because it occurred only in the 1.0 mg/m³ group and was not supported by increased incidence or severity of hyperplasia.

TABLE 6 Incidences of Neoplasms and Nonneoplastic Lesions of the Adrenal Medulla in Rats in the 2-Year Inhalation Study of Cobalt Sulfate Heptahydrate

| | Chamber Control | 0.3 mg/m ³ | 1.0 mg/m ³ | 3.0 mg/m ³ |
|---------------------------------------|------------------------------|-----------------------|-----------------------|-----------------------|
| Male | | | | |
| Number Examined Microscopically | 50 | 50 | 49 | 50 |
| Hyperplasia ^a | 34 (2.0) ^b | 23* (2.5) | 29 (2.1) | 30 (2.1) |
| Benign Bilateral Pheochromocytoma | | | | |
| Overall rate | 1/50 (2%) | 4/50 (8%) | 6/49 (12%) | 5/50 (10%) |
| Benign Pheochromocytoma (includes l | benign bilateral pheochromoc | vtoma) ^c | | |
| Overall rate ^d | 14/50 (28%) | 19/50 (38%) | 23/49 (47%) | 20/50 (40%) |
| Adjusted rate ^e | 51.0% | 70.0% | 71.9% | 71.4% |
| Terminal rate ^f | 6/17 (35%) | 8/15 (53%) | 13/21 (62%) | 8/15 (53%) |
| First incidence (days) | 534 | 541 | 526 | 526 |
| Logistic regression test ^g | P=0.172 | P=0.226 | P=0.069 | P=0.126 |
| Benign, Complex, or Malignant Pheod | phromocytoma (includes bonic | en bilataral nhaochr | omocytoma)h | |
| Overall rate | 15/50 (30%) | 19/50 (38%) | 25/49 (51%) | 20/50 (400/) |
| | | 70.0% | ` , | 20/50 (40%) |
| Adjusted rate Terminal rate | 52.1% | | 74.1% | 71.4% |
| | 6/17 (35%) | 8/15 (53%) | 13/21 (62%) | 8/15 (53%) |
| First incidence (days) | 534 | 541 | 526 | 526 D. 0.100 |
| Logistic regression test | P=0.218 | P=0.295 | P=0.045 | P=0.180 |
| Female | | | | |
| Number Examined Microscopically | 48 | 49 | 50 | 48 |
| Hyperplasia | 8 (1.6) | 7 (2.3) | 11 (2.1) | 13 (2.0) |
| Benign Pheochromocytoma ⁱ | | | | |
| Overall rate | 2/48 (4%) | 1/49 (2%) | 3/50 (6%) | 8/48 (17%) |
| Adjusted rate | 5.1% | 3.1% | 9.3% | 26.4% |
| Terminal rate | 0/27 (0%) | 0/25 (0%) | 1/26 (4%) | 7/29 (24%) |
| First incidence (days) | 666 | 702 | 694 | 709 |
| Logistic regression test | P=0.004 | P=0.498N | P=0.512 | P=0.043 |
| Logistic regression test | r —0.004 | 1 —0.4301N | r —0.312 | 1 -0.043 |
| Benign, Complex, or Malignant Pheod | | | | |
| Overall rate | 2/48 (4%) | 1/49 (2%) | 4/50 (8%) | 10/48 (21%) |
| Adjusted rate | 5.1% | 3.1% | 11.7% | 31.5% |
| Terminal rate | 0/27 (0%) | 0/25 (0%) | 1/26 (4%) | 8/29 (28%) |
| First incidence (days) | 666 | 702 | 685 | 663 |
| Logistic regression test | P< 0.001 | P=0.498N | P=0.323 | P=0.014 |

Significantly different ($P \le 0.05$) from the chamber control by the logistic regression test

Number of animals with lesion

Average severity grade of lesions in affected animals: 1 = minimal, 2 = mild, 3 = moderate, 4 = marked

Historical incidence for 2-year inhalation studies with chamber controls (mean ± standard deviation): 163/623 (26.2% ± 13.2%); range

Number of animals with neoplasm per number of animals with adrenal medulla examined microscopically

Kaplan-Meier estimated neoplasm incidence at the end of the study after adjustment for intercurrent mortality

Observed incidence in animals surviving until the end of the study

In the chamber control column are the P values associated with the trend test. In the exposed group columns are the P values corresponding to the pairwise comparisons between the chamber controls and that exposed group. The logistic regression test regards lesions in animals dying prior to terminal kill as nonfatal. A lower incidence in an exposure group is indicated by N.

Historical incidence: 176/623 (28.3% ± 12.0%); range 8%-50%

Historical incidence: 35/608 (5.8% \pm 4.9%); range 0%-14% Historical incidence: 39/608 (6.4% \pm 4.4%); range 2%-14%

Nose: The incidences of hyperplasia of the lateral wall of the nose and atrophy of the olfactory epithelium in all exposed groups of males and females were significantly greater than those in the chamber controls, and the severities of these lesions increased with increasing exposure concentration (Tables 7, A5, and B5). The incidences of squamous metaplasia of the lateral wall of the nose and metaplasia of the olfactory epithelium in 3.0 mg/m³ males and females were significantly greater than those in the chamber controls.

Although the incidence and severity of nasal lesions increased with increased exposure to cobalt sulfate heptahydrate, they involved limited portions of nasal epithelium and none were severe. Hyperplasia and

squamous metaplasia were minimal to mild, unilateral or bilateral, and involved the transitional epithelium along the walls and turbinates of the anterior nasal passage. Hyperplasia was characterized by an increase in thickness of the epithelium from the normal one to two layers to two or more layers, while squamous metaplasia represented areas where the normal transitional epithelium was replaced by multiple layers of flattened epithelial cells. More posterior in the nose, along the dorsal meatus, atrophy of the olfactory epithelium was characterized by loss of cell layers and disorganization of remaining epithelium, and in some instances, increased prominence of sensory cell nuclei. Metaplasia was characterized by replacement of olfactory epithelium with respiratory-type ciliated columnar epithelium.

TABLE 7
Incidences of Nonneoplastic Lesions of the Nose and Larynx in Rats in the 2-Year Inhalation Study of Cobalt Sulfate Heptahydrate

| | Chamber Control | 0.3 mg/m ³ | 1.0 mg/m ³ | 3.0 mg/m ³ |
|---|------------------------|-----------------------|-----------------------|-----------------------|
| Male | | | | |
| Nose ^a | 50 | 50 | 49 | 50 |
| Lateral Wall, Hyperplasia ^b | $(1.5)^{c}$ | 14**(1.4) | 21**(1.5) | 20**(1.6) |
| Lateral Wall, Metaplasia, Squamous | 1 (1.0) 8 (1.1) | 3 (1.3) 24**(1.4) | 5 (1.4) 42**(1.5) | 8* (2.0) 48**(2.5) |
| Olfactory Epithelium, Atrophy Olfactory Epithelium, Metaplasia | 5 (1.1) 5 (1.2) | 1 (3.0) | 5 (1.8) | 30**(1.9) |
| Offactory Epithenum, Metaplasia | σ (1. <i>ω</i>) | 1 (0.0) | 0 (1.0) | 30 (1.5) |
| Larynx | 50 | 49 | 48 | 50 |
| Epiglottis, Metaplasia, Squamous | 0 | 10**(1.3) | 37**(1.8) | 50**(2.8) |
| Female | | | | |
| Nose | 50 | 49 | 50 | 50 |
| Lateral Wall, Hyperplasia | 1 (1.0) | 8* (1.3) | 26**(1.4) | 38**(1.7) |
| Lateral Wall, Metaplasia, Squamous | 1 (1.0) | 1 (3.0) | 4 (1.3) | 10**(1.4) |
| Olfactory Epithelium, Atrophy | 5 (1.4) | 29**(1.2) | 46**(1.6) | 47**(2.9) |
| Olfactory Epithelium, Metaplasia | 2 (2.0) | 2 (1.5) | 3 (1.7) | 40**(2.3) |
| Larynx | 50 | 49 | 50 | 50 |
| Epiglottis, Metaplasia, Squamous | 1 (1.0) | 22**(1.1) | 39**(1.4) | 48**(2.6) |

^{*} Significantly different (P≤0.05) from the chamber control by the logistic regression test

^{**} P≤0.01

^a Number of animals with tissue examined microscopically

b Number of animals with lesion

^c Average severity grade of lesions in affected animals: 1 = minimal, 2 = mild, 3 = moderate, 4 = marked

Larynx: The incidences of squamous metaplasia of the epiglottis in all exposed groups of males and females were significantly greater than those in the chamber controls, and the severity of this lesion increased with increasing exposure concentration (Tables 7, A5, and B5). Squamous metaplasia was limited to the base

of the epiglottis and was not a severe lesion in exposed rats. It was characterized by replacement of the ciliated respiratory epithelium by one or more layers of flattened epithelial cells overlying a basal layer of cuboidal cells. Keratinization was sometimes observed.

MICE

Survival

Estimates of 2-year survival probabilities for male and female mice are shown in Table 8 and in the Kaplan-Meier survival curves (Figure 3). Survival of exposed males and females was similar to that of the chamber controls.

Body Weights and Clinical Findings

Mean body weights are given in Figure 4 and Tables 9 and 10. Mean body weights of 3.0 mg/m³ male mice

were less than those of the chamber controls from week 96 until the end of the study. The mean body weights of all exposed female mice were generally greater than those of the chamber controls from week 20 until the end of the study. Irregular breathing was observed slightly more frequently in female mice exposed to $1.0~\text{mg/m}^3$ than in the chamber controls or other exposed groups.

TABLE 8
Survival of Mice in the 2-Year Inhalation Study of Cobalt Sulfate Heptahydrate

| C | hamber Control | 0.3 mg/m ³ | 1.0 mg/m ³ | 3.0 mg/m ³ | |
|--|----------------|-----------------------|-----------------------|-----------------------|--|
| Male | | | | | |
| Animals initially in study | 50 | 50 | 50 | 50 | |
| Accidental deaths ^a | 1 | 0 | 0 | 1 | |
| Moribund | 19 | 16 | 17 | 23 | |
| Natural deaths | 8 | 3 | 9 | 6 | |
| Animals surviving to study termination | 22 | 31 | 24 | 20 | |
| Percent probability of survival at end of stud | | 62 | 48 | 42 | |
| Mean survival (days) ^c | 662 | 695 | 670 | 643 | |
| Survival analysis ^d | P=0.104 | P=0.088N | P=0.861N | P=0.577 | |
| Female | | | | | |
| Animals initially in study | 50 | 50 | 50 | 50 | |
| Moribund | 11 | 10 | 13 | 16 | |
| Natural deaths | 5 | 3 | 5 | 6 | |
| Animals surviving to study termination | 34 | 37 | 32 | 28 | |
| Percent probability of survival at end of stud | ly 68 | 74 | 64 | 56 | |
| Mean survival (days) | 694 | 713 | 685 | 680 | |
| Survival analysis | P=0.102 | P=0.529N | P=0.855 | P=0.327 | |

a Censored from survival analyses

b Kaplan-Meier determinations

Mean of all deaths (uncensored, censored, and terminal sacrifice)

The result of the life table trend test (Tarone, 1975) is in the chamber control column, and the results of the life table pairwise comparisons (Cox, 1972) with the chamber controls are in the exposed group columns. A lower mortality in an exposure group is indicated by **N**.



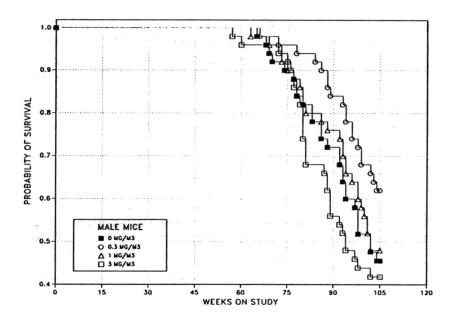

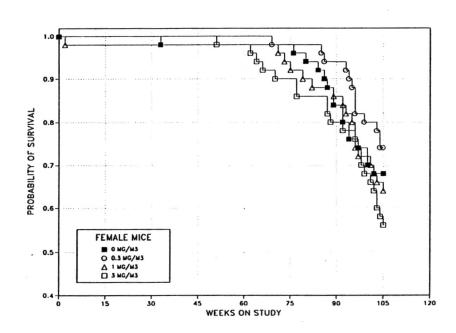

FIGURE 3
Kaplan-Meier Survival Curves for Male and Female Mice
Exposed to Cobalt Sulfate Heptahydrate by Inhalation for 2 Years



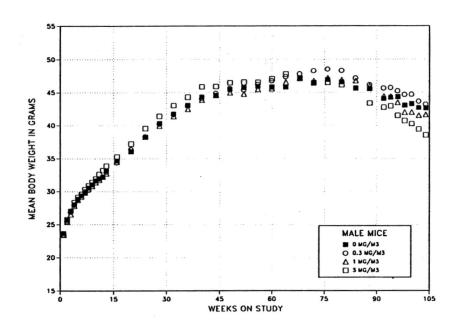

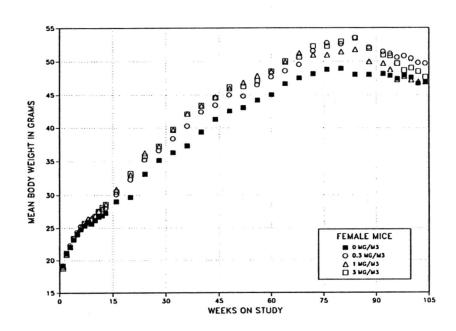

FIGURE 4
Growth Curves for Male and Female Mice Exposed
to Cobalt Sulfate Heptahydrate by Inhalation for 2 Years

TABLE 9
Mean Body Weights and Survival of Male Mice in the 2-Year Inhalation Study of Cobalt Sulfate Heptahydrate

| Weeks | Chambe | er Control | | 0.3 mg/n | 1 ³ | | 1.0 mg/r | _n 3 | | 3.0 mg/1 | m ³ |
|-------------|----------------|---------------------|----------------|------------|------------------------|----------------|------------|-----------------------|----------------|------------|---------------------|
| on Study | Av. Wt. (g) | No. of Survivors | Av. Wt. (g) | Wt. (% c | of No. of Survivors | Av. Wt. (g) | Wt. (% o | f No. of Survivors | Av. Wt. | Wt. (% of | No. of Survivors |
| 1 | 23.7 | 50 | 23.5 | 99 | 50 | 23.4 | 99 | 50 | 23.4 | 99 | 50 |
| 2 | 25.8 | 50 50 | 25.5 | 99 | 50 | 25.4 | 98 | 50 | 25.7 | 100 | 50 |
| 3 | 27.0 | 50 | 26.9 | 100 | 50 | 26.6 | 99 | 50 | 27.1 | 100 | 50 |
| 4 | 28.0 | 50 | 27.9 | 100 | 50 | 27.8 | 99 | 50 | 28.3 | 101 | 50 |
| 5 | 28.8 | 50 | 28.8 | 100 | 50 | 28.7 | 100 | 50 | 29.1 | 101 | 50 |
| 6 | 29.3 | 50 | 29.6 | 101 | 50 | 29.2 | 100 | 50 | 29.6 | 101 | 50 |
| 7 | 29.8 | 50 | 30.0 | 101 | 50 | 30.0 | 101 | 50 | 30.3 | 102 | 50 |
| 8 | 30.5 | 50 | 30.2 | 99 | 50 | 30.4 | 100 | 50 | 30.9 | 101 | 50 |
| 9 | 31.0 | 50 | 30.8 | 99 | 50 | 30.8 | 99 | 50 | 31.4 | 101 | 50 |
| 10 | 31.6 | 50 | 31.3 | 99 | 50 | 31.4 | 99 | 50 | 31.9 | 101 | 50 |
| 11 | 32.0 | 50 | 31.9 | 100 | 50 | 31.8 | 99 | 50 | 32.7 | 102 | 50 |
| 12 | 32.2 | 50 | 32.2 | 100 | 50 | 32.2 | 100 | 50 | 33.2 | 103 | 50 |
| 13 | 33.1 | 50 | 33.0 | 100 | 50 | 32.7 | 99 | 50 | 33.9 | 102 | 50 |
| 16 | 34.7 | 50 | 34.4 | 99 | 50 | 34.5 | 99 | 50 | 35.3 | 102 | 50 |
| 20 | 36.1 | 50 | 36.4 | 101 | 50 | 36.6 | 101 | 50 | 37.2 | 103 | 50 |
| 24 | 38.3 | 50 | 38.4 | 100 | 50 | 38.3 | 100 | 50 | 39.6 | 103 | 50 |
| 28 | 40.3 | 50 | 40.3 | 100 | 50 | 40.0 | 99 | 50 | 41.4 | 103 | 50 |
| 32 | 41.8 | 50 | 41.7 | 100 | 50 | 41.4 | 99 | 50 | 43.1 | 103 | 50 |
| 36 | 43.1 | 50 | 43.1 | 100 | 50 | 42.5 | 99 | 50 | 44.3 | 103 | 50 |
| 40 | 44.3 | 50 | 44.1 | 100 | 50 | 43.9 | 99 | 50 | 45.9 | 104 | 50 |
| 44 | 44.6 | 50 | 44.9 | 101 | 50 | 44.7 | 100 | 50 | 45.9 | 103 | 50 |
| 48 | 45.5 | 50 | 45.6 | 100 | 50 | 45.0 | 99 | 50 | 46.5 | 102 | 50 |
| 52 56 | 45.8 | 50 50 | 45.4 | 99 | 50 50 | 44.8 | 98 99 | 50 50 | 46.6 | 102 101 | 50 50 |
| 60 | 45.9 45.8 | 50 50 | 46.2 46.8 | 101 102 | 50 50 | $45.5 \\ 45.6$ | 100 | 50 50 | $46.5 \\ 47.1$ | 101 | 30 48 |
| 64 | 45.8 | 50 50 | 40.6 | | 50 50 | 46.6 | | 49 | 47.1 | 103 | 48 |
| 68 | 43.8 47.1 | 48 | 47.4 | 104 102 | 49 | 40.0 | 102 100 | 49 49 | 47.8 | 104 | 48 |
| 72 | 46.4 | 46 | 48.3 | 102 | 48 | 46.8 | 101 | 48 | 46.5 | 100 | 48 |
| 76 | 46.9 | 45 | 48.5 | 104 | 48 | 47.2 | 101 | 45 | 46.5 | 99 | 46 |
| 80 | 46.6 | 42 | 48.3 | 103 | 47 | 46.9 | 101 | 43 | 46.1 | 99 | 40 |
| 84 | 45.6 | 39 | 47.2 | 104 | 47 | 46.7 | 101 | 40 | 45.7 | 100 | 34 |
| 88 | 45.5 | 37 | 46.1 | 101 | 45 | 46.0 | 101 | 38 | 43.4 | 95 | 32 |
| 92 | 44.1 | 36 | 45.6 | 103 | 42 | 44.4 | 101 | 38 | 42.8 | 97 | 28 |
| 94 | 44.2 | 32 | 45.7 | 103 | 41 | 44.4 | 101 | 35 | 42.9 | 97 | 26 |
| 96 | 44.3 | 30 | 45.2 | 102 | 39 | 43.5 | 98 | 33 | 41.5 | 94 | 24 |
| 98 | 43.0 | 29 | 44.7 | 104 | 37 | 42.0 | 98 | 32 | 40.7 | 95 | 22 |
| 100 | 43.3 | 25 | 44.7 | 103 | 34 | 42.0 | 97 | 29 | 40.3 | 93 | 21 |
| 102 | 42.7 | 25 | 43.7 | 102 | 34 | 41.5 | 97 | 26 | 39.5 | 93 | 21 |
| 104 | 42.6 | 23 | 43.2 | 101 | 32 | 41.6 | 98 | 24 | 38.5 | 90 | 20 |
| Mean for | weeks | | | | | | | | | | |
| 1-13 | 29.4 | | 29.4 | 100 | | 29.3 | 100 | | 29.8 | 101 | |
| 14-52 | 41.5 | | 41.4 | 100 | | 41.2 | 99 | | 42.6 | 103 | |
| 53-104 | 45.0 | | 46.2 | 103 | | 44.9 | 100 | | 43.9 | 98 | |

TABLE 10
Mean Body Weights and Survival of Female Mice in the 2-Year Inhalation Study of Cobalt Sulfate Heptahydrate

| Weeks | | er Control | | 0.3 mg/n | | | 1.0 mg/n | n ³ | | 3.0 mg/1 | n ³ |
|----------|------------|------------|------------|----------|-------------|------------|-----------|----------------|------------|-----------|----------------|
| on | Av. Wt. | No. of | | | of No. of | | Wt. (% of | No. of | | Wt. (% of | |
| Study | (g) | Survivors | (g) | controls |) Survivors | (g) | controls) | Survivors | (g) | controls) | Survivors |
| | | | | | | | | | | | |
| 1 | 19.2 | 50 | 18.9 | 98 | 50 | 19.2 | 100 | 50 | 18.7 | 97 | 50 |
| 2 | 21.2 | 50 | 21.1 | 100 | 50 | 21.1 | 100 | 50 | 20.8 | 98 | 50 |
| 3 | 22.0 | 50 | 22.3 | 101 | 50 | 22.2 | 101 | 49 | 22.1 | 101 | 50 |
| 4 | 23.2 | 50 | 23.5 | 101 | 50 | 23.4 | 101 | 49 | 23.5 | 101 | 50 |
| 5 | 24.0 | 50 | 24.4 | 102 | 50 | 24.3 | 101 | 49 | 24.1 | 100 | 50 |
| 6 | 24.8 | 50 | 25.3 | 102 | 50 | 25.1 | 101 | 49 | 25.1 | 101 | 50 |
| 7 | 25.4 | 50 | 25.6 | 101 | 50 | 25.5 | 100 | 49 | 25.8 | 102 | 50 |
| 8 | 26.0 | 50 | 25.9 | 100 | 50 | 26.5 | 102 | 49 | 25.7 | 99 | 50 |
| 9 | 25.6 | 50 | 26.2 | 102 | 50 | 26.6 | 104 | 49 | 26.4 | 103 | 50 |
| 10 | 26.2 | 50 | 26.9 | 103 | 50 | 26.9 | 103 | 49 | 26.8 | 102 | 50 |
| 11 | 26.7 | 50 | 27.5 | 103 | 50 | 27.6 | 103 | 49 | 27.6 | 103 | 50 |
| 12 | 26.9 | 50 | 27.9 | 104 | 50 | 28.0 | 104 | 49 | 28.2 | 105 | 50 |
| 13 | 27.3 | 50 | 28.0 | 103 | 50 | 28.6 | 105 | 49 | 28.6 | 105 | 50 |
| 16 | 29.1 | 50 | 30.1 | 103 | 50 | 30.9 | 106 | 49 | 30.5 | 105 | 50 |
| 20 | 29.7 | 50 | 32.3 | 109 | 50 | 33.0 | 111 | 49 | 33.2 | 112 | 50 |
| 24 | 33.1 | 50 | 35.3 | 107 | 50 | 36.3 | 110 | 49 | 35.8 | 108 | 50 |
| 28 | 35.2 | 50 | 36.6 | 104 | 50 | 37.3 | 106 | 49 | 37.3 | 106 | 50 |
| 32 | 36.3 | 50 | 38.4 | 106 | 50 | 39.7 | 109 | 49 | 39.8 | 110 | 50 |
| 36 | 37.3 | 49 | 40.3 | 108 | 50 | 42.1 | 113 | 49 | 42.1 | 113 | 50 |
| 40 | 39.4 | 49 | 42.4 | 108 | 50 | 43.3 | 110 | 49 | 43.4 | 110 | 50 |
| 44 | 41.3 | 49 | 43.4 | 105 | 50 | 44.7 | 108 | 49 | 44.5 | 108 | 50 |
| 48 | 42.5 | 49 | 45.0 | 106 | 50 | 46.0 | 108 | 49 | 46.2 | 109 | 50 |
| 52 | 43.0 | 49 | 44.8 | 104 | 50 | 46.9 | 109 | 49 | 46.3 | 108 | 49 |
| 56 | 44.2 | 49 | 46.5 | 105 | 50 | 47.9 | 108 | 49 | 47.1 | 107 | 49 |
| 60 | 45.0 | 49 | 47.7 | 106 | 50 | 48.5 | 108 | 49 | 48.5 | 108 | 49 |
| 64 | 46.7 | 49 | 48.6 | 104 | 50 | 49.9 | 107 | 49 | 50.1 | 107 | 47 |
| 68 | 47.5 | 49 | 49.5 | 104 | 50 | 51.3 | 108 | 49 | 50.7 | 107 | 46 |
| 72 | 48.2 | 49 | 51.6 | 107 | 49 | 51.0 | 106 | 48 | 52.3 | 109 | 45 |
| 76 | 48.8 | 49 | 52.8 | 108 | 49 | 51.0 | 105 | 46 | 52.3 | 107 | 45 |
| 80 | 48.9 | 48 | 52.6 | 108 | 49 | 51.4 | 105 | 45 | 53.0 | 108 | 43 |
| 84 | 48.1 | 46 | 53.5 | 111 | 49 | 51.8 | 108 | 44 | 53.5 | 111 | 43 |
| 88 | 48.1 | 44 | 52.1 | 108 | 47 | 50.0 | 104 | 44 | 51.9 | 108 | 41 |
| 92 | 48.2 | 42 | 51.5 | 107 | 47 | 49.7 | 103 | 43 | 51.0 | 106 | 40 |
| 94 | 47.9 | 40 | 51.2 | 107 | 46 | 48.8 | 102 | 41 | 50.8 | 106 | 39 |
| 96 | 47.4 | 38 | 50.6 | 107 | 44 | 47.3 | 100 | 40 | 49.7 | 105 | 39 |
| 98 | 47.9 | 37 | 50.8 | 106 | 41 | 47.8 | 100 | 36 | 48.7 | 102 | 37 |
| 100 | 47.6 | 37 | 50.5 | 106 | 40 | 47.2 | 99 | 36 | 49.0 | 103 | 34 |
| 102 | 46.7 | 35 | 49.8 | 107 | 40 | 47.0 | 101 | 35 | 48.5 | 104 | 33 |
| 104 | 46.9 | 34 | 49.7 | 106 | 39 | 46.9 | 100 | 33 | 47.7 | 102 | 30 |
| | | | | | | | | | | | |
| Mean for | | | 94.0 | 100 | | 95.0 | 100 | | 94.0 | 100 | |
| 1-13 | 24.5 | | 24.9 | 102 | | 25.0 | 102 | | 24.9 | 102 | |
| 14-52 | 36.7 | | 38.9 | 106 | | 40.0 | 109 | | 39.9 | 109 | |
| 53-104 | 47.4 | | 50.6 | 107 | | 49.2 | 104 | | 50.3 | 106 | |

Pathology and Statistical Analyses

This section describes the statistically significant or biologically noteworthy changes in the incidences of neoplasms and/or nonneoplastic lesions of the lung, nose, larynx, thyroid gland, and liver. Summaries of the incidences of neoplasms and nonneoplastic lesions, individual animal tumor diagnoses, statistical analyses of primary neoplasms that occurred with an incidence of at least 5% in at least one animal group, and historical incidences for the neoplasms mentioned in this section are presented in Appendix C for male mice and Appendix D for female mice.

Lung: In all exposed groups of males and females, the incidences of cytoplasmic vacuolization of the bronchi were significantly greater than those in the chamber control groups (Tables 11, C5, and D5). The incidences of diffuse histiocytic cell infiltration in 3.0 mg/m³ males and of focal histiocytic cell infiltration in 3.0 mg/m³ females were significantly greater than those in the chamber controls.

Cytoplasmic vacuolization of the bronchial epithelium was a minimal change of unknown biological significance confined to the epithelial cells lining the apex of the bronchial bifurcation. The affected cells were somewhat larger than normal with a diffusely clear to finely vacuolated cytoplasm. Histiocyte infiltration was characterized by one or more histiocytes with foamy cytoplasm within variable numbers of alveolar lumens. Focal infiltrate was a localized accumulation of histiocytes, while diffuse infiltrate was more widely scattered. The histiocyte infiltrate was very commonly seen in lungs with alveolar/bronchiolar neoplasms, and the increased incidences of infiltrate in the lungs of exposed animals were considered to reflect the higher incidences of lung neoplasms in these animals rather than a primary effect of cobalt sulfate heptahydrate exposure.

The incidences of alveolar/bronchiolar neoplasms (adenoma and/or carcinoma) in 3.0 mg/m³ males and females and the combined incidence of alveolar/bronchiolar neoplasms in 1.0 mg/m³ females were significantly greater than those in the chamber control groups and generally exceeded the historical control ranges for inhalation studies (Tables 11, C3, C4a, D3, and D4a). In exposed males and females, the incidences of all lung neoplasms occurred with positive trends.

Unlike in the rat, all the alveolar/bronchiolar proliferative lesions observed within the lungs of exposed mice were typical of those observed spontaneously. Hyperplasia generally represented an increase in numbers of epithelial cells along alveolar walls which retained normal alveolar structure. Adenomas generally were distinct masses that often compressed surrounding tissue (Plate 16). Component cells were arranged in acinar and/or irregular papillary structures and occasionally in a solid cellular pattern. These cells were typically uniform and similar to hyperplastic counterparts. Malignant alveolar/bronchiolar neoplasms had similar cellular patterns but were generally larger (Plate 17) and had one or more of the following: heterogeneous growth pattern, cellular pleomorphism, and/or atypia and local invasion or metastasis.

Although similar in appearance to "spontaneous" lung neoplasms in chamber controls, alveolar/ bronchiolar neoplasms in mice exposed to cobalt sulfate heptahydrate had different molecular lesions in the Kras gene (Appendix I). Of the K-ras mutations detected at the second base of codon 12, a higher frequency (5/9, 55%) of G to T transversions was detected compared to concurrent (0/1) and historical control lung neoplasms (1/24, 4%). K-ras codon 61 CTA or CGA mutations were not present in cobalt sulfate heptahydrate-induced lung neoplasms.

TABLE 11 Incidences of Neoplasms and Nonneoplastic Lesions of the Lung in Mice in the 2-Year Inhalation Study of Cobalt Sulfate Heptahydrate

| | Chamber Control | 0.3 mg/m^3 | 1.0 mg/m ³ | 3.0 mg/m ³ |
|---|------------------------|----------------------|-----------------------|-----------------------|
| Male | | | | |
| Number Examined Microscopically | 50 | 50 | 50 | 50 |
| Infiltration Cellular, Diffuse, Histiocyte ^a | 1 (3.0) ^b | 2 (3.0) | 4 (2.3) | 10**(1.5) |
| Infiltration Cellular, Focal, Histiocyte | 10 (2.7) | 5 (2.6) | 8 (3.0) | 17 (2.7) |
| Bronchus, Cytoplasmic Vacuolization | 0 ` | 18**(1.0) | 34**(1.0) | 38**(1.0) |
| Alveolar Epithelium Hyperplasia | 0 | 4 (2.3) | 4 (1.8) | 4 (2.3) |
| Alveolar/broncḥiolar Adenoma ^c | | | | |
| Overall rate ^d | 9/50 (18%) | 12/50 (24%) | 13/50 (26%) | 18/50 (36%) |
| Adjusted rate ^e | 30.4% | 30.9% | 41.1% | 54.6% |
| Terminal rate ^f | 4/22 (18%) | 6/31 (19%) | 7/24 (29%) | 7/20 (35%) |
| First incidence (days) | 600 | 460 | 548 | 524 |
| Logistic regression test ^g | P=0.018 | P=0.353 | P=0.256 | P=0.027 |
| Alveolar/bronchiolar Carcinoma ^h | | | | |
| Overall rate | 4/50 (8%) | 5/50 (10%) | 7/50 (14%) | 11/50 (22%) |
| Adjusted rate | 13.2% | 16.1% | 25.3% | 43.7% |
| Terminal rate | 2/22 (9%) | 5/31 (16%) | 4/24 (17%) | 7/20 (35%) |
| First incidence (days) | 449 | 733 (T) | 687 | 552 |
| Logistic regression test | P=0.006 | P=0.528 | P=0.273 | P=0.033 |
| Alveolar/bronchiolar Adenoma or Carcino | ma ^İ | | | |
| Overall rate | 11/50 (22%) | 14/50 (28%) | 19/50 (38%) | 28/50 (56%) |
| Adjusted rate | 35.5% | 36.5% | 56.5% | 78.8% |
| Terminal rate | 5/22 (23%) | 8/31 (26%) | 10/24 (42%) | 13/20 (65%) |
| First incidence (days) | 449 | 460 | 548 | 524 |
| Logistic regression test | P< 0.001 | P=0.345 | P=0.071 | P< 0.001 |
| Female | | | | |
| Number Examined Microscopically | 50 | 50 | 50 | 50 |
| Infiltration Cellular, Diffuse, Histiocyte | 0 | 0 | 0 | 4 (3.3) |
| Infiltration Cellular, Focal, Histiocyte | 2 (2.0) | 5 (1.8) | 7 (2.9) | 10* (2.4) |
| Bronchus, Cytoplasmic Vacuolization | 0 | 6* (1.0) | 31**(1.0) | 43**(1.0) |
| Alveolar Epithelium Hyperplasia | 2 (1.5) | 3 (1.3) | 0 | 5 (2.0) |
| Alveolar/bronchiolar Adenoma ^j | | | | |
| Overall rate | 3/50 (6%) | 6/50 (12%) | 9/50 (18%) | 10/50 (20%) |
| Adjusted rate | 8.8% | 15.0% | 25.2% | 32.8% |
| Terminal rate | 3/34 (9%) | 4/37 (11%) | 6/32 (19%) | 8/28 (29%) |
| First incidence (days) | 734 (T) | 664 | 649 | 706 |
| Logistic regression test | P=0.024 | P=0.287 | P=0.057 | P=0.024 |
| Alveolar/bronchiolar Carcinoma ^k | | | | |
| Overall rate | 1/50 (2%) | 1/50 (2%) | 4/50 (8%) | 9/50 (18%) |
| Adjusted rate | 2.9% | 2.7% | 9.2% | 25.3% |
| Terminal rate | 1/34 (3%) | 1/37 (3%) | 1/32 (3%) | 4/28 (14%) |
| First incidence (days) | 734 (T) | 734 (T) | 495 | 536 |
| Logistic regression test | P< 0.001 | P=0.743N | P=0.201 | P=0.009 |

TABLE 11 Incidences of Neoplasms and Nonneoplastic Lesions of the Lung in Mice in the 2-Year Inhalation Study of Cobalt Sulfate Heptahydrate

| | Chamber Control | 0.3 mg/m ³ | 1.0 mg/m ³ | 3.0 mg/m ³ |
|--|-------------------------------------|-----------------------|-----------------------|-----------------------|
| emale (continued) | | | | |
| | | | | |
| Alveolar/bronchiolar Adenoma or G | Carcinoma ^l | | | |
| Alveolar/bronchiolar Adenoma or Overall rate | Carcinoma ^l 4/50 (8%) | 7/50 (14%) | 13/50 (26%) | 18/50 (36%) |
| | | 7/50 (14%) 17.5% | 13/50 (26%) 32.6% | 18/50 (36%) 50.2% |
| Overall rate | 4/50 (8%) | ` , | ` , | , , |
| Overall rate Adjusted rate | 4/50 (8%) 11.8% | 17.5% | 32.6% | 50.2% |

Significantly different (P≤0.05) from the chamber control by the logistic regression test

(T)Terminal sacrifice

Number of animals with lesion

Average severity grade of lesions in affected animals: 1 = minimal, 2 = mild, 3 = moderate, 4 = marked

Number of animals with neoplasm per number of animals with lung examined microscopically

Observed incidence in animals surviving until the end of the study

Historical incidence: 75/947 (7.9% \pm 5.7%); range 0%-16%

Historical incidence: $97/939 (10.3\% \pm 3.7\%)$; range 0%-16%

Nose: The incidences of atrophy of the olfactory epithelium in 1.0 and 3.0 mg/m³ males and females and hyperplasia of the olfactory epithelium in 3.0 mg/m³ males and females were significantly greater than those in the chamber controls. The incidences of suppurative inflammation in 3.0 mg/m³ males and in 1.0 mg/m³ females were significantly greater than those in the chamber controls (Tables 12, C5, and D5). The nasal lesions in mice were less severe than in the rats and involved limited segments of the olfactory epithelium located further back in the nasal passage. Atrophy of the olfactory epithelium was characterized by loss of cell layers (sensory cells) and a decrease in the number of axons in the lamina propria. Hyperplasia of the olfactory epithelium was observed only in animals exposed to 3.0 mg/m³ and was characterized by increased numbers of sensory cells that were usually arranged in nests or rosettes.

The suppurative inflammation involved only a few animals and was a very mild change. It primarily involved animals that died prior to the end of the study and consisted of a focal aggregate of inflammatory cells.

Larvnx: The incidences of squamous metaplasia in all exposed groups of males and females were significantly greater than those in the chamber controls (Tables 12, C5, and D5). Squamous metaplasia was limited to the base of the epiglottis and was not a severe lesion in exposed mice. It was characterized by replacement of the ciliated respiratory epithelium by one or more layers of flattened epithelial cells overlying a basal layer of cuboidal cells. Keratinization was sometimes observed.

^{**} $P \le 0.01$

Historical incidence for 2-year NTP inhalation studies with chamber control groups (mean ± standard deviation): 141/947 $(14.9\% \pm 7.0\%)$; range 6%-36%

Kaplan-Meier estimated neoplasm incidence at the end of the study after adjustment for intercurrent mortality

In the chamber control column are the P values associated with the trend test. In the exposed group columns are the P values corresponding to the pairwise comparisons between the chamber controls and that exposed group. The logistic regression test regards lesions in animals dying prior to terminal kill as nonfatal. A lower incidence in an exposure group is indicated by N.

Historical incidence: 205/947 (21.7% ± 8.0%); range 10%-42% Historical incidence: $61/939 (6.5\% \pm 3.2\%)$; range 0%-14%

Historical incidence: $38/939 (4.1\% \pm 3.2\%)$; range 0%-12%

TABLE 12
Incidences of Nonneoplastic Lesions of the Nose and Larynx in Mice in the 2-Year Inhalation Study of Cobalt Sulfate Heptahydrate

| | Chamber Control | 0.3 mg/m ³ | 1.0 mg/m ³ | 3.0 mg/m ³ | |
|--|-------------------|-------------------------------|--|--|--|
| Male | | | | | |
| Nose ^a Olfactory Epithelium, Atrophy ^b Olfactory Epithelium, Hyperplasia Inflammation, Suppurative | 50 0 0 0 | 50 0 0 1 (3.0) | 48 29**(1.2) ^c 0 0 | 49 48**(1.8) 10**(1.0) 6* (2.2) | |
| Larynx Metaplasia, Squamous | 48 0 | 49 37**(1.0) | 48 48**(1.0) | 49 44**(1.0) | |
| Female | | | | | |
| Nose Olfactory Epithelium, Atrophy Olfactory Epithelium, Hyperplasia Inflammation, Suppurative | 50 0 0 0 | 50 2 (1.5) 0 1 (1.0) | 49 12**(1.0) 0 5* (1.6) | 48 46**(1.5) 30**(1.3) 4 (1.5) | |
| Larynx Metaplasia, Squamous | 50 0 | 49 45**(1.0) | 47 40**(1.0) | 50 50**(1.1) | |

^{*} Significantly different (P≤0.05) from the chamber control by the logistic regression test

Thyroid Gland: The incidences of follicular cell hyperplasia in all exposed groups of males were significantly greater than the incidence in the chamber controls (chamber control, 3/49; 0.3 mg/m³, 17/50; 1.0 mg/m³, 11/50; 3.0 mg/m ³, 10/50; Table C5). Minimal hyperplasias are commonly observed in untreated male and female mice, suggesting that the rate in the concurrent chamber control group is low. The severity of most hyperplasias in these mice was minimal to mild and did not differ between chamber control and exposed groups. The incidence of hyperplasia did not increase with exposure to cobalt sulfate heptahydrate, nor was the incidence of neoplasms of the follicular cells increased.

Liver: High incidences of chronic inflammation, karyomegaly, oval cell hyperplasia, and regeneration occurred in all groups of male mice and were usually observed together in the same liver (Tables 13 and C5). These changes were generally mild to moderate

in severity and observed throughout the liver (usually not within proliferative lesions), but they appeared most pronounced in the portal regions. Similar lesions were observed in only a few females, and the severity was also much less than that observed in most males (Tables 13 and D5). This spectrum of lesions is consistent with those observed with *Helicobacter hepaticus* infection (Appendix J). Liver sections from four of five male mice with liver lesions were positive for bacterial organisms consistent with *H. hepaticus* when examined using Steiner's modification of the Warthin Starry silver stain.

The incidences of hemangiosarcoma in all exposed groups of male mice and in 1.0 mg/m³ in female mice exceeded the range observed in historical controls for inhalation studies (Tables 13, C3, and C4b). In addition, the incidence of hemangiosarcoma in 1.0 mg/m³ males was significantly greater than that in

^{**} $P \leq 0.01$

a Number of animals with tissue examined microscopically

b Number of animals with lesion

 $^{^{\}rm c}$ Average severity grade of lesions in affected animals: 1= minimal, 2= mild, 3= moderate, 4= marked

TABLE 13
Incidences of Neoplasms and Nonneoplastic Lesions of the Liver of Mice in the 2-Year Inhalation Study of Cobalt Sulfate Heptahydrate

| | Chamber Control | 0.3 mg/m ³ | 1.0 mg/m ³ | 3.0 mg/m^3 |
|--|--|---|--|---|
| Male | | | | |
| Number Examined Microscopically Inflammation, Chronic ^a Karyomegaly Regeneration Bile Duct, Hyperplasia Oval Cell, Hyperplasia Hemangiosarcoma ^c | 50 33 (1.3) ^b 39 (2.3) 32 (2.3) 0 38 (2.6) | 50 36 (1.6) 35 (2.8) 30 (2.7) 3 (1.3) 36 (2.8) | 50 40 (1.7) 39 (2.7) 35 (2.4) 6* (1.7) 40 (2.7) | 50 39 (1.3) 43 (2.7) 38 (2.8) 4 (2.5) 44 (2.7) |
| Overall rate ^d Adjusted rate ^e Are Terminal rate ^f First incidence (days) Logistic regression test ^g | 2/50 (4%) 9.1% 2/22 (9%) 733 (T) P=0.078 | 4/50 (8%) 11.5% 2/31 (6%) 685 P=0.441 | 8/50 (16%) 23.5% 2/24 (8%) 523 P=0.050 | 7/50 (14%) 25.0% 3/20 (15%) 502 P=0.069 |
| Female | | | | |
| Number Examined Microscopically Inflammation, Chronic Karyomegaly Oval Cell, Hyperplasia | 50 6 (1.7) 4 (2.8) 2 (2.0) | 50 1 (1.0) 2 (1.5) 1 (2.0) | 50 1 (1.0) 0 0 | 49 2 (2.0) 1 (2.0) 0 |
| Hemangiosarcoma ^h Overall rate Adjusted rate Terminal rate First incidence (days) Logistic regression test | 1/50 (2%) 2.9% 1/34 (3%) 734 (T) P=0.431N | 0/50 (0%) 0.0% 0/37 (0%) _i P=0.483N | 3/50 (6%) 7.3% 1/32 (3%) 524 P=0.318 | 0/49 (0%) 0.0% 0/28 (0%) — P=0.539N |

^{*} Significantly different ($P \le 0.05$) from the chamber control by the logistic regression test (T)Terminal sacrifice

 $^{\mathrm{D}}$ Average severity grade of lesions in affected animals: $1 = \text{minimal}, \ 2 = \text{mild}, \ 3 = \text{moderate}, \ 4 = \text{marked}$

Number of animals with neoplasm per number of animals with liver examined microscopically

the chamber controls. Hemangiosarcomas were morphologically similar to those observed spontaneously and consisted of multiple variably sized blood-filled spaces that were separated by cords of hepatocytes and lined by plump endothelial cells.

GENETIC TOXICOLOGY

Cobalt sulfate heptahydrate (3 to $10,000~\mu g/mL$) was mutagenic in *Salmonella typhimurium* strain TA100 in the absence of S9 metabolic activation, and with 5% hamster or rat liver S9; no mutagenicity was detected in strain TA98 or TA1535, with or without S9 (Zeiger *et al.*, 1992; Table E1).

a Number of animals with lesion

E Historical incidence for 2-year NTP inhalation studies with chamber control groups (mean ± standard deviation): 12/947 (1.3% ± 1.7%); range 0%-6%

^e Kaplan-Meier estimated neoplasm incidence at the end of the study after adjustment for intercurrent mortality

Observed incidence in animals surviving until the end of the study

In the chamber control column are the P values associated with the trend test. In the exposed group columns are the P values corresponding to the pairwise comparisons between the chamber controls and that exposed group. The logistic regression test regards lesions in animals dying prior to terminal kill as nonfatal. A negative trend or lower incidence in an exposure group is indicated by N. Historical incidence: 5/937 (0.5% ± 1.0%); range 0%-3%

Not applicable; no neoplasms in animal group

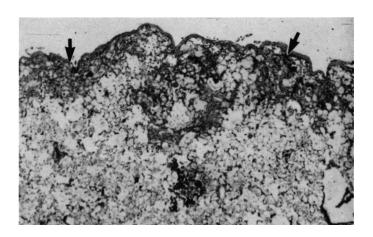

PLATE 1Low magnification of a typical area of chronic inflammation (arrows) in the lung of a female F344/N rat exposed to 3.0mg/m^3 cobalt sulfate heptahydrate by inhalation for 2 years. H&E; $20 \times$

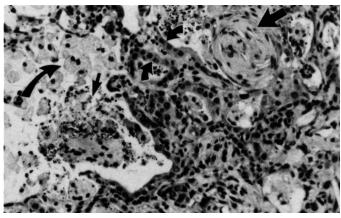

PLATE 2 Higher magnification of an area of chronic inflammation. Note the areas of fibrosis (large arrow), foamy alveolar macrophages (large curved arrow), necrotic cellular debris (small arrow), and epithelial hyperplasia (curved arrows) in the lung of a female F344/N rat exposed to 3.0 mg/m 3 cobalt sulfate heptahydrate by inhalation for 2 years. H&E; $160\times$

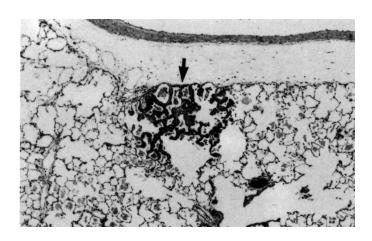

PLATE 3 Hyperplasia (arrow) in the lung of a female F344/N rat exposed to 3.0 mg/m 3 cobalt sulfate heptahydrate by inhalation for 2 years. H&E; $20\times$

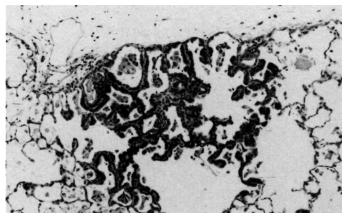

PLATE 4 Higher magnification of Plate 3. Note the proliferation of cells along the alveolar walls, but normal alveolar strucvture is maintained. H&E; $100 \times$

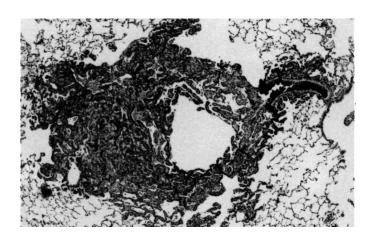

PLATE 5 Alveolar/bronchiolar adenoma in the lung of a male F344/N rat exposed to 3.0 mg/m 3 cobalt sulfate heptahydrate by inhalation for 2 years. H&E; $26\times$

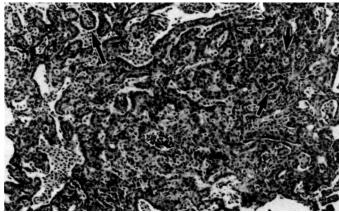

PLATE 6Higher magnification of Plate 5. Component cells are arranged in acini (small arrows) and papillary projection s (large arrow). H&E;

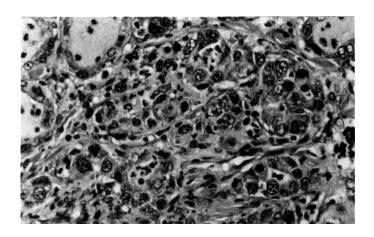

PLATE 7 Alveolar/bronchiolar carcinoma in the lung of a female F344/N rat exposed to 3.0 mg/m³ cobalt sulfate heptahydrate by inhalation for 2 years. Note the variation in the size of the cells comprising acini at this high magnification. H&E; $200\times$

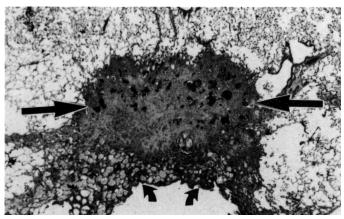

PLATE 8 Atypical hyperplasia (arrows) in the lung of a female F344/N rat exposed to 1.0 mg/m³ cobalt sulfate heptahydrate by inhalation for 2 years. The lesion is located within an area of chronic inflammation (curved arrows). H&E; $16\times$

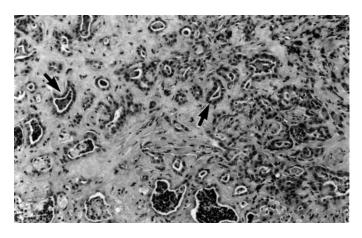

PLATE 9 Higher magnification of Plate 8. Note the glandular structures (arrows) lined by cuboidal epithelium within the fibrotic core. H&E; $80\times$

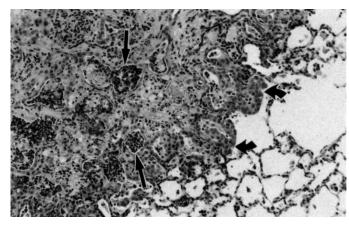

PLATE 10 High magnification of the border of an atypical hyperplasia in the lung of a male F344/N rat exposed to 3.0 mg/m 3 cobalt sulfate heptahydrate by inhalation for 2 years. Note the necrotic debris within the glandular structure (arrows) and the proliferative epithelium at the periphery (curved arrows). H&E; $80\times$



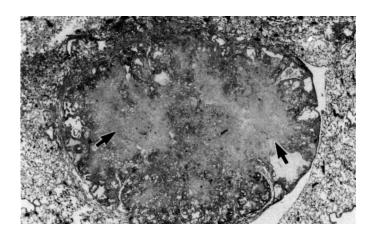

PLATE 11 Alveolar/bronchiolar carcinoma with abundant fibrous connective tissue (arrows) in the lung of a male F344/N rat exposed to 1.0 $\rm mg/m^3$ cobalt sulfate heptahydrate by inhalation for 2 years. H&E; $10\times$

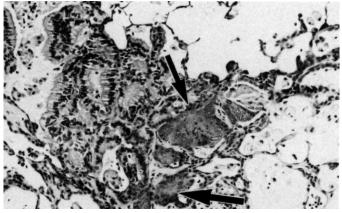

PLATE 12 Squamous metaplasia along the alveolar wall consisting of several layers of squamous epithelium (arrows) in the lung of a female F344/N rat exposed to 3.0 mg/m 3 cobalt sulfate heptahydrate by inhalation for 2 years. H&E; $100\times$



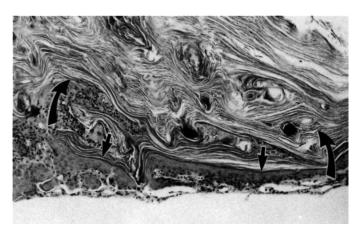

PLATE 13 Squamous cyst rimmed by a variably thick wall of squamous epithelium (large arrows) and filled with keratinous material (curved arrows) in the lung of a male F344/N rat exposed to $3.0~\text{mg/m}^3$ cobalt sulfate heptahydrate by inhalation for 2 years. H&E; $66\times$

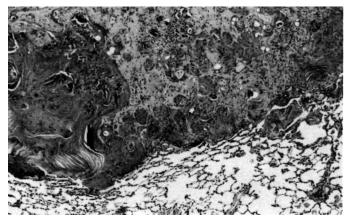

PLATE 14 High magnification of a squamous cell carcinoma in the lung of a female F344/N rat exposed to 3.0 mg/m³ cobalt sulfate heptahydrate by inhalation for 2 years. H&E; $40\times$

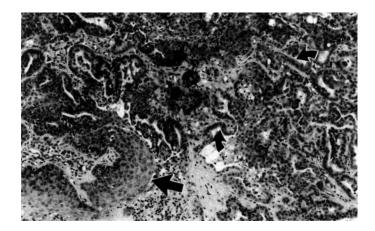

PLATE 15 Alveolar/bronchiolar carcinoma with an area of alveolar/bronchiolar epithelium to the right (curved arrows) and squamous differentiation to the left (arrow) in the lung of a male F344/N rat exposed to 1.0 mg/m 3 cobalt sulfate heptahydrate by inhalation for 2 years. H&E; $66\times$

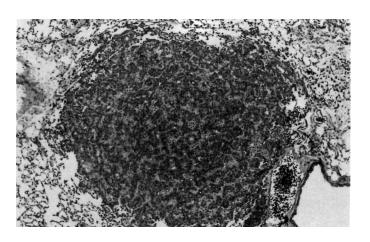

PLATE 16 Alveolar/bronchiolar adenoma in the lung of a female B6C3F $_1$ mouse exposed to 3.0 mg/m 3 cobalt sulfate heptahydrate by inhalation for 2 years. H&E; $40\times$

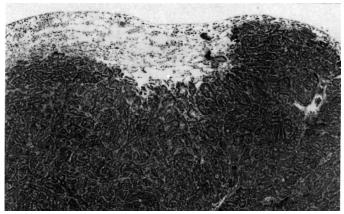

PLATE 17 Section of an alveolar/bronchiolar carcinoma with irregular and variably sized acinar structures in a female B6C3F $_1$ mouse exposed to 3.0 mg/m 3 cobalt sulfate heptahydrate by inhalation for 2 years. H&E; 26×

DISCUSSION AND CONCLUSIONS

This report presents the findings and conclusions of 2-year inhalation studies with cobalt sulfate heptahydrate. A companion report (NTP, 1991) discusses the findings of 16-day and 13-week inhalation studies conducted prior to the 2-year studies at the same laboratory. In all studies, the respiratory tract was the primary site of nonneoplastic lesions and neoplasms. In the 13-week studies, laryngeal lesions ranged from mild squamous metaplasia with or without chronic inflammation at concentrations ultimately selected for the 2-year studies, to large inflammatory polyps present in rats exposed to higher concentrations. Although other respiratory tract lesions were present, the larynx appeared to be the most sensitive to cobalt sulfate heptahydrate exposure, and lesions in this tissue were the determining factor in exposure concentration selection for the 2-year studies.

The highest concentration (3.0 mg/m³) chosen for the 2-year studies did not affect survival or body weight gains of rats or survival of mice in either the 13-week or 2-year studies. The polycythemia noted in rats in the 13-week study was very mild at 3.0 mg/m³, and there was no indication that this effect worsened to the point of causing clinical effects with longer exposure, although no hematologic measures were performed during the 2-year study. Similarly, there was no indication that the lesions observed in rats and mice in the 13-week studies in the larynx progressed in extent or changed in character with the prolonged exposures. There was no evidence of laryngeal polyp formation in rats, and the metaplastic and inflammatory changes in rats remained greater than in mice.

In contrast to the findings in the larynx, prolonged exposure to cobalt sulfate heptahydrate aerosol appeared to cause a progressive injury to the nose of rats and mice and to the lung of rats. Olfactory epithelial degeneration occurred primarily in rats and mice exposed to 10 and 30 mg/m³ in the 13-week studies, but olfactory epithelial atrophy was increased at even the lowest concentration (0.3 mg/m³) in rats and at 1.0 mg/m³ in mice in the 2-year studies. Lesions in the lungs of rats changed markedly in character with the prolonged exposure in the 2-year study. Inflam-

mation in the alveoli of rats was much more severe and occurred at lower concentrations than in the prechronic studies, and proteinosis was moderate to marked in the 2-year study rats and not noted in the prechronic study. Interstitial fibrosis is known to be a rather slowly developing lesion, but the extent of this lesion and its occurrence in essentially all rats at all exposure concentrations was not predicted based on the findings of the 13-week study. The alveolar epithelium of rats also displayed a spectrum of proliferative changes ranging from metaplasia through hyperplasia and atypical hyperplasia, and extending to neoplasia.

The spectrum of proliferative lung lesions observed in rats in the 2-year study ranged from highly cellular proliferations (typical of spontaneous lesions) to fibroproliferative and squamous lesions not typical of spontaneous lesions, and morphologic variants in between. The biological behavior of "typical" lung lesions, and to a lesser extent, squamous lesions, is fairly well documented. However, little is known about the biology of fibroproliferative lesions. In this study, many of the smaller lesions were identified within and/or adjacent to areas of chronic inflammation and fibrosis; however, it was clear that these lesions represented proliferative lesions distinct from the inflammation. Based upon the morphologic spectrum observed, it appears that their growth is progressive. There was, however, no clear morphologic correlate signaling autonomy of growth (i.e., consistent with a benign neoplasm) for these fibroproliferative lesions. Therefore, unless growth alterations consistent with a malignant neoplasm were present, all fibroproliferative lesions were diagnosed as atypical hyperplasia. There were several animals that had malignant neoplasms with a very prominent fibrous component; presumably, some of these progressed from atypical hyperplasias. In many respects, the range of proliferative lesions within the lungs of exposed rats resembled those observed in NTP studies of particulates (talc and the nickel compounds; NTP, 1993, 1996a,b,c), and it is clear that all the morphologic variants of proliferative lesions represent a response to cobalt sulfate heptahydrate.

Nonneoplastic lesions in the lungs of mice exposed to cobalt sulfate heptahydrate did not appear to differ appreciably from those expected in mice based on the results of the prechronic study. The lesions were confined primarily to histiocytic infiltration, and there was an absence of fibrosis and only minimal evidence of the nonneoplastic proliferative lesions noted in exposed rats. Most of the diagnoses of histiocytic infiltration were noted in animals that also had an alveolar/bronchiolar neoplasm; this is a frequent observation in mice with lung neoplasms and is not necessarily related to exposure to cobalt sulfate heptahydrate. Thus, it is not possible to clearly attribute the presence of histiocytic infiltration to cobalt sulfate heptahydrate exposure. Nonetheless, the lung changes were clearly much less severe than those seen in rats and differed markedly in character.

While rats and mice exhibited quite different nonneoplastic pulmonary responses to cobalt sulfate heptahydrate, exposed male and female rats and mice developed alveolar/bronchiolar adenomas and carcinomas. The distinction between these neoplasms is largely based on size, and both categories of this neoplasm were increased in exposed male and female rats and mice. In all groups, the neoplasms appeared with a significant positive trend, and the incidences in the 3.0 mg/m³ groups exceeded the historical control ranges in the respective groups. The magnitude of the neoplastic response was somewhat less in male rats than in the other groups.

The incidences of follicular cell hyperplasia of the thyroid gland were moderately increased in all exposed groups of male mice, although no dose response was observed. Hypothyroidism has been noted in humans who also exhibited cardiomyopathy associated with consumption of cobalt-contaminated beer (Taylor and Marks, 1978).

Incidences of pheochromocytoma of the adrenal medulla were increased in female rats exposed to cobalt sulfate heptahydrate. Pheochromocytomas are relatively common in male F344/N rats, occurring with an historical rate of about 30% in inhalation studies. The historical inhalation chamber control rate in females is much lower (6%), and the incidence in the concurrent chamber control was 4%. While the incidences of this neoplasm were increased in exposed males and females, the strength of the response was

much greater in females, and the increase in males was judged equivocal. In the NTP database of chemical carcinogenesis studies of nearly 450 chemicals, pheochromocytomas were part of a carcinogenic response in only 13 rat studies, five of which were inhalation studies. Although the historical control rates of pheochromocytomas do not appreciably differ between inhalation and dosed feed studies, a positive response is more likely to occur in inhalation studies than in studies using other routes of exposure. The reasons for this are not clear. Of the five other positive inhalation studies, two were with nickel compounds (oxide and subsulfide) and one with the particulate, talc.

Although the mechanisms responsible for induction of pheochromocytomas in rats are not understood, it is worth considering whether the adrenal gland and the pulmonary responses to cobalt sulfate heptahydrate in the rat might represent nonspecific responses to the physical inhalation and pulmonary accumulation of a particle, rather than a chemical-specific response. Measures of the possible accumulation of cobalt in the lung were not taken during these studies, although urinary cobalt concentrations have demonstrated doserelated absorption in the prechronic studies. Nickel sulfate hexahydrate is a highly water-soluble salt, as is cobalt sulfate heptahydrate. In similar studies, nickel sulfate hexahydrate did not show evidence of exposure-concentration-related accumulation in the lung of rats or mice exposed to concentrations as high as 30 mg/m³ (NTP, 1996c). In contrast, the less soluble nickel subsulfide (NTP, 1996b) and the highly insoluble nickel oxide (NTP, 1996a) did accumulate in the lung. Thus, given the similar solubility and use of exposure concentrations ten-fold lower than those used with nickel sulfate hexahydrate, it is unlikely that cobalt would accumulate in the lung unless there was specific toxicity to pulmonary clearance mechanisms. The absence of nonneoplastic changes associated with cobalt sulfate heptahydrate inhalation by mice would argue against impaired clearance. The rather extensive and progressive pulmonary toxicity in the rat could have resulted in impaired clearance of cobalt, but it is unlikely that the toxicity represented a simple inflammatory and fibrotic response to an "overload" situation as has been postulated with chemically inert particles (Morrow et al., 1991). The fact that the entire respiratory tract demonstrated a toxic response to cobalt sulfate heptahydrate argues convincingly that

the chemical has inherent toxicity and is not acting through secondary mechanisms related to its inhalation as a particle.

A number of factors need to be considered to properly address the relationship of these findings to typical human exposures to cobalt. The segments of the human population with the highest potential exposure to significant airborne cobalt concentrations are workers in the hard metal industry, coal mining, and those involved in ore processing (USDHHS, 1992). In these situations cobalt may exist in various forms, primarily as cobalt powder or cobalt oxide. These agents are less soluble than cobalt sulfate heptahydrate, and the toxic response of the respiratory system would likely depend on the combination of inherent toxicity, solubility in biological fluids, and residence time in the tissue. The carcinogenic potential of various cobalt compounds has been perhaps best demonstrated in injection studies in experimental animals (reviewed in IARC, 1991), and both insoluble and soluble forms have been shown to produce injection-site neoplasms.

The present demonstration of alveolar/bronchiolar neoplasms in rats and mice exposed to cobalt sulfate heptahydrate by inhalation confirms the findings of the injection studies and suggests that cobalt is inherently carcinogenic. These findings also lend credence to the epidemiological investigations of Mur et al. (1987), Hogstedt and Alexandersson (1990), and Lasfargues et al. (1994) that reported increased risks for lung cancer among workers producing cobalt and exposed to cobalt in the hard metal industry. Cobalt concentrations in the urine of workers in the Italian hard metal industry were found to be as high as 0.21 µg/mL at the end of the work shift (Sabbioni et al., 1994). Ichikawa et al. (1985) reported even higher concentrations (0.39 µg/mL) in Japanese workers. In prechronic inhalation studies reported previously (NTP, 1991), average urinary cobalt concentrations in rats exposed to 0.3, 1.0, and 3.0 mg/m³, respectively, were 0.14, 0.32, and 1.77 ug/mL. If urine cobalt concentrations roughly approximate relative inhalation exposures to cobalt, then the results from the current 2-year rat and mouse studies appear similar to occupational exposure levels and suggest that humans and rodents may be similarly sensitive to cobalt carcinogenesis.

The mechanisms of cobalt-induced carcinogenesis are not well understood. The genotoxicity of cobalt compounds has been established in a variety of eukaryotic test systems (reviewed in IARC, 1991), and cobalt has been shown under certain conditions to catalyze the production of oxygen-based free radicals that may underlie some of the observed adverse genetic events (Shi *et al.*, 1993). The observation of a larger than usual number of G to T transversions at the second base of codon 12 of those mouse lung neoplasms carrying a mutated K-*ras* gene (Appendix I) is also consistent with oxidative injury. Similar increases in G to T transversions were seen in lung neoplasms from mice exposed to ozone (NTP, 1994)

The potential contribution of the sulfate moiety to the carcinogenic response is worthy of consideration in that exposures of humans to concentrated inorganic acid mists are recognized as causing respiratory tract neoplasms, primarily in the larynx (IARC, 1992). There are no experimental animal carcinogenicity studies with sulfuric acid mists per se (IARC, 1992). but nickel sulfate hexahydrate was studied by inhalation as mentioned earlier (NTP, 1996c). In this instance, there was no evidence of carcinogenicity of nickel sulfate hexahydrate to the respiratory tract or other tissues despite the fact that other nickel salts are carcinogenic. Additionally, nickel sulfate hexahydrate was studied at an equivalent exposure concentration to that which caused significant increases in lung neoplasms in mice exposed to cobalt sulfate heptahydrate (1.0 mg/m³). Thus, there seems to be little evidence to suggest that the sulfate moiety contributed significantly to the carcinogenic response.

Based on retrospective analyses, *Helicobacter hepaticus* was determined to have infected mice in 12 recent NTP 2-year studies (Appendix J). Of the 12 studies, mice (primarily males) from nine studies (including this study of cobalt sulfate heptahydrate) had a *H. hepaticus*-associated hepatitis. Qualitatively, the hepatitis and silver-staining organisms within the liver were similar among the nine studies. In a polymerase chain reaction-restriction fragment length polymorphism (PCR-RFLP) based assay, *H. hepaticus* was identified in studies from which adequately preserved (frozen) liver tissue was available. In general, efforts to identify *H. hepaticus* from tissue fixed in formalin for over a week were not successful

(Malarkey *et al.*, 1997), which was the case for this study of cobalt sulfate heptahydrate. However, because of the presence of the typical liver lesions and silver-staining helical organisms, mice from the study were presumed to be infected with *H. hepaticus*.

Increases in the incidences of hepatocellular neoplasms in male mice have been shown to be associated with *H. hepaticus* infection when hepatitis is also present (Ward *et al.*, 1994; Fox *et al.*, 1996; Appendix J). Additionally, in NTP studies with *H. hepaticus*-associated hepatitis, increased incidences of hemangio-sarcoma were seen in the livers of male mice (Appendix J). Because of the latter association, interpretation of the increased incidences of hemangiosarcoma in the liver of male mice was confounded. Incidences of lesions at other sites in this study of cobalt sulfate heptahydrate were not considered to have been significantly impacted by the infection with *H. hepaticus* or its associated hepatitis (Appendix J).

CONCLUSIONS

Under the conditions of these 2-year inhalation studies, there was some evidence of carcinogenic activity* of cobalt sulfate heptahydrate in male F344/N rats based on increased incidences of alveolar/bronchiolar Marginal increases in incidences of neoplasms. pheochromocytomas of the adrenal medulla may have been related to exposure to cobalt sulfate heptahydrate. There was clear evidence of carcinogenic activity in female F344/N rats based on increased incidences of alveolar/bronchiolar neoplasms and pheochromocytomas of the adrenal medulla in groups exposed to cobalt sulfate heptahydrate. There was clear evidence of carcinogenic activity of cobalt sulfate heptahydrate in male and female B6C3F₁ mice based on increased incidences of alveolar/bronchiolar neoplasms.

Exposure to cobalt sulfate heptahydrate caused a spectrum of inflammatory, fibrotic, and proliferative lesions in the respiratory tract of male and female rats and mice.

^{*} Explanation of Levels of Evidence of Carcinogenic Activity is on page 10. A summary of the Technical Reports Review Subcommittee comments and the public discussion on this Technical Report appears on page 12.

REFERENCES

Abbracchio, M.P., Heck, J.D., and Costa, M. (1982). The phagocytosis and transforming activity of crystalline metal sulfide particles are related to their negative surface charge. *Carcinogenesis* **3**, 175-180.

American Conference of Governmental Industrial Hygienists (ACGIH) (1996). 1996 Threshold Limit Values for Chemical Substances and Physical Agents and Biological Exposure Indices. Cincinnati, OH.

Anderson, O. (1983). Effects of coal combustion products and metal compounds on sister chromatid exchanges in a macrophagelike cell line. *Environ. Health Perspect.* **47**, 239-253.

Armitage, P. (1971). *Statistical Methods in Medical Research*, pp. 362-365. John Wiley and Sons, New York.

Ashby, J., and Tennant, R.W. (1991). Definitive relationships among chemical structure, carcinogenicity and mutagenicity for 301 chemicals tested by the U.S. NTP. *Mutat. Res.* **257**, 229-306.

Baker, P.F., Meves, H., and Ridgway, E.B. (1973). Effects of manganese and other agents on the calcium uptake that follows depolarization of squid axons. *J. Physiol.* **231**, 511-526.

Barrett, K.W. (1983). Report from the Mitre Corporation to the U.S. Environmental Protection Agency.

Beyersmann, D., and Hartwig, A. (1992). The genetic toxicology of cobalt. *Toxicol. Appl. Pharmacol.* **115**, 137-145.

Boorman, G.A., Montgomery, C.A., Jr., Eustis, S.L., Wolfe, M.J., McConnell, E.E., and Hardisty, J.F. (1985). Quality assurance in pathology for rodent carcinogenicity studies. In *Handbook of Carcinogen Testing* (H.A. Milman and E.K. Weisburger, Eds.), pp. 345-357. Noyes Publications, Park Ridge, NJ.

Bucher, J.R., Elwell, M.R., Thompson, M.B., Chou, B.J., Renne, R., and Ragan, H.A. (1990). Inhalation toxicity studies of cobalt sulfate in F344/N rats and B6C3F1 mice. *Fundam. Appl. Toxicol.* **15**, 357-372.

Buttlaire, D.H., Czuba, B.A., Stevens, T.H., Lee, Y.C., and Himes, R.H. (1980). Manganous ion binding to tubulin. *J. Biol. Chem.* **255**, 2164-2168.

Christensen, J.M., and Poulsen, O.M. (1994). A 1982-1992 surveillance programme on Danish pottery painters. Biological levels and health effects following exposure to soluble or insoluble cobalt compounds in cobalt blue dyes. *Sci. Total Environ.* **150**, 95-104.

Cirla, A.M. (1994). Cobalt-related asthma: Clinical and immunological aspects. *Sci. Total Environ.* **150**, 85-94.

Code of Federal Regulations (CFR). 21, Part 58.

Cox, D.R. (1972). Regression models and life-tables. *J. R. Stat. Soc.* **B34**, 187-220.

Crawford, B.D. (1985). Perspectives on the somatic mutation model of carcinogenesis. In *Advances in Modern Environmental Toxicology. Mechanisms and Toxicity of Chemical Carcinogens and Mutagens* (M.A. Mehlman, W.G. Flamm, and R.J. Lorentzen, Eds.), pp. 13-59. Princeton Scientific Publishing Co., Princeton, NJ.

De Bie, E., and Doyen, P. (1962). Cobalt oxides and salts. *Cobalt* **15**, 3-13.

De Matteis, F., and Gibbs, A.H. (1977). Inhibition of haem synthesis caused by cobalt in rat liver. Evidence for two different sites of action. *Biochem. J.* **162**, 213-216.

- Dingle, J.T., Heath, J.C., Webb, M., and Daniel, M. (1962). The biological action of cobalt and other metals. II. The mechanism of the respiratory inhibition produced by cobalt in mammalian tissues. *Biochim. Biophys. Acta* **65**, 34-46.
- Dinse, G.E., and Haseman, J.K. (1986). Logistic regression analysis of incidental-tumor data from animal carcinogenicity experiments. *Fundam. Appl. Toxicol.* **6**, 44-52.
- Dinse, G.E., and Lagakos, S.W. (1983). Regression analysis of tumour prevalence data. *Appl. Stat.* **32**, 236-248.
- Domingo, J.L. (1989). Cobalt in the environment and its toxicological implications. *Rev. Environ. Contam. Toxicol.* **108**, 105-123.
- Domingo, J.L., Llobet, J.M., and Bernat, R. (1984a). Nutritional and toxicological study of cobalt administered to rats in their drinking water. *Rev. Toxicol.* **1**, 43-54.
- Domingo, J.L., Llobet, J.M., and Bernat, R. (1984b). A study of the effects of cobalt administered orally to rats. *Arch. Farmacol. Toxicol.* **10**, 13-20.
- Domingo, J.L., Paternain, J.L., Llobet, J.M., and Corbella, J. (1985). Effects of cobalt on postnatal development and late gestation in rats upon oral administration. *Rev. Esp. Fisiol.* **41**, 293-298.
- Dorsit, G., Girard, R., Rousset, H., Brune, J., Wiesendanger, T., Tolot, F., Bourret, J., and Galy, P. (1970). Fibrose pulmonaire chez 3 sujects d'une meme usine exposes aux poussieres de cobalt et de carbure de tungstene. Les troubles pulmonaires de l'industrie des metaux durs. *Sem. Hop.* **46**, 3363-3376.
- Eaton, R.P. (1972). Cobalt chloride-induced hyperlipemia in the rat: Effects on intermediary metabolism. *Am. J. Physiol.* **222**, 1550-1557.
- Edel, J., Sabbioni, E., Pietra, R., Rossi, A., Torre, M., Rizzato, G., and Fraioli, P. (1990). Trace metal lung disease: In vitro interaction of hard metals with human lung and plasma components. *Sci. Total Environ.* **95**, 107-117.

- Finch, C.A. (1980). Drugs effective in irondeficiency and other hypochromic anemias. In *Goodman and Gilman's The Pharmacological Basis of Therapeutics*, 6th ed. (A.G. Gilman, L.S. Goodman, A. Gilman, S.E. Mayer, and K.L. Melmon, Eds.), pp. 1315-1330. Macmillan Publishing Co., New York.
- Fox, J.G., Li, X., Yan, L., Cahill, R.J., Hurley, R., Lewis, R., and Murphy, J.C. (1996). Chronic proliferative hepatitis in A/JCr mice associated with persistent *Helicobacter hepaticus* infection: A model of *Helicobacter*-induced carcinogenesis. *Infect. Immun.* **64**, 1548-1558.
- Gart, J.J., Chu, K.C., and Tarone, R.E. (1979). Statistical issues in interpretation of chronic bioassay tests for carcinogenicity. *JNCI* **62**, 957-974.
- Gilman, J.P.W. (1962). Metal carcinogenesis. II. A study on the carcinogenic activity of cobalt, copper, iron, and nickel compounds. *Cancer Res.* **22**, 158-162.
- Gregus, Z., and Klaassen, C.D. (1986). Disposition of metals in rats: A comparative study of fecal, urinary, and biliary excretion and tissue distribution of eighteen metals. *Toxicol. Appl. Pharmacol.* **85**, 24-38.
- Grice, H.C., Goodman, T., Munro, I.C., Wiberg, G.S., and Morrison, A.B. (1969). Myocardial toxicity of cobalt in the rat. *Ann. N. Y. Acad. Sci.* **156**, 189-194.
- Hamilton, E.I. (1994). The geobiochemistry of cobalt. *Sci. Total Environ.* **150**, 7-39.
- Hamilton-Koch, W., Snyder, R.D., and Lavelle, J.M. (1986). Metal-induced DNA damage and repair in human diploid fibroblasts and Chinese hamster ovary cells. *Chem. Biol. Interact.* **59**, 17-28.
- Hammond, P.B., and Beliles, R.P. (1980). Metals. In *Casarett and Doull's Toxicology*, 2nd ed. (J. Doull, C.D. Klaassen, and M.O. Amdur, Eds.), pp. 442-443. Macmillan Publishing Co., New York.
- Harding, H.E. (1950). Notes on the toxicology of cobalt metal. *Br. J. Ind. Med.* **7**, 76-78.

Hartwig, A., Kasten, U., Boakye-Dankwa, K., Schlepegrell, R., and Beyersmann, D. (1990). Uptake and genotoxicity of micromolar concentrations of cobalt chloride in mammalian cells. *Toxicol. Environ. Chem.* **28**, 205-215.

Hartwig, A., Snyder, R.D., Schlepegrell, R., and Beyersmann, D. (1991). Modulation by Co(II) of UV-induced DNA repair, mutagenesis and sister-chromatid exchanges in mammalian cells. *Mutat. Res.* **248**, 177-185.

Haseman, J.K. (1984). Statistical issues in the design, analysis and interpretation of animal carcinogenicity studies. *Environ. Health Perspect.* **58**, 385-392.

Heath, J.C. (1956). The production of malignant tumours by cobalt in the rat. *Br. J. Cancer* **10**, 668-673.

Heath, J.C. (1960). The histogenesis of malignant tumours induced by cobalt in the rat. *Br. J. Cancer* **14**, 478-482.

Heath, J.C., and Webb, M. (1967). Content and intracellular distribution of the inducing metal in the primary rhabdomyosarcomata induced in the rat by cobalt, nickel and cadmium. *Br. J. Cancer* **21**, 768-779.

Hogstedt, C., and Alexandersson, R. (1990). Mortality among hard metal workers [in German, English summary]. *Arbete och Hälsa* **21**, 1-26.

Hollander, M., and Wolfe, D.A. (1973). *Non-parametric Statistical Methods*, pp. 120-123. John Wiley and Sons, New York.

Ichikawa, Y., Kusaka, Y., and Goto, S. (1985). Biological monitoring of cobalt exposure, based on cobalt concentrations in blood and urine. *Int. Arch. Occup. Environ. Health* **55**, 269-276.

International Agency for Research on Cancer (IARC) (1991). IARC Monographs on the Evaluation of Carcinogenic Risks to Humans. Chlorinated Drinkingwater; Chlorination By-products; Some Other Halogenated Compounds; Cobalt and Cobalt Compounds, Vol. 52. IARC, Lyon, France.

International Agency for Research on Cancer (IARC) (1992). IARC Monographs on the Evaluation of Carcinogenic Risks to Humans. Occupational Exposures to Mists and Vapours from Strong Inorganic Acids; and Other Industrial Chemicals, Vol. 54. IARC, Lyon, France.

Jacobziner, H., and Raybin, H.W. (1961). Poison control. Accidental cobalt poisoning. *Arch. Pediatr.* **78**, 200-205.

Jasmin, G. (1974). Anaphylactoid edema induced in rats by nickel and cobalt salts. *Proc. Soc. Exp. Biol. Med.* **147**, 289-292.

Jennette, K.W. (1981). The role of metals in carcinogenesis: Biochemistry and metabolism. *Environ. Health Perspect.* **40**, 233-252.

Jensen, A.A., and Tüchsen, F. (1990). Cobalt exposure and cancer risk. *Crit. Rev. Toxicol.* **20**, 427-437.

Johansson, A., Curstedt, T., Robertson, B., and Camner, P. (1984). Lung morphology and phospholipids after experimental inhalation of soluble cadmium, copper, and cobalt. *Environ. Res.* **34**, 295-309.

Johansson, A., Lundborg, M., Wiernik, A., Jarstrand, C., and Camner, P. (1986). Rabbit alveolar macrophages after long-term inhalation of soluble cobalt. *Environ. Res.* **41**, 488-496.

Kaplan, E.L., and Meier, P. (1958). Nonparametric estimation from incomplete observations. *J. Am. Stat. Assoc.* **53**, 457-481.

Kasirsky, G., Sherman, W.T., Gautieri, R.F., and Mann, D.E., Jr. (1969). Cobalt-cortisone interrelationships in the induction and inhibition of cleft palate in mice. *J. Pharm. Sci.* **58**, 766-767.

Kazantzis, G. (1981). Role of cobalt, iron, lead, manganese, mercury, platinum, selenium, and titanium in carcinogenesis. *Environ. Health Perspect.* **40**, 143-161.

Kerfoot, E.J., Fredrick, W.G., and Domeier, E. (1975). Cobalt metal inhalation studies on miniature swine. *Am. Ind. Hyg. Assoc. J.* **36**, 17-25.

Kichina, M.M. (1974). Cobalt and titanium levels in animals under the influence of cobalt sulfate. *Sb. Rab. Leningr. Vet. Inst.* **38**, 83-87.

Korman, E.F., Ward, J.F., and Myers, L.S. (1978). Development of toxicology of energy-related pollutants. *DOE Symposium Series* **47**, 383-395.

Krasovskii, G.N., and Fridlyand, S.A. (1971). Experimental data for the validation of the maximum permissible concentration of cobalt in water bodies. *Hyg. Sanit.* **36**, 277-279.

Lasfargues, G., Wild, P., Moulin, J.J., Hammon, B., Rosmorduc, B., du Noyer, C.R., Lavandier, M., and Moline, J. (1994). Lung cancer mortality in a French cohort of hard-metal workers. *Am. J. Ind. Med.* **26**, 585-595.

Llobet, J.M., Domingo, J.L., and Corbella, J. (1986). Comparison of the effectiveness of several chelators after single administration on the toxicity, excretion and distribution of cobalt. *Arch. Toxicol.* **58**, 278-281.

McConnell, E.E., Solleveld, H.A., Swenberg, J.A., and Boorman, G.A. (1986). Guidelines for combining neoplasms for evaluation of rodent carcinogenesis studies. *JNCI* **76**, 283-289.

McKee, G.K. (1971). Carcinogenic properties of wear particles from prostheses made in cobalt-chromium alloy. *Lancet* **1**, 750.

McKnight, B., and Crowley, J. (1984). Tests for differences in tumor incidence based on animal carcinogenesis experiments. *J. Am. Stat. Assoc.* **79**, 639-648.

McLean, J.R., McWilliams, R.S., Kaplan, J.G., and Birnboim, H.C. (1982). Rapid detection of DNA strand breaks in human peripheral blood cells and animal organs following treatment with physical and chemical agents. In *Progress in Mutation Research: Chemical Mutagenesis, Human Population Monitoring and Genetic Risk Assessment* (K.C. Bora, G.R. Douglas, and E.R. Nestmann, Eds.), Vol. 3, pp. 137-141. Elsevier Biomedical Press, Amsterdam.

Maines, M.D., and Kappas, A. (1976). Studies on the mechanism of induction of haem oxygenase by cobalt and other metal ions. *Biochem. J.* **154**, 125-131.

Malarkey, D.E., Ton, T.-V., Hailey, J.R., and Devereux, T.R. (1997). A PCR-RFLP method for the detection of *Helicobacter hepaticus* in frozen or fixed liver from $B6C3F_1$ mice. *Toxicol. Pathol.* **25**, 606-612.

Maronpot, R.R., and Boorman, G.A. (1982). Interpretation of rodent hepatocellular proliferative alterations and hepatocellular tumors in chemical safety assessment. *Toxicol. Pathol.* **10**, 71-80.

The Merck Index (1983). 10th ed. (M. Windholz, Ed.), p. 347. Merck and Company, Rahway, NJ.

The Merck Index (1989). 11th ed. (S. Budavari, Ed.), p. 2439. Merck and Company, Rahway, NJ.

Miller, J.A., and Miller, E.C. (1977). Ultimate chemical carcinogens as reactive mutagenic electrophiles. In *Origins of Human Cancer* (H.H. Hiatt, J.D. Watson, and J.A. Winsten, Eds.), pp. 605-627. Cold Spring Harbor Laboratory, Cold Spring Harbor, NY.

Miller, M.E., Howard, D., Stohlman, F., Jr., and Flanagan, P. (1974). Mechanism of erythropoietin production by cobaltous chloride. *Blood* **44**, 339-346.

Mitala, J.J., Mann, D.E., Jr., and Gautieri, R.F. (1978). Influence of cobalt (dietary), cobalamins, and inorganic cobalt salts on phenytoin- and cortisone-induced teratogenesis in mice. *J. Pharm. Sci.* **67**, 377-380.

Mollenhauer, H.H., Corrier, D.E., Clark, D.E., Hare, M.F., and Elissalde, M.H. (1985). Effects of dietary cobalt on testicular structure. *Virchows Arch. Cell Pathol.* **49**, 241-248.

Morgan, G.B., Ozolins, G., and Tabor, E.C. (1970). Air pollution surveillance systems. *Science* **170**, 289-296.

Morin, Y., and Daniel, P. (1967). Quebec beer-drinkers' cardiomyopathy: Etiological considerations. *Can. Med. Assoc. J.* **97**, 926-928.

Morita, H., Umeda, M., and Ogawa, H.I. (1991). Mutagenicity of various chemicals including nickel and cobalt compounds in cultured mouse FM3A cells. *Mutat. Res.* **261**, 131-137.

Morrow, P.E., Muhle, H., and Mermelstein, R. (1991). Chronic inhalation study findings as a basis for proposing a new occupational dust exposure limit. *J. Am. Coll. Toxicol.* **10**, 279-290.

Moulin, J.J., Wild, P., Mur, J.M., Fournier Betz, M., and Mercier-Gallay, M. (1993). A mortality study of cobalt production workers: An extension of the follow-up. *Am. J. Ind. Med.* **23**, 281-288.

Mur, J.M., Moulin, J.J., Charruyer-Seinerra, M.P., and Lafitte, J. (1987). A cohort mortality study among cobalt and sodium workers in an electrochemical plant. *Am. J. Ind. Med.* **11**, 75-81.

Murdock, H.R., Jr. (1959). Studies on the pharmacology of cobalt chloride. *J. Am. Pharm. Assoc.* **48**, 140-142.

National Cancer Institute (NCI) (1976). Guidelines for Carcinogen Bioassay in Small Rodents. Technical Report Series No. 1. NIH Publication No. 76-801. U.S. Department of Health, Education, and Welfare, Public Health Service, National Institutes of Health, Bethesda, MD.

National Institute for Occupational Safety and Health (NIOSH) (1981). Criteria for Controlling Occupational Exposure to Cobalt. Occupational Hazard Assessment. DHHS (NIOSH) Publication No. 82-107. U.S. Department of Health and Human Services, National Institute for Occupational Safety and Health, Washington, DC.

National Institutes of Health (NIH) (1978). Open Formula Rat and Mouse Ration (NIH-07). Specification NIH-11-1335. U.S. Department of Health, Education, and Welfare, Public Health Service, National Institutes of Health, Bethesda, MD.

National Research Council (NRC) (1977). Drinking Water and Health. National Academy of Sciences, Washington, DC.

National Toxicology Program (NTP) (1991). Toxicity Studies of Cobalt Sulfate Heptahydrate (CAS No. 10026-24-1) in F344/N Rats and B63C3F₁ Mice (Inhalation Studies). Toxicity Study Report Series No. 5. NIH Publication No. 91-3124. U.S. Department of Health and Human Services, Public Health Service, National Institutes of Health, Research Triangle Park, NC.

National Toxicology Program (NTP) (1993). Toxicology and Carcinogenesis Studies of Talc (CAS No. 14807-96-6) in F344/N Rats and B6C3F₁ Mice (Inhalation Studies). Technical Report Series No. 421. NIH Publication No. 93-3152. U.S. Department of Health and Human Services, Public Health Service, National Institutes of Health, Research Triangle Park, NC.

National Toxicology Program (NTP) (1994). Toxicology and Carcinogenesis Studies of Ozone (CAS No. 10028-15-6/64091-91-4) in F344/N Rats and B6C3F₁ Mice (Inhalation Studies). Technical Report Series No. 440. NIH Publication No. 95-3371. U.S. Department of Health and Human Services, Public Health Service, National Institutes of Health, Research Triangle Park, NC.

National Toxicology Program (NTP) (1996a). Toxicology and Carcinogenesis Studies of Nickel Oxide (CAS No. 1313-99-1) in F344/N Rats and B6C3F₁ Mice (Inhalation Studies). Technical Report Series No. 451. NIH Publication No. 96-3367. U.S. Department of Health and Human Services, Public Health Service, National Institutes of Health, Research Triangle Park, NC.

National Toxicology Program (NTP) (1996b). Toxicology and Carcinogenesis Studies of Nickel Subsulfide (CAS No. 12035-72-2) in F344/N Rats and B6C3F₁ Mice (Inhalation Studies). Technical Report Series No. 453. NIH Publication No. 96-3369. U.S. Department of Health and Human Services, Public Health Service, National Institutes of Health, Research Triangle Park, NC.

National Toxicology Program (NTP) (1996c). Toxicology and Carcinogenesis Studies of Nickel Sulfate Hexahydrate (CAS No. 10101-97-0) in F344/N Rats and $B6C3F_1$ Mice (Inhalation Studies). Technical Report Series No. 454. NIH Publication No. 96-3370. U.S. Department of Health and Human Services, Public Health Service, National Institutes of Health, Research Triangle Park, NC.

Ogawa, H.I., Shibahara, T., Iwata, H., Okada, T., Tsuruta, S., Kakimoto, K., Sakata, K., Kato, Y., Ryo, H., Itoh, T., and Fujikawa, K. (1994). Genotoxic activities in vivo of cobaltous chloride and other metal chlorides as assayed in the Drosophila wing spot test. *Mutat. Res.* **320**, 133-140.

Paley, K.R., Sobel, E.S., and Yalow, R.S. (1958). Effect of oral and intravenous cobaltous chloride on thyroid function. *J. Clin. Endocrinol. Metab.* **18**, 850-859.

Paternain, J.L., Domingo, J.L., and Corbella, J. (1988). Developmental toxicity of cobalt in the rat. *J. Toxicol. Environ. Health* **24**, 193-200.

Pedigo, N.G., George, W.J., and Anderson, M.B. (1988). Effects of acute and chronic exposure to cobalt on male reproduction in mice. *Reprod. Toxicol.* **2**, 45-53.

Phillips, C.E. (1980). Intracellularly injected cobaltous ions accumulate at synaptic densities. *Science* **207**, 1477-1479.

Popov, L.N. (1977). Izuchenie vliianiia malykh konsentratsii aeorosolia metallicheskogo kobal'ta na organizm zhivotnykh v gigiencheskom eksperimente. *Gig. Sanit.* **4**, 97-98.

Sabbioni, E., Minoia, C., Pietra, R., Mosconi, G., Forni, A., and Scansetti, G. (1994). Metal determinations in biological specimens of diseased and non-diseased hard metal workers. *Sci. Total Environ.* **150**, 41-54.

Scansetti, G., Botta, G.C., Spinelli, P., Reviglione, L., and Ponzetti, C. (1994). Absorption and excretion of cobalt in the hard metal industry. *Sci. Total Environ.* **150**, 141-144.

Sederholm, T., Kouvalainen, K., and Lamberg, B.A. (1968). Cobalt-induced hypothyroidism and polycythemia in lipoid nephrosis. *Acta Med. Scand.* **184**, 301-306.

Seidenberg, J.M., Anderson, D.G., and Becker, R.A. (1986). Validation of an in vivo developmental toxicity screen in the mouse. *Teratog. Carcinog. Mutagen.* **6**, 361-374.

Shabaan, A.A., Marks, V., Lancaster, M.C., and Dufeu, G.N. (1977). Fibrosarcomas induced by cobalt chloride (CoCl₂) in rats. *Lab. Anim.* **11**, 43-46.

Shi, X., Dalal, N.S., and Kasprzak, K.S. (1993). Generation of free radicals from model lipid hydroperoxides and H_2O_2 by Co(II) in the presence of cysteinyl and histidyl chelators. *Chem. Res. Toxicol.* **6.** 277-283.

- Sinclair, P.R., Sinclair, J.F., Bonkowsky, H.L., Gibbs, A.H., and De Matteis, F. (1982). Formation of cobalt protoporphyrin by chicken hepatocytes in culture. Relationship to decrease of 5-aminolaevulinate synthase caused by cobalt. *Biochem. Pharmacol.* **31**, 993-999.
- Smith, I.C., and Carson, B.L., Eds. (1981). *Cobalt. Trace Metals in the Environment*, Vol. 6. Ann Arbor Science Publishers, Ann Arbor, MI.
- Smith, R.P. (1980). Toxic responses of the blood. In *Casarett and Doull's Toxicology*, 2nd ed. (J. Doull, C.D. Klaassen, and M.O. Amdur, Eds.), pp. 311-331. Macmillan Publishing Co., New York.
- Smith, T., Edmonds, C.J., and Barnaby, C.F. (1972). Absorption and retention of cobalt in man by whole-body counting. *Health Phys.* **22**, 359-367.
- Speijers, G.J., Krajnc, E.I., Berkvens, J.M., and van Logten, M.J. (1982). Acute oral toxicity of inorganic cobalt compounds in rats. *Food Chem. Toxicol.* **20**, 311-314.
- Stelzer, K.J., and Klaassen, C.D. (1985). Effect of cobalt on biliary excretion of bilirubin and glutathione. *J. Toxicol. Environ. Health* **15**, 813-822.
- Steinhoff, D., and Mohr, U. (1991). On the question of a carcinogenic action of cobalt-containing compounds. *Exp. Pathol.* **41**, 169-174.
- Straus, D.S. (1981). Somatic mutation, cellular differentiation, and cancer causation. *JNCI* **67**, 233-241.
- Swennen, B., Buchet, J.-P., Stánescu, D., Lison, D., and Lauwerys, R. (1993). Epidemiological survey of workers exposed to cobalt oxides, cobalt salts, and cobalt metal. *Br. J. Ind. Med.* **50**, 835-842.
- Tarone, R.E. (1975). Tests for trend in life table analysis. *Biometrika* **62**, 679-682.

- Taylor, A., and Marks, V. (1978). Cobalt: A review. *J. Hum. Nutr.* **32**, 165-177.
- Telib, M. (1972). Effects of cobaltous chloride in laboratory animals: I. The histological and electron microscopical changes in the islets of rabbits. *Endokrinologie* **60**, 81-102.
- Tennant, R.W., Margolin, B.H., Shelby, M.D., Zeiger, E., Haseman, J.K., Spalding, J., Caspary, W., Resnick, M., Stasiewicz, S., Anderson, B., and Minor, R. (1987). Prediction of chemical carcinogenicity in rodents from *in vitro* genetic toxicity assays. *Science* **236**, 933-941.
- Tephly, T.R., and Hibbeln, P. (1971). The effect of cobalt chloride administration on the synthesis of hepatic microsomal cytochrome P-450. *Biochem. Biophys. Res. Commun.* **42**, 589-595.
- U.S. Department of Health and Human Services (USDHHS) (1992). Toxicological Profile for Cobalt. U.S. Department of Health and Human Services, Public Health Service, Agency for Toxic Substances and Disease Registry.
- Ward, J.M., Fox, J.G., Anver, M.R., Haines, D.C., George, C.V., Collins, M.J., Jr., Gorelick, P.L., Nagashima, K.., Gonda, M.A., Gilden, R.V., Tully, J.G., Russell, R.J., Benveniste, R.E., Paster, B.J., Dewhirst, F.E., Donovan, J.C., Anderson, L.M., and Rice, J.M. (1994). Chronic active hepatitis and associated liver tumors in mice caused by a persistent bacterial infection with a novel *Helicobacter* species. *J. Natl. Cancer Inst.* **86**, 1222-1227.
- Webb, M., Heath, J.C., and Hopkins, T. (1972). Intranuclear distribution of the inducing metal in primary rhabdomyosarcomata induced in the rat by nickel, cobalt, and cadmium. *Br. J. Cancer* **26**, 274-278.
- Wehner, A.P., Busch, R.H., Olson, R.J., and Craig, D.K. (1977). Chronic inhalation of cobalt oxide and cigarette smoke by hamsters. *Am. Ind. Hyg. Assoc. J.* **38**, 338-346.

Zeiger, E., Haseman, J.K., Shelby, M.D., Margolin, B.H., and Tennant, R.W. (1990). Evaluation of four in vitro genetic toxicity tests for predicting rodent carcinogenicity: Confirmation of earlier results with 41 additional chemicals. *Environ. Mol. Mutagen.* **16** (Suppl. 18), 1-14.

Zeiger, E., Anderson, B., Haworth, S., Lawlor, T., and Mortelmans, K. (1992). Salmonella mutagenicity tests: V. Results from the testing of 311 chemicals. *Environ. Mol. Mutagen.* **19** (Suppl. 21), 2-141.

APPENDIX A SUMMARY OF LESIONS IN MALE RATS IN THE 2-YEAR INHALATION STUDY OF COBALT SULFATE HEPTAHYDRATE

| TABLE A1 | Summary of the Incidence of Neoplasms in Male Rats | |
|-----------|--|-----|
| | in the 2-Year Inhalation Study of Cobalt Sulfate Heptahydrate | 64 |
| TABLE A2 | Individual Animal Tumor Pathology of Male Rats | |
| | in the 2-Year Inhalation Study of Cobalt Sulfate Heptahydrate | 68 |
| TABLE A3 | Statistical Analysis of Primary Neoplasms in Male Rats | |
| | in the 2-Year Inhalation Study of Cobalt Sulfate Heptahydrate | 92 |
| TABLE A4a | Historical Incidence of Alveolar/bronchiolar Neoplasms | |
| | in Chamber Control Male F344/N Rats | 99 |
| TABLE A4b | Historical Incidence of Neoplasms of the Adrenal Medulla | |
| | in Chamber Control Male F344/N Rats | 99 |
| TABLE A5 | Summary of the Incidence of Nonneoplastic Lesions in Male Rats | |
| | in the 2-Year Inhalation Study of Cobalt Sulfate Heptahydrate | 100 |

TABLE A1
Summary of the Incidence of Neoplasms in Male Rats in the 2-Year Inhalation Study of Cobalt Sulfate Heptahydrate^a

| | Chamber Control | 0.3 mg/m ³ | 1.0 mg/m ³ | 3.0 mg/m ³ |
|--|------------------------|-----------------------|-----------------------|-----------------------|
| Disposition Summary | | | | |
| Animals initially in study | 50 | 50 | 50 | 50 |
| Early deaths | | | | |
| Moribund | 30 | 34 | 26 | 34 |
| Natural deaths | 3 | 1 | 3 | 1 |
| Survivors | | | | |
| Terminal sacrifice | 17 | 15 | 21 | 15 |
| Animals examined microscopically | 50 | 50 | 50 | 50 |
| Alimentary System | | | | |
| Intestine large, colon | (49) | (50) | (49) | (49) |
| Intestine large, cecum | (48) | (49) | (48) | (49) |
| Intestine small, duodenum | (50) | (50) | (48) | (49) |
| Intestine small, jejunum | (49) | (49) | (47) | (49) |
| Intestine small, ileum | (50) | (49) | (47) | (48) |
| Liver | (50) | (50) | (48) | (50) |
| Carcinoma, metastatic, seminal vesicle | (30) | 1 (2%) | (40) | (30) |
| Hepatocellular carcinoma | | 1 (2%) | | |
| Hepatocellular adenoma | 1 (2%) | 1 (270) | 1 (2%) | 1 (2%) |
| Sarcoma, metastatic, uncertain primary site | | 1 (2%) | 1 (270) | 1 (270) |
| Mesentery | (21) | (14) | (11) | (14) |
| Carcinoma, metastatic, seminal vesicle | (21) | 1 (7%) | (11) | (14) |
| Sarcoma, metastatic, uncertain primary site | <u>.</u> | 1 (7%) | | |
| Fat, lipoma | | 1 (770) | 1 (9%) | |
| Pancreas | (50) | (50) | (48) | (50) |
| Adenoma | (30) | (30) | 1 (2%) | 1 (2%) |
| Carcinoma | | | 1 (2%) | 1 (270) |
| Carcinoma, metastatic, seminal vesicle | | 1 (2%) | 1 (270) | |
| Mixed tumor malignant | | 1 (270) | | 1 (2%) |
| Sarcoma, metastatic, uncertain primary site | | 1 (2%) | | 1 (270) |
| Salivary glands | (50) | (50) | (50) | (50) |
| Stomach, forestomach | (50) | (50) | (49) | (50) |
| Stomach, glandular | (50) | (50) | (48) | (50) |
| Schwannoma malignant | (30) | (30) | (40) | 1 (2%) |
| - Son wannoma mangnana | | | | 1 (2/0) |
| Cardiovascular System | | | | |
| Heart | (50) | (50) | (50) | (50) |
| Carcinoma, metastatic, seminal vesicle | | 1 (2%) | | |
| Endocrine System | | | | |
| Adrenal cortex | (50) | (50) | (48) | (50) |
| Adenoma | (30) | (30) | 1 (2%) | 1 (2%) |
| Carcinoma | | 1 (2%) | 1 (2%) | 1 (2/0) |
| Adrenal medulla | (50) | (50) | (49) | (50) |
| Pheochromocytoma malignant | (30) | 2 (4%) | 2 (4%) | 2 (4%) |
| Pheochromocytoma complex | 1 (2%) | ۵ (۲/0) | 1 (2%) | ۵ (۲/۵) |
| Pheochromocytoma complex Pheochromocytoma benign | 13 (26%) | 15 (30%) | 17 (35%) | 15 (30%) |
| Bilateral, pheochromocytoma benign | 1 (2%) | 4 (8%) | 6 (12%) | 5 (10%) |
| materal, pheochromocytoma beingii | 1 (2/0) | 4 (0/0) | 0 (12/0) | J (10/0) |

TABLE A1
Summary of the Incidence of Neoplasms in Male Rats in the 2-Year Inhalation Study of Cobalt Sulfate Heptahydrate

| | Chamber Control | 0.3 mg/m ³ | 1.0 mg/m ³ | 3.0 mg/m ³ |
|---|------------------------|-----------------------|-----------------------|-----------------------|
| Endocrine System (continued) | | | | |
| Islets, pancreatic | (50) | (50) | (48) | (50) |
| Adenoma | 1 (2%) | 4 (8%) | 5 (10%) | 5 (10%) |
| Adenoma, multiple | 1 (2%) | 1 (2%) | | |
| Carcinoma | 3 (6%) | 4 (8%) | 4 (8%) | 7 (14%) |
| Pituitary gland | (49) | (49) | (50) | (49) |
| Pars distalis, adenoma | 43 (88%) (49) | 40 (82%) (50) | 42 (84%) (48) | 41 (84%) (50) |
| Fhyroid gland Bilateral, C-cell, adenoma | (49) | (30) | (46) | 1 (2%) |
| C-cell, adenoma | 4 (8%) | 2 (4%) | 3 (6%) | 3 (6%) |
| C-cell, carcinoma | 3 (6%) | 3 (6%) | 4 (8%) | 3 (6%) |
| Follicular cell, adenoma | (0.0) | 1 (2%) | - (0.0) | 1 (2%) |
| Follicular cell, carcinoma | 1 (2%) | 2 (4%) | | |
| General Body System | | | | |
| Peritoneum | | (2) | (1) | (1) |
| Sarcoma, metastatic, uncertain primary site | | 1 (50%) | () | \ / |
| | | | | |
| Genital System Epididymis | (50) | (50) | (50) | (50) |
| Preputial gland | (50) | (50) | (49) | (50) |
| Adenoma | | | 1 (2%) | 1 (2%) |
| Carcinoma | 2 (4%) | 2 (4%) | | 3 (6%) |
| Bilateral, adenoma | | | 1 (2%) | |
| Bilateral, carcinoma | 1 (2%) | () | | () |
| Prostate | (50) | (50) | (49) | (50) |
| Adenoma Seminal vesicle | 1 (2%) | 2 (4%) | 4 (8%) | 1 (2%) |
| Carcinoma | (50) | (50) 1 (2%) | (49) | (49) |
| Sarcoma, metastatic, uncertain primary site | | 1 (2%) | | |
| Sestes | (50) | (50) | (50) | (50) |
| Bilateral, interstitial cell, adenoma | 26 (52%) | 18 (36%) | 26 (52%) | 19 (38%) |
| Interstitial cell, adenoma | 9 (18%) | 13 (26%) | 7 (14%) | 10 (20%) |
| Hematopoietic System | | | | |
| Bone marrow | (50) | (50) | (48) | (50) |
| Lymph node | (8) | (9) | (9) | (9) |
| ymph node, bronchial | (45) | (30) | (41) | (49) |
| Lymph node, mandibular | (46) | (47) | (47) | (49) |
| Lymph node, mesenteric | (50) | (50) | (48) | (50) |
| ymph node, mediastinal Carcinoma, metastatic, seminal vesicle | (47) | (46) 1 (2%) | (44) | (49) |
| pleen | (50) | (50) | (49) | (50) |
| Carcinoma, metastatic, seminal vesicle | (00) | 1 (2%) | (10) | (00) |
| Fibroma | 1 (2%) | - (3/0) | | |
| Sarcoma, metastatic, uncertain primary site | | 1 (2%) | | |
| Thymus | (45) | (42) | (47) | (48) |
| Thymoma benign | | | 1 (2%) | |

TABLE A1
Summary of the Incidence of Neoplasms in Male Rats in the 2-Year Inhalation Study of Cobalt Sulfate Heptahydrate

| C | hamber Control | 0.3 mg/m ³ | 1.0 mg/m ³ | 3.0 mg/m ³ |
|--|-----------------|-----------------------|-----------------------|-----------------------|
| Integumentary System | | | | |
| Mammary gland | (30) | (34) | (36) | (38) |
| Fibroadenoma | 3 (10%) | 1 (3%) | 2 (6%) | 3 (8%) |
| Fibroadenoma, multiple | | | | 1 (3%) |
| Skin | (50) | (48) | (50) | (50) |
| Basal cell adenoma | 2 (4%) | | | 4 (00/) |
| Basal cell carcinoma | 0 (40/) | r (100/) | | 1 (2%) |
| Keratoacanthoma | 2 (4%) | 5 (10%) | | 2 (4%) |
| Keratoacanthoma, multiple | | 1 (90/) | | 1 (2%) |
| Sarcoma, metastatic, uncertain primary site Squamous cell papilloma | | 1 (2%) | | 1 (2%) |
| Sebaceous gland, adenoma | 1 (2%) | 1 (2%) | | 1 (2/8) |
| Subcutaneous tissue, fibroma | 1 (2/0) | 1 (2%) | 2 (4%) | 2 (4%) |
| Subcutaneous tissue, fibrosarcoma | | 2 (4%) | 1 (2%) | 2 (4%) |
| Subcutaneous tissue, lipoma | | 1 (2%) | 1 (2%) | 1 (2%) |
| Subcutaneous tissue, sarcoma | | 1 (270) | 1 (270) | 1 (2%) |
| Subcutaneous tissue, schwannoma malignant | 1 (2%) | | | 1 (270) |
| Musculoskeletal System | | | | |
| Bone | (50) | (50) | (50) | (50) |
| Chordoma | 1 (2%) | 1 (2%) | (00) | (55) |
| Osteosarcoma | - () | 3 (6%) | | |
| Skeletal muscle | | (2) | (1) | (1) |
| Carcinoma, metastatic, seminal vesicle | | 1 (50%) | . , | ` ' |
| Sarcoma | | | | 1 (100%) |
| Sarcoma, metastatic, uncertain primary site | | 1 (50%) | | |
| Nervous System | | | | |
| Brain | (50) | (50) | (50) | (50) |
| Astrocytoma malignant | 1 (2%) | | 1 (2%) | |
| Spinal cord | | | (1) | |
| Respiratory System | | | | |
| Larynx | (50) | (49) | (48) | (50) |
| Lung | (50) | (50) | (48) | (50) |
| Alveolar/bronchiolar adenoma | 1 (2%) | 4 (8%) | 1 (2%) | 5 (10%) |
| Alveolar/bronchiolar adenoma, multiple | | | o (== :) | 1 (2%) |
| Alveolar/bronchiolar carcinoma | | 4 (0-1) | 3 (6%) | 1 (2%) |
| Carcinoma, metastatic, seminal vesicle | 4 (00.1) | 1 (2%) | | |
| Chordoma, metastatic, bone | 1 (2%) | 1 (00/) | | |
| Osteosarcoma, metastatic, bone | | 1 (2%) | | 1 (00/) |
| Sarcoma, metastatic, skeletal muscle | (50) | (50) | (40) | 1 (2%) |
| Nose Nasopharyngeal duct, squamous cell carcinom | (50) | (50) | (49) | (50) |
| Nasopnaryngeai duct, squamous ceii carcinom Pleura | 1a (1) | | | 1 (2%) |
| rieura Frachea | (50) | (50) | (48) | (50) |
| Taciica | (30) | (30) | (40) | (30) |
| Special Senses System | (1) | | | (9) |
| Zymbal's gland Carcinoma | (1) 1 (100%) | | | (2) 2 (100%) |
| | 1 111111961 | | | 2 (100%) |

TABLE A1 Summary of the Incidence of Neoplasms in Male Rats in the 2-Year Inhalation Study of Cobalt Sulfate Heptahydrate

| | Chamber Control | 0.3 mg/m ³ | 1.0 mg/m ³ | 3.0 mg/m ³ |
|---|------------------------|-----------------------|-----------------------|-----------------------|
| Urinary System | | | | |
| Kidney | (50) | (50) | (48) | (50) |
| Sarcoma, metastatic, uncertain primary site | | 1 (2%) | | |
| Renal tubule, adenoma | 1 (2%) | (#0) | 1 (2%) | (70) |
| Urinary bladder | (50) | (50) | (48) | (50) |
| Systemic Lesions | | | | |
| Multiple organs ^b | (50) | (50) | (50) | (50) |
| Leukemia mononuclear | 30 (60%) | 32 (64%) | 29 (58%) | 28 (56%) |
| Mesothelioma malignant | 3 (6%) | 2 (4%) | 2 (4%) | 2 (4%) |
| Neoplasm Summary | | | | |
| Total animals with primary neoplasms ^c | 50 | 50 | 50 | 50 |
| Total primary neoplasms | 159 | 169 | 173 | 178 |
| Total animals with benign neoplasms | 48 | 46 | 47 | 48 |
| Total benign neoplasms | 111 | 113 | 124 | 122 |
| Total animals with malignant neoplasms | 38 | 41 | 35 | 38 |
| Total malignant neoplasms | 48 | 56 | 49 | 56 |
| Total animals with metastatic neoplasms | 1 | 3 | | 1 |
| Total metastatic neoplasms | 1 | 18 | | 1 |
| Total animals with malignant neoplasms | | | | |
| of uncertain primary site | | 1 | | |

Number of animals examined microscopically at the site and the number of animals with neoplasm Number of animals with any tissue examined microscopically Primary neoplasms: all neoplasms except metastatic neoplasms

TABLE A2 Individual Animal Tumor Pathology of Male Rats in the 2-Year Inhalation Study of Cobalt Sulfate Heptahydrate: **Chamber Control**

| Chamber Control | | | | | | | | | | | | | | | | | | | | | | | | | | |
|------------------------------------|-------------|-------------|-------------|-------------|-------------|-------------|-------------|-------------|-------------|-------------|-------------|-------------|-------------|-------------|-------------|-------------|-------------|-------------|-------------|-------------|-------------|-------------|-------------|-------------|-------------|-----|
| Number of Days on Study | 4 3 5 | 4 5 3 | 5 2 6 | 5 2 6 | 5 2 7 | 5 3 4 | 5 4 8 | 5 6 8 | 5 7 6 | 5 7 9 | 5 8 2 | 5 8 9 | 5 9 3 | 0 | | 6 0 3 | 6 0 5 | 6 1 0 | 6 1 0 | 6 1 0 | 6 1 9 | 6 3 1 | 6 3 2 | 6 4 3 | 6 4 5 | |
| Carcass ID Number | 0 2 2 | 0 1 5 | 0 4 4 | 0 4 5 | 0 1 6 | 0 1 4 | 0 3 3 | 0 3 8 | 0 4 8 | 0 3 7 | 0 0 4 | 0 1 2 | 0 4 7 | 0 2 1 | 0 4 1 | 0 2 4 | 0 4 9 | 0 2 9 | 0 3 6 | 0 4 6 | 0 3 5 | 0 0 3 | 0 1 7 | 0 4 3 | 3 | |
| Alimentary System | | | | | | | | | | | | | | | | | | | | | | | | | | |
| Esophagus | + | + | + | + | + | + | + | + | + | + | + | + | + | + | + | + | + | + | + | + | + | + | + | + | + | |
| Intestine large, colon | + | + | + | + | + | + | + | + | + | + | + | + | + | + | + | + | + | + | + | Α | + | + | + | + | + | |
| Intestine large, rectum | + | Α | + | + | + | + | + | + | M | + | + | + | + | + | + | + | + | + | + | Α | + | + | + | + | + | |
| Intestine large, cecum | + | Α | + | + | + | + | + | + | + | + | + | + | + | + | + | + | + | + | + | Α | + | + | + | + | + | |
| Intestine small, duodenum | + | + | + | + | + | + | + | + | + | + | + | + | + | + | + | + | + | + | + | + | + | + | + | + | + | |
| Intestine small, jejunum | + | Α | + | + | + | + | + | + | + | + | + | + | + | + | + | + | + | + | + | + | + | + | + | + | + | |
| Intestine small, ileum | + | + | + | + | + | + | + | + | + | + | + | + | + | + | + | + | + | + | + | + | + | + | + | + | + | |
| Liver | + | + | + | + | + | + | + | + | + | + | + | + | + | + | + | + | + | + | + | + | + | + | + | + | + | |
| Hepatocellular adenoma | | | | | | | | | | | | | | | | | | | | | | | | | | |
| Mesentery | | + | + | + | | | | + | + | + | + | | + | | | | + | + | + | + | | | | | | |
| Pancreas | + | + | + | + | + | + | + | + | + | + | + | + | + | + | + | + | + | + | + | + | + | + | + | + | + | |
| Salivary glands | + | + | + | + | + | + | + | + | + | + | + | + | + | + | + | + | + | + | + | + | + | + | + | + | + | |
| Stomach, forestomach | + | + | + | + | + | + | + | + | + | + | + | + | + | + | + | + | + | + | + | + | + | + | + | + | + | |
| Stomach, glandular | + | + | + | + | + | + | + | + | + | + | + | + | + | + | + | + | + | + | + | + | + | + | + | + | + | |
| Tongue | | | | | | | | | | | | | | | | | | | | | | | | | | |
| Cardiovascular System Heart | + | + | + | + | + | + | + | + | + | + | + | + | + | + | + | + | + | + | + | + | + | + | + | + | + | |
| | • | - | | | | | | | - | - | | - | - | | | | - | | | | | | - | | | |
| Endocrine System | | | | | | | | | | | | | | | | | | | | | | | | | | |
| Adrenal cortex | + | + | + | + | + | + | + | + | + | + | + | + | + | + | + | + | + | + | + | + | + | + | + | + | + | |
| Adrenal medulla | + | + | + | + | + | + | + | + | + | + | + | + | + | + | + | + | + | + | + | + | + | + | + | + | + | |
| Pheochromocytoma complex | | | | | | | | X | | | | | | | | | | | | | | | | | | |
| Pheochromocytoma benign | | | | | | X | | | | | X | X | | | | | | | | | X | | X | | | |
| Bilateral, pheochromocytoma benign | | | | | | | | | | | | | | | | | | | X | | | | | | | |
| Islets, pancreatic | + | + | + | + | + | + | + | + | + | + | + | + | + | + | + | + | + | + | + | + | + | + | + | + | + | |
| Adenoma | | | | | | | | | | | | | | | | | | | | | | | | | | |
| Adenoma, multiple | | | | | | | | | | | | | | | | | | | | | | | | | | |
| Carcinoma | | | X | | | | | | | | | | | | | | | | | | | | | | X | |
| Parathyroid gland | + | + | + | + | + | + | + | + | + | + | + | + | + | + | + | + | + | + | + | + | + | + | + | + | + | |
| Pituitary gland | + | + | + | + | + | + | + | + | + | + | + | + | + | + | + | + | + | + | + | + | + | + | + | + | | |
| Pars distalis, adenoma | X | | | X | X | X | X | X | X | X | X | X | X | X | | | X | X | X | X | X | | X | X | X | |
| Thyroid gland | + | A | + | + | + | + | + | + | + | + | + | + | + | + | + | + | + | + | + | + | + | + | + | + | | |
| C-cell, adenoma | | | | | | | | | | | | | | | | | | | | | | | | | X | |
| C-cell, carcinoma | X | | | | | | | | | | | | | | | | | | | | | | | | | |
| Follicular cell, carcinoma | | | | | | | | | | | | | | | | | | | | | | | | | | |
| General Body System None | | | | | | | | | | | | | | | | | | | | | | | | | | |
| Genital System | | | | | | | | | | | | | | | | | | | | | | | | | | |
| Epididymis | | _ | _ | _ | _ | _ | _ | _ | _ | _ | + | _ | _ | _ | _ | | _ | _ | _ | _ | + | _ | _ | _ | _ | |
| Penis | + | + | + | + | + | + | + | + | + | + | + | + | + | + | + | + | + | + | + | + | + | + | + | + | + | |
| Preputial gland | + | + | | | | + | + | + | + | + | + | + | + | + | + | + | + | + | + | + | + | + | + | + | + | |
| Carcinoma | + | + | + | + | + | + | + | + | + | + | + | + | + | + | + | + | + | + | + | + | + | + | + | + | + | |
| Bilateral, carcinoma | | | | | | | | | | | | | | | | | | | | | | | | | | |
| Dilateral, Calcillottia | | | | | | | | | | | | | | | | | | | | | | | | | | |
| . Tissue evamined microscopically | | | | | | M | . 1 | lice | ina | tico | | | | | | | | | | | v | . т | | | rocc | nt. |

M: Missing tissue I: Insufficient tissue

X: Lesion present Blank: Not examined

^{+:} Tissue examined microscopically A: Autolysis precludes examination

TABLE A2 Individual Animal Tumor Pathology of Male Rats in the 2-Year Inhalation Study of Cobalt Sulfate Heptahydrate: Chamber Control

| | 6 | 6 | 6 | 6 | 6 | 6 | 6 | 7 | 7 | 7 | 7 | 7 | 7 | 7 | 7 | 7 | 7 | 7 | 7 | 7 | 7 | 7 | 7 | 7 | 7 | |
|------------------------------------|--------|--------|--------|--------|--------|--------|--------|--------|--------|--------|--------|--------|--------|--------|--------|--------|--------|--------|--------|--------|--------|--------|--------|--------|--------|--------------------|
| Number of Days on Study | 4 9 | 6 4 | 7 3 | 7 9 | 8 0 | 9 1 | 9 2 | 2 7 | 3 4 | 3 5 | 3 5 | 3 5 | 3 5 | 3 5 | |
| _ | 0 | | 0 | | 0 | 0 | 0 | | | | 0 | 0 | | | | | | 0 | 0 | 0 | 0 | 0 | 0 | 0 | 0 | Total |
| Carcass ID Number | 2 7 | 2 6 | 2 8 | | 2 | 0 8 | 4 0 | 4 2 | | | 0 6 | 0 7 | 9 | | | | 2 0 | 3 1 | 3 2 | 3 9 | 0 2 | 1 | 2 5 | 3 4 | 5 0 | Tissues/ Tumors |
| Alimentary System | | | | | | | | | | | | | | | | | | | | | | | | | | |
| Esophagus | + | + | + | + | + | + | + | + | + | + | + | + | + | + | + | + | + | + | + | + | + | + | + | + | + | 50 |
| Intestine large, colon | + | + | + | + | + | + | + | + | + | + | + | + | + | + | + | + | + | + | + | + | + | + | + | + | + | 49 |
| Intestine large, rectum | + | + | + | + | + | + | + | + | + | + | + | + | + | + | + | + | + | + | + | + | + | + | + | + | + | 47 |
| Intestine large, cecum | + | + | + | + | + | + | + | + | + | + | + | + | + | + | + | + | + | + | + | + | + | + | + | + | + | 48 |
| Intestine small, duodenum | + | + | + | + | + | + | + | + | + | + | + | + | + | + | + | + | + | + | + | + | + | + | + | + | + | 50 |
| Intestine small, jejunum | + | + | + | + | + | + | + | + | + | + | + | + | + | + | + | + | + | + | + | + | + | + | + | + | + | 49 |
| Intestine small, ileum | + | + | + | + | + | + | + | + | + | + | + | + | + | + | + | + | + | + | + | + | + | + | + | + | + | 50 |
| Liver | + | + | + | + | + | + | + | + | + | + | + | + | + | + | + | + | + | + | + | + | + | + | + | + | + | 50 |
| Hepatocellular adenoma | | | | | | | | | | | X | | | | | | | | | | | | | | | 1 |
| Mesentery | + | | + | | | | | | + | | + | | | | + | | + | | | + | | + | + | | | 21 |
| Pancreas | + | + | + | + | + | + | + | + | + | + | + | + | + | + | + | + | + | + | + | + | + | + | + | + | + | 50 |
| Salivary glands | + | + | + | + | + | + | + | + | + | + | + | + | + | + | + | + | + | + | + | + | + | + | + | + | + | 50 |
| Stomach, forestomach | + | + | + | + | + | + | + | + | + | + | + | + | + | + | + | + | + | + | + | + | + | + | + | + | + | 50 |
| Stomach, glandular | + | + | + | + | + | + | + | + | + | + | + | + | + | + | + | + | + | + | + | + | + | + | + | + | + | 50 |
| Tongue | | | + | | | | | | | | | | | | | | | | | | | | | | | 1 |
| Cardiovascular System | | | | | | | | | | | | | | | | | | | | | | | | | | |
| Heart | + | + | + | + | + | + | + | + | + | + | + | + | + | + | + | + | + | + | + | + | + | + | + | + | + | 50 |
| Endocrine System | | | | | | | | | | | | | | | | | | | | | | | | | | |
| Adrenal cortex | + | + | + | + | + | + | + | + | + | + | + | + | + | + | + | + | + | + | + | + | + | + | + | + | + | 50 |
| Adrenal medulla | + | + | + | + | + | + | + | + | + | + | + | + | + | + | + | + | + | + | + | + | + | + | + | + | + | 50 |
| Pheochromocytoma complex | | | | | | | | | | | | | | | | | | | | | | | | | | 1 |
| Pheochromocytoma benign | | | | | X | | X | | | | | | X | X | | | X | | | X | | X | X | | | 13 |
| Bilateral, pheochromocytoma benign | | | | | | | | | | | | | | | | | | | | | | | | | | 1 |
| Islets, pancreatic | + | + | + | + | + | + | + | + | + | + | + | + | + | + | + | + | + | + | + | + | + | + | + | + | + | 50 |
| Adenoma | | | | X | | | | | | | | | | | | | | | | | | | | | | 1 |
| Adenoma, multiple | | | | | | | | | | | | | X | | | | | | | | | | | | | 1 |
| Carcinoma | | | | | | | | | | | | | | | | | | | | | | | | X | | 3 |
| Parathyroid gland | + | + | + | + | + | + | + | + | + | + | + | + | + | + | M | + | + | + | + | + | + | M | + | + | + | 48 |
| Pituitary gland | + | + | + | + | + | + | + | + | + | + | + | + | + | + | + | + | + | + | M | + | + | + | + | + | + | 49 |
| Pars distalis, adenoma | | X | X | X | X | X | X | | X | X | X | X | X | X | X | X | X | | | X | X | X | X | X | X | 43 |
| Thyroid gland | + | + | + | + | + | + | + | + | + | + | + | + | + | + | + | + | + | + | + | + | + | + | + | + | + | 49 |
| C-cell, adenoma | | | X | | | | | | | | | X | X | | | | | | | | | | | | | 4 |
| C-cell, carcinoma | | | | | | X | | | | | | | | | X | | | | | | | | | | | 3 |
| Follicular cell, carcinoma | | | | | | | | | | | | | | | | | | | | | | X | | | | 1 |
| General Body System None | | | | | | | | | | | | | | | | | | | | | | | | | | |
| Genital System | | | | | | | | | | | | | | | | | | | | | | | | | | |
| Epididymis | _ | + | + | + | + | + | + | + | + | + | + | + | + | + | + | + | + | + | + | + | + | + | + | + | + | 50 |
| Penis | | - | 7 | т. | т | Г | | - | - | - | - | - | Г | - | - | - | | - | - | | r | Г | т | т | r | 3 |
| Preputial gland | | | | | . 1 | J | _ | _ | _ | _ | | ر | ر | _ | _ | _ | _ | _ | ر | ر | ر | | + | + | ر | 50 |
| Carcinoma | + | + | + | + X | + | + X | + | + | + | + | + | + | + | + | + | + | + | + | + | + | + | + | + | + | + | 2 |
| Bilateral, carcinoma | | | | Λ | | Λ | | | | | | | | | | | | | X | | | | | | | 1 |
| Diractial, Calcillonia | | | | | | | | | | | | | | | | | | | Λ | | | | | | | 1 |

TABLE A2
Individual Animal Tumor Pathology of Male Rats in the 2-Year Inhalation Study of Cobalt Sulfate Heptahydrate:
Chamber Control

| Number of Days on Study | 4 3 5 | 4 5 3 | 5 2 6 | 5 2 6 | 5 2 7 | 5 3 4 | 4 | 5 6 8 | 5 7 6 | 5 7 9 | 5 8 2 | 5 8 9 | 5 9 3 | 6 0 2 | | 6 0 3 | 0 | 6 1 0 | 6 1 0 | 1 | 6 1 9 | 6 3 1 | 6 3 2 | 6 4 3 | 6 4 5 | |
|---|---------------|-----------------|-----------------------|-------------|---------------|---------------|---------------|-----------------------|-------------|------------------|-------------|-------------|------------------|-------------|-------------|-------------|-------------|-------------|------------------|-------------|-------------|---------------|----------------------------|---------------|----------------------------|--|
| Carcass ID Number | 0 2 2 | 0 1 5 | 0 4 4 | 0 4 5 | 0 1 6 | 0 1 4 | | 3 | | 3 | 0 | 1 | 4 | | 0 4 1 | 0 2 4 | 0 4 9 | 0 2 9 | 0 3 6 | 0 4 6 | 0 3 5 | 0 0 3 | 0 1 7 | | 3 | |
| Genital System (continued) Prostate Adenoma Seminal vesicle Testes Bilateral, interstitial cell, adenoma Interstitial cell, adenoma | ++++ | + + + | + + + | + + + | ++++ | ++++ | ++++ | + + X | + + X | + + X | + + X | + + + | + + X | + + X | + + X | + + X | + + + | + + X | + + + | + + X | + + X | +++ | +++ | + + X | + + X | |
| Hematopoietic System Bone marrow Lymph node Lymph node, bronchial Lymph node, mandibular Lymph node, mesenteric Lymph node, mediastinal Spleen Fibroma Thymus | + + + + + + + | + + + + + + + + | + M M + + | + + + | + + + + + + + | + + + + + + + | + + + + + + + | ++++ | M + + | + + M + | + + + | + + + + | + + M + | ++++ | + + + + + | + + X | + + + + | ++++ | M + + + | ++++ | + + + + + + | + + + + + + + | + + + + + + | + + + + + + + | + + + + + M | |
| Integumentary System Mammary gland Fibroadenoma Skin Basal cell adenoma Keratoacanthoma Sebaceous gland, adenoma Subcutaneous tissue, schwannoma, malignant | M + | + | M + | M + | M + | + | M + | M + | + | + | + | M + | + | + | + | M + | + | M + | M + | + | M + | M + | + | + | M + | |
| Musculoskeletal System Bone Chordoma | + | + | + | + | + | + | + | + | + | + | + | + | + | + | + | + | + | + | + | + | + | + | + | + | + | |
| Nervous System Brain Astrocytoma malignant | + | + | + | + | + | + | + | + | + | + | + | + | + | + | + | + | + | + | + | + | + | + | + | + | + | |
| Respiratory System Larynx Lung Alveolar/bronchiolar adenoma Chordoma, metastatic, bone Nose Pleura Trachea | + + + + | + + + + | + + + + | + + + + | + + + + + | + + + + + | + + + + + | + + X + + | + + + + + | + + + + | + + + + | + + + + | + + + + | + + + + | + + + + + | + + + + | + + + + | + + + + | + + + + | + + + + | + + + + | + + + + | + + + + | + + + + | + + + + | |
| Special Senses System Eye Zymbal's gland Carcinoma | | | | | + X | + | | + | | | | | | | | | | | | | | | | | | |

TABLE A2 Individual Animal Tumor Pathology of Male Rats in the 2-Year Inhalation Study of Cobalt Sulfate Heptahydrate: Chamber Control

| | 6 | 6 | 6 | 6 | 6 | 6 | 6 | 7 | 7 | 7 | 7 | 7 | 7 | 7 | 7 | 7 | 7 | 7 | 7 | 7 | 7 | 7 | 7 | 7 | 7 | |
|---|-------------|---------------|---------------------------------|-------------|---------------|---------------|-----------------------|-------------------|---------------|---------------|---------------|---------------|---------------|------------------|---------------|---------------|---------------|---------------|---------------|---------------|---------------|---------------|---------------|---------------|---------------|--|
| Number of Days on Study | 4 9 | 6 4 | 7 | 7 9 | 8 | 9 | 9 | 2 7 | 3 | 3 | 3 | 3 | 3 | 3 | 3 | 3 | 3 | 3 | 3 | 3 | 3 5 | 3 5 | 3 5 | 3 5 | 3 5 | |
| Carcass ID Number | 0 2 7 | 0 2 6 | 0 2 8 | 0 1 8 | 0 2 3 | 0 0 8 | | 4 | 0 | 0 0 5 | 0 0 6 | 0 | 0 | 1 | 1 | 1 | 2 | 3 | 3 | 0 3 9 | 0 0 2 | 0 1 3 | 0 2 5 | 0 3 4 | 5 | Total Tissues/ Tumors |
| Genital System (continued) Prostate Adenoma Seminal vesicle Testes Bilateral, interstitial cell, adenoma Interstitial cell, adenoma | + + X | + + X | + + X | + + X | ++++ | + + X | + + X | + + X | + + X | + + X | + + X | + + X | + + X | + | + | + + X | + + X | + + X | ++++ | + + X | + + X | + + X | + + X | ++++ | + + X | 50 1 50 50 26 9 |
| Hematopoietic System Bone marrow Lymph node Lymph node, bronchial Lymph node, mandibular Lymph node, mesenteric Lymph node, mediastinal Spleen Fibroma Thymus | + + + + + + | + + + + + + + | + + M + + + + | + + + + | + + + + + + + | + + + + + + + | + + + M + | + + + + + + + + + | + + + + + + + | + + + + + + + | + + + + + + + | + + + + + + + | + + + + + + + | + + + + + + + | + + + + + + + | + + + + + + + | + + + + + + + | + + + + + + + | + + + + + + + | + + + + + + + | + + + + + + + | + + + + + + + | + + + + + + + | + + + + + + + | + + + + + + + | 50 8 45 46 50 47 50 1 45 |
| Integumentary System Mammary gland Fibroadenoma Skin Basal cell adenoma Keratoacanthoma Sebaceous gland, adenoma Subcutaneous tissue, schwannoma, malignant | + | + | + | + | + | M + | | | | | X | | + | | X | | + | | | | | X | | M + | | 30 3 50 2 2 1 1 |
| Musculoskeletal System Bone Chordoma | + | + | + | + | + | + | + | + | + | + | + | + | + | + X | + | + | + | + | + | + | + | + | + | + | + | 50 1 |
| Nervous System Brain Astrocytoma malignant | + | + | + | + | + | + | + | + | + | + | + | + | + | + | + | + | + | + | + | + | + | + X | + | + | + | 50 1 |
| Respiratory System Larynx Lung Alveolar/bronchiolar adenoma Chordoma, metastatic, bone Nose Pleura Frachea | + + + + | + + + + | + + + + | + + + + + + | + + + + | + + + + | + + + + + | + + + + | + + + + + | + + + + | + + + + | + + + + | + + + + + | + + X + | + + + + + | + + + + | + + + + + | + + + + + | + + + + + | + + + + | + + + + | + + + + | + + + + | + + + + | + + + + | 50 50 1 1 50 1 50 |
| Special Senses System Eye Zymbal's gland Carcinoma | | | | | + | | | | | + | | | | | | | | | | + | | | | | | 5 1 1 |

TABLE A2
Individual Animal Tumor Pathology of Male Rats in the 2-Year Inhalation Study of Cobalt Sulfate Heptahydrate:
Chamber Control

| Number of Days on Study | 4 4 5 5 5 5 5 5 5 5 5 5 5 5 5 5 5 5 5 5 5 6 |
|---|---|
| Carcass ID Number | 0 0 0 0 0 0 0 0 0 0 0 0 0 0 0 0 0 0 0 |
| Urinary System Kidney Renal tubule, adenoma | + + + + + + + + + + + + + + + + + + + |
| Urinary bladder Systemic Lesions | + |
| Multiple organs Leukemia mononuclear Mesothelioma malignant | $\begin{array}{cccccccccccccccccccccccccccccccccccc$ |

TABLE A2
Individual Animal Tumor Pathology of Male Rats in the 2-Year Inhalation Study of Cobalt Sulfate Heptahydrate: Chamber Control

| Number of Days on Study | 4 | 1 | 6 6 4 | 6 7 3 | 6 7 9 | 6 8 0 | 6 9 1 | 6 9 2 | 7 2 7 | 7 3 4 | 7 3 5 | 7 3 5 | 7 3 5 | 7 3 5 | 7 3 5 | |
|--|---|--------|-------------|-------------|-------------|-------------|-------------|-------------|-------------|-------------|-------------|-------------|-------------|-------------|-------------|-------------|-------------|-------------|-------------|-------------|-------------|-------------|-------------|-------------|-------------|-------------|-----------------------------|
| Carcass ID Number | | 2 | 0 2 6 | 0 2 8 | 0 1 8 | 0 2 3 | 0 0 8 | 0 4 0 | 0 4 2 | 0 0 1 | 0 0 5 | 0 0 6 | 0 0 7 | 0 0 9 | 0 1 0 | 0 1 1 | 0 1 9 | 0 2 0 | 0 3 1 | 0 3 2 | 0 3 9 | 0 0 2 | 0 1 3 | 0 2 5 | 0 3 4 | 0 5 0 | Total Tissues/ Tumors |
| Urinary System Kidney Renal tubule, adenoma Urinary bladder | - | + | + | + | + | + | + | + | + | + | + | + | + | + | + | + | + | + | + | + | + | + | + | + | + | + | 50 1 50 |
| Systemic Lesions Multiple organs Leukemia mononuclear Mesothelioma malignant | | + X | + | + X | + X X | + X | + | + X | + X | + | + X | + X | + | + X | + | + | + | + X | + X | + X | + X | + X | + | + | + | + X | 50 30 3 |

TABLE A2 Individual Animal Tumor Pathology of Male Rats in the 2-Year Inhalation Study of Cobalt Sulfate Heptahydrate: $0.3\ mg/m^3$

| Number of Days on Study | 4 0 8 | 4 7 1 | 4 7 5 | 4 9 5 | 5 4 1 | 5 5 4 | 5 7 6 | 5 7 9 | 5 8 9 | 5 8 9 | 6 0 0 | 6 1 0 | 6 2 9 | 6 2 9 | 3 | 6 3 1 | 6 3 2 | 6 3 8 | 6 3 8 | 6 4 5 | 6 4 6 | 6 4 9 | 6 5 2 | 6 6 3 | 6 6 9 | |
|--|-------------|-------------|---------------|-------------|-------------|-------------|-------------|-------------|-------------|-------------|-------------|---------------|-------------|-------------|--------|-------------|-------------|-------------|-------------|-------------|-------------|-------------|-------------|-------------|-------------|--|
| Carcass ID Number | 2 3 3 | 2 2 0 | 2 0 7 | 2 4 6 | 2 3 7 | 2 0 6 | 2 2 9 | 2 0 5 | 2 2 7 | 2 4 9 | 2 3 6 | 2 3 0 | 2 2 2 | 2 2 6 | 3 | 2 4 0 | | | | | 2 0 4 | | 2 4 5 | 1 | | |
| Alimentary System | | | | | | | | | | | | | | | | | | | | | | | | | | |
| Esophagus | + | + | + | + | + | + | + | + | + | + | + | + | + | + | + | + | + | + | + | + | + | + | + | + | + | |
| Intestine large, colon | + | + | + | + | + | + | + | + | + | + | + | + | + | + | + | + | + | + | + | + | + | + | + | + | + | |
| Intestine large, rectum | + | + | + | + | + | + | + | + | + | + | + | + | + | + | + | + | + | + | + | + | + | + | + | + | + | |
| Intestine large, cecum | + | + | + | + | + | + | + | + | + | + | + | + | + | + | + | + | + | + | + | + | + | + | + | + | Α | |
| Intestine small, duodenum | + | + | + | + | + | + | + | + | + | + | + | + | + | + | + | + | + | + | + | + | + | + | + | + | + | |
| Intestine small, jejunum | + | + | + | + | + | + | + | + | + | + | + | + | + | + | + | + | + | + | + | + | + | + | + | + | A | |
| Intestine small, ileum Liver | + | + | + | + | + | + | + | + | + | + | + | + | + | + | + | + | + | + | + | + | + | + | + | + | Α | |
| | + X | + | + | + | + | + | + | + | + | + | + | + | + | + | + | + | + | + | + | + | + | + | + | + | + | |
| Carcinoma, metastatic, seminal vesicle Hepatocellular carcinoma | Λ | | | | | | | | | | | | | | | X | | | | | | | | | | |
| Sarcoma, metastatic, uncertain primary site | | | | | X | | | | | | | | | | | Λ | | | | | | | | | | |
| Mesentery | + | | | | + | | | | + | | | | | + | + | | | | | | | | | | + | |
| Carcinoma, metastatic, seminal vesicle | X | | | | | | | | ' | | | | | ' | ' | | | | | | | | | | | |
| Sarcoma, metastatic, uncertain primary site | | | | | X | | | | | | | | | | | | | | | | | | | | | |
| Pancreas | + | + | + | + | + | + | + | + | + | + | + | + | + | + | + | + | + | + | + | + | + | + | + | + | + | |
| Carcinoma, metastatic, seminal vesicle | X | | | | | | | | | | | | | | | | | | | | | | | | | |
| Sarcoma, metastatic, uncertain primary site | | | | | X | | | | | | | | | | | | | | | | | | | | | |
| Salivary glands | + | + | + | + | + | + | + | + | + | + | + | + | + | + | + | + | + | + | + | + | + | + | + | + | + | |
| Stomach, forestomach | + | + | + | + | + | + | + | + | + | + | + | + | + | + | + | + | + | + | + | + | + | + | + | + | + | |
| Stomach, glandular | + | + | + | + | + | + | + | + | + | + | + | + | + | + | + | + | + | + | + | + | + | + | + | + | + | |
| Cardiovascular System | | | | | | | | | | | | | | | | | | | | | | | | | | |
| Heart | + | + | + | + | + | + | + | + | + | + | + | + | + | + | + | + | + | + | + | + | + | + | + | + | + | |
| Carcinoma, metastatic, seminal vesicle | X | | | | | | | | | | | | | | | | | | | | | | | | | |
| Endocrine System | | | | | | | | | | | | | | | | | | | | | | | | | | |
| Adrenal cortex | + | + | + | + | + | + | + | + | + | + | + | + | + | + | + | + | + | + | + | + | + | + | + | + | + | |
| Carcinoma | | | | | | | | | | | | | | | | | | | | | | X | | | | |
| Adrenal medulla | + | + | + | + | + | + | + | + | + | + | + | + | + | + | + | + | + | + | + | + | + | + | + | + | + | |
| Pheochromocytoma malignant | | | | | | | | | | | | | | | | | | | | | | | | | | |
| Pheochromocytoma benign | | | | | X | | | | X | | | | | | | X | | X | | | | | X | | | |
| Bilateral, pheochromocytoma benign | | | | | | | | | | | | | | | | | | | X | | | | | | | |
| Islets, pancreatic | + | + | + | + | + | + | + | + | + | + | + | + | + | + | + | + | + | + | + | + | + | + | | + | + | |
| Adenoma | | X | | | | | | | | | | | | | | | | | | | | X | | | | |
| Adenoma, multiple | | | | | | | | | | | | | | | | | | | | | | | | | | |
| Carcinoma | | | | | | | | | | | | | | | | | | | | | | | | | | |
| Parathyroid gland | + | + | + | + | + | + | + | + | + | + | + | + | + | + | + | + | + | + | + | + | + | + | + | + | + | |
| Pituitary gland Pars distalis, adenoma | + | + V | + v | + V | + V | + X | + V | + | + V | | + X | + v | | + | | | + | + | + | + | + V | | + V | + V | + | |
| Pars distans, adenoma Thyroid gland | | Λ. | Λ. | Λ + | + | Λ + | + | + | X + | | | | Λ + | ر | X + | | + | ر | 5 | + | | | X + | | , | |
| C-cell, adenoma | + | + | + | + | + | + | + | + | + | + | + | + | + | + | + | + | + | + | + | + | + | + | + | + | + | |
| C-cell, carcinoma | | | | | | | X | | | | | | | | | | | | | | | | | | | |
| Follicular cell, adenoma | | | | | | | - 1 | | | | | | | | | | | | | | | | | | | |
| Follicular cell, carcinoma | | | | | | | | | | | | | | | | | | | | | | | | | | |
| General Body System | | | | | | | | | | | | | | | | | | | | | | | | | | |
| Peritoneum | | | | | + | | | | | | | | | | | | | | | | | | | | | |
| 1 CHROHEUM | | | | | | | | | | | | | | | | | | | | | | | | | | |

TABLE A2 Individual Animal Tumor Pathology of Male Rats in the 2-Year Inhalation Study of Cobalt Sulfate Heptahydrate: $0.3\ mg/m^3$

| Number of Days on Study | 6 7 | 6 7 | 6 8 | 6 8 | 6 8 | 6 9 | 6 9 | 7 0 | 7 1 | 7 | 7 | 7 3 | 7 3 | 7 | 7 | 7 | 7 3 | 7 3 | 7 | 7 3 | 7 3 | 7 3 | 7 | 7 | 7 3 | |
|--|--------|--------|--------|--------|--------|--------|----------|--------|---------|---|---|--------|---------|---|---|---|--------|--------|---|--------|--------|--------|---|---|--------|----------|
| | 1 | 8 | 0 | 0 | 1 | 1 | 4 | 1 | 9 | 2 | 4 | 4 | 4 | 4 | 4 | 4 | 4 | 4 | 4 | 4 | 5 | 5 | 5 | 5 | 5 | |
| | 2 | 2 | 2 | 2 | 2 | 2 | 2 | 2 | 2 | 2 | 2 | 2 | 2 | 2 | 2 | 2 | 2 | 2 | 2 | 2 | 2 | 2 | 2 | 2 | 2 | Total |
| Carcass ID Number | 1 | 3 | 1 | 2 | 4 | 2 | | 1 | 1 | 1 | 0 | 0 | 1 | 1 | 2 | 2 | 3 | 3 | 4 | 4 | 0 | 0 | 0 | 3 | | Tissues/ |
| | 0 | 1 | 3 | 4 | 2 | 5 | 8 | 8 | 6 | 7 | 2 | 8 | 2 | 4 | 1 | 3 | 5 | 8 | 3 | 4 | 1 | 3 | 9 | 4 | 1 | Tumors |
| Alimentary System | | | | | | | | | | | | | | | | | | | | | | | | | | |
| Esophagus | + | + | + | + | + | + | + | + | + | + | + | + | + | + | + | + | + | + | + | + | + | + | + | + | + | 50 |
| Intestine large, colon | + | + | + | + | + | + | + | + | + | + | + | + | + | + | + | + | + | + | + | + | + | + | + | + | + | 50 |
| Intestine large, rectum | + | + | + | + | + | + | + | + | + | + | + | + | + | + | + | + | + | + | + | + | + | + | + | + | + | 50 |
| Intestine large, cecum | + | + | + | + | + | + | + | + | + | + | + | + | + | + | + | + | + | + | + | + | + | + | + | + | + | 49 |
| Intestine small, duodenum | + | + | + | + | + | + | + | + | + | + | + | + | + | + | + | + | + | + | + | + | + | + | + | + | + | 50 |
| Intestine small, jejunum | + | + | + | + | + | + | + | + | + | + | + | + | + | + | + | + | + | + | + | + | + | + | + | + | + | 49 |
| Intestine small, ileum | + | + | + | + | + | + | + | + | + | + | + | + | + | + | + | + | + | + | + | + | + | + | + | + | + | 49 |
| Liver | + | + | + | + | + | + | + | + | + | + | + | + | + | + | + | + | + | + | + | + | + | + | + | + | + | 50 |
| Carcinoma, metastatic, seminal vesicle Hepatocellular carcinoma | | | | | | | | | | | | | | | | | | | | | | | | | | 1 |
| Sarcoma, metastatic, uncertain primary site | | | | | | | | | | | | | | | | | | | | | | | | | | 1 |
| Mesentery | | | + | + | | | | | | | + | | | + | + | | | + | + | | | | + | | | 14 |
| Carcinoma, metastatic, seminal vesicle | | | | | | | | | | | | | | | | | | | | | | | | | | 1 |
| Sarcoma, metastatic, uncertain primary site | | | | | | | | | | | | | | | | | | | | | | | | | | 1 |
| Pancreas | + | + | + | + | + | + | + | + | + | + | + | + | + | + | + | + | + | + | + | + | + | + | + | + | + | 50 |
| Carcinoma, metastatic, seminal vesicle | | | | | | | | | | | | | | | | | | | | | | | | | | 1 |
| Sarcoma, metastatic, uncertain primary site | | | | | | | | | | | | | | | | | | | | | | | | | | 1 |
| Salivary glands | + | + | + | + | + | + | + | + | + | + | + | + | + | + | + | + | + | + | + | + | + | + | + | + | + | 50 |
| Stomach, forestomach | + | + | + | + | + | + | + | + | + | + | + | + | + | + | + | + | + | + | + | + | + | + | + | + | + | 50 |
| Stomach, glandular | + | + | + | + | + | + | + | + | + | + | + | + | + | + | + | + | + | + | + | + | + | + | + | + | + | 50 |
| Cardiovascular System | | | | | | | | | | | | | | | | | | | | | | | | | | |
| Heart | + | + | + | + | + | + | + | + | + | + | + | + | + | + | + | + | + | + | + | + | + | + | + | + | + | 50 |
| Carcinoma, metastatic, seminal vesicle | | | | | | | | | | | | | | | | | | | | | | | | | | 1 |
| Endocrine System | | | | | | | | | | | | | | | | | | | | | | | | | | |
| Adrenal cortex | + | + | + | + | + | + | + | + | + | + | + | + | + | + | + | + | + | + | + | + | + | + | + | + | + | 50 |
| Carcinoma | | | | | · | | | | | | | | | | | | | | | | | | | | | 1 |
| Adrenal medulla | + | + | + | + | + | + | + | + | + | + | + | + | + | + | + | + | + | + | + | + | + | + | + | + | + | 50 |
| Pheochromocytoma malignant | | | | | | | | | | | X | | | | | | | | | | | | | | | 2 |
| Pheochromocytoma benign | X | | | | X | | X | | | | X | | | X | | X | | X | | | X | | | | X | 15 |
| Bilateral, pheochromocytoma benign | | | | | | | | | X | | | | X | | | | | | | | | X | | | | 4 |
| Islets, pancreatic | + | + | + | + | + | + | + | + | + | + | + | + | + | + | + | + | + | + | + | + | + | + | + | + | + | 50 |
| Adenoma | X | | | | | | | | | | | | | • | | • | | X | | | | | | | | 4 |
| Adenoma, multiple | | | | | | | | | | | | | | | X | | | | | | | | | | | 1 |
| Carcinoma | | | X | X | | | | | X | | | | | X | | | | | | | | | | | | 4 |
| Parathyroid gland | + | + | + | + | + | + | + | + | + | + | + | + | + | + | + | + | + | Μ | + | + | + | + | М | + | + | 48 |
| Pituitary gland | M | + | + | + | + | + | + | + | | + | + | | + | | | | | | | + | | + | + | | | 49 |
| Pars distalis, adenoma | 141 | | | | X | | | | | | | | X | | | | | | | | | | | | | 40 |
| This distans, adenoma Thyroid gland | _ | | | | | | 1 | _ | <u></u> | | | | <u></u> | | + | + | | + | + | + | + | + | + | + | + | 50 |
| C-cell, adenoma | 7 | т | т | г | Г | г | r | Г | г | г | Т | г | г | г | r | - | г | г | - | Т | X | т | - | т | X | 2 |
| C-cell, carcinoma | | | | | | | X | | | | | | | | | | | | | | 71 | X | | | /1 | 3 |
| Follicular cell, adenoma | | | | X | | | 11 | | | | | | | | | | | | | | | /1 | | | | 1 |
| Follicular cell, carcinoma | | | | Λ | | | | | X | | | | | | | | | X | | | | | | | | 2 |
| i omediai een, caremonia | | | | | | | | | Λ | | | | | | | | | 1 | | | | | | | | ۵ |
| General Body System | | | | | | | | | | | | | | | | | | | | | | | | | | |
| Peritoneum | | | | | + | | | | | | | | | | | | | | | | | | | | | 2 |
| Sarcoma, metastatic, uncertain primary site | | | | | | | | | | | | | | | | | | | | | | | | | | 1 |

TABLE A2 Individual Animal Tumor Pathology of Male Rats in the 2-Year Inhalation Study of Cobalt Sulfate Heptahydrate: $0.3~mg/m^3$

| 0.3 mg/m ³ | | | | | | | | | | | | | | | | | | | | | | | | | | |
|---|----------------------------|-------------|---------------|-------------|------------------|-------------|-------------|-------------|-------------|-------------|-------------|-------------|---------------|-------------|-------------|-------------|-------------|-------------|-----------------------|-------------|-------------|-------------|-------------|-------------|-------------|--|
| Number of Days on Study | 4 0 8 | 4 7 1 | 4 7 5 | 4 9 5 | 5 4 1 | 5 5 4 | 5 7 6 | 5 7 9 | 5 8 9 | 5 8 9 | 6 0 0 | 6 1 0 | 6 2 9 | 6 2 9 | 6 3 1 | 6 3 1 | 6 3 2 | 6 3 8 | 6 3 8 | 6 4 5 | 6 4 6 | 6 4 9 | 6 5 2 | 6 6 3 | 6 6 9 | |
| Carcass ID Number | 2 3 3 | 2 2 0 | 2 0 7 | 2 4 6 | 2 3 7 | 2 0 6 | 2 2 9 | 2 0 5 | 2 2 7 | 4 | 2 3 6 | 3 | 2 2 2 | 2 2 6 | | 2 4 0 | 2 1 9 | 2 1 1 | 2 4 7 | 2 5 0 | 2 0 4 | 2 3 2 | 2 4 5 | | 4 | |
| Genital System Epididymis Preputial gland Carcinoma | + | + | + | + | + | + | + | + | + | + | + | + | + | + | + | + | + | + | + | + | + | + | + | + | + | |
| Prostate Adenoma Seminal vesicle Carcinoma | + X | + | + | + | + | + | + | + | + | + | + | + | + | + | + | + | + | + | + | + | + | + | + | + | + | |
| Sarcoma, metastatic, uncertain primary site Testes Bilateral, interstitial cell, adenoma Interstitial cell, adenoma | + | + | + X | + | X + | + | + | + | + X | | + | + | + | + X | | + X | + X | + X | + X | + | + | + X | | | + X | |
| Hematopoietic System Bone marrow Lymph node Lymph node, bronchial Lymph node, mandibular Lymph node, mesenteric Lymph node, mediastinal Carcinoma, metastatic, seminal vesicle Spleen Carcinoma, metastatic, seminal vesicle Sarcoma, metastatic, uncertain primary site Thymus | + + X X + X | + + + + + + | + + + + + + + | + + + + | + + + X | + + + + | M + + | + + + + | + + + + | + + + + | + + + + | + + M | + [+ + | + + + + | + | + + + + + + | + + + + | + + + + | + + + M + | + + + + | M + + | + + + + | + + + + | + + + + | + + + + | |
| Integumentary System Mammary gland Fibroadenoma Skin Keratoacanthoma Sarcoma, metastatic, uncertain primary site Sebaceous gland, adenoma Subcutaneous tissue, fibroma Subcutaneous tissue, fibrosarcoma Subcutaneous tissue, lipoma | + | M + | M + | + | + + X | + | + | M I | + X | + | + | + | + | + | M + | + | | + | M + | + | M + | + | + | | | |
| Musculoskeletal System Bone Chordoma Osteosarcoma Skeletal muscle Carcinoma, metastatic, seminal vesicle Sarcoma, metastatic, uncertain primary site | + X | + | + | + | + + X | + | + | + | + | + X | + | + | + | + | + | + X | + | + | + | + | + | + | + | + | + | |
| Nervous System Brain | + | + | + | + | + | + | + | + | + | + | + | + | + | + | + | + | + | + | + | + | + | + | + | + | + | |

TABLE A2 Individual Animal Tumor Pathology of Male Rats in the 2-Year Inhalation Study of Cobalt Sulfate Heptahydrate: $0.3\ mg/m^3$

| 0.5 mg/m | | | | | | | | | | | | | | | | | | | | | | | | | | |
|--|-------------|-------------|-------------|-------------|-------------|-------------|---|-----|----|---|-------------|---|---|---|-----|-----|-------------------|-----|------------|----|-------------|-------------|-------------|-------------|-------------|-----------------------------|
| Number of Days on Study | 6 7 1 | 6 7 8 | 6 8 0 | 6 8 0 | 6 8 1 | 6 9 1 | 9 | 0 | 1 | 2 | 7 3 4 | 3 | 3 | 3 | 3 | 3 | 7 7 3 3 4 4 | 3 | 3 | | 7 3 5 | 7 3 5 | 7 3 5 | 7 3 5 | 7 3 5 | |
| Carcass ID Number | 2 1 0 | 2 3 1 | 2 1 3 | | 2 4 2 | 2 2 5 | 2 | 1 | 1 | 1 | 0 | | 1 | | 2 | 2 | 2 2 3 3 5 8 | 3 4 | . 4 | 1 | | 2 0 3 | 2 0 9 | 2 3 4 | | Total Tissues/ Tumors |
| Genital System | | | | | | | | | | | | | | | | | | | | | | | | | | |
| Epididymis | + | + | + | + | + | + | + | + | + | + | + | + | + | + | + | + - | + - | + + | | + | + | + | + | + | + | 50 |
| Preputial gland | + | + | + | + | + | + | | + | + | + | + | + | + | + | + | + - | + - | + + | | + | + | + | + | + | + | 50 |
| Carcinoma | | | | | | | | X | | | | | | | | | | | | | | | | | | 2 |
| Prostate | + | + | + | + | + | + | + | + | + | + | | | + | + | + | + - | + - | + + | | + | + | + | + | + | + | 50 |
| Adenoma Seminal vesicle | | | | X | | | | | | | | X | | | | | | | | | | | | | | 2 50 |
| Carcinoma | + | + | + | + | + | + | + | + | + | + | + | + | + | + | + | + . | | | | - | + | + | + | + | + | 1 |
| Sarcoma, metastatic, uncertain primary site | | | | | | | | | | | | | | | | | | | | | | | | | | 1 |
| Testes | + | + | + | + | + | + | + | + | + | + | + | + | + | + | + | + - | + - | + + | - - | + | + | + | + | + | + | 50 |
| Bilateral, interstitial cell, adenoma | | | X | | | X | | | X | | X | | X | | X | | | X | ζ. | | | X | | | | 18 |
| Interstitial cell, adenoma | | | | X | X | | X | | | X | | X | | | | | | | 2 | Κ. | X | | X | | X | 13 |
| Hematopoietic System | | | | | | | | | | | | | | | | | | | | | | | | | | |
| Bone marrow | + | + | + | + | + | + | + | + | + | + | + | + | + | + | + | + - | + - | + + | - | + | + | + | + | + | + | 50 |
| Lymph node | | | | | | | | + | + | + | | | | | | | | | | | | | | | | 9 |
| Lymph node, bronchial | M | + | + | + | + | M | M | M | + | M | + | M | M | + | + | Μ . | + 1 | M N | Л - | + | + | M | + | M | + | 30 |
| Lymph node, mandibular | + | + | + | + | + | M | + | + | + | + | + | + | + | + | + | + . | + - | + + | | + | + | + | + | + | + | 47 |
| Lymph node, mesenteric | + | + | + | + | + | + | | | | | | | | | | + . | | + + | | | + | + | + | + | + | 50 |
| Lymph node, mediastinal | + | + | + | + | + | + | + | + | + | + | + | M | + | + | + | M · | + - | + + | | + | + | + | + | + | + | 46 |
| Carcinoma, metastatic, seminal vesicle Spleen | | | | | | | | | | | + | + | + | + | + | + - | + - | + + | | | | | | | | 1 50 |
| Carcinoma, metastatic, seminal vesicle | | _ | _ | _ | _ | т | т | т | Τ. | т | т | т | т | т | т | Τ. | т - | | | _ | т | _ | т | _ | _ | 1 |
| Sarcoma, metastatic, uncertain primary site | | | | | | | | | | | | | | | | | | | | | | | | | | 1 |
| Thymus | + | M | + | M | + | + | + | + | M | + | + | + | + | + | + | + - | + - | + + | - 1 | M | + | + | + | M | M | 42 |
| Integumentary System | | | | | | | | | | | | | | | | | | | | | | | | | | |
| Mammary gland | | _ | _ | + | М | M | _ | М | _ | + | _ | + | + | _ | М | M · | | + + | | | _ | _ | _ | + | M | 34 |
| Fibroadenoma | | ' | | | 141 | 111 | ' | 141 | ' | | | ' | ' | ' | 141 | | X | | | ' | | | ' | | 141 | 1 |
| Skin | + | + | + | + | + | + | + | + | + | + | + | + | + | + | + | | + - | + + | - - | + | + | + | + | + | + | 48 |
| Keratoacanthoma | | | X | | | | | | | | | | | | | | | | | | | | X | | | 5 |
| Sarcoma, metastatic, uncertain primary site | | | | | | | | | | | | | | | | | | | | | | | | | | 1 |
| Sebaceous gland, adenoma | | | X | | | | | | | | | | | | | | | | | | | | | | | 1 |
| Subcutaneous tissue, fibroma | | | | | | | | | | X | | | | | | | | | | | | | | | | 1 |
| Subcutaneous tissue, fibrosarcoma Subcutaneous tissue, lipoma | | | | | | | | | | | | | | X | | | | | | | X | | | | | 2 1 |
| · | | | | | | | | | | | | | | | | | | | | | | | | | | - |
| Musculoskeletal System | | | | | | | | | | | | | | | | | | | | | | | | | | 50 |
| Bone Chardoma | + | + | + | + | + | + | + | + | + | + | + | + | + | + | + | + - | + - | + + | - | + | + | + | + | + | + | 50 1 |
| Chordoma Osteosarcoma | | | X | | X | | | | | | | | | | | | | | | | | | | | | $\frac{1}{3}$ |
| Skeletal muscle | | | Л | | Λ | | | | | | | | | | | | | | | | | | | | | 2 |
| Carcinoma, metastatic, seminal vesicle | | | | | | | | | | | | | | | | | | | | | | | | | | 1 |
| Sarcoma, metastatic, uncertain primary site | | | | | | | | | | | | | | | | | | | | | | | | | | 1 |
| Nervous System | | | | | | | | | | | | | | | | | | | | | | | | | | |
| Brain | + | + | + | + | + | + | + | + | + | + | + | + | + | + | + | + - | + - | + 4 | - - | + | + | + | + | + | + | 50 |
| | ' | , | | ' | | | | | | | | | ' | | | • | | | ' | | • | | | | | 00 |

TABLE A2 Individual Animal Tumor Pathology of Male Rats in the 2-Year Inhalation Study of Cobalt Sulfate Heptahydrate: $0.3\ mg/m^3$

| | | | | | | | | | | | | | | | | | | | | | | | | | | |
|--|-------------|-------------|-------------|-------------|-------------|-------------|-------------|-------------|-------------|-------------|-------------|-------------|-------------|-------------|-------------|-------------|-------------|-------------|-------------|-------------|-------------|-------------|-------------|-------------|-------------|--|
| Number of Days on Study | 4 0 8 | 7 | 4 7 5 | 4 9 5 | 5 4 1 | 5 5 4 | 5 7 6 | 5 7 9 | 5 8 9 | 5 8 9 | 6 0 0 | 6 1 0 | 6 2 9 | 6 2 9 | 6 3 1 | 6 3 1 | 6 3 2 | 6 3 8 | 6 3 8 | 6 4 5 | 6 4 6 | 6 4 9 | 6 5 2 | 6 6 3 | 6 6 9 | |
| Carcass ID Number | 2 3 3 | 2 2 0 | 2 0 7 | 2 4 6 | 2 3 7 | 2 0 6 | 2 2 9 | 2 0 5 | 2 2 7 | 2 4 9 | 2 3 6 | 2 3 0 | 2 2 2 | 2 2 6 | 2 3 9 | 2 4 0 | 2 1 9 | 2 1 1 | 2 4 7 | 2 5 0 | 2 0 4 | 2 3 2 | 2 4 5 | 2 1 5 | 2 4 8 | |
| Respiratory System Larynx Lung Alveolar/bronchiolar adenoma Carcinoma, metastatic, seminal vesicle | + + | + | + | + | + | + | + | + | +++ | + + X | + | + | + | + | + | + + X | + | + | + | + | + | + | + | + | A + | |
| Osteosarcoma, metastatic, bone Nose Trachea | + | + | + | + | + | + | + | + | + | + | + | + | + | + | + | X + + | + | + | + | + | + | + | + | + | + | |
| Special Senses System None | | | | | | | | | | | | | | | | | | | | | | | | | | |
| Urinary System Kidney Sarcoma, metastatic, uncertain primary site Urinary bladder | + | + | - + | + | + X + | + | + | + | + | + | + | + | + | + | + | + | + | + | + | + | + | + | + | + | + | |
| Systemic Lesions Multiple organs Leukemia mononuclear Mesothelioma malignant | + | + | - + X | + | + | + | + X | + X | + X | + | + X | + | + X | + | + X | + X | + X | + X | |

TABLE A2 Individual Animal Tumor Pathology of Male Rats in the 2-Year Inhalation Study of Cobalt Sulfate Heptahydrate: $0.3\ mg/m^3$

| Number of Days on Study | 6 7 1 | 6 7 8 | 6 8 0 | 6 8 0 | 6 8 1 | 6 9 1 | 6 9 4 | 7 0 1 | 7 1 9 | 7 2 2 | 7 3 4 | 7 3 5 | 7 3 5 | 7 3 5 | 7 3 5 | 7 3 5 | |
|---|-------------|-------------|-------------|-------------|-------------|-------------|-------------|-------------|-------------|-------------|-------------|-------------|-------------|-------------|-------------|-------------|-------------|-------------|-------------|-------------|-------------|-------------|-------------|-------------|-------------|-----------------------------|
| Carcass ID Number | 2 1 0 | 2 3 1 | 2 1 3 | 2 2 4 | 2 4 2 | 2 2 5 | 2 2 8 | 2 1 8 | 2 1 6 | 2 1 7 | 2 0 2 | 2 0 8 | 2 1 2 | 2 1 4 | 2 2 1 | 2 2 3 | 2 3 5 | 2 3 8 | 2 4 3 | 2 4 4 | 2 0 1 | 2 0 3 | 2 0 9 | 2 3 4 | 2 4 1 | Total Tissues/ Tumors |
| Respiratory System | | | | | | | | | | | | | | | | | | | | | | | | | | |
| Larynx | + | + | + | + | + | + | + | + | + | + | + | + | + | + | + | + | + | + | + | + | + | + | + | + | + | 49 |
| Lung | + | + | + | + | + | + | + | + | + | + | + | + | + | + | + | + | + | + | + | + | + | + | + | + | + | 50 |
| Alveolar/bronchiolar adenoma | | | | | | | | | | | | | | X | | | | | | | | | X | | | 4 |
| Carcinoma, metastatic, seminal vesicle | | | | | | | | | | | | | | | | | | | | | | | | | | 1 |
| Osteosarcoma, metastatic, bone | | | | | | | | | | | | | | | | | | | | | | | | | | 1 |
| Nose | + | + | + | + | + | + | + | + | + | + | + | + | + | + | + | + | + | + | + | + | + | + | + | + | + | 50 |
| Trachea | + | + | + | + | + | + | + | + | + | + | + | + | + | + | + | + | + | + | + | + | + | + | + | + | + | 50 |
| Special Senses System None | | | | | | | | | | | | | | | | | | | | | | | | | | |
| Urinary System | | | | | | | | | | | | | | | | | | | | | | | | | | |
| Kidney | + | + | + | + | + | + | + | + | + | + | + | + | + | + | + | + | + | + | + | + | + | + | + | + | + | 50 |
| Sarcoma, metastatic, uncertain primary site | | | | | | | | | | | | | | | | | | | | | | | | | | 1 |
| Urinary bladder | + | + | + | + | + | + | + | + | + | + | + | + | + | + | + | + | + | + | + | + | + | + | + | + | + | 50 |
| Systemic Lesions | | | | | | | | | | | | | | | | | | | | | | | | | | |
| Multiple organs | + | + | + | + | + | + | + | + | + | + | + | + | + | + | + | + | + | + | + | + | + | + | + | + | + | 50 |
| Leukemia mononuclear | X | | | | X | X | X | X | X | X | | | X | X | | | X | | X | X | | X | | X | X | 32 |
| Mesothelioma malignant | | | | | X | | | | | | | | | | X | | | | | | | | | | | 2 |

TABLE A2 Individual Animal Tumor Pathology of Male Rats in the 2-Year Inhalation Study of Cobalt Sulfate Heptahydrate: $1.0\ mg/m^3$

| Number of Days on Study | 2 7 | 3 | 4 6 | 0 | 5 1 | 5 2 | 3 | | | 1 | 1 | 3 | 3 | 3 | 4 | 4 | 5 | 6 5 | 6 5 | | 6 7 | 6 7 | 6 7 | 6 8 | 6 9 | |
|------------------------------------|--------|--------|--------|---|--------|--------|---|--------|----|---|---|---|---|---|--------|---|---|--------|--------|--------|--------|--------|--------|--------|--------|--|
| | 2 | 5 | 7 | 9 | 8 | 6 | 4 | 1 | 2 | 1 | 1 | 0 | 1 | 2 | 2 | 9 | 2 | 4 | 7 | 1 | 3 | 3 | 8 | 1 | 4 | |
| | 4 | | 4 | | 4 | | | 4 | | | 4 | | | | 4 | | 4 | | 4 | | 4 | 4 | 4 | 4 | | |
| Carcass ID Number | 2 0 | 0 6 | | | | 2 2 | | 0 3 | | | | | | | 4 1 | | | 1 7 | 1 3 | 3 9 | 2 5 | 2 7 | 2 4 | 3 4 | 0 7 | |
| Alimentary System | | | | | | | | | | | | | | | | | | | | | | | | | | |
| Esophagus | + | + | + | + | + | + | + | + | + | + | + | + | + | + | + | + | + | + | + | + | + | + | + | + | + | |
| Intestine large, colon | + | + | + | + | Α | + | + | + | + | + | + | + | + | + | + | + | + | + | + | + | + | + | + | + | + | |
| Intestine large, rectum | + | + | + | + | Α | + | + | + | + | + | + | + | + | + | + | + | + | + | + | + | + | + | + | + | + | |
| Intestine large, cecum | + | + | + | + | Α | + | + | Α | + | + | + | + | + | + | + | + | + | + | + | + | + | + | + | + | + | |
| Intestine small, duodenum | + | + | + | + | Α | + | + | A | + | + | + | + | + | + | + | + | + | + | + | + | + | + | + | + | + | |
| Intestine small, jejunum | A | + | + | + | Α | + | | Α | | + | + | + | + | + | + | + | + | + | + | + | + | + | + | + | + | |
| Intestine small, ileum | A | + | + | + | Α | | | | + | | + | + | + | + | + | + | + | + | + | + | + | + | + | + | + | |
| Liver | + | + | + | + | A | | + | A | + | + | + | + | + | + | + | + | + | + | + | + | + | + | + | + | + | |
| Hepatocellular adenoma | | | | | | X | | | | | | | | | | | | | | | | | | | | |
| Mesentery | | | | | + | | | + | | | | | + | | | | | | + | | + | | | | + | |
| Fat, lipoma | | | | | | | | | | | | | | | | | | | | | | | | | X | |
| Pancreas | + | + | + | + | Α | + | + | A | + | + | + | + | + | + | + | + | + | + | + | + | + | + | + | + | + | |
| Adenoma | | | | | | | | | | | | | | | | | | | | | | | X | | | |
| Carcinoma | | | | | | | | | | | | | | | | | | | | | | | | | | |
| Salivary glands | + | + | + | + | + | + | + | + | + | + | + | + | + | + | + | + | + | + | + | + | + | + | + | + | + | |
| Stomach, forestomach | + | + | + | + | A | + | + | + | + | + | + | + | + | + | + | + | + | + | + | + | + | + | + | + | + | |
| Stomach, glandular | + | + | + | + | A | + | + | Α | + | + | + | + | + | + | + | + | + | + | + | + | + | + | + | + | + | |
| Tooth | | | | | | | | | | | | | | | | | | | | | | | | | | |
| Cardiovascular System | | | | | | | | | | | | | | | | | | | | | | | | | | |
| Heart | + | + | + | + | + | + | + | + | + | + | + | + | + | + | + | + | + | + | + | + | + | + | + | + | + | |
| Endocrine System | | | | | | | | | | | | | | | | | | | | | | | | | | |
| Adrenal cortex | + | + | + | + | Α | + | + | Α | + | + | + | + | + | + | + | + | + | + | + | + | + | + | + | + | + | |
| Adenoma | | | | | | | | | | | | | | | | | | X | | | | | | | | |
| Carcinoma | | | | | | | | | | | | | | | | | | | | X | | | | | | |
| Adrenal medulla | + | + | + | + | A | + | + | + | + | + | + | + | + | + | + | + | + | + | + | + | + | + | + | + | + | |
| Pheochromocytoma malignant | | | | | | | | | | | | | | | | | | | | | X | | | | | |
| Pheochromocytoma complex | | | | | | | | | | | | | | | | | | | | | | | | | | |
| Pheochromocytoma benign | | | | | | _ | | X | | | | _ | | X | X | | | | X | X | | X | | X | | |
| Bilateral, pheochromocytoma benign | | | | | | X | | | | | | X | | | | | | | | | | | | | | |
| Islets, pancreatic | + | + | + | + | A | + | + | A | + | + | + | + | + | + | + | + | + | + | + | + | + | + | + | + | + | |
| Adenoma | | | | X | | | | | | | | X | | | | | | | | | | | | | | |
| Carcinoma | | | | | | | | | | | | | | | | | | | X | _ | | | | X | | |
| Parathyroid gland | + | + | + | + | | + | | | | | | | | | + | | | | | | | | + | + | + | |
| Pituitary gland | + | + | | | | | | | | | | | | | + | | | | | | | | + | | | |
| Pars distalis, adenoma | | | | | X | | | | | | | | | | X | | | | | | | | | | | |
| Thyroid gland | + | + | + | + | A | + | + | A | + | + | + | + | + | + | + | | + | + | + | + | + | + | + | + | + | |
| C-cell, adenoma | | | | | | | | | ٠, | | | | | | | X | | | | | | | | | | |
| C-cell, carcinoma | | | | | | | | | X | | | | | | | X | | | | | | | | | | |

TABLE A2 Individual Animal Tumor Pathology of Male Rats in the 2-Year Inhalation Study of Cobalt Sulfate Heptahydrate: $1.0\ mg/m^3$

| Number of Days on Study | 6 9 9 | 7 0 9 | 7 1 3 | 7 2 9 | 7 3 4 | 7 3 5 | 7 3 5 | 7 3 5 | 7 3 5 | |
|------------------------------------|-------------|-------------|-------------|-------------|-------------|-------------|-------------|-------------|-------------|-------------|-------------|-------------|-------------|-------------|-------------|-------------|-------------|-------------|-------------|-------------|-------------|-------------|-------------|-------------|-------------|-----------------------------|
| Carcass ID Number | 4 4 0 | 4 1 8 | 4 0 5 | 4 3 2 | 4 0 2 | 4 0 4 | | 4 1 0 | 4 1 4 | 4 1 5 | 4 1 9 | 4 2 6 | 4 2 9 | 4 3 0 | 3 | 4 3 5 | 4 3 6 | 4 4 2 | 4 4 3 | 4 4 5 | 4 4 9 | 4 1 6 | 4 2 3 | 4 2 8 | 4 4 7 | Total Tissues/ Tumors |
| Alimentary System | | | | | | | | | | | | | | | | | | | | | | | | | | |
| Esophagus | + | + | + | + | + | + | + | + | + | + | + | + | + | + | + | + | + | + | + | + | + | + | + | + | + | 50 |
| Intestine large, colon | + | + | + | + | + | + | + | + | + | + | + | + | + | + | + | + | + | + | + | + | + | + | + | + | + | 49 |
| Intestine large, rectum | + | + | + | + | + | + | + | + | + | + | + | + | + | + | + | + | + | + | + | + | + | + | + | + | + | 49 |
| Intestine large, cecum | + | + | + | + | + | + | + | + | + | + | + | + | + | + | + | + | + | + | + | + | + | + | + | + | + | 48 |
| Intestine small, duodenum | + | + | + | + | + | + | + | + | + | + | + | + | + | + | + | + | + | + | + | + | + | + | + | + | + | 48 |
| Intestine small, jejunum | + | + | + | + | + | + | + | + | + | + | + | + | + | + | + | + | + | + | + | + | + | + | + | + | + | 47 |
| Intestine small, ileum | + | + | + | + | + | + | + | + | + | + | + | + | + | + | + | + | + | + | + | + | + | + | + | + | + | 47 |
| Liver | + | + | + | + | + | + | + | + | + | + | + | + | + | + | + | + | + | + | + | + | + | + | + | + | + | 48 |
| Hepatocellular adenoma | | - | | | | | | | | | | | | | | | | | | | | | | | | 1 |
| Mesentery | + | | | | + | | | | | | | | | | | + | + | | | | | + | | | | 11 |
| Fat, lipoma | | | | | | | | | | | | | | | | | | | | | | | | | | 1 |
| Pancreas | + | + | + | + | + | + | + | + | + | + | + | + | + | + | + | + | + | + | + | + | + | + | + | + | + | 48 |
| Adenoma | | Ċ | | | | Ċ | | | · | • | | | | | | • | | | | · | | | | · | • | 1 |
| Carcinoma | | | | | | | X | | | | | | | | | | | | | | | | | | | 1 |
| Salivary glands | + | + | + | + | + | + | + | + | + | + | + | + | + | + | + | + | + | + | + | + | + | + | + | + | + | 50 |
| Stomach, forestomach | + | + | + | + | + | + | + | + | + | + | + | + | + | + | + | + | + | + | + | + | + | + | + | + | + | 49 |
| Stomach, glandular | + | + | + | + | + | + | + | + | + | + | + | + | + | + | + | + | + | + | + | + | + | + | + | + | + | 48 |
| Γooth | · | Ċ | | · | | Ċ | • | | | | | | | | | + | | | | | | | | | | 1 |
| Cardiovascular System | | | | | | | | | | | | | | | | | | | | | | | | | | |
| Heart | + | + | + | + | + | + | + | + | + | + | + | + | + | + | + | + | + | + | + | + | + | + | + | + | + | 50 |
| Endocrine System | | | | | | | | | | | | | | | | | | | | | | | | | | |
| Adrenal cortex | + | + | + | + | + | + | + | + | + | + | + | + | + | + | + | + | + | + | + | + | + | + | + | + | + | 48 |
| Adenoma | | | | | | | | | | | | | | | | | | | | | | | | | | 1 |
| Carcinoma | | | | | | | | | | | | | | | | | | | | | | | | | | 1 |
| Adrenal medulla | + | + | + | + | + | + | + | + | + | + | + | + | + | + | + | + | + | + | + | + | + | + | + | + | + | 49 |
| Pheochromocytoma malignant | | | | | | | X | | | | | | | | | | | | | | | | | | | 2 |
| Pheochromocytoma complex | | | | X | | | | | | | | | | | | | | | | | | | | | | 1 |
| Pheochromocytoma benign | X | | | | X | | X | | | | | | | | | X | X | | X | X | X | X | | X | | 17 |
| Bilateral, pheochromocytoma benign | | | | | | | | | X | | | X | X | | | | | | | | | | | | X | 6 |
| Islets, pancreatic | + | + | + | + | + | + | + | + | | + | + | | | + | + | + | + | + | + | + | + | + | + | + | + | 48 |
| Adenoma | | | | | | | | | | | X | | + | | | | | | X | | | X | | | | 5 |
| Carcinoma | | | | | | | | | | | | X | | | | | | | | | | | | | | 4 |
| Parathyroid gland | + | + | + | + | + | + | + | + | + | + | + | + | + | + | + | + | + | + | + | + | + | + | + | + | + | 49 |
| Pituitary gland | + | + | + | + | + | + | + | + | + | + | + | + | + | + | + | + | + | + | + | + | + | + | + | + | + | 50 |
| Pars distalis, adenoma | X | X | X | X | X | | X | X | | | | | X | | | X | X | | | X | X | X | | | X | 42 |
| Thyroid gland | + | + | + | + | | + | + | + | | | + | + | | + | | + | + | + | + | + | + | + | + | + | + | 48 |
| C-cell, adenoma | | | | | | | | X | | | | | | X | | | | | | | | | | | | 3 |
| C-cell, carcinoma | | | X | | | | | | | | | | | | | | | | | X | | | | | | 4 |

TABLE A2 Individual Animal Tumor Pathology of Male Rats in the 2-Year Inhalation Study of Cobalt Sulfate Heptahydrate: $1.0\ mg/m^3$

| Number of Days on Study | 2 7 2 | 4 3 5 | 4 6 7 | 5 0 9 | 5 1 8 | 5 2 6 | 3 | 5 8 1 | 8 | 1 | 1 | 6 3 0 | 6 3 1 | 3 | 4 | 6 4 9 | 6 5 2 | 6 5 4 | 6 5 7 | 6 7 1 | 6 7 3 | 6 7 3 | 6 7 8 | 6 8 1 | 6 9 4 | |
|--|-------------|-------------|-------------|-------------|-------------|-------------|-------------|-------------|------|-------------|-------------|-------------|-------------|------|-------------|-------------|-------------|-------------|-------------|-------------|-------------|-------------|-------------|-------------|-------------|--|
| Carcass ID Number | 4 2 0 | 4 0 6 | | 4 2 1 | 4 4 4 | 4 2 2 | 1 | 4 0 3 | 0 | 4 0 9 | 4 | 4 | 4 3 7 | 3 | 4 | 4 5 0 | 4 1 1 | 4 1 7 | 1 | 4 3 9 | 4 2 5 | 4 2 7 | 4 2 4 | 4 3 4 | 4 0 7 | |
| Genital System Epididymis | + | + | + | + | + | + | + | + | + | + | + | + | + | + | + | + | + | + | + | + | + | + | + | + | + | |
| Preputial gland Adenoma Bilateral, adenoma | + | + | + | + | A | + | + | + | + | + | + | + | + | + | + | + | + | + X | + | + | + | + | + | + | + v | |
| Prostate Adenoma | + | + | + | + | A | + | + | + | + | + | + | + | + | + | + | + | + | + | + | + | + | + X | + | + | X + | |
| Seminal vesicle Testes Bilateral, interstitial cell, adenoma Interstitial cell, adenoma | + | + | + | + | A + | + | + + X | + | | + + X | + + X | | + | | + + X | | | + + X | + | | + + X | | + + X | + | + + X | |
| Hematopoietic System | | | | | | | | | | | | | | | | | | | | | | | | | | |
| Bone marrow Lymph node Lymph node, bronchial | + N | + 1 + | + | | A A | | + | A + | | + | | + | | + | + | + | + | + M | + M | + | + | +++++ | ++++++ | + | + M | |
| Lymph node, mandibular Lymph node, mesenteric | + | + | + | + | + A | M + | + | ++ | + | + | + | + | + | + | + | + | + | + | + | + | M + | | + | + | + + | |
| Lymph node, mediastinal Spleen Thymus Thymoma benign | + + | ++++ | + + | +++ | A | М + М | + | A + + | ++++ | ++++ | ++++ | ++++ | ++++ | ++++ | ++++ | ++++ | ++++ | ++++ | M + + | ++++ | ++++ | + + M | + + + | +++++ | M + + | |
| Integumentary System | | | | | | | М | м | | м | M | | м | | | | | | | | M | | | M | | |
| Mammary gland Fibroadenoma Skin | + | + | + | + | + | + | + | IVI + | + | + | + | + | M + | + | + | + | т Х + | + | + | + | + | + | + | + | + | |
| Subcutaneous tissue, fibroma Subcutaneous tissue, fibrosarcoma Subcutaneous tissue, lipoma | | | | | | | | | | | | | | | | | | | | X | | X X | | | | |
| Musculoskeletal System Bone Skeletal muscle | + | + | + | + | + | + | + | + | + | + | + | + | + | + | + | + | + | + | + | + | + | + | ++ | + | + | |
| Nervous System Brain | + | | + | + | + | + | + | + | + | + | + | + | + | + | + | + | + | + | + | + | + | + | + | + | + | |
| Astrocytoma malignant Spinal cord | X | + | | | | | | | | | | | | | | | | | | | | | | | | |
| Respiratory System Larynx Lung Alveolar/bronchiolar adenoma | I + | + | + | + | + A | + | + | A A | + | + + X | + | + | + | + | + | + | + | + | + | + | + | + | + | ++ | + + | |
| Alveolar/bronchiolar carcinoma Nose Trachea | + | + | + | + | A | + | + | + | + | + | + | + | + | + | + | + | X + | + | + | + | + | + | + | + | + | |

TABLE A2 Individual Animal Tumor Pathology of Male Rats in the 2-Year Inhalation Study of Cobalt Sulfate Heptahydrate: $1.0\ mg/m^3$

| V 1 6D G 1 | 6 | | 7 | 7 | 7 | 7 | 7 7 | 7 7 | 7 | 7 | 7 | 7 | 7 | 7 | 7 | 7 | 7 | 7 | 7 | 7 | 7 | 7 | 7 | 7 | |
|---|-------------|--------|-------------|-------------|--------|--------|-------------------|------------|-----|-------------|-------------|-------------|-------------|--------|---------------|----------|--------------|--------|--------------|--------|-------------|-------------|-------------|-------------|-----------------------------|
| Number of Days on Study | 9 | 0 9 | 3 | 2 9 | 3 4 | 3 4 | | 3 3 4 4 | - | 3 4 | 3 4 | 3 4 | 3 4 | 3 4 | - | | | - | 3 4 | 3 4 | 3 5 | 3 5 | 3 5 | 3 5 | |
| Carcass ID Number | 4 4 0 | 1 | 4 0 5 | 4 3 2 | 0 | 0 | 4 4 0 1 8 (| 1 1 | 1 | 4 1 9 | 4 2 6 | 4 2 9 | 4 3 0 | | 3 | 3 | 4 | | 4 | | 4 1 6 | 4 2 3 | 4 2 8 | 4 4 7 | Total Tissues/ Tumors |
| Genital System | | | | | | | | | | | | | | | | | | | | | | | | | |
| Epididymis | + | + | + | + | + | + | + - | + + | - + | + | + | + | + | + | + | + | + | + | + | + | + | + | + | + | 50 |
| Preputial gland Adenoma | + | + | + | + | + | + | + - | + + | - + | + | + | + | + | + | + | + | + | + | + | + | + | + | + | + | 49 |
| Adenoma Bilateral, adenoma | | | | | | | | | | | | | | | | | | | | | | | | | 1 |
| Prostate | | | | | | | | | | | | | | | | | | | | | | | | | 49 |
| Adenoma | 7 | | _ | | _ | т | т - | т т | | X | т | _ | X | т | Τ. | X | т | Τ | Τ | т | _ | _ | _ | _ | 43 |
| Seminal vesicle | + | + | + | + | + | + | + - | + + | - + | + | + | + | + | + | | | + | + | + | + | + | + | + | + | 49 |
| Testes | + | + | + | + | + | + | + - | + + | - + | + | + | + | + | | | | | + | + | + | + | + | + | + | 50 |
| Bilateral, interstitial cell, adenoma | Х | | | X | | X | | χ | X | | | X | | | X | | | | X | | | X | X | X | 26 |
| Interstitial cell, adenoma | | | X | | X | | | | | | | | X | | | | | X | | | X | | | | 7 |
| Hematopoietic System | | | | | | | | | | | | | | | | | | | | | | | | | |
| Bone marrow | + | + | + | + | + | + | + - | + + | - + | + | + | + | + | + | + | + | + | + | + | + | + | + | + | + | 48 |
| Lymph node | | + | + | | | | | | | | | | | + | + | | | | + | | | | | | 9 |
| Lymph node, bronchial | + | + | + | + | + | + | + 1 | VI + | - + | M | + | + | + | + | + | | | + | + | + | + | + | M | | 41 |
| Lymph node, mandibular | + | + | + | + | + | + | + - | + + | - + | + | + | + | + | + | + | | + | + | + | + | + | + | + | M + | 47 48 |
| Lymph node, mesenteric Lymph node, mediastinal | + | + | + | + | + | + | + - | + + | - + | + | + | + | + | + | + | | | + M | + | + | IVI | + | + | + | 46 |
| Spleen | + | + | + | + | + | + | + - | + + | - + | + | + | + | + | + | + | + | + | IVI | + | + | + | + | + | + | 49 |
| Thymus | | + | + | + | + | + | + - | | - + | + | + | + | + | + | ⊤ + | ⊤ | + | + | + | + | + | + | + | + | 47 |
| Thymoma benign | ' | ' | | , | | | | | ľ | Ċ | | ' | | | ' | | | | X | | ' | | | | 1 |
| Integumentary System | | | | | | | | | | | | | | | | | | | | | | | | | |
| Mammary gland | + | + | M | +] | M | + | + 1 | M + | - + | + | + | M | M | + | + : | M | + | + | + | + | + | + | + | M | 36 |
| Fibroadenoma | | | | | | | | | | | | | | | | | | | | | | X | | | 2 |
| Skin | + | + | + | + | + | + | + - | + + | + | + | + | + | + | + | + | | | + | + | + | + | + | + | + | 50 |
| Subcutaneous tissue, fibroma | | | | | | | | | | | | | | | | | X | | | | | | | | 2 |
| Subcutaneous tissue, fibrosarcoma | | | | | | | | | | | | | | | | | | | | | | | | | 1 |
| Subcutaneous tissue, lipoma | | | | | | | | | | | | | | | | | | | | | | | | | 1 |
| Musculoskeletal System | | | | | | | | | | | | | | | | | | | | | | | | | 50 |
| Bone Skeletal muscle | + | + | + | + | + | + | + - | + + | - + | + | + | + | + | + | + | + | + | + | + | + | + | + | + | + | 50 1 |
| Nervous System | | | | | | | | | | | | | | | | | | | | | | | | | |
| Brain | + | + | + | + | + | + | + - | + + | - + | + | + | + | + | + | + | + | + | + | + | + | + | + | + | + | 50 |
| Astrocytoma malignant | | | | | | | | | | | | | | | | | | | | | | | | | 1 |
| Spinal cord | | | | | | | | | | | | | | | | | | | | | | | | | 1 |
| Respiratory System | | | | | | | | | | | | | | | | | | | | | | | | | |
| Larynx | + | + | + | + | + | + | + - | + + | + | + | + | + | + | + | + | + | + | + | + | + | + | + | + | + | 48 |
| Lung | + | + | + | + | + | + | + - | + + | + | + | + | + | + | + | + | + | + | + | + | + | + | + | + | + | 48 |
| Alveolar/bronchiolar adenoma | | | | | | | | | | | | | | | | | | | | | | | | | 1 |
| Alveolar/bronchiolar carcinoma | X | | | | | | | | | | | | | | | | | | X | | | | | | 3 |
| Nose | + | + | + | + | + | + | + - | + + | - + | + | + | + | + | + | + | + | + | + | + | + | + | + | + | + | 49 |
| Trachea | + | + | + | + | + | + | + - | + + | - + | + | + | + | + | + | + | + | + | + | + | + | + | + | + | + | 48 |
| Special Senses System | | | | | | | | | | | | | | | | | | | | | | | | | 4 |
| Eye | | | | | | | | | | + | | | | | | | | | | | | | | | 1 |

TABLE A2 Individual Animal Tumor Pathology of Male Rats in the 2-Year Inhalation Study of Cobalt Sulfate Heptahydrate: $1.0\ mg/m^3$

| Number of Days on Study | 2 7 2 | 4 3 5 | 4 6 7 | 5 0 9 | 5 1 8 | 5 2 6 | 5 3 4 | 5 8 1 | 5 8 2 | 6 1 1 | 6 1 1 | 6 3 0 | 6 3 1 | 6 3 2 | 6 4 2 | 6 4 9 | 6 5 2 | 6 5 4 | 6 5 7 | 6 7 1 | 6 7 3 | 6 7 3 | 6 7 8 | 6 8 1 | 6 9 4 | |
|--|-------------|-------------|-------------|-------------|-------------|-------------|-------------|-------------|-------------|-------------|-------------|-------------|-------------|-------------|-------------|-------------|-------------|-------------|-------------|-------------|-------------|-------------|-------------|-------------|-------------|--|
| Carcass ID Number | 4 2 0 | 4 0 6 | 4 3 8 | 4 2 1 | 4 4 4 | 4 2 2 | 4 1 2 | 4 0 3 | 4 0 1 | 4 0 9 | 4 4 6 | 4 4 8 | 4 3 7 | 4 3 3 | 4 4 1 | 4 5 0 | 4 1 1 | 4 1 7 | 4 1 3 | 4 3 9 | 4 2 5 | 4 2 7 | 4 2 4 | 4 3 4 | 4 0 7 | |
| Urinary System | | | | | | | | | | | | | | | | | | | | | | | | | | |
| Kidney Renal tubule, adenoma | + | + | + | + | A | + | + | A | + | + | + | + | + | + | + | + | + | + | + | + | + | + | + | + | + X | |
| Urinary bladder | + | + | + | + | A | + | + | A | + | + | + | + | + | + | + | + | + | + | + | + | + | + | + | + | + | |
| Systemic Lesions | | | | | | | | | | | | | | | | | | | | | | | | | | |
| Multiple organs | + | + | + | + | + | + | + | + | + | + | + | + | + | + | + | + | + | + | + | + | + | + | + | + | + | |
| Leukemia mononuclear Mesothelioma malignant | | X | | X | | | Х | X | | X | X | | X | | X | X | | X | | X | Х | Х | X | X | | |

TABLE A2 Individual Animal Tumor Pathology of Male Rats in the 2-Year Inhalation Study of Cobalt Sulfate Heptahydrate: $1.0\ mg/m^3$

| Number of Days on Study | | 6 9 9 | 7 0 9 | 7 1 3 | 7 2 9 | 7 3 4 | 7 3 5 | 7 3 5 | 7 3 5 | 7 3 5 | |
|--|--------|-------------|-------------|-------------|-------------|-------------|-------------|-------------|-------------|-------------|-------------|-------------|-------------|-------------|-------------|-------------|-------------|-------------|-------------|-------------|-------------|-------------|-------------|-------------|-------------|-------------|-----------------------------|
| Carcass ID Number | | 4 4 0 | 4 1 8 | 4 0 5 | 4 3 2 | 4 0 2 | 4 0 4 | 4 0 8 | 4 1 0 | 4 1 4 | 4 1 5 | 4 1 9 | 4 2 6 | 4 2 9 | 4 3 0 | 4 3 1 | 4 3 5 | 4 3 6 | 4 4 2 | 4 4 3 | 4 4 5 | 4 4 9 | 4 1 6 | 4 2 3 | 4 2 8 | 4 4 7 | Total Tissues/ Tumors |
| Urinary System Kidney Renal tubule, adenoma Urinary bladder | | + | + | + | + | + | + | + | + | + | + | + | + | + | + | + | + | + | + | + | + | + | + | + | | + | 48 1 48 |
| Systemic Lesions Multiple organs Leukemia mononuclear Mesothelioma malignant | - - | + | + X | + X | + X | + | + | + X | + | + | + | + X | + X | + | + | + X | + X | + X | + X | + | + X | + X | + X | + X | + | + X | 50 29 2 |

TABLE A2 Individual Animal Tumor Pathology of Male Rats in the 2-Year Inhalation Study of Cobalt Sulfate Heptahydrate: 3.0 mg/m^3

| Number of Days on Study | 4 | 4 6 | 4 6 | 5 1 | | | | | 5 5 6 6 | | | 5 8 | | | 6 6 | | 6 1 | 6 1 | 6 3 | 6 3 | 6 3 | 6 4 | 6 4 |
|--------------------------------------|-----|--------|----------|----------|--------|----------|--------|----------|------------|-----|-----|--------|---|-----|-----|------------|--------|--------|--------|----------|----------|----------|--------|
| | 1 | 3 | 3 | 1 | | | | | 2 7 | | | | | | 3 4 | | 1 | 1 | 2 | 8 | 8 | 3 | 6 |
| Carcass ID Number | 6 2 | 6 1 | 6 1 | 6 0 | 6 1 | | | 6 (| | 6 | | | | 6 2 | 6 6 | | 6 | | 6 1 | 6 2 | 6 | 6 2 | 6 1 |
| Carcass 1D Number | 8 | | | 7 | - | | 4 | | 3 4 0 1 | | | | | | | | | 4 9 | | | 3 9 | | |
| Alimentary System | | | | | | | | | | | | | | | | | | | | | | | |
| Esophagus | + | + | + | + | + | + | + | + - | + + | - + | + | + | + | + | + - | + + | + | + | + | + | + | + | + |
| Intestine large, colon | + | + | + | + | + | + | + | + - | + + | - + | - + | + | + | + . | Α - | + + | + | + | + | + | + | + | + |
| Intestine large, rectum | + | + | + | + | + | + | + | + - | + + | - + | + | + | + | + | + - | + + | + | + | + | + | + | + | + |
| Intestine large, cecum | + | + | + | + | + | + | + - | + - | + + | - + | - + | + | + | + . | Α - | + + | + | + | + | + | + | + | + |
| Intestine small, duodenum | + | + | + | + | + | + | + | + - | + + | - 4 | - + | + | + | + . | Α - | + + | + | + | + | + | + | + | + |
| Intestine small, jejunum | | · | <u>.</u> | <u>.</u> | · + | <u>.</u> | · - | · - | + + | - + | - + | + | + | | A - | | | + | + | <u>.</u> | <u>.</u> | <u>.</u> | + |
| Intestine small, ileum | T . | | | _ | - - | + | · · | , . + | . T | - + | | + | + | | A - | | | + | + | | | | + |
| Liver | + | | | _ | _ | Τ. | - | Τ. | | - + | | | _ | | | | | | | | _ | _ | 7" |
| | + | + | + | + | + | + | + | + - | + + | - + | - + | + | + | + | + - | + | + | + | + | + | + | + | + |
| Hepatocellular adenoma | | | | | | | | | | | | | | | | | | | | | | | |
| Mesentery | | | + | | | | | + | | | | | | + | | + | | + | | | | + | + |
| Pancreas | + | + | + | + | + | + | + | + - | + + | - + | + | + | + | + | + - | + + | + | + | + | + | + | + | + |
| Adenoma | | | | | | | | | | | | | | | | | | | | | | | |
| Mixed tumor malignant | | | | | | | | | | | | | | | | | | | | | | | |
| Salivary glands | + | + | + | + | + | + | + | + - | + + | - + | - + | + | + | + | + - | + + | + | + | + | + | + | + | + |
| Stomach, forestomach | + | + | + | + | + | + | + | + - | + + | - + | - + | + | + | + | + - | + + | + | + | + | + | + | + | + |
| Stomach, glandular | + | + | + | + | + | + | + | + - | + + | - + | + | + | + | + | + - | + + | + | + | + | + | + | + | + |
| Schwannoma malignant | | | | | | | | | | | | | | | | | | | | | | | |
| Fongue 5 | | | | | | | | | | | | | | | | | | | | | | | |
| Cooth | | | | | | | | | | | | | | | | | | | | | | | |
| Cardiovascular System | | | | | | | | | | | | | | | | | | | | | | | |
| Blood vessel | | | | | | | | | | + | - | | | | | | | | | | | | |
| Heart | + | + | + | + | + | + | + | + - | + + | - + | + | + | + | + | + - | + + | + | + | + | + | + | + | + |
| | | | | | | | | | | | | | | | | | | | | | | | |
| Endocrine System Adrenal cortex | + | + | + | + | + | + | + - | + - | + + | - 4 | - + | + | + | + | + - | ⊢ + | + | + | + | + | + | + | + |
| Adenoma | | | | | | | | | . 7 | Т. | 1. | X | | | | | | | | | ' | | |
| Adrenal medulla | | _ | _ | _ | _ | _ | _ | _ | | | | + | + | + | + - | | _ | _ | _ | _ | _ | _ | _ |
| | + | т | Т | - | 7 | 7' | т. | ۲. | - 1 | 7 | | - | 7 | т. | | , + | _ | т | т | - | - | - | т |
| Pheochromocytoma malignant | | | | | | | v | | | | | | | | | | | v | | v | | v | |
| Pheochromocytoma benign | | | | | 37 | | X | | | | | | | | | | | X | | X | 37 | X | |
| Bilateral, pheochromocytoma benign | | | | | X | | | | | | | | | | | | | | | | X | | |
| Islets, pancreatic | + | + | + | + | + | + | + | + - | + + | - + | + | + | + | + | + - | + + | + | + | + | + | + | + | + |
| Adenoma | | | | | | | | | | | | | | | | | X | | | X | _ | | |
| Carcinoma | | | | | | | | | | | | | | | | | | | | | X | | |
| Parathyroid gland | + | + | + | + | + | + | + | + - | + + | - + | + | + | + | + | + - | + + | + | + | + | + | + | + | + |
| Pituitary gland | + | + | M | + | + | + | + | + - | + + | - + | + | + | + | + | + - | + + | + | + | + | + | + | + | + |
| Pars distalis, adenoma | X | X | | X | X | | | X | ΧХ | () | X | X | | X | X | Χ | X | X | | | X | X | X |
| Гhyroid gland | + | + | + | + | + | + | + | + - | + + | - + | - + | + | + | + | + - | + + | + | + | + | + | + | + | + |
| Bilateral, C-cell, adenoma | | | | | | | | | | | | | | | | | | | | | | | |
| | | | | | | | | | | | | X | | | | | | | | | | | |
| C-cell, adenoma | | | | | | | | | | | | | | | | | | | | | | | |
| C-cell, adenoma C-cell, carcinoma | | | | | | | | | X | | | | | | | | | | | | | | |

Peritoneum

TABLE A2 Individual Animal Tumor Pathology of Male Rats in the 2-Year Inhalation Study of Cobalt Sulfate Heptahydrate: $3.0\ mg/m^3$

| Number of Days on Study | 6 6 | 6 | | | 6 8 | 6 9 | 6 9 | 6 9 | 7 0 | 7 | 7 3 | 7 | 7 3 | 7 | 7 3 | 7 3 | 7 3 | 7 | 7 3 | |
|--|--------|--------|-----|-----|--------|--------|--------|--------|--------|--------|--------|--------|--------|--------|--------|--------|--------|--------|--------|--------|--------|--------|--------|--------|--------|--------------------|
| | 3 | 6 | 9 | 3 | 0 | 2 | 3 | 4 | 6 | 0 | 4 | 4 | 4 | 4 | 4 | 4 | 4 | 4 | 4 | 4 | 5 | 5 | 5 | 5 | 5 | |
| | 6 | 6 | 6 | 6 | 6 | 6 | 6 | 6 | 6 | 6 | 6 | 6 | 6 | 6 | 6 | 6 | 6 | 6 | 6 | 6 | 6 | 6 | 6 | 6 | 6 | Total |
| Carcass ID Number | 4 | 3 1 | | | 1 | 5 0 | 4 8 | 0 5 | 0 6 | 2 | 0 9 | 1 | 1 6 | 1 7 | 2 9 | 3 2 | 3 8 | 4 0 | 4 | 4 6 | 0 2 | 0 3 | 2 6 | 2 7 | 3 | Tissues/ Tumors |
| | 3 | 1 | 0 | 4 | U | U | 0 | J | U | ۵ | ð | 1 | U | - | J | ۵ | 0 | U | ۵ | U | ۵ | 3 | U | ′ | U | 1 4111013 |
| Alimentary System | | | | | | | | | | | | | | | | | | | | | | | | | | 50 |
| Esophagus | + | + | + | + | + | + | + | + | + | + | + | + | + | + | + | + | + | + | + | + | + | + | + | + | + | 50 49 |
| Intestine large, colon | + | + | + | + | + | + | + | + | + | + | + | + | + | + | + | + | + | + | + | + | + | + | + | + | + | 49 50 |
| Intestine large, rectum | + | + | - + | . + | + | + | + | + | + | + | + | + | + | + | + | + | + | + | + | + | + | + | + | + | + | 49 |
| Intestine large, cecum | + | + | - + | . + | + | + | + | + | + | + | + | + | + | + | + | + | + | + | + | + | + | + | + | + | + | 49 |
| Intestine small, duodenum | + | + | + | + | + | + | + | + | + | + | + | + | + | + | + | + | + | + | + | + | + | + | + | + | + | 49 49 |
| Intestine small, jejunum Intestine small, ileum | + | + | - + | . + | + T | + | + | + | + | + | + | + | + | + | + | + | + | + | + | + | + | + | + | + | + | 49 |
| | + | | . + | . + | 1 | + | + | + | + | + | + | + | + | + | + | + | + | + | + | + | + | + | + | + | + | 50 |
| Liver | + | + | + | X | . + | + | + | + | + | + | + | + | + | + | + | + | + | + | + | + | + | + | + | + | + | |
| Hepatocellular adenoma Mesentery | | | | Λ | | + | | + | | | | | , | | | | | | | | | | | | + | 1 14 |
| Pancreas | | | | | | | | | | | | | + | | | + | + | | | | | | + | | + | 50 |
| Adenoma | + | + | - + | . + | + | + | + V | + | + | + | + | + | + | + | + | + | + | + | + | + | + | + | + | + | + | 1 |
| Mixed tumor malignant | | | | | | | Λ | | | | | | | | | | | | | X | | | | | | 1 |
| | | | | | | | | | | | | | | | | | | | | ^ | | | | | | 50 |
| Salivary glands Stomach, forestomach | + | + | - + | . + | + | + | + | + | + | + | + | + | + | + | + | + | + | + | + | + | + | + | + | + | + | 50 50 |
| | + | + | - + | . + | + | + | + | + | + | + | + | + | + | + | + | + | + | + | + | + | + | + | + | + | + | 50 |
| Stomach, glandular | + | + | - + | - + | + | + | + | + | + | + X | + | + | + | + | + | + | + | + | + | + | + | + | + | + | + | 1 |
| Schwannoma malignant | | | | | | | | | | Λ | | | | | | | | | | | | | | | | 2 |
| Гоngue Гooth | | | | | | | | | | | | + | | | | | | | | | + | | + | | | 1 |
| | | | | | | | | | | | | | | | | | | | | | | | | | | |
| Cardiovascular System | | | | | | | | | | | | | | | | | | | | | | | | | | |
| Blood vessel | | | | | | | | | | | | | | | | | | | | | | | | | | 1 |
| Heart | + | + | + | + | + | + | + | + | + | + | + | + | + | + | + | + | + | + | + | + | + | + | + | + | + | 50 |
| Endocrine System | | | | | | | | | | | | | | | | | | | | | | | | | | |
| Adrenal cortex | + | + | + | + | + | + | + | + | + | + | + | + | + | + | + | + | + | + | + | + | + | + | + | + | + | 50 |
| Adenoma | | | | | | | | | | | | | | | | | | | | | | | | | | 1 |
| Adrenal medulla | + | | + | + | + | + | + | + | + | + | + | + | + | + | + | + | + | + | + | + | + | + | + | + | + | 50 |
| Pheochromocytoma malignant | X | | | | | | | | X | | | | | | | | | | | | | | | | | 2 |
| Pheochromocytoma benign | X | | X | | X | | | | X | X | X | | X | | X | | | | | | | | X | X | X | 15 |
| Bilateral, pheochromocytoma benign | | | | X | | | | | | | | | | | | | | | | | X | X | | | | 5 |
| Islets, pancreatic | + | | + | + | + | + | + | + | + | + | + | + | + | + | + | + | + | + | + | + | + | + | + | + | + | 50 |
| Adenoma | X | | | | | | X | | | | | X | | | | | | | | | | | | | | 5 |
| Carcinoma | | | | X | | | X | | X | X | | | | | | | | | | | X | | X | | | 7 |
| Parathyroid gland | + | + | + | · N | 1 + | + | | | + | + | + | + | + | + | + | + | + | + | + | + | + | + | + | + | + | 49 |
| Pituitary gland | + | + | + | + | + | + | + | + | + | + | + | + | + | + | + | + | + | + | + | + | + | + | + | + | + | 49 |
| Pars distalis, adenoma | X | | X | X | X | X | X | X | X | X | | X | X | X | X | X | X | X | X | X | | X | X | X | X | 41 |
| Гhyroid gland | + | + | + | + | + | + | + | + | + | + | + | + | + | + | + | + | + | + | + | + | + | + | + | + | + | 50 |
| Bilateral, C-cell, adenoma | | | | | | | | X | | | | | | | | | | | | | | | | | | 1 |
| C-cell, adenoma | | | | | | | | | | | | | | X | | | | | | | | | | X | | 3 |
| G II . | | | | | | | | | | | X | | | | | | | | | | | | | | X | 3 |
| C-cell, carcinoma | | | | | | | | | | | | | | | | | | X | | | | | | | | 1 |

TABLE A2 Individual Animal Tumor Pathology of Male Rats in the 2-Year Inhalation Study of Cobalt Sulfate Heptahydrate: $3.0~mg/m^3$

| 3.0 mg/m ³ | | | | | | | | | | | | | | | | | | | | |
|---|--|---|---------------------------------|-----------------------|---------------|-----------|---|-----------|-------------|--|----------------------------|---------------|----------------|---------------|-----------------|-----------------|---------------|-----------------------|-----------------|------|
| Number of Days on Study | $\begin{array}{cccccccccccccccccccccccccccccccccccc$ | 1 2 | 3 | 5 5 4 6 5 2 | 6 | 6 | 5 5 7 7 4 9 | 8 | | 6 6 9 0 3 3 | 0 | | 1 | 1 | 3 | 3 | 6 3 8 | 6 4 3 | 6 4 6 | |
| Carcass ID Number | 6 6 6 2 1 1 8 2 5 | | 2 | 6 6 0 2 4 0 | 3 | | 6 6 3 1 7 9 | 3 | 0 2 | | | 6 4 5 | 4 | 6 4 9 | 1 | 6 2 4 | 6 3 9 | | 6 1 3 | |
| Genital System Epididymis Penis | + + - | - + + | - + | + + | + | + | + + | + | + - | + + | + | + | + | +++ | + | + | + | + | + | |
| Preputial gland Adenoma Carcinoma | + + - | + + + X | - + | + + | + | + | + + | + | + - | + + | + | + | + | + | + | + X | + | + | + | |
| Prostate Adenoma Seminal vesicle | + + - | - + + | - + | + + | + | + + | + + | + | + - | + + + A | + | + | + | + | + | + | + | + | + | |
| Testes Bilateral, interstitial cell, adenoma Interstitial cell, adenoma | + + - | + + + X | + X | + + X X | + | + | + + | + X | 2 | + + X | + | + | ⁺ X | + | + | ⁺ X | + | + | + | |
| Hematopoietic System Bone marrow Lymph node Lymph node, bronchial Lymph node, mandibular Lymph node, mesenteric Lymph node, mediastinal Spleen Thymus | + + - + + - + + - + + - + + - | + + + + M + + + + + + + + + + | - + - + - + - + - + | + + + + + + + + + + + | + + + + + + + | + + + + + | + | + + + + + | + - + - + - | + + + + + + + + + + + M | + + + + + + | + + + + + + + | + + + + + + + | + + + + + + + | + + + + + + + + | + + + + + + + + | + + + + + + + | + M + + + | + + + + + + + + | |
| Integumentary System Mammary gland Fibroadenoma Fibroadenoma, multiple Skin Basal cell carcinoma Keratoacanthoma Keratoacanthoma, multiple Squamous cell papilloma Subcutaneous tissue, fibroma Subcutaneous tissue, lipoma Subcutaneous tissue, lipoma Subcutaneous tissue, sarcoma | + M N | ЛМ+ | - + | M M | + | + 1 | M + | + | M - | + + | + | + | + | + X + | M + | + | + | + | M + | |
| Musculoskeletal System Bone Skeletal muscle Sarcoma | + + - | - + + | + | + + | + | + | + + | + | + - | + + | + | + | + + X | + | + | + | + | + | + | |
| Nervous System Brain | + + - | - + + | - + | + + | + | + | + + | + | + - | + + | + | + | + | + | + | + | + | + | + | |

TABLE A2 Individual Animal Tumor Pathology of Male Rats in the 2-Year Inhalation Study of Cobalt Sulfate Heptahydrate: $3.0\ mg/m^3$

| 5.V mg/m | | | | | | | | | | | | | | | | | | | | | | | | | | |
|---|-------------|-------------|------------|--------------------|------------|-------------------|-------------------|------------|-------------|-------------|-------------|-------------|-------------|-------------|-------------|-------------|----------------|----------------|-------------------|-------------|-------------|-------------|-------------|-------------|-------------|-----------------------------|
| Number of Days on Study | 6 6 3 | 6 6 | 6 | 7 | ' 8 | 3 9 | 9 | 9 | 7 0 6 | 7 2 0 | 7 3 4 | 7 3 4 | 7 3 4 | 7 3 4 | 7 3 5 | 7 3 5 | 7 3 5 | 7 3 5 | 7 3 5 | |
| Carcass ID Number | 6 4 3 | 6 3 1 | 0 | 4 | 1 | . 5 | 4 | 0 | 6 0 6 | 6 2 2 | 6 0 9 | 6 1 1 | 6 1 6 | 6 1 7 | 6 2 9 | 6 3 2 | 6 3 8 | 6 4 0 | 6 4 2 | 6 4 6 | 6 0 2 | 6 0 3 | 6 2 6 | 6 2 7 | 6 3 6 | Total Tissues/ Tumors |
| Genital System Epididymis Penis | + | + | - 4 | - + | + + | ⊦ + | - + | - + | + | + | + | + | + | + | + | + | + | + | + | + | + | + | + | + | + | 50 2 |
| Preputial gland Adenoma Carcinoma | + | + | - + | - + > | ⊦ - { | + + | - + | - + | + | + | + | + | + | + | + | + | + | + | + | + | + | + | + X | + | + | 50 1 3 |
| Prostate Adenoma Seminal vesicle | + | + | - + | - + | + + | + + | - + | - + | + | + | + | + | + | | | + | + | + | + | + | + | + | + | + | + | 50 1 49 |
| Cestes Bilateral, interstitial cell, adenoma Interstitial cell, adenoma | + | } | - ⊣ | - + } | ζ Σ | ⊦ + } < | | + X X | + X | + | + X | | + X | | + X | + X | ⁺ X | ⁺ X | ⁺ X | + | + | + X | + X | + X | + X | 50 19 10 |
| Hematopoietic System Bone marrow Lymph node | + | + | - + | - + | + + | + + | - + | - + | + | + | + | + | + | + | + | + + | + | + + | + | + | + | + | + | + | ++ | 50 9 |
| ymph node, bronchial ymph node, mandibular ymph node, mesenteric | ++++++ | + | - 4 - 4 | - + - + - + | + + + + | + + + + + + | - + - + - + | + + | + + + | ++++ | ++++ | ++++ | + + + | +++++ | + + + | + + + | + + + | + + + | + + + | + + + | +++++ | +++++ | + + + | +++++ | + + + | 49 49 50 |
| .ymph node, mediastinal pleen 'hymus | +++++ | + | - 4 - 4 | - + - + - + | + + + + | + + + + + + | - + - + - + | - M - + | + | ++++ | ++++ | +++ | ++++ | ++++ | +++++ | ++++ | +++++ | ++++ | +++++ | ++++ | ++++ | ++++ | ++++ | ++++ | +++++ | 49 50 48 |
| ntegumentary System Mammary gland Fibroadenoma | + | + | - 4 | | + + | + + | - + | - + | M | | | [+ | + | + | + X | + | + X | + | + | + | + | + | + | + | M | 38 3 |
| Fibroadenoma, multiple kin Basal cell carcinoma | + | + | - + | - + | + + | + + | - + | - + | + | X + | + | + | + | + | + | + X | + | + | + | + | + | + | + | + | + | 1 50 1 |
| Keratoacanthoma Keratoacanthoma, multiple Squamous cell papilloma Subcutaneous tissue, fibroma | X | | | | | | | | | | | | | X | X | | X | | | | X | | | X | | 2 1 1 2 |
| Subcutaneous tissue, fibrosarcoma Subcutaneous tissue, lipoma Subcutaneous tissue, sarcoma | | | | | | y | ζ | | | X | | | | | | | | | | X | | X | | | | 2 1 1 |
| Musculoskeletal System Bone Skeletal muscle Sarcoma | + | + | - 4 | - 4 | + + | ⊦ + | - + | - + | + | + | + | + | + | + | + | + | + | + | + | + | + | + | + | + | + | 50 1 1 |
| Nervous System Brain | + | + | - 4 | - + | + + | ⊦ + | - + | - + | + | + | + | + | + | + | + | + | + | + | + | + | + | + | + | + | + | 50 |

TABLE A2 Individual Animal Tumor Pathology of Male Rats in the 2-Year Inhalation Study of Cobalt Sulfate Heptahydrate: $3.0\ mg/m^3$

| ······································ | | | | | | | | | | | | | | | | | | | | | | | | | | |
|--|-------------|-------------|-------------|-------------|-------------|-------------|-------------|-------------|-------------|-------------|-------------|-------------|-------------|-------------|-------------|-------------|-------------|-------------|-------------|-------------|-------------|-------------|-------------|-------------|-------------|--|
| Number of Days on Study | 4 0 1 | 4 6 3 | 4 6 3 | 5 1 1 | 5 2 6 | 5 3 4 | 5 4 5 | 5 6 2 | 5 6 2 | 5 6 7 | 5 7 4 | 5 7 9 | 5 8 6 | 5 8 9 | 5 9 3 | 6 0 3 | 6 0 4 | 6 1 1 | 6 1 1 | 6 1 1 | 6 3 2 | 6 3 8 | 6 3 8 | 6 4 3 | 6 4 6 | |
| Carcass ID Number | 6 2 8 | 6 1 2 | 6 1 5 | 6 0 7 | 6 1 8 | 6 2 1 | 6 0 4 | 6 2 0 | 6 3 0 | 6 4 1 | 6 3 7 | 6 1 9 | 6 3 4 | 6 0 1 | 6 2 5 | 6 3 5 | 6 3 3 | 6 4 5 | 6 4 7 | 6 4 9 | 6 1 4 | 6 2 4 | 6 3 9 | 6 2 3 | 6 1 3 | |
| Respiratory System | | | | | | | | | | | | | | | | | | | | | | | | | | |
| Larynx Lung Alveolar/bronchiolar adenoma | + | + | + | + | + | + | + | + | + | + | + | + | + | + | + | + | + | + | + | + | + | + + X | + | + | + | |
| Alveolar/bronchiolar adenoma, multiple Alveolar/bronchiolar carcinoma Sarcoma, metastatic, skeletal muscle Nose | + | + | + | + | + | + | + | + | + | + | + | + | + | + | + | + | + | + | X + | + | + | + | + | + | + | |
| Nasopharyngeal duct, squamous cell carcinoma Trachea | + | + | + | + | + | + | X + | + | + | + | + | + | + | + | + | + | + | + | + | + | + | + | + | + | + | |
| Special Senses System | | | | | | | | | | | | | | | | | | | | | | | | | | |
| Eye | | | | | | | | | | | | | | | | | | | | | | | | | | |
| Zymbal's gland Carcinoma | + X | | | | | | | | | + X | | | | | | | | | | | | | | | | |
| Urinary System | | | | | | | | | | | | | | | | | | | | | | | | | | |
| Kidney Urinary bladder | + | + | + | + | + | + | + | + | + | + | + | + | + | + | + | + | + | + | + | + | + | + | + | + | + | |
| Systemic Lesions Multiple organs Leukemia mononuclear Mesothelioma malignant | + | + | + X | + X | + X | + X | + | + X | | + | + | |

TABLE A2 Individual Animal Tumor Pathology of Male Rats in the 2-Year Inhalation Study of Cobalt Sulfate Heptahydrate: $3.0\ mg/m^3$

| Number of Days on Study | 6 6 3 | 6 6 6 | 6 6 9 | 6 7 3 | 6 8 0 | 6 9 2 | 6 9 3 | 6 9 4 | 7 0 6 | 7 2 0 | 7 3 4 | 7 3 5 | 7 3 5 | 7 3 5 | 7 3 5 | 7 3 5 | |
|--|-------------|-------------|-------------|-------------|-------------|-------------|-------------|-------------|-------------|-------------|-------------|-------------|-------------|-------------|-------------|-------------|-------------|-------------|-------------|-------------|-------------|-------------|-------------|-------------|-------------|-----------------------------|
| Carcass ID Number | 6 4 3 | 6 3 1 | 6 0 8 | 6 4 4 | 6 1 0 | 6 5 0 | 6 4 8 | 6 0 5 | 6 0 6 | 6 2 2 | 6 0 9 | 6 1 1 | 6 1 6 | 6 1 7 | 6 2 9 | 6 3 2 | 6 3 8 | 6 4 0 | 6 4 2 | 6 4 6 | 6 0 2 | 6 0 3 | 6 2 6 | 6 2 7 | 6 3 6 | Total Tissues/ Tumors |
| Respiratory System | | | | | | | | | | | | | | | | | | | | | | | | | | |
| Larynx Lung Alveolar/bronchiolar adenoma Alveolar/bronchiolar adenoma, multiple | + | + | + | + + X | + + X | + | + | + | + + X | + | + | + | + | + | + + X | + | + | + | + | + + X | + | + | + | + | + | 50 50 5 |
| Alveolar/bronchiolar carcinoma Sarcoma, metastatic, skeletal muscle Nose | + | + | + | + | + | + | + | + | + | + | + | + | + | + | + | + | + | + | + | + | X + | + | + | + | + | 1 1 50 |
| Nasopharyngeal duct, squamous cell carcinoma Trachea | + | + | + | + | + | + | + | + | + | + | + | + | + | + | + | + | + | + | + | + | + | + | + | + | + | 1 50 |
| Special Senses System Eye Zymbal's gland Carcinoma | | | | | | | | | | | | | | | | | | | + | | | | | | | 1 2 2 |
| Urinary System Kidney Urinary bladder | + | + | + | + | ++ | ++ | + | ++ | ++ | ++ | ++ | ++ | ++ | ++ | + | ++ | ++ | ++ | ++ | + | ++ | ++ | ++ | + | ++ | 50 50 |
| Systemic Lesions Multiple organs Leukemia mononuclear Mesothelioma malignant | + X | + X | + X | + X | + | + | + | + X | + | + | + X | + | + | + X X | + | + X | + | + X | + X | + X | + | + | + | + X | + X | 50 28 2 |

TABLE A3
Statistical Analysis of Primary Neoplasms in Male Rats in the 2-Year Inhalation Study of Cobalt Sulfate Heptahydrate

| | Chamber Control | 0.3 mg/m ³ | 1.0 mg/m ³ | 3.0 mg/m ³ |
|--|------------------------|-----------------------|-----------------------|-----------------------|
| Adrenal Medulla: Benign Pheochromocytoma | | | | |
| Overall rate ^a | 14/50 (28%) | 19/50 (38%) | 23/49 (47%) | 20/50 (40%) |
| Adjusted rate ^b | 51.0% | 70.0% | 71.9% | 71.4% |
| Ferminal rate ^c | 6/17 (35%) | 8/15 (53%) | 13/21 (62%) | 8/15 (53%) |
| First incidence (days) | 534 | 541 | 526 | 526 |
| Life table test ^d | P=0.166 | P=0.220 | P=0.214 | P=0.134 |
| Logistic regression test ^d | P=0.172 | P=0.226 | P=0.069 | P=0.126 |
| Cochran-Armitage test ^d | P=0.229 | | | |
| Fisher exact test ^d | | P=0.198 | P=0.041 | P=0.146 |
| Adrenal Medulla: Benign, Complex, or Maligna | nt Pheochromocytoma | | | |
| Overall rate | 15/50 (30%) | 19/50 (38%) | 25/49 (51%) | 20/50 (40%) |
| Adjusted rate | 52.1% | 70.0% | 74.1% | 71.4% |
| Ferminal rate | 6/17 (35%) | 8/15 (53%) | 13/21 (62%) | 8/15 (53%) |
| First incidence (days) | 534 | 541 | 526 | 526 |
| Life table test | P=0.206 | P=0.285 | P=0.188 | P=0.182 |
| Logistic regression test | P=0.218 | P=0.295 | P=0.045 | P=0.180 |
| Cochran-Armitage test | P=0.279 | | | |
| Fisher exact test | | P=0.263 | P=0.027 | P=0.201 |
| Bone: Osteosarcoma | | | | |
| Overall rate | 0/50 (0%) | 3/50 (6%) | 0/50 (0%) | 0/50 (0%) |
| Adjusted rate | 0.0% | 11.4% | 0.0% | 0.0% |
| Ferminal rate | 0/17 (0%) | 0/15 (0%) | 0/21 (0%) | 0/15 (0%) |
| First incidence (days) | e ` ´ | 631 | _ ` ´ | _ ` ´ |
| Life table test | P=0.258N | P=0.146 | _ | _ |
| Logistic regression test | P=0.257N | P=0.123 | _ | _ |
| Cochran-Armitage test | P=0.255N | | | |
| Fisher exact test | | P=0.121 | _ | _ |
| Lung: Alveolar/bronchiolar Adenoma | | | | |
| Overall rate | 1/50 (2%) | 4/50 (8%) | 1/48 (2%) | 6/50 (12%) |
| Adjusted rate | 2.3% | 17.7% | 2.4% | 28.4% |
| Γerminal rate | 0/17 (0%) | 2/15 (13%) | 0/21 (0%) | 2/15 (13%) |
| First incidence (days) | 568 | 589 | 611 | 638 |
| Life table test | P=0.042 | P=0.187 | P=0.726N | P=0.056 |
| Logistic regression test | P=0.051 | P=0.179 | P=0.753 | P=0.055 |
| Cochran-Armitage test | P=0.055 | | | |
| Fisher exact test | | P=0.181 | P=0.742 | P=0.056 |
| Lung: Alveolar/bronchiolar Carcinoma | | | | |
| Overall rate | 0/50 (0%) | 0/50 (0%) | 3/48 (6%) | 1/50 (2%) |
| Adjusted rate | 0.0% | 0.0% | 11.3% | 6.7% |
| Terminal rate | 0/17 (0%) | 0/15 (0%) | 1/21 (5%) | 1/15 (7%) |
| First incidence (days) | _ | _ | 652 | 734 (T) |
| Life table test | P=0.355 | _ | P=0.181 | P=0.475 |
| Logistic regression test | P=0.360 | _ | P=0.136 | P=0.475 |
| Cochran-Armitage test | P=0.382 | | | |
| Fisher exact test | | _ | P=0.114 | P=0.500 |

TABLE A3
Statistical Analysis of Primary Neoplasms in Male Rats in the 2-Year Inhalation Study of Cobalt Sulfate Heptahydrate

| | Chamber Control | 0.3 mg/m ³ | 1.0 mg/m ³ | 3.0 mg/m ³ |
|---|------------------------|-----------------------|-----------------------|-----------------------|
| Lung: Alveolar/bronchiolar Adenoma or Carci | noma | | | |
| Overall rate | 1/50 (2%) | 4/50 (8%) | 4/48 (8%) | 7/50 (14%) |
| Adjusted rate | 2.3% | 17.7% | 13.4% | 33.9% |
| Γerminal rate | 0/17 (0%) | 2/15 (13%) | 1/21 (5%) | 3/15 (20%) |
| First incidence (days) | 568 | 589 | 611 | 638 |
| Life table test | P=0.027 | P=0.187 | P=0.263 | P=0.030 |
| Logistic regression test | P=0.032 | P=0.179 | P=0.163 | P=0.029 |
| Cochran-Armitage test | P=0.038 | | | |
| Fisher exact test | | P=0.181 | P=0.168 | P=0.030 |
| Mammary Gland: Fibroadenoma | | | | |
| Overall rate | 3/50 (6%) | 1/50 (2%) | 2/50 (4%) | 4/50 (8%) |
| Adjusted rate | 17.6% | 6.7% | 7.6% | 21.2% |
| Serminal rate | 3/17 (18%) | 1/15 (7%) | 1/21 (5%) | 2/15 (13%) |
| First incidence (days) | 734 (T) | 734 (T) | 652 | 611 |
| Life table test | P=0.199 | P=0.346N | P=0.391N | P=0.449 |
| Logistic regression test | P=0.203 | P=0.346N | P=0.398N | P=0.475 |
| Cochran-Armitage test | P=0.240 | | | |
| Fisher exact test | | P=0.309N | P=0.500N | P=0.500 |
| Pancreatic Islets: Adenoma | | | | |
| Overall rate | 2/50 (4%) | 5/50 (10%) | 5/48 (10%) | 5/50 (10%) |
| Adjusted rate | 10.2% | 21.3% | 18.3% | 20.5% |
| Terminal rate | 1/17 (6%) | 2/15 (13%) | 3/21 (14%) | 1/15 (7%) |
| First incidence (days) | 679 | 471 | 509 | 611 |
| Life table test | P=0.278 | P=0.217 | P=0.301 | P=0.222 |
| Logistic regression test | P=0.304 | P=0.224 | P=0.226 | P=0.208 |
| Cochran-Armitage test | P=0.316 | | | |
| Fisher exact test | | P=0.218 | P=0.201 | P=0.218 |
| Pancreatic Islets: Carcinoma | | | | |
| Overall rate | 3/50 (6%) | 4/50 (8%) | 4/48 (8%) | 7/50 (14%) |
| Adjusted rate | 11.4% | 19.8% | 14.3% | 33.2% |
| Cerminal rate | 1/17 (6%) | 1/15 (7%) | 1/21 (5%) | 2/15 (13%) |
| First incidence (days) | 526 | 680 | 657 | 638 |
| Life table test | P=0.089 | P=0.501 | P=0.611 | P=0.149 |
| Logistic regression test | P=0.091 | P=0.515 | P=0.489 | P=0.149 |
| Cochran-Armitage test | P=0.110 | T. 0 #00 | T 0 1 | D 0.450 |
| Fisher exact test | | P=0.500 | P=0.477 | P=0.159 |
| Pancreatic Islets: Adenoma or Carcinoma | | | | |
| Overall rate | 5/50 (10%) | 9/50 (18%) | 9/48 (19%) | 11/50 (22%) |
| Adjusted rate | 20.7% | 37.6% | 30.6% | 44.7% |
| Ferminal rate | 2/17 (12%) | 3/15 (20%) | 4/21 (19%) | 3/15 (20%) |
| First incidence (days) | 526 | 471 | 509 | 611 |
| ife table test | P=0.101 | P=0.202 | P=0.328 | P=0.088 |
| ogistic regression test | P=0.107 | P=0.205 | P=0.192 | P=0.077 |
| Cochran-Armitage test | P=0.127 | D 0 104 | D 0 170 | D 0 000 |
| Fisher exact test | | P=0.194 | P=0.172 | P=0.086 |

TABLE A3
Statistical Analysis of Primary Neoplasms in Male Rats in the 2-Year Inhalation Study of Cobalt Sulfate Heptahydrate

| | Chamber Control | 0.3 mg/m ³ | 1.0 mg/m ³ | 3.0 mg/m ³ |
|---|------------------------|-----------------------|-----------------------|-----------------------|
| Pituitary Gland (Pars Distalis): Adenoma | | | | |
| Overall rate | 43/49 (88%) | 40/49 (82%) | 42/50 (84%) | 41/49 (84%) |
| Adjusted rate | 97.4% | 100.0% | 89.3% | 95.1% |
| Ferminal rate | 15/16 (94%) | 15/15 (100%) | 16/21 (76%) | 13/15 (87%) |
| First incidence (days) | 435 | 471 | 467 | 401 |
| Life table test | P=0.455 | P=0.340N | P=0.121N | P=0.509N |
| Logistic regression test | P=0.485N | P=0.269N | P=0.376N | P=0.386N |
| Cochran-Armitage test | P=0.474N | | | |
| Fisher exact test | | P=0.288N | P=0.403N | P=0.387N |
| Preputial Gland: Carcinoma | | | | |
| Overall rate | 3/50 (6%) | 2/50 (4%) | 0/49 (0%) | 3/50 (6%) |
| Adjusted rate | 14.7% | 11.1% | 0.0% | 12.8% |
| Ferminal rate | 1/17 (6%) | 0/15 (0%) | 0/21 (0%) | 1/15 (7%) |
| First incidence (days) | 679 | 701 | _ ` ` | 511 |
| Life table test | P=0.472 | P=0.512N | P=0.087N | P=0.632 |
| Logistic regression test | P=0.486 | P=0.229N | P=0.093N | P=0.657 |
| Cochran-Armitage test | P=0.500 | | | |
| Fisher exact test | | P=0.500N | P=0.125N | P=0.661N |
| Preputial Gland: Adenoma or Carcinoma | | | | |
| Overall rate | 3/50 (6%) | 2/50 (4%) | 2/49 (4%) | 4/50 (8%) |
| Adjusted rate | 14.7% | 11.1% | 6.8% | 15.8% |
| Γerminal rate | 1/17 (6%) | 0/15 (0%) | 0/21 (0%) | 1/15 (7%) |
| First incidence (days) | 679 | 701 | 654 | 511 |
| Life table test | P=0.292 | P=0.512N | P=0.380N | P=0.478 |
| Logistic regression test | P=0.305 | P=0.229N | P=0.329N | P=0.494 |
| Cochran-Armitage test | P=0.320 | | | |
| Fisher exact test | | P=0.500N | P=0.510N | P=0.500 |
| Prostate Gland: Adenoma | | | | |
| Overall rate | 1/50 (2%) | 2/50 (4%) | 4/49 (8%) | 1/50 (2%) |
| Adjusted rate | 5.9% | 10.7% | 17.1% | 6.7% |
| Ferminal rate | 1/17 (6%) | 1/15 (7%) | 3/21 (14%) | 1/15 (7%) |
| First incidence (days) | 734 (T) | 680 | 673 | 734 (T) |
| Life table test | P=0.537N | P=0.481 | P=0.250 | P=0.736 |
| Logistic regression test | P=0.533N | P=0.508 | P=0.251 | P=0.736 |
| Cochran-Armitage test Fisher exact test | P=0.500N | P=0.500 | P=0.175 | P=0.753N |
| 71. 77 | | | | |
| Skin: Keratoacanthoma | 0/50 (40/) | F /FO (100/) | 0/50 (00/) | 0/50 (00/) |
| Overall rate | 2/50 (4%) | 5/50 (10%) | 0/50 (0%) | 3/50 (6%) |
| Adjusted rate | 11.1% | 17.8% | 0.0% | 20.0% |
| Ferminal rate | 1/17 (6%) 727 | 1/15 (7%) 589 | 0/21 (0%) | 3/15 (20%) |
| First incidence (days) Life table test | P=0.602 | 589 P=0.231 | — P=0.196N | 734 (T) P=0.437 |
| Life table test Logistic regression test | P=0.608N | P=0.231 P=0.227 | P=0.196N P=0.183N | P=0.437 P=0.445 |
| Cochran-Armitage test | P=0.582N | 1 —0. & & 1 | 1 -U.1031N | r —0.443 |
| Fisher exact test | r —0.30211 | P=0.218 | P=0.247N | P=0.500 |
| ISHCI CAUCI ICSI | | 1 -0.210 | 1 -0.24711 | 1 -0.300 |

TABLE A3
Statistical Analysis of Primary Neoplasms in Male Rats in the 2-Year Inhalation Study of Cobalt Sulfate Heptahydrate

| | Chamber Control | 0.3 mg/m ³ | 1.0 mg/m ³ | 3.0 mg/m ³ |
|---|------------------------|-----------------------|-----------------------|-----------------------|
| Skin: Squamous Cell Papilloma or Keratoacant | homa | | | |
| Overall rate | 2/50 (4%) | 5/50 (10%) | 0/50 (0%) | 4/50 (8%) |
| Adjusted rate | 11.1% | 17.8% | 0.0% | 26.7% |
| Ferminal rate | 1/17 (6%) | 1/15 (7%) | 0/21 (0%) | 4/15 (27%) |
| First incidence (days) | 727 | 589 | _ | 734 (T) |
| Life table test | P=0.385 | P=0.231 | P=0.196N | P=0.272 |
| Logistic regression test | P=0.400 | P=0.227 | P=0.183N | P=0.271 |
| Cochran-Armitage test | P=0.429 | 1 0.22. | 1 0.10011 | 1 0.2.1 |
| Fisher exact test | | P=0.218 | P=0.247N | P=0.339 |
| Skin: Squamous Cell Papilloma, Keratoacantho | ma. Basal Cell Adenoma | or Basal Cell C | arcinoma | |
| Overall rate | 4/50 (8%) | 5/50 (10%) | 0/50 (0%) | 5/50 (10%) |
| Adjusted rate | 22.2% | 17.8% | 0.0% | 33.3% |
| Ferminal rate | 3/17 (18%) | 1/15 (7%) | 0/21 (0%) | 5/15 (33%) |
| First incidence (days) | 727 | 589 | _ | 734 (T) |
| Life table test | P=0.406 | P=0.493 | P=0.040N | P=0.413 |
| Logistic regression test | P=0.420 | P=0.526 | P=0.033N | P=0.414 |
| Cochran-Armitage test | P=0.458 | 1-0.020 | 1-0.00011 | 1 -0.111 |
| Fisher exact test | 1 0.100 | P=0.500 | P=0.059N | P=0.500 |
| Skin (Subcutaneous Tissue): Fibrosarcoma or S | arcoma | | | |
| Overall rate | 0/50 (0%) | 2/50 (4%) | 1/50 (2%) | 3/50 (6%) |
| Adjusted rate | 0.0% | 9.8% | 3.3% | 16.9% |
| Terminal rate | 0/17 (0%) | 1/15 (7%) | 0/21 (0%) | 1/15 (7%) |
| First incidence (days) | = | 646 | 673 | 692 |
| Life table test | P=0.113 | P=0.245 | P=0.553 | P=0.113 |
| Logistic regression test | P=0.113 | P=0.246 | P=0.509 | P=0.109 |
| Cochran-Armitage test | P=0.132 | | | |
| Fisher exact test | | P=0.247 | P=0.500 | P=0.121 |
| Skin (Subcutaneous Tissue): Fibroma, Fibrosar | coma, or Sarcoma | | | |
| Overall rate | 0/50 (0%) | 3/50 (6%) | 2/50 (4%) | 5/50 (10%) |
| Adjusted rate | 0.0% | 15.4% | 7.9% | 25.9% |
| Terminal rate | 0/17 (0%) | 1/15 (7%) | 1/21 (5%) | 2/15 (13%) |
| First incidence (days) | _ ` ` | 646 | 673 | 663 |
| Life table test | P=0.033 | P=0.120 | P=0.293 | P=0.031 |
| Logistic regression test | P=0.031 | P=0.126 | P=0.272 | P=0.028 |
| Cochran-Armitage test | P=0.044 | | | |
| Fisher exact test | | P=0.121 | P=0.247 | P=0.028 |
| Cestes: Adenoma | | | | |
| Overall rate | 35/50 (70%) | 31/50 (62%) | 33/50 (66%) | 29/50 (58%) |
| Adjusted rate | 94.3% | 90.5% | 88.7% | 92.7% |
| Ferminal rate | 15/17 (88%) | 12/15 (80%) | 17/21 (81%) | 13/15 (87%) |
| First incidence (days) | 568 | 475 | 534 | 526 |
| Life table test | P=0.369N | P=0.321N | P=0.093N | P=0.319N |
| Logistic regression test | P=0.236N | P=0.142N | P=0.185N | P=0.145N |
| Cochran-Armitage test | P=0.179N | | | |
| Fisher exact test | | P=0.263N | P=0.415N | P=0.149N |

TABLE A3
Statistical Analysis of Primary Neoplasms in Male Rats in the 2-Year Inhalation Study of Cobalt Sulfate Heptahydrate

| | Chamber Control | 0.3 mg/m ³ | 1.0 mg/m ³ | 3.0 mg/m ³ |
|--|------------------------|-----------------------|-----------------------|-----------------------|
| Thyroid Gland (C-cell): Adenoma | | | | |
| Overall rate | 4/49 (8%) | 2/50 (4%) | 3/48 (6%) | 4/50 (8%) |
| Adjusted rate | 18.8% | 13.3% | 12.1% | 20.3% |
| Terminal rate | 2/17 (12%) | 2/15 (13%) | 2/21 (10%) | 2/15 (13%) |
| First incidence (days) | 645 | 734 (T) | 649 | 586 |
| Life table test | P=0.391 | P=0.358N | P=0.368N | P=0.602 |
| Logistic regression test | P=0.406 | P=0.316N | P=0.426N | P=0.634 |
| Cochran-Armitage test | P=0.447 | | | |
| Fisher exact test | | P=0.329N | P=0.512N | P=0.631N |
| hyroid Gland (C-cell): Carcinoma | | | | |
| Overall rate | 3/49 (6%) | 3/50 (6%) | 4/48 (8%) | 3/50 (6%) |
| Adjusted rate | 12.4% | 13.6% | 13.6% | 15.3% |
| Terminal rate | 1/17 (6%) | 1/15 (7%) | 1/21 (5%) | 2/15 (13%) |
| First incidence (days) | 435 | 576 | 582 | 562 |
| Life table test | P=0.569 | P=0.647 | P=0.597 | P=0.631 |
| Logistic regression test | P=0.587N | P=0.656N | P=0.479 | P=0.655N |
| Cochran-Armitage test | P=0.582N | | | |
| isher exact test | | P=0.651N | P=0.488 | P=0.651N |
| Thyroid Gland (C-cell): Adenoma or Carcinoma | | | | |
| Overall rate | 7/49 (14%) | 5/50 (10%) | 6/48 (13%) | 7/50 (14%) |
| Adjusted rate | 29.5% | 25.9% | 22.3% | 34.1% |
| Terminal rate | 3/17 (18%) | 3/15 (20%) | 3/21 (14%) | 4/15 (27%) |
| First incidence (days) | 435 | 576 | 582 | 562 |
| Life table test | P=0.394 | P=0.408N | P=0.349N | P=0.558 |
| ogistic regression test | P=0.430 | P=0.353N | P=0.479N | P=0.609 |
| Cochran-Armitage test | P=0.466 | | | |
| Fisher exact test | | P=0.365N | P=0.516N | P=0.597N |
| Thyroid Gland (Follicular Cell): Adenoma or Ca | | | | |
| Overall rate | 1/49 (2%) | 3/50 (6%) | 0/48 (0%) | 1/50 (2%) |
| Adjusted rate | 5.9% | 16.0% | 0.0% | 6.7% |
| Ferminal rate | 1/17 (6%) | 1/15 (7%) | 0/21 (0%) | 1/15 (7%) |
| First incidence (days) | 734 (T) | 680 | | 734 (T) |
| Life table test | P=0.453N | P=0.288 | P=0.458N | P=0.736 |
| Logistic regression test | P=0.448N | P=0.309 | P=0.458N | P=0.736 |
| Cochran-Armitage test | P=0.423N | T 0 040 | | D 0 0 4 4 1 1 1 |
| isher exact test | | P=0.316 | P=0.505N | P=0.747N |
| All Organs: Mononuclear Cell Leukemia | 00/50 (000) | 00/50 (0.00) | 00/50 (500) | 00/50 (500) |
| Overall rate | 30/50 (60%) | 32/50 (64%) | 29/50 (58%) | 28/50 (56%) |
| Adjusted rate | 77.3% | 80.6% | 74.9% | 75.6% |
| Ferminal rate | 9/17 (53%) | 8/15 (53%) | 12/21 (57%) | 8/15 (53%) |
| First incidence (days) | 453 | 475 | 435 | 463 |
| ife table test | P=0.468N | P=0.501 | P=0.199N | P=0.507N |
| Logistic regression test | P=0.313N | P=0.433 | P=0.467N | P=0.420N |
| Cochran-Armitage test | P=0.297N | D 0 410 | D 0 500N | D 0 400M |
| Fisher exact test | | P=0.418 | P=0.500N | P=0.420N |

TABLE A3
Statistical Analysis of Primary Neoplasms in Male Rats in the 2-Year Inhalation Study of Cobalt Sulfate Heptahydrate

| | Chamber Control | 0.3 mg/m ³ | 1.0 mg/m ³ | 3.0 mg/m ³ |
|------------------------------------|------------------------|-----------------------|-----------------------|-----------------------|
| All Organs: Malignant Mesothelioma | | | | |
| Overall rate | 3/50 (6%) | 2/50 (4%) | 2/50 (4%) | 2/50 (4%) |
| Adjusted rate | 10.2% | 11.1% | 6.5% | 9.3% |
| Terminal rate | 0/17 (0%) | 1/15 (7%) | 0/21 (0%) | 1/15 (7%) |
| First incidence (days) | 589 | 681 | 649 | 603 |
| Life table test | P=0.523N | P=0.477N | P=0.397N | P=0.517N |
| Logistic regression test | P=0.498N | P=0.494N | P=0.507N | P=0.501N |
| Cochran-Armitage test | P=0.491N | | | |
| Fisher exact test | | P=0.500N | P=0.500N | P=0.500N |
| All Organs: Osteosarcoma | | | | |
| Overall rate | 0/50 (0%) | 3/50 (6%) | 0/50 (0%) | 0/50 (0%) |
| Adjusted rate | 0.0% | 11.4% | 0.0% | 0.0% |
| Terminal rate | 0/17 (0%) | 0/15 (0%) | 0/21 (0%) | 0/15 (0%) |
| First incidence (days) | _ ` ´ | 631 | _ ` ´ | _ ` ´ |
| Life table test | P=0.258N | P=0.146 | _ | _ |
| Logistic regression test | P=0.257N | P=0.123 | _ | _ |
| Cochran-Armitage test | P=0.255N | | | |
| Fisher exact test | | P=0.121 | _ | _ |
| All Organs: Benign Neoplasms | | | | |
| Overall rate | 48/50 (96%) | 46/50 (92%) | 47/50 (94%) | 48/50 (96%) |
| Adjusted rate | 97.9% | 100.0% | 97.9% | 100.0% |
| Terminal rate | 16/17 (94%) | 15/15 (100%) | 20/21 (95%) | 15/15 (100%) |
| First incidence (days) | 435 | 471 | 467 | 401 |
| Life table test | P=0.317 | P=0.419N | P=0.125N | P=0.437 |
| Logistic regression test | P=0.385 | P=0.319N | P=0.517N | P=0.687 |
| Cochran-Armitage test | P=0.434 | | | |
| Fisher exact test | | P=0.339N | P=0.500N | P=0.691N |
| All Organs: Malignant Neoplasms | | | | |
| Overall rate | 38/50 (76%) | 42/50 (84%) | 35/50 (70%) | 38/50 (76%) |
| Adjusted rate | 89.9% | 93.1% | 78.9% | 87.5% |
| Terminal rate | 13/17 (76%) | 12/15 (80%) | 12/21 (57%) | 10/15 (67%) |
| First incidence (days) | 435 | 408 | 272 | 401 |
| Life table test | P=0.490 | P=0.386 | P=0.115N | P=0.469 |
| Logistic regression test | P=0.396N | P=0.241 | P=0.329N | P=0.592N |
| Cochran-Armitage test | P=0.395N | | | |
| Fisher exact test | | P=0.227 | P=0.326N | P=0.592N |

TABLE A3
Statistical Analysis of Primary Neoplasms in Male Rats in the 2-Year Inhalation Study of Cobalt Sulfate Heptahydrate

| | Chamber Control | 0.3 mg/m ³ | 1.0 mg/m ³ | 3.0 mg/m ³ |
|---|------------------|-----------------------|-----------------------|-----------------------|
| All Organs: Benign or Malignant Neoplasms | | | | |
| Overall rate | 50/50 (100%) | 50/50 (100%) | 50/50 (100%) | 50/50 (100%) |
| Adjusted rate | 100.0% | 100.0% | 100.0% | 100.0% |
| Terminal rate | 17/17 (100%) | 15/15 (100%) | 21/21 (100%) | 15/15 (100%) |
| First incidence (days) | 435 | 408 | 272 | 401 |
| Life table test | P <u>=</u> 0.361 | P=0.510N | P=0.146N | P=0.438 |
| Logistic regression test | f | _ | _ | _ |
| Cochran-Armitage test | _ | | | |
| Fisher exact test | | P=1.000N | P=1.000N | P=1.000N |
| | | | | |

(T)Terminal sacrifice

b Kaplan-Meier estimated neoplasm incidence at the end of the study after adjustment for intercurrent mortality

Observed incidence at terminal kill

Not applicable; no neoplasms in animal group

Value of statistic cannot be computed.

^â Number of neoplasm-bearing animals/number of animals examined. Denominator is number of animals examined microscopically for adrenal gland, bone, lung, pancreatic islets, pituitary gland, preputial gland, prostate gland, testes, and thyroid gland; for other tissues, denominator is number of animals necropsied.

d Beneath the chamber control incidence are the P values associated with the trend test. Beneath the exposed group incidence are the P values corresponding to pairwise comparisons between the chamber controls and that exposed group. The life table test regards neoplasms in animals dying prior to terminal kill as being (directly or indirectly) the cause of death. The logistic regression test regards these lesions as nonfatal. The Cochran-Armitage and Fisher exact tests compare directly the overall incidence rates. For all tests, a negative trend or a lower incidence in an exposure group is indicated by N.

TABLE A4a Historical Incidence of Alveolar/bronchiolar Neoplasms in Chamber Control Male F344/N Rats^a

| | | Incidence in Controls | | | | | | | | |
|---------------------------------------|-------------------------|-----------------------|----------------------|--|--|--|--|--|--|--|
| Study | Adenoma | Carcinoma | Adenoma or Carcinoma | | | | | | | |
| Historical Incidence at Battelle Paci | fic Northwest Laborator | ries | | | | | | | | |
| o-Chlorobenzalmalononitrile (CS2) | 4/50 | 0/50 | 4/50 | | | | | | | |
| Acetonitrile | 1/48 | 1/48 | 2/48 | | | | | | | |
| 2-Chloroacetophenone | 1/49 | 1/49 | 2/49 | | | | | | | |
| <i>I</i> -Epinephrine Hydrochloride | 4/50 | 1/50 | 5/50 | | | | | | | |
| Chloroethane | 0/50 | 0/50 | 0/50 | | | | | | | |
| Hexachlorocyclopentadiene | 5/50 | 0/50 | 5/50 | | | | | | | |
| Ozone | 1/50 | 1/50 | 2/50 | | | | | | | |
| Overall Historical Incidence | | | | | | | | | | |
| Total | 17/654 (2.6%) | 6/654 (0.9%) | 23/654 (3.5%) | | | | | | | |
| Standard deviation | 3.6% | 1.0% | 3.7% | | | | | | | |
| Range | 0%-10% | 0%-2% | 0%-10% | | | | | | | |

^a Data as of 12 May 1995

TABLE A4b Historical Incidence of Neoplasms of the Adrenal Medulla in Chamber Control Male F344/N Rats^a

| | Incid | ence in Controls | |
|-------------------------------------|--------------------------------|--|--|
| Study _ | Benign Pheochromocytoma | Benign, Complex, or Malignant Pheochromocytoma ^b | |
| Historical Incidence at Battelle | Pacific Northwest Laboratories | | |
| o-Chlorobenzalmalononitrile (CS2) | 18/42 | 20/42 | |
| Acetonitrile | 4/48 | 4/48 | |
| 2-Chloroacetophenone | 14/46 | 15/46 | |
| <i>l</i> -Epinephrine Hydrochloride | 11/50 | 11/50 | |
| Chloroethane | 8/36 | 8/36 | |
| Hexachlorocyclopentadiene | 15/50 | 16/50 | |
| Ozone | 17/50 | 17/50 | |
| Overall Historical Incidence | | | |
| Total | 163/623 (26.2%) | 176/623 (28.3%) | |
| Standard deviation | 13.2% | 12.0% | |
| Range | 0%-50% | 8%-50% | |

 $[\]begin{array}{ll} ^{a} & \text{Data as of 12 May 1995} \\ ^{b} & \text{Seven unspecified pheochromocytomas are included in the overall incidence.} \end{array}$

TABLE A5
Summary of the Incidence of Nonneoplastic Lesions in Male Rats in the 2-Year Inhalation Study of Cobalt Sulfate Heptahydrate^a

| | Chamber Control | 0.3 mg/m ³ | 1.0 mg/m ³ | 3.0 mg/m ³ |
|---|------------------------|-----------------------|-----------------------|-----------------------|
| Disposition Summary | | | | |
| Animals initially in study Early deaths | 50 | 50 | 50 | 50 |
| Moribund Natural deaths | 30 3 | 34 1 | 26 3 | 34 1 |
| Survivors Terminal sacrifice | 17 | 15 | 21 | 15 |
| Animals examined microscopically | 50 | 50 | 50 | 50 |
| Alimentary System | | | | |
| Esophagus | (50) | (50) | (50) | (50) |
| Inflammation, suppurative | | | 1 (2%) | |
| ntestine small, jejunum | (49) | (49) | (47) | (49) |
| Inflammation, chronic active | (70) | 1 (2%) | (40) | (70) |
| Liver | (50) | (50) | (48) | (50) |
| Angiectasis | 5 (10%) | 1 (2%) | 00 (400/) | 1 (2%) |
| Basophilic focus | 13 (26%) | 16 (32%) | 23 (48%) | 21 (42%) |
| Clear cell focus | 8 (16%) | 5 (10%) 11 (22%) | 8 (17%) 16 (33%) | 6 (12%) |
| Degeneration, cystic | 10 (20%) | | ` , | 10 (20%) |
| Degeneration, fatty | 6 (12%) | 5 (10%) | 5 (10%) | 6 (12%) |
| Eosinophilic focus | 2 (4%) | 4 (90/) | 3 (6%) | 5 (10%) |
| Hepatodiaphragmatic nodule Mixed cell focus | 1 (2%) | 4 (8%) | 4 (8%) | 6 (12%) |
| Necrosis | 3 (6%) | 3 (6%) 2 (4%) | 4 (8%) 1 (2%) | 5 (10%) 1 (2%) |
| | 3 (6%) | | 1 (2%) | 1 (2%) |
| Regeneration Thrombosis | 1 (2%) | 1 (2%) 1 (2%) | 1 (270) | 1 (2%) |
| | 41 (82%) | 42 (84%) | 34 (71%) | 35 (70%) |
| Bile duct, hyperplasia Centrilobular, necrosis | 17 (34%) | 19 (38%) | 5 (10%) | 11 (22%) |
| Mesentery | (21) | (14) | (11) | |
| Fat, hemorrhage | 1 (5%) | (14) | 1 (9%) | (14) |
| Fat, necrosis | 20 (95%) | 11 (79%) | 9 (82%) | 13 (93%) |
| Pancreas | (50) | (50) | (48) | (50) |
| Angiectasis | (30) | 1 (2%) | (40) | (30) |
| Atrophy | 25 (50%) | 25 (50%) | 20 (42%) | 28 (56%) |
| Basophilic focus | 3 (6%) | 2 (4%) | 6 (13%) | 3 (6%) |
| Hyperplasia | 2 (4%) | 1 (2%) | 4 (8%) | 1 (2%) |
| Metaplasia, hepatocyte | £ (170) | 1 (2%) | 1 (0/0) | 1 (2/0) |
| Salivary glands | (50) | (50) | (50) | (50) |
| Atrophy | 2 (4%) | 2 (4%) | (00) | 1 (2%) |
| Stomach, forestomach | (50) | (50) | (49) | (50) |
| Hyperplasia, basal cell | (/ | 1 (2%) | (==/ | \= =/ |
| Hyperplasia, squamous | | 1 (2%) | | |
| Necrosis | 6 (12%) | 5 (10%) | 10 (20%) | 3 (6%) |
| Stomach, glandular | (50) | (50) | (48) | (50) |
| Inflammation, acute | • • | 1 (2%) | , , | , , |
| Mineralization | 1 (2%) | 2 (4%) | 1 (2%) | 1 (2%) |
| Necrosis | 3 (6%) | 2 (4%) | 5 (10%) | 2 (4%) |
| Гongue | (1) | , , | ` , | (2) |
| Hyperplasia, squamous | 1 (100%) | | | 1 (50%) |
| Epithelium, cyst | , , | | | 1 (50%) |
| Γooth | | | (1) | (1) |
| Developmental malformation | | | 1 (100%) | 1 (100%) |

 $^{^{\}mathrm{a}}$ Number of animals examined microscopically at the site and the number of animals with lesion

TABLE A5
Summary of the Incidence of Nonneoplastic Lesions in Male Rats in the 2-Year Inhalation Study of Cobalt Sulfate Heptahydrate

| | Chamber Control | 0.3 mg/m ³ | 1.0 mg/m ³ | 3.0 mg/m ³ |
|--|--------------------------|--------------------------|-----------------------|-----------------------|
| Cardiovascular System | | | | |
| Blood vessel | | | | (1) |
| Aorta, mineralization | | | | 1 (100%) |
| Ieart | (50) | (50) | (50) | (50) |
| Cardiomyopathy | 38 (76%) | 46 (92%) | 45 (90%) | 38 (76%) |
| Atrium, thrombosis | 2 (4%) | 4 (8%) | 1 (2%) | 4 (8%) |
| ndocrine System | | | | |
| Adrenal cortex | (50) | (50) | (48) | (50) |
| Hyperplasia | 26 (52%) | 24 (48%) | 26 (54%) | 24 (48%) |
| Hypertrophy | 2 (4%) | 5 (10%) | 5 (10%) | 5 (10%) |
| Necrosis | 2 (4%) | 1 (2%) | , , | 3 (6%) |
| Thrombosis | | | 1 (2%) | |
| Vacuolization cytoplasmic | 6 (12%) | 4 (8%) | 3 (6%) | 3 (6%) |
| drenal medulla | (50) | (50) | (49) | (50) |
| Cyst | | | | 1 (2%) |
| Hyperplasia | 34 (68%) | 23 (46%) | 29 (59%) | 30 (60%) |
| slets, pancreatic | (50) | (50) | (48) | (50) |
| Hyperplasia | (1.5) | 1 (2%) | 44.5 | 44-5 |
| arathyroid gland | (48) | (48) | (49) | (49) |
| Hyperplasia | 1 (2%) | 1 (2%) | 3 (6%) | 1 (2%) |
| ituitary gland | (49) | (49) | (50) | (49) |
| Pars distalis, hyperplasia | 4 (8%) | 5 (10%) | 4 (8%) | 5 (10%) |
| hyroid gland | (49) | (50) | (48) | (50) |
| C-cell, hyperplasia | 31 (63%) | 32 (64%) | 32 (67%) | 34 (68%) |
| Follicular cell, hyperplasia | 2 (4%) | | 1 (2%) | 1 (2%) |
| General Body System Jone | | | | |
| Genital System | | | | |
| Epididymis | (50) | (50) | (50) | (50) |
| Granuloma sperm | 1 (2%) | 3 (6%) | | |
| reputial gland | (50) | (50) | (49) | (50) |
| Hyperplasia | 1 (2%) | | | |
| Inflammation, chronic active | 11 (22%) | 10 (20%) | 3 (6%) | 12 (24%) |
| rostate | (50) | (50) | (49) | (50) |
| Hyperplasia | 12 (24%) | 8 (16%) | 5 (10%) | 9 (18%) |
| Inflammation, chronic active | 3 (6%) | 4 (8%) | 1 (2%) | 1 (2%) |
| | (50) | (50) | (40) | 1 (2%) |
| Necrosis | (50) | (50) | (49) | (49) |
| eminal vesicle | | | 1 (2%) | |
| eminal vesicle Inflammation, chronic active | | | 1 (270) | 1 (90/) |
| eminal vesicle Inflammation, chronic active Necrosis | (50) | (50) | , , | 1 (2%) |
| eminal vesicle Inflammation, chronic active Necrosis 'estes | (50) | (50) | (50) | 1 (2%) (50) |
| eminal vesicle Inflammation, chronic active Necrosis | (50) 2 (4%) 1 (2%) | (50) 4 (8%) 1 (2%) | , , | , , |

TABLE A5
Summary of the Incidence of Nonneoplastic Lesions in Male Rats in the 2-Year Inhalation Study of Cobalt Sulfate Heptahydrate

| | Chamber Control | 0.3 mg/m ³ | 1.0 mg/m ³ | 3.0 mg/m³ |
|--|--|--|-------------------------|--|
| Hematopoietic System | | | | |
| Bone marrow | (50) | (50) | (48) | (50) |
| Necrosis | (-) | 1 (2%) | (2) | (2) |
| Lymph node | (8) | (9) | (9) | (9) |
| Iliac, ectasia | | | | 1 (11%) |
| Iliac, hemorrhage Pancreatic, ectasia | | | 1 (11%) | 1 (11%) |
| Renal, hemorrhage | | | 1 (11%) | |
| Lymph node, bronchial | (45) | (30) | (41) | (49) |
| Inflammation, suppurative | () | (44) | 1 (2%) | () |
| Lymph node, mandibular | (46) | (47) | (47) | (49) |
| Infiltration cellular, plasma cell | | | | 1 (2%) |
| Lymph node, mediastinal | (47) | (46) | (44) | (49) |
| Hemorrhage | () | 1 (2%) | 4.50 | 1 (2%) |
| Spleen | (50) | (50) | (49) | (50) |
| Accessory spleen | 1 (2%) | 1 (2%) | 1 (2%) | 1 (2%) |
| Depletion cellular Fibrosis | 16 (320/) | 16 (32%) | 1 (2%) 12 (24%) | 19 (960/) |
| Hematopoietic cell proliferation | 16 (32%) 1 (2%) | 1 (2%) | 1 (2%) | 13 (26%) |
| Hyperplasia, focal | 1 (270) | 1 (2/0) | 1 (270) | 1 (2%) |
| Necrosis | 2 (4%) | | 1 (2%) | 2 (4%) |
| Antegumentary System Mammary gland Galactocele Hyperplasia, atypical Skin Cyst epithelial inclusion Inflammation, chronic Inflammation, chronic active Subcutaneous tissue, edema Musculoskeletal System Bone Fibrous osteodystrophy Hyperostosis | (30) 2 (7%) (50) 1 (2%) 3 (6%) 1 (2%) (50) 2 (4%) | (34) 1 (3%) (48) 1 (2%) 2 (4%) (50) 2 (4%) | (36) 1 (3%) (50) 1 (2%) | (38) 1 (3%) (50) 1 (2%) 3 (6%) 1 (2%) (50) |
| Nervous System | | | | |
| Brain | (50) | (50) | (50) | (50) |
| Developmental malformation | 4 (00/) | 1 (2%) | 1 (00/) | |
| Gliosis Minoralization | 1 (2%) | 1 (2%) | 1 (2%) | |
| Mineralization Necrosis | 2 (4%) | 1 (2%) 1 (2%) | | |
| 110010010 | ≈ (1/U) | 1 (2/0) | | |
| Respiratory System | | | | |
| Larynx | (50) | (49) | (48) | (50) |
| Epiglottis, metaplasia, squamous | | 10 (20%) | 37 (77%) | 50 (100%) |

TABLE A5
Summary of the Incidence of Nonneoplastic Lesions in Male Rats in the 2-Year Inhalation Study of Cobalt Sulfate Heptahydrate

| Respiratory System (continued) Lung (50) Cyst Foreign body Hemorrhage 1 (2% Hyperplasia, atypical Infiltration cellular, histiocyte Inflammation, suppurative Metaplasia, squamous Mineralization Proteinosis Thrombosis Alveolar epithelium, hyperplasia atypical Alveolar epithelium, hyperplasia, atypical Alveolar epithelium, metaplasia Alveolus, inflammation, granulomatous Artery, mediastinum, mineralization Bronchiole, inflammation, chronic Interstitium, fibrosis 1 (2% Inflammation, chronic active 1 (2% Inflammation, suppurative 4 (8% Metaplasia, squamous 1 (2% Inflammation, suppurative 4 (8% Metaplasia, squamous 1 (2% Inflammation, chronic active 1 (2% Inflammation, chronic active 1 (2% Inflammation, suppurative 4 (8% Metaplasia, squamous 1 (2% Clands, cyst 1 (2% Lateral wall, hyperplasia 2 (4% Lateral wall, inflammation Lateral wall, metaplasia, squamous 1 (2% Olfactory epithelium, atrophy 8 (16) Olfactory epithelium, atrophy 9 (16) Clactory epithelium, metaplasia, focal Respiratory epithelium, inflammation 4 (8% Respiratory epithelium, inflammation 4 (8% Respiratory epithelium, inflammation 4 (8% Respiratory epithelium, metaplasia, squamous 1 (2% Pleura (1) Trachea (50) | 1 16 16 17 18 18 18 18 18 18 18 18 18 18 18 18 18 | 1 (2%) 1 (2%) 3 (32%) 1 (2%) 9 (40%) 1 (2%) 9 (100%) 1 (100%) 9 (100%) | 40 20 2 48 48 48 (49) | (2%) (2%) (8%) (83%) (42%) (4%) (100%) (100%) (100%) | 1 1 1 2 1 47 1 23 2 2 49 50 1 | (2%) (2%) (4%) (2%) (94%) (2%) (46%) (4%) (98%) (100%) (2%) |
|--|--|--|--|--|---|---|
| Cyst Foreign body Hemorrhage Hyperplasia, atypical Infiltration cellular, histiocyte Inflammation, suppurative Metaplasia, squamous Mineralization Proteinosis Thrombosis Alveolar epithelium, hyperplasia, atypical Alveolar epithelium, metaplasia Alveolar, inflammation, granulomatous Artery, mediastinum, mineralization Bronchiole, inflammation, chronic Interstitium, fibrosis Mediastinum, inflammation, suppurative Nose Inflammation, chronic active Inflammation, suppurative Metaplasia, squamous Thrombosis Glands, cyst Lateral wall, hyperplasia Lateral wall, inflammation Lateral wall, metaplasia, squamous Olfactory epithelium, atrophy Olfactory epithelium, metaplasia Respiratory epithelium, metaplasia, squamous Pleura (1) Trachea 1 (2% 1 | 1 16 16 17 18 18 18 18 18 18 18 18 18 18 18 18 18 | 1 (2%) 1 (2%) 3 (32%) 1 (2%) 9 (40%) 1 (2%) 9 (100%) 1 (100%) 9 (100%) | 1 1 4 40 20 2 48 48 48 (49) | (2%) (8%) (83%) (42%) (4%) (100%) (100%) | 1 1 1 1 2 2 1 47 1 23 2 49 50 1 1 49 | (2%) (2%) (2%) (2%) (4%) (2%) (94%) (2%) (46%) (4%) (98%) (100%) (2%) (2%) |
| Foreign body Hemorrhage 1 (2% Hyperplasia, atypical Infiltration cellular, histiocyte Inflammation, suppurative Metaplasia, squamous Mineralization Proteinosis Thrombosis Alveolar epithelium, hyperplasia, atypical Alveolar epithelium, hyperplasia, atypical Alveolar epithelium, metaplasia Alveolus, inflammation, granulomatous Artery, mediastinum, mineralization Bronchiole, inflammation, chronic Interstitium, fibrosis Mediastinum, inflammation, suppurative Nose (50) Inflammation, chronic active Inflammation, suppurative Metaplasia, squamous Thrombosis Glands, cyst Lateral wall, hyperplasia Lateral wall, inflammation Lateral wall, metaplasia, squamous Olfactory epithelium, atrophy Olfactory epithelium, metaplasia, focal Respiratory epithelium, metaplasia, squamous Pleura (1) Trachea 1 (2% | 1 16 16 17 18 18 18 18 18 18 18 18 18 18 18 18 18 | (2%) (32%) (40%) (40%) (100%) (100%) (100%) | 1 4 40 20 2 48 48 48 1 (49) | (2%) (8%) (83%) (42%) (4%) (100%) (100%) | 1 1 1 1 2 1 47 1 23 2 49 50 1 1 49 | (2%) (2%) (2%) (2%) (4%) (2%) (94%) (2%) (46%) (4%) (98%) (100%) (2%) (2%) |
| Hemorrhage Hyperplasia, atypical Infiltration cellular, histiocyte Inflammation, suppurative Metaplasia, squamous Mineralization Proteinosis Thrombosis Alveolar epithelium, hyperplasia, atypical Alveolar epithelium, metaplasia Alveolus, inflammation, granulomatous Artery, mediastinum, mineralization Bronchiole, inflammation, chronic Interstitium, fibrosis Mediastinum, inflammation, suppurative Nose Inflammation, chronic active Inflammation, suppurative Metaplasia, squamous Thrombosis Glands, cyst Lateral wall, hyperplasia Lateral wall, inflammation Lateral wall, metaplasia, squamous Olfactory epithelium, atrophy Olfactory epithelium, metaplasia Respiratory epithelium, metaplasia, squamous Pleura (1) Trachea 1 (2% | 1 16 16 17 18 18 18 18 18 18 18 18 18 18 18 18 18 | (2%) (32%) (40%) (40%) (100%) (100%) (100%) | 1 4 40 20 2 48 48 48 1 (49) | (2%) (8%) (83%) (42%) (4%) (100%) (100%) | 1 1 2 1 47 1 23 2 49 50 1 1 49 | (2%) (2%) (2%) (4%) (2%) (94%) (2%) (46%) (4%) (98%) (100%) (2%) (2%) |
| Hyperplasia, atypical Infiltration cellular, histiocyte Inflammation, suppurative Metaplasia, squamous Mineralization Proteinosis Thrombosis Alveolar epithelium, hyperplasia, atypical Alveolar epithelium, metaplasia Alveolar epithelium, metaplasia Alveolus, inflammation, granulomatous Artery, mediastinum, mineralization Bronchiole, inflammation, chronic Interstitium, fibrosis Mediastinum, inflammation, suppurative Nose (50) Inflammation, chronic active Inflammation, suppurative 4 (8% Metaplasia, squamous 1 (2% Thrombosis Glands, cyst Lateral wall, hyperplasia Lateral wall, inflammation Lateral wall, metaplasia, squamous Olfactory epithelium, metaplasia, focal Respiratory epithelium, inflammation Respiratory epithelium, metaplasia, squamous Pleura (1) Trachea (50) | 1 16 16 17 18 18 18 18 18 18 18 18 18 18 18 18 18 | (2%) (32%) (40%) (40%) (100%) (100%) (100%) | 1 4 40 20 2 48 48 48 1 (49) | (2%) (8%) (83%) (42%) (4%) (100%) (100%) | 1 1 2 1 47 1 23 2 49 50 1 1 1 | (2%) (2%) (4%) (2%) (94%) (2%) (46%) (4%) (98%) (100%) (2%) |
| Infiltration cellular, histiocyte Inflammation, suppurative Metaplasia, squamous Mineralization Proteinosis Thrombosis Alveolar epithelium, hyperplasia, atypical Alveolar epithelium, metaplasia Alveolar epithelium, metaplasia Alveolus, inflammation, granulomatous Artery, mediastinum, mineralization Bronchiole, inflammation, chronic Interstitium, fibrosis Mediastinum, inflammation, suppurative Nose (50) Inflammation, chronic active Inflammation, suppurative Metaplasia, squamous I (2% Metaplasia, squamous I (2% Inflammation, thronic active Inflammation, suppurative Metaplasia, squamous I (2% Inflammation, chronic active Inflammation, suppurative Metaplasia, squamous I (2% Inflammation, suppurative Metaplasia, squamous I (2% Inflammation, suppurative I (2% Inflammation Lateral wall, hyperplasia Lateral wall, metaplasia, squamous I (2% Olfactory epithelium, atrophy Olfactory epithelium, metaplasia, focal Respiratory epithelium, inflammation Respiratory epithelium, inflammation Respiratory epithelium, metaplasia, squamous Pleura I (1) I Trachea I (50) | 1 16 16 1 1 16 1 1 1 1 1 1 1 1 1 1 1 1 | (2%) (32%) (40%) (40%) (100%) (100%) (100%) | 1 4 40 20 2 48 48 48 1 (49) | (2%) (8%) (83%) (42%) (4%) (100%) (100%) | 1 1 2 1 47 1 23 2 49 50 1 1 1 | (2%) (2%) (4%) (2%) (94%) (2%) (46%) (4%) (98%) (100%) (2%) |
| Inflammation, suppurative Metaplasia, squamous Mineralization Proteinosis Thrombosis Alveolar epithelium, hyperplasia, atypical Alveolar epithelium, metaplasia Alveolar epithelium, metaplasia Alveolus, inflammation, granulomatous Artery, mediastinum, mineralization Bronchiole, inflammation, chronic Interstitium, fibrosis Mediastinum, inflammation, suppurative Nose (50) Inflammation, chronic active Inflammation, suppurative Metaplasia, squamous 1 (2% Inflammation, suppurative Metaplasia, squamous 1 (2% Inflammation, suppurative Metaplasia, squamous 1 (2% Inflammation Lateral wall, hyperplasia Lateral wall, inflammation Lateral wall, metaplasia, squamous Olfactory epithelium, atrophy Olfactory epithelium, metaplasia Respiratory epithelium, inflammation Respiratory epithelium, inflammation Respiratory epithelium, metaplasia, squamous Pleura (1) Trachea (50) | 1 16 16 1 1 16 1 1 1 1 1 1 1 1 1 1 1 1 | (2%) (32%) (40%) (40%) (100%) (100%) (100%) | 4 40 20 2 48 48 48 1 (49) | (8%) (83%) (42%) (4%) (100%) (100%) | 1 2 1 47 1 23 2 49 50 1 1 49 | (2%) (4%) (2%) (94%) (2%) (46%) (4%) (98%) (100%) (2%) |
| Metaplasia, squamous Mineralization Proteinosis Thrombosis Alveolar epithelium, hyperplasia, atypical Alveolar epithelium, metaplasia Alveolar epithelium, metaplasia Alveolar, mediastinum, mineralization Bronchiole, inflammation, chronic Interstitium, fibrosis Mediastinum, inflammation, suppurative Nose (50) Inflammation, chronic active Inflammation, suppurative Metaplasia, squamous I (2% Inflammation, suppurative Metaplasia, squamous I (2% Inflammation, suppurative Metaplasia, squamous I (2% Inflammation Lateral wall, hyperplasia Lateral wall, inflammation Lateral wall, metaplasia, squamous I (2% Olfactory epithelium, atrophy Olfactory epithelium, metaplasia Respiratory epithelium, metaplasia, squamous Respiratory epithelium, metaplasia, squamous Pleura Trachea (1) Trachea (188) | 160 1 1 1 1 1 1 1 1 1 1 1 1 1 1 1 1 1 1 | 3 (32%) 1 (2%) 0 (40%) 1 (2%) 0 (100%) 0 (100%) | 40 20 2 48 48 48 (49) | (83%) (42%) (4%) (100%) (100%) | 2 1 47 1 23 2 49 50 1 1 1 | (4%) (2%) (94%) (2%) (46%) (4%) (98%) (100%) (2%) |
| Mineralization Proteinosis Thrombosis Alveolar epithelium, hyperplasia 9 (189 Alveolar epithelium, hyperplasia, atypical Alveolar epithelium, metaplasia Alveolus, inflammation, granulomatous Artery, mediastinum, mineralization Bronchiole, inflammation, chronic Interstitium, fibrosis 1 (2% Mediastinum, inflammation, suppurative Nose (50) Inflammation, chronic active 1 (2% Inflammation, suppurative 4 (8% Metaplasia, squamous 1 (2% Thrombosis 14 (288 Glands, cyst 1 (2% Lateral wall, hyperplasia 2 (4% Lateral wall, inflammation Lateral wall, metaplasia, squamous 1 (2% Olfactory epithelium, atrophy 8 (169 Olfactory epithelium, metaplasia focal Respiratory epithelium, metaplasia, squamous Respiratory epithelium, metaplasia, squamous Pleura (1) Trachea (50) | 160 1 1 1 1 1 1 1 1 1 1 1 1 1 1 1 1 1 1 | 3 (32%) 1 (2%) 0 (40%) 1 (2%) 0 (100%) 0 (100%) | 40 20 2 48 48 48 (49) | (83%) (42%) (4%) (100%) (100%) | 2 1 47 1 23 2 49 50 1 1 1 | (4%) (2%) (94%) (2%) (46%) (4%) (98%) (100%) (2%) |
| Proteinosis Thrombosis Alveolar epithelium, hyperplasia 9 (189 Alveolar epithelium, hyperplasia, atypical Alveolar epithelium, metaplasia Alveolar epithelium, metaplasia Alveolar epithelium, metaplasia Alveolar epithelium, mineralization Bronchiole, inflammation, chronic Interstitium, fibrosis 1 (2% Mediastinum, inflammation, suppurative Nose (50) Inflammation, chronic active 1 (2% Inflammation, suppurative 4 (8% Metaplasia, squamous 1 (2% Thrombosis 14 (288 Glands, cyst 1 (2% Lateral wall, hyperplasia 2 (4% Lateral wall, inflammation Lateral wall, metaplasia, squamous 1 (2% Olfactory epithelium, atrophy 8 (169 Olfactory epithelium, metaplasia focal Respiratory epithelium, metaplasia, squamous Respiratory epithelium, inflammation 4 (8% Respiratory epithelium, metaplasia, squamous Pleura (1) Trachea (50) | 1 20 20 1 50 50 50 50 150 150 150 180 180 180 180 180 180 180 180 180 18 | (2%) (40%) (40%) (2%) (100%) (100%) (100%) | 20 2 48 48 48 (49) | (42%) (4%) (100%) (100%) | 47 1 23 2 49 50 1 1 49 | (94%) (2%) (46%) (4%) (98%) (100%) (2%) |
| Thrombosis Alveolar epithelium, hyperplasia Alveolar epithelium, hyperplasia, atypical Alveolar epithelium, metaplasia Alveolar epithelium, metaplasia Alveolus, inflammation, granulomatous Artery, mediastinum, mineralization Bronchiole, inflammation, chronic Interstitium, fibrosis Mediastinum, inflammation, suppurative Nose (50) Inflammation, chronic active Inflammation, suppurative Metaplasia, squamous Thrombosis Glands, cyst Lateral wall, hyperplasia Lateral wall, inflammation Lateral wall, metaplasia, squamous Olfactory epithelium, atrophy Olfactory epithelium, metaplasia Respiratory epithelium, hyperplasia, focal Respiratory epithelium, inflammation Respiratory epithelium, metaplasia, squamous Pleura (1) Trachea (50) | 1 20 20 1 50 50 50 50 150 150 150 180 180 180 180 180 180 180 180 180 18 | (2%) (40%) (40%) (2%) (100%) (100%) (100%) | 20 2 48 48 48 (49) | (42%) (4%) (100%) (100%) | 1 23 2 49 50 1 1 | (2%) (46%) (4%) (98%) (100%) (2%) (2%) |
| Alveolar epithelium, hyperplasia 9 (1897 Alveolar epithelium, hyperplasia, atypical Alveolar epithelium, metaplasia Alveolus, inflammation, granulomatous 2 (4%) Artery, mediastinum, mineralization Bronchiole, inflammation, chronic Interstitium, fibrosis 1 (2%) Mediastinum, inflammation, suppurative Nose (50) Inflammation, chronic active 1 (2%) Inflammation, suppurative 4 (8%) Metaplasia, squamous 1 (2%) Thrombosis 14 (289) Glands, cyst 1 (2%) Lateral wall, hyperplasia 2 (4%) Lateral wall, inflammation Lateral wall, metaplasia, squamous 1 (2%) Olfactory epithelium, atrophy 8 (169) Olfactory epithelium, metaplasia, focal Respiratory epithelium, hyperplasia, focal Respiratory epithelium, inflammation 4 (8%) Respiratory epithelium, metaplasia, squamous Pleura (1) Trachea (50) | %) 20 1 50 50 50 (50) (50) (50) (50) (50) | (40%) (2%) (100%) (100%) (100%) (100%) | 2 48 48 48 1 (49) | (4%) (100%) (100%) | 23 2 49 50 1 1 | (46%) (4%) (98%) (100%) (2%) (2%) |
| Alveolar epithelium, hyperplasia, atypical Alveolar epithelium, metaplasia Alveolus, inflammation, granulomatous Artery, mediastinum, mineralization Bronchiole, inflammation, chronic Interstitium, fibrosis Mediastinum, inflammation, suppurative Nose Inflammation, chronic active Inflammation, suppurative Metaplasia, squamous I (2% Inflammation, suppurative Metaplasia, squamous I (2% Inflammation, suppurative I (2% Inflammation I (2% Infla | 1 50 50 50 50 (50) (50) (50) (50) (50) | (2%) (100%) (100%) (100%) (100%) | 2 48 48 48 1 (49) | (4%) (100%) (100%) | 2 49 50 1 1 49 | (4%) (98%) (100%) (2%) (2%) |
| Alveolar epithelium, hyperplasia, atypical Alveolar epithelium, metaplasia Alveolus, inflammation, granulomatous Artery, mediastinum, mineralization Bronchiole, inflammation, chronic Interstitium, fibrosis Mediastinum, inflammation, suppurative Nose Inflammation, chronic active Inflammation, suppurative Metaplasia, squamous I (2% Inflammation, suppurative Metaplasia, squamous I (2% Inflammation, suppurative I (2% Inflammation I (2% Infla | 50 50 50 (50) (50) (50) (50) (50) (50) |) (100%)) (100%)) (100%)) (30%) | 48 48 1 (49) | (100%) (100%) (100%) | 49 50 1 1 49 | (98%) (100%) (2%) (2%) |
| Alveolar epithelium, metaplasia Alveolus, inflammation, granulomatous Artery, mediastinum, mineralization Bronchiole, inflammation, chronic Interstitium, fibrosis Mediastinum, inflammation, suppurative Nose Inflammation, chronic active Inflammation, suppurative Metaplasia, squamous I (2% Inflammation, suppurative Metaplasia, squamous I (2% Inflammation, suppurative I (2% I (2 | 50 50 50 (50) (50) (50) (50) (50) (50) |) (100%)) (100%)) (100%)) (30%) | 48 48 1 (49) | (100%) (100%) (100%) | 49 50 1 1 49 | (98%) (100%) (2%) (2%) |
| Alveolus, inflammation, granulomatous Artery, mediastinum, mineralization Bronchiole, inflammation, chronic Interstitium, fibrosis Mediastinum, inflammation, suppurative Nose (50) Inflammation, chronic active Inflammation, suppurative Metaplasia, squamous I (2% Thrombosis I4 (28) Glands, cyst Lateral wall, hyperplasia Lateral wall, inflammation Lateral wall, metaplasia, squamous Olfactory epithelium, atrophy Olfactory epithelium, metaplasia, focal Respiratory epithelium, hyperplasia, focal Respiratory epithelium, metaplasia, squamous | 50 50 (50) 50 (50) 15 (50) 15 (6) |) (100%)) (100%)) 5 (30%) | 48 1 (49) | (100%) | 50 1 1 49 | (100%) (2%) (2%) |
| Artery, mediastinum, mineralization Bronchiole, inflammation, chronic Interstitium, fibrosis Mediastinum, inflammation, suppurative Nose Inflammation, chronic active Inflammation, suppurative Metaplasia, squamous I (2% Inflammation, suppurative Metaplasia, squamous I (2% Inflammation, suppurative I (2% Inflammation, suppurative I (2% Inflammation, suppurative I (2% Inflammation, suppurative I (2% I (2 | (50) (50) (50) (50) (50) (50) (50) (50) |) (100%)) 5 (30%) | 48 1 (49) | (100%) | 1 1 49 | (2%) (2%) |
| Bronchiole, inflammation, chronic Interstitium, fibrosis Mediastinum, inflammation, suppurative Nose Inflammation, chronic active Inflammation, suppurative Metaplasia, squamous It (2% Inflammation, suppurative Metaplasia, squamous It (2% Inflammation, suppurative It (2% Inflammation, suppurative It (2% Inflammation, suppurative It (2% Inflammation, suppurative It (2% Inflammation It (2% It (| (50) () () () () () () () () | 5 (30%) | 1 (49) | | 1 49 | (2%) |
| Interstitium, fibrosis Mediastinum, inflammation, suppurative Nose Inflammation, chronic active Inflammation, suppurative Metaplasia, squamous Thrombosis Glands, cyst Lateral wall, hyperplasia Lateral wall, inflammation Lateral wall, metaplasia, squamous Olfactory epithelium, atrophy Olfactory epithelium, metaplasia Respiratory epithelium, hyperplasia, focal Respiratory epithelium, inflammation Respiratory epithelium, metaplasia, squamous | (50) () () () () () () () () | 5 (30%) | 1 (49) | | 49 | |
| Mediastinum, inflammation, suppurative Nose (50) Inflammation, chronic active 1 (2% Inflammation, suppurative 4 (8% Metaplasia, squamous 1 (2% Thrombosis 14 (285 Glands, cyst 1 (2% Lateral wall, hyperplasia 2 (4% Lateral wall, inflammation Lateral wall, metaplasia, squamous 1 (2% Olfactory epithelium, atrophy 8 (165 Olfactory epithelium, metaplasia focal Respiratory epithelium, hyperplasia, focal Respiratory epithelium, inflammation 4 (8% Respiratory epithelium, metaplasia, squamous 1 (2% Pleura (1) Trachea (50) | (50) () () () () () () () () | 5 (30%) | 1 (49) | | | / |
| Nose (50) Inflammation, chronic active 1 (2% Inflammation, suppurative 4 (8% Metaplasia, squamous 1 (2% Thrombosis 14 (28% Glands, cyst 1 (2% Lateral wall, hyperplasia 2 (4% Lateral wall, inflammation Lateral wall, metaplasia, squamous 1 (2% Olfactory epithelium, atrophy 8 (16% Olfactory epithelium, metaplasia 5 (10% Respiratory epithelium, hyperplasia, focal Respiratory epithelium, inflammation 4 (8% Respiratory epithelium, metaplasia, squamous 1 (2% Pleura (1) Trachea (50) | 5) 15) 15) 18) | 5 (30%) | (49) | (270) | (50) | |
| Inflammation, chronic active 1 (2% Inflammation, suppurative 4 (8% Metaplasia, squamous 1 (2% Thrombosis 14 (28% Glands, cyst 1 (2% Lateral wall, hyperplasia 2 (4% Lateral wall, inflammation Lateral wall, metaplasia, squamous 1 (2% Olfactory epithelium, atrophy 8 (16% Olfactory epithelium, metaplasia 5 (10% Respiratory epithelium, hyperplasia, focal Respiratory epithelium, inflammation 4 (8% Respiratory epithelium, metaplasia, squamous 1 (2% (5%) Respiratory epithelium, metaplasia, squamous 1 (2%) Respiratory epithelium, metaplasia, squa | 5) 15) 15) 18) | 5 (30%) | , , | | (00) | |
| Inflammation, suppurative 4 (8% Metaplasia, squamous 1 (2% Thrombosis 14 (285 Glands, cyst 1 (2% Lateral wall, hyperplasia 2 (4% Lateral wall, inflammation Lateral wall, inflammation United Property 1 (2% Olfactory epithelium, atrophy 1 (2% Olfactory epithelium, metaplasia 1 (2% Olfactory epithelium, metaplasia 1 (2% Respiratory epithelium, hyperplasia, focal Respiratory epithelium, inflammation 1 (2% Respiratory epithelium, metaplasia, squamous 1 (2% Respirato |))) %) 18 | , , | 5 | | | |
| Metaplasia, squamous 1 (2% Thrombosis 14 (288 Glands, cyst 1 (2% Lateral wall, hyperplasia 2 (4% Lateral wall, inflammation Lateral wall, metaplasia, squamous 1 (2% Olfactory epithelium, atrophy 8 (166 Olfactory epithelium, metaplasia 5 (100 Respiratory epithelium, hyperplasia, focal Respiratory epithelium, inflammation 4 (8% Respiratory epithelium, metaplasia, squamous 1 (2% Pleura (1) Trachea (50) |) %) 18 | , , | Ü | (10%) | 6 | (12%) |
| Thrombosis 14 (289) Glands, cyst 1 (2%) Lateral wall, hyperplasia 2 (4%) Lateral wall, inflammation Lateral wall, metaplasia, squamous 1 (2%) Olfactory epithelium, atrophy 8 (169) Olfactory epithelium, metaplasia 5 (109) Respiratory epithelium, hyperplasia, focal 6 (129) Respiratory epithelium, inflammation 4 (8%) Respiratory epithelium, metaplasia, squamous 1 (2%) Pleura (1) Trachea (50) | %) 18 | (000/) | | (1070) | · · | (1270) |
| Glands, cyst 1 (2% Lateral wall, hyperplasia 2 (4% Lateral wall, inflammation Lateral wall, metaplasia, squamous 1 (2% Olfactory epithelium, atrophy 8 (16% Olfactory epithelium, metaplasia 5 (10% Respiratory epithelium, hyperplasia, focal 6 (12% Respiratory epithelium, inflammation 4 (8% Respiratory epithelium, metaplasia, squamous 1 (2% Pleura (1) Trachea (50) | | 3 (36%) | 3 | (6%) | 9 | (18%) |
| Lateral wall, hyperplasia 2 (4% Lateral wall, inflammation Lateral wall, metaplasia, squamous 1 (2% Olfactory epithelium, atrophy 8 (16% Olfactory epithelium, metaplasia 5 (10% Respiratory epithelium, hyperplasia, focal 6 (12% Respiratory epithelium, inflammation 4 (8% Respiratory epithelium, metaplasia, squamous 1 (2% Pleura (1) Trachea (50) | .) | (0070) | Ü | (070) | Ü | (1070) |
| Lateral wall, inflammation Lateral wall, metaplasia, squamous Olfactory epithelium, atrophy 8 (16) Olfactory epithelium, metaplasia Respiratory epithelium, hyperplasia, focal Respiratory epithelium, inflammation 4 (8% Respiratory epithelium, metaplasia, squamous Pleura (1) Trachea (50) | | 1 (28%) | 91 | (43%) | 20 | (40%) |
| Lateral wall, metaplasia, squamous Olfactory epithelium, atrophy Olfactory epithelium, metaplasia Respiratory epithelium, hyperplasia, focal Respiratory epithelium, inflammation Respiratory epithelium, metaplasia, squamous Pleura (1) Trachea (2% (109) | , 13 | (2070) | 21 | (4070) | | (2%) |
| Olfactory epithelium, atrophy Olfactory epithelium, metaplasia Respiratory epithelium, hyperplasia, focal Respiratory epithelium, inflammation Respiratory epithelium, metaplasia, squamous Pleura (1) Trachea (6169) |) · | 3 (6%) | 5 | (10%) | | (16%) |
| Olfactory epithelium, metaplasia 5 (109) Respiratory epithelium, hyperplasia, focal Respiratory epithelium, inflammation 4 (8%) Respiratory epithelium, metaplasia, squamous 1 (2%) Pleura (1) Trachea (50) | | 1 (48%) | | (86%) | | (96%) |
| Respiratory epithelium, hyperplasia, focal 6 (129) Respiratory epithelium, inflammation 4 (89%) Respiratory epithelium, metaplasia, squamous 1 (29%) Pleura (1) Trachea (50) | | 1 (2%) | | (10%) | | (60%) |
| Respiratory epithelium, inflammation 4 (8% Respiratory epithelium, metaplasia, squamous 1 (2% Pleura (1) Trachea (50) | | 1 (2%) | | (6%) | | (4%) |
| Respiratory epithelium, metaplasia, squamous 1 (2% Pleura (1) Trachea (50) | | (270) | 3 | (070) | | (2%) |
| Pleura (1) Trachea (50) | | | | | | (2%) |
| Trachea (50) | , | | | | 1 | (270) |
| * * | (50) |) | (48) | | (50) | |
| Minicialization | (30) |) | (40) | | | (2%) |
| Special Senses System | | | | | | |
| Eye (5) | | | (1) | | (1) | |
| Cataract 5 (100 |)%) | | | (100%) | | (100%) |
| Retina, atrophy 5 (100 | 1%) | | 1 | (100%) | 1 | (100%) |
| Urinary System | | | | | | |
| Kidney (50) | (50) |) | (48) | | (50) | |
| Cyst 1 (2% | | | () | | , , | (2%) |
| Hydronephrosis | | (2%) | | | | (2%) |
| Infarct 4 (8% | | 1 (2%) | 1 | (2%) | | (6%) |
| Nephropathy 49 (989) | | 9 (98%) | | (100%) | | (100%) |
| Thrombosis | ., | (==:=/ | | (2%) | 30 | / |
| Papilla, necrosis | | | • | · · =/ | 1 | (2%) |
| Renal tubule, hyperplasia 2 (4% | .) | 1 (8%) | 2 | (4%) | | (4%) |
| Urinary bladder (50) | (50) | | (48) | (-/0) | (50) | (=/0) |
| Necrosis | (00) | , | (10) | | | (2%) |
| Transitional epithelium, hyperplasia | | | | | | (2%) |

APPENDIX B SUMMARY OF LESIONS IN FEMALE RATS IN THE 2-YEAR INHALATION STUDY OF COBALT SULFATE HEPTAHYDRATE

| TABLE B1 | Summary of the Incidence of Neoplasms in Female Rats | |
|------------------|--|-----|
| | in the 2-Year Inhalation Study of Cobalt Sulfate Heptahydrate | 100 |
| TABLE B2 | Individual Animal Tumor Pathology of Female Rats | |
| | in the 2-Year Inhalation Study of Cobalt Sulfate Heptahydrate | 110 |
| TABLE B3 | Statistical Analysis of Primary Neoplasms in Female Rats | |
| | in the 2-Year Inhalation Study of Cobalt Sulfate Heptahydrate | 128 |
| TABLE B4a | Historical Incidence of Alveolar/bronchiolar Neoplasms | |
| | in Chamber Control Female F344/N Rats | 134 |
| TABLE B4b | Historical Incidence of Neoplasms of the Adrenal Medulla | |
| | in Chamber Control Female F344/N Rats | 134 |
| TABLE B5 | Summary of the Incidence of Nonneoplastic Lesions in Female Rats | |
| | in the 2-Year Inhalation Study of Cobalt Sulfate Heptahydrate | 135 |

 $\begin{tabular}{ll} TABLE~B1\\ Summary~of~the~Incidence~of~Neoplasms~in~Female~Rats~in~the~2-Year~Inhalation~Study~of~Cobalt~Sulfate~Heptahydratea \end{tabular}$

| | Chamber Control | 0.3 mg/m^3 | 1.0 mg/m ³ | 3.0 mg/m ³ |
|--|------------------------|----------------------|-----------------------|-----------------------|
| Disposition Summary | | | | |
| Animals initially in study | 50 | 50 | 50 | 50 |
| Early deaths | | | | |
| Moribund | 19 | 20 | 20 | 17 |
| Natural deaths | 3 | 4 | 4 | 3 |
| Survivors | 00 | 0.5 | 20 | 0.0 |
| Terminal sacrifice | 28 | 25 1 | 26 | 30 |
| Pregnant | | 1 | | |
| Animals examined microscopically | 50 | 49 | 50 | 50 |
| Alimentary System | | | | |
| Intestine large, colon | (48) | (45) | (48) | (48) |
| Intestine large, cecum | (48) | (45) | (47) | (47) |
| Intestine small, duodenum | (49) | (46) | (48) | (48) |
| Intestine small, ileum | (49) | (45) | (47) | (47) |
| Liver | (50) | (49) | (50) | (49) |
| Hemangiosarcoma | | | 1 (2%) | |
| Histiocytic sarcoma Pheochromocytoma malignant, metastatic, | | | 1 (2%) | |
| adrenal medulla | | | 1 (2%) | |
| adrenai meduna Mesentery | (5) | (8) | (6) | (13) |
| Sarcoma stromal, metastatic, uterus | (3) | 1 (13%) | (0) | (13) |
| Oral mucosa | (1) | (2) | | |
| Pharyngeal, squamous cell papilloma | 1 (100%) | 2 (100%) | | |
| Pancreas | (49) | (49) | (50) | (48) |
| Salivary glands | (50) | (49) | (50) | (50) |
| Adenoma | (==) | (- / | () | 1 (2%) |
| Sarcoma, metastatic, eye | | | | 1 (2%) |
| Stomach, forestomach | (50) | (49) | (50) | (50) |
| Leiomyoma | | | | 1 (2%) |
| Stomach, glandular | (49) | (49) | (49) | (48) |
| Carcinoid tumor benign | | 1 (2%) | | |
| Cardiovascular System | | | | |
| Heart | (50) | (49) | (50) | (50) |
| Carcinoma, metastatic, lung | 4 (607) | | | 1 (2%) |
| Carcinoma, metastatic, thyroid gland Schwannoma benign | 1 (2%) 1 (2%) | 2 (4%) | 2 (4%) | 1 (2%) |
| Endocrine System | | | | |
| Adrenal cortex | (49) | (49) | (50) | (49) |
| Adenoma | (10) | 1 (2%) | (00) | 1 (2%) |
| Carcinoma, metastatic, kidney | 1 (2%) | - (3/0) | | = (~,~, |
| Adrenal medulla | (48) | (49) | (50) | (48) |
| Pheochromocytoma malignant | , , | , , | 1 (2%) | 1 (2%) |
| Pheochromocytoma complex | | | | 1 (2%) |
| Pheochromocytoma benign | 2 (4%) | 1 (2%) | 3 (6%) | 7 (15%) |
| Bilateral, pheochromocytoma benign | | | | 1 (2%) |
| slets, pancreatic | (49) | (49) | (50) | (48) |
| Adenoma | 4 (8%) | 1 (2%) | | |
| Carcinoma | 2 (4%) | | 1 (2%) | |

TABLE B1
Summary of the Incidence of Neoplasms in Female Rats in the 2-Year Inhalation Study of Cobalt Sulfate Heptahydrate

| | Chamber | Control | 0.3 | mg/m³ | 1.0 | mg/m³ | 3.0 | mg/m³ |
|---|---------|---------|------|-------|------|-------|------|--------|
| Endocrine System (continued) | | | | | | | | |
| Pituitary gland | (50) | | (49) | | (50) | | (49) | |
| Pars distalis, adenoma | 40 | (80%) | 39 | (80%) | 38 | (76%) | 40 | (82%) |
| Гhyroid gland | (49) | | (49) | | (50) | | (48) | |
| C-cell, adenoma | | (12%) | 6 | (12%) | 7 | (14%) | | (6%) |
| C-cell, carcinoma | 3 | (6%) | | | 2 | (4%) | | (6%) |
| Follicular cell, adenoma | | | 1 | (2%) | | | 1 | (2%) |
| General Body System None | | | | | | | | |
| Genital System | | | | | | | | |
| Clitoral gland | (50) | | (48) | | (48) | | (49) | |
| Adenoma | | (10%) | | (15%) | | (6%) | | (6%) |
| Carcinoma | | (4%) | | (6%) | | (8%) | | (6%) |
| Bilateral, adenoma | | • | | • | | (4%) | | • |
| Ovary | (50) | | (49) | | (50) | | (49) | |
| Granulosa cell tumor benign | 1 | (2%) | | | | | | |
| Bilateral, granulosa-theca tumor benign | | | 1 | (2%) | | | | |
| Uterus | (50) | | (49) | | (50) | | (49) | |
| Histiocytic sarcoma | | | | | | | | (2%) |
| Leiomyoma | _ | | _ | | | | | (2%) |
| Polyp stromal | 8 | (16%) | 7 | (14%) | | (20%) | 4 | (8%) |
| Polyp stromal, multiple | | (00/) | _ | (40/) | 1 | (2%) | | |
| Sarcoma stromal | 1 | (2%) | 2 | (4%) | | | | |
| Hematopoietic System | | | | | | | | |
| Bone marrow | (49) | | (49) | | (50) | | (50) | |
| Lymph node | (2) | | (3) | | (3) | | (2) | |
| Lymph node, bronchial | (30) | | (30) | | (37) | | (37) | |
| Lymph node, mandibular | (44) | | (40) | | (47) | | (45) | |
| Sarcoma, metastatic, eye | | | | | | | | (2%) |
| Sarcoma, metastatic, skin | (40) | | (40) | | (50) | | | (2%) |
| Lymph node, mesenteric | (49) | | (49) | | (50) | | (48) | |
| Lymph node, mediastinal | (43) | | (38) | | (43) | | (45) | |
| Spleen Histiocytic sarcoma | (49) | | (48) | | (50) | | (49) | (2%) |
| Thymus | (42) | | (45) | | (45) | | (44) | (2 70) |
| i nymus | (42) | | (45) | | (43) | | (44) | |
| Integumentary System | | | | | | | | |
| Mammary gland | (50) | | (49) | | (50) | | (49) | |
| Adenoma | | (4%) | | | | | | |
| Carcinoma | 2 | (4%) | 2 | (4%) | 5 | (10%) | 4 | (8%) |
| Carcinoma, multiple | | (2%) | | | | | | (2%) |
| Fibroadenoma | | (36%) | | (37%) | | (26%) | | (41%) |
| Fibroadenoma, multiple | 4 | (8%) | 4 | (8%) | 7 | (14%) | 7 | (14%) |

TABLE B1
Summary of the Incidence of Neoplasms in Female Rats in the 2-Year Inhalation Study of Cobalt Sulfate Heptahydrate

| | Chamber Control | 0.3 mg/m ³ | 1.0 mg/m ³ | 3.0 mg/m ³ |
|--|-----------------|-----------------------|-----------------------|-----------------------|
| Integumentary System (continued) | | | | |
| Skin | (50) | (49) | (50) | (50) |
| Basal cell adenoma Squamous cell papilloma | 1 (2%) | | | 1 (2%) |
| Sebaceous gland, adenoma | 1 (2/0) | 1 (2%) | | 1 (2%) |
| Subcutaneous tissue, fibroma | | (" " ") | | 1 (2%) |
| Subcutaneous tissue, fibrosarcoma | 2 (4%) | | 1 (2%) | |
| Subcutaneous tissue, lipoma Subcutaneous tissue, sarcoma | 2 (470) | | | 1 (2%) |
| Musculoskeletal System | | | | |
| Bone | (50) | (49) | (50) | (50) |
| Sarcoma, metastatic, eye Skeletal muscle | | | (1) | 1 (2%) (1) |
| Carcinoma, metastatic, lung | | | (1) | 1 (100%) |
| Rhabdomyosarcoma | | | 1 (100%) | |
| Nervous System | | | - | () |
| Brain Astrocytoma bonign | (50) | (49) | (50) | (50) 1 (2%) |
| Astrocytoma benign Astrocytoma malignant | | 1 (2%) | | 1 (2%) |
| Oligodendroglioma benign | | () | 1 (2%) | |
| Respiratory System | | | | |
| Larynx | (50) | (49) | (50) | (50) |
| Lung | (50) | (49) | (50) | (50) |
| Alveolar/bronchiolar adenoma Alveolar/bronchiolar adenoma, multiple | | 1 (2%) | 9 (18%) 1 (2%) | 7 (14%) 2 (4%) |
| Alveolar/bronchiolar carcinoma | | 2 (4%) | 6 (12%) | 6 (12%) |
| Carcinoma, metastatic, mammary gland | 1 (2%) | | | |
| Histocytic sarcoma | | | | 1 (2%) |
| Pheochromocytoma malignant, metastatic, adrenal medulla | | | 1 (2%) | |
| Sarcoma, metastatic, eye | | | ,·-y | 1 (2%) |
| Sarcoma, metastatic, skin | | 1 (00/) | | 1 (2%) |
| Sarcoma, metastatic, uncertain primary site Squamous cell carcinoma | | 1 (2%) | 1 (2%) | 1 (2%) |
| Mediastinum, alveolar/bronchiolar carcinon | na, | | 1 (2/0) | |
| metastatic, lung | | (40) | (50) | 1 (2%) |
| Nose Pleura | (50) | (49) (1) | (50) | (50) |
| . ioura | | (1) | | |
| Special Senses System | (1) | (5) | (3) | (2) |
| Eye Sarcoma | (1) | (5) | (3) | (3) 1 (33%) |
| Zymbal's gland | | (1) | (1) | 1 (00/0) |
| Carcinoma | | 1 (100%) | 1 (100%) | |

TABLE B1 Summary of the Incidence of Neoplasms in Female Rats in the 2-Year Inhalation Study of Cobalt Sulfate Heptahydrate

| | Chamber Control | 0.3 mg/m ³ | 1.0 mg/m ³ | 3.0 mg/m ³ |
|--|------------------------|----------------------------|----------------------------|--------------------------------------|
| Urinary System | | | | |
| Kidney | (49) | (49) | (50) | (48) |
| Histiocytic sarcoma | , , | , , | , , | 1 (2%) |
| Lipoma | 1 (2%) | | | 1 (2%) |
| Mesenchymal tumor benign | • | 1 (2%) | | , , |
| Bilateral, renal tubule, carcinoma, multiple | 1 (2%) | ` , | | |
| Urinary bladder | (49) | (49) | (50) | (47) |
| Systemic Lesions Multiple organs ^b Histiocytic sarcoma Leukemia mononuclear Lymphoma malignant Mesothelioma malignant | (50) 15 (30%) | (49) 16 (33%) 1 (2%) | (50) 1 (2%) 19 (38%) | (50) 1 (2%) 10 (20%) 1 (2%) |
| Neoplasm Summary | | | | |
| Total animals with primary neoplasms ^c | 48 | 47 | 50 | 46 |
| Total primary neoplasms | 123 | 122 | 141 | 139 |
| Total animals with benign neoplasms | 45 | 44 | 47 | 44 |
| Total benign neoplasms | 96 | 94 | 97 | 105 |
| Total animals with malignant neoplasms | 25 | 23 | 32 | 27 |
| Total malignant neoplasms | 27 | 28 | 44 | 34 |
| Total animals with metastatic neoplasms | 3 | 3 | 1 | 3 |
| Total metastatic neoplasms | 3 | 3 | 2 | 9 |
| Fotal animals with malignant neoplasms | | | | |
| of uncertain primary site | | 1 | | |

Number of animals examined microscopically at the site and the number of animals with neoplasm Number of animals with any tissue examined microscopically Primary neoplasms: all neoplasms except metastatic neoplasms

TABLE B2 Individual Animal Tumor Pathology of Female Rats in the 2-Year Inhalation Study of Cobalt Sulfate Heptahydrate: **Chamber Control**

| Chamber Control | | | | | | | | | | | | | | | | | | | | | | | | | | |
|---------------------------------------|-------------|----------|-------------|-----|-------------|-------------|-------------|-------------|--------|----|----------|-------------|----|----------|-------------|----------|-------------|-------------|-------------|-------------|-------------|-------------|-------------|-------------|----|--|
| Number of Days on Study | 3 8 5 | 6 | 7 | 8 | 5 8 2 | 6 0 2 | 1 | 6 3 2 | 3 | 6 | 7 | 9 | 9 | 0 | 0 | 0 | 7 1 9 | 7 2 1 | 7 2 7 | 7 2 7 | 7 3 3 | 7 3 3 | 7 3 5 | 7 3 5 | 3 | |
| Carcass ID Number | 1 4 8 | 5 | 1 0 7 | 1 | 4 | 1 1 8 | 1 1 4 | 1 2 6 | 3 | 1 | 0 | 1 3 1 | 3 | 0 | 1 0 4 | 4 | 2 | 2 | 2 | 4 | 2 | 1 4 4 | 0 | 1 0 8 | 1 | |
| Alimentary System | | | | | | | | | | | | | | | | | | | | | | | | | | |
| Esophagus | + | - + | + | - + | + | + | + | + | + | + | + | + | + | + | + | + | + | + | + | + | + | + | + | + | + | |
| Intestine large, colon | 4 | - + | + | - + | + | + | + | + | + | + | + | + | + | + | + | + | + | Α | + | + | Α | + | + | + | + | |
| Intestine large, rectum | 4 | - + | + | - + | + | + | + | + | + | + | + | + | + | + | + | + | + | + | + | + | A | + | + | + | + | |
| Intestine large, cecum | 4 | - + | . + | - + | + | + | + | + | + | + | + | + | + | + | + | + | + | À | + | + | A | + | + | + | + | |
| Intestine small, duodenum | | - + | | | | · | · | <u>.</u> | · + | · | <u>.</u> | · | · | <u>.</u> | <u>.</u> | <u>.</u> | <u>.</u> | | + | + | A | + | · | · | · | |
| Intestine small, jejunum | | | | | | | | | | | | | | | | _ | _ | Ā | | Ā | Δ | | | | | |
| Intestine small, ileum | 7 | | · · | · · | | | | | _ | _ | _ | _ | _ | _ | _ | _ | _ | Α. | | Α. | Λ | | | | | |
| | | | | | | | Τ. | Τ. | Τ. | Τ. | Τ. | Τ. | Τ. | Τ. | Τ. | Τ. | Τ. | + | Τ. | Τ. | | Τ. | Τ. | Τ. | Τ. | |
| Liver | 4 | . + | + | - + | + | + | + | + | + | + | + | + | + | + | + | + | + | + | + | + | + | + | + | + | + | |
| Mesentery | | | | + | | | | | | | | | | | | | | | | | | | + | | | |
| Oral mucosa | | | | | | | | | | | | | | | | | | | | | | | | | | |
| Pharyngeal, squamous cell papilloma | | | | | | | | | | | | | | | | | | | | | | | | | | |
| Pancreas | + | . + | + | - + | + | + | + | + | + | + | + | + | + | + | + | + | + | + | + | + | A | + | + | + | + | |
| Salivary glands | + | . + | + | - + | + | + | + | + | + | + | + | + | + | + | + | + | + | + | + | + | + | + | + | + | + | |
| Stomach, forestomach | + | - + | + | - + | + | + | + | + | + | + | + | + | + | + | + | + | + | + | + | + | + | + | + | + | + | |
| Stomach, glandular | + | - + | + | - + | + | + | + | + | + | + | + | + | + | + | + | + | + | + | + | + | Α | + | + | + | + | |
| G 11 1 G : | | | | | | | | | | | | | | | | | | | | | | | | | | |
| Cardiovascular System | | | | | | | | | | | | | | | | | | | | | | | | | | |
| Heart | + | - + | + | - + | + | + | + | + | + | + | + | + | + | + | + | + | + | + | + | + | + | + | + | + | + | |
| Carcinoma, metastatic, thyroid gland | | | | | | | | | | | | | | | | | | | | | | | | | | |
| Schwannoma benign | | | | | | | | | | | | | | | | | | | X | | | | | | | |
| Endonino Custom | | | | | | | | | | | | | | | | | | | | | | | | | | |
| Endocrine System | | | | | | | | | | | | | | | | | | | | | | | | | | |
| Adrenal cortex | + | - + | + | - + | + | + | + | + | + | + | + | + | + | + | + | + | + | + | + | A | + | + | + | + | + | |
| Carcinoma, metastatic, kidney | | | | | | | | | | | | | | | | | | | | | | | | | | |
| Adrenal medulla | + | . + | + | - + | + | + | + | + | + | + | + | + | + | + | | + | + | + | + | A | + | + | + | + | + | |
| Pheochromocytoma benign | | | | | | | | | | X | | | | | X | | | | | | | | | | | |
| Islets, pancreatic | + | - + | + | - + | + | + | + | + | + | + | + | + | + | + | + | + | + | + | + | + | Α | + | + | + | + | |
| Adenoma | | | | | | | | | | | | | | | | | | | | | | | | | | |
| Carcinoma | | | Χ | (| | | | | | | | | | | | | | | | | | | | | | |
| Parathyroid gland | + | - + | + | - + | + | + | + | + | + | + | + | + | + | + | + | + | + | + | + | + | + | + | + | + | + | |
| Pituitary gland | + | - + | + | - + | + | + | + | + | + | + | + | + | + | + | + | + | + | + | + | + | + | + | + | + | + | |
| Pars distalis, adenoma | | X | χ | X | X | X | X | X | X | | | X | | X | X | X | X | X | X | X | X | X | X | X | | |
| Thyroid gland | 4 | - + | . + | | + | + | + | + | + | + | + | + | + | + | + | + | + | + | + | | A | | + | + | + | |
| C-cell, adenoma | | · | | | · | | | | | | | | • | | | • | Ċ | | | | | • | X | Ċ | | |
| C-cell, carcinoma | | | | | | | | | | | | | | | | | | X | | | | | 11 | | | |
| e con, caromoma | | | | | | | | | | | | | | | | | | | | | | | | | | |
| General Body System | | | | | | | | | | | | | | | | | | | | | | | | | | |
| Peritoneum | | | | | | | | | | | | | | | | | | | | + | | | | | | |
| - | | — | | | | | | | | | | | | | | | | | | | | | | | | |
| Genital System | | | | | | | | | | | | | | | | | | | | | | | | | | |
| Clitoral gland | + | - + | + | - + | + | + | + | + | + | + | + | + | + | + | + | + | + | + | + | + | + | + | + | + | + | |
| Adenoma | | | | | | | | | | | | | | | | | | | X | | X | X | X | | | |
| Carcinoma | | | | | | | | | | | | | | | | | | | | | | | | | | |
| Ovary | 4 | - + | + | - + | + | + | + | + | + | + | + | + | + | + | + | + | + | + | + | + | + | + | + | + | + | |
| | | · | | | | | | | | | | | | | | | | | | · | • | | | | | |
| Granulosa cell tumor benign | | | | | | | | | | | | | | | | | | + | + | | | | | | | |
| Granulosa cell tumor benign Uterus | 4 | . + | . 4 | - + | + | + | + | + | + | + | + | + | + | + | + | + | + | | | | + | + | + | + | + | |
| Uterus | 4 | - + Y | + | - + | + | + | + | + X | + | + | + | + | + | + | + | + | + | + | | + | + | + | + | | + | |
| | + | - + X | + | - + | + | + | + | + X | + | + | + | + | + | + | + | + | + | + | X | X | + | + | + | X | + | |

^{+:} Tissue examined microscopically A: Autolysis precludes examination

M: Missing tissue I: Insufficient tissue

X: Lesion present Blank: Not examined

TABLE B2
Individual Animal Tumor Pathology of Female Rats in the 2-Year Inhalation Study of Cobalt Sulfate Heptahydrate: Chamber Control

| Number of Days on Study | 7 3 5 | 3 | 3 | 3 | 3 | | 7 3 6 | 7 3 6 | 7 3 6 | 7 3 6 | | | 7 7 3 3 6 6 | 3 | 7 3 6 | 7 3 6 | 7 3 6 | 7 3 7 | |
|--|-------------|------------|------------|------------|-----|----------|-------------|-------------|-------------|-------------|---|--------|-------------------|----------|-------------|-------------|-------------|-------------|-------------|-------------|-------------|-------------|-------------|-------------|-----------------------------|
| Carcass ID Number | 1 2 5 | 2 2 | | 3 4 | 1 4 | 4 | 1 0 5 | 1 0 6 | 1 1 2 | 1 | 1 | | 1 1 3 3 0 2 | 3 | 1 3 7 | 1 3 9 | 1 4 6 | 1 0 9 | 1 1 1 | 1 1 7 | 1 2 0 | 1 2 4 | 1 3 3 | 4 | Total Tissues/ Tumors |
| Alimentary System | | | | | | | | | | | | | | | | | | | | | | | | | |
| Esophagus | + | | ⊦ - | + - | + + | + | + | + | + | + | + | + | + + | + | + | + | + | + | + | + | + | + | + | + | 50 |
| Intestine large, colon | + | - - | | - | + + | + | + | + | + | + | + | + | + + | + | + | + | + | + | + | + | + | + | + | + | 48 |
| Intestine large, rectum | + | - - | | + - | + + | + | + | + | + | + | + | + | + + | - + | + | + | + | + | + | + | + | + | + | + | 49 |
| Intestine large, cecum | + | | | + - | + + | - + | + | + | + | + | + | + | + + | - + | + | + | + | + | + | + | + | + | + | + | 48 |
| Intestine small, duodenum | + | | - | ⊢ - | + + | - + | + | + | + | + | + | + | + + | - + | + | + | + | + | + | + | + | + | + | + | 49 |
| Intestine small, jejunum Intestine small, ileum | + | - | - | ⊢ - | + + | - + | + | + | + | + | + | + | + + | - + | + | + | + | + | + | + | + | + | + | + | 47 49 |
| Liver | - | - | - | - | + + | - + | + | + | + | + | + | + | + + + + | - + | + | + | + | + | + | + | + | + | + | + | 50 |
| Mesentery | 7 | | - | | | | | | т | т | т | т . | т т | | т | т | т | т | _ | т | т | _ | _ | _ | 5 |
| Oral mucosa | | | | | _ | • | + | + | | | | | | | | | | | | | | | | | |
| Pharyngeal, squamous cell papilloma | | | | | | | | X | | | | | | | | | | | | | | | | | 1 |
| Pancreas | 4 | ٠ - | - - | - - | + + | - + | + | + | + | + | + | + | + + | - + | + | + | + | + | + | + | + | + | + | + | 49 |
| Salivary glands | - | | | + - | + + | · - + | + | + | + | + | + | + | + + | - + | + | + | + | + | + | + | + | + | + | + | 50 |
| Stomach, forestomach | + | - + | - - | + - | + + | - + | + | + | + | + | + | + | + + | - + | + | + | + | + | + | + | + | + | + | + | 50 |
| Stomach, glandular | + | | | + - | + + | + | + | + | + | + | + | + | + + | + | + | + | + | + | + | + | + | + | + | + | 49 |
| Cardiovascular System Heart Carcinoma, metastatic, thyroid gland Schwannoma benign | + | ⊦ - | - | + - | + + | - + | + | + | + | + | | + X | + + | - + | + | + | + | + | + | + | + | + | + | + | 50 1 1 |
| Endocrine System | | | | | | | | | | | | | | | | | | | | | | | | | 40 |
| Adrenal cortex | + | | | + - | + + | - + | + | + | + | + | + | + | + + | - + | + | + | + | + | + X | + | + | + | + | + | 49 |
| Carcinoma, metastatic, kidney Adrenal medulla | | | | | | | | | | | | | | 1./ | f + | + | | | | | | | | | 1 48 |
| Pheochromocytoma benign | 4 | | - | | + + | - + | + | + | + | + | + | + | + + | - N | 1 + | + | + | + | + | + | + | + | + | + | 2 |
| Islets, pancreatic | | | | | | | | | | | | | | | | | | | + | + | | | | + | 49 |
| Adenoma | 7 | | ب | Κ. | г т | | _ | т | т | _ | т | Τ . | т т | | _ | _ | _ | _ | _ | _ | + X | + X | _ | X | 4 |
| Carcinoma | | | 1 | • | | | | | | | | X | | | | | | | | | 11 | | | | 2 |
| Parathyroid gland | 4 | | - - | - - | + + | - + | + | + | + | + | | | + + | - + | + | + | + | + | + | + | + | + | + | + | 50 |
| Pituitary gland | + | | · | + - | + + | - + | + | + | + | + | + | + | + + | - + | + | + | + | + | + | + | + | + | + | + | 50 |
| Pars distalis, adenoma | y | Κ 2 | ζ Σ | Χ 2 | X | X | X | X | X | | | X : | ΧХ | X | | X | | X | | X | | X | X | | 40 |
| Thyroid gland | + | - + | - - | + - | + + | + | + | + | + | + | + | + | + + | - + | + | + | + | + | + | + | + | + | + | + | 49 |
| C-cell, adenoma | | | | | | X | | X | | | X | | Σ | ζ. | | | | | | | X | | | | 6 |
| C-cell, carcinoma | | | 7 | K | | | | | | | | X | | | | | | | | | | | | | 3 |
| General Body System Peritoneum | | | | | | | | | | | | | | | | | | | | | | | | | 1 |
| Genital System | | | | | | | | | | | | | | | | | | | | | | | | | |
| Clitoral gland | + | ⊦ - | ⊦ - | - | + + | + | + | + | + | + | + | + | + + | + | + | + | + | + | + | + | + | + | + | + | 50 |
| Adenoma | | | 2 | K | | | | _ | | | | | | | | | | | | | | | | | 5 |
| Carcinoma | | | | | | | | X | | | | | | | | | | | | | | | | | 2 |
| Ovary | + | ⊦ - | ⊦ - | + - | + + | + | + | + | + | + | | | + + | + | + | + | + | + | + | + | + | + | + | + | 50 |
| Granulosa cell tumor benign | | | | | | | | | | | | X | | | | | | | | | | | | | 1 |
| Uterus | + | | | + - | + + | - + | + | + | + | + | + | + | + + | - + , | + | + | + | + | + | + | + | + | + | + | 50 |
| | | | | | | | | X | | | | | Σ | ` | | | | | | X | | X | | | 8 |
| Polyp stromal Sarcoma stromal | | | | | | | | | | | | | _ | | | | | | | | | | | | 1 |

TABLE B2
Individual Animal Tumor Pathology of Female Rats in the 2-Year Inhalation Study of Cobalt Sulfate Heptahydrate: Chamber Control

| Chamber Control | | | | | | | | | | | | | | | | | | | | | | | | | | |
|---|----------------------------|----------------------------|----------------------------|----------------------------|----------------------------|----------------------------|-------------|-------------------------|----------------------------|---------------------|----------------------------|-----------------|----------------------------|---------------------|-------------|-------------|-------------|------------------|-------------|-------------|-----------------------|-------------|-------------|-------------|----------------------------|--|
| Number of Days on Study | 3 8 5 | 5 6 9 | 5 7 2 | 5 8 2 | 5 8 2 | 6 0 2 | 1 | 6 3 2 | 6 3 8 | 6 6 6 | 6 7 9 | 6 9 2 | 6 9 4 | 7 0 5 | 7 0 9 | 7 0 9 | 7 1 9 | 7 2 1 | 7 2 7 | 7 2 7 | 7 3 3 | 7 3 3 | 7 3 5 | 7 3 5 | 7 3 5 | |
| Carcass ID Number | 1 4 8 | 1 5 0 | 1 0 7 | 1 1 6 | 4 | 1 1 8 | 1 | 2 | 3 | 1 1 0 | 0 | 1 3 1 | 3 | 1 0 1 | 1 0 4 | 4 | 1 2 8 | 1 2 2 | 1 2 1 | 1 4 1 | 1 2 3 | 1 4 4 | 1 0 3 | - | 1 1 5 | |
| Hematopoietic System Bone marrow Lymph node Lymph node, bronchial Lymph node, mandibular Lymph node, mesenteric Lymph node, mediastinal Spleen Thymus Integumentary System Mammary gland Adenoma Carcinoma Carcinoma, multiple | + M M + + + | + M + + + + | + + + + + X | + M + + + + | + + M + + + | + + + M + M | M + + | + M + + + + | + + + + + + | + + + + + + + + + + | + M + + + + | + + + + + + + + | + M + + + + | + + + + + + + + + + | | | M + + | + + M + | + | + + + | M + A + A | + + + + | + + + + | + + + | + M + + + + | |
| Fibroadenoma Fibroadenoma, multiple Skin Squamous cell papilloma Subcutaneous tissue, lipoma | + | X + | + | X + | + | + | X + | + | + | X + | X + | X + | + | X + | X + | X + X | + | + | X + | + | X + | + | X + | + | + | |
| Musculoskeletal System Bone | + | + | + | + | + | + | + | + | + | + | + | + | + | + | + | + | + | + | + | + | + | + | + | + | + | |
| Nervous System Brain | + | + | + | + | + | + | + | + | + | + | + | + | + | + | + | + | + | + | + | + | + | + | + | + | + | |
| Respiratory System Larynx Lung Carcinoma, metastatic, mammary gland Nose Trachea | + + + + + | + + + + + | + + + + | + + + + + | + + + + + | + + + + + | + + + + + | + + + + + | + + X + + | + + + + | + + + + + | + + + + + | + + + + + | + + + + + | + + + + + | + + + + + | + + + + + | + + + + | + + + + + | + + + + + | + + + + + | + + + + + | + + + + + | + + + + + | + + + + + | |
| Special Senses System Eye | | | | | | | | | | | | | | | | | | | | | | | | | | |
| Urinary System Kidney Lipoma Bilateral, renal tubule, carcinoma, multiple Urinary bladder | + | + | + | + | + | + | + | + | + | + | + | + | + | + | + | + | + | + | + | A + | + A | + | + | + | + | |
| Systemic Lesions Multiple organs Leukemia mononuclear | + X | + | + | + | + | + | + | + X | + | + X | + X | + | + X | + X | + X | + | + X | + | + | + X | + | + X | + | + X | + | |

TABLE B2
Individual Animal Tumor Pathology of Female Rats in the 2-Year Inhalation Study of Cobalt Sulfate Heptahydrate: Chamber Control

| Number of Days on Study | 7 3 | 7 3 | 7 3 | 7 3 | 7 3 | 7 3 | 3 | 3 3 | 7 7 3 3 | 3 | 3 | 7 3 | 7 3 | 7 3 | 7 3 | 7 3 | 7 3 | 7 3 | 7 3 | 7 3 | 7 3 | 7 3 | 7 3 | 7 3 | |
|--|------------------|----------------------------|-------------|------------------|-----------------------|----------------------------|---|-----|--------------------------|-------------------|---|-------------|-----------------------|------------------|------------------|----------------------------|---------------|------------------|------------------|------------------|------------------|----------------------------|----------------------------|----------------------------|--|
| Carcass ID Number | 5 1 2 5 | 5 1 2 7 | 1 3 4 | 5 1 4 0 | 5 1 4 5 | 5 1 4 9 | 1 | 1 : | 6 6 1 1 1 1 2 3 | . 1 | 1 2 | 1 3 0 | 6 1 3 2 | 6 1 3 5 | 6 1 3 7 | 1 3 9 | 1 4 6 | 7 1 0 9 | 7 1 1 1 | 7 1 1 7 | 1 2 0 | 7 1 2 4 | 7 1 3 3 | 7 1 4 7 | Total Tissues/ Tumors |
| Hematopoietic System Bone marrow Lymph node Lymph node, bronchial Lymph node, mandibular Lymph node, mediastinal Spleen Thymus Integumentary System | + | + + + M + M | + | + + + + + + + | + M + + + | + M + H M + | + + + + + + | + - | + - M N + - + - + - + - | - + - + - + | + + + + + | + + + + + + | + + + + M | + + + + + + + | + + + + + + + | + M + + + + | + + + + + + + | + + + + + + + | + + + + + + + | + + + + + + + | + + + + + + + | + + + M + + | + + + M + + | + + + + + M | 49 2 30 44 49 43 49 42 |
| Mammary gland Adenoma Carcinoma Carcinoma, multiple Fibroadenoma Fibroadenoma, multiple Skin Squamous cell papilloma Subcutaneous tissue, lipoma | + | + X + | + | + | + | + X + | + + | | + - X | + + } < | | + | + | + X + | + X + | + X + | + | + X + | + | + | + X + X | + X + | + | + X + | 50 2 2 1 18 4 50 1 2 |
| Musculoskeletal System Bone | + | + | + | + | + | + | + | + - | + - | ⊢ + | + | + | + | + | + | + | + | + | + | + | + | + | + | + | 50 |
| Nervous System Brain | + | + | + | + | + | + | + | + - | + - | + + | + | + | + | + | + | + | + | + | + | + | + | + | + | + | 50 |
| Respiratory System Larynx Lung Carcinoma, metastatic, mammary gland Nose Trachea | + + + + | + + + + | + + + + + | + + + + | + + + + + | + + + + + | + | + - | + -+ -+ | + + + + + + | +++++++++++++++++++++++++++++++++++++++ | + + + + | + + + + | + + + + + | + + + + + | + + + + | + + + + + | + + + + + | + + + + + | + + + + + | + + + + + | + + + + | + + + + + | + + + + + | 50 50 1 50 50 |
| Special Senses System Eye | | | | | | | | | | | + | | | | | | | | | | | | | | 1 |
| Urinary System Kidney Lipoma Bilateral, renal tubule, carcinoma, multiple Urinary bladder | + | + | + | + X + | + | + | + + | + - | + - | + + + + | + | + | + | + | + | + | + | + | + X + | + | + | + | + | + | 49 1 1 49 |
| Systemic Lesions Multiple organs Leukemia mononuclear | + | + | + | + | + | + | + | | + - X | + + | + | + X | + | + | + | + | + | + | + | + | + | + | + X | + X | 50 15 |

TABLE B2 Individual Animal Tumor Pathology of Female Rats in the 2-Year Inhalation Study of Cobalt Sulfate Heptahydrate: $0.3\ mg/m^3$

| 0.3 mg/m ³ | | | | | | | | | | | | | | | | | | | | | | | | |
|--|-------------|-------------|-------------|-------------|-------------|---|---|----------|-------------------|-----|-----|---|-------------|-------------|-------------|-------------|-------------|-------------|-------------|-------------|-------------|-------------|-------------|--|
| Number of Days on Study | 3 6 2 | 4 2 0 | 4 8 3 | 4 9 1 | 5 1 7 | 2 | 2 | 8 | 6 6 1 1 0 (| . 1 | 5 | 7 | 6 7 3 | 6 7 3 | 6 8 7 | 6 9 4 | 7 0 2 | 7 0 9 | 7 0 9 | 7 1 4 | 7 2 2 | 7 2 8 | 7 3 1 | |
| Carcass ID Number | 3 3 6 | 3 2 7 | 3 1 0 | 3 5 0 | 2 | 1 | 4 | 1 (| 0 (| 3 3 | 0 | 1 | 3 0 6 | 3 4 8 | 3 3 1 | 3 1 3 | 3 0 8 | 3 2 3 | 3 3 5 | 3 1 9 | 3 3 4 | 3 4 2 | 0 | |
| Alimentary System | | | | | | | | | | | | | | | | | | | | | | | | |
| Esophagus | + | + | + | + | + | + | + | + - | + - | + + | + | + | + | + | + | + | + | + | + | + | + | + | + | |
| Intestine large, colon | A | Α | + | + | + | + | + | + . | + - | + + | + | + | + | + | + | + | + | + | + | A | + | + | Α | |
| Intestine large, rectum | A | + | + | + | + | + | + | + . | + - | + + | + | + | + | + | + | + | + | + | + | A | + | + | + | |
| Intestine large, cecum | A | A | + | + | + | + | + | + . | + - | + + | + | + | + | + | + | + | + | + | + | A | + | + | A | |
| Intestine small, duodenum | + | + | + | + | + | + | + | + - | + - | + + | - + | + | + | + | + | + | + | + | + | Α | + | + | Α | |
| Intestine small, jejunum | A | A | + | + | + | + | + | + · | + - | + + | - + | + | + | + | + | + | + | + | + | A | + | + | A | |
| Intestine small, ileum Liver | A | A | + | + | + | + | + | + . | + - | + + | - + | + | + | + | + | + | + | + | + | A | + | + | A | |
| Mesentery | + | + | + | + | + | + | + | + . | + - | + + | - + | + | + | + | + | + | + | + | + | + | + | + | + | |
| Sarcoma stromal, metastatic, uterus | X | | | | | | | | | | | | | | | | | | _ | _ | | | | |
| Oral mucosa | 71 | | | | | | | | | | | | | | | | | | | | | | | |
| Pharyngeal, squamous cell papilloma | | | | | | | | | | | | | | | | | | | | | | | | |
| Pancreas | + | + | + | + | + | + | + | + - | + - | + + | + | + | + | + | + | + | + | + | + | + | + | + | + | |
| Salivary glands | + | + | + | + | + | + | + | + - | + - | + + | - + | + | + | + | + | + | + | + | + | + | + | + | + | |
| Stomach, forestomach | + | + | + | + | + | + | + | + . | + - | + + | + | + | + | + | + | + | + | + | + | + | + | + | + | |
| Stomach, glandular | + | + | + | + | + | + | + | + . | + - | + + | + | + | + | + | + | + | + | + | + | + | + | + | + | |
| Carcinoid tumor benign | | | | | | | | | | | | X | | | | | | | | | | | | |
| Tooth | | | | | | | | | | | + | | | | | | | | | | | | | |
| Cardiovascular System | | | | | | | | | | | | | | | | | | | | | | | | |
| Heart | | _ | _ | _ | _ | _ | | ш. | | | | | _ | _ | _ | _ | _ | _ | _ | _ | _ | | _ | |
| Schwannoma benign | | | | Ċ | X | | | | | | Ċ | | | | Ċ | Ċ | Ċ | Ċ | | Ċ | Ċ | Ċ | | |
| | | | | | | | | | | | | | | | | | | | | | | | | |
| Endocrine System Adrenal cortex | | | | | | | | | | | | | | | | | | | | | | | | |
| Adenoma | + | + | + | + | + | + | + | + . | + - | + + | - + | + | + | + | + | + | + | + | + | + V | + | + | + | |
| Adenoma Adrenal medulla | | | | | | | | | | | | | | | | | | | | X | | | | |
| Pheochromocytoma benign | + | + | + | + | + | + | + | + . | + - | + + | - + | + | + | + | + | + | X | + | + | + | + | + | + | |
| Islets, pancreatic | _ | _ | _ | _ | _ | _ | _ | <u>.</u> | + - | | | _ | _ | _ | _ | + | + | + | _ | + | + | _ | _ | |
| Adenoma | | ' | | ' | ' | | | ' | ' | ' | | ' | | ' | | | | ' | ' | | | | ' | |
| Parathyroid gland | M | + | + | + | + | + | + | + - | + - | + + | - + | + | + | + | + | + | + | + | + | + | + | + | + | |
| Pituitary gland | + | + | + | + | + | + | + | + - | + - | + + | - + | + | + | + | + | + | + | + | + | + | + | + | + | |
| Pars distalis, adenoma | | X | | | X | | | X | | ζ. | | X | | | | | | X | | | X | | | |
| Thyroid gland | + | + | + | + | + | + | | | + - | | | | + | | + | + | + | + | + | + | + | + | + | |
| C-cell, adenoma | | | | | X | | X | | | | | | | | | | | | | | | | X | |
| Follicular cell, adenoma | | | | | | | X | | | | | | | | | | | | | | | | | |
| General Body System | | | | | | | | | | | | | | | | | | | | | | | | |
| None | | | | | | | | | | | | | | | | | | | | | | | | |
| Genital System | | | | | | | | | | | | | | | | | | | | | | | | |
| Clitoral gland | + | + | + | + | + | + | + | + - | + - | + + | - + | + | + | + | + | + | + | + | + | + | + | + | + | |
| Adenoma | | | | | | | | | | | X | | X | X | | | | | · | | | | | |
| Carcinoma | | | | | | | | | X | | | | | | | X | | | | | | | | |
| Ovary | + | + | + | + | + | | | | + - | + + | - + | + | + | + | + | + | + | + | + | + | + | + | + | |
| Bilateral, granulosa-theca tumor, benign | | | | | | | X | | | | | | | | | | | | | | | | | |
| Uterus | + | + | | + | + | + | + | + - | + - | + + | - + | + | + | + | + | + | + | + | + | + | + | + | + | |
| Polyp stromal | | | X | X | | | | | | Σ | (| X | | | | | | | | | | | | |
| Sarcoma stromal | X | | | | | | | | 7 | ζ. | | | | | | | | | | | | | | |

TABLE B2
Individual Animal Tumor Pathology of Female Rats in the 2-Year Inhalation Study of Cobalt Sulfate Heptahydrate: 0.3 mg/m³

| <u> </u> | | | | | | | | | | | | | | | | | | | | | | | | | |
|---|-------------|-----|-----|-----|--------|-----|-------------|-------------|--------|--------------|--------|----------|-------------------|------------|--------|-------------|-------------|-------------|-------------|-------------|-------------|-------------|-------------|-------------|-----------------------------|
| Number of Days on Study | 7 | 3 | 3 | 3 | 3 | 7 | 7 | 7 | 7 | 7 | 7 | | 7 7 3 3 | | | 7 | 7 | 7 | 7 | 7 | 7 | 7 | 7 | 7 | |
| | 5 | 5 | 5 | 5 | 5 | 5 | 5 | 5 | 5 | 5 | 6 | 6 | 6 6 | 6 | 6 | 6 | 6 | 6 | 6 | 7 | 7 | 7 | 7 | 7 | |
| Carcass ID Number | 3 0 2 | 2 | 2 | 2 | 3 | 3 | 3 3 8 | 3 4 1 | 4 | 3 4 9 | 0 | 1 | 3 3 2 2 0 8 | 3 | 3 | 3 3 9 | 3 4 5 | 3 4 6 | 3 4 7 | 3 0 5 | 3 1 7 | 3 2 1 | 3 2 9 | 3 4 3 | Total Tissues/ Tumors |
| Alimentary System | | | | | | | | | | | | | | | | | | | | | | | | | |
| Esophagus | + | - + | - + | + | + | + | + | + | + | + | + | + | + - | + + | + | + | + | + | + | + | + | + | + | + | 49 |
| Intestine large, colon | + | - + | - + | + | + | + | + | + | + | + | + | + | + - | + + | + | + | + | + | + | + | + | + | + | + | 45 |
| Intestine large, rectum | + | - + | - + | + | + | + | + | + | + | + | + | + | + - | + + | + | + | + | + | + | + | + | + | + | + | 47 |
| Intestine large, cecum | + | - + | - + | - + | + | + | + | + | + | + | + | + | + - | + + | + | + | + | + | + | + | + | + | + | + | 45 |
| Intestine small, duodenum | + | - + | - I | + | - + | + | + | + | + | + | + | + | + - | + + | + | + | + | + | + | + | + | + | + | + | 46 |
| Intestine small, jejunum | + | - + | - + | - + | - + | + | + | + | + | + | + | + | + - | + + | + | + | + | + | + | + | + | + | + | + | 45 |
| Intestine small, ileum | + | - + | - + | + | - + | + | + | + | + | + | + | + | + - | + + | + | + | + | + | + | + | + | + | + | + | 45 |
| Liver | + | - + | - + | - + | - + | + | + | + | + | + | + | + | + - | + + | + | + | + | + | + | + | + | + | + | + | 49 |
| Mesentery | | + | - | + | - | | | | | | | | + | | | | | | | | | | | | 8 |
| Sarcoma stromal, metastatic, uterus | | | | | | | | | | | | | | | | | | | | | | | | | 1 |
| Oral mucosa Pharyman squamous cell papilloma | | | | | + X | | | | | | | | | | + X | | | | | | | | | | 2 2 |
| Pharyngeal, squamous cell papilloma Pancreas | | | | | . A | | | | , | | | | | | · + | | | , | , | , | | | | , | 2 49 |
| Pancreas Salivary glands | + | - + | - + | - + | - + | + | + | + | + | _ | + | + | + - + | - + - · | + | + | + | + | _ | + | + | + | + | + | 49 49 |
| Stomach, forestomach | + | | | | | | T _ | т _ | + | _ | + | T + | + | . + | | T _ | т Т | → | + | | т Т | т Т | т _ | | 49 |
| Stomach, forestollach Stomach, glandular | T | | | | | | | T _ | т _ | т _ | T _ | ⊤ | | | | | | | _ | | T | T | | | 49 |
| Carcinoid tumor benign | 7 | | | | | - | - | | _ | | т. | т | _ | | | | _ | - | _ | - | _ | _ | _ | - | 1 |
| Tooth | | | | | | | | | | + | | | | | | | | | | | | | | | 2 |
| | | | | | | | | | | | | | | | | | | | | | | | | | |
| Cardiovascular System | | | | | | | | | | | | | | | | | | | | | | | | | |
| Heart | + | - + | - + | + | + | + | + | + | + | + | + | + | + - | + + | + | + | + | + | + | + | + | + | + | + | 49 |
| Schwannoma benign | | | | | | | | | | | | | | | | | | X | | | | | | | 2 |
| Endocrine System | | | | | | | | | | | | | | | | | | | | | | | | | |
| Adrenal cortex | + | - + | - + | - + | + | + | + | + | + | + | + | + | + - | + + | + | + | + | + | + | + | + | + | + | + | 49 |
| Adenoma | | | | | | | | | | | | | | | | | | | | | | | | | 1 |
| Adrenal medulla | + | - + | - + | + | + | + | + | + | + | + | + | + | + - | + + | + | + | + | + | + | + | + | + | + | + | 49 |
| Pheochromocytoma benign | | | | | | | | | | | | | | | | | | | | | | | | | 1 |
| Islets, pancreatic | + | - + | - + | + | + | + | + | + | + | + | + | | + - | + + | + | + | + | + | + | + | + | + | + | + | 49 |
| Adenoma | | | | | | | | | | | | | X | | | | | | | | | | | | 1 |
| Parathyroid gland | + | - + | - + | - + | + | M | + | + | + | + | + | + | + - | + + | + | + | + | + | + | + | + | + | + | + | 47 |
| Pituitary gland | + | - + | - + | | | | | + | | + | | | + - | | | | + | | + | + | + | + | + | | 49 |
| Pars distalis, adenoma | Х | () | | | | X | | | X | | | | X X | | | | | | | | | | | | 39 |
| Thyroid gland | + | - + | - + | - + | - + | | | + | + | + | + | + | | | + | + | + | + | + | + | + | + | | + | 49 |
| C-cell, adenoma | | | | | | X | | | | | | | 7 | (| | | | | | | | | X | | 6 |
| Follicular cell, adenoma | | | | | | | | | | | | | | | | | | | | | | | | | 1 |
| General Body System | | | | | | | | | | | | | | | | | | | | | | | | | |
| None | | | | | | | | | | | | | | | | | | | | | | | | | |
| Genital System | | | | | | | | | | | | | | | | | | | | | | | | | |
| Clitoral gland | ı | /I | - + | | - + | | _ | | _ | _ | _ | _ | _ | | | _ | _ | _ | _ | _ | | | | _ | 48 |
| Adenoma | 10 | 1 7 | 7 | _ | X | | X | - | - | 7- | т. | т' | 7 | ζ + | X | т | - | 7 | 7 | - | - | - | - | - | 7 |
| Carcinoma | | | | | /\ | • | /1 | | | | | | 1 | • | /1 | | | | | | | | X | | 3 |
| Ovary | _ | | | | | . + | + | + | + | + | + | + | + - | ⊢ → | . + | + | + | + | + | + | + | + | | + | 49 |
| Bilateral, granulosa-theca tumor, benign | 7 | 7 | -7 | -T | - | 7' | т | г | - | - | 1" | | ' ' | т. | 7 | Т | - | r | - | r | - | г | | r | 1 |
| Uterus | + | - + | - + | - + | - + | + | + | + | + | + | + | + | + - | + + | + | + | + | + | + | + | + | + | + | + | 49 |
| Polyp stromal | , | Σ | | | | ' | | | | | • | X | • | ' | | | | X | • | • | | | | • | 7 |
| Sarcoma stromal | | - 2 | - | | | | | | | | | 4 % | | | | | | . 1 | | | | | | | 2 |
| | | | | | | | | | | | | | | | | | | | | | | | | | ~ |

 $\begin{tabular}{ll} TABLE~B2\\ Individual~Animal~Tumor~Pathology~of~Female~Rats~in~the~2-Year~Inhalation~Study~of~Cobalt~Sulfate~Heptahydrate:\\ 0.3~mg/m^3 \end{tabular}$

| 0.5 mg/m | | | | | | | | | | | | | | | | | | | | | | | | | |
|---|----------------------------|-------------|-----------------|----------------------------|-----------------------|-------------|-------------|-------------|------------------|-------------|-------------|-------------|-----------------------|-------------|--------|---------------|---------------|---------------|-----------------------|---------------|-----------------------|---------------|------------------|----------------------------|---|
| Number of Days on Study | 3 6 2 | 4 2 0 | 4 8 3 | 4 9 1 | 5 1 7 | 5 2 6 | | 5 8 5 | 6 1 0 | 6 1 0 | 6 1 0 | 6 5 2 | 6 7 0 | 6 7 3 | | 6 8 7 | 6 9 4 | 7 0 2 | 7 0 9 | 7 0 9 | 7 1 4 | 7 2 2 | 7 2 8 | 7 3 1 | |
| Carcass ID Number | 3 3 6 | 3 2 7 | 3 1 0 | 3 5 0 | | 1 | | 1 | 3 0 3 | 0 | 1 | 0 | 3 1 5 | 3 0 6 | 4 | 3 3 1 | 3 1 3 | 3 0 8 | 3 2 3 | 3 3 5 | 3 1 9 | 3 3 4 | 4 | 3 0 1 | |
| Hematopoietic System Bone marrow Lymph node Lymph node, bronchial Lymph node, mandibular Lymph node, mesenteric Lymph node, mediastinal Spleen Thymus | + + M M + M | + + | + + + + + + + + | + M + + + + | + M M + + | | | + | M | M | | | + M M + + | | | + + + + + + + | + + + + + + + | + + + + + + + | + M + + + | + + + + + + + | + M + + + | + + + + + + + | M + M + | + M + + A + | I |
| Integumentary System Mammary gland Carcinoma Fibroadenoma Fibroadenoma, multiple Skin Sebaceous gland, adenoma | + | + | + | + | + | + | + X + | + | + X + | + X + | + X + | + X + | + | + X + | + | + | + | + | + X X + | + | + | + | + | + X + | |
| Musculoskeletal System Bone | + | + | + | + | + | + | + | + | + | + | + | + | + | + | + | + | + | + | + | + | + | + | + | + | |
| Nervous System Brain Astrocytoma malignant | + | + | + | + | + | + | + | + | + | + | + | + | + | + | + | + | + | + | + | + | + | + | + | + | |
| Respiratory System Larynx Lung Alveolar/bronchiolar adenoma Alveolar/bronchiolar carcinoma | + | + | + | + | + | +++ | + | + | + | + | + | + | + | + | + | + | +++ | +++ | +++ | +++ | + + X | + | + | + | |
| Mesothelioma malignant, metastatic, pleura Sarcoma, metastatic, uncertain primary site Nose Pleura Trachea | + | + | + | + | + | + | + | + | X + + + | + | + | + | + | + | + | + | + | + | + | + | + | + | + | + | |
| Special Senses System Eye Zymbal's gland Carcinoma | | | | + | | | | | + | | + X | | | | | | | | | | | + | | | |
| Urinary System Kidney Mesenchymal tumor benign Urinary bladder | + | + | + | + | + | + | + | + | + | + | + | + | + | + | + | + | + | + | + | + | + | + | + | + | |
| Systemic Lesions Multiple organs Leukemia mononuclear Mesothelioma malignant | + | + | | + X | + | + | + | + X | + X | + X | | + | + | | + X | + | + X | + X | + | + X | + | + X | + | + | |

TABLE B2 Individual Animal Tumor Pathology of Female Rats in the 2-Year Inhalation Study of Cobalt Sulfate Heptahydrate: $0.3~mg/m^3$

| ··· • | | | | | | | | | | | | | | | | | | | | | | | | |
|---|-----------------------------------|--------------------------------|-------------|-------------|---------------|-------------|-------------------|-------------------|-------------------|------------------|-------------|-------------|------------------|-------------|---|-------------------|-------------------|-------------------|-------------------|-----------------|-------------------|---------|------------------|---|
| Number of Days on Study | 7 3 5 | 7 3 5 | 7 3 5 | 7 3 5 | 7 3 5 | 7 3 5 | 7 7 3 3 5 5 | | | 7 3 6 | 7 3 6 | 7 3 6 | 7 3 6 | | | 7 7 3 3 6 6 | | | | | | | 7 3 7 | |
| Carcass ID Number | 3 0 2 | 3 2 4 | 3 2 5 | 2 | 3 3 0 | | 3 3 3 4 8 1 | 4 | 4 | 3 0 9 | 3 1 6 | 2 | 2 | 3 | 3 | 3 3 3 4 9 5 | 1 4 | 4 | 0 | 1 | . 2 | 2 | 3 4 3 | Total Tissues/ Tumors |
| Hematopoietic System Bone marrow Lymph node Lymph node, bronchial Lymph node, mandibular Lymph node, mesenteric Lymph node, mediastinal Spleen Thymus | + M. N. + + + + | + I M I + + M + | + | | + + + + + + + | ++ | + - M - + - | + + + + + + | - + - + - + | + + M + | + | + + + | + + M + | + | + | + - + - + - | M - + - + - | + + + + + + | - + - + - + | | | + | M + + M | 49 3 30 40 49 38 48 45 |
| Integumentary System Mammary gland Carcinoma Fibroadenoma Fibroadenoma, multiple Skin Sebaceous gland, adenoma | + X | + | + X + | + X | + X + | | + - X + - | + + | - + | + | + | + X + | + | + X + | + X + · | + - | + - X 2 + - | + + { + + | - + | - + X - + | - + (X - + | + + X X | X | 49 2 18 4 49 1 |
| Musculoskeletal System Bone | + | + | + | + | + | + | + - | + + | - + | + | + | + | + | + | + | + - | + - | + + | - + | - + | - + | . + | + | 49 |
| Nervous System Brain Astrocytoma malignant | + X | | + | + | + | + | + - | + + | + | + | + | + | + | + | + | + - | + - | ⊢ - | - + | - + | - + | + | + | 49 1 |
| Respiratory System Larynx Lung Alveolar/bronchiolar adenoma Alveolar/bronchiolar carcinoma Mesothelioma malignant, metastatic, pleura | + | + | + | + + X | +++ | +++ | + -+ | + + | - + | + | + + | + + | + | +++ | + - | + - | + - | + + + + > | - + - + | - + | - + | + | + | 49 49 1 2 1 |
| Sarcoma, metastatic, uncertain primary site Nose Pleura Frachea | + | + | + | + | + | + | + - | + + | + | + | + | X + + | + | + | + - | + - | + - | + + | - + | - + | - + | + | + | 49 1 49 |
| Special Senses System Zye Zymbal's gland Carcinoma | | | | | | | - | + | | | | | | + | | | | | | | | | | 5 1 1 |
| Urinary System Kidney Mesenchymal tumor benign Urinary bladder | + | + | + | + | + | + X + | + - | + + | + | + | + | + | + | + | + + | + - | + - | + + | - + | - + | - + | + | + | 49 1 49 |
| Systemic Lesions Multiple organs Leukemia mononuclear Mesothelioma malignant | + | + | + X | | + | + | + - | + + | + | + | + | + X | + | + | + : | + - X | + - | ⊦ | - + (| - + | - + | + | + X | 49 16 1 |

TABLE B2 Individual Animal Tumor Pathology of Female Rats in the 2-Year Inhalation Study of Cobalt Sulfate Heptahydrate: $1.0\ mg/m^3$

| 110 mg/m | | | | | | | | | | | | | | | | | | | | | | | | | |
|---|--------|---|-----|--------|----------|----------|------------|------------|---|--------|--------|--------|-----|---|----|---|--------|-----|----------|-----|-----|-----|----------|--------|---|
| Number of Days on Study | 3 5 | 5 | 5 2 | 5 4 | 6 | 9 | 6 6 | 1 | 3 | 6 5 | 6 5 | 6 8 | 6 9 | 9 | 9 | 0 | 7 2 | 7 2 | 7 2 | 7 2 | 7 2 | 7 2 | 7 3 | 7 3 | |
| | 5 | 0 | 6 | 1 | 8 | 6 | 0 3 | 9 | 2 | 2 | 9 | 5 | 2 | 4 | 5 | 9 | 2 | 2 | 2 | 3 | 7 | 9 | 2 | 5 | |
| | 5 | 5 | 5 | 5 | 5 | 5 | 5 5 | 5 | 5 | 5 | 5 | 5 | 5 | 5 | 5 | 5 | 5 | 5 | 5 | 5 | 5 | 5 | 5 | 5 | |
| Carcass ID Number | 2 | 4 | 3 | 2 | 1 | 1 | 2 4 | | 0 | 3 | 2 | 1 | 1 | 0 | 0 | 4 | 2 | 2 | 3 | 3 | 4 | 3 | 3 | 0 | |
| | 5 | 6 | 0 | 7 | 4 | | 6 8 | | | 1 | 3 | | | | | | | 8 | 6 | 9 | 0 | | 5 | | |
| A12 | | | | | | | | | | | | | | | | | | | | | | | | | |
| Alimentary System | | | | | | | | | | | | | | | | | | | | | | | | | |
| Esophagus | + | + | + | + | + | + | + + | - + | + | + | + | + | + | + | + | + | + | + | + | + | + | + | + | + | |
| Intestine large, colon | + | + | + | + | + | + | + A | . + | + | + | + | + | + | + | + | + | A | + | + | + | + | + | + | + | |
| Intestine large, rectum | + | + | + | + | + | + | + P | 1 + | + | + | + ^ | + | + | + | + | + | + ^ | + | + | + | + | + | + | + | |
| Intestine large, cecum Intestine small, duodenum | + | + | + | + | + | + | + P | . + | + | + | A | + | + | + | + | + | A | + | + | + | + | + | + | + | |
| | + | + | + | + | + | + | + A | \ + \ + | + | | A A | + | + | + | + | + | Α | + | + | + | + | + | + | + | |
| Intestine small, jejunum Intestine small, ileum | + | + | + | + | + | + | + <i>P</i> | 1 + | + | + | A | + | + | + | + | + | Α. | + | + | + | + | + | + | + | |
| Liver | | | | | | _ | T F | . + | + | + | + | + | + | + | + | + | л + | _ | _ | | | | | | |
| Hemangiosarcoma | + | + | + | + | + | + | + + | - + | + | + | + | + | + | + | + | + | + | + | + | + | + | + | + | + | |
| Histiocytic sarcoma | | | | | | | | | | | | | | | | | | | | | | | | | |
| Dhoobramacutama malignant matastatic | | | | | | | | | | | | | | | | | | | | | | | | | |
| Pheochromocytoma malignant, metastatic, adrenal medulla | | | | | | | | | | | | X | | | | | | | | | | | | | |
| Mesentery | | | | | | | | | | + | | Λ | | | | | | | | | | | | _ | |
| Pancreas | | | | | | | | | | + | | | | | | , | | | , | | | | | + | |
| Salivary glands | + | + | + | + | + | + | + + | - + | + | + | + | + | + | + | + | + | + | + | + | + | + | + | + | + | |
| Stomach, forestomach | | | | | | _ | T T | | | | | | _ | | _ | _ | _ | _ | _ | | | | | | |
| Stomach, glandular | | | | | | _ | - τ · Λ | | | | | | | _ | _ | _ | _ | _ | _ | | | | | | |
| Stomach, glanddal | т | Т | | | т | т | T F | 1 + | | | | | | т | т_ | Т | т | т | | | | | | | |
| Cardiovascular System | | | | | | | | | | | | | | | | | | | | | | | | | |
| Blood vessel | | + | | | | | | | | | | | | | | | | | | | | | | | |
| Heart | + | + | + | + | + | + | + + | - + | + | + | + | + | + | + | + | + | + | + | + | + | + | + | + | + | |
| Schwannoma benign | | | | | | | | | | | | | | | | | | | | | | | | | |
| Endocrine System | | | | | | | | | | | | | | | | | | | | | | | | | - |
| Adrenal cortex | _ | _ | _ | _ | _ | _ | | | _ | _ | _ | _ | _ | _ | _ | _ | _ | _ | _ | _ | _ | _ | _ | _ | |
| Adrenal medulla | · | + | _ | · | <u>.</u> | <u>.</u> | + + | | + | + | + | + | + | + | + | + | + | + | <u>.</u> | + | · | + | <u>.</u> | · + | |
| Pheochromocytoma malignant | | | | | - | т. | т т | | - | - | | X | _ | _ | _ | т | _ | - | _ | - | | | - | | |
| Pheochromocytoma benign | | | | | | | | | | | | 21 | | X | | | | | X | | | | | | |
| Islets, pancreatic | _ | _ | _ | + | _ | _ | | | _ | _ | + | + | + | | + | + | + | + | | + | _ | + | + | + | |
| Carcinoma | ' | | ' | ' | | ' | | | | | | | | | ' | ' | | | ' | | X | ' | | | |
| Parathyroid gland | + | + | + | + | + | + | + + | - + | + | M | + | + | + | + | + | + | + | + | + | + | | + | M | + | |
| Pituitary gland | + | + | + | + | + | + | + + | - + | | | | | | + | | + | | | | | | | | | |
| Pars distalis, adenoma | | X | | X | • | | | | X | | | | | | | X | | | | | | | | | |
| Thyroid gland | + | + | + | + | + | + | + + | - + | | + | + | | + | | | + | | | | | | | | | |
| C-cell, adenoma | | | | | | | | - | - | | | | | | | · | | | X | | | X | | | |
| C-cell, carcinoma | | | | | | | | | | | | | | | | X | | | | | | | X | | |
| - ID 1 6 . | | | | | | | | | | | | | | | | | | | | | | | | | |
| General Body System | | | | | | | | | | | | | | | | | | | | | | | | | |
| None | | | | | | | | | | | | | | | | | | | | | | | | | |
| Genital System | | _ | _ | _ | _ | | _ | _ | _ | _ | _ | _ | _ | _ | _ | _ | _ | _ | _ | _ | _ | _ | _ | | |
| Clitoral gland | + | + | + | + | + | + | + N | A + | + | + | + | + | + | + | + | + | + | + | + | M | + | + | + | + | |
| Adenoma | | · | • | • | • | • | | | | | | | | | • | • | | - | | | X | • | X | | |
| Carcinoma | | | | | | | | | | | | | | X | | | | | | | X | | | | |
| Bilateral, adenoma | | | | | | | | | | | | | | | | | | | | | | | | | |
| Ovary | + | + | + | + | + | + | + + | + | + | + | + | + | + | + | + | + | + | + | + | + | + | + | + | + | |
| Uterus | + | + | + | + | + | + | + + | - + | + | + | + | + | + | + | + | + | + | + | + | + | + | + | + | + | |
| Polyp stromal | | | | | | | ΧX | ζ. | | | X | | | | | | | | | | | | | | |
| Polyp stromal, multiple | | | | | | | | | | | - | | | | | | | | | | | | | | |
| VI , I | | | | | | | | | | | | | | | | | | | | | | | | | |

TABLE B2
Individual Animal Tumor Pathology of Female Rats in the 2-Year Inhalation Study of Cobalt Sulfate Heptahydrate: 1.0 mg/m³

| Number of Days on Study | 7 3 | 7 3 | 7 3 | 7 3 | 7 | 7 3 | 7 3 | 7 3 | 7 7 3 3 | 7 | 7 3 | 7 | 7 | 7 3 | 7 3 | |
|---|--------|--------|--------|--------|--------|--------|-----|-----|------------|-----|--------|--------|--------|--------|--------|--------|--------|--------|--------|--------|--------|---|--------|--------|--------------------|
| | 5 | 5 | 5 | 5 | 6 | | | | 6 6 | | 6 | 6 | 6 | | | | | 7 | 7 | 7 | 7 | 7 | 7 | 7 | |
| | 5 | 5 | 5 | 5 | 5 | 5 | 5 | | 5 5 | 5 | 5 | 5 | 5 | 5 | 5 | 5 | 5 | 5 | 5 | 5 | 5 | 5 | 5 | 5 | Total |
| Carcass ID Number | 1 1 | 1 7 | 4 9 | 5 0 | 0 4 | | | | 2 2 4 9 | | | 3 8 | 4 2 | 4 3 | | | | | 1 0 | 1 6 | 2 0 | 2 | 3 4 | 4 5 | Tissues/ Tumors |
| Alimentary System | | | | | | | | | | | | | | | | | | | | | | | | | |
| Esophagus | + | + | + | + | + | + | + | + - | + + | - + | + | + | + | + | + | + | + | + | + | + | + | + | + | + | 50 |
| Intestine large, colon | + | + | + | + | + | + | + | + - | + + | - + | + | + | + | + | + | + | + | + | + | + | + | + | + | + | 48 |
| Intestine large, rectum | + | + | + | + | + | + | + | + - | + + | - + | + | + | + | + | + | + | + | + | + | + | + | + | + | + | 49 |
| Intestine large, cecum | + | + | + | + | + | + | + | + - | + + | - + | + | + | + | + | + | + | + | + | + | + | + | + | + | + | 47 |
| Intestine small, duodenum | + | + | + | + | + | + | + | + . | + + | + | + | + | + | + | + | + | + | + | + | + | + | + | + | + | 48 |
| Intestine small, jejunum | + | + | + | + | + | + | + | + . | + + | + | + | + | + | + | + | + | + | + | + | + | + | + | + | + | 47 |
| Intestine small, ileum | + | + | + | + | + | + | + | + . | + + | + | + | + | + | + | + | + | + | + | + | + | + | + | + | + | 47 |
| Liver | + | + | + | + | + | + | + | + - | + + | + | + | + | + | + | + | + | + | + | + | + | + | + | + | + | 50 |
| Hemangiosarcoma | | | X | | | | | | | | | | | | | | | | | | | | | | 1 |
| Histiocytic sarcoma | | | | | | | | | > | (| | | | | | | | | | | | | | | 1 |
| Pheochromocytoma malignant, metastatic, adrenal medulla | | | | | | | | | | | | | | | | | | | | | | | | | 1 |
| Mesentery | + | | | | | | | + | | | | | | | + | | | | | | | + | | | 6 |
| Pancreas | + | + | + | + | + | + | + | + . | + + | + | + | + | + | + | + | + | + | + | + | + | + | + | + | + | 50 |
| Salivary glands | + | + | + | + | + | + | + | + . | + + | + | + | + | + | + | + | + | + | + | + | + | + | + | + | + | 50 |
| Stomach, forestomach | + | + | + | + | + | + | + | + . | + + | + | + | + | + | + | + | + | + | + | + | + | + | + | + | + | 50 |
| Stomach, glandular | + | + | + | + | + | + | + | + . | + + | - + | + | + | + | + | + | + | + | + | + | + | + | + | + | + | 49 |
| Cardiovascular System | | | | | | | | | | | | | | | | | | | | | | | | | |
| Blood vessel | | | | | | | | | | | | | | | | | | | | | | | | | 1 |
| Heart | + | + | + | + | + | + | + | + - | + + | - + | + | + | + | + | + | + | + | + | + | + | + | + | + | + | 50 |
| Schwannoma benign | | | | | | | X | | | | | | | | | | | | | | | X | | | 2 |
| Endocrine System | | | | | | | | | | | | | | | | | | | | | | | | | |
| Adrenal cortex | + | + | + | + | + | + | + | + . | + + | - + | + | + | + | + | + | + | + | + | + | + | + | + | + | + | 50 |
| Adrenal medulla | + | + | + | + | + | + | + | + . | + + | + | + | + | + | + | + | + | + | + | + | + | + | + | + | + | 50 |
| Pheochromocytoma malignant | | | | | | | | | | | | | | | | | | | | | | | | | 1 |
| Pheochromocytoma benign | | | X | | | | | | | | | | | | | | | | | | | | | | 3 |
| Islets, pancreatic | + | + | + | + | + | + | + | + . | + + | + | + | + | + | + | + | + | + | + | + | + | + | + | + | + | 50 |
| Carcinoma | | | | | | | | | | | | | | | | | | | | | | | | | 1 |
| Parathyroid gland | + | + | + | + | + | + | + | + . | + + | + | + | + | + | + | + | + | + | + | + | + | + | + | + | + | 48 |
| Pituitary gland | + | + | + | + | + | | | | + + | + | | + | + | | | | | + | + | + | + | + | + | + | 50 |
| Pars distalis, adenoma | X | X | X | X | X | | | | ΧУ | | | | | X | | | | | | | | | X | | 38 |
| Thyroid gland | + | + | + | + | + | | + | + . | + + | - + | + | + | + | + | + | | | | + | + | + | + | + | + | 50 |
| C-cell, adenoma | | | X | | | X | | | | | | | | | | | X | | X | | | X | | | 7 |
| C-cell, carcinoma | | | | | | | | | | | | | | | | | | | | | | | | | 2 |
| General Body System | | | | | | | | | | | | | | | | | | | | | | | | | |
| None | | | | | | | | | | | | | | | | | | | | | | | | | |
| Genital System | | | | | | | | | | | | | | | | | | | | | | | | | |
| Clitoral gland | + | + | + | + | + | + | + | + . | + + | + | + | + | + | + | + | + | + | + | + | + | + | + | + | + | 48 |
| Adenoma | | | | | | | | | | | X | | | | | | | | | | | | | | 3 |
| Carcinoma | | | | X | | | | | | | | | | | | | | | | | X | | | | 4 |
| Bilateral, adenoma | | | | | | | X | | X | | | | | | | | | | | | | | | | 2 |
| Ovary | + | + | + | + | + | + | + | + - | + + | - + | + | + | + | + | + | + | + | + | + | + | + | + | + | + | 50 |
| Uterus | + | + | + | + | + | + | + | + . | + + | + | + | + | + | + | + | + | + | + | + | + | + | + | + | + | 50 |
| Dolom atnoned | | | | | | | X | | X X | 7 | X | X | | X | | | | | | | | X | | | 10 |
| Polyp stromal Polyp stromal, multiple | | | | | X | | | | | • | 21 | | | | | | | | | | | | | | 1 |

TABLE B2 Individual Animal Tumor Pathology of Female Rats in the 2-Year Inhalation Study of Cobalt Sulfate Heptahydrate: $1.0\ mg/m^3$

| 3 5 5 | 5 1 0 | 5 2 6 | 5 4 1 | 5 6 8 | 5 9 6 | 0 | | | 3 | 5 | 6 5 9 | 6 8 5 | 6 9 2 | 6 9 4 | 6 9 5 | 7 0 9 | 7 2 2 | 7 2 2 | 7 2 2 | 7 2 3 | 7 2 7 | 7 2 9 | 7 3 2 | 7 3 5 | |
|-------------|---|---|---|--|---|---|---|---|---|--|--|--|--|---|---|---|--|--|---|---|---|--|--|---|--|
| 5 2 5 | 5 4 6 | 5 3 0 | 5 2 7 | 5 1 4 | 5 1 9 | 5 2 6 | 5 4 8 | 5 4 7 | 5 0 7 | 5 3 1 | 5 2 3 | 5 1 8 | 5 1 2 | 5 0 8 | 5 0 3 | 5 4 1 | 5 2 1 | 5 2 8 | 5 3 6 | 5 3 9 | 5 4 0 | 5 3 7 | 5 3 5 | 5 0 2 | |
| | | | | | | | | | | | | | | | | | | | | | | | | | |
| + | + | + | + | + | + | + | + | + | + | + | + | + | + | + | + | + | + | + | + | + | + | + | + | + | |
| + | М | + | + | + | + | + | + | | + | М | + | + | + | + | + | | + | + | + | M | M | + | M | + | |
| + | M | + | + | + | + | + | + | + | + | + | + | + | + | + | + | + | + | + | + | + | + | + | + | + | |
| + | + | + | + | + | + | + | + | + | + | + | + | + | + | + | + | + | + | + | + | + | + | + | + | + | |
| + | + | + | + | + | + | + | M | + | + | + | + | + | + | + | + | + | + | + | + | + | + | + | + | M | |
| + | + | + | + | + | + | + | + | ₊ | + | + | + | + | + | + | + | ₊ | ₊ | + | + | + | + | + | + | + | |
| | | | | | | | | | | | | | | | | | | | | | | | | | |
| + | + | + | + | + | + | + | + | + | + | + | + | + | + | + | + | + | + | + | + | + | + | + | + | + | |
| | | | | | | | | | | | | | | | X | | | X | | X | | | | | |
| | X | | | X | | | X | 17 | | | 3.7 | | | | | | | X | X | | 17 | | | | |
| _ | | | _ | _ | _ | _ | | | _ | _ | | | | _ | _ | _ | _ | | _ | _ | | | | | |
| | Т | _ | _ | X | _ | _ | _ | _ | _ | _ | _ | _ | _ | _ | _ | _ | _ | _ | _ | _ | _ | т | _ | Т | |
| | | | | | | | | | | | | | | | | | | | | | | | | | |
| + | + | + | + | + | + | + | + | + | + | + | + | + | + | + | + | + | + | + | + | + | + | + | + | + | |
| + | | | | | | | | | | | | | | | | | | | | | | | | | |
| X | | | | | | | | | | | | | | | | | | | | | | | | | |
| | | | | | | | | | | | | | | | | | | | | | | | | | |
| + | + | + | + | + | + | + | + | + | + | + | + | + | + | + | + | + | + | + | + | + | + | + | + | + | |
| | | | | | | | | | | | | | | | | | | | | X | | | | | |
| | | | | | | | | | | | | | | | | | | | | | | | | | |
| + | + | + | + | + | + | + | + | + | + | + | + | + | + | + | + | + | + | + | + | + | + | + | + | + | |
| + | + | + | + | + | + | + | + | + | + | + | + | + | | + | + | + | + | + | + | + | + | + | + | + | |
| | | | | | | | | | | | | | 21 | | | | | | | | | | | | |
| | | | | | | | | | | | | | | X | | X | | | | | | | | | |
| | | | | | | | | | | | | 37 | | | | | | | | | | | | | |
| | | | | | | | | | | | | Х | | | | | | | | | | | | | |
| + | + | + | + | + | + | + | + | + | + | + | + | + | + | + | + | + | + | + | + | + | + | + | + | + | |
| + | + | + | + | + | + | + | + | + | + | + | + | + | + | + | + | + | + | + | + | + | + | + | + | + | |
| | | | | | | | | | | | | | | | | | | | | | | | | | |
| | | | | | | | | | | | | | + | | | | | | | | | | | | |
| | | | | | | | | | | | | | | | | | | | | | + | | | | |
| | | | | | | | | | | | | | | | | | | | | | X | | | | |
| | | | | | | | | | | | | | | | | | | | | | | | | | |
| + | + | + | + | + | + | + | + | + | + | + | + | + | + | + | + | + | + | + | + | + | + | + | + | + | |
| + | + | + | + | + | + | + | + | + | + | + | + | + | + | + | + | + | + | + | + | + | + | + | + | + | |
| | | | | | | | | | | | | | | | | | | | | | | | | | |
| + | + | + | + | + | + | + | + | + | + | + | + | + | + | + | + | + | + | + | + | + | + | + | + | + | |
| | | Y | | | Y | Y | | Y | | y | | | Y | Y | | Y | Y | Y | Y | | | | Y | | |
| | | Л | | | 1 | /1 | | 1 | | Λ | | | Λ | 1 | | Λ. | Λ | Λ | Λ | | | | Л | | |
| | 5 5 5 2 5 5 + + + + + + + + + + + + + + | 5 1 5 0 5 5 2 4 5 6 6 + + + M + M + + + + + + + + + + + + | 5 1 2 5 0 6 6 5 5 5 5 2 4 3 5 6 0 0 + + + + + + + + + + + + + + + + + | 5 1 2 4 5 0 6 1 5 5 5 5 2 4 3 2 5 6 0 7 + + + + + + M + + + + + + + + + + + + + + + + + + X + + + + + + | 5 1 2 4 6 5 0 6 1 8 8 5 5 5 5 5 5 5 5 2 4 3 2 1 5 6 0 7 4 4 4 4 4 4 4 4 4 4 4 4 4 4 4 4 4 4 | 5 1 2 4 6 9 5 0 6 1 8 6 5 5 5 5 5 5 5 2 4 3 2 1 1 5 6 0 7 4 9 + + + + + + + + M + + + + + + + + + + + + + + | 5 1 2 4 6 9 0 5 0 6 1 8 6 0 5 5 5 5 5 5 5 5 2 4 3 2 1 1 2 5 6 0 7 4 9 6 + + + + + + + + + + M + + + + + + + + + + | 5 1 2 4 6 9 0 0 0 5 0 6 1 8 6 0 3 3 5 5 5 5 5 5 5 5 5 5 5 5 5 5 5 5 5 | 5 1 2 4 6 9 0 0 1 1 5 0 6 1 8 6 0 3 9 9 6 8 7 8 5 5 5 5 5 5 5 5 5 5 5 5 5 5 5 5 5 | 5 1 2 4 6 9 0 0 1 3 3 9 2 5 5 5 5 5 5 5 5 5 5 5 5 5 5 5 5 5 5 | 5 1 2 4 6 9 0 0 1 3 5 5 0 6 1 8 6 0 3 9 2 2 5 6 0 7 4 9 6 8 7 7 1 1 2 4 4 0 3 3 2 2 2 2 3 2 <td< td=""><td>5 1 2 4 6 9 0 0 1 3 5 <td< td=""><td>5 1 2 4 6 9 0 0 1 3 5 5 8 5 0 3 9 2 2 9 5 5 6 0 7 7 1 3 8 5 0 0 7 4 9 6 8 7 7 1 3 8 5 <td< td=""><td>5 1 2 4 6 9 0 0 1 3 5 5 8 9 5 2 9 5 2 9 5 2 9 5 2 9 5 2 9 5 2 9 5 2 9 5 2 9 5 2 9 5 2 1 1 2 4 4 0 3 2 1 1 2 4 4 0 3 2 1 1 2 4 4 0 3 2 1 1 2 4 4 0 3 2 1 1 2 4 4 0 3 2 1 1 2 4 4 0 3 2 1 1 1 4 4 4 0 3 2 1 1 1 4 4 4 4</td><td>5 1 2 4 6 9 0 0 1 3 5 5 8 9 9 5 2 4 5 6</td><td>5 1 2 4 6 9 0 0 1 3 5 5 8 9 9 9 5 0 6 1 8 6 0 3 9 2 2 9 5 2 4 5 5</td><td>5 1 2 4 6 9 0 0 1 3 5 5 8 9 9 9 9 0 0 5 0 6 1 8 6 0 3 9 2 2 2 9 5 2 4 5 9 5 5 5 5 5 5 5 5 5 5 5 5 5 5 5 5 5</td><td>5 1 2 4 6 9 0 0 1 3 5 5 8 9 9 9 9 0 2 5 0 6 1 8 6 0 3 9 2 2 9 5 5 2 4 5 9 2 5 5 5 5 5 5 5 5 5 5 5 5 5 5 5 5 5 5</td><td>5 1 2 4 6 9 0 0 1 1 3 5 5 8 9 9 9 9 0 2 2 2 5 0 6 1 8 6 0 3 9 2 2 9 5 5 2 4 5 9 2 2 2 5 5 0 6 1 8 6 0 3 9 2 2 2 9 5 5 2 4 5 9 2 2 2 5 5 5 5 5 5 5 5 5 5 5 5 5 5 5</td><td>5 1 2 4 6 9 0 0 1 3 5 5 8 9 9 9 0 2 2 2 2 2 5 0 6 1 8 6 0 3 9 2 2 9 5 2 4 5 9 2 2 2 2 2 2 5 5 0 6 1 8 6 0 3 9 2 2 2 9 5 5 2 4 5 9 2 2 2 2 2 2 5 5 5 5 5 5 5 5 5 5 5 5</td><td>5 1 2 4 6 9 0 0 1 3 5 5 8 9 9 9 0 2 2 2 2 3 5 5 6 1 8 6 0 3 9 2 2 9 5 2 4 5 9 2 2 2 3 5 5 5 5 5 5 5 5 5 5 5 5 5 5 5 5 5 5</td><td>5 1 2 4 6 9 0 0 1 3 5 5 8 9 9 9 0 2 2 2 2 3 7 5 5 5 5 5 5 5 5 5 5 5 5 5 5 5 5 5 5</td><td>5 1 2 4 6 9 0 0 1 3 5 5 8 9 9 9 0 2 2 2 2 2 3 7 9 5 5 5 5 5 5 5 5 5 5 5 5 5 5 5 5 5 5</td><td>5 1 2 4 6 9 0 0 1 3 5 5 8 9 9 9 0 2 2 2 2 2 2 2 2 3 7 9 2 5 5 6 1 8 6 0 3 9 2 2 9 5 2 4 5 9 2 2 2 2 3 7 9 2 5 5 5 5 5 5 5 5 5 5 5 5 5 5 5 5 5 5</td><td>5 1 2 4 6 9 0 0 1 3 5 5 8 9 9 9 0 2 2 2 2 2 2 3 7 9 2 5 5 5 5 5 5 5 5 5 5 5 5 5 5 5 5 5 5</td></td<></td></td<></td></td<> | 5 1 2 4 6 9 0 0 1 3 5 <td< td=""><td>5 1 2 4 6 9 0 0 1 3 5 5 8 5 0 3 9 2 2 9 5 5 6 0 7 7 1 3 8 5 0 0 7 4 9 6 8 7 7 1 3 8 5 <td< td=""><td>5 1 2 4 6 9 0 0 1 3 5 5 8 9 5 2 9 5 2 9 5 2 9 5 2 9 5 2 9 5 2 9 5 2 9 5 2 9 5 2 9 5 2 1 1 2 4 4 0 3 2 1 1 2 4 4 0 3 2 1 1 2 4 4 0 3 2 1 1 2 4 4 0 3 2 1 1 2 4 4 0 3 2 1 1 2 4 4 0 3 2 1 1 1 4 4 4 0 3 2 1 1 1 4 4 4 4</td><td>5 1 2 4 6 9 0 0 1 3 5 5 8 9 9 5 2 4 5 6</td><td>5 1 2 4 6 9 0 0 1 3 5 5 8 9 9 9 5 0 6 1 8 6 0 3 9 2 2 9 5 2 4 5 5</td><td>5 1 2 4 6 9 0 0 1 3 5 5 8 9 9 9 9 0 0 5 0 6 1 8 6 0 3 9 2 2 2 9 5 2 4 5 9 5 5 5 5 5 5 5 5 5 5 5 5 5 5 5 5 5</td><td>5 1 2 4 6 9 0 0 1 3 5 5 8 9 9 9 9 0 2 5 0 6 1 8 6 0 3 9 2 2 9 5 5 2 4 5 9 2 5 5 5 5 5 5 5 5 5 5 5 5 5 5 5 5 5 5</td><td>5 1 2 4 6 9 0 0 1 1 3 5 5 8 9 9 9 9 0 2 2 2 5 0 6 1 8 6 0 3 9 2 2 9 5 5 2 4 5 9 2 2 2 5 5 0 6 1 8 6 0 3 9 2 2 2 9 5 5 2 4 5 9 2 2 2 5 5 5 5 5 5 5 5 5 5 5 5 5 5 5</td><td>5 1 2 4 6 9 0 0 1 3 5 5 8 9 9 9 0 2 2 2 2 2 5 0 6 1 8 6 0 3 9 2 2 9 5 2 4 5 9 2 2 2 2 2 2 5 5 0 6 1 8 6 0 3 9 2 2 2 9 5 5 2 4 5 9 2 2 2 2 2 2 5 5 5 5 5 5 5 5 5 5 5 5</td><td>5 1 2 4 6 9 0 0 1 3 5 5 8 9 9 9 0 2 2 2 2 3 5 5 6 1 8 6 0 3 9 2 2 9 5 2 4 5 9 2 2 2 3 5 5 5 5 5 5 5 5 5 5 5 5 5 5 5 5 5 5</td><td>5 1 2 4 6 9 0 0 1 3 5 5 8 9 9 9 0 2 2 2 2 3 7 5 5 5 5 5 5 5 5 5 5 5 5 5 5 5 5 5 5</td><td>5 1 2 4 6 9 0 0 1 3 5 5 8 9 9 9 0 2 2 2 2 2 3 7 9 5 5 5 5 5 5 5 5 5 5 5 5 5 5 5 5 5 5</td><td>5 1 2 4 6 9 0 0 1 3 5 5 8 9 9 9 0 2 2 2 2 2 2 2 2 3 7 9 2 5 5 6 1 8 6 0 3 9 2 2 9 5 2 4 5 9 2 2 2 2 3 7 9 2 5 5 5 5 5 5 5 5 5 5 5 5 5 5 5 5 5 5</td><td>5 1 2 4 6 9 0 0 1 3 5 5 8 9 9 9 0 2 2 2 2 2 2 3 7 9 2 5 5 5 5 5 5 5 5 5 5 5 5 5 5 5 5 5 5</td></td<></td></td<> | 5 1 2 4 6 9 0 0 1 3 5 5 8 5 0 3 9 2 2 9 5 5 6 0 7 7 1 3 8 5 0 0 7 4 9 6 8 7 7 1 3 8 5 <td< td=""><td>5 1 2 4 6 9 0 0 1 3 5 5 8 9 5 2 9 5 2 9 5 2 9 5 2 9 5 2 9 5 2 9 5 2 9 5 2 9 5 2 9 5 2 1 1 2 4 4 0 3 2 1 1 2 4 4 0 3 2 1 1 2 4 4 0 3 2 1 1 2 4 4 0 3 2 1 1 2 4 4 0 3 2 1 1 2 4 4 0 3 2 1 1 1 4 4 4 0 3 2 1 1 1 4 4 4 4</td><td>5 1 2 4 6 9 0 0 1 3 5 5 8 9 9 5 2 4 5 6</td><td>5 1 2 4 6 9 0 0 1 3 5 5 8 9 9 9 5 0 6 1 8 6 0 3 9 2 2 9 5 2 4 5 5</td><td>5 1 2 4 6 9 0 0 1 3 5 5 8 9 9 9 9 0 0 5 0 6 1 8 6 0 3 9 2 2 2 9 5 2 4 5 9 5 5 5 5 5 5 5 5 5 5 5 5 5 5 5 5 5</td><td>5 1 2 4 6 9 0 0 1 3 5 5 8 9 9 9 9 0 2 5 0 6 1 8 6 0 3 9 2 2 9 5 5 2 4 5 9 2 5 5 5 5 5 5 5 5 5 5 5 5 5 5 5 5 5 5</td><td>5 1 2 4 6 9 0 0 1 1 3 5 5 8 9 9 9 9 0 2 2 2 5 0 6 1 8 6 0 3 9 2 2 9 5 5 2 4 5 9 2 2 2 5 5 0 6 1 8 6 0 3 9 2 2 2 9 5 5 2 4 5 9 2 2 2 5 5 5 5 5 5 5 5 5 5 5 5 5 5 5</td><td>5 1 2 4 6 9 0 0 1 3 5 5 8 9 9 9 0 2 2 2 2 2 5 0 6 1 8 6 0 3 9 2 2 9 5 2 4 5 9 2 2 2 2 2 2 5 5 0 6 1 8 6 0 3 9 2 2 2 9 5 5 2 4 5 9 2 2 2 2 2 2 5 5 5 5 5 5 5 5 5 5 5 5</td><td>5 1 2 4 6 9 0 0 1 3 5 5 8 9 9 9 0 2 2 2 2 3 5 5 6 1 8 6 0 3 9 2 2 9 5 2 4 5 9 2 2 2 3 5 5 5 5 5 5 5 5 5 5 5 5 5 5 5 5 5 5</td><td>5 1 2 4 6 9 0 0 1 3 5 5 8 9 9 9 0 2 2 2 2 3 7 5 5 5 5 5 5 5 5 5 5 5 5 5 5 5 5 5 5</td><td>5 1 2 4 6 9 0 0 1 3 5 5 8 9 9 9 0 2 2 2 2 2 3 7 9 5 5 5 5 5 5 5 5 5 5 5 5 5 5 5 5 5 5</td><td>5 1 2 4 6 9 0 0 1 3 5 5 8 9 9 9 0 2 2 2 2 2 2 2 2 3 7 9 2 5 5 6 1 8 6 0 3 9 2 2 9 5 2 4 5 9 2 2 2 2 3 7 9 2 5 5 5 5 5 5 5 5 5 5 5 5 5 5 5 5 5 5</td><td>5 1 2 4 6 9 0 0 1 3 5 5 8 9 9 9 0 2 2 2 2 2 2 3 7 9 2 5 5 5 5 5 5 5 5 5 5 5 5 5 5 5 5 5 5</td></td<> | 5 1 2 4 6 9 0 0 1 3 5 5 8 9 5 2 9 5 2 9 5 2 9 5 2 9 5 2 9 5 2 9 5 2 9 5 2 9 5 2 9 5 2 1 1 2 4 4 0 3 2 1 1 2 4 4 0 3 2 1 1 2 4 4 0 3 2 1 1 2 4 4 0 3 2 1 1 2 4 4 0 3 2 1 1 2 4 4 0 3 2 1 1 1 4 4 4 0 3 2 1 1 1 4 4 4 4 | 5 1 2 4 6 9 0 0 1 3 5 5 8 9 9 5 2 4 5 6 | 5 1 2 4 6 9 0 0 1 3 5 5 8 9 9 9 5 0 6 1 8 6 0 3 9 2 2 9 5 2 4 5 5 | 5 1 2 4 6 9 0 0 1 3 5 5 8 9 9 9 9 0 0 5 0 6 1 8 6 0 3 9 2 2 2 9 5 2 4 5 9 5 5 5 5 5 5 5 5 5 5 5 5 5 5 5 5 5 | 5 1 2 4 6 9 0 0 1 3 5 5 8 9 9 9 9 0 2 5 0 6 1 8 6 0 3 9 2 2 9 5 5 2 4 5 9 2 5 5 5 5 5 5 5 5 5 5 5 5 5 5 5 5 5 5 | 5 1 2 4 6 9 0 0 1 1 3 5 5 8 9 9 9 9 0 2 2 2 5 0 6 1 8 6 0 3 9 2 2 9 5 5 2 4 5 9 2 2 2 5 5 0 6 1 8 6 0 3 9 2 2 2 9 5 5 2 4 5 9 2 2 2 5 5 5 5 5 5 5 5 5 5 5 5 5 5 5 | 5 1 2 4 6 9 0 0 1 3 5 5 8 9 9 9 0 2 2 2 2 2 5 0 6 1 8 6 0 3 9 2 2 9 5 2 4 5 9 2 2 2 2 2 2 5 5 0 6 1 8 6 0 3 9 2 2 2 9 5 5 2 4 5 9 2 2 2 2 2 2 5 5 5 5 5 5 5 5 5 5 5 5 | 5 1 2 4 6 9 0 0 1 3 5 5 8 9 9 9 0 2 2 2 2 3 5 5 6 1 8 6 0 3 9 2 2 9 5 2 4 5 9 2 2 2 3 5 5 5 5 5 5 5 5 5 5 5 5 5 5 5 5 5 5 | 5 1 2 4 6 9 0 0 1 3 5 5 8 9 9 9 0 2 2 2 2 3 7 5 5 5 5 5 5 5 5 5 5 5 5 5 5 5 5 5 5 | 5 1 2 4 6 9 0 0 1 3 5 5 8 9 9 9 0 2 2 2 2 2 3 7 9 5 5 5 5 5 5 5 5 5 5 5 5 5 5 5 5 5 5 | 5 1 2 4 6 9 0 0 1 3 5 5 8 9 9 9 0 2 2 2 2 2 2 2 2 3 7 9 2 5 5 6 1 8 6 0 3 9 2 2 9 5 2 4 5 9 2 2 2 2 3 7 9 2 5 5 5 5 5 5 5 5 5 5 5 5 5 5 5 5 5 5 | 5 1 2 4 6 9 0 0 1 3 5 5 8 9 9 9 0 2 2 2 2 2 2 3 7 9 2 5 5 5 5 5 5 5 5 5 5 5 5 5 5 5 5 5 5 |

TABLE B2
Individual Animal Tumor Pathology of Female Rats in the 2-Year Inhalation Study of Cobalt Sulfate Heptahydrate: 1.0 mg/m³

| 1.0 mg/m | | | | | | | | | | | | | | | | | | | | | | | | | | |
|---|-----------------------|---------------|--------------------------|---------------------|-------------------------|---------------|----------------------------|---------------|-----------------|---------------|----------------------------|---------------|------------------|----------------------------|-------------|---------------|-------------|---------------|---------------|----------------------------|---------------|---------------|---------------|-----------------------|----------------------------|---|
| Number of Days on Study | 7 3 5 | 7 3 5 | 7 3 5 | | 7 3 6 | 7 3 6 | | 7 3 6 | | 7 3 6 | 7 3 6 | 7 3 6 | 7 3 6 | 7 3 6 | 7 3 6 | 7 3 6 | 7 3 7 | 7 3 7 | 7 3 7 | 7 3 7 | 7 3 7 | 7 3 7 | 7 3 7 | 7 3 7 | 7 3 7 | |
| Carcass ID Number | 5 1 1 | 1 | 5 4 9 | 5 | 5 0 4 | 5 0 5 | 1 | 1 | 2 | 5 2 9 | 5 3 2 | 5 3 3 | 5 3 8 | 5 4 2 | 5 4 3 | 5 4 4 | 5 0 1 | 5 0 6 | 5 0 9 | 5 1 0 | 5 1 6 | 5 2 0 | 5 2 2 | 5 3 4 | 5 4 5 | Total Tissues/ Tumors |
| Hematopoietic System Bone marrow Lymph node Lymph node, bronchial Lymph node, mandibular Lymph node, mesenteric Lymph node, mediastinal Spleen Thymus | + + + + + | + + + + + + + | - + - N - + - N | M M - M - + M + - + | + 1 + + + + | + + + + + + + | + + + M + + | + + + + + + + | + + + + + + + + | + + + + + + + | + + + + + M | + + + + + + + | M + M + | + M + + + M | + + + + | + + + + + + + | + + + + + + | + + + + + + + | + + + + + + + | + + + M + + | + + + + + + + | + + + + + + + | + + + + + + + | + M + M + | + M + + + + | 50 3 37 47 50 43 50 45 |
| Integumentary System Mammary gland Carcinoma Fibroadenoma Fibroadenoma, multiple Skin Subcutaneous tissue, fibrosarcoma | + | X + | . + | - + X - + | + | + X + | + | + | + X + | + X + | + X + | | + X + | | + X + | + X + | + | + | + | + | + X + | + X + | + X + | + | + | 50 5 13 7 50 1 |
| Musculoskeletal System Bone Skeletal muscle Rhabdomyosarcoma | + | + | + | - + | + | + | + | + | + | + | + | + | + | + | + | + | + | + | + | + | + | + | + | + | + | 50 1 1 |
| Nervous System Brain Oligodendroglioma benign | + | + | . + | - + | + | + | + | + | + | + | + | + | + | + | + | + | + | + | + | + | + | + | + | + | + | 50 1 |
| Respiratory System Larynx Lung Alveolar/bronchiolar adenoma Alveolar/bronchiolar adenoma, multiple Alveolar/bronchiolar carcinoma | + | + | ++ | - + - + | + + | + | +++ | +++ | + + X | + + X | + | + + X | + + | ++ | + + X | + + X | + + X | +++ | +++ | + + X | | + + X | + + X | | + + | 50 50 9 1 6 |
| Pheochromocytoma malignant, metastatic, adrenal medulla Squamous cell carcinoma Nose Trachea | + | · + | · + | - + | +++ | ++ | ++ | X + + | +++ | +++ | +++ | +++ | +++ | ++ | +++ | +++ | +++ | +++ | +++ | +++ | ++ | +++ | +++ | +++ | +++ | 1 1 50 50 |
| Special Senses System Eye Zymbal's gland Carcinoma | + | | | | | | | | | | + | | | | | | | | | | | | | | | 3 1 1 |
| Urinary System Kidney Urinary bladder | + | ++ | · + | - + | + | ++ | ++ | ++ | +++ | +++ | ++ | ++ | +++ | ++ | ++ | +++ | ++ | ++ | ++ | ++ | +++ | ++ | ++ | ++ | ++ | 50 50 |
| Systemic Lesions Multiple organs Histiocytic sarcoma Leukemia mononuclear | + X | + X X | . + | + + | + | + | + | + | | + X X | + X | + X | + | + | + X | + | + | + | + | + X | + | + | + | + | + | 50 1 19 |

TABLE B2 Individual Animal Tumor Pathology of Female Rats in the 2-Year Inhalation Study of Cobalt Sulfate Heptahydrate: $3.0\ mg/m^3$

| 3.0 mg/m ³ | | | | | | | | | | | | | | | | | | | | | | | | | | |
|---|-------------|-------------|-------------|-------------|-------------|-------------|-------------|-------------|-------------|-------------|-------------|-------------|-------------|-------------|-------------|-------------|-------------|-------------|-------------|-------------|-------------|-------------|-------------|-------------|-------------|--|
| Number of Days on Study | 0 0 6 | 3 8 6 | 4 7 0 | 5 8 5 | 6 1 0 | 6 1 1 | 6 3 2 | 6 4 2 | 6 5 0 | | 6 6 3 | 6 7 3 | 6 7 9 | 6 8 0 | 6 8 6 | 6 9 2 | 6 9 3 | 7 0 9 | 7 0 9 | 7 2 2 | 7 3 5 | 7 3 5 | 7 3 5 | 7 3 5 | 7 3 5 | |
| Carcass ID Number | 7 4 3 | 7 3 0 | 7 4 2 | 7 0 1 | 7 4 9 | 7 2 1 | 7 3 6 | 7 1 7 | 7 0 7 | 7 2 6 | 7 4 7 | 7 3 3 | 7 1 1 | 7 4 4 | 7 0 8 | 7 0 4 | 7 0 9 | 7 1 0 | 7 3 9 | 7 2 9 | 7 1 2 | 7 1 6 | 7 1 8 | 7 1 9 | 2 | |
| Alimentary System | | | | | | | | | | | | | | | | | | | | | | | | | | |
| Esophagus | + | + | + | + | + | + | + | + | + | + | + | + | + | + | + | + | + | + | + | + | + | + | + | + | + | |
| Intestine large, colon | A | + | + | Α | + | + | + | + | + | + | + | + | + | + | + | + | + | + | + | + | + | + | + | + | + | |
| Intestine large, rectum | A | + | + | + | + | + | + | + | + | + | + | + | + | + | + | + | + | + | + | + | + | + | + | + | + | |
| Intestine large, cecum | A | | + | A | + | + | + | A | + | + | + | + | + | + | + | + | + | + | + | + | + | + | + | + | + | |
| Intestine small, duodenum Intestine small, jejunum | A A | | + | Α Δ | + | + | + | + A | + | + | + | + | + | + | + | + | + | + | + | + | + | + | + | + | + | |
| Intestine small, ileum | A | + | + | A | + | + | + | A | + | + | + | + | + | + | + | + | + | + | + | + | + | + | + | + | + | |
| Liver | + | + | + | A | + | + | + | + | + | + | + | + | + | + | + | + | + | + | + | + | + | + | + | + | + | |
| Mesentery | | | | + | + | | | | | | | | + | + | | | | | | | | | + | | | |
| Pancreas | A | + | + | A | + | + | + | + | + | + | + | + | + | + | + | + | + | + | + | + | + | + | + | + | + | |
| Salivary glands | + | + | + | + | + | + | + | + | + | + | + | + | + | + | + | + | + | + | + | + | + | + | + | + | + | |
| Adenoma | | | | | | | | X | | | | | | | | | | | | | | | | | | |
| Sarcoma, metastatic, eye Stomach, forestomach | | | | | | | + | + | + | + | | | | | | | | | | | | | | | | |
| Leiomyoma | _ | _ | | | - | _ | | _ | | _ | _ | - | | _ | _ | _ | | _ | | | | _ | _ | _ | - | |
| Stomach, glandular | A | + | + | Α | + | + | + | + | + | + | + | + | + | + | + | + | + | + | + | + | + | + | + | + | + | |
| Tooth | | | | | | | | | | | | | | | | | | | | | | + | | | | |
| Cardiavasaulan System | | | | | | | | | | | | | | | | | | | | | | | | | | |
| Cardiovascular System Heart | _ | | _ | _ | _ | _ | _ | _ | _ | | _ | _ | _ | _ | _ | _ | _ | _ | _ | _ | | _ | _ | | + | |
| Carcinoma, metastatic, lung | | _ | _ | _ | X | _ | т | _ | _ | _ | _ | _ | _ | _ | _ | _ | _ | _ | | _ | _ | _ | _ | _ | т | |
| Schwannoma benign | | | | | | | | | | | | | | | | | | | | | | | | X | | |
| E-1 | | | | | | | | | | | | | | | | | | | | | | | | | | |
| Endocrine System Adrenal cortex | | | | Α | | + | + | | + | + | + | + | | | | | | | | | | | | | | |
| Adenoma | | _ | _ | А | _ | _ | т | _ | _ | _ | _ | _ | _ | _ | _ | _ | _ | _ | | _ | _ | _ | _ | _ | т | |
| Adrenal medulla | + | + | + | Α | + | + | + | + | + | + | + | + | + | + | + | + | + | + | + | + | + | + | + | + | + | |
| Pheochromocytoma malignant | | | | | | | | | | | X | | | | | | | | | | | | | | | |
| Pheochromocytoma complex | | | | | | | | | | | | | | | | | | | | | | | | | | |
| Pheochromocytoma benign | | | | | | | | | | | | | | | | | | | X | | | | | | X | |
| Bilateral, pheochromocytoma benign | ٨ | | | ۸ | | | | | | | | | | | | | | | | | | | | | | |
| Islets, pancreatic Parathyroid gland | | + | | Α | + | + | + | + M | + | + | + | + | + | + | + | + | + | + | + | + | + | + | + | + | + | |
| Pituitary gland | + | + | | | + | | | + | + | + | + | + | + | + | + | + | + | + | + | + | + | + | + | + | + | |
| Pars distalis, adenoma | | X | | | | | X | | | | | | | | X | | | | | X | | X | X | | | |
| Thyroid gland | + | + | + | Α | + | + | + | Α | + | + | + | + | + | + | + | + | + | + | + | + | + | + | + | + | + | |
| C-cell, adenoma | | | | | | X | | | | | | | | | | | | X | | | | | | | | |
| C-cell, carcinoma | | | | | | | | | | 37 | | | | | X | | | | | | | | | | | |
| Follicular cell, adenoma | | | | | | | | | | X | | | | | | | | | | | | | | | | |
| General Body System None | | | | | | | | | | | | | | | | | | | | | | | | | | |
| Genital System | | | | | | | | | | | | | | | | | | | | | | | | | | |
| Clitoral gland | + | + | + | + | + | + | + | + | + | + | + | + | + | + | + | М | + | + | + | + | + | + | + | + | + | |
| Adenoma | · | • | • | • | • | • | • | | • | | | · | · | X | | | • | • | X | | • | • | • | • | • | |
| Carcinoma | | | | | | | | | | | | | | | | | | | | | | | | | | |
| Ovary | + | + | + | Α | + | + | + | + | + | + | + | + | + | + | | + | + | + | + | + | + | + | + | + | + | |
| Uterus | A | + | + | + | + | + | + | + | + | + | + | + | + | + | + | + | + | + | + | + | + | + | + | + | + | |
| Histiocytic sarcoma | | | | | | | | | | | | | | | X | | | | | | | | | | | |
| Lajamyama | | | | | | | | | | | | | | | | | | | | | | | | | | |
| Leiomyoma Polyp stromal | | | | | | | | | | | | | | | | | | | | | X | X | | | X | |

TABLE B2
Individual Animal Tumor Pathology of Female Rats in the 2-Year Inhalation Study of Cobalt Sulfate Heptahydrate: 3.0 mg/m³

| 3.0 mg/m ³ | | | | | | | | | | | | | | | | | | | | | | | | | | |
|---|-------------|-------------|-------------|-------------|-------------|-------------|-------------|-------------|-------------|-------------|-------------|-------------|-------------|-------------|-------------|-------------|-------------|-------------|-------------|-------------|-------------|-------------|-------------|-------------|-------------|-----------------------------|
| Number of Days on Study | 7 3 5 | 7 3 5 | 7 3 6 | 7 3 7 | |
| Carcass ID Number | 7 3 5 | 7 3 8 | 7 0 2 | 7 0 3 | 7 0 5 | 7 0 6 | 7 1 5 | 7 2 0 | 7 2 3 | 7 2 4 | 7 2 5 | 7 3 1 | 7 3 2 | 7 4 5 | 7 4 6 | 7 5 0 | 7 1 3 | 7 1 4 | 7 2 2 | 7 2 7 | 7 3 4 | 7 3 7 | 7 4 0 | 7 4 1 | 4 | Total Tissues/ Tumors |
| Alimentary System | | | | | | | | | | | | | | | | | | | | | | | | | | |
| Esophagus | + | + | + | + | + | + | + | + | + | + | + | + | + | + | + | + | + | + | + | + | + | + | + | + | + | 50 |
| Intestine large, colon | + | + | + | + | + | + | + | + | + | + | + | + | + | + | + | + | + | + | + | + | + | + | + | + | + | 48 |
| Intestine large, rectum | + | + | + | + | + | + | + | + | + | + | + | + | + | + | + | + | + | + | + | + | + | + | + | + | + | 49 |
| Intestine large, cecum | + | + | + | + | + | + | + | + | + | + | + | + | + | + | + | + | + | + | + | + | + | + | + | + | + | 47 |
| Intestine small, duodenum | + | + | + | + | + | + | + | + | + | + | + | + | + | + | + | + | + | + | + | + | + | + | + | + | + | 48 |
| Intestine small, jejunum | + | + | + | + | + | + | + | + | + | + | + | + | + | + | + | + | + | + | + | + | + | + | + | + | + | 47 |
| Intestine small, ileum | + | + | + | + | + | + | + | + | + | + | + | + | + | + | + | + | + | + | + | + | + | + | + | + | + | 47 |
| Liver | + | + | + | + | + | + | + | + | + | + | + | + | + | + | + | + | + | + | + | + | + | + | + | + | + | 49 |
| Mesentery | | | | + | | | + | | + | | | | + | | + | | | | | + | | + | | + | | 13 |
| Pancreas | + | + | + | + | + | + | + | + | + | + | + | + | + | + | + | + | + | + | + | + | + | + | + | + | + | 48 |
| Salivary glands | + | + | + | + | + | + | + | + | + | + | + | + | + | + | + | + | + | + | + | + | + | + | + | + | + | 50 |
| Adenoma | | | | | | | | | | | | | | | | | | | | | | | | X | | 1 |
| Sarcoma, metastatic, eye | | | | | | | | | | | | | | | | | | | | | | | | | | 1 |
| Stomach, forestomach | + | + | + | + | + | + | + | + | + | + | + | + | + | + | + | + | + | + | + | + | + | + | + | + | + | 50 |
| Leiomyoma | | | | | | | | | | | | | | | X | | | | | | | | | | | 1 |
| Stomach, glandular | + | + | + | + | + | + | + | + | + | + | + | + | + | + | + | + | + | + | + | + | + | + | + | + | + | 48 |
| Tooth | | | | | | | | | | | | | | | | | | | | | | | | | | 1 |
| Cardiovascular System Heart Carcinoma, metastatic, lung Schwannoma benign | + | + | + | + | + | + | + | + | + | + | + | + | + | + | + | + | + | + | + | + | + | + | + | + | + | 50 1 1 |
| Endocrine System | | | | | | | | | | | | | | | | | | | | | | | | | | |
| Adrenal cortex | + | + | + | + | + | + | + | + | + | + | + | + | + | + | + | + | + | + | + | + | + | + | + | + | + | 49 |
| Adenoma | | X | | | | | | | | | | | | | | | | | | | | | | | | 1 |
| Adrenal medulla | + | + | + | + | + | + | + | + | + | + | + | + | + | + | + | + | + | + | M | + | + | + | + | + | + | 48 |
| Pheochromocytoma malignant | | | | | | | | | | | | | | | | | | | | | | | | | | 1 |
| Pheochromocytoma complex | | | | | | | | | | | | | X | | | | | | | | | | | | | 1 |
| Pheochromocytoma benign | | | | | | X | | X | | | | | | | | | X | | | X | | | X | | | 7 |
| Bilateral, pheochromocytoma benign | | | | | | | | | | | | | | | | | | | | | | X | | | | 1 |
| Islets, pancreatic | + | + | + | + | + | + | + | + | + | + | + | + | + | + | + | + | + | + | + | + | + | + | + | + | + | 48 |
| Parathyroid gland | + | + | + | + | + | + | + | + | + | + | + | + | + | + | + | + | + | + | + | + | + | + | + | + | + | 47 |
| Pituitary gland | + | + | + | + | + | + | + | + | + | + | + | + | + | + | + | + | + | + | + | + | + | + | + | + | + | 49 |
| Pars distalis, adenoma | X | X | | | | X | | X | X | | | | X | | X | | X | | X | X | X | X | | | X | 40 |
| Thyroid gland | + | + | + | + | + | + | + | + | + | + | + | + | + | + | + | + | + | + | + | + | + | + | + | + | + | 48 |
| C-cell, adenoma | | | | | | | | | | | | | X | | | | | | | | | | | | | 3 |
| C-cell, carcinoma | | | | | | X | | | X | | | | | | | | | | | | | | | | | 3 |
| Follicular cell, adenoma | | | | | | | | | | | | | | | | | | | | | | | | | | 1 |
| General Body System None | | | | | | | | | | | | | | | | | | | | | | | | | | |
| Genital System | | | | | | | | | | | | | | | | | | | | | | | | | | |
| | | | | | | | | | | | | | | | | | | | | | | | | | | 40 |
| Clitoral gland Adenoma | + | + | + | + | + | + | + | + | + | + | + | + | + X | + | + | + | + | + | + | + | + | + | + | + | + | 49 3 |
| Carcinoma | | X | | | | | | | | | | | Λ | | v | X | | | | | | | | | | 3 3 |
| | | ^ | | | | | | | | | | | | | | ^ | | | | | | | | | | 3 49 |
| Ovary Uterus | + | + | + | + | + | + | + | + | + | + | + | + | + | + | + | + | + | + | + | + | + | + | + | + | + | 49 49 |
| Histiocytic sarcoma | + | + | + | + | + | + | + | + | + | + | + | + | + | + | + | + | + | + | + | + | + | + | + | + | + | 49 1 |
| Leiomyoma | | | | | | | | | | | | | | | X | | | | | | | | | | | 1 |
| Polyp stromal | | | | | | | | | | | | | | | Λ | | | | | | | X | | | | 4 |
| i diyp sudiliai | | | | | | | | | | | | | | | | | | | | | | Λ | | | | 4 |

TABLE B2 Individual Animal Tumor Pathology of Female Rats in the 2-Year Inhalation Study of Cobalt Sulfate Heptahydrate: $3.0\ mg/m^3$

| 3.0 mg/m ³ | | |
|---|---|--|
| Number of Days on Study | $ \begin{array}{cccccccccccccccccccccccccccccccccccc$ | |
| Carcass ID Number | 7 7 7 7 7 7 7 7 7 7 7 7 7 7 7 7 7 7 7 | |
| Hematopoietic System Bone marrow Lymph node Lymph node, bronchial | + + + + + + + + + + + + + + + + + + + | |
| Lymph node, mandibular Sarcoma, metastatic, eye Sarcoma, metastatic, skin Lymph node, mesenteric | + + + + + + + + + + + + + + + + + + + | |
| Lymph node, mediastinal Spleen Histiocytic sarcoma Thymus | + + + + + + + + + + + + + + + + + + + | |
| Integumentary System Mammary gland Carcinoma | M + + + + + + + + + + + + + + + + + + + | |
| Carcinoma Carcinoma, multiple Fibroadenoma, multiple Skin | X | |
| Basal cell adenoma Sebaceous gland, adenoma Subcutaneous tissue, fibroma Subcutaneous tissue, sarcoma | + + + + + + + + + + + + + + + + + + + | |
| Musculoskeletal System Bone Sarcoma, metastatic, eye Skeletal muscle Carcinoma, metastatic, lung | + + + + + + + + + + + + + + + + + + + | |
| Nervous System Brain Astrocytoma benign | + + + + + + + + + + + + + + + + + + + | |
| Respiratory System Larynx Lung Alveolar/bronchiolar adenoma Alveolar/bronchiolar adenoma, multiple | + + + + + + + + + + + + + + + + + + + | |
| Alveolar/bronchiolar carcinoma Histiocytic sarcoma Sarcoma, metastatic, eye Sarcoma, metastatic, skin Squamous cell carcinoma Mediastinum, alveolar/bronchiolar | X X X X X X X X X X X X X X X X X X X | |
| carcinoma, metastatic, lung Nose Trachea | X + + + + + + + + + + + + + + + + + + + | |
| Special Senses System Eye Sarcoma Lacrimal gland | + | |

TABLE B2
Individual Animal Tumor Pathology of Female Rats in the 2-Year Inhalation Study of Cobalt Sulfate Heptahydrate: 3.0 mg/m³

| 0.0 mg/m | | | | | | | | | | | | | | | | | | | | | | | | | | |
|---|-------------|-------------|-------------|-------------|-------------|-------------|-------------|-------------------|-------------|-------------|-------------|-------------|-------------|-------------|-------------|-------------|-------------|-------------|-------------|-------------|-------------|-------------|-------------|-------------|-------------|-----------------------------|
| Number of Days on Study | 7 3 5 | 7 3 5 | 7 3 6 | 7 3 6 | 7 3 6 | 7 3 6 | 7 3 6 | 7 3 6 | 7 3 6 | 7 3 6 | 7 3 6 | 7 3 6 | 7 3 6 | 7 3 6 | 7 3 6 | 7 3 6 | 7 3 7 | |
| Carcass ID Number | 7 3 5 | 7 3 8 | 7 0 2 | 7 0 3 | 7 0 5 | 7 0 6 | 7 1 5 | 7 2 0 | 7 2 3 | 7 2 4 | 7 2 5 | 7 3 1 | 7 3 2 | 7 4 5 | 7 4 6 | 7 5 0 | 7 1 3 | 7 1 4 | 7 2 2 | 7 2 7 | 7 3 4 | 7 3 7 | 7 4 0 | 7 4 1 | 7 4 8 | Total Tissues/ Tumors |
| Hematopoietic System | | | | | | | | | | | | | | | | | | | | | | | | | | 50 |
| Bone marrow Lymph node | + | + | + | + | + | + | + | + | + | + | + | + | + | + | + | + | + | + | + | + | + | + | + | + | + | 50 2 |
| Lymph node, bronchial Lymph node, mandibular Sarcoma, metastatic, eye | + | + | M | 1 + 1 + | + | + | + | ⁺ M | + | + | + | M + | + | + | | + | + | | M + | | | + M | + | + | M + | 37 45 1 |
| Sarcoma, metastatic, skin Lymph node, mesenteric | + | + | + | + | + | + | + | + | + | + | + | + | + | + | + | + | + | + | + | + | + | + | + | + | + | 1 48 |
| Lymph node, mediastinal | + | + | + | + | + | + | + | + | + | + | + | + | + | + | + | + | M | + | + | + | + | + | + | + | + | 45 |
| Spleen Histiocytic sarcoma | + | + | + | + | + | + | + | + | + | + | + | + | + | + | + | + | + | + | + | + | + | + | + | + | + | 49 1 |
| Thymus | + | + | M | 1 + | + | + | + | + | + | + | + | + | + | + | + | + | M | + | + | + | + | + | + | + | + | 44 |
| Integumentary System | | | | | | | | | | | | | | | | | | | | | | | | | | |
| Mammary gland Carcinoma | + | + | + X | | + | + | + | + | + | + | + | + | + X | + | + | + | + | + | + | + | + | + X | + X | + | + | 49 4 |
| Carcinoma, multiple | | | | | | | | 37 | | | | | | 37 | | | 37 | 37 | | | 3.7 | | | | 3.7 | 1 |
| Fibroadenoma Fibroadenoma, multiple | X | | Х | X | | X | X | X | | | | | Х | X | X | X | X | Х | | | X | | X | | X | 20 7 |
| Skin | + | + | + | + | + | + | + | + | + | + | + | + | + | + | + | + | + | + | + | + | + | + | + | + | + | 50 |
| Basal cell adenoma Sebaceous gland, adenoma | | | | | | | | | | | | | | | | | | | | | | | | | | 1 1 |
| Subcutaneous tissue, fibroma Subcutaneous tissue, sarcoma | | | | | | | | | | | | X | | | | | | | | | | | | | | 1 1 |
| · | | | | | | | | | | | | | | | | | | | | | | | | | | |
| Musculoskeletal System Bone | + | + | + | + | + | + | + | + | + | + | + | + | + | + | + | + | + | + | + | + | + | + | + | + | + | 50 |
| Sarcoma, metastatic, eye | | | | | | | | | | | | | | | | | | | | | | | | | | 1 |
| Skeletal muscle Carcinoma, metastatic, lung | | | | | | | | | | | | | | | | | | | | | | | | | | 1 1 |
| Nervous System | | | | | | | | | | | | | | | | | | | | | | | | | | |
| Brain | + | + | + | + | + | + | + | + | + | + | + | + | + | + | + | + | + | + | + | + | + | + | + | + | + | 50 |
| Astrocytoma benign | | | | | | | | | | | | | | | | | | | | | | | | | | 1 |
| Respiratory System | | | | | | | | | | | | | | | | | | | | | | | | | | 50 |
| Larynx Lung | + | + | + | + | + | + | + | + | + | + | + | + | + | + | + | + | + | + | + | + | + | + | + | + | + | 50 50 |
| Alveolar/bronchiolar adenoma | | | | | | | | | X | | X | | | | | | 37 | | | | | X | | X | X | 7 |
| Alveolar/bronchiolar adenoma, multiple Alveolar/bronchiolar carcinoma | X | | X | | | | | | | | | | | | | X | X | | X | | | | | | | 2 6 |
| Histiocytic sarcoma | | | | | | | | | | | | | | | | | | | | | | | | | | 1 |
| Sarcoma, metastatic, eye Sarcoma, metastatic, skin | | | | | | | | | | | | | | | | | | | | | | | | | | 1 1 |
| Squamous cell carcinoma | | | | | | | | | | | | | | | | | | | | | X | | | | | 1 |
| Mediastinum, alveolar/bronchiolar carcinoma, metastatic, lung | | | | | | | | | | | | | | | | | | | | | | | | | | 1 |
| Nose | + | + | + | + | + | + | + | + | + | + | + | + | + | + | + | + | + | + | + | + | + | + | + | + | + | 50 |
| Trachea | + | + | + | + | + | + | + | + | + | + | + | + | + | + | + | + | + | + | + | + | + | + | + | + | + | 50 |
| Special Senses System | | | | | | | | | | | | | | | | | | | | | | | | | | 0 |
| Eye Sarcoma | | | + | | | | | | | | | | | | | | | | | | | | | | | 3 1 |
| Lacrimal gland | | | | | | | | | | | | | | | | | | | | + | | | + | | | 2 |

Table B2 Individual Animal Tumor Pathology of Female Rats in the 2-Year Inhalation Study of Cobalt Sulfate Heptahydrate: $3.0\ mg/m^3$

| Number of Days on Study | 0 0 6 | 8 | 3 4 3 7 3 (| 1 5 7 8 0 5 | 6 6 8 1 6 0 | 6 1 1 | 6 3 2 | 6 4 2 | 6 5 0 | 6 5 2 | 6 6 3 | 6 7 3 | 6 7 9 | 6 8 0 | 6 8 6 | 6 9 2 | 6 9 3 | 7 0 9 | 7 0 9 | 7 2 2 | 7 3 5 | 7 3 5 | 7 3 5 | 7 3 5 | 7 3 5 | |
|--|-------------|-----|-------------------|-------------------|-------------------|----------|-------------|-------------|-------------|-------------|-------------|-------------|-------------|-------------|-------------|-------------|-------------|-------------|-------------|-------------|-------------|-------------|-------------|-------------|-------------|--|
| Carcass ID Number | 7 4 3 | 3 | 7 7 7 8 4 | 7 7 1 0 2 1 | 7 7 | 7 2 1 | 7 3 6 | 7 1 7 | 7 0 7 | 7 2 6 | 7 4 7 | 7 3 3 | 7 1 1 | 7 4 4 | 7 0 8 | 7 0 4 | 7 0 9 | 7 1 0 | 7 3 9 | 7 2 9 | 7 1 2 | 7 1 6 | 7 1 8 | 7 1 9 | 7 2 8 | |
| Urinary System Kidney Histiocytic sarcoma | A | ۸ + | - - | + <i>F</i> | A + | - + | + | + | + | + | + | + | + | + | + X | + | + | + | + | + | + | + | + | + | + | |
| Lipoma Urinary bladder | A | ٠ - | - | + <i>F</i> | ۱ + | - + | + | + | + | + | + | + | + | + | + | + | M | + | + | + | + | + | + | + | + | |
| Systemic Lesions Multiple organs Histiocytic sarcoma Leukemia mononuclear Lymphoma malignant | + | - 4 | | + + X | + + | - + X | + | + | + | + | + X | + | + | + | + X X | + | + X | + | + X | + X | + | + | + | + X | + X | |

TABLE B2
Individual Animal Tumor Pathology of Female Rats in the 2-Year Inhalation Study of Cobalt Sulfate Heptahydrate: 3.0 mg/m³

| Number of Days on Study | 7 3 5 | | 7 3 5 | 7 3 6 | 7 3 7 | |
|--|-------------|---|-------------|-------------|-------------|-------------|-------------|-------------|-------------|-------------|-------------|-------------|-------------|-------------|-------------|-------------|-------------|-------------|-------------|-------------|-------------|-------------|-------------|-------------|-------------|-------------|-----------------------------|
| Carcass ID Number | 7 3 5 | | 7 3 8 | 7 0 2 | 7 0 3 | 7 0 5 | 7 0 6 | 7 1 5 | 7 2 0 | 7 2 3 | 7 2 4 | 7 2 5 | 7 3 1 | 7 3 2 | 7 4 5 | 7 4 6 | 7 5 0 | 7 1 3 | 7 1 4 | 7 2 2 | 7 2 7 | 7 3 4 | 7 3 7 | 7 4 0 | 7 4 1 | 7 4 8 | Total Tissues/ Tumors |
| Urinary System Kidney Histiocytic sarcoma Lipoma Urinary bladder | - | - | + | + | + | + | + | + | + X + | + | + | + | + | + | + | + | + | + | + | + | + | + | + | + | + | + | 48 1 1 47 |
| Systemic Lesions Multiple organs Histiocytic sarcoma Leukemia mononuclear Lymphoma malignant | - | - | + | + | + | + | + | + | + | + | + | + | + | + | + | + | + | + X | + | + | + | + | + | + | + X | | 50 1 10 1 |

TABLE B3
Statistical Analysis of Primary Neoplasms in Female Rats in the 2-Year Inhalation Study of Cobalt Sulfate Heptahydrate

| | Chamber Control | 0.3 mg/m ³ | 1.0 mg/m ³ | 3.0 mg/m ³ |
|--|------------------------|-----------------------|-----------------------|-----------------------|
| Adrenal Medulla: Benign Pheochromocytoma | | | | |
| Overall rate ^a | 2/48 (4%) | 1/49 (2%) | 3/50 (6%) | 8/48 (17%) |
| Adjusted rate ^b | 5.1% | 3.1% | 9.3% | 26.4% |
| 'erminal rate ^C | 0/27 (0%) | 0/25 (0%) | 1/26 (4%) | 7/29 (24%) |
| irst incidence (days) | 666 | 702 | 694 | 709 |
| ife table test ^d | P=0.006 | P=0.546N | P=0.483 | P=0.054 |
| ogistic regression test | P=0.004 | P=0.498N | P=0.512 | P=0.043 |
| Cochran-Armitage test ^d | P=0.003 | | | |
| isher exact test ^d | | P=0.492N | P=0.520 | P=0.045 |
| drenal Medulla: Benign, Complex, or Malign | ant Pheochromocytoma | | | |
| verall rate | 2/48 (4%) | 1/49 (2%) | 4/50 (8%) | 10/48 (21%) |
| Adjusted rate | 5.1% | 3.1% | 11.7% | 31.5% |
| erminal rate | 0/27 (0%) | 0/25 (0%) | 1/26 (4%) | 8/29 (28%) |
| First incidence (days) | 666 | 702 | 685 | 663 |
| ife table test | P=0.001 | P=0.546N | P=0.325 | P=0.019 |
| Logistic regression test | P< 0.001 | P=0.498N | P=0.323 | P=0.014 |
| Cochran-Armitage test | P< 0.001 | | | |
| Fisher exact test | | P=0.492N | P=0.359 | P=0.014 |
| Clitoral Gland: Adenoma | | | | |
| Overall rate | 5/50 (10%) | 7/48 (15%) | 5/48 (10%) | 3/49 (6%) |
| Adjusted rate | 16.0% | 23.4% | 17.8% | 8.8% |
| Cerminal rate | 2/28 (7%) | 4/24 (17%) | 3/26 (12%) | 1/30 (3%) |
| First incidence (days) | 727 | 652 | 727 | 680 |
| Life table test | P=0.160N | P=0.289 | P=0.567 | P=0.360N |
| Logistic regression test | P=0.182N | P=0.286 | P=0.581 | P=0.384N |
| Cochran-Armitage test | P=0.189N | | | |
| isher exact test | | P=0.351 | P=0.603 | P=0.369N |
| Clitoral Gland: Carcinoma | | | | |
| Overall rate | 2/50 (4%) | 3/48 (6%) | 4/48 (8%) | 3/49 (6%) |
| Adjusted rate | 7.1% | 9.3% | 13.4% | 10.0% |
| erminal rate | 2/28 (7%) | 1/24 (4%) | 2/26 (8%) | 3/30 (10%) |
| First incidence (days) | 735 (T) | 610 | 694 | 735 (T) |
| Life table test | P=0.548 | P=0.439 | P=0.305 | P=0.532 |
| ogistic regression test | P=0.504 | P=0.459 | P=0.301 | P=0.532 |
| Cochran-Armitage test | P=0.499 | | | |
| isher exact test | | P=0.480 | P=0.319 | P=0.490 |
| Clitoral Gland: Adenoma or Carcinoma | | | | |
| Overall rate | 7/50 (14%) | 10/48 (21%) | 8/48 (17%) | 6/49 (12%) |
| adjusted rate | 22.5% | 31.1% | 27.0% | 18.2% |
| 'erminal rate | 4/28 (14%) | 5/24 (21%) | 5/26 (19%) | 4/30 (13%) |
| 'irst incidence (days) | 727 | 610 | 694 | 680 |
| ife table test | P=0.234N | P=0.207 | P=0.429 | P=0.480N |
| ogistic regression test | P=0.280N | P=0.205 | P=0.432 | P=0.545N |
| Cochran-Armitage test | P=0.291N | | | |
| isher exact test | | P=0.266 | P=0.465 | P=0.516N |

TABLE B3
Statistical Analysis of Primary Neoplasms in Female Rats in the 2-Year Inhalation Study of Cobalt Sulfate Heptahydrate

| | Chamber Control | 0.3 mg/m ³ | 1.0 mg/m ³ | 3.0 mg/m ³ |
|---|---|--|---|---|
| Lung: Alveolar/bronchiolar Adenoma | | | | |
| Overall rate | 0/50 (0%) | 1/49 (2%) | 10/50 (20%) | 9/50 (18%) |
| Adjusted rate | 0.0% | 3.4% | 36.4% | 30.0% |
| erminal rate | 0/28 (0%) | 0/25 (0%) | 9/26 (35%) | 9/30 (30%) |
| First incidence (days) | e (0.70) | 714 | 692 | 735 (T) |
| ife table test | P=0.003 | P=0.468 | P< 0.001 | P=0.003 |
| ogistic regression test | P=0.001 | P=0.480 | P< 0.001 | P=0.003 |
| ochran-Armitage test | P=0.002 | 1 0.100 | 1 (0.001 | 1 0.000 |
| isher exact test | 1 —0.002 | P=0.495 | P < 0.001 | P=0.001 |
| ung: Alveolar/bronchiolar Carcinoma | | | | |
| verall rate | 0/50 (0%) | 2/49 (4%) | 6/50 (12%) | 6/50 (12%) |
| Adjusted rate | 0.0% | 8.0% | 20.2% | 17.5% |
| 'erminal rate | 0.0% | 2/25 (8%) | 4/26 (15%) | 4/30 (13%) |
| irst incidence (days) | 0/20 (0/0) | 735 (T) | 694 | 610 |
| ife table test | P=0.033 | P=0.213 | 094 P=0.015 | P=0.022 |
| ogistic regression test | P=0.023 | P=0.213 | P=0.015 | P=0.022 P=0.017 |
| Cochran-Armitage test | P=0.023 | 1-0.213 | 1 -0.013 | 1 -0.017 |
| isher exact test | 1 —0.022 | P=0.242 | P=0.013 | P=0.013 |
| sici cauci test | | 1 —0.242 | 1 -0.013 | 1 -0.013 |
| ung: Alveolar/bronchiolar Adenoma or Carc | | | | |
| verall rate | 0/50 (0%) | 3/49 (6%) | 15/50 (30%) | 15/50 (30%) |
| ljusted rate | 0.0% | 11.2% | 50.6% | 46.1% |
| erminal rate | 0/28 (0%) | 2/25 (8%) | 12/26 (46%) | 13/30 (43%) |
| erst incidence (days) | - | 714 | 692 | 610 |
| ife table test | P< 0.001 | P=0.101 | P< 0.001 | P< 0.001 |
| ogistic regression test | P< 0.001 | P=0.096 | P< 0.001 | P< 0.001 |
| ochran-Armitage test | P< 0.001 | | | |
| isher exact test | | P=0.117 | P< 0.001 | P< 0.001 |
| Lung: Alveolar/bronchiolar Adenoma, Alveola | | | | |
| Overall rate | 0/50 (0%) | 3/49 (6%) | 16/50 (32%) | 16/50 (32%) |
| Adjusted rate | 0.0% | 11.2% | 54.1% | 49.2% |
| J | | | | |
| erminal rate | 0/28 (0%) | 2/25 (8%) | 13/26 (50%) | 14/30 (47%) |
| 'erminal rate 'irst incidence (days) | 0/28 (0%) | 2/25 (8%) 714 | 692 | 610 |
| Terminal rate Tirst incidence (days) Life table test | 0/28 (0%) — P< 0.001 | 2/25 (8%) 714 P=0.101 | 692 P< 0.001 | 610 P< 0.001 |
| erminal rate irst incidence (days) ife table test ogistic regression test | 0/28 (0%) — P< 0.001 P< 0.001 | 2/25 (8%) 714 | 692 | 610 |
| erminal rate rst incidence (days) fe table test ogistic regression test ochran-Armitage test | 0/28 (0%) — P< 0.001 | 2/25 (8%) 714 P=0.101 P=0.096 | 692 P< 0.001 P< 0.001 | 610 P< 0.001 P< 0.001 |
| erminal rate irst incidence (days) ife table test ogistic regression test cochran-Armitage test | 0/28 (0%) — P< 0.001 P< 0.001 | 2/25 (8%) 714 P=0.101 | 692 P< 0.001 | 610 P< 0.001 |
| erminal rate irst incidence (days) ife table test ogistic regression test ochran-Armitage test isher exact test | 0/28 (0%) — P< 0.001 P< 0.001 | 2/25 (8%) 714 P=0.101 P=0.096 | 692 P< 0.001 P< 0.001 | 610 P< 0.001 P< 0.001 |
| erminal rate irst incidence (days) ife table test ogistic regression test ochran-Armitage test isher exact test // Ammary Gland: Fibroadenoma | 0/28 (0%) — P< 0.001 P< 0.001 | 2/25 (8%) 714 P=0.101 P=0.096 | 692 P< 0.001 P< 0.001 | 610 P< 0.001 P< 0.001 |
| Terminal rate Cirst incidence (days) Life table test Logistic regression test Cochran-Armitage test Cisher exact test Mammary Gland: Fibroadenoma Deverall rate | 0/28 (0%) P< 0.001 P< 0.001 P< 0.001 | 2/25 (8%) 714 P=0.101 P=0.096 P=0.117 | 692 P< 0.001 P< 0.001 P< 0.001 | 610 P< 0.001 P< 0.001 P< 0.001 |
| Cerminal rate Cirst incidence (days) Life table test Logistic regression test Cochran-Armitage test Cisher exact test Mammary Gland: Fibroadenoma Overall rate Lidjusted rate | 0/28 (0%) P< 0.001 P< 0.001 P< 0.001 | 2/25 (8%) 714 P=0.101 P=0.096 P=0.117 | 692 P< 0.001 P< 0.001 P< 0.001 20/50 (40%) | 610 P< 0.001 P< 0.001 P< 0.001 27/50 (54%) |
| Cerminal rate Cirst incidence (days) Life table test Logistic regression test Cochran-Armitage test Cisher exact test Mammary Gland: Fibroadenoma Overall rate Lidjusted rate Cerminal rate | 0/28 (0%) — P< 0.001 P< 0.001 P< 0.001 22/50 (44%) 54.6% | 2/25 (8%) 714 P=0.101 P=0.096 P=0.117 22/49 (45%) 67.3% | 692 P< 0.001 P< 0.001 P< 0.001 20/50 (40%) 56.5% | 610 P< 0.001 P< 0.001 P< 0.001 27/50 (54%) 70.5% |
| Ferminal rate Ferminal rate Ferminal rate First incidence (days) Life table test Logistic regression test Cochran-Armitage test Fisher exact test Mammary Gland: Fibroadenoma Overall rate Ferminal rate First incidence (days) Life table test | 0/28 (0%) — P< 0.001 P< 0.001 P< 0.001 22/50 (44%) 54.6% 11/28 (39%) | 2/25 (8%) 714 P=0.101 P=0.096 P=0.117 22/49 (45%) 67.3% 15/25 (60%) | 692 P< 0.001 P< 0.001 P< 0.001 20/50 (40%) 56.5% 12/26 (46%) | 610 P< 0.001 P< 0.001 P< 0.001 P< 0.001 27/50 (54%) 70.5% 19/30 (63%) |
| Cerminal rate Cirst incidence (days) Life table test Logistic regression test Cochran-Armitage test Cisher exact test Mammary Gland: Fibroadenoma Diverall rate Lidjusted rate Cerminal rate Cirst incidence (days) Life table test | 0/28 (0%) P< 0.001 P< 0.001 P< 0.001 22/50 (44%) 54.6% 11/28 (39%) 569 | 2/25 (8%) 714 P=0.101 P=0.096 P=0.117 22/49 (45%) 67.3% 15/25 (60%) 610 | 692 P< 0.001 P< 0.001 P< 0.001 20/50 (40%) 56.5% 12/26 (46%) 510 | 610 P< 0.001 P< 0.001 P< 0.001 P< 0.001 27/50 (54%) 70.5% 19/30 (63%) 386 |
| Cerminal rate Cirst incidence (days) Life table test Logistic regression test Cochran-Armitage test Cisher exact test Mammary Gland: Fibroadenoma Diverall rate Adjusted rate Cerminal rate Cirst incidence (days) | 0/28 (0%) | 2/25 (8%) 714 P=0.101 P=0.096 P=0.117 22/49 (45%) 67.3% 15/25 (60%) 610 P=0.386 | 692 P< 0.001 P< 0.001 P< 0.001 20/50 (40%) 56.5% 12/26 (46%) 510 P=0.524N | 610 P< 0.001 P< 0.001 P< 0.001 27/50 (54%) 70.5% 19/30 (63%) 386 P=0.280 |

TABLE B3
Statistical Analysis of Primary Neoplasms in Female Rats in the 2-Year Inhalation Study of Cobalt Sulfate Heptahydrate

| | Chamber Control | 0.3 mg/m ³ | 1.0 mg/m ³ | 3.0 mg/m^3 |
|--|------------------------|-----------------------|-----------------------|----------------------|
| Mammary Gland: Fibroadenoma or Adenom | a | | | |
| Overall rate | 23/50 (46%) | 22/49 (45%) | 20/50 (40%) | 27/50 (54%) |
| Adjusted rate | 55.6% | 67.3% | 56.5% | 70.5% |
| Ferminal rate | 11/28 (39%) | 15/25 (60%) | 12/26 (46%) | 19/30 (63%) |
| First incidence (days) | 569 | 610 | 510 | 386 |
| Life table test | P=0.334 | P=0.452 | P=0.457N | P=0.343 |
| Logistic regression test | P=0.179 | P=0.535 | P=0.349N | P=0.244 |
| Cochran-Armitage test | P=0.186 | | | |
| Fisher exact test | | P=0.537N | P=0.343N | P=0.274 |
| Mammary Gland: Carcinoma | | | | |
| Overall rate | 3/50 (6%) | 2/49 (4%) | 5/50 (10%) | 5/50 (10%) |
| Adjusted rate | 8.5% | 5.4% | 15.9% | 15.9% |
| Terminal rate | 1/28 (4%) | 0/25 (0%) | 2/26 (8%) | 4/30 (13%) |
| First incidence (days) | 638 | 526 | 695 | 693 |
| Life table test | P=0.247 | P=0.555N | P=0.333 | P=0.370 |
| Logistic regression test | P=0.216 | P=0.471N | P=0.341 | P=0.342 |
| Cochran-Armitage test | P=0.217 | | | |
| Fisher exact test | | P=0.510N | P=0.357 | P=0.357 |
| Mammary Gland: Adenoma or Carcinoma | | | | |
| Overall rate | 5/50 (10%) | 2/49 (4%) | 5/50 (10%) | 5/50 (10%) |
| Adjusted rate | 13.2% | 5.4% | 15.9% | 15.9% |
| Terminal rate | 1/28 (4%) | 0/25 (0%) | 2/26 (8%) | 4/30 (13%) |
| First incidence (days) | 572 | 526 | 695 | 693 |
| Life table test | P=0.423 | P=0.280N | P=0.589 | P=0.621N |
| Logistic regression test | P=0.390 | P=0.182N | P=0.626 | P=0.622 |
| Cochran-Armitage test | P=0.393 | D 0 00017 | D 0 0001 | D 0 00037 |
| Fisher exact test | | P=0.226N | P=0.630N | P=0.630N |
| Mammary Gland: Fibroadenoma, Adenoma, | | | | |
| Overall rate | 25/50 (50%) | 23/49 (47%) | 24/50 (48%) | 29/50 (58%) |
| Adjusted rate | 59.2% | 68.1% | 65.0% | 74.0% |
| Ferminal rate | 12/28 (43%) | 15/25 (60%) | 14/26 (54%) | 20/30 (67%) |
| First incidence (days) | 569 | 526 | 510 | 386 |
| ife table test | P=0.324 | P=0.511 | P=0.528 | P=0.348 |
| Logistic regression test | P=0.160 | P=0.527N | P=0.513N | P=0.242 |
| Cochran-Armitage test | P=0.168 | D 0 450N | D 0 500M | D 0.074 |
| Fisher exact test | | P=0.459N | P=0.500N | P=0.274 |
| Pancreatic Islets: Adenoma | 4/40 (00/) | 1/40 (00/) | 0/50 (00/) | 0/49 (00/) |
| Overall rate | 4/49 (8%) | 1/49 (2%) | 0/50 (0%) | 0/48 (0%) |
| Adjusted rate | 14.3% | 4.0% | 0.0% | 0.0% |
| First incidence (down) | 4/28 (14%) | 1/25 (4%) | 0/26 (0%) | 0/30 (0%) |
| First incidence (days) | 735 (T) | 735 (T) | — D—0.071N | — D—0.052N |
| Life table test | P=0.049N | P=0.212N | P=0.071N | P=0.053N |
| Logistic regression test | P=0.049N | P=0.212N | P=0.071N | P=0.053N |
| Cochran-Armitage test Fisher exact test | P=0.058N | D=0.101M | P=0.056N | P=0.061N |
| isher exact test | | P=0.181N | r=0.0301N | r — U. UU 11 N |

TABLE B3
Statistical Analysis of Primary Neoplasms in Female Rats in the 2-Year Inhalation Study of Cobalt Sulfate Heptahydrate

| | Chamber Control | 0.3 mg/m ³ | 1.0 mg/m ³ | 3.0 mg/m³ |
|--|------------------------|-----------------------|---|----------------------|
| Pancreatic Islets: Adenoma or Carcinoma | | | | |
| Overall rate | 6/49 (12%) | 1/49 (2%) | 1/50 (2%) | 0/48 (0%) |
| Adjusted rate | 19.6% | 4.0% | 3.4% | 0.0% |
| Terminal rate | 5/28 (18%) | 1/25 (4%) | 0/26 (0%) | 0/30 (0%) |
| First incidence (days) | 572 | 735 (T) | 727 | _ |
| Life table test | P=0.023N | P=0.078N | P=0.073N | P=0.015N |
| Logistic regression test | P=0.025N | P=0.069N | P=0.059N | P=0.019N |
| Cochran-Armitage test | P=0.027N | | D 0 0 0 0 0 0 0 0 0 0 0 0 0 0 0 0 0 0 0 | B 0 04.437 |
| Fisher exact test | | P=0.056N | P=0.053N | P=0.014N |
| Pituitary Gland (Pars Distalis): Adenoma | | | | |
| Overall rate | 40/50 (80%) | 39/49 (80%) | 38/50 (76%) | 40/49 (82%) |
| Adjusted rate | 86.8% | 95.0% | 90.3% | 90.8% |
| Terminal rate | 22/28 (79%) | 23/25 (92%) | 22/26 (85%) | 26/30 (87%) |
| First incidence (days) | 569 | 420 | 510 | 386 |
| Life table test | P=0.350N | P=0.336 | P=0.530 | P=0.491N |
| Logistic regression test | P=0.450 | P=0.451 | P=0.474N | P=0.449 |
| Cochran-Armitage test | P=0.450 | D 0 570N | D 0 405N | D 0 700 |
| Fisher exact test | | P=0.579N | P=0.405N | P=0.520 |
| Thyroid Gland (C-cell): Adenoma | | | | |
| Overall rate | 6/49 (12%) | 6/49 (12%) | 7/50 (14%) | 3/48 (6%) |
| Adjusted rate | 21.4% | 19.1% | 24.5% | 8.3% |
| Terminal rate | 6/28 (21%) | 3/25 (12%) | 5/26 (19%) | 1/30 (3%) |
| First incidence (days) | 735 (T) P=0.139N | 517 P=0.540 | 722 P≕0.449 | 611 D-0 220N |
| Life table test Logistic regression test | P=0.139N P=0.177N | P=0.540 P=0.597 | P=0.449 P=0.469 | P=0.220N P=0.254N |
| Cochran-Armitage test | P=0.177N P=0.184N | 1-0.337 | r =0.405 | F =0.234N |
| Fisher exact test | 1-0.10114 | P=0.620N | P=0.516 | P=0.254N |
| Thyroid Gland (C-cell): Carcinoma | | | | |
| Overall rate | 3/49 (6%) | 0/49 (0%) | 2/50 (4%) | 3/48 (6%) |
| Adjusted rate | 10.0% | 0.0% | 6.5% | 9.3% |
| Ferminal rate | 2/28 (7%) | 0/25 (0%) | 0/26 (0%) | 2/30 (7%) |
| First incidence (days) | 721 | _ | 709 | 686 |
| Life table test | P=0.365 | P=0.147N | P=0.528N | P=0.651N |
| Logistic regression test | P=0.340 | P=0.140N | P=0.511N | P=0.653 |
| Cochran-Armitage test | P=0.323 | | | |
| Fisher exact test | | P=0.121N | P=0.490N | P=0.651 |
| Thyroid Gland (C-cell): Adenoma or Carcinoma | | | | |
| Overall rate | 9/49 (18%) | 6/49 (12%) | 9/50 (18%) | 6/48 (13%) |
| Adjusted rate | 30.7% | 19.1% | 29.4% | 17.0% |
| Terminal rate | 8/28 (29%) | 3/25 (12%) | 5/26 (19%) | 3/30 (10%) |
| First incidence (days) | 721 | 517 | 709 | 611 |
| Life table test | P=0.277N | P=0.376N | P=0.543 | P=0.263N |
| Logistic regression test | P=0.339N | P=0.326N | P=0.578 | P=0.303N |
| Cochran-Armitage test | P=0.357N | D-0 000M | D_0 C04N | D_0 202N |
| Fisher exact test | | P=0.288N | P=0.584N | P=0.303N |

TABLE B3
Statistical Analysis of Primary Neoplasms in Female Rats in the 2-Year Inhalation Study of Cobalt Sulfate Heptahydrate

| | Chamber Control | 0.3 mg/m ³ | 1.0 mg/m ³ | 3.0 mg/m ³ |
|---|---------------------|-----------------------|-----------------------|-----------------------|
| Uterus: Stromal Polyp | | | | |
| Overall rate | 8/50 (16%) | 7/49 (14%) | 11/50 (22%) | 4/50 (8%) |
| Adjusted rate | 23.9% | 20.0% | 35.6% | 13.3% |
| Terminal rate | 5/28 (18%) | 3/25 (12%) | 8/26 (31%) | 4/30 (13%) |
| First incidence (days) | 569 | 483 | 600 | 735 (T) |
| Life table test | P=0.113N | P=0.585N | P=0.254 | P=0.159N |
| Logistic regression test | P=0.146N | P=0.467N | P=0.294 | P=0.189N |
| Cochran-Armitage test | P=0.144N | | | |
| Fisher exact test | | P=0.517N | P=0.306 | P=0.178N |
| Uterus: Stromal Polyp or Stromal Sarcoma | | | | |
| Overall rate | 9/50 (18%) | 9/49 (18%) | 11/50 (22%) | 4/50 (8%) |
| Adjusted rate | 26.3% | 23.6% | 35.6% | 13.3% |
| Terminal rate | 5/28 (18%) | 3/25 (12%) | 8/26 (31%) | 4/30 (13%) |
| First incidence (days) | 569 | 362 | 600 | 735 (T) |
| Life table test | P=0.059N | P=0.507 | P=0.341 | P=0.108N |
| Logistic regression test | P=0.071N | P=0.513N | P=0.387 | P=0.126N |
| Cochran-Armitage test | P=0.074N | D 0 504 | D 0 400 | D 0 117N |
| Fisher exact test | | P=0.584 | P=0.402 | P=0.117N |
| All Organs: Mononuclear Cell Leukemia | 4 F (FO (OOO)) | 10/10 (000) | 40 (70 (000)) | 10 (70 (000)) |
| Overall rate | 15/50 (30%) | 16/49 (33%) | 19/50 (38%) | 10/50 (20%) |
| Adjusted rate Terminal rate | 37.4% 5/28 (18%) | 41.1% 5/25 (20%) | 47.7% 7/26 (27%) | 25.6% 3/30 (10%) |
| First incidence (days) | 385 | 483 | 526 | 470 |
| Life table test | P=0.107N | P=0.367 | P=0.242 | P=0.217N |
| Logistic regression test | P=0.091N | P=0.529 | P=0.273 | P=0.166N |
| Cochran-Armitage test | P=0.095N | 1 0.020 | 1 012/0 | 1 0.1001. |
| Fisher exact test | | P=0.473 | P=0.263 | P=0.178N |
| All Organs: Benign Neoplasms | | | | |
| Overall rate | 45/50 (90%) | 44/49 (90%) | 47/50 (94%) | 44/50 (88%) |
| Adjusted rate | 93.7% | 95.6% | 100.0% | 97.8% |
| Terminal rate | 25/28 (89%) | 23/25 (92%) | 26/26 (100%) | 29/30 (97%) |
| First incidence (days) | 569 | 420 | 510 | 386 |
| Life table test | P=0.259N | P=0.318 | P=0.275 | P=0.420N |
| Logistic regression test | P=0.483N | P=0.566 | P=0.248 | P=0.636N |
| Cochran-Armitage test | P=0.418N | | | |
| Fisher exact test | | P=0.617N | P=0.357 | P=0.500N |
| All Organs: Malignant Neoplasms | | | | |
| Overall rate | 25/50 (50%) | 23/49 (47%) | 32/50 (64%) | 27/50 (54%) |
| Adjusted rate | 58.3% | 54.9% | 72.0% | 65.0% |
| Terminal rate | 11/28 (39%) | 8/25 (32%) | 14/26 (54%) | 16/30 (53%) |
| First incidence (days) | 385 | 362 | 355 | 470 |
| Life table test | P=0.472 | P=0.513 | P=0.129 | P=0.464 |
| Logistic regression test | P=0.341 | P=0.376N | P=0.119 | P=0.402 |
| Cochran-Armitage test | P=0.337 | D 0 450N | D 0 110 | D 0 401 |
| Fisher exact test | | P=0.459N | P=0.113 | P=0.421 |

TABLE B3
Statistical Analysis of Primary Neoplasms in Female Rats in the 2-Year Inhalation Study of Cobalt Sulfate Heptahydrate

| | Chamber Control | 0.3 mg/m ³ | 1.0 mg/m ³ | 3.0 mg/m ³ |
|---|-----------------|-----------------------|-----------------------|-----------------------|
| All Organs: Benign or Malignant Neoplasms | | | | |
| Overall rate | 48/50 (96%) | 47/49 (96%) | 50/50 (100%) | 46/50 (92%) |
| Adjusted rate | 96.0% | 95.9% | 100.0% | 97.9% |
| Terminal rate | 26/28 (93%) | 23/25 (92%) | 26/26 (100%) | 29/30 (97%) |
| First incidence (days) | 385 | 362 | 355 | 386 |
| Life table test | P=0.216N | P=0.310 | P=0.280 | P=0.365N |
| Logistic regression test | P=0.228N | P=0.655N | P=0.254 | P=0.450N |
| Cochran-Armitage test | P=0.180N | | | |
| Fisher exact test | | P=0.684N | P=0.247 | P=0.339N |

(T)Terminal sacrifice

C Observed incidence at terminal kill

e Not applicable; no neoplasms in animal group

Number of neoplasm-bearing animals/number of animals examined. Denominator is number of animals examined microscopically for adrenal gland, clitoral gland, lung, pancreatic islets, pituitary gland, thyroid gland, and uterus; for other tissues, denominator is number of animals necropsied.

b Kaplan-Meier estimated neoplasm incidence at the end of the study after adjustment for intercurrent mortality

Beneath the chamber control incidence are the P values associated with the trend test. Beneath the exposed group incidence are the P values corresponding to pairwise comparisons between the chamber controls and that exposed group. The life table test regards neoplasms in animals dying prior to terminal kill as being (directly or indirectly) the cause of death. The logistic regression test regards these lesions as nonfatal. The Cochran-Armitage and Fisher exact tests compare directly the overall incidence rates. For all tests, a negative trend or a lower incidence in an exposure group is indicated by N.

TABLE B4a Historical Incidence of Alveolar/bronchiolar Neoplasms in Chamber Control Female F344/N Rats^a

| | Incidence in Controls | | | | | | | |
|--|-------------------------|--------------|----------------------|--|--|--|--|--|
| Study | Adenoma | Carcinoma | Adenoma or Carcinoma | | | | | |
| Historical Incidence at Battelle Pacif | fic Northwest Laborator | ries | | | | | | |
| o-Chlorobenzalmalononitrile (CS2) | 2/49 | 0/49 | 2/49 | | | | | |
| Acetonitrile | 0/48 | 0/48 | 0/48 | | | | | |
| 2-Chloroacetophenone | 1/49 | 0/49 | 1/49 | | | | | |
| <i>l</i> -Epinephrine Hydrochloride | 0/50 | 0/50 | 0/50 | | | | | |
| Chloroethane | 0/50 | 0/50 | 0/50 | | | | | |
| Hexachlorocyclopentadiene | 1/50 | 0/50 | 1/50 | | | | | |
| Ozone | 0/50 | 0/50 | 0/50 | | | | | |
| Overall Historical Incidence | | | | | | | | |
| Total | 7/650 (1.1%) | 0/650 (0.0%) | 7/650 (1.1%) | | | | | |
| Standard deviation | 1.6% | | 1.6% | | | | | |
| Range | 0%-4% | | 0%-4% | | | | | |

^a Data as of 12 May 1995

TABLE B4b Historical Incidence of Neoplasms of the Adrenal Medulla in Chamber Control Female F344/N Rats^a

| | Incidence in Controls | | | | | | |
|-------------------------------------|--------------------------------|--|--|--|--|--|--|
| Study | Benign Pheochromocytoma | Benign. Complex. | | | | | |
| | | or Malignant Pheochromocytoma ^b | | | | | |
| Historical Incidence at Battelle | Pacific Northwest Laboratories | | | | | | |
| o-Chlorobenzalmalononitrile (CS2) | 5/37 | 5/37 | | | | | |
| Acetonitrile | 1/48 | 1/48 | | | | | |
| 2-Chloroacetophenone | 5/49 | 5/49 | | | | | |
| <i>l</i> -Epinephrine Hydrochloride | 1/50 | 1/50 | | | | | |
| Chloroethane | 1/35 | 1/35 | | | | | |
| Hexachlorocyclopentadiene | 6/47 | 6/47 | | | | | |
| Ozone | 6/50 | 6/50 | | | | | |
| Overall Historical Incidence | | | | | | | |
| Total | 35/608 (5.8%) | 39/608 (6.4%) | | | | | |
| Standard deviation | 4.9% | 4.4% | | | | | |
| Range | 0%-14% | 2%-14% | | | | | |

 $[\]begin{array}{ll} ^{a} & \text{Data as of 12 May 1995} \\ ^{b} & \text{One unspecified pheochromocytoma is included in the overall incidence.} \end{array}$

TABLE B5
Summary of the Incidence of Nonneoplastic Lesions in Female Rats in the 2-Year Inhalation Study of Cobalt Sulfate Heptahydrate^a

| | Chambe | r Control | 0.3 | mg/m³ | 1.0 | mg/m³ | 3.0 | mg/m³ |
|---|---------|---------------|------|----------|------|--------------|------|---------|
| Disposition Summary | | | | | | | | |
| Animals initially in study Early deaths | 5 | 50 | | 50 | | 50 | | 50 |
| Moribund | 1 | 9 | | 20 | | 20 | | 17 |
| Natural deaths Survivors | | 3 | | 4 | | 4 | | 3 |
| Terminal sacrifice | 2 | 28 | | 25 | | 26 | | 30 |
| Pregnant | | | | 1 | | | | |
| Animals examined microscopically | 5 | 50 | | 49 | | 50 | | 50 |
| Alimentary System | | | | | | | | |
| Esophagus | (50) | | (49) | | (50) | | (50) | |
| Inflammation, suppurative | , . = · | | | | | (2%) | | |
| Intestine large, cecum | (48) | | (45) | | (47) | (90/) | (47) | |
| Necrosis Liver | (50) | | (49) | | (50) | (2%) | (49) | |
| Angiectasis | | (12%) | | (8%) | | (2%) | | (4%) |
| Basophilic focus | | (78%) | | (76%) | | (90%) | | (84%) |
| Clear cell focus | | (14%) | | (12%) | | (10%) | | (22%) |
| Cyst | | (==:=) | | (==:0) | | (2%) | | () |
| Degeneration, fatty | 8 | (16%) | 9 | (18%) | | (16%) | 2 | (4%) |
| Eosinophilic focus | 4 | (8%) | 1 | (2%) | 1 | (2%) | 2 | (4%) |
| Hepatodiaphragmatic nodule | 6 | (12%) | | (12%) | 8 | (16%) | 4 | (8%) |
| Inflammation, chronic active | | | | (2%) | | | | |
| Mixed cell focus | 11 | (22%) | | (22%) | 18 | (36%) | 15 | (31%) |
| Necrosis | | | | (2%) | | | | |
| Regeneration | | (00/) | 1 | (2%) | 2 | (4%) | | |
| Thrombosis | | (2%) | 0 | (100/) | 0 | (100/) | ~ | (1.40/) |
| Bile duct, hyperplasia | | (10%) | | (12%) | | (18%) | | (14%) |
| Centrilobular, necrosis | | (10%) | (8) | (12%) | (6) | (14%) | | (10%) |
| Mesentery Inflammation, chronic active | (5) | | (0) | | (0) | | (13) | (8%) |
| Artery, inflammation, chronic active | | | 1 | (13%) | | | 1 | (0/0) |
| Fat, necrosis | 5 | (100%) | | (75%) | 6 | (100%) | 12 | (92%) |
| Pancreas | (49) | (10070) | (49) | (1070) | (50) | (10070) | (48) | (0270) |
| Atrophy | | (45%) | | (22%) | | (32%) | | (33%) |
| Basophilic focus | 22 | · · · · · · / | | · · · -/ | 10 | (-=:=/ | | (6%) |
| Hyperplasia | | | | | | | | (2%) |
| Artery, inflammation | | | | | 1 | (2%) | | • |
| Salivary glands | (50) | | (49) | | (50) | | (50) | |
| Atrophy | | (6%) | | (8%) | | (2%) | | |
| Stomach, forestomach | (50) | | (49) | (00.1) | (50) | | (50) | |
| Hyperplasia, basal cell | | | 1 | (2%) | | (00/) | | |
| Hyperplasia, squamous | 2 | (00/) | ^ | (40/) | | (2%) | | (00/) |
| Necrosis | | (6%) | | (4%) | | (2%) | | (2%) |
| Stomach, glandular Mineralization | (49) | (90/) | (49) | (9%) | (49) | (20/) | (48) | (20/) |
| Necrosis | | (2%) (8%) | 1 | (2%) | | (2%) (2%) | 1 | (2%) |
| Tooth | 4 | (0/0) | (2) | | 1 | (~ /U) | (1) | |
| Developmental malformation | | | | (50%) | | | (1) | |
| Inflammation, chronic active | | | | (50%) | | | 1 | (100%) |

^a Number of animals examined microscopically at the site and the number of animals with lesion

TABLE B5
Summary of the Incidence of Nonneoplastic Lesions in Female Rats in the 2-Year Inhalation Study of Cobalt Sulfate Heptahydrate

| | Chamber Control | 0.3 mg/m ³ | 1.0 mg/m ³ | 3.0 mg/m ³ |
|--|---|---|--|--|
| Cardiovascular System Blood vessel | | | (1) | |
| Aorta, inflammation, chronic active | | | 1 (100%) | |
| Heart | (50) | (49) | (50) | (50) |
| Cardiomyopathy | 29 (58%) | 24 (49%) | 29 (58%) | 23 (46%) |
| Atrium, thrombosis | | 1 (2%) | | |
| Endocrine System | | | | |
| Adrenal cortex | (49) | (49) | (50) | (49) |
| Hyperplasia | 21 (43%) | 21 (43%) | 25 (50%) | 23 (47%) |
| Hypertrophy | 5 (10%) | 3 (6%) | 8 (16%) | 9 (18%) |
| Necrosis Vacualization cytoplasmic | 1 (2%) | 5 (100/) | 10 (20%) | 12 (24%) |
| Vacuolization cytoplasmic Adrenal medulla | 11 (22%) (48) | 5 (10%) (49) | (50) | (48) |
| Adrenar meduna Hyperplasia | 8 (17%) | 7 (14%) | 11 (22%) | 13 (27%) |
| Pituitary gland | (50) | (49) | (50) | (49) |
| Pars distalis, angiectasis | (00) | () | 2 (4%) | (/ |
| Pars distalis, cyst | | | (/ | 1 (2%) |
| Pars distalis, hyperplasia | 5 (10%) | 5 (10%) | 8 (16%) | 5 (10%) |
| Thyroid gland | (49) | (49) | (50) | (48) |
| C-cell, hyperplasia | 37 (76%) | 42 (86%) | 37 (74%) | 38 (79%) |
| Follicular cell, hyperplasia | 2 (4%) | | | 1 (2%) |
| General Body System None | | | | |
| | | | | |
| Genital System | (50) | (18) | (48) | (49) |
| Clitoral gland | (50) 2 (4%) | (48) | (48) | (49) 2 (4%) |
| Clitoral gland Hyperplasia | 2 (4%) | 1 (2%) | 1 (2%) | 2 (4%) |
| Clitoral gland Hyperplasia Inflammation, chronic active | 2 (4%) 2 (4%) | 1 (2%) 6 (13%) | 1 (2%) 2 (4%) | 2 (4%) 6 (12%) |
| Clitoral gland Hyperplasia Inflammation, chronic active Ovary | 2 (4%) 2 (4%) (50) | 1 (2%) 6 (13%) (49) | 1 (2%) 2 (4%) (50) | 2 (4%) |
| Clitoral gland Hyperplasia Inflammation, chronic active | 2 (4%) 2 (4%) | 1 (2%) 6 (13%) | 1 (2%) 2 (4%) | 2 (4%) 6 (12%) |
| Clitoral gland Hyperplasia Inflammation, chronic active Ovary Cyst Uterus Hydrometra | 2 (4%) 2 (4%) (50) 5 (10%) | 1 (2%) 6 (13%) (49) 1 (2%) (49) | 1 (2%) 2 (4%) (50) 3 (6%) | 2 (4%) 6 (12%) (49) |
| Clitoral gland Hyperplasia Inflammation, chronic active Ovary Cyst Uterus | 2 (4%) 2 (4%) (50) 5 (10%) | 1 (2%) 6 (13%) (49) 1 (2%) | 1 (2%) 2 (4%) (50) 3 (6%) | 2 (4%) 6 (12%) (49) |
| Clitoral gland Hyperplasia Inflammation, chronic active Ovary Cyst Uterus Hydrometra Cervix, hypertrophy | 2 (4%) 2 (4%) (50) 5 (10%) | 1 (2%) 6 (13%) (49) 1 (2%) (49) | 1 (2%) 2 (4%) (50) 3 (6%) | 2 (4%) 6 (12%) (49) |
| Clitoral gland Hyperplasia Inflammation, chronic active Ovary Cyst Uterus Hydrometra Cervix, hypertrophy Hematopoietic System | 2 (4%) 2 (4%) (50) 5 (10%) | 1 (2%) 6 (13%) (49) 1 (2%) (49) | 1 (2%) 2 (4%) (50) 3 (6%) | 2 (4%) 6 (12%) (49) |
| Clitoral gland Hyperplasia Inflammation, chronic active Ovary Cyst Uterus Hydrometra | 2 (4%) 2 (4%) (50) 5 (10%) (50) | 1 (2%) 6 (13%) (49) 1 (2%) (49) 1 (2%) | 1 (2%) 2 (4%) (50) 3 (6%) (50) | 2 (4%) 6 (12%) (49) (49) 2 (4%) (50) 1 (2%) |
| Clitoral gland Hyperplasia Inflammation, chronic active Ovary Cyst Uterus Hydrometra Cervix, hypertrophy Hematopoietic System Bone marrow Atrophy Hyperplasia, histiocytic | (49) 2 (4%) (50) 5 (10%) (50) | 1 (2%) 6 (13%) (49) 1 (2%) (49) 1 (2%) | 1 (2%) 2 (4%) (50) 3 (6%) (50) (50) | (49) (49) (2) (49) (2) (4%) (50) (1) (2%) (2%) |
| Clitoral gland Hyperplasia Inflammation, chronic active Ovary Cyst Uterus Hydrometra Cervix, hypertrophy Hematopoietic System Bone marrow Atrophy Hyperplasia, histiocytic Lymph node | 2 (4%) 2 (4%) (50) 5 (10%) (50) | 1 (2%) 6 (13%) (49) 1 (2%) (49) 1 (2%) | 1 (2%) 2 (4%) (50) 3 (6%) (50) | 2 (4%) 6 (12%) (49) (49) 2 (4%) (50) 1 (2%) |
| Clitoral gland Hyperplasia Inflammation, chronic active Ovary Cyst Uterus Hydrometra Cervix, hypertrophy Hematopoietic System Bone marrow Atrophy Hyperplasia, histiocytic Lymph node Renal, hemorrhage | (49) 2 (4%) (50) 5 (10%) (50) (49) 2 (4%) | 1 (2%) 6 (13%) (49) 1 (2%) (49) 1 (2%) (49) (49) | (50) (50) (50) (50) (50) (50) (50) (50) | (49) (49) (2 (4%) (49) 2 (4%) (50) 1 (2%) 1 (2%) (2) |
| Clitoral gland Hyperplasia Inflammation, chronic active Ovary Cyst Uterus Hydrometra Cervix, hypertrophy Hematopoietic System Bone marrow Atrophy Hyperplasia, histiocytic Lymph node Renal, hemorrhage Lymph node, mandibular | (49) 2 (4%) (50) 5 (10%) (50) | 1 (2%) 6 (13%) (49) 1 (2%) (49) 1 (2%) | 1 (2%) 2 (4%) (50) 3 (6%) (50) (50) | (49) (49) (2) (49) (2) (50) (50) (1) (2%) (2) (45) |
| Clitoral gland Hyperplasia Inflammation, chronic active Ovary Cyst Uterus Hydrometra Cervix, hypertrophy Hematopoietic System Bone marrow Atrophy Hyperplasia, histiocytic Lymph node Renal, hemorrhage Lymph node, mandibular Infiltration cellular, plasma cell | (49) 2 (4%) (50) 5 (10%) (50) (49) 2 (4%) (2) (44) | 1 (2%) 6 (13%) (49) 1 (2%) (49) 1 (2%) (49) (49) (3) 1 (33%) (40) | (50) (50) (50) (50) (50) (50) (50) (47) | (49) (49) (49) 2 (4%) (50) 1 (2%) 1 (2%) (2) (45) 1 (2%) |
| Clitoral gland Hyperplasia Inflammation, chronic active Ovary Cyst Uterus Hydrometra Cervix, hypertrophy Hematopoietic System Bone marrow Atrophy Hyperplasia, histiocytic Lymph node Renal, hemorrhage Lymph node, mandibular Infiltration cellular, plasma cell Lymph node, mesenteric | (49) 2 (4%) (50) 5 (10%) (50) (49) 2 (4%) | (49) (3) (49) (49) (49) (49) (49) | (50) (50) (50) (50) (50) (50) (50) (50) | (49) (49) (49) 2 (4%) (50) 1 (2%) 1 (2%) (2) (45) 1 (2%) (48) |
| Clitoral gland Hyperplasia Inflammation, chronic active Ovary Cyst Uterus Hydrometra Cervix, hypertrophy Hematopoietic System Bone marrow Atrophy Hyperplasia, histiocytic Lymph node Renal, hemorrhage Lymph node, mandibular Infiltration cellular, plasma cell Lymph node, mesenteric Hemorrhage | (49) 2 (4%) (50) 5 (10%) (50) (49) 2 (4%) (2) (44) | 1 (2%) 6 (13%) (49) 1 (2%) (49) 1 (2%) (49) (49) (3) 1 (33%) (40) | (50) (50) (50) (50) (50) (50) (50) (47) | (50) (49) (50) 1 (2%) 1 (2%) (2) (45) 1 (2%) (48) 1 (2%) |
| Clitoral gland Hyperplasia Inflammation, chronic active Ovary Cyst Uterus Hydrometra Cervix, hypertrophy Hematopoietic System Bone marrow Atrophy Hyperplasia, histiocytic Lymph node Renal, hemorrhage Lymph node, mandibular Infiltration cellular, plasma cell Lymph node, mesenteric Hemorrhage Infiltration cellular, eosinophil | (49) (2 (4%) (50) (5 (10%) (50) (49) (2 (4%) (2) (44) (49) | (49) (3) (49) (3) (49) (49) (49) (49) (49) (49) (40) | (50) (50) (50) (50) (50) (1) (2%) (3) (47) (50) | (50) (49) (49) (2 (4%) (50) 1 (2%) 1 (2%) (2) (45) 1 (2%) (48) 1 (2%) 1 (2%) |
| Clitoral gland Hyperplasia Inflammation, chronic active Ovary Cyst Uterus Hydrometra Cervix, hypertrophy Hematopoietic System Bone marrow Atrophy Hyperplasia, histiocytic Lymph node Renal, hemorrhage Lymph node, mandibular Infiltration cellular, plasma cell Lymph node, mesenteric Hemorrhage | (49) 2 (4%) (50) 5 (10%) (50) (49) 2 (4%) (2) (44) | (49) (3) (49) (49) (49) (49) (49) | (50) (50) (50) (50) (50) (50) (50) (47) | (4%) 6 (12%) (49) (49) 2 (4%) (50) 1 (2%) 1 (2%) (2) (45) 1 (2%) (48) 1 (2%) |

TABLE B5
Summary of the Incidence of Nonneoplastic Lesions in Female Rats in the 2-Year Inhalation Study of Cobalt Sulfate Heptahydrate

| | Chamber Control | 0.3 mg/m ³ | 1.0 mg/m ³ | 3.0 mg/m ³ |
|---|------------------------|-----------------------|-----------------------|-----------------------|
| Hematopoietic System (continued) | | | | |
| Spleen | (49) | (48) | (50) | (49) |
| Accessory spleen | 1 (2%) | 2 (4%) | 0 (10) | |
| Fibrosis | 0 (00/) | 4 (8%) | 2 (4%) | 0 (00/) |
| Hematopoietic cell proliferation Hemorrhage | 3 (6%) 2 (4%) | 2 (4%) | 4 (8%) 3 (6%) | 3 (6%) 1 (2%) |
| Hyperplasia, focal | ۵ (4/0) | | 3 (0%) | 1 (2%) |
| Necrosis | | | | 1 (2%) |
| Thrombosis | | | | 1 (2%) |
| ntegumentary System | | | | |
| Mammary gland | (50) | (49) | (50) | (49) |
| Galactocele | (/ | 2 (4%) | 1 (2%) | 1 (2%) |
| Inflammation, chronic active | | , , | ` ' | 1 (2%) |
| Skin | (50) | (49) | (50) | (50) |
| Hyperkeratosis | | 1 (2%) | | 4 (00/) |
| Inflammation, chronic | | 4 (00/) | 0 (00/) | 1 (2%) |
| Inflammation, chronic active | | 4 (8%) | 3 (6%) | 3 (6%) |
| Musculoskeletal System | | | | |
| Bone | (50) | (49) | (50) | (50) |
| Hyperostosis | 4 (8%) | 5 (10%) | 5 (10%) | 3 (6%) |
| Nervous System | | | | |
| Brain | (50) | (49) | (50) | (50) |
| Gliosis | , | ` , | , , | 1 (2%) |
| Hemorrhage | 2 (4%) | | | |
| Respiratory System | | | | |
| Larynx | (50) | (49) | (50) | (50) |
| Epiglottis, metaplasia, squamous | 1 (2%) | 22 (45%) | 39 (78%) | 48 (96%) |
| Lung | (50) | (49) | (50) | (50) |
| Congestion, chronic | | 1 (2%) | 4 (00) | |
| Cyst | | | 1 (2%) | 1 (00/) |
| Metaplasia, osseous | | 1 (90/) | 0 (100/) | 1 (2%) |
| Metaplasia, squamous Pigmentation, hemosiderin | | 1 (2%) 1 (2%) | 8 (16%) | 3 (6%) |
| Proteinosis | | 36 (73%) | 49 (98%) | 49 (98%) |
| Alveolar epithelium, hyperplasia | 15 (30%) | 7 (14%) | 20 (40%) | 33 (66%) |
| Alveolar epithelium, hyperplasia, atypical | 10 (00/0) | (11/0) | 3 (6%) | 5 (10%) |
| Alveolar epithelium, metaplasia | 2 (4%) | 47 (96%) | 50 (100%) | 49 (98%) |
| Alveolus, inflammation, granulomatous | 9 (18%) | 47 (96%) | 50 (100%) | 49 (98%) |
| Interstitium, fibrosis | 7 (14%) | 47 (96%) | 50 (100%) | 49 (98%) |
| Perivascular, inflammation, chronic active | | | | 1 (2%) |

TABLE B5
Summary of the Incidence of Nonneoplastic Lesions in Female Rats in the 2-Year Inhalation Study of Cobalt Sulfate Heptahydrate

| | Chamber | Control | 0.3 | mg/m³ | 1.0 | mg/m³ | 3.0 | mg/m³ |
|--|---------|---------|------|-------------------------|------|------------------|------|----------------|
| Respiratory System (continued) | | | | | | | | |
| Nose | (50) | | (49) | | (50) | | (50) | |
| Inflammation, suppurative | 6 (| (12%) | 10 | (20%) | | (4%) | | (8%) |
| Thrombosis | | (8%) | | (8%) | 3 | (6%) | 2 | (4%) |
| Lateral wall, hyperplasia | | (2%) | | (16%) | | (52%) | | (76%) |
| Lateral wall, metaplasia, squamous | 1 (| (2%) | | (2%) | 4 | (8%) | 10 | (20%) |
| Nasolacrimal duct, metaplasia, squamous | | | | (2%) | | | | |
| Olfactory epithelium, atrophy | | (10%) | | (59%) | | (92%) | | (94%) |
| Olfactory epithelium, metaplasia | | (4%) | 2 | (4%) | 3 | (6%) | 40 | (80%) |
| Respiratory epithelium, hyperplasia, focal | | (2%) | | | | | | |
| Respiratory epithelium, metaplasia, squamou | ıs 2 (| (4%) | | | | | | |
| Pleura | | | (1) | | | | | |
| Special Senses System Eye Cataract Cornea, edema Retina, atrophy | | (100%) | 1 | (80%) (20%) (80%) | | (100%) (100%) | | (67%) (33%) |
| Urinary System | | | | | | | | |
| Kidney | (49) | | (49) | | (50) | | (48) | ,· |
| Hyperplasia, stromal | | /·\ | | | | | 1 | (' - / |
| Infarct | | (2%) | | 4 | | (4%) | | (4%) |
| Nephropathy | 47 | (96%) | 48 | (98%) | | (90%) | 48 | (100%) |
| Renal tubule, hyperplasia | | | | | 1 | (2%) | | |

APPENDIX C SUMMARY OF LESIONS IN MALE MICE IN THE 2-YEAR INHALATION STUDY OF COBALT SULFATE HEPTAHYDRATE

| TABLE C1 | Summary of the Incidence of Neoplasms in Male Mice | |
|-----------|--|-----|
| | in the 2-Year Inhalation Study of Cobalt Sulfate Heptahydrate | 140 |
| TABLE C2 | Individual Animal Tumor Pathology of Male Mice | |
| | in the 2-Year Inhalation Study of Cobalt Sulfate Heptahydrate | 144 |
| TABLE C3 | Statistical Analysis of Primary Neoplasms in Male Mice | |
| | in the 2-Year Inhalation Study of Cobalt Sulfate Heptahydrate | 164 |
| TABLE C4a | Historical Incidence of Alveolar/bronchiolar Neoplasms | |
| | in Chamber Control Male B6C3F ₁ Mice | 168 |
| TABLE C4b | Historical Incidence of Hemangiosarcoma of the Liver | |
| | in Chamber Control Male B6C3F ₁ Mice | 168 |
| TABLE C5 | Summary of the Incidence of Nonneoplastic Lesions in Male Mice | |
| | in the 2-Year Inhalation Study of Cobalt Sulfate Heptahydrate | 169 |

TABLE C1 Summary of the Incidence of Neoplasms in Male Mice in the 2-Year Inhalation Study of Cobalt Sulfate Heptahydrate^a

| Disposition Summary | | | | |
|---|----------------|----------|----------|----------|
| | | | | |
| Animals initially in study | 50 | 50 | 50 | 50 |
| Early deaths | | 00 | | |
| Accidental deaths | 1 | | | 1 |
| Moribund | 19 | 16 | 17 | 23 |
| Natural deaths | 8 | 3 | 9 | 6 |
| Survivors | | | | |
| Terminal sacrifice | 22 | 31 | 24 | 20 |
| Animals examined microscopically | 50 | 50 | 50 | 50 |
| Alimentary System | | | | |
| Intestine large, cecum | (45) | (49) | (45) | (46) |
| Intestine small, duodenum | (45) | (49) | (42) | (45) |
| Polyp adenomatous | ` ' | 1 (2%) | ` ' | ` ' |
| Intestine small, jejunum | (45) | (48) | (42) | (45) |
| Carcinoma | , , | 1 (2%) | , , | , , |
| Intestine small, ileum | (45) | (49) | (43) | (44) |
| Liver | (50) | (50) | (50) | (50) |
| Hemangiosarcoma | 2 (4%) | 4 (8%) | 8 (16%) | 7 (14%) |
| Hepatoblastoma | 4 (8%) | | 2 (4%) | 2 (4%) |
| Hepatocellular carcinoma | 16 (32%) | 32 (64%) | 29 (58%) | 26 (52%) |
| Hepatocellular carcinoma, multiple | 7 (14%) | 1 (2%) | 1 (2%) | 4 (8%) |
| Hepatocellular adenoma | 14 (28%) | 12 (24%) | 16 (32%) | 6 (12%) |
| Hepatocellular adenoma, multiple | 8 (16%) | 9 (18%) | 9 (18%) | 7 (14%) |
| Hepatocholangiocarcinoma | 1 (2%) | | | |
| Histiocytic sarcoma | 1 (2%) | | | 1 (2%) |
| Sarcoma | | | | 1 (2%) |
| Mesentery | (3) | (4) | (5) | (4) |
| Hemangiosarcoma | | 1 (25%) | | 1 (25%) |
| Hepatocellular carcinoma, metastatic, live | | | 1 (20%) | |
| Hepatocholangiocarcinoma, metastatic, liv | ver 1 (33%) | | | |
| Sarcoma, metastatic, liver | (10) | (7.0) | (10) | 1 (25%) |
| Pancreas | (48) | (50) | (49) | (50) |
| Histiocytic sarcoma | 1 (2%) | | | 1 (00/) |
| Sarcoma, metastatic, liver | (40) | (50) | (50) | 1 (2%) |
| Stomach, forestomach | (49) | (50) | (50) | (50) |
| Sarcoma, metastatic, liver | | 9 (40/) | | 1 (2%) |
| Squamous cell carcinoma | | 2 (4%) | 1 (99/) | |
| Squamous cell papilloma | (48) | (50) | 1 (2%) | (50) |
| Stomach, glandular Histiocytic sarcoma | (48) 1 (2%) | (30) | (50) | (30) |
| Serosa, hepatocellular carcinoma, metasta | | | | |
| liver | шс, | 1 (2%) | | |
| nvei | | 1 (270) | | |
| Cardiovascular System Heart | (50) | (50) | (50) | (50) |
| nearr Alveolar/bronchiolar carcinoma, metastat | | (30) | (30) | (30) |
| lung | ιι, | | | 1 (2%) |
| Hemangiosarcoma | | 1 (2%) | | 1 (2/0) |
| Sarcoma, metastatic, liver | | 1 (2/0) | | 1 (2%) |

TABLE C1
Summary of the Incidence of Neoplasms in Male Mice in the 2-Year Inhalation Study of Cobalt Sulfate Heptahydrate

| | Chamber Control | 0.3 mg/m ³ | 1.0 mg/m ³ | 3.0 mg/m ³ |
|--|-----------------|-----------------------|-----------------------|-----------------------|
| Endocrine System | | | | |
| Adrenal cortex | (49) | (50) | (49) | (50) |
| Hepatocholangiocarcinoma, metastatic, liver Adrenal medulla | 1 (2%) (48) | (50) | (49) | (50) |
| Mienai meduna Hepatocholangiocarcinoma, metastatic, liver | | (30) | (49) | (30) |
| Pheochromocytoma benign | 1 (2%) | | | 1 (2%) |
| slets, pancreatic | (48) | (50) | (49) | (50) |
| Adenoma Thyroid gland | (49) | 1 (2%) (50) | (50) | (50) |
| Follicular cell, adenoma | (10) | (00) | (00) | 1 (2%) |
| Follicular cell, carcinoma | | | 1 (2%) | |
| General Body System | | | | |
| eritoneum | (1) | | | |
| Hepatocholangiocarcinoma, metastatic, liver Fissue NOS | 1 (100%) | | (1) | |
| Hemangioma | 1 (100%) | | (-) | |
| Genital System | | | | |
| Epididymis | (49) | (50) | (50) | (50) |
| Leiomyoma | (40) | (50) | 1 (2%) | (50) |
| estes Interstitial cell, adenoma | (49) | (50) 1 (2%) | (50) | (50) |
| Hematopoietic System Sone marrow Hemangiosarcoma | (49) | (50) 2 (4%) | (50) | (50) 1 (2%) |
| Lymph node Iliac, sarcoma, metastatic, liver | (1) | (1) | (2) | (2) 1 (50%) |
| Renal, histiocytic sarcoma | 1 (100%) | | | 1 (3070) |
| Lymph node, bronchial | (21) | (24) | (28) | (25) |
| Alveolar/bronchiolar carcinoma, metastatic, | | | | 1 (404) |
| lung Histiocytic sarcoma | 1 (5%) | | | 1 (4%) |
| Sarcoma, metastatic, liver | | | | 1 (4%) |
| Lymph node, mesenteric | (49) | (48) | (43) | (47) |
| Hemangiosarcoma Hepatoblastoma, metastatic, liver | 1 (2%) | 1 (2%) | | |
| Histiocytic sarcoma | 1 (2%) | | | |
| Sarcoma, metastatic, liver | (49) | (90) | (91) | 1 (2%) |
| ymph node, mediastinal Alveolar/bronchiolar carcinoma, metastatic, | (43) | (28) | (31) | (35) 1 (3%) |
| lung Hepatocellular carcinoma, metastatic, liver | 1 (2%) | | | 1 (3/0) |
| Hepatocholangiocarcinoma, metastatic, liver | 1 (2%) | | | |
| Histiocytic sarcoma | 1 (2%) | | | 1 (00/) |
| Sarcoma, metastatic, liver | (47) | (50) | (49) | 1 (3%) (50) |
| pleen Hemangiosarcoma | (47) 1 (2%) | (50) 3 (6%) | (49) 1 (2%) | 2 (4%) |
| Histiocytic sarcoma | 1 (2%) | 0 (0,0) | 1 (2/0) | 1 (2%) |
| Thymus | (28) | (31) | (33) | (28) |

TABLE C1
Summary of the Incidence of Neoplasms in Male Mice in the 2-Year Inhalation Study of Cobalt Sulfate Heptahydrate

| | Chamber Control | 0.3 mg/m ³ | 1.0 mg/m ³ | 3.0 mg/m ³ |
|--|-------------------|-----------------------|-----------------------|-----------------------|
| Integumentary System | (40) | (50) | (40) | (40) |
| Skin Hemangioma | (49) 1 (2%) | (50) | (49) | (49) |
| Hemangiosarcoma | 1 (2%) | 1 (2%) | | 2 (4%) |
| Subcutaneous tissue, carcinoma Subcutaneous tissue, sarcoma | 1 (2%) | | | 1 (2%) |
| Musculoskeletal System | () | (7.1) | (11.1) | 4 |
| Bone Hemangiosarcoma | (50) | (50) | (50) | (50) 1 (2%) |
| Skeletal muscle | (1) | | | (2) |
| Alveolar/bronchiolar carcinoma, metastatic, lung | | | | 1 (50%) |
| Hepatocholangiocarcinoma, metastatic, live | 1 (100%) | | | 1 (30%) |
| Nervous System None | | | | |
| Respiratory System | 4 | | | |
| Larynx Lung | (48) (50) | (49) (50) | (48) (50) | (49) (50) |
| Alveolar/bronchiolar adenoma | 9 (18%) | 9 (18%) | 11 (22%) | 13 (26%) |
| Alveolar/bronchiolar adenoma, multiple | 2 (60/) | 3 (6%) | 2 (4%) | 5 (10%) |
| Alveolar/bronchiolar carcinoma Alveolar/bronchiolar carcinoma, multiple | 3 (6%) 1 (2%) | 5 (10%) | 5 (10%) 2 (4%) | 9 (18%) 2 (4%) |
| Hemangiosarcoma, metastatic, liver | | | | 1 (2%) |
| Hepatoblastoma, metastatic, liver Hepatocellular carcinoma, metastatic, liver | 1 (2%) 5 (10%) | 5 (10%) | 6 (12%) | 7 (14%) |
| Histiocytic sarcoma | 1 (2%) | 3 (1070) | 0 (12/0) | 7 (1470) |
| Nose | (50) | (50) | (48) | (49) |
| Trachea | (49) | (50) | (50) | (50) |
| Special Senses System Harderian gland | (4) | (4) | (4) | (6) |
| Adenoma | 4 (100%) | 2 (50%) | 2 (50%) | 1 (17%) |
| Urinary System | | | | |
| Kidney Alveolar/bronchiolar carcinoma, metastatic, | (49) | (50) | (50) | (50) |
| lung | | | | 1 (2%) |
| Histiocytic sarcoma | | 1 (90/) | | 1 (2%) |
| Renal tubule, adenoma | | 1 (2%) | | 1 (2%) |
| Systemic Lesions Multiple organs ^b | (50) | (50) | (50) | (50) |
| Histiocytic sarcoma | 1 (2%) | | | 1 (2%) |
| Lymphoma malignant | 1 (2%) | 1 (2%) | 1 (2%) | |

TABLE C1 Summary of the Incidence of Neoplasms in Male Mice in the 2-Year Inhalation Study of Cobalt Sulfate Heptahydrate

| | Chamber Control | 0.3 mg/m ³ | 1.0 mg/m ³ | 3.0 mg/m ³ |
|---|-----------------|-----------------------|-----------------------|-----------------------|
| Neoplasm Summary | | | | |
| Total animals with primary neoplasms ^c | 49 | 48 | 47 | 46 |
| Total primary neoplasms | 77 | 94 | 92 | 95 |
| Total animals with benign neoplasms | 30 | 30 | 30 | 27 |
| Total benign neoplasms | 38 | 39 | 42 | 35 |
| Total animals with malignant neoplasms | 33 | 39 | 41 | 38 |
| Total malignant neoplasms | 39 | 55 | 50 | 60 |
| Total animals with metastatic neoplasms | 7 | 6 | 7 | 9 |
| Total metastatic neoplasms | 14 | 6 | 7 | 21 |

Number of animals examined microscopically at the site and the number of animals with neoplasm Number of animals with any tissue examined microscopically Primary neoplasms: all neoplasms except metastatic neoplasms

TABLE C2 Individual Animal Tumor Pathology of Male Mice in the 2-Year Inhalation Study of Cobalt Sulfate Heptahydrate: **Chamber Control**

| Number of Days on Study | 4 4 9 | 4 7 0 | 4 8 2 | 4 8 6 | 5 1 6 | 5 3 3 | 4 | 4 | 5 5 5 | 5 7 5 | 5 7 9 | 6 0 0 | 6 0 0 | 6 1 1 | 6 4 0 | 6 4 3 | 6 4 9 | 6 5 1 | 6 5 2 | 6 5 2 | 6 7 6 | 6 8 0 | 6 8 5 | 6 8 6 | 6 8 6 | |
|---|-------------|-------------|-------------|-------------|-------------|-------------|--------|---|-------------|-------------|-------------|-------------|-------------|-------------|-------------|-------------|-------------|-------------|-------------|-------------|-------------|-------------|-------------|-------------|-------------|--|
| Carcass ID Number | 0 1 5 | 0 0 7 | 0 3 3 | 0 4 4 | 0 4 2 | 4 | 1 | 1 | 2 | 0 | 0 4 7 | 0 0 4 | 0 1 0 | 0 5 0 | | 4 | 0 2 8 | 0 1 3 | 0 0 1 | 3 | 0 2 6 | 0 0 5 | 0 2 5 | 0 1 2 | 0 3 8 | |
| Alimentary System Esophagus | + | + | A | | + | + | | | | | | | | | | | | | | | | | | | | |
| Gallbladder | | + | A | Ā | | Ā | | | + | + | + | + | + | + | + | + | + | Α | + | + | + | + | + 1.4 | + | + | |
| | + | + | A | | | | | | | | M | | + | + | + | A | + | A | + | M | | + | M | + | + | |
| Intestine large, colon | + | + | | | | | | | | + | + | + | + | + | + | + | + | + | + | + | + | + | + | + | + | |
| Intestine large, rectum | + | + | A | + | + | | | + | + | + | + | + | + | + | + | + | + | + | + | + | + | + | + | + | + | |
| Intestine large, cecum | + | + | | A | | | | | | + | + | + | + | + | + | A | + | + | + | + | + | + | Α | + | + | |
| Intestine small, duodenum | + | + | | | + | | | | | + | + | + | + | + | | A | + | + | + | + | + | + | + | + | + | |
| Intestine small, jejunum | + | + | | | + | | | | | | + | + | + | + | + | A | + | + | + | + | + | + | + | + | + | |
| Intestine small, ileum | + | + | | A | + | A | | | | + | + | + | + | + | + | A | + | + | + | + | + | + | + | + | + | |
| Liver | + | + | + | + | + | + | + | + | + | + | + | + | + | + | + | + | + | + | + | + | + | + | + | + | + | |
| Hemangiosarcoma | | | | | | v | | | | | v | | | | | | | | 37 | | | | | | | |
| Hepatoblastoma | | | X | | v | X | v | | v | v | X | | v | | 37 | 37 | | | X | | | 17 | 17 | | 37 | |
| Hepatocellular carcinoma | | | Λ | | X | | X | X | X | X | | | X | | X | X | | | | | | X | X | | X | |
| Hepatocellular carcinoma, multiple | | | | v | | | | Λ | | | v | | | | | | | | | | | | | X | 37 | |
| Hepatocellular adenoma | | v | | X | | | | | | | X | v | | | | | 37 | | | | | 37 | | | X | |
| Hepatocellular adenoma, multiple | | X | | | | | v | | | | | X | | | | | X | | | | | X | | | | |
| Hepatocholangiocarcinoma | | | | | | | X | | | | | | | | | | | | | | | | | | | |
| Histiocytic sarcoma | | | | | | | | | | | | | | | | | | | | | | | | | | |
| Mesentery | | | | | | | + | | | | | | | | | | | | | | | | | | | |
| Hepatocholangiocarcinoma, metastatic, liver | | | | | | | X | | | | | | | | | | | | | | | | | | | |
| Pancreas | + | + | Α | + | + | + | A | + | + | + | + | + | + | + | + | + | + | + | + | + | + | + | + | + | + | |
| Histiocytic sarcoma | | | | | | | | | | | | | | | | | | | | | | | | | | |
| Salivary glands | + | + | A | + | + | + | + | + | + | + | + | + | + | + | + | + | + | + | + | + | + | + | + | + | + | |
| Stomach, forestomach | + | + | A | + | + | + | + | + | + | + | + | + | + | + | + | + | + | + | + | + | + | + | + | + | + | |
| Stomach, glandular Histiocytic sarcoma | + | + | А | A | + | + | + | + | + | + | + | + | + | + | + | + | + | + | + | + | + | + | + | + | + | |
| Cardiovascular System | | | | | | | | | | | | | | | | | | | | | | | | | | |
| Heart | + | + | + | + | + | + | + | + | + | + | + | + | + | + | + | + | + | + | + | + | + | + | + | + | + | |
| Endocrine System | | | | | | | | | | | | | | | | | | | | | | | | | | |
| Adrenal cortex | | | ٨ | | , | | | | | | , | | | | , | | , | | | | | | | | | |
| | + | + | А | + | + | + | | + | + | + | + | + | + | + | + | + | + | + | + | + | + | + | + | + | + | |
| Hepatocholangiocarcinoma, metastatic, liver | | | ۸ | | | | X | | | | | | | | | | | | | | | | | | | |
| Adrenal medulla | + | + | Α | + | + | + | + V | + | + | + | + | + | + | + | + | + | + | + | + | + | + | + | + | + | + | |
| Hepatocholangiocarcinoma, metastatic, liver | | | | | | | X | | | | | | | | | | | | | | | | | | | |
| Pheochromocytoma benign | | | ٨ | | | | ٨ | | | | | | | | | | | | | | | | | | | |
| Islets, pancreatic | + M | | | | + M | | | | | | | | + | + | + | + | + | + | + | + | + | + | + | + | + | |
| Parathyroid gland | IVI | | | | M | | M | | | | | | M | + | M | | M | + | + | M | + | M | + | M | + | |
| Pituitary gland | + | + | A | | + | + | + | + | + | + | + | + | + | + | M | | + | + | + | + | + | + | + | + | + | |
| Thyroid gland | + | + | А | + | + | + | + | + | + | + | + | + | + | + | + | + | + | + | + | + | + | + | + | + | + | |
| General Body System | | | | | | | | | | | | | | | | | | | | | | | | | | |
| Peritoneum | | | | | | | + | | | | | | | | | | | | | | | | | | | |
| Hepatocholangiocarcinoma, metastatic, liver | | | | | | | X | | | | | | | | | | | | | | | | | | | |
| Tissue NOS | | | | | | | | | | | | | | | | | | | | | | | | | | |
| Hemangioma | | | | | | | | | | | | | | | | | | | | | | | | | | |

+: Tissue examined microscopically A: Autolysis precludes examination

M: Missing tissue I: Insufficient tissue

X: Lesion present Blank: Not examined

TABLE C2
Individual Animal Tumor Pathology of Male Mice in the 2-Year Inhalation Study of Cobalt Sulfate Heptahydrate: Chamber Control

| | 7 | 7 | 7 | 7 | 7 | 7 | 7 | 7 | 7 | 7 | 7 | 7 | 7 | 7 | 7 | 7 | 7 | 7 | 7 | 7 | 7 | 7 | 7 | 7 | 7 | |
|---|--------|--------|--------|---|---|---|---|---|---|---|---|---|---|---|---|--------|--------|--------|--------|--------|--------|--------|--------|--------|--------|----------|
| Number of Days on Study | 0 8 | 1 1 | 2 5 | 3 | 3 | 3 | 3 | 3 | 3 | 3 | 3 | 3 | 3 | 3 | 3 | 3 4 | |
| | 0 | 0 | 0 | 0 | 0 | 0 | 0 | 0 | 0 | 0 | 0 | 0 | 0 | 0 | 0 | 0 | 0 | 0 | 0 | 0 | 0 | 0 | 0 | 0 | 0 | Total |
| Carcass ID Number | 2 | 3 | 4 | 0 | 1 | 1 | 1 | 2 | 2 | 2 | 2 | 3 | 3 | 4 | 4 | 0 | 0 | 0 | 1 | 3 | 3 | 3 | 3 | 4 | 4 | Tissues/ |
| | 2 | 6 | 0 | 8 | 1 | 4 | 8 | 0 | 1 | 3 | 4 | 0 | 5 | 1 | 5 | 2 | 3 | 6 | 7 | 1 | 4 | 7 | 9 | 6 | 9 | Tumors |
| Alimentary System | | | | | | | | | | | | | | | | | | | | | | | | | | |
| Esophagus | + | + | + | + | + | + | + | + | + | + | + | + | + | + | + | + | + | + | + | + | + | + | + | + | + | 49 |
| Gallbladder | + | + | M | + | + | + | + | + | + | + | + | + | + | + | + | + | M | M | + | + | + | + | + | + | + | 37 |
| Intestine large, colon | + | + | + | + | + | + | + | + | + | + | + | + | + | + | + | + | + | + | + | + | + | + | + | + | + | 48 |
| Intestine large, rectum | + | + | + | + | + | + | + | + | + | + | + | + | + | + | + | + | + | + | + | + | + | + | + | + | + | 48 |
| Intestine large, cecum | + | + | + | + | + | + | + | + | + | + | + | + | + | + | + | + | + | + | + | + | + | + | + | + | + | 45 |
| Intestine small, duodenum | + | + | + | + | + | + | + | + | + | + | + | + | + | + | + | + | + | + | + | + | + | + | + | + | + | 45 |
| Intestine small, jejunum | + | + | + | + | + | + | + | + | + | + | + | + | + | + | + | + | + | + | + | + | + | + | + | + | + | 45 |
| Intestine small, ileum | + | + | + | + | + | + | + | + | + | + | + | + | + | + | + | + | + | + | + | + | + | + | + | + | + | 45 |
| Liver | + | + | + | + | + | + | + | + | + | + | + | + | + | + | + | + | + | + | + | + | + | + | + | + | + | 50 |
| Hemangiosarcoma | | | | X | | | | | | | | X | | | | | | | | | | | | | | 2 |
| Hepatoblastoma | | | | | X | | | | | | | | | | | | | | | | | | | | | 4 |
| Hepatocellular carcinoma | X | | | | | | | | | | | X | | X | | | | | | | | X | | | X | 16 |
| Hepatocellular carcinoma, multiple | | | | | | | | X | | | X | | | | | | X | X | | | | | | | | 7 |
| Hepatocellular adenoma | | | X | | | X | | | X | | X | | | | | X | | | X | X | X | X | X | | X | 14 |
| Hepatocellular adenoma, multiple | | | | | X | | | X | | X | | | X | | | | | | | | | | | | | 8 |
| Hepatocholangiocarcinoma | | ٠, | | | | | | | | | | | | | | | | | | | | | | | | 1 |
| Histiocytic sarcoma | | X | | | | | | | | | | | | | | | | | | | | | | | | 1 |
| Mesentery | + | | | | | | | | | | | | | | | | | | + | | | | | | | 3 |
| Hepatocholangiocarcinoma, metastatic, liver | | | | | | | | | | | | | | | | | | | | | | | | | | 1 |
| Pancreas | + | + | + | + | + | + | + | + | + | + | + | + | + | + | + | + | + | + | + | + | + | + | + | + | + | 48 |
| Histiocytic sarcoma | | X | | | | | | | | | | | | | | | | | | | | | | | | 1 |
| Salivary glands | + | + | + | + | + | + | + | + | | | + | + | + | + | + | + | + | + | | + | + | + | + | + | + | 46 |
| Stomach, forestomach | + | + | + | + | + | + | + | + | + | + | + | + | + | + | + | + | + | + | + | + | + | + | + | + | + | 49 |
| Stomach, glandular | + | + X | + | + | + | + | + | + | + | + | + | + | + | + | + | + | + | + | + | + | + | + | + | + | + | 48 |
| Histiocytic sarcoma | | Λ | | | | | | | | | | | | | | | | | | | | | | | | 1 |
| Cardiovascular System Heart | | | | | | | | | | | | | | | | | | | | | | | | | | 50 |
| Heart | | + | + | + | + | + | + | + | + | + | + | + | + | + | + | + | + | + | + | + | + | + | + | + | + | 50 |
| Endocrine System | | | | | | | | | | | | | | | | | | | | | | | | | | _ |
| Adrenal cortex | + | + | + | + | + | + | + | + | + | + | + | + | + | + | + | + | + | + | + | + | + | + | + | + | + | 49 |
| Hepatocholangiocarcinoma, metastatic, liver | | | | | | | | | | | | | | | | | | | | | | | | | | 1 |
| Adrenal medulla | + | + | + | + | + | + | + | + | + | + | + | + | + | + | + | + | + | + | M | + | + | + | + | + | + | 48 |
| Hepatocholangiocarcinoma, metastatic, liver | | | | | | | | | | | | | | | | | | | | | | | | | | 1 |
| Pheochromocytoma benign | | | | | | | | X | | | | | | | | | | | | | | | | | | 1 |
| Islets, pancreatic | + | + | + | + | + | + | | | + | + | + | + | + | + | + | + | + | + | + | + | + | + | + | + | + | 48 |
| Parathyroid gland | M | M | M | M | M | + | M | M | M | + | + | M | M | + | + | M | M | + | + | + | M | + | + | M | | 19 |
| Pituitary gland | + | + | + | + | + | + | + | + | + | + | + | + | + | + | + | + | + | + | + | + | + | + | + | + | + | 48 |
| Thyroid gland | + | + | + | + | + | + | + | + | + | + | + | + | + | + | + | + | + | + | + | + | + | + | + | + | + | 49 |
| General Body System | | | | | | | | | | | | | | | | | | | | | | | | | | |
| Peritoneum | | | | | | | | | | | | | | | | | | | | | | | | | | 1 |
| Hepatocholangiocarcinoma, metastatic, liver | | | | | | | | | | | | | | | | | | | | | | | | | | 1 |
| Tissue NOS | | | | | | | | | | | | | | | + | | | | | | | | | | | 1 |
| Hemangioma | | | | | | | | | | | | | | | X | | | | | | | | | | | 1 |

TABLE C2 Individual Animal Tumor Pathology of Male Mice in the 2-Year Inhalation Study of Cobalt Sulfate Heptahydrate: Chamber Control

| Chamber Control | | | | | | | | | | | | | | | | | | | | | | | | | | |
|---|-------------|-------------|-------------|-------------|-------------|-------------|----|-------------|-------------|-------------|-----|-------------|-------------|-------------|-----|-------------|-------------|-------------|-------------|-------------|-------------|-------------|-------------|-------------|-------------|--|
| Number of Days on Study | 4 4 9 | 4 7 0 | 4 8 2 | 4 8 6 | 5 1 6 | 5 3 3 | | 5 4 1 | 5 5 5 | 5 7 5 | | 6 0 0 | | 6 1 1 | | 6 4 3 | 6 4 9 | 6 5 1 | 6 5 2 | 6 5 2 | 6 7 6 | 6 8 0 | 6 8 5 | 6 8 6 | 6 8 6 | |
| Carcass ID Number | 0 1 5 | 0 0 7 | 0 3 3 | 0 4 4 | 4 | 4 | | 1 | 0 2 9 | 0 | 4 | 0 | 0 1 0 | 5 | 2 | 4 | 0 2 8 | 0 1 3 | 0 | 0 3 2 | 2 | 0 0 5 | 0 2 5 | 1 | | |
| Genital System | | | | | | | | | | | | | | | | | | | | | | | | | | |
| Epididymis | + | + | A | + | + | + | + | + | + | + | + | + | + | + | + | + | + | + | + | + | + | + | + | + | + | |
| Penis | | | | | | | | | | | | | + | | | | | | | | | | | | | |
| Preputial gland Prostate | + | + | | + | + | + | + | + | + | + | + | + | + | + | + | + A | + | + | + | + | + | + | + | + | + | |
| Seminal vesicle | + | | | | + | | | | | | + | + | + | + | + | + | + | | + | + | + | + | + | + | + | |
| Testes | + | + | | + | | | | | + | | + | + | + | + | + | + | + | + | + | + | + | + | + | + | + | |
| Hematopoietic System | | | | | | | | | | | | | | | | | | | | | | | | | | |
| Bone marrow | + | + | Α | + | + | + | + | + | + | + | + | + | + | + | + | + | + | + | + | + | + | + | + | + | + | |
| Lymph node | | · | | · | · | · | · | | · | | · | · | Ċ | Ċ | · | Ċ | Ċ | Ċ | · | · | Ċ | · | · | | · | |
| Renal, histiocytic sarcoma | | | | | | | | | | | | | | | | | | | | | | | | | | |
| Lymph node, bronchial | + | + | M | + | M | + | M | M | M | M | + | + | M | I | + | M | M | + | + | M | + | M | M | M | M | |
| Histiocytic sarcoma | |). <i>I</i> | ٨ | 1.1 | ъ. | Ŋ.f | ъ. | | ъ. | Ŋ. | 1.1 | | + | 1.1 | 1.1 | | 1.1 | 1.1 | |), <i>(</i> | 1,1 | |), A | | | |
| Lymph node, mandibular Lymph node, mesenteric | + | | | | | | | | | | | | + | | | | | | | | | | | | | |
| Hepatoblastoma, metastatic, liver | | | | | Ċ | | | | Ċ | | | | Ċ | Ċ | | | | Ċ | X | | Ċ | Ċ | Ů | · | | |
| Histiocytic sarcoma | | | | | | | | | | | | | | | | | | | | | | | | | | |
| Lymph node, mediastinal | + | M | A | M | + | + | + | + | + | + | + | M | + | + | + | + | + | + | + | + | + | + | + | + | + | |
| Hepatocellular carcinoma, metastatic, liver | | | | | X | | 37 | | | | | | | | | | | | | | | | | | | |
| Hepatocholangiocarcinoma, metastatic, liver Histiocytic sarcoma | | | | | | | X | | | | | | | | | | | | | | | | | | | |
| Spleen | + | + | Α | Α | + | + | + | + | + | + | + | + | + | + | + | + | + | + | + | + | + | + | + | + | + | |
| Hemangiosarcoma | | | | | | | | | | | | | | | | | | X | | | | | | | | |
| Histiocytic sarcoma | | | | | | | | | | | | | | | | | | | | | | | | | | |
| Thymus | M | + | A | + | M | + | + | M | + | M | + | + | + | + | + | M | M | + | + | + | M | I | M | M | M | |
| Integumentary System | | | | | | | | | | | | | | | | | | | | | | | | | | |
| Mammary gland | M | M | M | M | M | M | M | M | M | M | M | M | M | M | M | M | M | M | M | M | M | Μ | M | M | M | |
| Skin | + | + | Α | + | + | + | + | + | + | + | + | + | + | + | + | + | + | + | + | + | + | + | + | + | + | |
| Hemangioma | | | | | | | | | | | | | | | | | | | | | | | | | | |
| Hemangiosarcoma | | | | | | | | | | 37 | | | | | | | | X | | | | | | | | |
| Subcutaneous tissue, sarcoma | | | | | | | | | | X | | | | | | | | | | | | | | | | |
| Musculoskeletal System | | | | | | | | | | | | | | | | | | | | | | | | | | |
| Bone | + | + | + | + | + | + | + | + | + | + | + | + | + | + | + | + | + | + | + | + | + | + | + | + | + | |
| Skeletal muscle | | | | | | | + | | | | | | | | | | | | | | | | | | | |
| Hepatocholangiocarcinoma, metastatic, liver | | | | | | | X | | | | | | | | | | | | | | | | | | | |
| Nervous System | | | | | | | | | | | | | | | | | | | | | | | | | | |
| Brain | + | + | + | + | + | + | + | + | + | + | + | + | + | + | + | + | + | + | + | + | + | + | + | + | + | |
| Respiratory System | | | | | | | | | | | | | | | | | | | | | | | | | | |
| Larynx | + | + | A | + | + | + | + | + | + | + | + | + | + | + | + | + | + | + | + | + | + | + | + | + | + | |
| Lung | + | + | + | + | + | + | + | + | + | + | + | + | + | + | + | + | + | + | + | + | + | + | + | + | + | |
| Alveolar/bronchiolar adenoma | | | | | | | | | | | | X | | | X | | X | | | | | | X | | | |
| Alveolar/bronchiolar carcinoma | X | | | | | | | | | | | 37 | | | | | | | | | | | | | | |
| Alveolar/bronchiolar carcinoma, multiple Hepatoblastoma, metastatic, liver | | | | | | | | | | | | X | | | | | | | X | | | | | | | |
| Hepatocellular carcinoma, metastatic, liver | | | | | X | | | | X | X | | | | | | X | | | Λ | | | | | | | |
| Histiocytic sarcoma | | | | | | | | | | | | | | | | | | | | | | | | | | |
| Nose | + | + | + | + | + | + | + | + | + | + | + | + | + | + | + | + | + | + | + | + | + | + | + | + | + | |
| Trachea | + | + | A | + | + | + | + | + | + | + | + | + | + | + | + | + | + | + | + | + | + | + | + | + | + | |
| | | | | | | | | | | | | | | | | | | | | | | | | | | |

TABLE C2 Individual Animal Tumor Pathology of Male Mice in the 2-Year Inhalation Study of Cobalt Sulfate Heptahydrate: Chamber Control

| Number of Days on Study | 7 0 8 | 7 1 1 | 7 2 5 | 7 3 3 | | 7 3 3 | 7 3 4 | | | | 7 3 4 | 7 3 4 | 7 3 4 | 7 3 4 | 7 3 4 | 7 3 4 | |
|---|-------------|-------------|-------------|-------------|-------------|-------------|-------------|-------------|-------------|-------------|-------------|-------------|-------------|---|-------------|-------------|-------------------|-----|---|-------------|-------------|-------------|-------------|-------------|-------------|-----------------------------|
| Carcass ID Number | 0 2 2 | 0 3 6 | 0 4 0 | 0 0 8 | 0 1 1 | 0 1 4 | 1 | 2 | 2 | 0 2 3 | 0 2 4 | 0 3 0 | 3 | 4 | 4 | 0 | 0 (0 (3 (|) | 1 | 3 | 0 3 4 | 0 3 7 | 0 3 9 | 0 4 6 | 0 4 9 | Total Tissues/ Tumors |
| Genital System | | | | | | | | | | | | | | | | | | | | | | | | | | 40 |
| Epididymis Penis | + | + | + | + | + | + | + | + | + | + | + | + | + | + | + . | + | + - | + - | + | + | + | + | + | + | + | 49 1 |
| Preputial gland | + | + | + | + | + | + | + | + | + | + | + | + | + | + | + - | + | + - | + - | + | + | + | + | + | + | + | 49 |
| Prostate | + | + | + | + | + | + | + | M | + | + | + | + | + | + | Ι . | + | + - | + - | + | + | + | + | + | + | + | 46 |
| Seminal vesicle Testes | + | + | + | + | + | + | + | + | + | + | + | + | + | + | + - | + | + - | + - | + | + | + | + | + | + | + | 48 49 |
| Hematopoietic System | | | | | | | | | | | | | | | | | | | | | | | | | | |
| Bone marrow | + | + | + | + | + | + | + | + | + | + | + | + | + | + | + . | + | + - | + - | + | + | + | + | + | + | + | 49 |
| Lymph node | | + | | | | | | | | | | | | | | | | | | | | | | | | 1 |
| Renal, histiocytic sarcoma Lymph node, bronchial | + | X + | М | ī | М | М | М | + | + | + | М | М | + | ī | +] | M | M 1 | M I | M | + | М | + | + | + | М | 1 21 |
| Histiocytic sarcoma | r | X | 141 | • | . 1 | . 71 | 141 | | | | 171 | 171 | ' | • | | . , . | | | | | 141 | • | , | ' | 111 | 1 |
| Lymph node, mandibular | M | M | + | + | + | + | + | + | + | M | + | M | + | M | M | M | M · | +] | M | M | M | + | + | M | + | 22 |
| Lymph node, mesenteric | + | + | + | + | + | + | + | + | + | + | + | + | + | + | + | + | + - | + | + | + | + | + | + | + | + | 49 |
| Hepatoblastoma, metastatic, liver Histiocytic sarcoma | | X | | | | | | | | | | | | | | | | | | | | | | | | 1 1 |
| Lymph node, mediastinal | + | | M | + | + | + | + | + | + | M | + | + | + | + | +] | M | + - | + - | + | + | + | + | + | + | + | 43 |
| Hepatocellular carcinoma, metastatic, liver | | | | | | | | | | | | | | | | | | | | | | | | | | 1 |
| Hepatocholangiocarcinoma, metastatic, liver | | | | | | | | | | | | | | | | | | | | | | | | | | 1 |
| Histiocytic sarcoma | | X | 3.4 | | | | | | | | | | | | | | | | | | | | | | | 1 47 |
| Spleen Hemangiosarcoma | + | + | IVI | + | + | + | + | + | + | + | + | + | + | + | + - | + | + . | + | + | + | + | + | + | + | + | 1 |
| Histiocytic sarcoma | | X | | | | | | | | | | | | | | | | | | | | | | | | 1 |
| Гһутиѕ | + | | + | + | M | + | M | + | + | + | M | M | + | I | +] | M | +] | [] | M | + | + | + | M | + | + | 28 |
| Integumentary System | | | | | | | | | | | | | | | | | | | | | | | | | | |
| Mammary gland | M | M | M | M | M | | | | | | | | | M | M I | M | M] | M I | M | M | M | M | M | M | M | |
| Skin | + | + | + | + | + V | + | + | + | + | + | + | + | + | + | + - | + | + - | + - | + | + | + | + | + | + | + | 49 |
| Hemangioma Hemangiosarcoma | | | | | X | | | | | | | | | | | | | | | | | | | | | 1 1 |
| Subcutaneous tissue, sarcoma | | | | | | | | | | | | | | | | | | | | | | | | | | 1 |
| Musculoskeletal System | | | | | | | | | | | | | | | | | | | | | | | | | | |
| Bone | + | + | + | + | + | + | + | + | + | + | + | + | + | + | + - | + | + - | + - | + | + | + | + | + | + | + | 50 |
| Skeletal muscle | | | | | | | | | | | | | | | | | | | | | | | | | | 1 |
| Hepatocholangiocarcinoma, metastatic, liver | | | | | | | | | | | | | | | | | | | | | | | | | | 1 |
| Nervous System Brain | | | | | | | | | | | | | | | | | | | | | | | | | | 50 |
| | т | | _ | Т | Т | | Т | Т | Т | Т | Т | Т | | Т | т . | Т | т . | | _ | _ | Т | | Т | | Т | 30 |
| Respiratory System Larynx | + | + | + | + | + | + | + | + | + | + | + | + | + | + | + - | + | + - | + - | + | M | + | + | + | + | + | 48 |
| Lung | + | + | + | + | + | + | + | + | + | + | + | + | + | + | + - | + | + - | | | + | + | + | + | + | + | 50 |
| Alveolar/bronchiolar adenoma | X | | | | | | X | | | | | | X | | | | | | | | X | X | | | | 9 |
| Alveolar/bronchiolar carcinoma | | | | | | | | | | | | | | | | | | | | | | X | | | X | 3 |
| Alveolar/bronchiolar carcinoma, multiple Hepatoblastoma, metastatic, liver | | | | | | | | | | | | | | | | | | | | | | | | | | 1 1 |
| Hepatocellular carcinoma, metastatic, liver | | | | | | | | | | | | | | | | | | X | | | | | | | | 5 |
| Histiocytic sarcoma | | X | | | | | | | | | | | | | | | | - | | | | | | | | 1 |
| Nose | + | + | + | + | + | + | + | + | + | + | + | + | + | + | + | + | + - | + - | + | + | + | + | + | + | + | 50 |
| Trachea | + | + | + | + | + | + | + | + | + | | | | _ | | | | | | _ | _ | _ | | | | | 49 |

TABLE C2
Individual Animal Tumor Pathology of Male Mice in the 2-Year Inhalation Study of Cobalt Sulfate Heptahydrate: Chamber Control

| Number of Days on Study | 4 4 9 | 1 | 4 <i>7</i> 8 | 4 4 8 8 2 (| 4 8 6 | 5 1 6 | 5 3 3 | 5 4 1 | 5 4 1 | 5 5 5 | 5 7 5 | 5 7 9 | 6 0 0 | 6 0 0 | 6 1 1 | 6 4 0 | 6 4 3 | 6 4 9 | 6 5 1 | 6 5 2 | 6 5 2 | 6 7 6 | 6 8 0 | 6 8 5 | 6 8 6 | 6 8 6 | |
|---|-------------|------------|--------------|-------------------|-------------|-------------|-------------|-------------|-------------|-------------|-------------|-------------|-------------|-------------|-------------|-------------|-------------|-------------|-------------|-------------|-------------|-------------|-------------|-------------|-------------|-------------|--|
| Carcass ID Number | 0 1 5 | (|) : | 0 (3 4 | 0 4 4 | 0 4 2 | 0 4 3 | 0 1 6 | 0 1 9 | 0 2 9 | 0 0 9 | 0 4 7 | 0 0 4 | 0 1 0 | 0 5 0 | 0 2 7 | 0 4 8 | 0 2 8 | 0 1 3 | 0 0 1 | 0 3 2 | 0 2 6 | 0 0 5 | 0 2 5 | 0 1 2 | 0 3 8 | |
| Special Senses System Eye Harderian gland Adenoma | | | | | | | | | | | | | | + + X | | | | | | | + X | | | | | + X | |
| Urinary System Kidney Urinary bladder | | + - + - | | | | | | + A | | | | | | + | + | +++ | | ++ | ++ | + | + | + | + | + | + | + | |
| Systemic Lesions Multiple organs Histiocytic sarcoma Lymphoma malignant | 4 | - | + - | + - | + | + | + | + | + | + | + | + | + | + | + | + | + | + | + | + | + | + X | + | + | + | + | |

TABLE C2
Individual Animal Tumor Pathology of Male Mice in the 2-Year Inhalation Study of Cobalt Sulfate Heptahydrate: Chamber Control

| Number of Days on Study | 7 0 8 | 7 1 1 | 7 2 5 | 7 3 3 | 7 3 4 | |
|---|-------------|-------------|-------------|-------------|-------------|-------------|-------------|-------------|-------------|-------------|-------------|-------------|-------------|-------------|-------------|-------------|-------------|-------------|-------------|-------------|-------------|-------------|-------------|-------------|-------------|-----------------------------|
| Carcass ID Number | 0 2 2 | 0 3 6 | 0 4 0 | 0 0 8 | 0 1 1 | 0 1 4 | 0 1 8 | 0 2 0 | 0 2 1 | 0 2 3 | 0 2 4 | 0 3 0 | 0 3 5 | 0 4 1 | 0 4 5 | 0 0 2 | 0 0 3 | 0 0 6 | 0 1 7 | 0 3 1 | 0 3 4 | 0 3 7 | 0 3 9 | 0 4 6 | 0 4 9 | Total Tissues/ Tumors |
| Special Senses System Eye Harderian gland Adenoma | | | | | | | | | | | | | | | | | | | | | | | | + X | | 1 4 4 |
| Urinary System Kidney Urinary bladder | + | +++ | + | + | + | ++ | + | + | + | ++ | + | + | + | + | + | ++ | + | + | + | + | + | + | + | ++ | ++ | 49 46 |
| Systemic Lesions Multiple organs Histiocytic sarcoma Lymphoma malignant | + | + X | + | + | + | + | + | + | + | + | + | + | + | + | + | + | + | + | + | + | + | + | + | + | + | 50 1 1 |

 $\begin{tabular}{ll} TABLE~C2 \\ Individual~Animal~Tumor~Pathology~of~Male~Mice~in~the~2-Year~Inhalation~Study~of~Cobalt~Sulfate~Heptahydrate: \\ 0.3~mg/m^3 \end{tabular}$

| 0.0 mg/m | | | | | | | | | | | | | | | | | | | | | | | | | | |
|---|--------|--------|--------|--------|--------|--------|--------|--------|--------|--------|--------|--------|---|--------|---|---|---|--------|--------|---|--------|--------|---|--------|---|--|
| November of Description Charles | 4 | | 5 | 5 | 5 | 6 | | 6 | | | | | | 6 | | | 7 | 7 | 7 | 7 | 7 | 7 | 7 | 7 | 7 | |
| Number of Days on Study | 6 0 | 0 1 | 4 1 | 8 3 | 9 | 1 1 | 1 4 | 1 7 | 4 9 | 5 2 | 5 3 | 6 6 | | 8 5 | | | 9 | 2 0 | 2 6 | 3 | 3 | 3 | 3 | 3 | 3 | |
| | 2 | 2 | 2 | 2 | 2 | 2 | 2 | 2 | 2 | 2 | 2 | 2 | 2 | 2 | 2 | 2 | 2 | 2 | 2 | 2 | 2 | 2 | 2 | 2 | 2 | |
| Carcass ID Number | 1 3 | 2 5 | 0 1 | 1 6 | 4 2 | 0 5 | | 1 | | 4 8 | | 0 9 | | | | | | 0 7 | | | 0 3 | 0 4 | | 1 1 | | |
| Alimentary System | | | | | | | | | | | | | | | | | | | | | | | | | | |
| Esophagus | + | + | + | + | + | + | + | + | + | + | + | + | + | + | + | + | + | + | + | + | + | + | + | + | + | |
| Gallbladder | + | + | + | M | À | + | + | M | M | + | + | M | + | + | + | + | + | M | + | + | + | + | + | + | + | |
| Intestine large, colon | + | + | + | + | + | + | + | + | + | + | + | + | + | + | + | + | + | + | + | + | + | + | + | + | + | |
| Intestine large, rectum | + | + | + | + | + | + | + | + | + | + | + | + | + | + | + | + | + | + | + | + | + | + | + | + | + | |
| Intestine large, cecum | + | + | + | + | + | + | + | + | Α | + | + | + | + | + | + | + | + | + | + | + | + | + | + | + | + | |
| Intestine small, duodenum | + | + | + | + | + | + | + | + | Α | + | + | + | + | + | + | + | + | + | + | + | + | + | + | + | + | |
| Polyp adenomatous | | | | | | | | | | | | | | | | | | | | | | | | | | |
| Intestine small, jejunum | + | + | + | + | Α | + | + | + | Α | + | + | + | + | + | + | + | + | + | + | + | + | + | + | + | + | |
| Carcinoma | | | | | | | | | | | | | | | | | | | | | | | | | | |
| Intestine small, ileum | + | + | + | + | + | + | + | + | Α | + | + | + | + | + | + | + | + | + | + | + | + | + | + | + | + | |
| Liver | + | + | + | + | + | + | + | + | + | + | + | + | + | + | + | + | + | + | + | + | + | + | + | + | + | |
| Hemangiosarcoma | | | | | | | | | | | | | | X | X | | | | | | | | | | | |
| Hepatocellular carcinoma | X | X | X | X | X | X | X | X | X | X | X | X | | X | | X | X | | X | X | | | X | X | X | |
| Hepatocellular carcinoma, multiple | | | | | | | | | | | | | | | | | | | | | X | | | | | |
| Hepatocellular adenoma | | | | | | | | X | | | X | | | | | | | X | | | | X | X | | | |
| Hepatocellular adenoma, multiple | | | | | | | X | | | | | X | | | | | | | | X | | | | | | |
| Mesentery | | | | + | | | | | | | | | + | | + | | | | | | | | | | | |
| Hemangiosarcoma | | | | | | | | | | | | | | | X | | | | | | | | | | | |
| Pancreas | + | + | + | + | + | + | + | + | + | + | + | + | + | + | + | + | + | + | + | + | + | + | + | + | + | |
| Salivary glands | + | + | + | + | + | + | + | + | + | + | + | + | + | + | + | + | + | + | + | + | + | + | + | + | + | |
| Stomach, forestomach | + | + | + | + | + | + | + | + | + | + | + | + | + | + | + | + | + | + | + | + | + | + | + | + | + | |
| Squamous cell carcinoma | | | | | | | | | | | | | X | | | | | | | | | | | | | |
| Stomach, glandular | + | + | + | + | + | + | + | + | + | + | + | + | + | + | + | + | + | + | + | + | + | + | + | + | + | |
| Serosa, hepatocellular carcinoma, metastatic, | | | | | | | | | | | | | | | | | | | | | | | | | | |
| liver | | | | | | | | | | | | | | X | | | | | | | | | | | | |
| Cardiovascular System | | | | | | | | | | | | | | | | | | | | | | | | | | |
| Heart | + | + | + | + | + | + | + | + | + | + | + | + | + | + | + | + | + | + | + | + | + | + | + | + | + | |
| Hemangiosarcoma | | | | | | | | | | | | | | | | | | | | | | | | | | |
| Endocrine System | | | | | | | | | | | | | | | | | | | | | | | | | | |
| Adrenal cortex | + | + | + | + | + | + | + | + | + | + | + | + | + | + | + | + | + | + | + | + | + | + | + | + | + | |
| Adrenal medulla | + | + | + | + | + | + | + | + | + | + | + | + | + | + | + | + | + | + | + | + | + | + | + | + | + | |
| Islets, pancreatic | + | + | + | + | + | + | + | + | + | + | + | + | + | + | + | + | + | + | + | + | + | + | + | + | + | |
| Adenoma | | | | ٠. | | ٠, | ٠, | | | | ٠, | ٠. | | | | | | | | | | | | | | |
| Parathyroid gland | + | + | M | M | + | M | M | + | + | I | M | M | + | + | + | + | + | + | + | + | + | + | + | + | + | |
| Pituitary gland | + | + | + | + | + | + | + | + | + | + | + | + | + | + | + | + | + | + | + | + | + | + | + | + | + | |
| Thyroid gland | + | + | + | + | + | + | + | + | + | + | + | + | + | + | + | + | + | + | + | + | + | + | + | + | + | |
| General Body System None | | | | | | | | | | | | | | | | | | | | | | | | | | |
| Genital System | | | | | | | | | | | | | | | | | | | | | | | | | | |
| Epididymis | + | + | + | + | + | + | + | + | + | + | + | + | + | + | + | + | + | + | + | + | + | + | + | + | + | |
| Preputial gland | + | + | + | + | + | + | + | + | + | + | + | + | + | + | + | + | + | + | + | + | + | + | + | + | + | |
| Prostate | + | + | + | + | + | + | + | + | + | + | + | + | + | + | + | + | + | + | + | + | + | + | + | + | + | |
| Seminal vesicle | + | + | + | + | + | + | + | + | + | + | + | + | + | + | + | + | + | + | + | + | + | + | + | + | + | |
| Sellillal vesicle | | | | | | | | | | | | | | | | | | | | | | | | | | |
| Testes | + | + | + | + | + | + | + | + | + | + | + | + | + | + | + | + | + | + | + | + | + | + | + | + | + | |

Table C2 Individual Animal Tumor Pathology of Male Mice in the 2-Year Inhalation Study of Cobalt Sulfate Heptahydrate: $0.3~\text{mg/m}^3$

| 0.5 mg/m | | | | | | | | | | | | | | | | | | | | | | | | | | |
|---|---|---|---|--------|---|---|---|---|---|---|--------|---|---|--------|---|----------|---|---|---|---|---|---|---|---|---|----------|
| | 7 | 7 | 7 | 7 | 7 | 7 | 7 | 7 | 7 | 7 | 7 | 7 | 7 | 7 | 7 | 7 | 7 | 7 | 7 | 7 | 7 | 7 | 7 | 7 | 7 | |
| Number of Days on Study | 3 | 3 | 3 | 3 | 3 | 3 | 3 | 3 | 3 | 3 | 3 | 3 | 3 | 3 | 3 | 3 | 3 | 3 | 3 | 3 | 3 | 3 | 3 | 3 | 3 | |
| · · | 3 | 3 | 3 | 3 | 3 | 3 | 3 | 3 | 3 | 3 | 3 | 3 | 4 | 4 | 4 | 4 | 4 | 4 | 4 | 4 | 4 | 4 | 4 | 4 | 4 | |
| | 2 | 2 | 2 | 2 | 2 | 2 | 2 | 2 | 2 | 2 | 2 | 2 | 2 | 2 | 2 | 2 | 2 | 2 | 2 | 2 | 2 | 2 | 2 | 2 | 2 | Total |
| Carcass ID Number | 2 | 2 | 2 | 3 | 3 | 3 | 3 | 3 | 4 | 4 | 4 | 5 | 0 | 1 | 1 | 1 | 1 | 2 | 2 | 2 | 3 | 3 | 4 | 4 | | Tissues/ |
| our cuss 15 Ivumber | 3 | 8 | 9 | 1 | 3 | 4 | | | | 5 | 9 | 0 | 8 | 2 | - | | | | | 7 | 6 | 9 | 3 | 4 | | Tumors |
| | | _ | _ | _ | _ | | _ | _ | _ | _ | _ | _ | _ | | | | _ | _ | _ | _ | _ | _ | _ | _ | _ | |
| Alimentary System | | | | | | | | | | | | | | | | | | | | | | | | | | 50 |
| Esophagus | + | + | + | + | + | + | + | + | + | + | + | + | + | + | + | + | + | + | + | + | + | + | + | + | + | 50 |
| Gallbladder | + | + | + | + | M | + | + | + | + | + | + | + | + | + | + | + | + | + | M | + | + | + | + | M | + | 41 |
| Intestine large, colon Intestine large, rectum | + | + | + | + | + | + | + | + | + | + | + | + | + | + | + | + | + | + | + | + | + | + | + | + | + | 50 50 |
| | + | + | + | + | + | + | + | + | + | + | + | + | + | + | + | + | + | + | + | + | + | + | + | + | + | 49 |
| Intestine large, cecum | + | + | + | + | + | + | + | + | + | + | + | + | + | + | + | + | + | + | + | + | + | + | + | + | + | 49 |
| Intestine small, duodenum Polyp adenomatous | + | + | + | + | + | + | + | + | + | + | + X | + | + | + | + | + | + | + | + | + | + | + | + | + | + | 1 |
| | | | | | | | | | | | | | | | | | | | | | | | | | | 48 |
| Intestine small, jejunum Carcinoma | + | + | + | + X | + | + | + | + | + | + | + | + | + | + | + | + | + | + | + | + | + | + | + | + | + | 1 |
| Intestine small, ileum | | + | + | + | | | + | | | | | | | | | | | | | | | | | | | 49 |
| Liver | + | + | + | + | + | + | _ | _ | _ | + | + | + | + | + J | | ⊤ | | T | _ | | | + | + | + | | 50 |
| Hemangiosarcoma | + | + | + | + | + | + | X | + | + | + | + | + | + | + | + | + | + | + | + | X | + | + | + | + | + | 4 |
| Hepatocellular carcinoma | | | Х | | X | | Λ | X | | | v | v | X | v | v | v | | | | X | | | | v | X | 32 |
| Hepatocellular carcinoma, multiple | | | Λ | | Λ | | | Λ | | | Λ | Λ | Λ | Λ | Λ | Λ | | | | Λ | | | | Λ | Λ | 1 |
| Hepatocellular adenoma | | | X | | | | | | | | | X | | X | Y | | X | | | | X | | | | X | 12 |
| Hepatocellular adenoma, multiple | | X | Λ | | X | | | | | Y | X | Λ | | Λ | Λ | | | X | Y | | Λ | | | | Λ | 9 |
| Mesentery | | Λ | | | Λ | | | | | Λ | Λ | | | | | | | Λ | Λ | | + | | | | | 4 |
| Hemangiosarcoma | | | | | | | | | | | | | | | | | | | | | т | | | | | 1 |
| Pancreas | | _ | _ | _ | _ | _ | _ | _ | _ | _ | _ | _ | _ | _ | _ | _ | _ | _ | _ | _ | _ | _ | _ | _ | | 50 |
| Salivary glands | | | | | | | | | | | | | | | | | | | | | | | | | | 50 |
| Stomach, forestomach | | + | | + | + | + | _ | + | + | + | + | + | + | | | + | + | + | + | + | _ | + | + | + | _ | 50 |
| Squamous cell carcinoma | | | ' | | X | ' | | | ' | | | | ' | | | | | | | | ' | | | | | 2 |
| Stomach, glandular | _ | _ | _ | + | + | _ | _ | _ | _ | _ | _ | _ | _ | _ | _ | _ | _ | _ | _ | _ | _ | _ | _ | _ | _ | 50 |
| Serosa, hepatocellular carcinoma, metastatic, | | | ' | | | ' | ' | | ' | ' | | ' | ' | ' | ' | ' | | | ' | | ' | | | | | 30 |
| liver | | | | | | | | | | | | | | | | | | | | | | | | | | 1 |
| Cardiovascular System | | | | | | | | | | | | | | | | | | | | | | | | | | |
| Heart | + | + | + | + | + | + | + | + | + | + | + | + | + | + | + | + | + | + | + | + | + | + | + | + | + | 50 |
| Hemangiosarcoma | | | | | • | | X | | | | | | | | | | | | | | | | | | - | 1 |
| - | | | | | | | | | | | | | | | | | | | | | | | | | | |
| Endocrine System | | | | | | | | | | | | | | | | | | | | | | | | | | |
| Adrenal cortex | + | + | + | + | + | + | + | + | + | + | + | + | + | + | + | + | + | + | + | + | + | + | + | + | + | 50 |
| Adrenal medulla | + | + | + | + | + | + | + | + | + | + | + | + | + | + | + | + | + | + | + | + | + | + | + | + | + | 50 |
| Islets, pancreatic | + | + | + | + | + | + | + | + | + | + | + | + | + | + | + | + | | + | + | + | + | + | + | + | + | 50 |
| Adenoma | | | | | | | | | | | | | | | | | X | | | | | | | | | 1 |
| Parathyroid gland | M | M | + | M | M | + | + | M | + | + | + | + | + | + | + | M | + | + | + | + | + | M | + | + | + | 36 |
| Pituitary gland | + | + | + | + | + | + | + | + | + | + | + | + | + | + | + | + | + | + | + | + | + | + | + | + | + | 50 |
| Thyroid gland | + | + | + | + | + | + | + | + | + | + | + | + | + | + | + | + | + | + | + | + | + | + | + | + | + | 50 |
| General Body System | | | | | | | | | | | | | | | | | | | | | | | | | | |
| None | | | | | | | | | | | | | | | | | | | | | | | | | | |
| Genital System | | | | | | | | | | | | | | | | | | | | | | | | | | |
| Epididymis | , | | | J. | | ر | _ | _ | _ | ر | J | | | , | _ | _ | _ | _ | _ | _ | ر | | | 5 | _ | 50 |
| | + | + | + | + | + | + | + | + | + | + | + | + | + | + | + | + | + | + | + | + | + | + | + | + | + | 50 |
| Preputial gland Prostate | + | + | + | + | + | + | + | + | + | + | + | + | + | + | + | + | + | + | + | + | + | + | + | + | + | 50 50 |
| Prostate Seminal vesicle | + | + | + | + | + | + | + | + | _ | + | + | + | + | + | + | + | + | + | + | + | + | + | + | + | + | 50 50 |
| Testes | + | + | + | + | + | + | _ | _ | _ | + | + | + | + | + | _ | _ | _ | _ | _ | + | + | + | + | + | + | 50 |
| Interstitial cell, adenoma | + | + | + | + | + | + | + | + | + | X | + | + | + | + | + | + | + | + | + | + | + | + | + | + | + | 50 1 |
| incistitual cen, auchonid | | | | | | | | | | Λ | | | | | | | | | | | | | | | | 1 |

TABLE C2 Individual Animal Tumor Pathology of Male Mice in the 2-Year Inhalation Study of Cobalt Sulfate Heptahydrate: $0.3\ mg/m^3$

| 0.3 mg/m ³ | | | | | | | | | | | | | | | | | | | | | | | | | | |
|---|-------------|-----------------|-------------|-------------|-------------|-------------|-------------|-------------|-------------|-------------|-------------|-------------|-------------|--------|--------|-------------|-------------|-------------|-------------|-------------|-------------|-------------|-------------|-------------|-----|--------|
| Number of Days on Study | 4 6 0 | 5 0 1 | 5 4 1 | | 5 9 9 | 6 1 1 | 6 1 4 | 6 1 7 | 6 4 9 | 6 5 2 | 6 5 3 | 6 6 6 | 6 6 6 | 8 | 8 | 6 9 0 | 7 0 9 | 7 2 0 | 7 2 6 | 7 3 3 | 7 3 3 | 7 3 3 | 7 3 3 | 7 3 3 | 3 3 | |
| Carcass ID Number | 2 1 3 | 2 2 5 | 2 0 1 | 2 1 6 | 2 4 2 | 2 0 5 | 2 4 1 | 2 1 0 | 2 3 0 | 4 | 2 4 7 | 2 0 9 | 2 3 7 | 3 | 2 | 2 1 9 | 2 2 6 | 2 0 7 | 2 2 1 | 2 0 2 | 2 0 3 | 2 0 4 | 2 0 6 | 2 1 1 | | |
| Hematopoietic System Bone marrow Hemangiosarcoma Lymph node | + | + | + | + | + | + | + | + | + | + | + | + | + | + | + X | + | + | + | + | + | + | + | + | + | + | - |
| Lymph node, bronchial Lymph node, mandibular Lymph node, mesenteric Hemangiosarcoma | | I M | | I M | | + | + M + | + M | M | + | M | + | M | M | | M | + | + | M | + | + | M | M | + | N | Л |
| Lymph node, mediastinal Spleen Hemangiosarcoma Thymus | + | I + + I M | + | ++++++ | + + + | + | | + | + | + | + | + | + | + X | + X | + | + | + | + | + | + | + | + | + | | - |
| Integumentary System Mammary gland Skin Hemangiosarcoma | | | | I М + | | | | | | | | | | | | | | | | | | | | | | |
| Musculoskeletal System Bone | + | + | + | + | + | + | + | + | + | + | + | + | + | + | + | + | + | + | + | + | + | + | + | + | + | - |
| Nervous System Brain | + | + | + | + | + | + | + | + | + | + | + | + | + | + | + | + | + | + | + | + | + | + | + | + | + | - |
| Respiratory System Larynx Lung Alveolar/bronchiolar adenoma Alveolar/bronchiolar adenoma, multiple Alveolar/bronchiolar carcinoma | + + X | ++ | + | + | + | + + X | + | + | + | + + X | | +++ | + | + | + | +++ | ++ | + + X | + + X | +++ | + + X | + | + + | + | + | |
| Hepatocellular carcinoma, metastatic, liver Nose Trachea | + | + | + | + | + | + | + | + | + | + | ++ | + | + | + | + | + | + | + | + | + | + | + | X + + | + | + | - - |
| Special Senses System Ear Harderian gland Adenoma | | + | | | | | | | + | | | | | | + | | | | | | + X | | | | | |
| Urinary System Kidney Renal tubule, adenoma Urinary bladder | + | + | + | + | + | + | + | + | + | + | + | | | + | + | + | | | | | + | | + | | | |
| Systemic Lesions Multiple organs Lymphoma malignant | + | + | + | + | + | + | + | + | + | + | + | + | + | + | + | + | + | + | + X | + | + | + | + | + | + | - |

TABLE C2 Individual Animal Tumor Pathology of Male Mice in the 2-Year Inhalation Study of Cobalt Sulfate Heptahydrate: $0.3\ mg/m^3$

| ~~~ ~~~ | | | | | | | | | | | | | | | | | | | | | | | | | | |
|--|-------------|-------------|-------------|-------------|---------------|-------------|-------------|-------------|-------------|-------------|-----------------------|-------------|-------------|-------------|----------------------------|-------------|-----------------------|-------------|-------------|-----------------------|-------------|----------------------------|----------------------------|-----------------------|-----------------------|--|
| Number of Days on Study | 7 3 3 | 7 3 3 | 7 3 3 | 7 3 3 | 7 3 3 | 7 3 3 | 7 3 3 | 7 3 3 | 7 3 3 | 7 3 3 | 7 3 3 | 7 3 3 | 7 3 4 | 7 3 4 | 7 3 4 | 7 3 4 | 7 3 4 | 7 3 4 | 7 3 4 | 7 3 4 | 7 3 4 | 7 3 4 | 7 3 4 | 7 3 4 | 7 3 4 | |
| Carcass ID Number | 2 2 3 | 2 | 2 | 3 | 2 3 3 | 2 3 4 | 2 3 5 | 2 3 8 | 2 4 0 | 2 4 5 | 2 4 9 | 2 5 0 | 2 0 8 | | | | 2 1 8 | 2 2 0 | | 2 2 7 | 2 3 6 | 2 3 9 | 2 4 3 | | 2 4 6 | Total Tissues/ Tumors |
| Hematopoietic System Bone marrow Hemangiosarcoma Lymph node | + | + | + | + | + | + | + X | + | + | + | + | + | + | + | + | + | + | + | + | + | + | + | + | + | + | 50 2 1 |
| ymph node, bronchial ymph node, mandibular ymph node, mesenteric Hemangiosarcoma | M | 1 N | 1 + | + | H H + X | + | + | + | + | M | M | + | M | M | M | M | + | + | M | M | + | + | + | M | | 24 21 48 1 |
| ymph node, mediastinal pleen Hemangiosarcoma 'hymus | + | + | + | + | I M + + | + | + X | + | + | + | + | + | + | + | + | + | + | + | + | + | +++ | + + | ++ | | + + | 28 50 3 31 |
| Integumentary System Mammary gland Skin | M | I N | I N | I M | т I М + | M | M | M | M | M | M | M | M | M + | M | M | M | M | M | M | M | M | M | M | M | 50 |
| Hemangiosarcoma Musculoskeletal System Sone | + | + | + | + | + | + | + | + | + | + | + | + | + | X + | + | + | + | + | + | + | + | + | + | + | + | 50 |
| Nervous System Brain | + | + | + | + | + | + | + | + | + | + | + | + | + | + | + | + | + | + | + | + | + | + | + | + | + | 50 |
| Respiratory System Larynx Lung Alveolar/bronchiolar adenoma Alveolar/bronchiolar adenoma, multiple Alveolar/bronchiolar carcinoma Hepatocellular carcinoma, metastatic, liver Nose Frachea | ++++ | ++++++ | + + + + + | ++++++ | I + + | + + X | + + X | + + + + + | + + + + + | + + + + + | + + X + + | + + + + + | + + + + | + + + + + | + + X X + + | + + + + + | + + X + + | + + + + + | + + + + + | + + X + + | + + + + | + + X X + + | + + X X + + | + + X + + | + + X + + | 49 50 9 3 5 5 5 5 50 |
| Special Senses System Ear Harderian gland Adenoma | | | | | | | | | | | | | | | | | | | | | | | | | + X | 1 4 2 |
| J rinary System Lidney Renal tubule, adenoma Jrinary bladder | + | + | + | + | + | + | + | + | + | + | + | + | + | + | | + | | | + | + | + | + | + X + | | + | 50 1 49 |
| Systemic Lesions Multiple organs Lymphoma malignant | + | + | + | + | + | + | + | + | + | + | + | + | + | + | + | + | + | + | + | + | + | + | + | + | + | 50 1 |

TABLE C2 Individual Animal Tumor Pathology of Male Mice in the 2-Year Inhalation Study of Cobalt Sulfate Heptahydrate: $1.0\ mg/m^3$

| 1.0 mg/m | | | | | | | | | | | | | | | | | | | | | | | | | | |
|--|-------------|--------|-------------|-------------|-------------|-------------|-------------|-------------|-------------|-----|-------------|-------------|-------------|-------------|----|-------------|-------------|-------------|-------------|-------------|-------------|-------------|-------------|-------------|-------------|--|
| Number of Days on Study | 4 4 0 | 8 | 5 0 5 | 5 1 0 | 5 2 3 | 5 3 4 | 5 4 8 | 5 5 5 | 5 6 0 | | 5 9 7 | 6 1 0 | 6 3 9 | 4 | | 6 5 2 | | 6 7 0 | 6 8 1 | 6 8 1 | 6 8 7 | 6 9 9 | 7 0 5 | 7 0 6 | 7 0 8 | |
| Carcass ID Number | 4 3 7 | 4 | 4 0 8 | 4 0 4 | 4 4 5 | 4 0 9 | 4 1 6 | 4 2 4 | 4 4 1 | 4 | 4 4 7 | 4 2 8 | 4 3 8 | 4 3 2 | 3 | 4 3 5 | 4 4 0 | 4 0 6 | 4 1 3 | 4 3 0 | 4 3 6 | 4 4 8 | 4 2 3 | 4 3 1 | 1 | |
| Alimentary System | | | | | | | | | | | | | | | | | | | | | | | | | | |
| Esophagus Gallbladder | + A | + A | + | + | + A | + M | + A | ++ | + | ++ | ++ | ++ | ++ | ++ | ++ | ++ | + A | + A | + A | ++ | + | + | + M | + | ++ | |
| Intestine large, colon Intestine large, rectum | + | + M | + 1 + | + | + | + | A A | + | + | ++ | + | ++ | + | + | ++ | ++ | | | A A | ++ | + I | + | + | + | ++ | |
| Intestine large, cecum Intestine small, duodenum | + A | A A | | + | + M | + | A A | ++ | + | ++ | ++ | ++ | + | + | ++ | + | | | A A | | + | + | + | + | ++ | |
| Intestine small, jejunum Intestine small, jejunum | A A + | | + | | A A | | | | | +++ | +++ | +++ | ++ | ++ | | ++ | A | A | A A | A | + | ++ | ++ | ++ | +++ | |
| Liver Hemangiosarcoma | + | + | + | + | + X | + | + | + | + | + | + | + X | + X | + | + | + | | | | + | + X | + | + | + | + | |
| Hepatoblastoma Hepatocellular carcinoma | X | X | X | | | X | X | X | X | X | X | X | X | X | X | | X | X | | X | X | X | X | | X | |
| Hepatocellular carcinoma, multiple Hepatocellular adenoma Hepatocellular adenoma, multiple | X | | X | | X | | | | X | | X | | X | | | | | X | | | | | | X | | |
| Mesentery Hepatocellular carcinoma, metastatic, liver | | | | + | 21 | | | | | | | | | | | | | | | | | | | + | | |
| Pancreas Salivary glands | + | + | + | M | + | + | + | + | + | + | + | + | + | + | + | + | + | + | + | + | + | + | + | + | + | |
| Stomach, forestomach Squamous cell papilloma | + | + | + | + | + | + | + | + | + | + | + | + | + | + | + | + | + | + | + | + | + | + | + | + | + | |
| Stomach, glandular | + | + | + | + | + | + | + | + | + | + | + | + | + | + | + | + | + | + | + | + | + | + | + | + | + | |
| Cardiovascular System Blood vessel | | | | | + | | | | | | | | | | | | | | | | | | | | | |
| Heart | + | + | + | + | | + | + | + | + | + | + | + | + | + | + | + | + | + | + | + | + | + | + | + | + | |
| Endocrine System | | | | | | | | | | | | | | | | | | | | | | | | | | |
| Adrenal cortex Adrenal medulla | + | + | + | + | + | + | + | + | + | + | + | + | + | + | + | + | + | + | + | + | + | + | + | + | + | |
| Islets, pancreatic | + | + | + | + M | + | + | + | + | + | + | + | + | + | + | + | + | + | + | + | + | + | + | + | + | + | |
| Parathyroid gland | N. | I M | I M | | + | | M | M | + | M | | + | M | M | + | M | M | + | + | M | + | + | + | M | M | |
| Pituitary gland | + | + | + | + | + | + | + | + | + | + | + | + | + | + | + | + | Α | + | + | + | + | + | + | + | + | |
| Thyroid gland Follicular cell, carcinoma | + | + | + | + | + | + | + | + | + | + | + | + | + | + | + | + | + | + | + | + | + | + | + | + | + | |
| General Body System Tissue NOS | | | | | | | + | | | | | | | | | | | | | | | | | | | |
| Genital System | | | | | | | | | | | | | | | | | | | | | | | | | | |
| Epididymis Leiomyoma | + | + | + X | + | + | + | + | + | + | + | + | + | + | + | + | + | + | + | + | + | + | + | + | + | + | |
| Preputial gland | + | + | + | + | + | + | + | + | + | + | + | + | + | + | + | + | + | + | + | + | + | + | + | + | + | |
| Prostate Seminal varials | + | + | + | + | + | + | + | M | | + | + | I | + | M | + | + | + | + | A | + | + | + | + | + | + | |
| Seminal vesicle Testes | + | + | + | + | + | + | M + | + | + | + | + | + | + | + | + | + | + | + | + | + | + | + | + | + | + | |

TABLE C2 Individual Animal Tumor Pathology of Male Mice in the 2-Year Inhalation Study of Cobalt Sulfate Heptahydrate: $1.0~mg/m^3$

| N. I. CD. G. I | 7 | 7 | 7 | 7 | 7 | 7 | 7 | 7 | 7 | 7 | 7 | 7 | 7 | 7 | 7 | 7 7 | 7 | 7 | 7 | 7 | 7 | 7 | 7 | 7 | |
|---|--------|---|----|----|---|---|----|----|----|------------|----|----|---|------------|---|-------------|-----|--------|--------|--------|--------|--------|--------|--------|----------|
| Number of Days on Study | 0 9 | 3 | 3 | 3 | 3 | 3 | 3 | 3 | 3 | 3 | 3 | 3 | 3 | 3 | 3 | 3 3 3 | | 3 4 | |
| | 4 | 4 | 4 | 4 | 4 | 4 | 4 | 4 | 4 | 4 | 4 | 4 | 4 | 4 | 4 | 4 4 | 4 | 4 | 4 | 4 | 4 | 4 | 4 | 4 | Total |
| Carcass ID Number | 1 | 0 | 0 | 0 | 1 | 1 | 1 | 1 | 2 | 2 | 2 | 2 | | 2 | 3 | 4 5 | 0 | 0 | 1 | 1 | 2 | 3 | 4 | 4 | Tissues/ |
| | 1 | 1 | 2 | 5 | 0 | 2 | 4 | 7 | 0 | 1 | 2 | 5 | 6 | 7 | 3 | 3 0 | 3 | 7 | 5 | 8 | 9 | 9 | 4 | 9 | Tumors |
| Alimentary System | | | | | | | | | | | | | | | | | | | | | | | | | |
| Esophagus | + | + | + | + | + | + | + | + | + | + | + | + | + | + | + | + + | + | + | + | + | + | + | + | + | 50 |
| Gallbladder | + | + | M | M | + | + | + | + | + | + | + | + | + | + | + | + + | + | + | + | + | + | + | + | M | 38 |
| Intestine large, colon | + | + | + | + | + | + | + | + | + | + | + | + | + | + | + | + + | + | + | + | + | + | + | + | + | 46 |
| Intestine large, rectum | + | + | + | + | + | + | + | + | + | + | + | + | + | + | + | + + | + | + | + | + | + | + | + | + | 45 |
| Intestine large, cecum | + | + | + | + | + | + | + | + | + | + | + | + | + | + | + | + + | + | + | + | + | + | + | + | + | 45 |
| Intestine small, duodenum | + | + | + | + | + | + | + | + | + | + | + | + | + | + | + | + + | + | + | + | + | + | + | + | + | 42 |
| Intestine small, jejunum | + | + | + | + | + | + | + | + | + | + | + | + | + | + | + | + + | + | + | + | + | + | + | + | + | 42 |
| Intestine small, ileum Liver | + | + | + | + | + | + | + | + | + | + | + | + | + | + | + | + + | + | + | + | + | + | + | + | + | 43 50 |
| Hemangiosarcoma | X | + | + | + | + | + | + | X | + | + | + | + | + | + | + | + + | | + | + | + X | + | + | + | + | 8 |
| Hepatoblastoma | Λ | | X | | | | | /1 | | | | | | | | | | | | Λ | | | | | 2 |
| Hepatocellular carcinoma | X | | | X | | | X | | X | X | | | | X | | | | X | | | Х | | | X | 29 |
| Hepatocellular carcinoma, multiple | Λ | | /1 | /1 | | | 11 | | 11 | 2 L | | | | 2 1 | | X | | /1 | | | /1 | | | 11 | 1 |
| Hepatocellular adenoma | | X | | | X | | X | | | | X | X | | | | • | | | X | X | | Х | X | X | 16 |
| Hepatocellular adenoma, multiple | X | | | X | | | | X | | | 71 | 71 | | | X | Χ | | X | | 71 | X | | 71 | 71 | 9 |
| Mesentery | | + | | •• | | | | | | | | | | | | + | | | | | | | | + | 5 |
| Hepatocellular carcinoma, metastatic, liver | | | | | | | | | | | | | | | | X | | | | | | | | | 1 |
| Pancreas | + | + | + | + | + | + | + | + | + | + | + | + | + | + | | + + | + | + | + | + | + | + | + | + | 49 |
| Salivary glands | + | + | + | + | + | + | + | + | + | + | + | + | + | + | + | + + | + | + | + | + | + | + | + | + | 50 |
| Stomach, forestomach | + | + | + | + | + | + | + | + | + | + | + | + | + | + | + | + + | + | + | + | + | + | + | + | + | 50 |
| Squamous cell papilloma | | | | | | | | | | | X | | | | | | | | | | | | | | 1 |
| Stomach, glandular | + | + | + | + | + | + | + | + | + | + | + | + | + | + | + | + + | + | + | + | + | + | + | + | + | 50 |
| Cardiovascular System | | | | | | | | | | | | | | | | | | | | | | | | | |
| Blood vessel | | | | | + | | | | | | | | + | | | | | | | | | | | | 3 |
| Heart | + | + | + | + | + | + | + | + | + | + | + | + | + | + | + | + + | + | + | + | + | + | + | + | + | 50 |
| Endocrine System | | | | | | | | | | | | | | | | | | | | | | | | | |
| Adrenal cortex | + | + | + | + | + | + | + | + | + | + | + | + | + | + | + | + + | + | + | + | M | + | + | + | + | 49 |
| Adrenal medulla | + | + | + | + | + | + | + | + | + | + | + | + | + | + | + | + + | + | + | + | | | + | + | + | 49 |
| Islets, pancreatic | + | + | + | + | + | + | + | + | + | + | + | + | + | + | + | + + | + | + | + | + | + | + | + | + | 49 |
| Parathyroid gland | + | M | + | + | M | + | + | + | + | M | M | + | M | M | M | M N | 1 N | 1 M | + | + | + | + | + | + | 24 |
| Pituitary gland | + | + | + | + | + | + | + | + | + | + | + | + | + | + | + | + + | + | + | + | M | + | + | + | + | 48 |
| Thyroid gland | + | + | + | + | + | + | + | + | + | + | + | + | + | + | + | + + | + | + | + | + | + | + | + | + | 50 |
| Follicular cell, carcinoma | | | | | | | | | | | X | | | | | | | | | | | | | | 1 |
| General Body System | | | | | | | | | | | | | | | | | | | | | | | | | |
| Tissue NOS | | | | | | | | | | | | | | | | | | | | | | | | | 1 |
| Genital System | | | | | | | | | | | | | | | | | | | | | | | | | |
| Epididymis | + | + | + | + | + | + | + | + | + | + | + | + | + | + | + | + + | + | + | + | + | + | + | + | + | 50 |
| Leiomyoma | | | | | | | | | | | | | | | | | | | | | | | | | 1 |
| Preputial gland | + | + | + | + | + | + | + | + | + | + | + | + | + | + | + | + + | + | + | + | + | + | + | + | + | 50 |
| | | + | + | M | + | + | + | M | + | + | + | + | + | + | + | + + | + | + | + | + | + | + | + | + | 44 |
| Prostate | + | | | | | | | | | | | | | | | | | | | | | | | | |
| Prostate Seminal vesicle | + | + | + | + | + | + | + | + | + | + | + | + | + | + | + | + + | + | + | + | + | + | + | + | + | 49 |

TABLE C2 Individual Animal Tumor Pathology of Male Mice in the 2-Year Inhalation Study of Cobalt Sulfate Heptahydrate: $1.0\ mg/m^3$

| 1.0 mg/m ³ | | | | | | | | | | | | | | | | | | | | | | | | | |
|---|-------------------|-----------------|----------|-------------|-------------|-------------|-------------|-------------|-------------|-------------|-------------|-------------|--------|-------------|-------------|-------------|-------------|-------------|-------------|-------------|------------------|-------------|-------------|-------------|--|
| Number of Days on Study | 4 4 4 8 0 3 | 0 | 1 | 5 2 3 | 5 3 4 | 4 | 5 | 6 | 6 | 9 | 6 1 0 | 3 | 4 | 4 | 5 | 5 | 7 | 6 8 1 | 6 8 1 | 6 8 7 | 6 9 9 | 7 0 5 | 7 0 6 | 7 0 8 | |
| Carcass ID Number | 4 4 3 4 7 2 | 0 | 0 | 4 4 5 | 0 | 1 | 2 | 4 | 4 | | 2 | 3 | 3 | 4 3 4 | 3 | | 0 | 4 1 3 | 4 3 0 | 4 3 6 | 4 4 8 | 4 2 3 | 4 3 1 | 1 | |
| Hematopoietic System Bone marrow Lymph node Lymph node, bronchial | + - M N | + + Л. | + 1 M | + M | + | + M | + M | + M | + | + | + | + + + + | + | | + | + | + | + | + | + | + M | + | + | + M | |
| Lymph node, mandibular Lymph node, mesenteric Lymph node, mediastinal Spleen | | M N - + | I M | + M | M M + | M A + | + | + + M | + + M | + + + | M + | M + + | M + | + | M + + | + + + | + A + | M A + | + + M | H + + | M + | + M | + + M | + | |
| Hemangiosarcoma Thymus | M N | ΛN | 1 M | | | | | | | | M | + | + | | | | | X | | | I | + | M | M | |
| Integumentary System Mammary gland Skin | M N + - | | И М + | | | | | | | | | | | | | | | | | | | | | | |
| Musculoskeletal System Bone | + + | - + | + | + | + | + | + | + | + | + | + | + | + | + | + | + | + | + | + | + | + | + | + | + | |
| Nervous System Brain | + - | + + | + | + | + | + | + | + | + | + | + | + | + | + | + | + | + | + | + | + | + | + | + | + | |
| Respiratory System Larynx Lung Alveolar/bronchiolar adenoma Alveolar/bronchiolar adenoma, multiple Alveolar/bronchiolar carcinoma | + + | + + | + | + | + | + + X | + + X | + | + | + | + | + | + | + | + | | A + X | + + X | + | + + | + | + + X | + | + + X | |
| Alveolar/bronchiolar carcinoma, multiple Hepatocellular carcinoma, metastatic, liver Nose Trachea | + + + + | ζ - + + + | + + | ++ | ++ | X + + | | ++ | ++ | | X + + | | ++ | | | A + | | ++ | | | X X + + | | +++ | X + + | |
| Special Senses System Eye Harderian gland Adenoma | | | | | | | | | | | | | | | | | | | | | | | | | |
| Urinary System Kidney Ureter | + + | + + | + | + | + | + | + | + | + | + | + | + | + | + | + | + | + | + | + | + | + | + | + | + | |
| Urinary bladder | + + | + + | + | + | + | A | + | + | + | + | I | + | + | + | + | Α | A | A | + | + | + | + | + | + | |
| Systemic Lesions Multiple organs Lymphoma malignant | + - | + + | + | + | + | + | + | + | + | + | + | + | + | | + X | + | + | + | + | + | + | + | + | + | |

TABLE C2 Individual Animal Tumor Pathology of Male Mice in the 2-Year Inhalation Study of Cobalt Sulfate Heptahydrate: $1.0\ mg/m^3$

| Number of Days on Study | 7 0 9 | 7 3 3 | 7 3 3 | 7 3 3 | 7 3 3 | 7 3 3 | 3 | 7 7 3 3 3 3 | 3 | 7 3 3 | 7 3 3 | 7 3 3 | 3 | 3 | 7 7 3 3 3 3 | | 3 | 7 3 4 | 7 3 4 | 7 3 4 | 7 3 4 | 7 3 4 | 7 3 4 | |
|--|-------------|-------------|-------------|-------------|-------------|-------------|---|-------------------|-----|-------------|-------------|-------------|---|---|-------------------|-----|-----|-------------|-------------|-------------|-------------|-------------|-------------|-----------------------------|
| Carcass ID Number | 4 1 1 | 0 | 0 | 4 0 5 | 4 1 0 | 4 1 2 | 1 | 4 4 1 2 7 0 | 2 2 | | 4 2 5 | 2 | | 3 | 4 4 4 5 3 0 | 5 0 | 0 | 4 1 5 | 4 1 8 | 4 2 9 | 4 3 9 | 4 4 4 | 4 | Total Tissues/ Tumors |
| Hematopoietic System | | | | | | | | | | | | | | | | | | | | | | | | 70 |
| Bone marrow Lymph node | + | + | + | + | + | + | + | + + | + + | + | + | + | + | + | + + | + + | - + | + | + | + | + | + | + | 50 2 |
| Lymph node, bronchial | M | I M | 1 + | + | M | M | + | + + | + + | + | M | + | + | M | M N | ΜN | 1 + | + | + | + | + | M | M | 28 |
| Lymph node, mandibular | + | M | 1 M | | + | + | | + + | + + | | | | | | + + | | | | | | | + | + | 29 |
| Lymph node, mesenteric | + | M | 1 + | + | + | + | | + + | | | | | | | М - | | | | | | | + | + | 43 |
| Lymph node, mediastinal | + | + | + | + | + | M | | + N | | | | | | | | | | | + | M | + | + | + | 31 |
| Spleen | + | + | + | + | + | + | + | + + | + + | + | + | + | + | + | + + | + + | + | + | + | + | + | + | + | 49 |
| Hemangiosarcoma Thymus | + | M | 1 + | + | + | + | + | M - | + + | + | + | + | + | + | + + | + + | + | + | M | + | + | + | + | 1 33 |
| Integumentary System | | _ | | | | | | | | | | | | | | | | | | | | | | |
| Mammary gland | M | I M | I M | I M | M | M | M | M N | ΜN | 1 M | M | M | M | M | M N | M N | 1 M | M | M | M | M | M | M | |
| Skin | + | + | + | + | + | + | + | + + | + + | + | + | + | + | + | + + | + + | + | + | + | + | + | + | + | 49 |
| Musculoskeletal System Bone | + | + | + | + | + | + | + | + + | + + | + | + | + | + | + | + + | + + | + | + | + | + | + | + | + | 50 |
| Nervous System | | | | | | | | | | | | | | | | | | | | | | | | |
| Brain | + | + | + | + | + | + | + | + + | + + | + | + | + | + | + | + + | + + | + | + | + | + | + | + | + | 50 |
| Respiratory System | | | | | | | | | | | | | | | | | | | | | | | | |
| Larynx | + | + | + | + | + | I | + | + + | + + | + | + | + | + | + | + + | + + | + | + | + | + | + | + | + | 48 |
| Lung | + | + | + | + | + | + | + | + + | + + | + | + | + | + | + | + + | + + | + | + | + | + | + | + | + | 50 |
| Alveolar/bronchiolar adenoma Alveolar/bronchiolar adenoma, multiple | | | | | | | | | | X | X | | | | | | | X | | Х | X | X | | 11 2 |
| Alveolar/bronchiolar carcinoma | | | | | X | | | | | Λ | | | | | 3 | XΧ | | X | | | | Λ | | 5 |
| Alveolar/bronchiolar carcinoma, multiple | X | | | | | | | | | | | | | | • | | - | | | | | | | 2 |
| Hepatocellular carcinoma, metastatic, liver | | | | | | | | | | | | | | | | | | | | | | | | 6 |
| Nose | + | + | + | + | + | + | + | + + | + + | + | + | + | + | + | + + | + + | + | + | + | + | + | + | + | 48 |
| Trachea | + | + | + | + | + | + | + | + + | + + | + | + | + | + | + | + + | + + | + | + | + | + | + | + | + | 50 |
| Special Senses System | | | | | | | | | | | | | | | | | | | | | | | | 1 |
| Eye Harderian gland | + | + | | | | | | + | | | | | | | | | | | + | | | | | 1 4 |
| Adenoma | | X | | | | | | X | | | | | | | | | | | 7 | | | | | 2 |
| Urinary System | | _ | | | | | | | | | | | | | | | | | | | | | | |
| Kidney | + | + | + | + | + | + | + | + + | + + | + | + | + | + | + | + + | + + | + | + | + | + | + | + | + | 50 |
| Ureter | | | + | | | | | | | | | | | | | | | | | | | | | 1 |
| Urinary bladder | + | + | + | + | + | + | + | + + | + + | + | + | + | + | + | + + | + + | + | + | + | + | + | + | + | 45 |
| Systemic Lesions | | | | | | | | | | | | | | | | | | | | | | | | |
| Multiple organs Lymphoma malignant | + | + | + | + | + | + | + | + + | + + | + | + | + | + | + | + + | + + | + | + | + | + | + | + | + | 50 1 |
| | | | | | | | | | | | | | | | | | | | | | | | | |

 $\label{thm:condition} \begin{tabular}{ll} TABLE~C2 \\ Individual~Animal~Tumor~Pathology~of~Male~Mice~in~the~2-Year~Inhalation~Study~of~Cobalt~Sulfate~Heptahydrate: $3.0~mg/m^3$ \end{tabular}$

| 3.U mg/m | | | | | | | | | | | | | | | | | | | | | | | | | | |
|--|-------------|-------------|-------------|-------------|-------------|-------------|-------------|-------------|-------------|-------------|-------------|-------------|-------------|-------------|-------------|-------------|---|-------------|-------------|-------------|-------------|-------------|-------------|-------------|-------------|--|
| Number of Days on Study | 3 9 9 | 4 1 4 | 5 0 2 | 5 2 4 | 5 2 7 | 5 3 3 | 5 3 6 | 5 4 1 | 5 5 2 | 5 5 5 | 5 5 5 | 5 | 6 | 6 | 5 6 1 | 6 | _ | | 6 1 3 | 1 | 6 1 8 | 6 2 2 | 6 3 9 | 6 4 9 | 6 5 2 | |
| Carcass ID Number | 6 4 7 | 6 0 6 | 6 2 6 | 6 1 6 | 6 1 4 | 6 0 2 | 6 2 2 | 6 1 2 | 6 2 1 | 6 1 8 | 6 3 9 | 6 4 1 | 6 1 3 | 6 4 5 | 4 | 6 4 4 | 4 | 6 0 4 | 6 0 5 | 6 3 2 | 6 3 6 | 6 4 0 | 6 4 6 | 6 3 1 | 6 3 0 | |
| Alimentary System | | | | | | | | | | | | | | | | | | | | | | | | | | |
| Esophagus | + | + | + | + | + | + | + | + | + | + | + | + | + | + | + | + | + | + | + | + | + | + | + | + | + | |
| Gallbladder | + | + | + | M | + | + | + | + | + | | | | | | M | | | | | + | À | + | M | À | + | |
| Intestine large, colon | + | + | + | + | + | + | + | + | + | + | + | | | | + | | | | | | | | + | | + | |
| Intestine large, rectum | + | + | + | + | + | + | + | + | + | + | + | + | Α | + | + | + | Α | Α | + | + | + | + | + | + | + | |
| Intestine large, cecum | + | + | + | + | + | + | + | + | + | + | + | A | Α | + | + | + | + | Α | + | + | Α | + | + | + | + | |
| Intestine small, duodenum | + | + | + | + | + | + | + | + | + | + | + | + | Α | + | + | + | Α | Α | + | + | Α | + | + | Α | + | |
| Intestine small, jejunum | + | + | + | + | + | + | + | + | + | + | + | + | Α | + | + | + | Α | Α | + | + | Α | + | + | Α | + | |
| Intestine small, ileum | + | + | + | + | + | + | + | + | + | + | + | Α | Α | + | + | + | Α | Α | + | + | Α | + | + | Α | + | |
| Liver | + | + | + | + | + | + | + | + | + | + | + | + | + | + | + | + | + | + | + | + | + | + | + | + | + | |
| Hemangiosarcoma | | | X | | | | | | | | | | | | | | X | | | X | | | | | | |
| Hepatoblastoma | | | | | | | | | | | | | | | | | | | | | | | | | | |
| Hepatocellular carcinoma | | | X | X | X | | X | | X | | X | X | X | | X | X | X | | | X | X | | X | X | | |
| Hepatocellular carcinoma, multiple | | | | | | | | X | | X | | | | | | | | | | | | | | | | |
| Hepatocellular adenoma | | | | | | X | | | | | | | | | | X | | X | | | | | | X | | |
| Hepatocellular adenoma, multiple | | | | | | | | | X | | | | | | | | | | | | | X | | | | |
| Histiocytic sarcoma | | | | ٠, | | | | | | | | | | | | | | | | | | | | | | |
| Sarcoma | | | | X | | | | | | | | | | | | | | | | | | | | | | |
| Mesentery | | | | + | | | | | | | | | + | | | | | | | | | | | | | |
| Hemangiosarcoma | | | | 37 | | | | | | | | | | | | | | | | | | | | | | |
| Sarcoma, metastatic, liver | | | | X | | | | | | | | | | | | | | | | | | | | | | |
| Pancreas | + | + | + | + X | + | + | + | + | + | + | + | + | + | + | + | + | + | + | + | + | + | + | + | + | + | |
| Sarcoma, metastatic, liver | | | | | | | | | | | | | | | | | | | | | | | | | | |
| Salivary glands Stomach, forestomach | + | + | + | + | + | + | + | + | + | + | + | + | + | + | + | + | + | + | + | + | + | + | + | + | + | |
| Sarcoma, metastatic, liver | | т | т | X | т | т | т | т | т | т | _ | т | т | _ | т | т | т | _ | т | т | _ | т | _ | т | т | |
| Stomach, glandular | | _ | _ | + | + | _ | _ | _ | _ | _ | _ | _ | _ | _ | _ | _ | _ | _ | _ | _ | _ | _ | _ | _ | _ | |
| Tooth | _ | - | _ | - | | _ | | - | | _ | _ | - | _ | _ | _ | - | - | _ | - | _ | _ | _ | _ | _ | | |
| | | | | | | | | | | | | | | | | | | | | | | | | | | |
| Cardiovascular System | | | | | | | | | | | | | | | | | | | | | | | | | | |
| Heart Alveolar/bronchiolar carcinoma metastatic lung | + | + | + | + | + | + | + | + | + X | + | + | + | + | + | + | + | + | + | + | + | + | + | + | + | + | |
| Alveolar/bronchiolar carcinoma, metastatic, lung Sarcoma, metastatic, liver | | | | X | | | | | Λ | | | | | | | | | | | | | | | | | |
| Sarcona, incrastanc, nvci | | | | 71 | | | | | | | | | | | | | | | | | | | | | | |
| Endocrine System | | | | | | | | | | | | | | | | | | | | | | | | | | |
| Adrenal cortex | + | + | + | + | + | + | + | + | + | + | + | + | + | + | + | + | + | + | + | + | + | + | + | + | + | |
| Adrenal medulla | + | + | + | + | + | + | + | + | + | + | + | + | + | + | + | + | + | + | + | + | + | + | + | + | + | |
| Pheochromocytoma benign | | | | | | | | | | | | | | | | | | | | | | | | | | |
| Islets, pancreatic | + | + | + | + | + | + | + | + | + | + | + | + | + | + | + | + | + | + | + | + | + | + | + | + | + | |
| Parathyroid gland | + | M | | M | | + | + | + | + | + | + | M | + | + | M | | M | | M | | | M | | M | | |
| Pituitary gland | + | + | + | M | + | + | + | + | + | + | + | + | + | + | + | + | | | + | IVI | | + | + | + | + | |
| Thyroid gland Follicular cell, adenoma | + | + | + | + | + | + | + | + | + | + | + | + | + | + | + | + | + | + | + | + | + | + | + | + | + | |
| Fonicular cen, adenoma | | | | | | | | | | | | | | | | | | | | | | | | | | |
| General Body System None | | | | | | | | | | | | | | | | | | | | | | | | | | |
| Genital System | | | | | | | | | | | | | | | | | | | | | | | | | | |
| Epididymis | + | + | + | + | + | + | + | + | + | + | + | + | + | + | + | + | + | + | + | + | + | + | + | + | + | |
| Preputial gland | + | + | + | + | + | + | + | + | + | + | + | + | + | + | + | + | M | + | + | + | + | + | + | + | + | |
| Prostate | + | + | + | + | + | + | + | + | + | + | + | + | + | + | + | + | + | + | + | + | + | + | + | A | + | |
| Seminal vesicle | + | + | + | + | + | + | + | + | + | + | + | + | + | + | + | + | + | + | + | + | + | + | + | Α | + | |
| Testes | + | + | + | + | + | + | + | + | + | + | + | + | + | + | + | + | + | + | + | + | + | + | + | + | + | |
| | | | | | | | | | | | | | | | | | | | | | | | | | | |

TABLE C2 Individual Animal Tumor Pathology of Male Mice in the 2-Year Inhalation Study of Cobalt Sulfate Heptahydrate: $3.0~mg/m^3$

| 3.0 mg/m ³ | | | | | | | | | | | | | | | | | | | | | | | | | |
|--|-------------|-------------|-------------|-------------|-------------|---|-------------------|------------|-------------|-------------|-------------|-------------|-------------|-------------|-------------|-------------|-------------|-------------|-------------|-------------|-------------|-------------|-------------|-------------|-----------------------------|
| Number of Days on Study | 6 5 3 | 6 7 3 | 6 7 8 | 6 8 6 | 7 1 3 | 3 | 7 7 3 3 3 3 | 3 | 7 3 3 | 7 3 4 | |
| Carcass ID Number | 6 2 4 | 6 3 3 | 6 3 8 | 6 3 4 | 6 2 3 | 0 | 6 6 0 0 3 7 | 0 (| 6 1 0 | 6 2 0 | 6 2 5 | 6 2 8 | 6 3 5 | 3 | 6 4 2 | 6 4 9 | 6 0 8 | 6 1 1 | 6 1 5 | 6 1 7 | 6 1 9 | 6 2 7 | 6 2 9 | 6 5 0 | Total Tissues/ Tumors |
| Alimentary System | | | | | | | | | | | | | | | | | | | | | | | | | |
| Esophagus | + | + | + | + | + | + | + - | + + | + | + | + | + | + | + | + | + | + | + | + | + | + | + | + | + | 50 |
| Gallbladder | + | + | + | + | + | M | + 1 | M + | + | + | + | + | + | + | + | + | + | + | + | + | + | + | + | + | 38 |
| ntestine large, colon | + | + | + | + | + | + | + - | + + | + | + | + | + | + | + | + | + | + | + | + | + | + | + | + | + | 47 |
| ntestine large, rectum | + | + | + | + | + | + | + - | + + | + | + | + | + | + | + | + | + | + | + | + | + | + | + | + | + | 47 |
| ntestine large, cecum | + | + | + | + | + | + | + - | + + | + | + | + | + | + | + | + | + | + | + | + | + | + | + | + | + | 46 |
| ntestine small, duodenum | + | + | + | + | + | + | + - | + + | + | + | + | + | + | + | + | + | + | + | + | + | + | + | + | + | 45 45 |
| ntestine small, jejunum ntestine small, ileum | + | + | + | + | + | + | + - | + + | + | + | + | + | + | + | + | + | + | + | + | + | + | + | + | + | 43 44 |
| Liver | + | + | + | + | + | + | T - | | | + | + | + | + | + | + | + | + | + | + | + | + | + | + | + | 50 |
| Hemangiosarcoma | X | ' | | | | ' | ' | | | ' | | | X | ' | | | X | | | | | | X | | 7 |
| Hepatoblastoma | • • | | | | | | | | X | X | | | | | | | | | | | | | | | 2 |
| Hepatocellular carcinoma | X | | X | X | X | X | 2 | XX | | | | | X | | X | | | | | X | | X | | | 26 |
| Hepatocellular carcinoma, multiple | | | | | | | | | X | | | | | | | | | X | | | | | | | 4 |
| Hepatocellular adenoma | | | | | | | X | | | | | | | | | | X | | | | | | | | 6 |
| Hepatocellular adenoma, multiple | X | X | | | | | | | | | | | | | | X | | | | X | X | | | | 7 |
| Histiocytic sarcoma | | | | X | | | | | | | | | | | | | | | | | | | | | 1 |
| Sarcoma | | | | | | | | | | | | | | | | | | | | | | | | | 1 |
| Mesentery | | | | | | | + | | | | | | | | | | + | | | | | | | | 4 |
| Hemangiosarcoma | | | | | | | | | | | | | | | | | X | | | | | | | | 1 |
| Sarcoma, metastatic, liver | | | | | | | | | | | | | | | | | | | | | | | | | 1 50 |
| Pancreas Sarcoma, metastatic, liver | + | + | + | + | + | + | + - | + + | + | + | + | + | + | + | + | + | + | + | + | + | + | + | + | + | 1 |
| Salivary glands | _ | _ | _ | _ | _ | _ | + - | | _ | _ | _ | _ | _ | _ | _ | _ | _ | _ | _ | _ | _ | _ | _ | _ | 50 |
| Stomach, forestomach | + | + | + | + | + | + | + - | + + | + | + | + | + | + | + | + | + | + | + | + | + | + | + | + | + | 50 |
| Sarcoma, metastatic, liver | | | • | | | | | | | | | | | | | | | | | | | | | | 1 |
| Stomach, glandular | + | + | + | + | + | + | + - | + + | + | + | + | + | + | + | + | + | + | + | + | + | + | + | + | + | 50 |
| Tooth | | | | | | | | | | | | | | | | | | | + | | | | | | 1 |
| Cardiovascular System | | | | | | | | | | | | | | | | | | | | | | | | | |
| Heart | + | + | + | + | + | + | + - | + + | + | + | + | + | + | + | + | + | + | + | + | + | + | + | + | + | 50 |
| Alveolar/bronchiolar carcinoma, metastatic, lung Sarcoma, metastatic, liver | | | | | | | | | | | | | | | | | | | | | | | | | 1 1 |
| Endocrine System | | | | | | | | | | | | | | | | | | | | | | | | | |
| Adrenal cortex | + | + | + | + | + | + | + - | + + | + | + | + | + | + | + | + | + | + | + | + | + | + | + | + | + | 50 |
| Adrenal medulla | + | + | + | + | + | + | + - | + + | + | + | + | + | + | + | + | + | + | + | + | + | + | + | + | + | 50 |
| Pheochromocytoma benign | | | | | | | | | | | | | | | | | | | | | | X | | | 1 |
| slets, pancreatic | + | + | + 1. # | + | + 1.4 | + | + - | + + | + | + | + | + 1. / | + | + | + | + | + | + | + | + | + | + N.4 | + | + | 50 |
| Parathyroid gland | | ıVI | IVI | M | IVI | + | + - | + + | + | + | + | IVI | M | IVI | + | M | + | + | + | + | + | IVI | + | + | 30 47 |
| Pituitary gland Phyroid gland | + | + | + | + | + | + | + - + | - + - · | + | + | + | + | + | + | + | + | + | + | + | + | + | + | + | + | 47 50 |
| Follicular cell, adenoma | | _ | _ | _ | _ | т | Τ - | г т | _ | _ | т | _ | т | Т | т | _ | X | _ | _ | т | т | _ | _ | Т | 1 |
| General Body System None | | | | | | | | | | | | | | | | | | | | | | | | | |
| Genital System | | | | | | | | | | | | | | | | | | | | | | | | | |
| Epididymis | + | + | + | + | + | + | + - | + + | + | + | + | + | + | + | + | + | + | + | + | + | + | + | + | + | 50 |
| Preputial gland | + | + | + | + | + | + | + - | + + | + | + | + | + | + | + | + | + | + | + | + | + | + | + | + | + | 49 |
| Prostate | + | + | + | + | + | + | + - | + + | + | + | + | + | + | + | + | + | + | + | + | + | + | + | + | + | 49 |
| | | | | | | | | | | | | | | | | | | | | | | | | | 40 |
| Seminal vesicle Festes | + | + | + | + | + | + | + - | + + | + | + | + | + | + | + | + | + | + | + | + | + | + | + | + | + | 49 50 |

TABLE C2 Individual Animal Tumor Pathology of Male Mice in the 2-Year Inhalation Study of Cobalt Sulfate Heptahydrate: $3.0\ mg/m^3$

| 3.0 mg/m ³ | | | | | | | | | | | | | | | | | | | | | | | | | | |
|--|-------------|-------------|-------------|------------------|------------------|-------------|------------------|-------------|------------------|-------------|------------------|-------------|-------------|-------------|------------------|-------|-------|------------------|-------------|-----------|------------------|-------------|-------------|------------------|-------------|--|
| Number of Days on Study | 3 9 9 | 4 1 4 | 5 0 2 | 5 2 4 | 5 2 7 | 5 3 3 | | 5 4 1 | 5 5 2 | 5 5 5 | 5 5 5 | 5 5 5 | 6 | 6 | 5 6 1 | 6 | 0 | | 6 1 3 | 1 | | 6 2 2 | 6 3 9 | 6 4 9 | 6 5 2 | |
| Carcass ID Number | 6 4 7 | 6 0 6 | 6 2 6 | 6 1 6 | 6 1 4 | 6 0 2 | | 6 1 2 | | 1 | 6 3 9 | 4 | 1 | 6 4 5 | 4 | 4 | 4 | 6 0 4 | 6 0 5 | 3 | 6 3 6 | 6 4 0 | 6 4 6 | 6 3 1 | 6 3 0 | |
| Hematopoietic System | | | | | | | | | | | | | | | | | | | | | | | | | | |
| Bone marrow | + | + | + | + | + | + | + | + | + | + | + | + | + | + | + | + | + | + | + | + | + | + | + | + | + | |
| Hemangiosarcoma | | | | | | | | | | | | | | | | | | | | | | | | | | |
| Lymph node | | | | | + | | | | | | | | | | | | | | | | | | | | | |
| Iliac, sarcoma, metastatic, liver | | | | X | | | | | | | | | | | | | | | | | | | | | | |
| Lymph node, bronchial | M | + | M | + | M | + | + | + | | M | M | M | M | + | M | M | M | + | M | M | + | M | . + | M | M | |
| Alveolar/bronchiolar carcinoma, metastatic, lung | | | | | | | | | X | | | | | | | | | | | | | | | | | |
| Sarcoma, metastatic, liver | | ٠. | | X | | | | | | | | | | | ٠. | | | | | | | | | | | |
| Lymph node, mandibular | + | | | | | | | | | | | | M | | | | | | | | + | | | | M | |
| Lymph node, mesenteric | + | + | + | + X | + | + | + | + | + | + | + | + | + | + | + | + | + | + | + | + | M | + | + | + | + | |
| Sarcoma, metastatic, liver Lymph node, mediastinal | | N | | | | | | | | λſ | | M | + | | | N | | т | | | | 1./ | <i>i</i> , | | M | |
| Alveolar/bronchiolar carcinoma, metastatic, lung | + | IVI | + | + | + | + | + | + | X | IVI | + | IVI | + | + | + | IVI | + | 1 | + | + | + | IVI | . + | + | IVI | |
| Sarcoma, metastatic, liver | | | | X | | | | | 71 | | | | | | | | | | | | | | | | | |
| Spleen | + | + | + | + | + | + | + | + | + | + | + | + | + | + | + | + | + | + | + | + | + | + | + | + | + | |
| Hemangiosarcoma | | | Ċ | Ċ | | Ċ | · | | | · | · | | | · | · | | Ċ | · | · | | · | · | | · | · | |
| Histiocytic sarcoma | | | | | | | | | | | | | | | | | | | | | | | | | | |
| Thymus | + | M | M | M | M | + | M | + | M | + | + | + | A | + | + | + | M | + | M | + | + | M | M | + | M | |
| T | | | | | | | | | | | | | | | | | | | | | | | | | | |
| Integumentary System | | ٠., | | | | | | | | | | | | | | | | | | | | | | | | |
| Mammary gland Skin | | | | | | | | | | | | | M | | | | | | | | | | | | | |
| Hemangiosarcoma | + | IVI | + | + | + | + | + | + | + | X | + | + | + | + | + | + | + | + | + | + | + | + | + | + | + | |
| Subcutaneous tissue, carcinoma | | | | | | | | | | 71 | | | | | | | | | | | | | | | | |
| | | | | | | | | | | | | | | | | | | | | | | | | | — | |
| Musculoskeletal System | | | | | | | | | | | | | | | | | | | | | | | | | | |
| Bone | + | + | + | + | + | + | + | + | + | + | + | + | + | + | + | + | + | + | + | + | + | + | + | + | + | |
| Hemangiosarcoma | | | | | | | | | | | | | | | | | | | | | | | | | | |
| Skeletal muscle | | | | | | | | | + | | | | | + | | | | | | | | | | | | |
| Alveolar/bronchiolar carcinoma, metastatic, lung | | | | | | | | | X | | | | | | | | | | | | | | | | | |
| | | | | | | | | | | | | | | | | | | | | | | | | | | |
| Nervous System | | | | | | | | | | | | | | | | | | | | | | | | | + | |
| Nervous System Brain | + | + | + | + | + | + | + | + | + | + | + | + | + | + | + | + | + | + | + | + | + | + | + | + | | |
| | + | + | + | + | + | + | + | + | + | + | + | + | + | + | + | + | + | + | + | + | + | + | + | + | | |
| Brain Spinal cord | + | + | + | + | + | + | + | + | + | + | + | + | + | + | + | + | + | + | + | + | + | + | | | | |
| Brain Spinal cord Respiratory System | + | + | + | + | + | + | + | + | + | + | + | + | + | + | + | + | + | + | + | + | + | + | | | | |
| Brain Spinal cord Respiratory System Larynx | + | + | + | + + | + + | + + | + + | + + | + + | + | + + | + + | + + | + + | + + | + + | + + | + + | + | + + + . | + + | + + | + + . | + | + | |
| Brain Spinal cord Respiratory System Larynx Lung | + + + | + + + | + + + | + + + v | + + + V | + + + | + + + V | + + + | + + + | + + + | + + + | + + + | + + + | | + + + | + + + | + + + | + + + v | + + + | + + + + | + + + v | + + + | | + + + V | +++ | |
| Brain Spinal cord Respiratory System Larynx Lung Alveolar/bronchiolar adenoma | + + + | + + + | + + + | + + X | + + X | + + + | + + X | + + + | + + + | + + + | + + + | + + + | + + + | + + X | +++ | +++ | + + + | + + X | + + + | + + + | + + X | | | + + X | | |
| Brain Spinal cord Respiratory System Larynx Lung Alveolar/bronchiolar adenoma Alveolar/bronchiolar adenoma, multiple | + + + | + + + | + + + | + + X | + + X | + + + | | + + + | | + + + | + + + | + + + | + + + | | + + + | + + + | + + + | | | + + + + | | | | | + + X | |
| Brain Spinal cord Respiratory System Larynx Lung Alveolar/bronchiolar adenoma Alveolar/bronchiolar adenoma, multiple Alveolar/bronchiolar carcinoma | +++ | + + + | + + + | + + X | + + X | +++ | | + + + | + + + X | + + + | + + + | + + + | + + + | | + + + | + + + | + + + | | + + + | + + + + | | | | | | |
| Brain Spinal cord Respiratory System Larynx Lung Alveolar/bronchiolar adenoma Alveolar/bronchiolar adenoma, multiple Alveolar/bronchiolar carcinoma Alveolar/bronchiolar carcinoma, multiple | + + + | + + + | + + + | + + X | + + X | + + + | | + + + | | + + + | + + + | + + + | + + + | | + + + | + + + | + + + | | | + + + + | | | | | | |
| Brain Spinal cord Respiratory System Larynx Lung Alveolar/bronchiolar adenoma Alveolar/bronchiolar adenoma, multiple Alveolar/bronchiolar carcinoma | + + + | + + + | + + + | + + X | + + X | + + + | | + + + | | + + + | + + + X | + + + | + + + | | + + + X | + + + | + + + | | | + + + + | | | | | | |
| Brain Spinal cord Respiratory System Larynx Lung Alveolar/bronchiolar adenoma Alveolar/bronchiolar adenoma, multiple Alveolar/bronchiolar carcinoma Alveolar/bronchiolar carcinoma, multiple Hemangiosarcoma, metastatic, liver | + + + + | + + + + | + + + + | X | + + X | | X | | X | | X | | | X | x | | | | | + + + + + | | | | | | |

TABLE C2 Individual Animal Tumor Pathology of Male Mice in the 2-Year Inhalation Study of Cobalt Sulfate Heptahydrate: $3.0~\text{mg/m}^3$

| o. o 8 | | | | | | | | | | | | | | | | | | | | | | | | | | |
|---|-------------|-------------|-------------|-------------|-------------|-------------|---|-------------|-------------|-------------|-------------|-------------|-------------|-------------|-------------|-------------|-------------|-------------|-------------|-------------|-------------|-------------|-------------|-------------|---|-----------------------------|
| Number of Days on Study | 6 5 3 | 6 7 3 | 6 7 8 | 6 8 6 | 7 1 3 | 7 3 3 | 3 | 7 3 3 | 7 3 4 | 3 | |
| Carcass ID Number | 6 2 4 | 6 3 3 | 6 3 8 | 6 3 4 | 6 2 3 | 6 0 1 | 0 | 6 0 7 | 6 0 9 | 1 | 2 | 2 | 6 2 8 | 6 3 5 | 3 | 6 4 2 | 6 4 9 | | 6 1 1 | 1 | 6 1 7 | 1 | 6 2 7 | 6 2 9 | 5 | Total Tissues/ Tumors |
| Hematopoietic System Bone marrow Hemangiosarcoma Lymph node | + | + | + | + | + | + X | + | + | + | + | + | + | + | + | + | + | + | + | + | + | + | + | + | + | + | 50 1 2 |
| Iliac, sarcoma, metastatic, liver Lymph node, bronchial Alveolar/bronchiolar carcinoma, metastatic, lung Sarcoma, metastatic, liver | I | M | + | M | M | M | + | + | + | M | M | + | + | + | + | + | + | + | + | M | M | + | M | + | + | 1 25 1 1 |
| Lymph node, mandibular Lymph node, mesenteric Sarcoma, metastatic, liver | + | | | + M | | | | | | | | + | + | M + | I + | M + | + | + | + | + | + | M + | M + | + | + | 31 47 1 |
| Lymph node, mediastinal Alveolar/bronchiolar carcinoma, metastatic, lung Sarcoma, metastatic, liver | + | + | M | Ι | + | + | + | M | + | M | + | + | + | M | + | M | M | + | + | + | + | + | + | + | M | 35 1 1 |
| Spleen Hemangiosarcoma Histiocytic sarcoma | + | + | + | + X | + | + X | + | + | + | + | + | + | + | + X | + | + | + | + | + | + | + | + | + | + | + | 50 2 1 |
| Thymus | M | M | + | + | + | M | + | + | + | + | M | + | M | + | + | + | M | + | + | M | + | M | M | M | + | 28 |
| Integumentary System Mammary gland Skin Hemangiosarcoma Subcutaneous tissue, carcinoma | M + | | | M + | | | | | | | | | | | | | | | M + | | | M + | | M + | | 49 2 1 |
| Musculoskeletal System Bone Hemangiosarcoma Skeletal muscle Alveolar/bronchiolar carcinoma, metastatic, lung | + | + | + | + | + | + X | + | + | + | + | + | + | + | + | + | + | + | + | + | + | + | + | + | + | + | 50 1 2 1 |
| Nervous System Brain Spinal cord | + | + | + | + | + | + | + | + | + | + | + | + | + | + | + | + | + | + | + | + | + | + | + | + | + | 50 1 |
| Respiratory System Larynx Lung Alveolar/bronchiolar adenoma Alveolar/bronchiolar adenoma, multiple | + + X | + | + | + + X | I + | + | + | + + X | + + X | +++ | + + X | + | +++ | +++ | + + X | + | + | + + X | + | + + X | + + X | + | + | + | + | 49 50 13 5 |
| Alveolar/bronchiolar carcinoma Alveolar/bronchiolar carcinoma, multiple Hemangiosarcoma, metastatic, liver Hepatocellular carcinoma, metastatic, liver | | X | X | | | X | X | X | - | | | | | X X | | X | | _ | X X | _ | | X | | X | X | 9 2 1 7 |
| Nose Trachea | + | + | + | + | + | + | + | + | + | + | + | + | + | + | + | + | + | + | + | + | + | + | + | + | + | 49 50 |

TABLE C2 Individual Animal Tumor Pathology of Male Mice in the 2-Year Inhalation Study of Cobalt Sulfate Heptahydrate: $3.0\ mg/m^3$

| Number of Days on Study | 3 9 9 | 4 1 4 | 5 0 2 | 5 2 4 | 5 2 7 | 5 3 3 | 5 3 6 | 5 4 1 | 5 5 2 | 5 5 5 | 5 5 5 | 5 5 5 | 5 6 0 | 5 6 1 | 5 6 1 | 5 6 6 | 6 0 8 | 6 1 1 | 6 1 3 | 6 1 8 | 6 1 8 | 6 2 2 | 6 3 9 | 6 4 9 | 6 5 2 | |
|--|-------------|-------------|-------------|-------------|-------------|-------------|-------------|-------------|-------------|-------------|-------------|-------------|-------------|-------------|-------------|-------------|-------------|-------------|-------------|-------------|-------------|-------------|-------------|-------------|-------------|--|
| Carcass ID Number | 6 4 7 | 6 0 6 | 6 2 6 | 6 1 6 | 6 1 4 | 6 0 2 | 6 2 2 | 6 1 2 | 6 2 1 | 6 1 8 | 6 3 9 | 6 4 1 | 6 1 3 | 6 4 5 | 6 4 8 | 6 4 4 | 6 4 3 | 6 0 4 | 6 0 5 | 6 3 2 | 6 3 6 | 6 4 0 | 6 4 6 | 6 3 1 | 6 3 0 | |
| Special Senses System Eye Harderian gland Adenoma | + | | | | | | | | | | | | | | | + | | | | | | | + | | | |
| Urinary System Kidney Alveolar/bronchiolar carcinoma, metastatic, lung Histiocytic sarcoma Renal tubule, adenoma | + | + | + | + | + | + | + | + | + X | + | + | + | + | + | + | + | + | + | + | + | + | + | + | + | + | |
| Ureter Urinary bladder | + | + | + | + | + | + | + | + | + | + | + | + | A | + | + | + | + | + | + | + | + | + | + | A | + | |
| Systemic Lesions Multiple organs Histiocytic sarcoma | + | + | + | + | + | + | + | + | + | + | + | + | + | + | + | + | + | + | + | + | + | + | + | + | + | |

TABLE C2 Individual Animal Tumor Pathology of Male Mice in the 2-Year Inhalation Study of Cobalt Sulfate Heptahydrate: $3.0\ mg/m^3$

| Number of Days on Study | 6 5 3 | 6 7 3 | 6 7 8 | 6 8 6 | 7 1 3 | 7 3 3 | 7 3 | 7 3 4 | 7 3 4 | 7 3 | 7 3 | 7 3 4 | 7 3 4 | 7 3 1 | |
|--|-------------|-------------|-------------|-------------|-------------|-------------|-------------|-------------|-------------|-------------|-------------|-------------|-------------|-------------|-------------|-------------|-------------|-------------|-------------|-------------|-------------|-------------|-------------|-------------|-------------|-----------------------------|
| Carcass ID Number | 6 2 4 | 6 3 3 | 6 3 8 | 6 3 4 | 6 2 3 | 6 0 1 | 6 0 3 | 6 0 7 | 6 0 9 | 6 1 0 | 6 2 0 | 6 2 5 | 6 2 8 | 6 3 5 | 6 3 7 | 6 4 2 | 6 4 9 | 6 0 8 | 6 1 1 | 6 1 5 | 6 1 7 | 6 1 9 | 6 2 7 | 6 2 9 | 6 5 0 | Total Tissues/ Tumors |
| Special Senses System Eye Harderian gland Adenoma | | + | | + X | | | | | | | | | | | | | | | | | | | | | + | 1 6 1 |
| Urinary System Kidney Alveolar/bronchiolar carcinoma, metastatic, lung Histiocytic sarcoma Renal tubule, adenoma | + | + | + | + X | + | + | + | + | + X | + | + | + | + | + | + | + | + | + | + | + | + | + | + | + | + | 50 1 1 |
| Ureter Urinary bladder | + | + | + | + | + | + | + | + | + | + | + | + | + | + | + | + | + | + | + | + | + | + | + | + | + | 1 48 |
| Systemic Lesions Multiple organs Histiocytic sarcoma | + | + | + | + X | + | + | + | + | + | + | + | + | + | + | + | + | + | + | + | + | + | + | + | + | + | 50 1 |

TABLE C3
Statistical Analysis of Primary Neoplasms in Male Mice in the 2-Year Inhalation Study of Cobalt Sulfate Heptahydrate

| | Chamber Control | 0.3 mg/m ³ | 1.0 mg/m ³ | 3.0 mg/m ³ |
|---|------------------------|-----------------------|-----------------------|-----------------------|
| Harderian Gland: Adenoma | | | | |
| Overall rate ^a | 4/50 (8%) | 2/50 (4%) | 2/50 (4%) | 1/50 (2%) |
| Adjusted rate ^b | 13.2% | 6.5% | 8.3% | 4.5% |
| Terminal rate ^C | 1/22 (5%) | 2/31 (6%) | 2/24 (8%) | 0/20 (0%) |
| 'irst incidence (days) | 600 | 733 (T) | 733 (T) | 686 |
| ife table test ^d | P=0.270N | P=0.221N | P=0.306N | P=0.239N |
| ogistic regression test ^d | P=0.229N | P=0.307N | P=0.324N | P=0.192N |
| ochran-Armitage test ^d | P=0.185N | 1 0.00111 | 1 0.021. | 1 0110211 |
| sher exact test ^d | 1 0.1001. | P=0.339N | P=0.339N | P=0.181N |
| | | | | |
| iver: Hemangiosarcoma | | | | |
| Overall rate | 2/50 (4%) | 4/50 (8%) | 8/50 (16%) | 7/50 (14%) |
| Adjusted rate | 9.1% | 11.5% | 23.5% | 25.0% |
| Terminal rate | 2/22 (9%) | 2/31 (6%) | 2/24 (8%) | 3/20 (15%) |
| 'irst incidence (days) | 733 (T) | 685 | 523 | 502 |
| ife table test | P=0.036 | P=0.500 | P=0.071 | P=0.064 |
| Logistic regression test | P=0.078 | P=0.441 | P=0.050 | P=0.069 |
| Cochran-Armitage test | P=0.096 | | | |
| isher exact test | | P=0.339 | P=0.046 | P=0.080 |
| iver: Hepatocellular Adenoma | | | | |
| Overall rate | 22/50 (44%) | 21/50 (42%) | 25/50 (50%) | 13/50 (26%) |
| djusted rate | 71.4% | 57.5% | 74.0% | 42.3% |
| erminal rate | 14/22 (64%) | 16/31 (52%) | 16/24 (67%) | 5/20 (25%) |
| irst incidence (days) | 470 | 614 | 440 | 533 |
| ife table test | P=0.192N | P=0.102N | P=0.473 | P=0.123N |
| ogistic regression test | P=0.061N | P=0.290N | P=0.389 | P=0.067N |
| Cochran-Armitage test | P=0.026N | 1 -0.2301V | 1 -0.303 | 1 -0.0071 |
| isher exact test | 1 -0.02011 | P=0.500N | P=0.344 | P=0.046N |
| | | | | |
| Liver: Hepatocellular Carcinoma | 99/50 (469/) | 00/50 (000/) | 00/50 (000/) | 00/50 (000/) |
| Overall rate | 23/50 (46%) | 33/50 (66%) | 30/50 (60%) | 30/50 (60%) |
| Adjusted rate | 60.8% | 69.5% | 66.5% | 71.2% |
| Terminal rate | 9/22 (41%) 482 | 17/31 (55%) 460 | 10/24 (42%) 440 | 9/20 (45%) 502 |
| irst incidence (days) .ife table test | P=0.074 | P=0.398 | P=0.262 | P=0.094 |
| ogistic regression test | P=0.471 | P=0.396 P=0.017 | P=0.097 | P=0.094 P=0.143 |
| Cochran-Armitage test | P=0.303 | r =0.017 | 1-0.037 | r —0.143 |
| isher exact test | r_0.303 | P=0.035 | P=0.115 | P=0.115 |
| isher chact test | | 1 -0.033 | 1 -0.113 | 1 -0.113 |
| iver: Hepatocellular Adenoma or Carcinoma | | | | |
| Overall rate | 38/50 (76%) | 41/50 (82%) | 43/50 (86%) | 38/50 (76%) |
| djusted rate | 89.8% | 85.2% | 93.2% | 83.9% |
| Terminal rate | 18/22 (82%) | 24/31 (77%) | 21/24 (88%) | 13/20 (65%) |
| First incidence (days) | 470 | 460 | 440 | 502 |
| Life table test | P=0.134 | P=0.161N | P=0.425 | P=0.338 |
| ogistic regression test | P=0.375N | P=0.284 | P=0.155 | P=0.591 |
| | | | | |
| Cochran-Armitage test | P=0.399N | | | |

TABLE C3
Statistical Analysis of Primary Neoplasms in Male Mice in the 2-Year Inhalation Study of Cobalt Sulfate Heptahydrate

| | Chamber Control | 0.3 mg/m ³ | 1.0 mg/m ³ | 3.0 mg/m ³ |
|--|------------------------|-----------------------|-----------------------|-----------------------|
| Liver: Hepatoblastoma | | | | |
| Overall rate | 4/50 (8%) | 0/50 (0%) | 2/50 (4%) | 2/50 (4%) |
| Adjusted rate | 11.8% | 0.0% | 7.6% | 10.0% |
| Terminal rate | 1/22 (5%) | 0/31 (0%) | 1/24 (4%) | 2/20 (10%) |
| First incidence (days) | 533 | _e (070) | 705 | 733 (T) |
| Life table test | P=0.596 | P=0.043N | P=0.313N | P=0.390N |
| Logistic regression test | P=0.567N | P=0.095N | P=0.342N | P=0.345N |
| Cochran-Armitage test | P=0.549N | 1 =0.00014 | 1 -0.01211 | 1 =0.0401 |
| Fisher exact test | 1 -0.01011 | P=0.059N | P=0.339N | P=0.339N |
| Liver: Hepatocellular Carcinoma or Hepatoblast | oma | | | |
| Overall rate | 27/50 (54%) | 33/50 (66%) | 31/50 (62%) | 31/50 (62%) |
| Adjusted rate | 66.6% | 69.5% | 67.7% | 73.8% |
| Adjusted rate Terminal rate | 10/22 (45%) | 17/31 (55%) | 10/24 (42%) | 10/20 (50%) |
| First incidence (days) | 482 | 460 | 440 | 502 |
| Life table test | P=0.106 | P=0.458N | P=0.436 | P=0.190 |
| Logistic regression test | P=0.500N | P=0.062 | P=0.221 | P=0.328 |
| Cochran-Armitage test | P=0.414 | 1 =0.002 | 1 -0.221 | 1 -0.320 |
| Fisher exact test | 1-0.414 | P=0.154 | P=0.272 | P=0.272 |
| Liver: Hepatocellular Adenoma, Hepatocellular | Carcinoma or Honatohl | actoma | | |
| Overall rate | 40/50 (80%) | 41/50 (82%) | 44/50 (88%) | 39/50 (78%) |
| Adjusted rate | 90.3% | 85.2% | 93.5% | 86.2% |
| Terminal rate | 18/22 (82%) | 24/31 (77%) | 21/24 (88%) | 14/20 (70%) |
| First incidence (days) | 470 | 460 | 440 | 502 |
| Life table test | P=0.134 | P=0.100N | P=0.488 | P=0.383 |
| Logistic regression test | P=0.340N | P=0.423 | P=0.204 | P=0.494N |
| Cochran-Armitage test | P=0.376N | 1 -0.423 | 1 -0.204 | 1 -0.4541 |
| Fisher exact test | 1 -0.5701 | P=0.500 | P=0.207 | P=0.500N |
| | | | | |
| Lung: Alveolar/bronchiolar Adenoma | 0/50 (100() | 10/50 (040/) | 10/50 (000/) | 10/50 (000/) |
| Overall rate | 9/50 (18%) | 12/50 (24%) | 13/50 (26%) | 18/50 (36%) |
| Adjusted rate | 30.4% | 30.9% | 41.1% | 54.6% |
| Terminal rate | 4/22 (18%) | 6/31 (19%) | 7/24 (29%) | 7/20 (35%) |
| First incidence (days) | 600 | 460 | 548 | 524 |
| Life table test | P=0.005 | P=0.589 | P=0.308 | P=0.024 |
| Logistic regression test | P=0.018 | P=0.353 | P=0.256 | P=0.027 |
| Cochran-Armitage test | P=0.029 | D_0 010 | D_0 995 | D-0.005 |
| Fisher exact test | | P=0.312 | P=0.235 | P=0.035 |
| Lung: Alveolar/bronchiolar Carcinoma | | | | |
| Overall rate | 4/50 (8%) | 5/50 (10%) | 7/50 (14%) | 11/50 (22%) |
| Adjusted rate | 13.2% | 16.1% | 25.3% | 43.7% |
| Terminal rate | 2/22 (9%) | 5/31 (16%) | 4/24 (17%) | 7/20 (35%) |
| First incidence (days) | 449 | 733 (T) | 687 | 552 |
| T 10 . 11 | P=0.004 | P=0.603N | P=0.313 | P=0.031 |
| | | | | |
| Logistic regression test | P=0.006 | P=0.528 | P=0.273 | P=0.033 |
| Life table test Logistic regression test Cochran-Armitage test Fisher exact test | P=0.006 P=0.021 | P=0.528 P=0.500 | P=0.273 P=0.262 | P=0.033 P=0.045 |

TABLE C3
Statistical Analysis of Primary Neoplasms in Male Mice in the 2-Year Inhalation Study of Cobalt Sulfate Heptahydrate

| | Chamber Control | 0.3 mg/m ³ | 1.0 mg/m ³ | 3.0 mg/m ³ |
|--|------------------------|-----------------------|-----------------------|-----------------------|
| Lung: Alveolar/bronchiolar Adenoma or Carcin | oma | | | |
| Overall rate | 11/50 (22%) | 14/50 (28%) | 19/50 (38%) | 28/50 (56%) |
| Adjusted rate | 35.5% | 36.5% | 56.5% | 78.8% |
| Ferminal rate | 5/22 (23%) | 8/31 (26%) | 10/24 (42%) | 13/20 (65%) |
| First incidence (days) | 449 | 460 | 548 | 524 |
| Life table test | P< 0.001 | P=0.544N | P=0.122 | P< 0.001 |
| ogistic regression test | P< 0.001 | P=0.345 | P=0.071 | P< 0.001 |
| Cochran-Armitage test | P< 0.001 | 1 0.010 | 1 0.0.1 | 1 (0.001 |
| isher exact test | 1 (0,001 | P=0.322 | P=0.063 | P< 0.001 |
| pleen: Hemangiosarcoma | | | | |
| Overall rate | 1/47 (2%) | 3/50 (6%) | 1/49 (2%) | 2/50 (4%) |
| Adjusted rate | 3.0% | 8.5% | 3.1% | 10.0% |
| Perminal rate | 0/22 (0%) | 1/31 (3%) | 0/24 (0%) | 2/20 (10%) |
| First incidence (days) | 651 | 685 | 681 | 733 (T) |
| Life table test | P=0.454 | P=0.419 | P=0.739N | P=0.450 |
| Logistic regression test | P=0.524 | P=0.337 | P=0.754N | P=0.465 |
| Cochran-Armitage test | P=0.596 | 1 -0.001 | 1-0.10111 | 1 -0.100 |
| isher exact test | 1 -0.000 | P=0.332 | P=0.742N | P=0.523 |
| All O | | | | |
| All Organs: Hemangiosarcoma | 0/50 (00/) | 0/50 (100/) | 0/50 (100/) | 0/50 (100/) |
| Overall rate | 3/50 (6%) | 6/50 (12%) | 8/50 (16%) | 9/50 (18%) |
| adjusted rate | 11.8% | 17.6% | 23.5% | 31.1% |
| Ferminal rate | 2/22 (9%) | 4/31 (13%) | 2/24 (8%) | 4/20 (20%) |
| First incidence (days) | 651 | 685 | 523 | 502 |
| ife table test | P=0.025 | P=0.423 | P=0.139 | P=0.047 |
| ogistic regression test | P=0.061 | P=0.344 | P=0.103 | P=0.054 |
| Cochran-Armitage test | P=0.079 | D 0.040 | D 0 100 | D 0 001 |
| isher exact test | | P=0.243 | P=0.100 | P=0.061 |
| All Organs: Hemangioma or Hemangiosarcoma | | | | - (() |
| Overall rate | 5/50 (10%) | 6/50 (12%) | 8/50 (16%) | 9/50 (18%) |
| Adjusted rate | 20.7% | 17.6% | 23.5% | 31.1% |
| Germinal rate | 4/22 (18%) | 4/31 (13%) | 2/24 (8%) | 4/20 (20%) |
| First incidence (days) | 651 | 685 | 523 | 502 |
| ife table test | P=0.060 | P=0.528N | P=0.338 | P=0.149 |
| ogistic regression test | P=0.120 | P=0.605N | P=0.289 | P=0.162 |
| Cochran-Armitage test | P=0.160 | | | |
| isher exact test | | P=0.500 | P=0.277 | P=0.194 |
| All Organs: Benign Neoplasms | | | | |
| Overall rate | 30/50 (60%) | 30/50 (60%) | 30/50 (60%) | 27/50 (54%) |
| Adjusted rate | 84.8% | 74.3% | 77.7% | 73.0% |
| Terminal rate | 17/22 (77%) | 21/31 (68%) | 16/24 (67%) | 11/20 (55%) |
| 'irst incidence (days) | 470 | 460 | 440 | 524 |
| ife table test | P=0.276 | P=0.086N | P=0.430N | P=0.538 |
| ogistic regression test | P=0.437N | P=0.353N | P=0.542N | P=0.444N |
| Cochran-Armitage test | P=0.279N | | | |
| | | | | |

TABLE C3
Statistical Analysis of Primary Neoplasms in Male Mice in the 2-Year Inhalation Study of Cobalt Sulfate Heptahydrate

| | Chamber Control | 0.3 mg/m ³ | 1.0 mg/m ³ | 3.0 mg/m ³ |
|---|------------------------|-----------------------|-----------------------|-----------------------|
| All Organs: Malignant Neoplasms | | | | |
| Overall rate | 33/50 (66%) | 39/50 (78%) | 41/50 (82%) | 38/50 (76%) |
| Adjusted rate | 73.8% | 79.4% | 85.1% | 87.8% |
| Terminal rate | 11/22 (50%) | 21/31 (68%) | 17/24 (71%) | 15/20 (75%) |
| First incidence (days) | 449 | 460 | 440 | 502 |
| Life table test | P=0.053 | P=0.374N | P=0.270 | P=0.141 |
| Logistic regression test | P=0.412 | P=0.042 | P=0.037 | P=0.205 |
| Cochran-Armitage test | P=0.318 | | | |
| Fisher exact test | | P=0.133 | P=0.055 | P=0.189 |
| All Organs: Benign or Malignant Neoplasms | | | | |
| Overall rate | 49/50 (98%) | 48/50 (96%) | 47/50 (94%) | 46/50 (92%) |
| Adjusted rate | 100.0% | 96.0% | 95.9% | 95.8% |
| Terminal rate | 22/22 (100%) | 29/31 (94%) | 22/24 (92%) | 18/20 (90%) |
| First incidence (days) | 449 | 460 | 440 | 502 |
| Life table test | P=0.114 | P=0.028N | P=0.283N | P=0.435 |
| Logistic regression test | P=0.238N | P=0.527N | P=0.297N | P=0.279N |
| Cochran-Armitage test | P=0.143N | | | |
| Fisher exact test | | P=0.500N | P=0.309N | P=0.181N |

(T)Terminal sacrifice

Number of neoplasm-bearing animals/number of animals examined. Denominator is number of animals examined microscopically for liver, lung, and spleen; for other tissues, denominator is number of animals necropsied.

b Kaplan-Meier estimated neoplasm incidence at the end of the study after adjustment for intercurrent mortality

C Observed incidence at terminal kill

d Beneath the chamber control incidence are the P values associated with the trend test. Beneath the exposed group incidence are the P values corresponding to pairwise comparisons between the chamber controls and that exposed group. The life table test regards neoplasms in animals dying prior to terminal kill as being (directly or indirectly) the cause of death. The logistic regression test regards these lesions as nonfatal. The Cochran-Armitage and Fisher exact tests compare directly the overall incidence rates. For all tests, a negative trend or a lower incidence in an exposure group is indicated by N.

e Not applicable; no neoplasms in animal group

TABLE C4a Historical Incidence of Alveolar/bronchiolar Neoplasms in Chamber Control Male B6C3F₁ Mice^a

| | | Incidence in Con | trols | |
|--------------------------------------|--------------------------|------------------|----------------------|--|
| Study | Adenoma | Carcinoma | Adenoma or Carcinoma | |
| Historical Incidence at Battelle Pac | ific Northwest Laborator | ies | | |
| 1,3-Butadiene | 18/50 | 5/50 | 21/50 | |
| Acetonitrile | 6/50 | 4/50 | 10/50 | |
| Allyl Glycidyl Ether | 7/50 | 0/50 | 7/50 | |
| 2-Chloroacetophenone | 7/50 | 6/50 | 11/50 | |
| -Epinephrine Hydrochloride | 11/50 | 5/50 | 15/50 | |
| Chloroethane | 3/50 | 2/50 | 5/50 | |
| Hexachlorocyclopentadiene | 11/49 | 0/49 | 11/49 | |
| p-Chlorobenzalmalononitrile (CS2) | 7/49 | 7/49 | 14/49 | |
| Ozone | 6/50 | 8/50 | 14/50 | |
| Overall Historical Incidence | | | | |
| Total | 141/947 (14.9%) | 75/947 (7.9%) | 205/947 (21.7%) | |
| Standard deviation | 7.0% | 5.7% | 8.0% | |
| Range | 6%-36% | 0%-16% | 10%-42% | |

^a Data as of 12 May 1995

TABLE C4b Historical Incidence of Hemangiosarcoma of the Liver in Chamber Control Male $B6C3F_1$ Mice^a

| Study | Incidence in Controls | |
|---|--|--|
| Historical Incidence at Battelle Pacific Northy | vest Laboratories | |
| 1,3-Butadiene Acetonitrile Allyl Glycidyl Ether 2-Chloroacetophenone <i>I</i> -Epinephrine Hydrochloride Chloroethane Hexachlorocyclopentadiene <i>o</i> -Chlorobenzalmalononitrile (CS2) Ozone | 0/50 1/50 0/49 0/50 1/50 0/50 0/50 0/50 0/49 | |
| Overall Historical Incidence | | |
| Total Standard deviation Range | 12/947 (1.3%) 1.7% 0%-6% | |

^a Data as of 12 May 1995

TABLE C5
Summary of the Incidence of Nonneoplastic Lesions in Male Mice in the 2-Year Inhalation Study of Cobalt Sulfate Heptahydrate^a

| | Chambe | r Control | 0.3 | mg/m³ | 1.0 | mg/m³ | 3.0 | mg/m³ |
|------------------------------------|--------|-------------|------|----------|------|--------|------|---------|
| Disposition Summary | | | | | | | | |
| Animals initially in study | 5 | 60 | | 50 | | 50 | | 50 |
| Early deaths | | . • | | | | | | |
| Accidental deaths | | 1 | | | | | | 1 |
| Moribund | 1 | .9 | | 16 | | 17 | | 23 |
| Natural deaths | | 8 | | 3 | | 9 | | 6 |
| Survivors | | | | | | | | |
| Terminal sacrifice | 2 | 22 | | 31 | | 24 | | 20 |
| Animals examined microscopically | 5 | 60 | | 50 | | 50 | | 50 |
| Alimentary System | | | | | | | | |
| Gallbladder | (37) | | (41) | | (38) | | (38) | |
| Degeneration, hyaline | | (3%) | | (2%) | | (5%) | (30) | |
| Infiltration cellular, lymphocyte | 1 | (570) | 1 | (270) | | (3%) | | |
| Intestine small, duodenum | (45) | | (49) | | (42) | (0,0) | (45) | |
| Hyperplasia, lymphoid | (10) | | (10) | | | (2%) | (10) | |
| Inflammation, chronic | | | | | | (2%) | | |
| Necrosis, focal | | | | | | (2%) | | |
| Liver | (50) | | (50) | | (50) | (270) | (50) | |
| Basophilic focus | | (2%) | (00) | | (00) | | (00) | |
| Clear cell focus | 1 | (270) | 3 | (6%) | 2 | (4%) | | |
| Clear cell focus, multiple | | | Ü | (0,0) | | (2%) | | |
| Cyst | | | | | - | (270) | 1 | (2%) |
| Eosinophilic focus | 8 | (16%) | 7 | (14%) | 9 | (18%) | | (4%) |
| Eosinophilic focus, multiple | 1 | | | (2%) | | (6%) | ~ | (1/0) |
| Infiltration cellular, lymphocyte | | (2%) | - | (270) | Ü | (0,0) | | |
| Inflammation, chronic | | (66%) | 36 | (72%) | 40 | (80%) | 39 | (78%) |
| Karyomegaly | | (78%) | | (70%) | | (78%) | | (86%) |
| Mineralization | | (2%) | 00 | (1070) | 00 | (1070) | 10 | (0070) |
| Mitotic alteration | | (270) | | | | | 1 | (2%) |
| Necrosis, focal | 3 | (6%) | 3 | (6%) | 6 | (12%) | | (2%) |
| Regeneration | | (64%) | | (60%) | | (70%) | | (76%) |
| Vacuolization cytoplasmic, diffuse | 02 | (/0) | | (6%) | | (2%) | 00 | (. 3/0) |
| Vacuolization cytoplasmic, focal | | | 0 | (3,0) | | (2%) | | |
| Bile duct, hyperplasia | | | 3 | (6%) | | (12%) | 4 | (8%) |
| Oval cell, hyperplasia | 38 | (76%) | | (72%) | | (80%) | | (88%) |
| Mesentery | (3) | · · · · · / | (4) | (= · =/ | (5) | ·/ | (4) | () |
| Inflammation, chronic | , , | (33%) | (-) | | (0) | | , , | (25%) |
| Mineralization | - | (/ | | | 1 | (20%) | - | () |
| Artery, fibrosis | 1 | (33%) | | | - | / | 1 | (25%) |
| Artery, inflammation, chronic | | . , | 1 | (25%) | | | | . , |
| Fat, necrosis | 1 | (33%) | | (50%) | 3 | (60%) | | |
| Pancreas | (48) | . , | (50) | | (49) | | (50) | |
| Acinus, atrophy | () | | | (2%) | () | | () | |
| Stomach, forestomach | (49) | | (50) | | (50) | | (50) | |
| Cyst | () | | () | | | (2%) | (10) | |
| Hyperplasia, squamous | 4 | (8%) | 2 | (4%) | _ | * * | 2 | (4%) |
| Inflammation | | . , | | . , | | | | (2%) |

 $^{^{\}mathrm{a}}$ Number of animals examined microscopically at the site and the number of animals with lesion

TABLE C5
Summary of the Incidence of Nonneoplastic Lesions in Male Mice in the 2-Year Inhalation Study of Cobalt Sulfate Heptahydrate

| | Chamber Control | 0.3 mg/m ³ | 1.0 mg/m ³ | 3.0 mg/m ³ |
|---|---|---|--|---|
| Alimentary System (continued) Stomach, glandular Mineralization Tooth Inflammation | (48) | (50) | (50) | (50) 1 (2%) (1) 1 (100%) |
| Cardiovascular System Heart Cardiomyopathy Inflammation, chronic Artery, inflammation, chronic Atrium, thrombosis | (50) 1 (2%) 1 (2%) | (50) 4 (8%) 2 (4%) | (50) 2 (4%) 1 (2%) 1 (2%) 3 (6%) | (50) 1 (2%) 2 (4%) |
| Endocrine System Adrenal cortex Accessory adrenal cortical nodule Hyperplasia Inflammation Necrosis | (49) 3 (6%) | (50) 4 (8%) 1 (2%) 1 (2%) | (49) 1 (2%) 5 (10%) | (50) 2 (4%) |
| Necrosis, diffuse Adrenal medulla Hyperplasia Necrosis, diffuse Thyroid gland Inflammation Follicular cell, hyperplasia | (48) 1 (2%) (49) 3 (6%) | (50) (50) 17 (34%) | 1 (2%) (49) 1 (2%) (50) 11 (22%) | (50) 5 (10%) (50) 1 (2%) 10 (20%) |
| General Body System Tissue NOS Inflammation, chronic | (1) | | (1) 1 (100%) | |
| Genital System Epididymis Degeneration Granuloma sperm Inflammation, chronic | (49) 1 (2%) | (50) | (50) 1 (2%) | (50) 1 (2%) 2 (4%) |
| Mineralization Penis Inflammation, chronic Preputial gland Cyst Inflammation, chronic Inflammation, suppurative Prostate Inflammation Seminal vesicle Inflammation, chronic | (1) 1 (100%) (49) 1 (2%) 13 (27%) (46) 2 (4%) (48) | 2 (4%) (50) 2 (4%) 12 (24%) 2 (4%) (50) | 1 (2%) (50) 3 (6%) 9 (18%) 2 (4%) (44) 2 (5%) (49) 1 (2%) | (49) 1 (2%) 5 (10%) (49) 1 (2%) (49) |
| Testes Atrophy Degeneration, focal | (49) | (50) 2 (4%) | (50) 1 (2%) | (50) 2 (4%) |

TABLE C5
Summary of the Incidence of Nonneoplastic Lesions in Male Mice in the 2-Year Inhalation Study of Cobalt Sulfate Heptahydrate

| | Chamber Control | 0.3 mg/m ³ | 1.0 mg/m ³ | 3.0 mg/m ³ |
|--|-----------------|--|-----------------------------|--------------------------|
| Hematopoietic System | | | | |
| Lymph node | (1) | (1) | (2) | (2) |
| Iliac, hyperplasia, lymphoid | , | 1 (100%) | · / | 1 (50%) |
| Iliac, infiltration cellular, histiocyte | | , , | 1 (50%) | , , |
| Renal, hyperplasia, lymphoid | | 1 (100%) | | |
| Lymph node, bronchial | (21) | (24) | (28) | (25) |
| Infiltration cellular, plasma cell | ` ' | 1 (4%) | ` , | ` , |
| Infiltration cellular, histiocyte | 1 (5%) | , , | | 1 (4%) |
| Lymph node, mesenteric | (49) | (48) | (43) | (47) |
| Hematopoietic cell proliferation | (- / | (- / | 1 (2%) | |
| Hemorrhage | 2 (4%) | 2 (4%) | 4 (9%) | 3 (6%) |
| Hyperplasia, lymphoid | () | 1 (2%) | () | 2 (4%) |
| Inflammation, chronic | 1 (2%) | _ (=:0) | 2 (5%) | 2 (4%) |
| Lymph node, mediastinal | (43) | (28) | (31) | (35) |
| Hyperplasia, lymphoid | (-/ | 1 (4%) | 4 (13%) | |
| Infiltration cellular, plasma cell | 1 (2%) | 1 (4%) | - (, | |
| Infiltration cellular, histiocyte | 2 (5%) | - () | 1 (3%) | |
| Inflammation, chronic | (2.3) | | 1 (3%) | 1 (3%) |
| Spleen | (47) | (50) | (49) | (50) |
| Angiectasis | 1 (2%) | (00) | (10) | 1 (2%) |
| Hematopoietic cell proliferation | 10 (21%) | 6 (12%) | 6 (12%) | 14 (28%) |
| Hyperplasia, lymphoid | 10 (21/0) | 4 (8%) | 0 (1270) | 1 (2%) |
| Integumentary System Skin Inflammation, chronic Inflammation, suppurative Ulcer Epidermis, hyperplasia Prepuce, inflammation, chronic Prepuce, ulcer | (49) 4 (8%) | (50) 1 (2%) 1 (2%) 1 (2%) 1 (2%) 1 (2%) | (49) 2 (4%) 1 (2%) 1 (2%) | (49) 2 (4%) 1 (2%) |
| Musculoskeletal System | | | | |
| Bone | (50) | (50) | (50) | (50) |
| Fracture | | | | 1 (2%) |
| Skeletal muscle | (1) | | | (2) |
| Inflammation, chronic, focal | | | | 1 (50%) |
| Nervous System None | | | | |
| Respiratory System | | | | |
| | (49) | (40) | (49) | (40) |
| Larynx Foreign body | (48) | (49) | (48) | (49) |
| 0 0 | 1 (2%) | 27 (700/) | /0 (1000/) | 44 (000/) |
| Metaplasia, squamous | | 37 (76%) | 48 (100%) | 44 (90%) |

TABLE C5
Summary of the Incidence of Nonneoplastic Lesions in Male Mice in the 2-Year Inhalation Study of Cobalt Sulfate Heptahydrate

| | Chamber Control | 0.3 mg/m ³ | 1.0 mg/m ³ | 3.0 mg/m ³ |
|---|-----------------|-----------------------|-----------------------|-----------------------|
| Respiratory System (continued) | | | | |
| Lung | (50) | (50) | (50) | (50) |
| Hemorrhage | 1 (2%) | , , | 1 (2%) | 1 (2%) |
| Infiltration cellular, diffuse, histiocyte | 1 (2%) | 2 (4%) | 4 (8%) | 10 (20%) |
| Infiltration cellular, focal, histiocyte | 10 (20%) | 5 (10%) | 8 (16%) | 17 (34%) |
| Inflammation, chronic | 10 (00.0) | 1 (2%) | 1 (2%) | 3 (6%) |
| Alveolar epithelium, hyperplasia | | 4 (8%) | 4 (8%) | 4 (8%) |
| Alveolar epithelium, goblet cell, metaplasia, | | - (0.0) | - (0.0) | - (5.5) |
| focal | | 1 (2%) | | |
| Artery, thrombosis | | 1 (270) | 1 (2%) | |
| Bronchus, hyperplasia | | | 1 (2%) | |
| Bronchus, vacuolization cytoplasmic | | 18 (36%) | 34 (68%) | 38 (76%) |
| Nose | (50) | (50) | (48) | (49) |
| Hemorrhage | (30) | (30) | (40) | 1 (2%) |
| Inflammation, suppurative | | 1 (2%) | | 6 (12%) |
| Olfactory epithelium, atrophy | | 1 (470) | 29 (60%) | 48 (98%) |
| Olfactory epithelium, degeneration, hyaline | | | 29 (00%) | 2 (4%) |
| Olfactory epithelium, hyperplasia | | | 2 (4/6) | ` ' |
| | | | | 10 (20%) |
| Olfactory epithelium, metaplasia | - | | | 2 (4%) |
| Respiratory epithelium, degeneration, hyalir | | (50) | (50) | 1 (2%) |
| Frachea | (49) | (50) | (50) | (50) |
| Inflammation, chronic | 1 (2%) | | | |
| Special Senses System | | | | |
| Eye | (1) | | (1) | (1) |
| Degeneration | 1 (100%) | | | 1 (100%) |
| Hemorrhage | | | | 1 (100%) |
| Inflammation | | | | 1 (100%) |
| Cornea, inflammation | | | 1 (100%) | |
| Harderian gland | (4) | (4) | (4) | (6) |
| Inflammation, acute | | 1 (25%) | | |
| Urinary System | | | | |
| Kidney | (49) | (50) | (50) | (50) |
| Cyst | (-0) | 1 (2%) | (33) | 1 (2%) |
| Infiltration cellular, mixed cell | 5 (10%) | 1 (2%) | 5 (10%) | 3 (6%) |
| Inflammation, chronic | 1 (2%) | - (·) | 1 (2%) | - (, |
| Metaplasia, osseous | 1 (2/0) | | 1 (2%) | |
| Mineralization | | | 1 (2/0) | 1 (2%) |
| Nephropathy | 11 (22%) | 13 (26%) | 7 (14%) | 9 (18%) |
| Glomerulus, amyloid deposition | 11 (22/0) | 13 (20%) | 7 (1470) | 2 (4%) |
| Medulla, inflammation, chronic | | 1 (2/0) | | 1 (2%) |
| Renal tubule, hyperplasia | | | | |
| | (40) | (40) | (45) | 1 (2%) |
| Jrinary bladder Inflammation | (46) 3 (7%) | (49) | (45) 3 (7%) | (48) 3 (6%) |
| | | | | |

APPENDIX D SUMMARY OF LESIONS IN FEMALE MICE IN THE 2-YEAR INHALATION STUDY OF COBALT SULFATE HEPTAHYDRATE

| TABLE D1 | Summary of the Incidence of Neoplasms in Female Mice | |
|------------------|--|-----|
| | in the 2-Year Inhalation Study of Cobalt Sulfate Heptahydrate | 174 |
| TABLE D2 | Individual Animal Tumor Pathology of Female Mice | |
| | in the 2-Year Inhalation Study of Cobalt Sulfate Heptahydrate | 178 |
| TABLE D3 | Statistical Analysis of Primary Neoplasms in Female Mice | |
| | in the 2-Year Inhalation Study of Cobalt Sulfate Heptahydrate | 198 |
| TABLE D4a | Historical Incidence of Alveolar/bronchiolar Neoplasms | |
| | in Chamber Control Female B6C3F ₁ Mice | 203 |
| TABLE D4b | Historical Incidence of Hemangiosarcoma of the Liver | |
| | in Chamber Control Female B6C3F ₁ Mice | 203 |
| TABLE D5 | Summary of the Incidence of Nonneoplastic Lesions in Female Mice | |
| | in the 2-Year Inhalation Study of Cobalt Sulfate Heptahydrate | 204 |

 $\begin{tabular}{ll} TABLE\ D1\\ Summary\ of\ the\ Incidence\ of\ Neoplasms\ in\ Female\ Mice\ in\ the\ 2-Year\ Inhalation\ Study\ of\ Cobalt\ Sulfate\ Heptahydrate^a\\ \end{tabular}$

| | Chamber Control | 0.3 mg/m ³ | 1.0 mg/m ³ | 3.0 mg/m ³ |
|---|------------------------|-----------------------|-----------------------|-----------------------|
| Disposition Summary | | | | |
| Animals initially in study | 50 | 50 | 50 | 50 |
| Early deaths Moribund | 11 | 10 | 13 | 16 |
| Natural deaths | 5 | 3 | 15 5 | 6 |
| Survivors | 3 | J | 3 | O |
| Terminal sacrifice | 34 | 37 | 32 | 28 |
| Animals examined microscopically | 50 | 50 | 50 | 50 |
| Alimentary System | | | | |
| Gallbladder | (43) | (43) | (38) | (43) |
| Intestine large, cecum | (49) | (49) | (48) | (47) |
| Leiomyoma | | | | 1 (2%) |
| Intestine small, duodenum | (47) | (48) | (47) | (45) |
| Intestine small, jejunum | (48) | (49) | (47) | (44) |
| Hemangiosarcoma | (40) | (10) | 1 (2%) | (4.5) |
| Intestine small, ileum | (48) | (48) | (47) | (45) |
| Liver | (50) | (50) | (50) | (49) |
| Hemangiosarcoma | 1 (2%) | 0 (100/) | 3 (6%) | 4 (00/) |
| Hepatocellular carcinoma | 12 (24%) | 9 (18%) | 16 (32%) | 4 (8%) |
| Hepatocellular adenoma | 7 (14%) | 7 (14%) | 11 (22%) | 9 (18%) |
| Hepatocellular adenoma, multiple | 1 (2%) | 3 (6%) | 2 (4%) | 3 (6%) |
| Hepatocholangiocarcinoma Histiocytic sarcoma | 2 (4%) 3 (6%) | 2 (4%) | | 2 (4%) |
| Mesentery | (10) | (12) | (8) | (7) |
| Hemangioma | (10) | (12) | (6) | 1 (14%) |
| Hemangiosarcoma | | 1 (8%) | 1 (13%) | 1 (1470) |
| Hepatocholangiocarcinoma, metastatic, live | r 1 (10%) | 1 (070) | 1 (1370) | |
| Histiocytic sarcoma | 1 (10/0) | 1 (8%) | | |
| Sarcoma | 1 (10%) | 1 (0/0) | | |
| Pancreas | (50) | (50) | (49) | (49) |
| Histiocytic sarcoma | 1 (2%) | (==/ | (==/ | (==/ |
| Salivary glands | (50) | (50) | (50) | (50) |
| Stomach, forestomach | (50) | (50) | (49) | (50) |
| Squamous cell papilloma | 1 (2%) | 1 (2%) | \ -/ | 1 (2%) |
| Stomach, glandular | (50) | (50) | (49) | (50) |
| Muscularis, serosa, sarcoma | 1 (2%) | | • | |
| Cardiovascular System | | | | |
| Heart | (50) | (50) | (50) | (50) |
| Hepatocholangiocarcinoma, metastatic, live | ` ' | (30) | (30) | (30) |
| Trepatoenolangiocaremonia, inclastatic, iive | 1 (2/0) | | | |

TABLE D1
Summary of the Incidence of Neoplasms in Female Mice in the 2-Year Inhalation Study of Cobalt Sulfate Heptahydrate

| | Chamber Control | 0.3 mg/m ³ | 1.0 mg/m ³ | 3.0 mg/m ³ |
|---|-----------------|-----------------------|-----------------------|-----------------------|
| Endocrine System | | | | |
| Adrenal cortex | (50) | (50) | (49) | (50) |
| Histiocytic sarcoma | (==) | 1 (2%) | () | () |
| Capsule, adenoma | | 1 (2%) | | |
| Adrenal medulla | (49) | (50) | (49) | (49) |
| Pheochromocytoma benign | | 1 (2%) | | |
| Islets, pancreatic | (50) | (50) | (49) | (49) |
| Adenoma | 1 (2%) | | | 1 (2%) |
| Pituitary gland | (48) | (47) | (47) | (48) |
| Pars distalis, adenoma | 11 (23%) | 8 (17%) | 7 (15%) | 8 (17%) |
| Thyroid gland | (50) | (49) | (49) | (49) |
| Follicular cell, adenoma | 3 (6%) | | 0 (40/) | 5 (10%) |
| Follicular cell, carcinoma | 1 (2%) | | 2 (4%) | |
| General Body System None | | | | |
| Canital Sustan | | | | |
| Genital System | (49) | (40) | (40) | (49) |
| Ovary Arrhenoblastoma benign | (48) 1 (2%) | (49) | (49) | (48) |
| Cystadenocarcinoma | 1 (2/0) | 1 (2%) | | |
| Cystadenocarchiona | 2 (4%) | 3 (6%) | 3 (6%) | 3 (6%) |
| Granulosa cell tumor benign | 1 (2%) | J (U/U) | 1 (2%) | 3 (0/0) |
| Histiocytic sarcoma | 1 (2%) | 1 (2%) | 1 (2/0) | 1 (2%) |
| Luteoma | 1 (2%) | - (-/9) | 1 (2%) | - (~.0) |
| Teratoma benign | 1 (2%) | 1 (2%) | 1 (2%) | |
| Yolk sac carcinoma | · · -/ | · · -/ | 1 (2%) | |
| Uterus | (50) | (50) | (49) | (49) |
| Hemangioma | ` ' | 1 (2%) | 2 (4%) | ` ' |
| Hemangiosarcoma | | 1 (2%) | , , | |
| Histiocytic sarcoma | 1 (2%) | | | 1 (2%) |
| Leiomyoma | 1 (2%) | | | |
| Leiomyosarcoma | | | | 1 (2%) |
| Polyp stromal | | 2 (4%) | | |
| Hematopoietic System | | | | |
| Bone marrow | (50) | (50) | (49) | (50) |
| Histiocytic sarcoma | 1 (2%) | (00) | (10) | 2 (4%) |
| Lymph node | (3) | (6) | (3) | (4) |
| Histiocytic sarcoma | 1 (33%) | \~/ | \ ~ / | \=/ |
| Lumbar, histiocytic sarcoma | 1 (33%) | | | |
| Renal, histiocytic sarcoma | 2 (67%) | | | |
| Lymph node, bronchial | (30) | (34) | (27) | (35) |
| Hepatocholangiocarcinoma, metastatic, liver | | , , | , , | • • |
| Histiocytic sarcoma | 1 (3%) | 1 (3%) | | 1 (3%) |
| Lymph node, mandibular | (37) | (37) | (36) | (36) |
| Histiocytic sarcoma | 2 (5%) | 2 (5%) | | 1 (3%) |
| Lymph node, mesenteric | (46) | (45) | (46) | (44) |
| Histiocytic sarcoma | 3 (7%) | 2 (4%) | | 1 (2%) |

TABLE D1 Summary of the Incidence of Neoplasms in Female Mice in the 2-Year Inhalation Study of Cobalt Sulfate Heptahydrate

| | Chamber Control | 0.3 mg/m ³ | 1.0 mg/m ³ | 3.0 mg/m³ |
|--|------------------|-----------------------|-----------------------|------------------|
| Hematopoietic System (continued) | | | | |
| Lymph node, mediastinal Alveolar/bronchiolar carcinoma, metastatic, | (41) | (36) | (28) | (34) |
| lung Hepatocholangiocarcinoma, metastatic, live | 2 (5%) | | | 1 (3%) |
| Histiocytic sarcoma | 3 (7%) | 2 (6%) | (40) | 1 (3%) |
| pleen Histiocytic sarcoma | (50) 3 (6%) | (50) 2 (4%) | (49) | (49) 1 (2%) |
| Гһутиѕ | (41) | (44) | (41) | (41) |
| Histiocytic sarcoma | 1 (2%) | 1 (2%) | | |
| ntegumentary System | | | | |
| Mammary gland | (47) | (50) | (50) | (50) |
| Adenoma Carcinoma | 1 (2%) | 1 (2%) | 1 (2%) | 1 (2%) 1 (2%) |
| Skin | (49) | (50) | (50) | (50) |
| Hemangiosarcoma | | | 1 (2%) | 1 (00/) |
| Histiocytic sarcoma Squamous cell carcinoma | 1 (2%) | | | 1 (2%) |
| Subcutaneous tissue, mast cell tumor benigr | 1 | | 1 (2%) | |
| Subcutaneous tissue, sarcoma | 6 (12%) | 2 (4%) | | |
| Musculoskeletal System | | | | |
| Skeletal muscle | | (1) | (2) | (1) |
| Sarcoma | | | 1 (50%) | 1 (100%) |
| Nervous System | | | | |
| Brain | (50) | (50) | (50) | (50) |
| Respiratory System | | | | |
| Larynx | (50) | (49) | (47) | (50) |
| ung Alveolar/bronchiolar adenoma | (50) 3 (6%) | (50) 5 (10%) | (50) 8 (16%) | (50) 8 (16%) |
| Alveolar/bronchiolar adenoma, multiple | 3 (070) | 1 (2%) | 1 (2%) | 2 (4%) |
| Alveolar/bronchiolar carcinoma | 1 (2%) | 1 (2%) | 4 (8%) | 9 (18%) |
| Hepatocellular carcinoma, metastatic, liver | 3 (6%) | | 5 (10%) | 2 (4%) |
| Hepatocholangiocarcinoma, metastatic, liver Histiocytic sarcoma | 2 (4%) 3 (6%) | 2 (4%) | | 1 (2%) |
| Sarcoma, metastatic, skin | 1 (2%) | , , | | , , |
| Nose | (50) | (50) | (49) | (48) |
| Special Senses System | | (-) | | |
| Harderian gland Adenoma | (2) 2 (100%) | (2) 2 (100%) | | (1) 1 (100%) |
| Authonia | ۵ (۱۵۵/۵) | ۵ (۱۵۵/۵) | | 1 (100/0) |

TABLE D1 Summary of the Incidence of Neoplasms in Female Mice in the 2-Year Inhalation Study of Cobalt Sulfate Heptahydrate

| | Chamber | r Control | 0.3 | mg/m³ | 1.0 | mg/m³ | 3.0 | mg/m³ |
|---|---------|-----------|------|-------|------|-------|------|-------|
| Urinary System | | | | | | | | |
| Kidney | (50) | | (50) | | (50) | | (50) | |
| Histiocytic sarcoma | 2 | (4%) | 1 | (2%) | | | 1 | (2%) |
| Urinary bladder | (48) | | (47) | | (45) | | (46) | |
| Histiocytic sarcoma | 1 | (2%) | | | | | | |
| Systemic Lesions | | | | | | | | |
| Multiple organs ^b | (50) | | (50) | | (50) | | (50) | |
| Histiocytic sarcoma | | (6%) | | (4%) | (, | | | (6%) |
| Lymphoma malignant | 4 | (8%) | 7 | (14%) | 7 | (14%) | 5 | (10%) |
| Neoplasm Summary | | | | | | | | |
| Total animals with primary neoplasms ^c | 4 | 2 | | 41 | | 43 | | 39 |
| Total primary neoplasms | 7 | | | 61 | | 76 | | 68 |
| Total animals with benign neoplasms | 2 | | | 32 | | 27 | | 27 |
| Total benign neoplasms | 3 | | | 36 | | 38 | | 44 |
| Total animals with malignant neoplasms | 2 | | | 22 | | 31 | | 21 |
| Total malignant neoplasms | 3 | | | 25 | | 38 | | 24 |
| Total animals with metastatic neoplasms | | 6 | | | | 5 | | 3 |
| Total metastatic neoplasms | 1 | | | | | 5 | | 3 |

Number of animals examined microscopically at the site and the number of animals with neoplasm Number of animals with any tissue examined microscopically Primary neoplasms: all neoplasms except metastatic neoplasms

TABLE D2 Individual Animal Tumor Pathology of Female Mice in the 2-Year Inhalation Study of Cobalt Sulfate Heptahydrate: **Chamber Control**

| Number of Days on Study | 2 2 5 | 5 3 1 | 5 5 9 | 5 8 3 | 5 9 6 | 6 0 9 | 6 1 9 | 6 2 0 | 6 3 9 | 6 4 3 | 6 5 2 | 6 5 6 | 7 | 9 | | 1 | 3 | 3 | 7 3 4 | 7 3 4 | 7 3 5 | 3 | 7 3 5 | 7 3 5 | 7 3 5 | |
|---|-------------|-------------|-------------|-------------|-------------|-------------|-------------|-------------|-------------|-------------|-------------|-------------|----|----|--------------|----------|-------------|----------|-------------|-------------|-------------|-----|-------------|-------------|-------------|--|
| Carcass ID Number | 1 3 6 | 2 | 1 3 7 | 1 1 5 | 0 | 1 4 8 | 1 0 2 | 1 4 6 | 0 | 2 | 1 2 1 | 0 | 0 | 2 | 5 | 4 | 1 1 0 | 1 | 1 1 9 | 3 | 0 | 0 | 1 1 2 | 1 | 1 | |
| Alimentary System | | | | | | | | | | | | | | | | | | | | | | | | | | |
| Esophagus | + | + | + | + | + | + | + | + | + | + | + | + | + | + | + | + | + | + | + | + | + | + | + | + | + | |
| Gallbladder | ī. | · 1 + | + | A | + | À | À | À | + | + | + | + | + | + | A | + | + | + | + | + | + | + | + | + | + | |
| Intestine large, colon | + | + | + | + | + | | | + | + | + | + | + | + | + | + | + | + | <u>.</u> | + | + | + | + | + | + | + | |
| Intestine large, rectum | + | + | + | + | + | + | + | + | + | + | + | + | + | + | + | + | + | + | + | + | + | + | + | + | + | |
| Intestine large, cecum | + | + | + | + | + | | | | | + | + | + | + | + | + | + | + | + | + | + | + | + | + | + | + | |
| Intestine small, duodenum | | · + | · | Δ | | | | | + | + | + | + | | _ | <u>.</u> | <u>.</u> | <u>'</u> | <u>.</u> | <u>'</u> | <u>'</u> | <u>.</u> | · | · + | + | <u>.</u> | |
| Intestine small, jejunum | + | + | + | A | + | | | + | | + | + | + | + | + | + | + | + | <u>.</u> | + | + | + | + | + | + | + | |
| Intestine small, ileum | | · | + | + | + | | | À | | + | + | + | + | + | + | + | + | <u>.</u> | <u>.</u> | <u>.</u> | · | · | <u>.</u> | <u>.</u> | + | |
| Liver | | + | + | + | + | + | | | + | | + | | | + | | • | | + | + | + | + | + | + | + | + | |
| Hemangiosarcoma | | | | | | | ' | | ' | ' | | | ' | | | | ' | | | ' | | | | ' | ' | |
| Hepatocellular carcinoma | | | | | | X | X | | | | | | | | | X | X | | X | | | | X | | X | |
| Hepatocellular adenoma | | | | | | 21 | 21 | | | | | | | | | X | 21 | | 21 | | | | 21 | | 21 | |
| Hepatocellular adenoma, multiple | | | | | | | | | | | | | | | | 71 | | | | | | | | | | |
| Hepatocholangiocarcinoma | | | | | | | | X | | | | | | | X | | | | | | | | | | | |
| Histiocytic sarcoma | | | | | | | | Λ. | | | | X | X | | Λ. | | | | | | | | | | | |
| Mesentery | | | + | | | | | + | | | | /1 | ^ | Λ. | | | + | | | _ | | + | | | | |
| Hepatocholangiocarcinoma, metastatic, liver | | | | | | | | X | | | | | | | | | т | | | _ | | - | | | | |
| Sarcoma | | | | | | | | Λ | | | | | | | | | | | | | | | | | | |
| Pancreas | | _ | _ | _ | | _ | _ | _ | _ | _ | _ | _ | + | + | + | _ | _ | _ | _ | _ | _ | _ | _ | _ | _ | |
| Histiocytic sarcoma | | т | _ | т | _ | т | т | т | т | т | т | т | _ | X | т | т | т | т | т | _ | т | т | т | _ | Τ | |
| Salivary glands | | | | | | | | | | | | | + | + | | | | | | | | | | | | |
| Stomach, forestomach | | | | | | | _ | _ | _ | | | _ | _ | _ | _ | _ | _ | Τ. | _ | _ | | | _ | _ | | |
| Squamous cell papilloma | | | _ | | _ | _ | _ | т | _ | т | т | т | _ | т | т | т | _ | т | т | _ | _ | т | т | _ | Τ | |
| Stomach, glandular | | | | | | | | | | | | | | | | | | | | | | | | | | |
| Muscularis, serosa, sarcoma | + | + | + | + | + | + | + | + | + | + | + | + | + | + | + | + | + | + | + | + | + | + | + | + | + | |
| Muscularis, Serosa, Sarconia | | | | | | | | | | | | | | | | | | | | | | | | | | |
| Cardiovascular System | | | | | | | | | | | | | | | | | | | | | | | | | | |
| Heart | + | + | + | + | + | + | + | + | + | + | + | + | + | + | + | + | + | + | + | + | + | + | + | + | + | |
| Hepatocholangiocarcinoma, metastatic, liver | | | | | | | | | | | | | | | X | | | | | | | | | | | |
| Endocrino System | | | | | | | | | | | | | | | | | | | | | | | | | | |
| Endocrine System Adrenal cortex | | | | | | | | | , | , | , | , | , | | | | | | | | | | , | | | |
| Adrenal medulla | + | + | + | + | + | + | + | + M | + | + | + | + | + | + | + | + | + | + | + | + | + | + | + | + | + | |
| | + | + | + | + | + | + | + | 171 | + | + | + | + | + | + | + | + | + | + | + | + | + | + | + | + | + | |
| Islets, pancreatic Adenoma | + | + | + | + | + | + | + | + | + | + | + | + | + | + | + | + | + | + | + | + | + | + | + | + | + | |
| Adenoma Parathyroid gland | | | 1.4 | | M | λί | | 1/ | , | ъл | , | ъ. | ŊЛ | | Ŋ./ſ | | Ŋ.ſ | | Ŋ.f | ъл | | 1.1 | | | | |
| Pituitary gland | + | + | | I | | + | | | | | | | + | | | | | | | | | + | | | | |
| Pars distalis, adenoma | + | + | + | 1 | X | + | + | + | + | + | + | + | + | | ⁺ | | + | + | + X | + | + | + | + | + | 1 | |
| Thyroid gland | | , | | | | | | | | | | | | | | | | | | | | | | | | |
| Follicular cell, adenoma | + | + | + | + | + | + | + X | + | + | + | + | + | + | + | + | + | + | + | + | + | + | + | + | + | + | |
| Follicular cell, carcinoma | | | | | | | Λ | | | | | | | | | X | | | | | | | | | | |
| romeulai cen, caremonia | | | | | | | | | | | | | | | | Λ | | | | | | | | | | |

General Body System

None

M: Missing tissue I: Insufficient tissue

X: Lesion present Blank: Not examined

^{+:} Tissue examined microscopically A: Autolysis precludes examination

TABLE D2
Individual Animal Tumor Pathology of Female Mice in the 2-Year Inhalation Study of Cobalt Sulfate Heptahydrate: Chamber Control

| 3 5 | 7 3 5 | 3 5 | 3 5 | 3 5 | 3 5 | 3 5 | 7 3 5 | 7 3 5 | 7 3 5 | 7 3 6 | 3 6 | |
|-------------|-------------|-------------------------|---|---|---|---|---|---|---------------------------------------|---------------------------------------|---------------------------------------|---------------------------------------|---------------------------------------|---------------------------------------|---------------------------------------|---------------------------------------|---------------------------------------|---------------------------------------|---------------------------------------|---------------------------------------|---------------------------------------|---------------------------------------|---------------------------------------|---------------------------------------|---------------------------------------|
| 1 1 6 | 1 1 7 | 2 | 2 | 2 | 2 | 3 | 3 | 4 | 4 | 0 | 0 | 1 | 2 | 2 | 3 | 3 | 3 | 3 | 3 | 4 | 4 | 4 | 4 | 4 | Total Tissues/ Tumors |
| | | | | | | | | | | | | | | | | | | | | | | | | | |
| + | + | + | + | + | + | + | + | + | + | + | + | + | + | + | + | + | + | + | + | + | + | + | + | + | 50 |
| + | + | + | + | + | + | + | + | + | + | + | + | + | + | + | + | + | M | + | + | + | + | + | + | + | 43 |
| + | + | + | + | + | + | + | + | + | + | + | + | + | + | + | + | + | + | + | + | + | + | + | + | + | 49 |
| + | + | + | + | + | + | + | + | + | + | + | + | + | + | + | + | + | + | + | + | + | + | + | + | + | 50 |
| + | + | + | + | + | + | + | + | + | + | + | + | + | + | + | + | + | + | + | + | + | + | + | + | + | 49 |
| + | + | + | + | + | + | + | + | + | + | + | + | + | + | + | + | + | + | + | + | + | + | + | + | + | 47 |
| + | + | + | + | + | + | + | + | + | + | + | + | + | + | + | + | + | + | + | + | + | + | + | + | + | 48 |
| | · | · | | · | · | · | _ | · | · | · | · | _ | _ | · | · + | · | · | · | _ | · | · | _ | | · | 48 |
| · | · + | <u>.</u> | · | · + | · + | <u>.</u> | <u>.</u> | · + | <u>.</u> | <u>.</u> | <u>.</u> | <u>.</u> | <u>.</u> | <u>.</u> | <u>'</u> | <u>.</u> | <u>.</u> | · | · + | · + | · | · + | · + | <u>.</u> | 50 |
| ' | ' | | Ÿ | ' | ' | | | ' | ' | | | | | ' | ' | ' | ' | | ' | | | ' | | | 1 |
| | | | 71 | Y | Y | | | | | | | | | | | | | Y | Y | Y | | | | | 12 |
| | v | | | | 71 | | | | | | v | | v | | v | | | 71 | 71 | 71 | | | | v | 7 |
| | Λ | v | | Λ | | | | | | | Λ | | Λ | | Λ | | | | | | | | | Λ | 1 |
| | | Λ | | | | | | | | | | | | | | | | | | | | | | | 2 |
| | | | | | | | | | | | | | | | | | | | | | | | | | |
| | | | | | | | | | | | | | | | | | | | | | | | | | 3 |
| | | + | + | | | | | | | + | | | | | | | | + | | | | + | | | 10 |
| | | | | | | | | | | | | | | | | | | | | | | ٠, | | | 1 |
| | | | | | | | | | | | | | | | | | | | | | | | | | 1 |
| + | + | + | + | + | + | + | + | + | + | + | + | + | + | + | + | + | + | + | + | + | + | + | + | + | 50 |
| | | | | | | | | | | | | | | | | | | | | | | | | | 1 |
| + | + | + | + | + | + | + | + | + | + | + | + | + | + | + | + | + | + | + | + | + | + | + | + | + | 50 |
| + | + | + | + | + | + | + | + | + | + | + | + | + | + | + | + | + | + | + | + | + | + | + | + | + | 50 |
| | | | | | | | X | | | | | | | | | | | | | | | | | | 1 |
| + | + | + | + | + | + | + | + | + | + | + | + | + | + | + | + | + | + | + | + | + | + | + | + | + | 50 |
| | | | | | | | | | | | | | | | | | | | | | | X | | | 1 |
| | | | | | | | | | | | | | | | | | | | | | | | | | |
| + | + | + | + | + | + | + | + | + | + | + | + | + | + | + | + | + | + | + | + | + | + | + | + | + | 50 |
| | | | | | | | | | | | | | | | | | | | | | | | | | 1 |
| | | | | | | | | | | | | | | | | | | | | | | | | | |
| + | + | + | + | + | + | + | + | + | + | + | + | + | + | + | + | + | + | + | + | + | + | + | + | + | 50 |
| + | + | + | + | + | + | + | + | + | + | + | + | + | + | + | + | + | + | + | + | + | + | + | + | + | 49 |
| + | + | + | + | + | + | + | + | + | + | + | + | + | + | + | + | + | + | + | + | + | + | + | + | + | 50 |
| | | | | | | | | | | | | | | | | X | | | | | | | | | 1 |
| + | + | + | + | М | М | M | M | М | + | М | М | + | M | M | + | | + | + | M | + | M | M | + | M | 25 |
| + | + | + | + | + | + | + | + | + | + | + | + | | | + | + | + | + | + | + | + | + | + | + | + | 48 |
| | • | | | • | • | | | , | • | • | | | • | | | | • | | • | | · | • | | • | 11 |
| | + | + | + | + | + | | | + | + | + | | + | + | + | | + | + | | + | | + | + | + | + | 50 |
| - | | | | ' | | | | ' | ' | ' | | ' | ' | | ' | | | | ' | | | ' | | ' | 3 |
| | /1 | | | | | | | | | | | | | 71 | | | | | | | | | | | 1 |
| | 5 1 1 | 3 3 5 5 5 1 1 1 1 1 6 7 | 3 3 3 5 5 5 5 1 1 1 1 1 2 6 7 2 + + + + + + + + + + + + + + + + + + | 3 3 3 3 3 5 5 5 5 5 1 1 1 1 1 1 1 1 1 2 2 2 6 7 2 4 4 1 1 1 1 1 1 1 1 1 1 1 1 1 1 1 1 1 | 3 3 3 3 3 3 3 5 5 5 5 5 5 5 5 5 5 5 5 5 | 3 3 3 3 3 3 3 3 3 5 5 5 5 5 5 5 5 5 5 5 | 3 3 3 3 3 3 3 3 3 3 3 5 5 5 5 5 5 5 5 5 | 3 3 3 3 3 3 3 3 3 3 3 3 3 5 5 5 5 5 5 5 | 3 3 3 3 3 3 3 3 3 3 3 3 3 3 3 3 3 3 3 | 3 3 3 3 3 3 3 3 3 3 3 3 3 3 3 3 3 3 3 | 3 3 3 3 3 3 3 3 3 3 3 3 3 3 3 3 3 3 3 | 3 3 3 3 3 3 3 3 3 3 3 3 3 3 3 3 3 3 3 | 3 3 3 3 3 3 3 3 3 3 3 3 3 3 3 3 3 3 3 | 3 3 3 3 3 3 3 3 3 3 3 3 3 3 3 3 3 3 3 | 3 3 3 3 3 3 3 3 3 3 3 3 3 3 3 3 3 3 3 | 3 3 3 3 3 3 3 3 3 3 3 3 3 3 3 3 3 3 3 | 3 3 3 3 3 3 3 3 3 3 3 3 3 3 3 3 3 3 3 | 3 3 3 3 3 3 3 3 3 3 3 3 3 3 3 3 3 3 3 | 3 3 3 3 3 3 3 3 3 3 3 3 3 3 3 3 3 3 3 | 3 3 3 3 3 3 3 3 3 3 3 3 3 3 3 3 3 3 3 | 3 3 3 3 3 3 3 3 3 3 3 3 3 3 3 3 3 3 3 | 3 3 3 3 3 3 3 3 3 3 3 3 3 3 3 3 3 3 3 | 3 3 3 3 3 3 3 3 3 3 3 3 3 3 3 3 3 3 3 | 3 3 3 3 3 3 3 3 3 3 3 3 3 3 3 3 3 3 3 | 3 3 3 3 3 3 3 3 3 3 3 3 3 3 3 3 3 3 3 |

General Body System

None

TABLE D2 Individual Animal Tumor Pathology of Female Mice in the 2-Year Inhalation Study of Cobalt Sulfate Heptahydrate: Chamber Control

| S | Chamber Control | | | | | | | | | | | | | | | | | | | | | | | | | | |
|--|---|-----|---|-----|---|-----|---|---|-----|----|-----|---|---|----|---|------------|----------|-----|-----|----|-----|-----|---|---|---|---|--|
| Carcass ID Number | Number of Days on Study | 2 | 3 | 5 | 8 | 9 | 0 | 1 | 2 | 3 | 4 | 5 | 5 | 7 | 9 | 9 | 1 | 3 | | | | | | | | | |
| Citoral gland Ovary | Carcass ID Number | 3 | 2 | 3 | 1 | 0 | 4 | 0 | 4 | 0 | 2 | 2 | 0 | 0 | 2 | 5 | 4 | 1 | 1 | 1 | 3 | 0 | 0 | 1 | 1 | 1 | |
| Ovary | Genital System | | | | | | | | | | | | | | | | | | | | | | | | | | |
| Arrhenoblastoma benign Cystadenoma Granulosa cell tumor benign Histocytic sarcoma Luteona Teratoma benign Uterus Histocytic sarcoma Lelomyoma Hematopoietic System Bone marrow Histocytic sarcoma Lumph node, bronchial Hepatocholangiocarcinoma, metastatic, liver Histocytic sarcoma Lymph node, bronchial Hepatocholangiocarcinoma, metastatic, liver Histocytic sarcoma Lymph node, bronchial Histocytic sarcoma Lymph node, bronchial Hepatocholangiocarcinoma, metastatic, liver Histocytic sarcoma Lymph node, bronchial Histocytic sarcoma Lymph node, bronchial Hepatocholangiocarcinoma, metastatic, liver Histocytic sarcoma Lymph node, bronchial Histocytic sarcoma Lymph node, bronchial Hepatocholangiocarcinoma, metastatic, liver Histocytic sarcoma Lymph node, bronchial Histocytic sarcoma Lymph node, bronchial Hepatocholangiocarcinoma, metastatic, liver Histocytic sarcoma Lymph node, bronchial Lymph node, bronchial Histocytic sarcoma Lymph node, bronchial Lymph node, bron | Clitoral gland | M | + | + | + | + | + | + | + | + | + | + | + | M | M | + | + | + | + | M | + | + | + | M | + | + | |
| Cystadenoma Granulosa cell tumor benign Histiocytic sarcoma Luteoma Teratoma benign Uterus Histiocytic sarcoma Lefonyoma Hematopoietic System Bone marrow Histiocytic sarcoma Lefonyoma Hematopoietic System Mistiocytic sarcoma Lefonyoma Hematopoietic System Mistiocytic sarcoma Lefonyoma Home arrow Histiocytic sarcoma Lefonyoma Histiocytic sarcoma Lefonyoma M M M M M M M M M M M M M M M M M M M | Ovary | + | + | + | + | + | + | + | + | + | + | + | + | + | + | + | + | I | + | + | + | + | + | + | + | + | |
| Sample | | | | | | | | | | | | | | | | | | | | | | | | | | | |
| Histocytic sarcoma | | | | | | | | | | | | | | | | | | | | | | 3.7 | | | | | |
| Lettoma benign | | | | | | | | | | | | | | | v | | | | | | | Х | | | | | |
| Testoma benign | | | | | | | | | | | | | | | Λ | | | | | Y | | | | | | | |
| Uterus | | | | | | | | | | | | | | | | | | | | Λ. | | | | | | | |
| Histocytic sarcoma | o contract of the contract of | + | + | + | + | + | + | + | + | + | + | + | + | + | + | + | + | + | + | + | + | + | + | + | + | + | |
| Hematopoietic System | | | | | | | | | | | | | | | | | | | | | | | | | | | |
| Bone marrow | Leiomyoma | | | | | | | | | | | | | | | | | | | | | | | | | | |
| Bone marrow | Hematonoietic System | | | | | | | | | | | | | | | | | | | | | | | | | | |
| Histiocytic sarcoma Lymph node Histiocytic sarcoma Lumbar, histiocytic sarcoma Lymph node, bronchial Hepatocholangiocarcinoma, metastatic, liver Histiocytic sarcoma Lymph node, mandibular Hymph node, mandibular Histiocytic sarcoma Lymph node, mandibular Histiocytic sarcoma Lymph node, mandibular Lymph node, mandibular Histiocytic sarcoma Lymph node, mandibular Histiocytic sarcoma Lymph node, mediastinal Hepatocholangiocarcinoma, metastatic, liver Histiocytic sarcoma Thympis Histiocytic sarcoma Thymp | | + | + | + | + | + | + | + | + | + | + | + | + | + | + | + | + | + | + | + | + | + | + | + | + | + | |
| Lymph node Histocytic sarcoma | | · | Ċ | · | | Ċ | | | • | · | · | · | | Ċ | X | · | · | | Ċ | | | Ċ | Ċ | · | · | Ċ | |
| Lumbar, histiocytic sarcoma Renal, histiocytic sarcoma Lymph node, mediastinal Hepatocholangiocarcinoma, metastatic, liver Histiocytic sarcoma Lymph node, mediastinal Hepatocholangiocarcinoma, metastatic, liver Histiocytic sarcoma Tymph node, mediastinal Hepatocholangi | Lymph node | | | | | | | | | | | | + | | | | | | | | | | | | | | |
| Renal, histiocytic sarcoma | | | | | | | | | | | | | | | | | | | | | | | | | | | |
| Lymph node, bronchial | | | | | | | | | | | | | | | | | | | | | | | | | | | |
| Histocytic sarcoma | | | | | | | | | | | | | | | | | | | | | | | | | | | |
| Histiocytic sarcoma Lymph node, mandibular Histiocytic sarcoma Lymph node, mesenteric Histiocytic sarcoma Lymph node, mesenteric Histiocytic sarcoma Lymph node, mesenteric Histiocytic sarcoma Lymph node, mediastinal Hepatocholangiocarcinoma, metastatic, liver Histiocytic sarcoma Spleen H+++++++++++++++++++++++++++++++++++ | | M | M | M | M | M | M | | | M | M | M | M | + | M | | + | + | M | + | M | + | + | M | + | + | |
| Lymph node, mandibular Histiocytic sarcoma Lymph node, mesenteric Histiocytic sarcoma Lymph node, mesenteric Histiocytic sarcoma Lymph node, mesenteric Histiocytic sarcoma Lymph node, mediastinal Hepatocholangiocarcinoma, metastatic, liver Histiocytic sarcoma Spleen Histiocytic sarcoma Spleen Histiocytic sarcoma Spleen Histiocytic sarcoma Spleen Histiocytic sarcoma Spleen Histiocytic sarcoma M + + + + + + + + + + + + + + + + + + | | | | | | | | | X | | | | | 37 | | X | | | | | | | | | | | |
| Histocytic sarcoma Lymph node, mesenteric Histocytic sarcoma Lymph node, mediastinal Hepatocholangiocarcinoma, metastatic, liver Histocytic sarcoma Lymph node, mediastinal H + + + + + + + + + + + + + + + + + + + | | M | | N. | | | | | N/I | | N | | | | | | | N | | | | | | | | | |
| Lymph node, mesenteric | | IVI | + | IVI | + | + | + | + | IVI | + | IVI | + | + | | | + | + | IVI | + | + | + | + | + | + | + | + | |
| Histiocytic sarcoma Lymph node, mediastinal Hepatocholangiocarcinoma, metastatic, liver Histiocytic sarcoma Spleen Histiocytic sarcoma Spleen Histiocytic sarcoma Spleen Histiocytic sarcoma Spleen Histiocytic sarcoma Spleen Histiocytic sarcoma Mammary gland Carcinoma Skin Squamous cell carcinoma Squamous cell carcinoma Subcutaneous tissue, sarcoma X X X X X X X X X X X X X X X X X X X X X X X X X X X X X X X X X X X X X X X X X X X X X X X X X X X X X X X X X X X X X X X X X X X X X X X X X X X X X X X X X X X X X X X X X X X X X X X X X X X X X X X X X X X X X X X X X X X X X X X X X X X X X X X X X X X X X X X X X X X X X X X X X X X X X X X X X X X X X X X X X X X X | | + | + | + | + | + | + | + | + | + | + | + | + | | | + | + | + | ī | + | + | + | + | + | ī | + | |
| Lymph node, mediastinal | | | Ċ | | | | | | | | | | X | X | X | | | | | | | | | | | | |
| Histiocytic sarcoma Spleen Histocytic sarcoma | | + | + | + | + | + | + | + | + | + | + | + | + | + | + | + | + | + | + | M | + | + | + | + | + | + | |
| Spleen | | | | | | | | | X | | | | | | | X | | | | | | | | | | | |
| Histiocytic sarcoma Thymus Histiocytic sarcoma Histoocytic sarcoma Histoocytic sarcoma Histoocytic sarcoma Hi | Histiocytic sarcoma | | | | | | | | | | | | | | | | | | | | | | | | | | |
| Thymus | Spleen | + | + | + | + | + | + | + | + | + | + | + | + | + | + | + | + | + | + | + | + | + | + | + | + | + | |
| Histiocytic sarcoma M | | | | | | 3.7 | | | | | | | | | | 1 (| . | | | | | | | | | | |
| Integumentary System Mammary gland Carcinoma M + + + + + + + + + + + + + + + + + + + | | + | + | + | + | M | + | + | + | + | + | + | + | + | | IVI | IVI | + | IVI | + | IVI | IVI | + | + | + | + | |
| Mammary gland Carcinoma Skin + + + + + + + + + + + + + + + + + + + | | | | | | | | | | | | | | | | | | | | | | | | | | | |
| Carcinoma X Skin | Integumentary System | | | | | | | | | | | | | | | | | | | | | | | | | | |
| Skin | | M | + | + | + | + | + | I | + | + | + | + | + | + | M | + | + | + | + | + | + | + | + | + | + | + | |
| Squamous cell carcinoma X Subcutaneous tissue, sarcoma X Musculoskeletal System Bone + + + + + + + + + + + + + + + + + + + | | | | | | | | | | , | | | | | т | , | , | | | | | | | | | | |
| Subcutaneous tissue, sarcoma X X X X X Musculoskeletal System + + + + + + + + + + + + + + + + + + + | | + | + | + | + | + | + | + | + | 37 | + | + | + | + | 1 | + | + | + | + | + | + | + | + | + | + | + | |
| Musculoskeletal System Bone | | X | | | | | | | | Λ | | | | | | | X | | | | | | Х | | X | | |
| Bone + + + + + + + + + + + + + + + + + + + | · | | | | | | | | | | | | | | | | | | | | | | | | | | |
| Nervous System Brain + + + + + + + + + + + + + + + + + + + | Musculoskeletal System | | | | | | | | | | | | | | | | | | | | | | | | | | |
| Brain + + + + + + + + + + + + + + + + + + + | Bone | + | + | + | + | + | + | + | + | + | + | + | + | + | + | + | + | + | + | + | + | + | + | + | + | + | |
| Brain + + + + + + + + + + + + + + + + + + + | Nervous System | | | | | | | | | | | | | | | | | | | | | | | | | | |
| Chinal cond | Brain | + | + | + | + | + | + | + | + | + | + | + | + | + | + | + | + | + | + | + | + | + | + | + | + | + | |
| эршаг соги + | Spinal cord | | | | | | | | | | | | | | | + | | | | | | | | | | | |

TABLE D2
Individual Animal Tumor Pathology of Female Mice in the 2-Year Inhalation Study of Cobalt Sulfate Heptahydrate: Chamber Control

| Number of Days on Study | 7 3 5 | 7 3 5 | 7 3 5 | 7 3 5 | 7 3 5 | 7 7 3 3 5 5 | 7 3 3 5 5 | 7 3 5 | 7 3 5 | 7 3 6 | 7 3 6 | 7 7 3 3 6 6 | | 7 3 6 | |
|---|-------------|-------------|-------------|-------------|-------------|-------------------|-----------|-------------|-------------|-------------|-------------|-------------------|-----|-------------|-------------|-------------|-------------|-------------|-------------|-------------|-------------|-------------|-------------|-----------------------------|
| Carcass ID Number | 1 1 6 | 1 1 7 | 1 2 2 | 2 | 2 | 1 1 2 3 9 3 | 3 | 1 4 1 | 4 | 0 | 0 | 1 1 1 2 8 (| 2 | 1 3 0 | 1 3 1 | 3 | 1 3 4 | 1 3 8 | 1 4 0 | 1 4 2 | 1 4 3 | 1 4 7 | 1 4 9 | Total Tissues/ Tumors |
| Genital System | | | | | | | | | | | | | _ | _ | | | | | | | | | | |
| Clitoral gland | + | + | M | + | + | + - | + | + | + | + | + | + - | ⊦ M | l + | + | M | + | + | + | M | | + | + | 41 |
| Ovary | + | + | + | + | + | + - | - + | + | + | + | + | + - | + + | + | + | 1 | + | + | + | + | + | | + | 48 |
| Arrhenoblastoma benign Cystadenoma | | | X | | | | | | X | | | | | | | | | | | | | X | | 1 2 |
| Granulosa cell tumor benign | | | Λ | | | | | | Λ | | | | | | | | | | | | | | | 1 |
| Histiocytic sarcoma | | | | | | | | | | | | | | | | | | | | | | | | 1 |
| Luteoma | | | | | | | | | | | | | | | | | | | | | | | | 1 |
| Teratoma benign | | | | | | | | | | | | | X | | | | | | | | | | | 1 |
| terus | + | + | + | + | + | + - | + | + | + | + | + | + - | + + | + | + | + | + | + | + | + | + | + | + | 50 |
| Histiocytic sarcoma | | | | | | | | | | | | | | | | | | | | | | | | 1 |
| Leiomyoma | | | | | | | | | | | | X | | | | | | | | | | | | 1 |
| ematopoietic System | | | | | | | | | | | | | | | | | | | | | | | | |
| one marrow | + | + | + | + | + | + - | + | + | + | + | + | + - | + + | + | + | + | + | + | + | + | + | + | + | 50 |
| Histiocytic sarcoma | | | | | | | | | | | | | | | | | | | | | | | | 1 |
| mph node | | | | | | | | | | + | | | | | | | | | | | | | | 3 |
| Histiocytic sarcoma | | | | | | | | | | | | | | | | | | | | | | | | 1 |
| Lumbar, histiocytic sarcoma | | | | | | | | | | | | | | | | | | | | | | | | 1 |
| Renal, histiocytic sarcoma | | | | | | | | | N | | | | | | | | | N | ъſ | | | 1.1 | M | 2 30 |
| ymph node, bronchial Hepatocholangiocarcinoma, metastatic, liver | + | + | + | + | + | + - | - + | + | IVI | + | + | + - | + + | + | + | + | + | IVI | IVI | + | + | IVI | M | 2 |
| Histiocytic sarcoma | | | | | | | | | | | | | | | | | | | | | | | | 1 |
| mph node, mandibular | + | + | М | M | + | + - | - M | [+ | + | + | М | М - | - M | 1 + | + | М | + | + | + | + | + | M | + | 37 |
| Histiocytic sarcoma | | | | | | | | | | | | | | • • | · | | | | · | Ċ | | | | 2 |
| ymph node, mesenteric | + | + | + | + | + | + - | + | + | + | + | + | + - | - I | + | + | + | + | + | I | + | + | + | + | 46 |
| Histiocytic sarcoma | | | | | | | | | | | | | | | | | | | | | | | | 3 |
| ymph node, mediastinal | + | + | + | + | M | + - | - + | + | + | + | M | М - | - M | I M | M | M | + | + | + | M | + | + | + | 41 |
| Hepatocholangiocarcinoma, metastatic, liver | | | | | | | | | | | | | | | | | | | | | | | | 2 |
| Histiocytic sarcoma | | | | | | | | | | | | | | | | | | | | | | | | 3 |
| oleen | + | + | + | + | + | + - | + | + | + | + | + | + - | + + | + | + | + | + | + | + | + | + | + | + | 50 |
| Histiocytic sarcoma | | | | | | | | | | | | | | | | | | 1 (| | | | | | 3 |
| nymus Histiocytic sarcoma | + | + | + | + | + | М - | + | + | + | + | + | + - | + + | + | + | + | + | M | + | + | + | M | + | 41 1 |
| • | | | | | | | | | | | | | | | | | | | | | | | | |
| ategumentary System ammary gland | | _ | _ | _ | _ | | | _ | _ | | _ | | | _ | _ | _ | _ | _ | | | | _ | | 47 |
| Carcinoma | | - | - | - | т. | - | | т | 7 | Т' | т | _ | | _ | - | 7 | - | - | | - | - | - | 7 | 1 |
| cin | + | + | + | + | + | + - | - + | + | + | + | + | + - | + + | + | + | + | + | + | + | + | + | + | + | 49 |
| Squamous cell carcinoma | | • | • | | • | • | | • | | | | • | | · | • | • | | | • | | • | • | | 1 |
| Subcutaneous tissue, sarcoma | | | | | | | | | | X | | | | | | | | | | | X | | | 6 |
| lusculoskeletal System | | | | | | | | | | | | | | | | | | | | | | | | |
| one | + | + | + | + | + | + - | + | + | + | + | + | + - | + + | + | + | + | + | + | + | + | + | + | + | 50 |
| ervous System | · <u> </u> | | _ | _ | _ | | _ | | _ | _ | _ | - | - | _ | _ | _ | _ | _ | _ | _ | _ | _ | | |
| rain | + | + | + | + | + | + - | + | + | + | + | + | + - | + + | + | + | + | + | + | + | + | + | + | + | 50 |
| oinal cord | | | | | | | | | | | | | | | | | | | | | | | | 1 |

TABLE D2
Individual Animal Tumor Pathology of Female Mice in the 2-Year Inhalation Study of Cobalt Sulfate Heptahydrate: Chamber Control

| Number of Days on Study | 2 2 5 | 5 3 1 | 5 5 9 | 5 8 3 | 5 9 6 | 6 0 9 | 6 1 9 | 6 2 0 | 6 3 9 | 6 4 3 | 6 5 2 | 6 5 6 | 6 7 7 | 6 9 9 | 6 9 9 | 7 1 3 | 7 3 4 | 7 3 4 | 7 3 4 | 7 3 4 | 7 3 5 | 7 3 5 | 7 3 5 | 7 3 5 | 7 3 5 | |
|--|-------------|-------------|-------------|-------------|-------------|-------------|-------------|-------------|-------------|-------------|-------------|-------------|-------------|-------------|-------------|-------------|-------------|-------------|-------------|-------------|-------------|-------------|-------------|-------------|-------------|--|
| Carcass ID Number | 1 3 6 | 1 2 7 | 1 3 7 | 1 1 5 | 1 0 6 | 1 4 8 | 1 0 2 | 1 4 6 | 1 0 7 | 1 2 8 | 1 2 1 | 1 0 4 | 1 0 9 | 1 2 5 | 1 5 0 | 1 4 5 | 1 1 0 | 1 1 1 | 1 1 9 | | 1 0 1 | 1 0 8 | 1 1 2 | 1 1 3 | 1 1 4 | |
| Respiratory System Larynx Lung Alveolar/bronchiolar adenoma Alveolar/bronchiolar carcinoma | + | + | + | + | +++ | + | + | +++ | + | + | + | + | + | + | + | +++ | +++ | + | +++ | +++ | + | + | +++ | + + X | + + X | |
| Hepatocellular carcinoma, metastatic, liver Hepatocholangiocarcinoma, metastatic, liver Histiocytic sarcoma Sarcoma, metastatic, skin | Х | | | | | | | X | | | | X | X | X | X | | X | | | | | | X | | | |
| Nose Trachea | + | + | + | + | + | + | + | + | + | + | + | + | + | + | + | + | + | ++ | + | + | + | + | + | + | + | |
| Special Senses System Eye Harderian gland Adenoma | | | | | | | | | | | | | | | | | | | | | + X | | | | | |
| Urinary System Kidney Histiocytic sarcoma Urinary bladder | + | + | + | + | + | + | + | + | + | + | + | + | + X + | + X + | + | + | + | + | + | + | + | + | + | + | + | |
| Histiocytic sarcoma Systemic Lesions | | | | | 7 | 7 | А | Α. | Т | т | Т | Т | Τ΄ | X | | T | | | Т | Τ΄ | т | т | T | Т' | | |
| Multiple organs Histiocytic sarcoma Lymphoma malignant | + | + | + | + X | + | + | + | + | + | + | + | + X | + X | + X | + | + | + | + | + | + | + | + | + | + | + | |

TABLE D2 Individual Animal Tumor Pathology of Female Mice in the 2-Year Inhalation Study of Cobalt Sulfate Heptahydrate: Chamber Control

| Number of Days on Study | 7 3 5 | 7 3 6 | |
|---|-------------|-------------|-------------|-------------|-------------|-------------|-------------|-------------|-------------|-------------|-------------|-------------|-------------|-------------|-------------|-------------|-------------|-------------|-------------|-------------|-------------|-------------|-------------|-------------|-------------|-----------------------------|
| Carcass ID Number | 1 1 6 | 1 1 7 | 1 2 2 | 1 2 4 | 1 2 6 | 1 2 9 | 1 3 3 | 1 3 5 | 1 4 1 | 1 4 4 | 1 0 3 | 1 0 5 | 1 1 8 | 1 2 0 | 1 2 3 | 1 3 0 | 1 3 1 | 1 3 2 | 1 3 4 | 1 3 8 | 1 4 0 | 1 4 2 | 1 4 3 | 1 4 7 | 1 4 9 | Total Tissues/ Tumors |
| Respiratory System | | | | | | | | | | | | | | | | | | | | | | | | | | |
| Larynx Lung Alveolar/bronchiolar adenoma | + | + | + | + | + | + | + | + | + | + | + | + + X | + | + | + | + | + | + | + | + | + | + | + | + | + | 50 50 3 |
| Alveolar/bronchiolar adenoma Alveolar/bronchiolar carcinoma Hepatocellular carcinoma, metastatic, liver Hepatocholangiocarcinoma, metastatic, liver | | | | | X | | | | | | | Λ | | | | | | | | X | | | | | | 3 1 3 2 |
| Histiocytic sarcoma Sarcoma, metastatic, skin Nose | _ | _ | _ | _ | _ | _ | _ | _ | _ | _ | _ | _ | _ | _ | _ | _ | _ | _ | _ | _ | _ | _ | _ | _ | _ | 3 1 50 |
| Trachea | + | + | + | + | + | + | + | + | + | + | + | + | + | + | + | + | + | + | + | + | + | + | + | + | + | 50 |
| Special Senses System Eye Harderian gland Adenoma | | | | | | | | | | + + X | | | | | | | | | | | | | | | | 1 2 2 |
| Urinary System Kidney | + | + | + | + | + | + | + | + | + | + | + | + | + | + | + | + | + | + | + | + | + | + | + | + | + | 50 |
| Histiocytic sarcoma Urinary bladder Histiocytic sarcoma | + | + | + | + | + | + | + | + | + | + | + | + | + | + | + | + | + | + | + | + | + | + | + | + | + | 2 48 1 |
| Systemic Lesions Multiple organs Histografic careers | + | + | + | + | + | + | + | + | + | + | + | + | + | + | + | + | + | + | + | + | + | + | + | + | + | 50 |
| Histiocytic sarcoma Lymphoma malignant | | X | | | | X | | | | | X | | | | | | | | | | | | | | | 3 4 |

TABLE D2 Individual Animal Tumor Pathology of Female Mice in the 2-Year Inhalation Study of Cobalt Sulfate Heptahydrate: $0.3\ mg/m^3$

| Number of Days on Study | 4 8 1 | 3 | 5 9 3 | 5 9 6 | 6 4 9 | 6 5 2 | 6 6 4 | 6 6 6 | 6 6 6 | 6 6 6 | 6 9 3 | 7 2 0 | 7 2 6 | 7 2 7 | 7 3 4 | 7 3 4 | 7 3 4 | 7 3 4 | 7 3 4 | 7 3 4 | 7 3 4 | 7 3 5 | 7 3 5 | 7 3 5 | 7 3 5 | 7 3 5 | |
|--|---|---------------------|----------------------------|-------------|-------------|-------------|-------------|-----------------------|----------------------------|-------------|------------------|------------------|-------------|-------------|-------------|------------------|-------------|---|-------------|------------------|------------------|------------------|-------------|------------------|------------------|---------------------------|--|
| Carcass ID Number | 3 1 4 | | 3 3 4 | 3 2 7 | 3 0 9 | 3 0 8 | 3 2 6 | 3 0 3 | 3 3 3 | 3 4 7 | 3 4 3 | 3 3 2 | 3 3 1 | 3 4 1 | 3 2 0 | 2 | 3 2 3 | 3 2 9 | 3 3 8 | 3 4 0 | 3 4 4 | 3 0 1 | 3 0 4 | | 3 1 0 | | |
| Alimentary System | | | | | | | | | | | | | | | | | | | | | | | | | | | |
| Esophagus | + | + | + | + | + | + | + | + | + | + | + | + | + | + | + | + | + | + | + | + | + | + | + | + | + | + | |
| Gallbladder | + | + | + | Α | + | + | + | + | M | + | Α | + | M | Α | + | + | + | + | + | + | + | + | + | M | M | + | |
| Intestine large, colon | + | H | + | + | + | + | + | + | + | + | + | + | + | + | + | + | + | + | + | + | + | + | + | + | + | + | |
| Intestine large, rectum | + | + | + | + | + | + | + | + | + | + | + | + | + | + | + | + | + | + | + | + | + | + | + | + | + | + | |
| Intestine large, cecum | + | + | + | Α | + | + | + | + | + | + | + | + | + | + | + | + | + | + | + | + | + | + | + | + | + | + | |
| Intestine small, duodenum | + | + | + | Α | + | + | + | + | + | + | + | M | + | + | + | + | + | + | + | + | + | + | + | + | + | + | |
| Intestine small, jejunum | + | + | + | Α | + | + | + | + | + | + | + | + | + | + | + | + | + | + | + | + | + | + | + | + | + | + | |
| Intestine small, ileum | + | + | + | Α | + | + | + | + | + | + | Α | + | + | + | + | + | + | + | + | + | + | + | + | + | + | + | |
| Liver | + | H | + | + | + | + | + | + | + | + | + | + | + | + | + | + | + | + | + | + | + | + | + | + | + | | |
| Hepatocellular carcinoma Hepatocellular adenoma Hepatocellular adenoma, multiple | | | X | | | | | X | X | | | X | | | | | X | | | | X | X | | X | | X | |
| Histiocytic sarcoma | | | | | X | | | | | | | | | | | | | | | | | Λ | X | | | | |
| Mesentery | | | + | | + | + | | + | _ | | | | + | | | | + | | | | | | /1 | | | | |
| Hemangiosarcoma | | | r | | - | X | | - | Г | | | | г | | | | | | | | | | | | | | |
| Histiocytic sarcoma | | | | | X | /1 | | | | | | | | | | | | | | | | | | | | | |
| Pancreas | _ | L | _ | _ | | _ | _ | _ | _ | _ | _ | _ | _ | _ | _ | _ | + | _ | _ | _ | _ | _ | _ | _ | _ | _ | |
| Salivary glands | | <u>'</u> | + | + | + | + | + | + | + | + | + | + | + | + | + | + | + | + | + | + | + | + | + | + | + | + | |
| Stomach, forestomach | | <u>'</u> | + | + | + | + | + | + | + | + | + | + | + | + | + | + | + | + | + | + | + | + | + | + | + | + | |
| Squamous cell papilloma | | | | | | | | | | | | | | | | | X | Ċ | | Ċ | | | | | | ď | |
| Stomach, glandular | + | + | + | + | + | + | + | + | + | + | + | + | + | + | + | + | + | + | + | + | + | + | + | + | + | + | |
| Cardiovascular System | | | | | | | | | | | | | | | | | | | | | | | | | | | |
| Heart | + | + | + | + | + | + | + | + | + | + | + | + | + | + | + | + | + | + | + | + | + | + | + | + | + | + | |
| | | | | | | | | | | | | | | | | | | | | | | | | | | | |
| Endocrine System | | | | | | | | | _ | + | + | + | + | + | + | + | + | + | + | + | + | + | + | + | + | + | |
| Endocrine System Adrenal cortex | + | + | + | + | + | + | + | + | - | | | | | | | | | | | | | | | | | | |
| | + | + | + | + | + X | + | + | + | | | | | | | | | | | | | | | | | | | |
| Adrenal cortex Histiocytic sarcoma | + | + | + | + | | + | + | + | | | | | | | | | | | | | | | | | | | |
| Adrenal cortex | + | + | + | + | | + | + | + | + | + | + | + | + | + | + | + | + | + | + | + | + | + | + | + | + | + | |
| Adrenal cortex Histiocytic sarcoma Capsule, adenoma Adrenal medulla Pheochromocytoma benign | + | + | + | + | | + | + | + | + | + | + | + | + | + | + | + | + | + | + | + | + | + | + | + | + | + | |
| Adrenal cortex Histiocytic sarcoma Capsule, adenoma Adrenal medulla Pheochromocytoma benign | + | + | + + + | + + + | | + + + | + + + | + + + | + | + | + | + | + | + | + | + | + | + | + | + | + | + | + | + | + | + | |
| Adrenal cortex Histiocytic sarcoma Capsule, adenoma Adrenal medulla | + + + + + + | +++ | + + + M | + | X + + | + | + + + + | + + + M | + + M | + + M | + + M | + + + | + + + | + + + | + + M | + + M | | | + + + | + + M | + + M | + + I | + + + | + + + | + + M | | |
| Adrenal cortex Histiocytic sarcoma Capsule, adenoma Adrenal medulla Pheochromocytoma benign Islets, pancreatic | + | + + + | + + + M + | + | X + + | + | + | + + + M + | + + M + | | + + M I | + + + M | | | | + + M + | M | | + + + + | + + M + | + + M + | + I + | | + + + + + | + + M + | + | |
| Adrenal cortex Histiocytic sarcoma Capsule, adenoma Adrenal medulla Pheochromocytoma benign Islets, pancreatic Parathyroid gland Pituitary gland Pars distalis, adenoma | + | + + + | + + M + | + | X + + | + | + | + + M + | + + M + | | _ | | | | | | M | M | | + | | | | | | + | |
| Adrenal cortex Histiocytic sarcoma Capsule, adenoma Adrenal medulla Pheochromocytoma benign Islets, pancreatic Parathyroid gland Pituitary gland | + + + + + + | + + + | + + + M + | + | X + + | + | + | + + M + | + + M + | | _ | | | | + | | M + | M + | + X | + | + X | + | I | | | + 1 | |
| Adrenal cortex Histiocytic sarcoma Capsule, adenoma Adrenal medulla Pheochromocytoma benign Islets, pancreatic Parathyroid gland Pituitary gland Pars distalis, adenoma | + + + + | + + + | + + M + | + | X + + | + | + | + + M + | + + M + | | _ | | | | + | + | M + | M + | + X | + | + X | + | I | | + | + 1 | |
| Adrenal cortex Histiocytic sarcoma Capsule, adenoma Adrenal medulla Pheochromocytoma benign Islets, pancreatic Parathyroid gland Pituitary gland Pars distalis, adenoma Thyroid gland General Body System None | + + + + | + + + | + + M + | + | X + + | + | + | + + M + | + + M + | | _ | | | | + | + | M + | M + | + X | + | + X | + | I | | + | + 1 | |
| Adrenal cortex Histiocytic sarcoma Capsule, adenoma Adrenal medulla Pheochromocytoma benign Islets, pancreatic Parathyroid gland Pituitary gland Pars distalis, adenoma Thyroid gland General Body System None Genital System | + + + | + + + + | + + M + + | + | X + + | + + + + + | + | + + M + + | + + M + + | | _ | | | | + | + | M + | M + + | + X + | + | + X + | + | I + | + | + | + + | |
| Adrenal cortex Histiocytic sarcoma Capsule, adenoma Adrenal medulla Pheochromocytoma benign Islets, pancreatic Parathyroid gland Pituitary gland Pars distalis, adenoma Thyroid gland General Body System None | + | + + + + | + + + M + + | + | X + + | + + + + + | + + + + + | + | + + M + + | | _ | | + | + | + | + | M + + | M + + | + X + | + | + X + | + | + + | + + | + + | + + | |
| Adrenal cortex Histiocytic sarcoma Capsule, adenoma Adrenal medulla Pheochromocytoma benign Islets, pancreatic Parathyroid gland Pituitary gland Pars distalis, adenoma Thyroid gland General Body System None Genital System Clitoral gland | + + + + | + + + + | + + M + + | + | X + + | + + + + + | + + + + + + | + + | + + M + + | | _ | H + | + + | + + | + + | + + | + + | + + | + X + | + + | + X + | + | + + | + + | + + | + + | |
| Adrenal cortex Histiocytic sarcoma Capsule, adenoma Adrenal medulla Pheochromocytoma benign Islets, pancreatic Parathyroid gland Pituitary gland Pars distalis, adenoma Thyroid gland General Body System None Genital System Clitoral gland Ovary | + | F F F F | + + M + + | + | X + + | + + + + + | + + + + + + | + + | + + M + + | | _ | H + | + + | + + | + + | + + + + | + + | + + | + X + | + + | + X + | + | + + + | + + | + + | + + | |
| Adrenal cortex Histiocytic sarcoma Capsule, adenoma Adrenal medulla Pheochromocytoma benign Islets, pancreatic Parathyroid gland Pituitary gland Pars distalis, adenoma Thyroid gland General Body System None Genital System Clitoral gland Ovary Cystadenocarcinoma | + + + + | + + + + | + + M + + | + | X + + | + + + + + | + + + + + + | + + | + + M + + | | _ | H + | + + | + + | + + | + + + + | + + | M + + + + + + + + + + + + + + + + + + + | + X + | + + | + X + | + + + + | + + + | + + M + | + + | + + | |
| Adrenal cortex Histiocytic sarcoma Capsule, adenoma Adrenal medulla Pheochromocytoma benign Islets, pancreatic Parathyroid gland Pituitary gland Pars distalis, adenoma Thyroid gland General Body System None Genital System Clitoral gland Ovary Cystadenocarcinoma Cystadenoma | + + + | + + + + | + + M + + | + | X + + | + + + + + | + + + + + + | + + | + + M + + | | _ | H + | + + | + + | + + | + + + + | + + | M + + + + + + + + + + + + + + + + + + + | + X + | + + | + X + | + + + + | + + + | + + M + | + + | + + | |
| Adrenal cortex Histiocytic sarcoma Capsule, adenoma Adrenal medulla Pheochromocytoma benign Islets, pancreatic Parathyroid gland Pituitary gland Pars distalis, adenoma Thyroid gland General Body System None Genital System Clitoral gland Ovary Cystadenocarcinoma Cystadenoma Histiocytic sarcoma | + + + + | | + + M + + + | + | X + + | + + + + + | + + + + + + | + + | + + M + + | | _ | H + | + + | + + | + + | + + + + | + + | M + + + + + + + + + + + + + + + + + + + | + X + | + + | + X + | + + + + | + + + | + + M + | + + + | + + | |
| Adrenal cortex Histiocytic sarcoma Capsule, adenoma Adrenal medulla Pheochromocytoma benign Islets, pancreatic Parathyroid gland Pituitary gland Pars distalis, adenoma Thyroid gland General Body System None Genital System Clitoral gland Ovary Cystadenocarcinoma Cystadenoma Histiocytic sarcoma Teratoma benign | + + + + | | + + M + + + | + | X + + | + + + + + | + + + + + + | + + | + + M + + + | | _ | H + | + + | + + | + + | + + + + | + + | + + X | + X + | + + | + X + | + + + X | + + X | + + M + | + + + | [+ + + + + + | |
| Adrenal cortex Histiocytic sarcoma Capsule, adenoma Adrenal medulla Pheochromocytoma benign Islets, pancreatic Parathyroid gland Pituitary gland Pars distalis, adenoma Thyroid gland General Body System None Genital System Clitoral gland Ovary Cystadenocarcinoma Cystadenoma Histiocytic sarcoma Teratoma benign Uterus | + | + + + + | + + M + + | + | X + + | + + + + + | + + + + + + | + + | + + M + + + | | _ | H + | + + | + + | + + | + + + + | + + | + + X | + X + | + + | + X + | + + + X | + + X | + + M + | + + + | + + | |

TABLE D2 Individual Animal Tumor Pathology of Female Mice in the 2-Year Inhalation Study of Cobalt Sulfate Heptahydrate: $0.3~mg/m^3$

| Number of Days on Study | 7 3 5 | 3 | 3 | 7 3 5 | | | 7 7 3 3 6 6 | _ | 7 3 6 | |
|---|-------------|-----|--------|-------------|-------------|-------------|-------------|-------------|-------------|-------------|-------------|--------|----------|-------------------|-----|-------------|-------------|-------------|-------------|-------------|-------------|-------------|-------------|-------------|-----------------------------|
| Carcass ID Number | 3 1 6 | 1 | 2 | 3 2 8 | 3 3 0 | 3 3 5 | 3 3 7 | 3 3 9 | 3 4 2 | 3 4 5 | 4 | 4 | 5 (| 3 3 0 0 2 5 | 0 | 3 1 1 | 3 1 2 | 3 1 5 | 3 1 8 | 3 1 9 | 3 2 4 | 3 2 5 | 3 3 6 | 3 4 6 | Total Tissues/ Tumors |
| Alimentary System | | | | | | | | | | | | | | | | | | | | | | | | | |
| Esophagus | + | + | + | + | + | + | + | + | + | + | + | + | + - | + + | + | + | + | + | + | + | + | + | + | + | 50 |
| Gallbladder | + | + | + | + | + | + | + | + | + | + | + | + | + - | + + | + | + | + | + | + | + | + | + | + | + | 43 |
| Intestine large, colon | + | + | + | + | + | + | + | + | + | + | + | + | + - | + + | + | + | + | + | + | + | + | + | + | + | 50 |
| Intestine large, rectum | + | . + | + | + | + | + | + | + | + | + | + | + | + . | + + | + | + | + | + | + | + | + | + | + | + | 50 |
| ntestine large, cecum | + | . + | + | + | + | + | + | + | + | + | + | + | + - | + + | + | + | + | + | + | + | + | + | + | + | 49 |
| Intestine small, duodenum | + | . + | + | + | + | + | + | + | + | + | + | + | + - | + + | + | + | + | + | + | + | + | + | + | + | 48 |
| ntestine small, jejunum | + | . + | + | + | + | + | + | + | + | + | + | + | + - | + + | + | + | + | + | + | + | + | + | + | + | 49 |
| ntestine small, ileum | + | . + | + | + | + | + | + | + | + | + | + | + | + - | + + | + | + | + | + | + | + | + | + | + | + | 48 |
| Liver | + | . + | + | + | + | + | + | + | + | + | + | + | + - | + + | + | + | + | + | + | + | + | + | + | + | 50 |
| Hepatocellular carcinoma | X | L. | | | | | | | | | 17 | | | τ. | , | | | | | X | | | X | | 9 |
| Hepatocellular adenoma | | | | | | 37 | | | | 37 | X | | | X | X | | | | | | | | X | | 7 |
| Hepatocellular adenoma, multiple | | | | | | X | | | | X | | | | | | | | | | | | | | | 3 |
| Histiocytic sarcoma | | | | | | | | | | | | | | | | | | | | | | | | | 2 12 |
| Mesentery Hemangiosarcoma | | | | | | | | + | | | + | + | | | + | | + | | | | | | | | 12 |
| Histiocytic sarcoma | | | | | | | | | | | | | | | | | | | | | | | | | 1 |
| Pancreas | | | | | | | | | | | | | | | | | | | | | | | | | 50 |
| alicieas Salivary glands | + | . + | + | + | + | + | + | + | + | + | + | + | + . | + + | . + | + | + | + | + | + | + | + | + | + | 50 |
| stomach, forestomach | T | | | | | | | T | т _ | _ | T | т _ | _ : | T T | | | | | T | | | | | | 50 50 |
| Squamous cell papilloma | , | | | | | | _ | _ | _ | _ | т | т | _ | | | | | | _ | - | | | | - | 1 |
| Stomach, glandular | _ | - 4 | . 4 | _ | _ | _ | _ | _ | _ | _ | _ | _ | . | | + | _ | _ | _ | _ | _ | _ | _ | _ | _ | 50 |
| Cardiovascular System Heart | | | | | | | | | | | | | | | | | | | | | | | | | 50 |
| ricuit | ' | | | | | | | | | _ | | | | ' ' | | | | | | | | ' | | | |
| Endocrine System | | | | | | | | | | | | | | | | | | | | | | | | | |
| Adrenal cortex | + | + | + | + | + | + | + | + | + | + | + | + | + - | + + | + | + | + | + | + | + | + | + | + | + | 50 |
| Histiocytic sarcoma | | | | | | | | | | | | | | | | | | | | | | | | | 1 |
| Capsule, adenoma | | | | | | | | | | | | | | | | | | | | X | | | | | 1 |
| Adrenal medulla | + | . + | + | + | + | + | + | + | + | + | + | + | + - | + + | + | + | + | + | + | + | + | + | + | + | 50 |
| Pheochromocytoma benign | | | | | | | | | | | | | | | | | | X | | | | | | | 1 |
| slets, pancreatic | + | . + | . + | | + | + | | + | + | | | | | + + | | | | | | | | | + | + | 50 |
| Parathyroid gland | + | | | I M | | | | | | | | | | M N | | | | | | | | + | | | 23 |
| Pituitary gland | + | - + | | + | | + | | + | + | + | | | + - | + + | + | + | + | + | + | + | + | | | + | 47 |
| Pars distalis, adenoma Fhyroid gland | + | - + | X + | | X + | + | X + | + | + | + | | X + | + - | + + | + | + | ī | + | + | + | + | X + | X + | + | 8 49 |
| General Body System | | | | | | | | - | | • | | | | | | • | | | | | | | | | |
| None | | _ | | | | | | | | | | | | | | | | | | | | | | | |
| Genital System | | | | | | | | | | | | | | | | | | | | | | | | | |
| Clitoral gland | + | - + | + | + | M | + | + | + | + | M | + | + | Μ . | + + | + | + | + | + | M | M | + | + | + | + | 40 |
| Ovary | + | - + | + | + | + | + | + | + | + | + | + | + | + - | + + | + | + | + | + | + | + | + | I | + | + | 49 |
| Cystadenocarcinoma | | | | | | | | | | | | | | | | | | | | | | | | | 1 |
| Cystadenoma | | | | | | | | | | | | | | | | | | X | | | | | | | 3 |
| Histiocytic sarcoma | | | | | | | | | | | | | | | | | | | | | | | | | 1 |
| Teratoma benign | X | | | | | | | | | | | | | | | | | | | | | | | | 1 |
| Uterus | + | - + | + | + | + | + | + | + | + | + | + | + | + - | + + | + | + | + | + | + | + | + | + | + | + | 50 |
| Hemangioma | | | | | | | | | | | | | | | | | | | X | | | | | | 1 |
| Hamangiasarcama | | | | | | | | | | | | | | | | | | | | | | | | | 1 |
| Hemangiosarcoma Polyp stromal | | | | | | | | X | | | | | | | | | | | | | | | | | 2 |

TABLE D2 Individual Animal Tumor Pathology of Female Mice in the 2-Year Inhalation Study of Cobalt Sulfate Heptahydrate: $0.3~mg/m^3$

| 0.3 mg/m ³ | | | | | | | | | | | | | | | | | | | | | | | | | |
|--|-------------|-------------------|----------|-------------|-------------|-------------|-------------|-------------|-------------|-----|-------------|-------------|-------------|-----|-------------|-------------|-------------|-------------|-------------|-------------|-------------|-------------|-------------|-------------|--|
| Number of Days on Study | 4 8 1 | 5 5 9 9 3 6 | 9 4 | 6 5 2 | 6 6 4 | 6 6 6 | 6 6 6 | 6 6 6 | 6 9 3 | 2 | 7 2 6 | 7 2 7 | 7 3 4 | 3 | 7 3 4 | 7 3 4 | 7 3 4 | 7 3 4 | 7 3 4 | 7 3 5 | 7 3 5 | 7 3 5 | 7 3 5 | 7 3 5 | |
| Carcass ID Number | 3 1 4 | 3 3 3 4 4 7 | | 3 0 8 | 3 2 6 | 0 | 3 3 3 | | 3 4 3 | 3 | 3 | | 2 | 2 | 2 | 3 2 9 | 3 3 8 | 3 4 0 | 3 4 4 | 3 0 1 | 3 0 4 | 3 0 6 | 3 1 0 | 1 | |
| Hematopoietic System | | | | | | | | | | | | | | | | | | | | | | | | | |
| Bone marrow | + | + - | + + | + | + | + | + | + | + | + | + | + | + | + | + | + | + | + | + | + | + | + | + | + | |
| Lymph node Lymph node, bronchial | M | +] | M N | 1 M | M | M | + | M | M | + | + | + | + | M | + | + | + | + | M | + | + | + | + | + | |
| Histiocytic sarcoma | | | | | | | | | | | | | | | | | | | | | X | | | | |
| Lymph node, mandibular Histiocytic sarcoma | M | +] | И+ Х | | + | M | + | + | + | M | + | M | M | + | + | M | + | + | + | + | + X | + | + | M | |
| Lymph node, mesenteric | + | + - | | | + | + | + | + | + | M | + | + | + | M | + | + | + | + | + | + | | + | + | + | |
| Histiocytic sarcoma | | | X | | | | | | | | | | | | | | | 1.1 | | | X | | ١. | | |
| Lymph node, mediastinal Histiocytic sarcoma | + | M · | + + X | | + | + | + | + | + | M | + | + | + | M | + | + | M | M | + | + | + X | + | M | M | |
| Spleen | + | + - | | | + | + | + | + | + | + | + | + | + | + | + | + | + | + | + | + | | + | + | + | |
| Histiocytic sarcoma Thymus | М | + - | _ X | | _ | | _ | | _ | М | | _ | М | м | _ | _ | _ | _ | _ | _ | X + | _ | _ | | |
| Histiocytic sarcoma | 171 | | X | | . T | _ | _ | | _ | 171 | _ | _ | 141 | 171 | _ | _ | _ | _ | _ | _ | _ | _ | _ | | |
| Integumentary System | | | | | | | | | | | | | | | | | | | | | | | | | |
| Mammary gland | + | + - | + + | + | + | + | + | + | + | + | + | + | + | + | + | + | + | + | + | + | + | + | + | + | |
| Carcinoma | | | | | | | | | | | | | | | | | | | | | | | | | |
| Skin Subcutaneous tissue, sarcoma | + | + X | + + | + | + | + | + | + X | + | + | + | + | + | + | + | + | + | + | + | + | + | + | + | + | |
| | | 71 | | | | | | 71 | | | | | | | | | | | | | | | | | |
| Musculoskeletal System Bone | | | | | | | | | | | | | | | | | | | | | | | | | |
| Skeletal muscle | + | + - | + + | + | + | + | + | + | + | + | + | + | + | + | + | + | + | + | + | + | + | + | + | + | |
| Nervous System | | | | | | | | | | | | | | | | | | | | | | | | | |
| Brain | + | + - | + + | + | + | + | + | + | + | + | + | + | + | + | + | + | + | + | + | + | + | + | + | + | |
| Respiratory System | | | | | | | | | | | | | | | | | | | | | | | | | |
| Larynx | + | + - | + I | + | + | + | + | + | + | + | + | + | + | + | + | + | + | + | + | + | + | + | + | + | |
| Lung | + | + - | + + | + | + | + | + | + | + | + | + | + | + | | + | + | + | + | + | + | + | + | + | + | |
| Alveolar/bronchiolar adenoma Alveolar/bronchiolar adenoma, multiple | | | | | X | | | | | X | | | X | X | | | | | | | | | | | |
| Alveolar/bronchiolar carcinoma | | | | | | | | | | | | | Λ | | | | | | | | | | | | |
| Histiocytic sarcoma | | | X | | | | | | | | | | | | | | | | | | X | | | | |
| Nose Trachea | + | + - | + + | + | + | + | + | + | + | + | + | + | + | + | + | + | + | + | + | + | + | + | + | + | |
| | т_ | т . | г т | | | | т_ | _ | | Т | _ | _ | Т | _ | _ | Т | | _ | _ | | _ | _ | | | |
| Special Senses System | | | | | | | | | | | | | | | | | | | | | | | | | |
| Harderian gland Adenoma | | | | | | | | | | | | | | | | | + X | | | | | | | | |
| | | | | | | | | | | | | | | | | | | | | | | | | | |
| Urinary System Kidney | | _ | | | | _ | _ | _ | _ | _ | _ | ر | _ | _ | _ | _ | _ | _ | _ | | | _ | | , | |
| Histiocytic sarcoma | + | т - | + + X | | + | _ | т | _ | т | _ | _ | _ | Τ | Τ | т | т | т | _ | + | + | + | + | + | + | |
| Urinary bladder | + | + 1 | | | + | + | + | + | Α | + | + | + | + | + | + | + | + | + | + | + | + | + | + | + | |
| Systemic Lesions | | | | | | | | | | | | | | | | | | | | | | | | | |
| Multiple organs | + | + - | + + | + | + | + | + | + | + | + | + | + | + | + | + | + | + | + | + | + | + | + | + | + | |
| Histiocytic sarcoma | | | X | | | | | | | | | | | | | | | | | | X | | | | |
| Lymphoma malignant | | | | | | X | X | | | | X | X | X | | | | | | | | | | | | |

TABLE D2 Individual Animal Tumor Pathology of Female Mice in the 2-Year Inhalation Study of Cobalt Sulfate Heptahydrate: $0.3\ mg/m^3$

| 8 | | | | | | | | | | | | | | | | | | | | | | | | |
|--|-------------|-------------|-------------|-------------|-----|-------------------|-------------|-------------|-------------|-----|-------------------|----------|----------|-------------|-------------|-------------|-------------|-------------|-------------|-------------|-------------|-------------|-------------|-----------------------------|
| Number of Days on Study | 7 3 5 | 7 3 5 | 7 3 5 | 7 3 5 | | 7 7 3 3 5 5 | 7 3 5 | 7 3 5 | 7 3 5 | | 7 7 3 3 5 5 | | | 7 3 6 | |
| Carcass ID Number | 3 1 6 | 3 1 7 | 3 2 2 | 3 2 8 | 3 | 3 3 3 3 5 7 | 3 | 3 4 2 | 4 | 4 | 3 3 4 5 9 0 | 6 0 | 0 | 3 0 7 | 3 1 1 | 1 | 1 | 3 1 8 | 3 1 9 | 3 2 4 | 3 2 5 | 3 | 3 4 6 | Total Tissues/ Tumors |
| Hematopoietic System | | | | | | | | | | | | | | | | | | | | | | | | F0 |
| Bone marrow Lymph node | + | + | + | + | + | + + | + | + | + | + | + + | + + | + | + | + | + | + | + | + | + | + | + | + | 50 6 |
| Lymph node, bronchial | + | + | M | M | + | + + | + | + | + | + | + + | + N | 1 + | M | + | + | M | + | M | + | + | + | + | 34 |
| Histiocytic sarcoma Lymph node, mandibular | _ | _ | _ | _ | + | + N | ı M | _ | _ | М | ⊥ N | √I ⊥ | | + | _ | _ | _ | _ | _ | _ | _ | _ | + | 1 37 |
| Histiocytic sarcoma | | _ | _ | _ | _ | T 1V | 1 101 | _ | _ | 111 | T 1 | VI T | | | | _ | Т. | _ | _ | | | | _ | 2 |
| Lymph node, mesenteric | + | + | + | + | + . | M + | + | + | + | + | + + | + + | + | + | + | + | I | + | + | + | + | + | + | 45 |
| Histiocytic sarcoma Lymph node, mediastinal | + | M | + | + | M | + + | + | + | + | + | + + | + + | · M | + | + | + | + | М | М | М | + | + | + | 2 36 |
| Histiocytic sarcoma | | | • | | | | | | • | | | | | | • | | | | | | | • | | 2 |
| Spleen Histiocytic sarcoma | + | + | + | + | + | + + | + | + | + | + | + + | + + | + | + | + | + | + | + | + | + | + | + | + | 50 2 |
| Thymus | + | + | + | + | + | + + | + | + | + | + | + + | + + | + | + | + | + | + | + | + | + | M | + | + | 44 |
| Histiocytic sarcoma | | | | | | | | | | | | | | | | | | | | | | | | 1 |
| Integumentary System | | | | | | | | | | | | | | | | | | | | | | | | |
| Mammary gland | + | + | + | + | + | + + | + | + | + | + | + + | + + | + | + | + | + | + | + | + | + | + | + | + | 50 |
| Carcinoma Skin | | | | | | | | | | | | | | X + | | | | | | | | | | 1 50 |
| Subcutaneous tissue, sarcoma | | _ | т | т | _ | т т | | т | т | _ | т ¬ | г т | | _ | т | _ | т | _ | т | _ | _ | _ | Т | 2 |
| Margarela de alesta l Caratana | | | _ | | | | | | | | | | | | | | | | _ | | | _ | | |
| Musculoskeletal System Bone | + | + | + | + | + | + + | + | + | + | + | + + | + + | + | + | + | + | + | + | + | + | + | + | + | 50 |
| Skeletal muscle | | | | | | | | | | | | | | | | | | | | | | | | 1 |
| Nervous System | | | | | | | | | | | | | | | | | | | | | | | | |
| Brain | + | + | + | + | + | + + | + | + | + | + | + + | + + | + | + | + | + | + | + | + | + | + | + | + | 50 |
| Respiratory System | | | | | | | | | | | | | | | | | | | | | | | | |
| Larynx | + | + | + | + | + | + + | + | + | + | + | + + | + + | + | + | + | + | + | + | + | + | + | + | + | 49 |
| Lung | + | + | + | + | + | + + | + | + | + | + | + + | + + X | + | + | + | + X | + | + | + | + | + | + | + | 50 |
| Alveolar/bronchiolar adenoma Alveolar/bronchiolar adenoma, multiple | | | | | | | | | | | | Λ | L | | | Λ | | | | | | | | 5 1 |
| Alveolar/bronchiolar carcinoma | | | X | | | | | | | | | | | | | | | | | | | | | 1 |
| Histiocytic sarcoma Nose | | | | | | | | | | | | | | | | | | | | | | | | 2 50 |
| Trachea | + | + | + | + | + | + + | + | + | + | + | + + | + + | + | + | + | + | + | + | + | + | + | + | + | 50 |
| Snacial Cansas Systam | | | | | | | | | | | | | | | | | | | | | | | | |
| Special Senses System Harderian gland | | | | | | | | + | | | | | | | | | | | | | | | | 2 |
| Adenoma | | | | | | | | X | | | | | | | | | | | | | | | | 2 |
| Urinary System | | | | | | | | | | | | | | | | | | | | | | | | |
| Kidney | + | + | + | + | + | + + | + | + | + | + | + + | + + | + | + | + | + | + | + | + | + | + | + | + | 50 |
| Histiocytic sarcoma | ъл | | | | | | | , | | | | | | | , | | | , | | | | | | 1 47 |
| Urinary bladder | IVI | + | + | + | + | T + | + | + | + | + | T 1 | r + | + | + | + | + | + | + | _ | + | + | + | + | 47 |
| Systemic Lesions | | | | | | | | | | | | | | | | | | | | | | | | *** |
| Baultinle endene | + | + | + | + | + | + + | + | + | + | + | + + | + + | + | + | + | + | + | + | + | + | + | + | + | 50 |
| Multiple organs Histiocytic sarcoma | | | | | | | | | | | | | | | | | | | | | | | | 2 |

TABLE D2 Individual Animal Tumor Pathology of Female Mice in the 2-Year Inhalation Study of Cobalt Sulfate Heptahydrate: $1.0\ mg/m^3$

| 1.0 mg/m | | | | | | | | | | | | | | | | | | | | | | | | | |
|--|-------------|-------------|-------------|-------------|------------------|-------------|-------------|-----|----|-------------------|-------|-------------|-------------|-------------|-------------|-------------|-------------|-------------|-------------|-------------|-------------|-------------|-------------|-------------|--|
| Number of Days on Study | 0 0 9 | 4 9 5 | 5 0 5 | 5 2 4 | 5 4 8 | 5 6 9 | 6 2 2 | 4 | 4 | 6 6 5 6 9 6 | 6 | 6 6 7 | 6 7 4 | 7 0 3 | 7 0 9 | 7 2 0 | 7 3 3 | 7 3 4 | 7 3 4 | 7 3 4 | 7 3 4 | 7 3 5 | 7 3 5 | 7 3 5 | |
| Carcass ID Number | 5 2 0 | 5 0 7 | 5 1 9 | 5 2 2 | 5 3 7 | 5 4 4 | 3 | 4 | 4 | 5 5 1 1 0 3 | 3 | 5 3 0 | 5 0 5 | 5 2 3 | 2 | 5 1 4 | 0 | 5 0 3 | 5 1 1 | 5 1 8 | 3 | 5 0 1 | 5 0 2 | 5 0 4 | |
| Alimentary System | | | | | | | | | | | | | | | | | | | | | | | | | |
| Esophagus | + | + | + | + | + | + | + | + | + | + + | + | + | + | Α | + | + | + | + | + | + | + | + | + | + | |
| Gallbladder | + | A | + | + | + | + | M | A | + | + + | + | M | | | | M | Α | + | M | + | + | + | + | + | |
| Intestine large, colon | + | + | + | + | + | + | + | + | + | + + | + | + | | A | | + | + | + | + | + | + | + | + | + | |
| Intestine large, rectum | + | + | + | + | + | + | + | + | + | + + | | | | A | | | | + | + | + | + | + | + | + | |
| Intestine large, cecum | + | + | + | + | + | + | + | | + | + + | | | | A | | | | + | + | + | + | + | + | + | |
| Intestine small, duodenum | + | A | + | + | + | + | + | | | + + | | + | | | | | | + | + | + | + | + | + | + | |
| Intestine small, jejunum | + | A | + | + | + | + | + | + | + | + + | + | + | + | A | + | + | Α | + | + | + | + | + | + | + | |
| Hemangiosarcoma | | ۸ | | X | | | | | | | | | | | | | | | | | | | | | |
| Intestine small, ileum Liver | + | A | | + | | + | | | + | + + | | + | + | A | | + | A | + | + | + | + | + | + | + | |
| Hemangiosarcoma | + | + | + | + X | | + | + X | + | + | + + | + | + | + | + | + | + | + | + | + | + | + | + | + | + | |
| Hepatocellular carcinoma | | | | Λ | | | Λ | X | | ХХ | , | v | | v | | v | v | | | v | v | | | v | |
| Hepatocellular adenoma | | | | | | | X | | X | | X | X | | X | | X | X | | | | X X | v | v | X | |
| Hepatocellular adenoma, multiple | | | | | | | Λ | • | Λ. | ^ | Λ | | | | | | | X | | Λ | Λ | Λ | Λ | | |
| Mesentery | | | | | | | + | | | | | | | | | + | | Λ | + | _ | | | | | |
| Hemangiosarcoma | | | | | | | X | | | | | | | | | _ | | | _ | | | | | | |
| Pancreas | + | + | + | + | + | + | + | + | + | + + | . + | + | + | M | + | + | + | _ | _ | _ | _ | _ | _ | _ | |
| Salivary glands | + | + | + | + | + | + | + | + | + | + + | . + | + | + | + | + | + | + | + | + | + | + | + | + | + | |
| Stomach, forestomach | + | + | + | + | + | + | + | + | + | + + | + | + | + | A | + | + | + | + | + | + | + | + | + | + | |
| Stomach, glandular | + | + | + | + | + | + | + | + | + | + + | + | + | + | A | + | + | + | + | + | + | + | + | + | + | |
| Cardiovascular System | | | | | | | | | | | | | | | | | | | | | | | | | |
| Heart | + | + | + | + | + | + | + | + | + | + + | + | + | + | + | + | + | + | + | + | + | + | + | + | + | |
| Endocrine System | | | | | | | | | | | | | | | | | | | | | | | | | |
| Adrenal cortex | + | + | + | + | + | + | + | + | + | + + | + | + | + | Α | + | + | + | + | + | + | + | + | + | + | |
| Adrenal medulla | + | + | + | + | + | + | + | + | + | + + | + | + | + | Α | + | + | + | + | + | + | + | + | + | + | |
| Islets, pancreatic | + | + | + | + | + | + | + | + | + | + + | + | + | + | M | + | + | + | + | + | + | + | + | + | + | |
| Parathyroid gland | + | M | M | M | + | M | M | + : | M | M N | 1 + | + | M | Α | + | M | + | + | + | + | M | M | I | + | |
| | | | | | | + | + | + | + | + + | . + | + | + | Α | + | + | | | + | + | + | + | + | + | |
| Pituitary gland | + | | + | - | + | , | - | - | | | | | | | | | | | | | | | | | |
| Pituitary gland Pars distalis, adenoma | + | _ | + | | + | ' | _ | Т. | | X | X | | | | | | | X | | | | | | X | |
| Pituitary gland Pars distalis, adenoma Thyroid gland | + | + | + | + | + | + | + | + | | | X | | + | A | + | + | | | + | + | + | + | + | X + | |
| Pituitary gland Pars distalis, adenoma | + | + | + | + | + | + | + | + | | X | X | | + | A | + | + | | | + | + | + | + | + | | |
| Pituitary gland Pars distalis, adenoma Thyroid gland Follicular cell, carcinoma General Body System None | + | + | + | + | + | + | + | + | | X | X | | + | A | + | + | | | + | + | + | + | + | | |
| Pituitary gland Pars distalis, adenoma Thyroid gland Follicular cell, carcinoma General Body System None Genital System | + | + | + | + | + | + | + | + | + | X | X | | + | A | + | + | | | | | + | + | + | + | |
| Pituitary gland Pars distalis, adenoma Thyroid gland Follicular cell, carcinoma General Body System None Genital System Clitoral gland | + + | + | + | + | + + M | + | + | + + | + | X + + + + | X + + | + | + | + | + | + | + | + | + | + | + M | | | + | |
| Pituitary gland Pars distalis, adenoma Thyroid gland Follicular cell, carcinoma General Body System None Genital System Clitoral gland Ovary | + + + | +++ | + + + | + + + | + + M + | + | + | + + | + | X | X + + | + | + | + A | + | + | + | | | | + M + | + + + | | + | |
| Pituitary gland Pars distalis, adenoma Thyroid gland Follicular cell, carcinoma General Body System None Genital System Clitoral gland Ovary Cystadenoma | + + + + | +++ | + + + | + + + | + + M + | + | + | + + | + | X + + + + | X + + | + | + | + | + | + | + | + | + | + | | | | + | |
| Pituitary gland Pars distalis, adenoma Thyroid gland Follicular cell, carcinoma General Body System None Genital System Clitoral gland Ovary Cystadenoma Granulosa cell tumor benign | + + + | +++ | + + + | + + + | + + M + | + | + | + + | + | X + + + + | X + + | + | + | + | + | + | + | + | + | + | | | | + | |
| Pituitary gland Pars distalis, adenoma Thyroid gland Follicular cell, carcinoma General Body System None Genital System Clitoral gland Ovary Cystadenoma Granulosa cell tumor benign Luteoma | + + + | + + + | + + + | + + + | + + M + | + | + | + + | + | X + + + + | X + + | + | + | + | + | + | + | + + + | + + | + | | | | + | |
| Pituitary gland Pars distalis, adenoma Thyroid gland Follicular cell, carcinoma General Body System None Genital System Clitoral gland Ovary Cystadenoma Granulosa cell tumor benign Luteoma Teratoma benign | + + + | +++ | + + + | + + + | + + M + | + | + | + + | + | X + + + + | X + + | + | + | + | + | + | + | + + + | + | + | | | | + | |
| Pituitary gland Pars distalis, adenoma Thyroid gland Follicular cell, carcinoma General Body System None Genital System Clitoral gland Ovary Cystadenoma Granulosa cell tumor benign Luteoma | + + + + + | ++++ | + + + | + + + | + + M + | + | + | + + | + | X + + + + | X + + | + | + | + | + + | + | + + + | + + + | + + | + | | | | + | |

TABLE D2 Individual Animal Tumor Pathology of Female Mice in the 2-Year Inhalation Study of Cobalt Sulfate Heptahydrate: $1.0\ mg/m^3$

| Number of Days on Study | | 3 | 3 | 7 3 5 | 7 3 6 | |
|---------------------------------------|---|---|--------|-------------|-------------|-------------|-------------|-------------|-------------|-------------|-------------|-------------|-------------|-------------|-------------|-------------|-------------|-------------|-------------|-------------|-------------|-------------|-------------|-------------|-------------|-------------|-----------------------------|
| Carcass ID Number | (|) | 0 | 5 1 5 | 5 1 6 | 5 2 1 | 5 2 4 | 5 3 1 | 5 3 6 | 5 4 1 | 5 4 2 | 5 4 9 | 5 5 0 | 5 1 2 | 5 1 7 | 5 2 5 | 5 2 6 | 5 2 7 | 5 2 8 | 5 3 2 | 5 3 3 | 5 3 4 | 5 4 0 | 5 4 5 | 5 4 6 | 5 4 7 | Total Tissues/ Tumors |
| Alimentary System | | | | | | | | | | | | | | | | | | | | | | | | | | | |
| Esophagus | - | + | + | + | + | + | + | + | + | + | + | + | + | + | + | + | + | + | + | + | + | + | + | + | + | + | 49 |
| Gallbladder | - | + | M | + | + | M | + | + | + | + | + | + | + | + | + | + | + | M | + | + | + | + | + | + | + | + | 38 |
| Intestine large, colon | - | + | + | + | + | + | + | + | + | + | + | + | + | + | + | + | + | + | + | + | + | + | + | + | + | + | 49 |
| Intestine large, rectum | - | + | + | + | + | + | + | + | + | + | + | + | + | + | + | + | + | + | + | + | + | + | + | + | + | + | 49 |
| Intestine large, cecum | - | + | + | + | + | + | + | + | + | + | + | + | + | + | + | + | + | + | + | + | + | + | + | + | + | + | 48 |
| Intestine small, duodenum | - | + | + | + | + | + | + | + | + | + | + | + | + | + | + | + | + | + | + | + | + | + | + | + | + | + | 47 |
| Intestine small, jejunum | - | + | + | + | + | + | + | + | + | + | + | + | + | + | + | + | + | + | + | + | + | + | + | + | + | + | 47 |
| Hemangiosarcoma | | | | | | | | | | | | | | | | | | | | | | | | | | | 1 |
| Intestine small, ileum | - | + | + | + | + | + | + | + | + | + | + | + | + | + | + | + | + | + | + | + | + | + | + | + | + | + | 47 |
| Liver | - | + | + | + | + | + | + | + | + | + | + | + | + | + | + | + | + | + | + | + | + | + | + | + | + | + | 50 |
| Hemangiosarcoma | | | 37 | | 37 | | | 37 | | | | | | | | 37 | | 37 | X | 37 | | | | | | | 3 |
| Hepatocellular carcinoma | | | X | | X | | | X | v | | | | | | | X X | | X | | X | | | | | | | 16 |
| Hepatocellular adenoma | | | | | | | | | X | | | v | | | | Λ | | | | | | | | | | | 11 |
| Hepatocellular adenoma, multiple | | | | | | | | | | | | X | | | | | | | | | | | | | | | 2 8 |
| Mesentery Hemangiosarcoma | | | | | | | | + | | + | | + | | | | | | | | | | + | | | | | o 1 |
| Pancreas | | | | | | | | | | | | | | | | | | | | | | | | | | | 49 |
| Salivary glands | • | + | + | + | + | + | + | + | + | + | + | + | + | + | + | + | + | + | + | + | + | + | + | + | + | + | 50 |
| Stomach, forestomach | | _ | т _ | _ | | | _ | | | T _ | | | | | | | T | T _ | | | | | T | | T | | 49 |
| Stomach, glandular | | _ | + | _ | + | + | + | + | + | + | + | + | + | + | + | + | + | + | + | + | + | + | + | + | + | + | 49 |
| Stomach, Standard | | | _ | _ | _ | | | _ | _ | | | | _ | | | | _ | | | | | | _ | | | | |
| Cardiovascular System Heart | - | + | + | + | + | + | + | + | + | + | + | + | + | + | + | + | + | + | + | + | + | + | + | + | + | + | 50 |
| Endocrine System | | | | | | | | | | | | | | | | | | | | | | | | | | | |
| Adrenal cortex | | + | + | + | + | + | + | + | + | + | + | + | + | + | + | + | + | + | + | + | + | + | + | + | + | + | 49 |
| Adrenal medulla | | + | + | + | + | + | + | + | + | + | + | + | + | + | + | + | + | + | + | + | + | + | + | + | + | + | 49 |
| Islets, pancreatic | - | + | + | + | + | + | + | + | + | + | + | + | + | + | + | + | + | + | + | + | + | + | + | + | + | | 49 |
| Parathyroid gland | - | + | + | + | + | + | + | + | + | M | + | + | M | M | + | + | + | + | + | + | M | Μ | | + | | M | 28 |
| Pituitary gland | - | + | I | + | + | + | + | + | + | + | + | + | + | + | + | + | + | + | + | + | | + | | + | | | 47 |
| Pars distalis, adenoma | | | | X | | | | | | | | | | | | X | | | | | X | | | | | | 7 |
| Thyroid gland | - | + | + | + | + | + | + | + | + | + | + | + | + | + | + | + | + | + | + | + | + | + | + | + | + | + | 49 |
| Follicular cell, carcinoma | 2 | X | | | | | | | | | | | | | | | | | | | | | | X | | | 2 |
| General Body System None | | | | | | | | | | | | | | | | | | | | | | | | | | | |
| Genital System | | | | | | | | | | | | | | | | | | | | | | | | | | | |
| Clitoral gland | - | + | M | + | + | + | + | + | + | + | + | + | + | + | + | + | + | + | + | М | М | М | + | + | + | + | 43 |
| Ovary | - | + | + | + | + | + | + | + | + | + | + | + | + | + | + | + | + | + | + | + | + | + | + | + | + | + | 49 |
| Cystadenoma | | | • | • | | | • | | X | • | • | | | | • | | • | • | • | | | | X | | • | | 3 |
| Granulosa cell tumor benign | | | | | | X | | | | | | | | | | | | | | | | | | | | | 1 |
| Luteoma | 2 | X | | | | | | | | | | | | | | | | | | | | | | | | | 1 |
| | - | | | | | | | | | | | | | | | | | | | | | | | | | | 1 |
| Teratoma benign | | | | | | | | | | | | | | | | | | | | | | | | | | | |
| Teratoma benign Yolk sac carcinoma | | | | | | | | | | | | | | | | | | | X | | | | | | | | 1 |
| | - | + | + | + | + | + | + | + | + | + | + | + | + | + | + | + | + | + | X + | + | + | + | + | + | + | + | 1 49 |

TABLE D2 Individual Animal Tumor Pathology of Female Mice in the 2-Year Inhalation Study of Cobalt Sulfate Heptahydrate: $1.0\ mg/m^3$

| 1.0 mg/m ³ | | | | | | | | | | | | | | | | | | | | | | | | | | |
|--|-------------|-----|-------------|-------------|-------------|-------------|-------------|-------------|-------------|-------------|---|-------------|--------|---|---|-------------|-------------|-------------|-------------|-------------|-------------|-------------|-------------|-------------|-------------|--|
| Number of Days on Study | 0 0 9 | | 5 0 5 | 5 2 4 | 5 4 8 | 5 6 9 | 6 2 2 | 6 4 0 | 6 4 9 | 6 5 9 | 6 | 6 6 6 | 6 | | 0 | 7 0 9 | 7 2 0 | 7 3 3 | 7 3 4 | 7 3 4 | 7 3 4 | 7 3 4 | 7 3 5 | 7 3 5 | 7 3 5 | |
| Carcass ID Number | 5 2 0 | 0 | 5 1 9 | 5 2 2 | 5 3 7 | 5 4 4 | 3 | 5 4 8 | 5 4 3 | 1 | 1 | 5 3 5 | 3 | 0 | | 2 | 1 | 5 0 9 | 5 0 3 | 5 1 1 | 5 1 8 | 5 3 9 | 5 0 1 | 5 0 2 | 0 | |
| Hematopoietic System Bone marrow | | | | | | | | | | | + | + | | | A | | + | | | | | | | | | |
| Lymph node | Т | _ | т | т | т | т | _ | + | + | + | + | + | + | + | А | + | + | + | + | + | + | + | + | + | + | |
| Lymph node, bronchial | + | М | М | + | М | М | М | М | М | М | М | + | | М | М | м | _ | м | _ | _ | М | + | _ | _ | M | |
| Lymph node, mandibular | + | + | I | | | | | | | | | | + | | | | | | | | | + | + | + | + | |
| Lymph node, mesenteric | + | + | + | | | | | | | | | | + | | | | | | | | | + | + | + | + | |
| Lymph node, mediastinal | N | 1 M | + | + | M | + | M | + | + | + | M | M | + | + | Α | M | + | M | M | + | + | + | + | + | + | |
| Spleen | + | + | + | + | + | + | + | + | + | + | + | + | + | + | M | + | + | + | + | + | + | + | + | + | + | |
| Thymus | + | + | + | + | + | + | M | + | + | + | + | + | M | + | A | M | M | M | + | M | M | + | + | + | + | |
| Integumentary System | | | | | | | | | | | | | | | | | | | | | | | | | | |
| Mammary gland | + | + | + | + | + | + | + | + | + | + | + | + | + | + | + | + | + | + | + | + | + | + | + | + | + | |
| Carcinoma | | | | | | | | | | | | | | | | | | | | | | | | | | |
| Skin | + | + | + | + | + | + | + | + | + | + | + | + | + | + | + | + | + | + | + | + | + | + | + | + | + | |
| Hemangiosarcoma Subcutaneous tissue, mast cell tumor benign | | | | | | | | | | | | | | | | | | | | | | | | | | |
| Musculoskeletal System | | | | | | | | | | | | | | | | | | | | | | | | | | |
| Bone | + | + | + | + | + | + | + | + | + | + | + | + | + | + | + | + | + | + | + | + | + | + | + | + | + | |
| Skeletal muscle | + | | | | | | | | | | | | | | | | | | | | | | | | | |
| Sarcoma | | | | | | | | | | | | | | | | | | | | | | | | | | |
| Nervous System | | | | | | | | | | | | | | | | | | | | | | | | | | |
| Brain | + | + | + | + | + | + | + | + | + | + | + | + | + | + | + | + | + | + | + | + | + | + | + | + | + | |
| Respiratory System | | | | | | | | _ | | | | | | | | | | | | | | | | | | |
| Larynx | + | + | + | + | + | + | + | I | + | + | + | + | + | | | + | + | + | + | + | I | + | + | + | + | |
| Lung | + | + | + | + | + | + | + | + | + | + | + | + | + | + | + | | | + | + | + | + | + | + | + | + | |
| Alveolar/bronchiolar adenoma Alveolar/bronchiolar adenoma, multiple | | | | | | | | | X | | | | | | | X | Х | | | | | | | X | | |
| Alveolar/bronchiolar carcinoma | | X | | | X | X | | | | | | | | | | | | | | | | | | | | |
| Hepatocellular carcinoma, metastatic, liver | | 71 | | | 71 | Λ | | X | | | X | | X | | X | | | X | | | | | | | | |
| Nose | + | + | + | + | + | + | + | + | + | + | | + | + | | | + | + | | + | + | + | + | + | + | + | |
| Trachea | + | + | + | + | + | + | + | + | + | + | + | + | + | + | A | + | + | + | + | + | + | + | + | + | + | |
| Special Senses System None | | | | | | | | | | | | | | | | | | | | | | | | | | |
| Urinary System | | _ | | | | | | | | | | | | | | | | | | | | | | | | |
| Kidney | + | + | + | + | + | + | + | + | + | + | + | + | + | + | + | + | + | + | + | + | + | + | + | + | + | |
| Urinary bladder | + | + | + | + | + | + | + | À | + | + | + | I | + | + | À | + | + | À | + | + | + | + | + | + | + | |
| Systemic Lesions | | | | | | | | | | | | | | | | | | | | | | | | | | |
| Multiple organs | + | + | + | + | + | + | + | + | + | + | + | + | + X | + | + | + | + | + | | + | + | + | + | + | + | |
| Lymphoma malignant | | | | | | | | | X | | | | | | | | | | X | | | | | | | |

TABLE D2 Individual Animal Tumor Pathology of Female Mice in the 2-Year Inhalation Study of Cobalt Sulfate Heptahydrate: $1.0\ mg/m^3$

| 1.0 mg/m | | | | | | | | | | | | | | | | | | | | | | | | | | |
|--|-------------------|-----------------|---------------|---------------|----------------------------|-------------|-----------------------|-------------|----------------------------|---------------|---------------------------------|-----------------------|-----------------------|-------------|-----------------------|-----------------------|-------------|-------------|-------------|----------------------------|----------------------------|-------------|----------------------------|-----------------------|-------------|---------------------------------------|
| Number of Days on Study | 7 3 5 | 7 3 5 | 7 3 5 | 7 3 5 | 7 3 5 | 7 3 5 | 7 3 5 | 7 3 5 | 7 3 5 | 7 3 5 | 7 3 5 | 7 3 5 | 7 3 6 | 7 3 6 | 7 3 6 | 7 3 6 | 7 3 6 | 7 3 6 | 7 3 6 | 7 3 6 | 7 3 6 | 7 3 6 | 7 3 6 | 7 3 6 | 7 3 6 | |
| Carcass ID Number | 5 0 6 | 5 0 8 | 5 1 5 | 5 1 6 | 5 2 1 | 5 2 4 | 5 3 1 | 5 3 6 | 5 4 1 | 5 4 2 | 5 4 9 | 5 5 0 | 5 1 2 | 5 1 7 | 5 2 5 | 5 2 6 | 5 2 7 | 5 2 8 | 5 3 2 | 5 3 3 | 5 3 4 | 5 4 0 | 5 4 5 | 5 4 6 | 5 4 7 | Total Tissues/ Tumors |
| Hematopoietic System Bone marrow Lymph node Lymph node, bronchial Lymph node, mandibular Lymph node, mesenteric Lymph node, mediastinal Spleen Thymus | + + + + + + + + + | + + + + + + + + | + + + + + + + | + + + + + + + | + M M + M + | + | + M + + + | + + + + + + | + + + M + + | + + + + + + + | + M + M + + M | H + + | + | + | + M + + + | + M + M + | M + | | ++ | + + + M + + | + + + M + + | + + + + + + | + + + M + + | + M + M + | + | 49 3 27 36 46 28 49 |
| ntegumentary System Mammary gland Carcinoma Skin Hemangiosarcoma Subcutaneous tissue, mast cell tumor benign | + | + | + X + | | + | + | + | + | + + X | + | + | + | + | + | + | + | + | + | + | + + X | + | + | + | + | + | 50 1 50 1 |
| Musculoskeletal System Bone Skeletal muscle Sarcoma | + | + | + | + | + | + | + | + | + | + | + | + | + | + | + | + | + | + | + | + + X | + | + | + | + | + | 50 2 1 |
| Nervous System Brain | + | + | + | + | + | + | + | + | + | + | + | + | + | + | + | + | + | + | + | + | + | + | + | + | + | 50 |
| Respiratory System Larynx Lung Alveolar/bronchiolar adenoma Alveolar/bronchiolar adenoma, multiple Alveolar/bronchiolar carcinoma Hepatocellular carcinoma, metastatic, liver Nose Trachea | ++++ | + + + + | + + X | + + + + | + + + + | + + + + + | + + X | + + + + + + | + + + + + | + + + + + | + + + + | + + X + + | + + X + + | + + + + + | + + + + | + + X | + + + + | + + + + | + + + + | + + + + | + + + + | + + + | + + + | + + + + | + + X | 47 50 8 1 4 5 49 |
| Special Senses System None | | | | | | | | | | | | | | | | | | | | | | | | | | |
| U rinary System Kidney Jrinary bladder | + | + | + | + | ++ | ++ | + | + | ++ | + | + | ++ | ++ | ++ | + I | ++ | ++ | ++ | ++ | ++ | + | ++ | ++ | ++ | ++ | 50 45 |
| Systemic Lesions Multiple organs Lymphoma malignant | + | + X | + | + | + | + | + X | + | + | + | + | + | + | + | + | + | + X | + | + | + | + | + | + | + | + | 50 7 |

Table D2 Individual Animal Tumor Pathology of Female Mice in the 2-Year Inhalation Study of Cobalt Sulfate Heptahydrate: $3.0\ mg/m^3$

| 3.0 mg/m | |
|----------------------------------|---|
| Number of Days on Study | 3 4 4 4 5 5 6 6 6 6 6 6 6 6 7 |
| Carcass ID Number | $\begin{array}{cccccccccccccccccccccccccccccccccccc$ |
| Alimentary System | |
| Esophagus | + |
| Gallbladder | + + A + + + + + + + + + + + + + + + + + |
| Intestine large, colon | + + + + + + + + + + + + + + M + + + A + + A + + + |
| Intestine large, rectum | + + + + + + + + + + + + + + + + A + + + + + |
| Intestine large, cecum | + + + + + + + + + + + + + + + + + A A + + A + + + |
| Leiomyoma | X |
| Intestine small, duodenum | + + A + + + + + + + + + + + + A + A A + + A + + + |
| Intestine small, jejunum | + + A + + + + + + + + + A + + A + A A + + A + + + |
| Intestine small, ileum | + + A + + + + + + + + + + A + + A + + A + + A + + + + + |
| Liver | + + + + + + + + + + + + + + + + + + + |
| Hepatocellular carcinoma | X X X |
| Hepatocellular adenoma | $X \qquad X \qquad \qquad X \qquad \qquad X \qquad \qquad X \qquad X$ |
| Hepatocellular adenoma, multiple | X |
| Histiocytic sarcoma | X 	 X |
| Mesentery | + |
| Hemangioma | |
| Pancreas | + |
| Salivary glands | + |
| Stomach, forestomach | + |
| Squamous cell papilloma | |
| Stomach, glandular | + |
| | |
| Cardiovascular System | |
| Heart | + |
| Endocrine System | |
| Adrenal cortex | + |
| Adrenal medulla | + + + + + + + + + + + + + + + M + + + + |
| Islets, pancreatic | + + + + + + + + + + + + + + + + + + + |
| Adenoma | |
| Parathyroid gland | + + + M + M + M + + I M M + I + + M + + + + |
| Pituitary gland | + + I + + + + + + + + + + + + + + + + + |
| Pars distalis, adenoma | X X X X X |
| Thyroid gland | + + + + + + + I + + + + + + + + + + + + |
| Follicular cell, adenoma | X |
| · | |
| General Body System None | |
| Genital System | |
| Clitoral gland | + + + + + + + + + + + + + M M + + + + + |
| Ovary | + + + + + + + + + + + + + + + + + + + |
| Cystadenoma | X |
| Histiocytic sarcoma | X |
| Uterus | |
| Histiocytic sarcoma | + + + + + + + + + + + + + + + + + + + |
| | Λ |
| Leiomyosarcoma | |

TABLE D2 Individual Animal Tumor Pathology of Female Mice in the 2-Year Inhalation Study of Cobalt Sulfate Heptahydrate: $3.0\ mg/m^3$

| <u> </u> | | | | | | | | | | | | | | | | | | | | | | | | | |
|----------------------------------|-------------|------------|-------------------|-----|-------------|-------------|-------------|-------------|-------------|-------------|-------------|-------------|-------------|-------------|-------------------|-------------------|-----|-------------|-------------|-------------|-------------|-------------|-------------|-------------|-----------------------------|
| Number of Days on Study | 7 3 5 | | 7 7 3 3 5 5 | | 7 3 5 | 7 3 5 | 7 3 5 | 7 3 5 | 7 3 5 | 7 3 5 | 7 3 6 | 7 3 6 | 7 3 6 | 7 3 6 | 7 3 3 3 6 0 | 7 7 3 3 6 6 | | 7 3 6 | |
| Carcass ID Number | 7 0 6 |) (| 7 7 0 1 9 5 | | 7 2 1 | 7 3 2 | 7 3 5 | 7 3 6 | 7 3 7 | 7 5 0 | 7 0 1 | 7 0 5 | 7 1 2 | 7 1 6 | | 7 7 2 2 5 8 | | 7 3 4 | 7 3 9 | 7 4 1 | 7 4 4 | 7 4 5 | 7 4 7 | 7 4 8 | Total Tissues/ Tumors |
| Alimentary System | | | | | | | | | | | | | | | | | | | | | | | | | |
| Esophagus | -1 | | + + | - + | + | + | + | + | + | + | + | + | + | + | + - | + + | + | + | + | + | + | + | + | + | 50 |
| Gallbladder | + | | + + | - + | + | + | + | + | + | + | + | + | + | + | + - | + + | + | + | + | + | + | + | + | + | 43 |
| Intestine large, colon | + | | + + | - + | + | + | + | + | + | + | + | + | + | + | + - | + + | + | + | + | + | + | + | + | + | 47 |
| Intestine large, rectum | -1 | | + + | - + | + | + | + | + | + | + | + | + | + | + | + - | + + | + | + | + | + | + | + | + | + | 49 |
| Intestine large, cecum | 4 | - - | + + | - + | + | + | + | + | + | + | + | + | + | + | + - | + + | + | + | + | + | + | + | + | + | 47 |
| Leiomyoma | | | | | | | | | | | | | | | | | | | | | | | | | 1 |
| Intestine small, duodenum | 4 | - - | + + | - + | + | + | + | + | + | + | + | + | + | + | + - | + + | + | + | + | + | + | + | + | + | 45 |
| Intestine small, jejunum | + | | + + | - + | + | + | + | + | + | + | + | + | + | + | + - | + + | - + | + | + | + | + | + | + | + | 44 |
| Intestine small, ileum | + | | + + | - + | + | + | + | + | + | + | + | + | + | + | + - | + + | - + | + | + | + | + | + | + | + | 45 |
| Liver | + | | + + | - + | + | + | + | + | + | + | + | + | + | + | + - | + + | - + | + | + | + | + | + | + | + | 49 |
| Hepatocellular carcinoma | | | | | | | | | | X | | | | | | | | | | | | | | | 4 |
| Hepatocellular adenoma | | 7 | X | | | | | | | | | | | | | | | | | X | X | | X | | 9 |
| Hepatocellular adenoma, multiple | | | | | | | | | | | | | | | | Χ | (| X | | | | | | | 3 |
| Histiocytic sarcoma | | | | | | | | | | | | | | | | | | | | | | | | | 2 |
| Mesentery | 4 | - | | + | | | + | | | + | | | | | | | | | | + | + | | | | $\tilde{7}$ |
| Hemangioma | | | | | | | • | | | X | | | | | | | | | | | | | | | 1 |
| Pancreas | _ | L . | | - 4 | | _ | _ | _ | + | + | _ | _ | _ | _ | Ψ. | + + | | | _ | _ | + | + | + | _ | 49 |
| Salivary glands | | L . | | - 4 | | · | · | <u>.</u> | · | · | | · | <u>.</u> | <u>.</u> | · - | | | | · | | <u>.</u> | | <u>.</u> | · | 50 |
| Stomach, forestomach | | L . | | - 4 | | · | · | <u>.</u> | · | · | | · | <u>.</u> | <u>.</u> | · - | + + | . + | | · | | <u>.</u> | | <u>.</u> | · | 50 |
| Squamous cell papilloma | ' | | | | | | • | | | | | | • | | | X | | | | | Ċ | | | | 1 |
| Stomach, glandular | + | - - | + + | - + | + | + | + | + | + | + | + | + | + | + | + - | + + | | + | + | + | + | + | + | + | 50 |
| C!' | | | | | | | | | | | | | | | | | | | | | | | | | |
| Cardiovascular System | | | | | | | | | | | | | | | | | | | | | | | | | 50 |
| Heart | - | | + + | - + | + | + | + | + | + | + | + | + | + | + | + - | + + | - + | + | + | + | + | + | + | + | 50 |
| Endocrine System | | | | | | | | | | | | | | | | | | | | | | | | | |
| Adrenal cortex | 4 | <u> </u> | + + | - + | - + | + | + | + | + | + | + | + | + | + | + - | + + | - + | . + | + | + | + | + | + | + | 50 |
| Adrenal medulla | | · | + + | | . + | + | + | + | + | + | + | + | + | + | · + - | + + | . + | . + | + | + | + | + | + | + | 49 |
| Islets, pancreatic | | L . | | - 4 | | · | · | · | · | · | <u>.</u> | · + | · + | <u>.</u> | · + · | + + | . + | . + | · | | · | | | · | 49 |
| Adenoma | | | | | | | • | | | | | | | | | X | | | | | | | | | 1 |
| Parathyroid gland | _ | -] | M N | Λì | 1 + | М | M | _ | _ | М | м | М | T | М | мп | M + | | + | + | + | М | + | + | M | 26 |
| Pituitary gland | | | | | | + | | i | i | + | + | | | | | + + | | | | + | + | + | + | + | 48 |
| Pars distalis, adenoma | ' | | | | | | | | | ' | | | | | X | | | | X | | X | | ' | | 8 |
| Thyroid gland | _ | | | | | _ | | _ | | _ | + | + | + | | | + + | - + | + | | + | + | + | + | + | 49 |
| Follicular cell, adenoma | ' | | | | ' | | | | ' | | ' | | | X | | | ' | | ' | X | | | ' | | 5 |
| Tomeulai cen, auchoma | | | | | | | | | | | | | | Λ | Λ. | | | | | Λ. | | | | | <u> </u> |
| General Body System None | | | | | | | | | | | | | | | | | | | | | | | | | |
| Genital System | | | | | | | | | | | | | | | | | | | | | | | | | |
| Clitoral gland | | | | 1 | / N | f . | | | ъ. | ъ. | , | 1/ | | + | Nπ | + + | - + | . + | | 1, 1 | | | | 1, 1 | 40 |
| | + | | + + | | | | | | | | | | | | | | - + | + | + | M | + | + | + | M | 40 |
| Ovary | + | ٠ - | + + | - + | + | + | + | + V | | + | + | + | + | + | + - | + + | - + | + | + | + | + | + | + | + V | 48 |
| Cystadenoma | | | | | | | | X | | | | | | | | | | | | | | | | X | 3 |
| Histiocytic sarcoma | | | | | | | | | | | | | | | | | | | | | | | | | 1 |
| Uterus | + | | + + | - + | + | + | + | + | + | + | + | + | + | + | + - | + + | - + | + | + | + | + | + | + | + | 49 |
| Histiocytic sarcoma | | | | | | | | | | ٠, | | | | | | | | | | | | | | | 1 |
| Leiomyosarcoma | | | | | | | | | | X | | | | | | | | | | | | | | | 1 |

TABLE D2 Individual Animal Tumor Pathology of Female Mice in the 2-Year Inhalation Study of Cobalt Sulfate Heptahydrate: $3.0\ mg/m^3$

| 3.0 mg/m ² | | | | | | | | | | | | | | | | | | | | | | | | | |
|--|-------------|-------------|-------------|-------------|-------------|-------------|-------------|-------------|-------------|-------------|-------------|-------------|-------------|-------------|-------------|-------------|-------------|-------------|-------------|-------------|-------------|-------------|-------------|-------------|-------------|
| Number of Days on Study | 3 5 6 | 4 2 9 | 4 4 3 | 4 6 2 | 4 8 4 | 5 3 6 | 3 | 6 0 6 | 6 0 9 | 6 1 1 | 3 | 6 6 7 | 7 | 6 8 0 | 6 8 6 | 9 | 7 0 6 | 7 1 2 | 7 1 7 | 7 1 9 | 7 2 6 | 7 3 2 | 7 3 4 | 7 3 4 | 7 3 4 |
| Carcass ID Number | 7 0 7 | 7 3 1 | 7 1 3 | 7 2 0 | 7 2 2 | 7 2 6 | 7 0 3 | 7 0 8 | 7 2 7 | 7 4 0 | 7 4 6 | 7 4 9 | 7 3 3 | 7 0 2 | 7 1 8 | 7 1 1 | 7 0 4 | 7 1 7 | 7 4 3 | 7 2 3 | 7 4 2 | 7 1 0 | 7 1 4 | 7 3 0 | 7 3 8 |
| Hematopoietic System | | | | | | | | | | | | | | | | | | | | | | | | | |
| Bone marrow | + | + | + | + | + | + | + | + | + | + | + | + | + | + | + | + | + | + | + | + | + | + | + | + | + |
| Histiocytic sarcoma | | | | | | | | | | | X | | | | | | | X | | | | | | | |
| Lymph node | | M | | ъл | | | N | N | + | ъл | M | N | м | | M | ъл | + M | | M | M | + | N | | | |
| Lymph node, bronchial Histiocytic sarcoma | + | IVI | + | IVI | + | + | IVI | IVI | + | IVI | IVI | IVI | M | + | IVI | IVI | IVI | + X | IVI | IVI | + | IVI | + | + | + |
| Lymph node, mandibular | M | + | + | + | + | + | + | Μ | + | + | M | + | M | + | M | + | + | + | + | + | Μ | + | Μ | + | + |
| Histiocytic sarcoma | | | | | | | | | | | | | | | | | | X | | | | | | | |
| Lymph node, mesenteric | + | + | + | + | + | + | M | + | + | + | M | + | + | + | + | + | + | | Α | + | + | I | + | + | + |
| Histiocytic sarcoma | | | | | | | | | | | 3.4 | | | | | | | X | | | | | | | M |
| Lymph node, mediastinal Alveolar/bronchiolar carcinoma, metastatic, lung | + | + | + | + | + | + | + | + | + | M | M | + | + | + | + | + | + | + | + X | + | + | M | + | M | M |
| Histiocytic sarcoma | | | | | | | | | | | | | | | | | | X | Λ | | | | | | |
| Spleen | + | + | + | + | + | + | + | + | + | + | + | + | + | + | + | + | + | | Α | + | + | + | + | + | + |
| Histiocytic sarcoma | | | | | | | | | | | | | | | | | | X | | | | | | | |
| Thymus | + | M | M | + | + | + | + | M | M | + | + | M | M | + | M | + | + | + | + | + | + | M | + | + | + |
| Integramentamy System | | | | | | | | | | | | | | | | | | | | | | | | | |
| Integumentary System Mammary gland | + | + | + | + | + | + | + | + | + | + | + | + | + | + | + | + | + | + | + | + | + | + | + | + | + |
| Adenoma | | ' | | | ' | | | | | | | | ' | | | ' | | | | ' | | | | | ' |
| Carcinoma | | | | | | | | | | | | | | | | X | | | | | | | | | |
| Skin | + | + | + | + | + | + | + | + | + | + | + | + | + | + | + | + | + | + | + | + | + | + | + | + | + |
| Histiocytic sarcoma | | | | | | | | | | | | X | | | | | | | | | | | | | |
| Musculoskeletal System | | | | | | | | | | | | | | | | | | | | | | | | | |
| Bone | + | + | + | + | + | + | + | + | + | + | + | + | + | + | + | + | + | + | + | + | + | + | + | + | + |
| Skeletal muscle | | · | · | | · | · | · | | Ċ | • | | Ċ | · | Ċ | | · | · | | | Ċ | | | · | • | • |
| Sarcoma | | | | | | | | | | | | | | | | | | | | | | | | | |
| N C | | | | | | | | | | | | | | | | | | | | | | | | | |
| Nervous System Brain | | | | | | | | | | | | | | | | | | | | | | | | | |
| Spinal cord | + | + | + | + | + | + | + | + | + | + | + | + | + | + | + | + | + | + | + | + | + | + | + | + | + |
| Spinar coru | | | | | | | | | | | | | | | | | | | | | | | | | |
| Respiratory System | | | | | | | | | | | | | | | | | | | | | | | | | |
| Larynx | + | + | + | + | + | + | + | + | + | + | + | + | + | + | + | + | + | + | + | + | + | + | + | + | + |
| Lung | + | + | + | + | + | + | + | + | + | + | + | + | + | + | + | + | + | + | + | + | + | + | + | + | + |
| Alveolar/bronchiolar adenoma | | | | | | | | | | | | | | | | | X | X | | | | | | | |
| Alveolar/bronchiolar adenoma, multiple Alveolar/bronchiolar carcinoma | | | | | | X | | | X | | | | X | | | | | Λ | Y | X | | | X | | |
| Hepatocellular carcinoma, metastatic, liver | | | | | | Λ | | | Λ | | | X | Λ | | X | | | | Λ | Λ | | | Λ | | |
| Histiocytic sarcoma | | | | | | | | | | | | | | | | | | X | | | | | | | |
| Nose | + | + | + | + | + | + | + | + | + | + | + | + | + | + | + | + | + | | Α | + | + | A | + | + | + |
| Trachea | + | + | + | + | + | + | + | + | + | + | + | + | + | + | + | + | + | + | A | + | + | + | + | + | + |
| Special Senses System Harderian gland Adenoma | | | | | | | | | | | | | | | | | | | | | | | | | |
| Urinary System | | | | | | | | | | | | | | | | | | | | | | | | | |
| | + | + | + | + | + | + | + | + | + | + | + | + | + | + | + | + | + | + | + | + | + | + | + | + | + |
| Kidney | | | | | | | | | | | | | | | | | | | | | | | | | |
| Kidney Histiocytic sarcoma Urinary bladder | | | | | | | | | | | | | | | | | | X | | | | | | | |

TABLE D2 Individual Animal Tumor Pathology of Female Mice in the 2-Year Inhalation Study of Cobalt Sulfate Heptahydrate: $3.0~\text{mg/m}^3$

| J.U mg/m | | | | | | | | | | | | | | | | | | | | | | | | | | |
|--|-------------|-------------|-------------|-------------|-------------|-------------|-------------|-------------|-------------|-------------|-------------|-------------|-------------|-------------|-------------|-------------|-------------|-------------|-------------|-------------|-------------|-------------|-------------|-------------|-------------|-----------------------------|
| Number of Days on Study | 7 3 5 | 7 3 6 | |
| Carcass ID Number | 7 0 6 | 7 0 9 | 7 1 5 | 7 1 9 | 7 2 1 | 7 3 2 | 7 3 5 | 7 3 6 | 7 3 7 | 7 5 0 | 7 0 1 | 7 0 5 | 1 | 7 1 6 | 7 2 4 | 7 2 5 | 7 2 8 | 7 2 9 | 7 3 4 | 7 3 9 | 7 4 1 | 7 4 4 | 7 4 5 | | 7 4 8 | Total Tissues/ Tumors |
| Hematopoietic System Bone marrow Histiocytic sarcoma | + | + | + | + | + | + | + | + | + | + | + | + | + | + | + | + | + | + | + | + | + | + | + | + | + | 50 2 |
| Lymph node Lymph node, bronchial Histiocytic sarcoma | + | + | + | + | + | + | + | + | + | + | + | + | + | + | + | + | + | + | + | + | + | + | + M | + | + | 4 35 1 |
| Lymph node, mandibular Histiocytic sarcoma | + | M | M | + | + | + | + | + | | | | | | M | | | + | + | + | | M | | + | + | + | 36 1 |
| Lymph node, mesenteric Histiocytic sarcoma Lymph node, mediastinal Alveolar/bronchiolar carcinoma, metastatic, lung | + | + M | + M | + M | + M | + | + | + | + M | | | | | M M | | | | | | | | | + | + | + | 44 1 34 1 |
| Histiocytic sarcoma Spleen Histiocytic sarcoma Thymus | + | + | + | + | + | + | + | + | + | + | + | + | + | + | + | + | + | + | + | + | + | + | + | + | + M | 1 49 1 41 |
| Integumentary System Mammary gland Adenoma | + | + | + | + | + | + | + | + | + | + | + | + | + | + | + | + | + | + | + | + | + | + X | + | + | + | 50 |
| Carcinoma Skin Histiocytic sarcoma | + | + | + | + | + | + | + | + | + | + | + | + | + | + | + | + | + | + | + | + | + | + | + | + | + | 1 50 1 |
| Musculoskeletal System Bone Skeletal muscle Sarcoma | + | + | + | + | + | + | + | + | + | + | + | + | + + X | + | + | + | + | + | + | + | + | + | + | + | + | 50 1 1 |
| Nervous System Brain Spinal cord | + | + | + | + | + | + | + | + | + | + | + | + | + | + | + | + | + | + | + | + | + | + | + | + | + | 50 1 |
| Respiratory System Larynx Lung Alveolar/bronchiolar adenoma | + + X | + + X | +++ | + | + | + | + | + | + | + | + + X | + | + | + | + + X | + | + | + + X | + | + + | + + X | + | + + X | + | + | 50 50 8 |
| Alveolar/bronchiolar adenoma, multiple Alveolar/bronchiolar carcinoma Hepatocellular carcinoma, metastatic, liver Histiocytic sarcoma | X | | | | | | X | | X | | | | | | | | | | | X | | | | | | 2 9 2 1 |
| Nose Trachea | + | + | + | + | + | + | + | + | + | + | + | + | + | + | + | + | + | + | + | + | + | + | + | + | + | 48 49 |
| Special Senses System Harderian gland Adenoma | | | | | | | | | | | | | | | + X | | | | | | | | | | | 1 1 |
| Urinary System Kidney Histiocytic sarcoma | + | + | + | + | + | + | + | + | + | + | + | + | + | + | + | + | + | + | + | + | + | + | + | + | + | 50 1 |

TABLE D2 Individual Animal Tumor Pathology of Female Mice in the 2-Year Inhalation Study of Cobalt Sulfate Heptahydrate: $3.0\ mg/m^3$

| Number of Days on Study | - | 4 2 9 | 4 4 3 | 4 6 2 | 8 | | 3 | 0 | 0 | 1 | 3 | 6 | 7 | 8 | 8 | 9 | | 7 1 2 | 7 1 7 | 7 1 9 | | 7 3 2 | 7 3 4 | 7 3 4 | 7 3 4 | |
|---|-------------|-------------|-------------|-------------|---|---|---|---|--------|---|--------|--------|---|---|---|---|--------|-------------|-------------|-------------|--------|-------------|-------------|-------------|-------------|--|
| Carcass ID Number | 7 0 7 | 7 3 1 | 1 | 7 2 0 | 2 | 2 | 0 | 0 | 2 | 4 | 4 | 4 | 3 | 0 | 1 | 1 | 0 | 1 | 4 | 2 | 4 | 1 | 7 1 4 | 7 3 0 | • | |
| Systemic Lesions Multiple organs Histiocytic sarcoma Lymphoma malignant | + X | + | + | + | + | + | + | + | + X | + | + X | + X | + | + | + | + | + X | + X | + | + | + X | + | + | + | + | |

Table D2 Individual Animal Tumor Pathology of Female Mice in the 2-Year Inhalation Study of Cobalt Sulfate Heptahydrate: $3.0\ mg/m^3$

| Number of Days on Study | - | 3 | 7 3 5 | - | 3 | 7 3 5 | 3 | 3 | 3 | 3 | 3 | 3 | 3 | 3 | 3 | 3 | 3 | 3 | 3 | 3 | • | • | • | • | 3 | |
|---|---|-------------|-------------|-------------|-------------|-------------|-------------|-------------|-------------|-------------|---|---|---|---|---|---|---|---|---|---|-------------|-------------|-------------|-------------|-------------|-----------------------------|
| Carcass ID Number | - | 7 0 9 | 7 1 5 | 7 1 9 | 7 2 1 | 7 3 2 | 7 3 5 | 7 3 6 | 7 3 7 | 7 5 0 | • | 0 | | 1 | 2 | 2 | 2 | | | | 7 4 1 | 7 4 4 | 7 4 5 | 7 4 7 | 7 4 8 | Total Tissues/ Tumors |
| Systemic Lesions Multiple organs Histiocytic sarcoma Lymphoma malignant | + | + | + | + | + | + | + | + | + | + | + | + | + | + | + | + | + | + | + | + | + | + | + X | + | + | 50 3 5 |

TABLE D3
Statistical Analysis of Primary Neoplasms in Female Mice in the 2-Year Inhalation Study of Cobalt Sulfate Heptahydrate

| | Chamber Control | 0.3 mg/m ³ | 1.0 mg/m ³ | 3.0 mg/m ³ |
|---|------------------------|-----------------------|-----------------------|-----------------------|
| Liver: Hemangiosarcoma | | | | |
| Overall rate ^a | 1/50 (2%) | 0/50 (0%) | 3/50 (6%) | 0/49 (0%) |
| Adjusted rate ^b | 2.9% | 0.0% | 7.3% | 0.0% |
| Ferminal rate ^C | 1/34 (3%) | 0/37 (0%) | 1/32 (3%) | 0/28 (0%) |
| First incidencę (days) | 734 (T) | e | 524 | = |
| Life table test ^a | P=0.499N | P=0.483N | P=0.298 | P=0.539N |
| Logistic regression test, ^d | P=0.431N | P=0.483N | P=0.318 | P=0.539N |
| Cochran-Armitage test ^a | P=0.455N | | | |
| Fisher exact test ⁸ | | P=0.500N | P=0.309 | P=0.505N |
| Liver: Hepatocellular Adenoma | | | | |
| Overall rate | 8/50 (16%) | 10/50 (20%) | 13/50 (26%) | 12/49 (24%) |
| Adjusted rate | 22.9% | 25.0% | 34.0% | 35.3% |
| Terminal rate | 7/34 (21%) | 8/37 (22%) | 8/32 (25%) | 8/28 (29%) |
| First incidence (days) | 713 | 593 | 622 | 539 |
| ife table test | P=0.103 | P=0.480 | P=0.150 | P=0.128 |
| Logistic regression test | P=0.174 | P=0.466 | P=0.152 | P=0.180 |
| Cochran-Armitage test | P=0.221 | | | |
| Fisher exact test | | P=0.398 | P=0.163 | P=0.212 |
| Liver: Hepatocellular Carcinoma | | | | |
| Overall rate | 12/50 (24%) | 9/50 (18%) | 16/50 (32%) | 4/49 (8%) |
| Adjusted rate | 31.7% | 22.7% | 40.5% | 11.8% |
| Terminal rate | 9/34 (26%) | 7/37 (19%) | 9/32 (28%) | 1/28 (4%) |
| First incidence (days) | 609 | 666 | 640 | 667 |
| Life table test | P=0.094N | P=0.240N | P=0.235 | P=0.063N |
| Logistic regression test | P=0.051N | P=0.258N | P=0.238 | P=0.037N |
| Cochran-Armitage test | P=0.036N | D 0 04031 | D 0.050 | D 0 000M |
| Fisher exact test | | P=0.312N | P=0.252 | P=0.030N |
| Liver: Hepatocellular Adenoma or Carcinoma | 10/70 (000) | 40 (70 (000)) | 0.1/20 (100() | 40/40 (000) |
| Overall rate | 18/50 (36%) | 18/50 (36%) | 24/50 (48%) | 16/49 (33%) |
| Adjusted rate | 48.1% | 43.3% | 56.7% | 43.8% |
| Cerminal rate | 15/34 (44%) | 14/37 (38%) | 14/32 (44%) | 9/28 (32%) |
| First incidence (days) | 609 D-0 444 | 593 | 622 D=0.145 | 539 D-0 530 |
| ife table test | P=0.444 P=0.474N | P=0.451N P=0.488N | P=0.145 P=0.137 | P=0.530 P=0.506N |
| Logistic regression test Cochran-Armitage test | P=0.374N | I -0.4001V | 1-0.137 | F =0.3001V |
| Fisher exact test | r=0.374N | P=0.582N | P=0.156 | P=0.445N |
| Lung: Alveolar/bronchiolar Adenoma | | | | |
| Overall rate | 3/50 (6%) | 6/50 (12%) | 9/50 (18%) | 10/50 (20%) |
| Adjusted rate | 8.8% | 15.0% | 25.2% | 32.8% |
| Cerminal rate | 3/34 (9%) | 4/37 (11%) | 6/32 (19%) | 8/28 (29%) |
| First incidence (days) | 734 (T) | 664 | 649 | 706 |
| Life table test | P=0.014 | P=0.297 | P=0.056 | P=0.016 |
| Logistic regression test | P=0.024 | P=0.287 | P=0.057 | P=0.024 |
| Cochran-Armitage test | P=0.045 | ***** | | |
| Fisher exact test | | P=0.243 | P=0.061 | P=0.036 |

TABLE D3
Statistical Analysis of Primary Neoplasms in Female Mice in the 2-Year Inhalation Study of Cobalt Sulfate Heptahydrate

| | Chamber Control | 0.3 mg/m ³ | 1.0 mg/m ³ | 3.0 mg/m ³ |
|---|------------------------|-----------------------|-----------------------|-----------------------|
| Lung: Alveolar/bronchiolar Carcinoma | | | | |
| Overall rate | 1/50 (2%) | 1/50 (2%) | 4/50 (8%) | 9/50 (18%) |
| Adjusted rate | 2.9% | 2.7% | 9.2% | 25.3% |
| Terminal rate | 1/34 (3%) | 1/37 (3%) | 1/32 (3%) | 4/28 (14%) |
| First incidence (days) | 734 (T) | 734 (T) | 495 | 536 |
| Life table test | P< 0.001 | P=0.743N | P=0.173 | P=0.007 |
| Logistic regression test | P< 0.001 | P=0.743N | P=0.201 | P=0.009 |
| Cochran-Armitage test | P< 0.001 | | | |
| Fisher exact test | | P=0.753N | P=0.181 | P=0.008 |
| Lung: Alveolar/bronchiolar Adenoma or Caro | inoma | | | |
| Overall rate | 4/50 (8%) | 7/50 (14%) | 13/50 (26%) | 18/50 (36%) |
| Adjusted rate | 11.8% | 17.5% | 32.6% | 50.2% |
| Terminal rate | 4/34 (12%) | 5/37 (14%) | 7/32 (22%) | 11/28 (39%) |
| First incidence (days) | 734 (T) | 664 | 495 | 536 |
| Life table test | P< 0.001 | P=0.322 | P=0.016 | P< 0.001 |
| Logistic regression test | P< 0.001 | P=0.318 | P=0.016 | P< 0.001 |
| Cochran-Armitage test | P< 0.001 | | | |
| Fisher exact test | | P=0.262 | P=0.016 | P< 0.001 |
| Ovary: Cystadenoma | | | | |
| Overall rate | 2/48 (4%) | 3/49 (6%) | 3/49 (6%) | 3/48 (6%) |
| Adjusted rate | 6.3% | 8.3% | 9.4% | 10.7% |
| Terminal rate | 2/32 (6%) | 3/36 (8%) | 3/32 (9%) | 3/28 (11%) |
| First incidence (days) | 734 (T) | 734 (T) | 734 (T) | 734 (T) |
| Life table test | P=0.390 | P=0.554 | P=0.500 | P=0.439 |
| Logistic regression test | P=0.390 | P=0.554 | P=0.500 | P=0.439 |
| Cochran-Armitage test | P=0.487 | | | |
| Fisher exact test | | P=0.510 | P=0.510 | P=0.500 |
| Ovary: Cystadenoma or Cystadenocarcinoma | | | | |
| Overall rate | 2/48 (4%) | 4/49 (8%) | 3/49 (6%) | 3/48 (6%) |
| Adjusted rate | 6.3% | 11.1% | 9.4% | 10.7% |
| Terminal rate | 2/32 (6%) | 4/36 (11%) | 3/32 (9%) | 3/28 (11%) |
| First incidence (days) | 734 (T) | 734 (T) | 734 (T) | 734 (T) |
| Life table test | P=0.390 | P=0.395 | P=0.500 | P=0.439 |
| Logistic regression test | P=0.390 | P=0.395 | P=0.500 | P=0.439 |
| Cochran-Armitage test Fisher exact test | P=0.487 | P=0.349 | P=0.510 | P=0.500 |
| | | | | |
| Pituitary Gland (Pars Distalis): Adenoma Overall rate | 11/48 (23%) | 8/47 (17%) | 7/47 (15%) | 8/48 (17%) |
| Adjusted rate | 30.0% | 22.2% | 20.7% | 24.7% |
| Terminal rate | 8/33 (24%) | 8/36 (22%) | 5/30 (17%) | 5/28 (18%) |
| First incidence (days) | 596 | 734 (T) | 659 | 675 |
| Life table test | P=0.538N | P=0.236N | P=0.271N | P=0.426N |
| Logistic regression test | P=0.430N | P=0.255N | P=0.248N | P=0.343N |
| Cochran-Armitage test | P=0.355N | | | |
| Fisher exact test | | P=0.323N | P=0.231N | P=0.305N |

TABLE D3
Statistical Analysis of Primary Neoplasms in Female Mice in the 2-Year Inhalation Study of Cobalt Sulfate Heptahydrate

| | Chamber Control | 0.3 mg/m ³ | 1.0 mg/m ³ | 3.0 mg/m ³ |
|---|------------------------|-----------------------|-----------------------|-----------------------|
| Skin (Subcutaneous Tissue): Sarcoma | | | | |
| Overall rate | 6/50 (12%) | 2/50 (4%) | 0/50 (0%) | 0/50 (0%) |
| Adjusted rate | 16.0% | 4.3% | 0.0% | 0.0% |
| Terminal rate | 4/34 (12%) | 0/37 (0%) | 0/32 (0%) | 0/28 (0%) |
| First incidence (days) | 225 | 593 | _ | _ |
| Life table test | P=0.022N | P=0.116N | P=0.022N | P=0.029N |
| Logistic regression test | P=0.012N | P=0.210N | P=0.014N | P=0.014N |
| Cochran-Armitage test | P=0.015N | | | |
| Fisher exact test | | P=0.134N | P=0.013N | P=0.013N |
| Гhyroid Gland (Follicular Cell): Adenoma | | | | |
| Overall rate | 3/50 (6%) | 0/49 (0%) | 0/49 (0%) | 5/49 (10%) |
| Adjusted rate | 8.0% | 0.0% | 0.0% | 16.7% |
| Terminal rate | 2/34 (6%) | 0/36 (0%) | 0/32 (0%) | 4/28 (14%) |
| First incidence (days) | 619 | _ | _ | 686 |
| Life table test | P=0.026 | P=0.113N | P=0.130N | P=0.274 |
| Logistic regression test | P=0.038 | P=0.126N | P=0.125N | P=0.323 |
| Cochran-Armitage test | P=0.046 | | | |
| Fisher exact test | | P=0.125N | P=0.125N | P=0.346 |
| Thyroid Gland (Follicular Cell): Adenoma or G | Carcinoma | | | |
| Overall rate | 4/50 (8%) | 0/49 (0%) | 2/49 (4%) | 5/49 (10%) |
| Adjusted rate | 10.6% | 0.0% | 6.3% | 16.7% |
| Terminal rate | 2/34 (6%) | 0/36 (0%) | 2/32 (6%) | 4/28 (14%) |
| First incidence (days) | 619 | _ | 734 (T) | 686 |
| Life table test | P=0.081 | P=0.056N | P=0.360N | P=0.407 |
| Logistic regression test | P=0.108 | P=0.065N | P=0.351N | P=0.462 |
| Cochran-Armitage test | P=0.130 | D 0 001N | D 0.040NI | D 0 40% |
| Fisher exact test | | P=0.061N | P=0.349N | P=0.487 |
| All Organs: Hemangiosarcoma | 4 (70 (00)) | 0/70 (40) | 1/20 (00) | 0 (70 (00)) |
| Overall rate | 1/50 (2%) | 2/50 (4%) | 4/50 (8%) | 0/50 (0%) |
| Adjusted rate | 2.9% | 4.8% | 10.3% | 0.0% |
| Terminal rate | 1/34 (3%) | 1/37 (3%) | 2/32 (6%) | 0/28 (0%) |
| First incidence (days) | 734 (T) | 652 D=0.526 | 524 D=0 172 | — D—0 £20M |
| Life table test | P=0.321N | P=0.536 | P=0.173 | P=0.539N |
| Logistic regression test | P=0.250N | P=0.505 | P=0.184 | P=0.539N |
| Cochran-Armitage test Fisher exact test | P=0.263N | P=0.500 | P=0.181 | P=0.500N |
| TISHEL ENGCLIES | | 1 —0.300 | 1-0.101 | 1 —0.30011 |
| All Organs: Hemangioma or Hemangiosarcom | | 0/50 (00/) | 0/50 (100/) | 1/50 (00/) |
| Overall rate | 1/50 (2%) | 3/50 (6%) | 6/50 (12%) | 1/50 (2%) |
| Adjusted rate | 2.9% | 7.5% | 15.8% | 3.6% |
| Terminal rate | 1/34 (3%) | 2/37 (5%) | 3/32 (9%) | 1/28 (4%) |
| First incidence (days) | 734 (T) P=0.499N | 652 P=0.342 | 524 P=0.057 | 734 (T) P=0.718 |
| Life table test Logistic regression test | P=0.499N P=0.406N | P=0.342 P=0.319 | P=0.057 P=0.059 | P=0.718 P=0.718 |
| Logistic regression test Cochran-Armitage test | P=0.400N P=0.403N | r-0.319 | r —0.009 | r — U. 110 |
| Cochian-Arintage test Fisher exact test | 1 -0.40311 | P=0.309 | P=0.056 | P=0.753N |
| I ISHCI CARCI IESI | | 1 -0.303 | 1 -0.030 | 1 —0.7331N |

TABLE D3
Statistical Analysis of Primary Neoplasms in Female Mice in the 2-Year Inhalation Study of Cobalt Sulfate Heptahydrate

| | Chamber Control | 0.3 mg/m ³ | 1.0 mg/m ³ | 3.0 mg/m ³ |
|---------------------------------|------------------------|-----------------------|-----------------------|-----------------------|
| All Organs: Histiocytic Sarcoma | | | | |
| Overall rate | 3/50 (6%) | 2/50 (4%) | 0/50 (0%) | 3/50 (6%) |
| Adjusted rate | 7.7% | 4.8% | 0.0% | 7.9% |
| Terminal rate | 0/34 (0%) | 1/37 (3%) | 0/32 (0%) | 0/28 (0%) |
| First incidence (days) | 656 | 649 | _ | 639 |
| Life table test | P=0.456 | P=0.452N | P=0.126N | P=0.644 |
| Logistic regression test | P=0.496 | P=0.396N | P=0.118N | P=0.644N |
| Cochran-Armitage test | P=0.500 | | | |
| Fisher exact test | | P=0.500N | P=0.121N | P=0.661N |
| All Organs: Malignant Lymphoma | | | | |
| Overall rate | 4/50 (8%) | 7/50 (14%) | 7/50 (14%) | 5/50 (10%) |
| Adjusted rate | 10.8% | 16.8% | 19.8% | 13.4% |
| Terminal rate | 3/34 (9%) | 3/37 (8%) | 5/32 (16%) | 1/28 (4%) |
| First incidence (days) | 583 | 666 | 649 | 356 |
| Life table test | P=0.492 | P=0.327 | P=0.240 | P=0.429 |
| Logistic regression test | P=0.524N | P=0.267 | P=0.255 | P=0.527 |
| Cochran-Armitage test | P=0.528N | | | |
| Fisher exact test | | P=0.262 | P=0.262 | P=0.500 |
| All Organs: Benign Neoplasms | | | | |
| Overall rate | 25/50 (50%) | 32/50 (64%) | 27/50 (54%) | 27/50 (54%) |
| Adjusted rate | 65.5% | 76.0% | 68.9% | 72.1% |
| Terminal rate | 21/34 (62%) | 27/37 (73%) | 20/32 (63%) | 18/28 (64%) |
| First incidence (days) | 596 | 593 | 622 | 539 |
| Life table test | P=0.185 | P=0.242 | P=0.336 | P=0.163 |
| Logistic regression test | P=0.408 | P=0.220 | P=0.390 | P=0.305 |
| Cochran-Armitage test | P=0.465N | | | |
| Fisher exact test | | P=0.113 | P=0.421 | P=0.421 |
| All Organs: Malignant Neoplasms | | | | |
| Overall rate | 27/50 (54%) | 22/50 (44%) | 31/50 (62%) | 21/50 (42%) |
| Adjusted rate | 58.5% | 47.6% | 68.3% | 49.5% |
| Terminal rate | 15/34 (44%) | 13/37 (35%) | 18/32 (56%) | 7/28 (25%) |
| First incidence (days) | 225 | 593 | 495 | 356 |
| Life table test | P=0.530N | P=0.154N | P=0.268 | P=0.368N |
| Logistic regression test | P=0.187N | P=0.266N | P=0.276 | P=0.147N |
| Cochran-Armitage test | P=0.199N | | | |
| Fisher exact test | | P=0.212N | P=0.272 | P=0.158N |

TABLE D3
Statistical Analysis of Primary Neoplasms in Female Mice in the 2-Year Inhalation Study of Cobalt Sulfate Heptahydrate

| | Chamber Control | 0.3 mg/m ³ | 1.0 mg/m ³ | 3.0 mg/m ³ |
|---|-----------------|-----------------------|-----------------------|-----------------------|
| All Organs: Benign or Malignant Neoplasms | | | | |
| Overall rate | 42/50 (84%) | 41/50 (82%) | 43/50 (86%) | 39/50 (78%) |
| Adjusted rate | 89.3% | 87.2% | 91.4% | 84.8% |
| Terminal rate | 29/34 (85%) | 31/37 (84%) | 28/32 (88%) | 21/28 (75%) |
| First incidence (days) | 225 | 593 | 495 | 356 |
| Life table test | P=0.213 | P=0.255N | P=0.387 | P=0.395 |
| Logistic regression test | P=0.366N | P=0.422N | P=0.459 | P=0.353N |
| Cochran-Armitage test | P=0.258N | | | |
| Fisher exact test | | P=0.500N | P=0.500 | P=0.306N |

(T)Terminal sacrifice

Kaplan-Meier estimated neoplasm incidence at the end of the study after adjustment for intercurrent mortality

e Not applicable; no neoplasms in animal group

Number of neoplasm-bearing animals/number of animals examined. Denominator is number of animals examined microscopically for liver, lung, ovary, pituitary gland, and thyroid gland; for other tissues, denominator is number of animals necropsied.

Observed incidence at terminal kill

d Beneath the chamber control incidence are the P values associated with the trend test. Beneath the exposed group incidence are the P values corresponding to pairwise comparisons between the chamber controls and that exposed group. The life table test regards neoplasms in animals dying prior to terminal kill as being (directly or indirectly) the cause of death. The logistic regression test regards these lesions as nonfatal. The Cochran-Armitage and Fisher exact tests compare directly the overall incidence rates. For all tests, a negative trend or a lower incidence in an exposure group is indicated by N.

TABLE D4a Historical Incidence of Alveolar/bronchiolar Neoplasms in Chamber Control Female B6C3F₁ Mice^a

| Study | Adenoma | Carcinoma | Adenoma or Carcinoma | |
|--|-------------------------|---------------|----------------------|--|
| Historical Incidence at Battelle Paci | fic Northwest Laborator | ries | | |
| 1,3-Butadiene | 4/50 | 0/50 | 4/50 | |
| Acetonitrile | 7/49 | 1/49 | 8/49 | |
| Allyl Glycidyl Ether | 0/50 | 0/50 | 0/50 | |
| 2-Chloroacetophenone | 4/50 | 3/50 | 6/50 | |
| l-Epinephrine Hydrochloride | 3/50 | 2/50 | 5/50 | |
| Chloroethane | 2/49 | 3/49 | 5/49 | |
| Hexachlorocyclopentadiene | 4/48 | 3/48 | 7/48 | |
| o-Chlorobenzalmalononitrile (CS2) Ozone | 4/50 4/50 | 1/50 2/50 | 5/50 6/50 | |
| Overall Historical Incidence | | | | |
| Total | 61/939 (6.5%) | 38/939 (4.1%) | 97/939 (10.3%) | |
| Standard deviation | 3.2% | 3.2% | 3.7% | |
| Range | 0%-14% | 0%-12% | 0%-16% | |

^a Data as of 12 May 1995

TABLE D4b Historical Incidence of Hemangiosarcoma of the Liver in Chamber Control Female $B6C3F_1$ Mice^a

| Study | Incidence in Controls | |
|---|--|--|
| Historical Incidence at Battelle Pacific Northy | vest Laboratories | |
| 1,3-Butadiene Acetonitrile Allyl Glycidyl Ether 2-Chloroacetophenone <i>I</i> -Epinephrine Hydrochloride Chloroethane Hexachlorocyclopentadiene <i>o</i> -Chlorobenzalmalononitrile (CS2) Ozone | 1/49 0/49 0/50 0/50 1/50 0/49 0/49 0/50 | |
| Overall Historical Incidence | | |
| Total Standard deviation Range | 5/937 (0.5%) 1.0% 0%-3% | |

^a Data as of 12 May 1995

TABLE D5
Summary of the Incidence of Nonneoplastic Lesions in Female Mice in the 2-Year Inhalation Study of Cobalt Sulfate Heptahydrate^a

| | Chamber Con | trol 0.3 | B mg/m³ | 1.0 | mg/m³ | 3.0 | mg/m³ |
|--------------------------------------|-------------|----------|---------|------|-------------|------|--------------|
| Disposition Summary | | | | | | | |
| Animals initially in study | 50 | | 50 | | 50 | | 50 |
| Early deaths | | | | | | | |
| Moribund | 11 | | 10 | | 13 | | 16 |
| Natural deaths | 5 | | 3 | | 5 | | 6 |
| Survivors | 0.4 | | 07 | | 0.0 | | 00 |
| Terminal sacrifice | 34 | | 37 | | 32 | | 28 |
| Animals examined microscopically | 50 | | 50 | | 50 | | 50 |
| Alimentary System | | | | | | | |
| Intestine large, cecum | (49) | (49) | | (48) | | (47) | |
| Inflammation | | | | | (2%) | | |
| Intestine small, ileum | (48) | (48) | | (47) | (00/) | (45) | |
| Peyer's patch, hyperplasia, lymphoid | (# o) | (=0) | | 1 | (2%) | (10) | |
| Liver | (50) | (50) | (00/) | (50) | | (49) | |
| Basophilic focus | 0 (40/) | | (2%) | | (00/) | | (00/) |
| Clear cell focus | 2 (4%) | 1 | (2%) | 1 | (2%) | 1 | (2%) |
| Clear cell focus, multiple | | | | 1 | (2%) | | (2%) (2%) |
| Cyst Eosinophilic focus | 9 (18%) | 7 | (149/) | | (16%) | | (18%) |
| Eosinophilic focus, multiple | 9 (10%) | , | (14%) | 0 | (10%) | | (2%) |
| Hematopoietic cell proliferation | | 1 | (2%) | | | | (2%) |
| Hemorrhage | | | (2%) | | | 1 | (2/0) |
| Infiltration cellular, lymphocyte | 3 (6%) | | (4%) | 1 | (2%) | 1 | (2%) |
| Infiltration cellular, mixed cell | 3 (0/0) | | (2%) | 1 | (2/0) | 1 | (2/0) |
| Inflammation, chronic | 6 (12%) | | (2%) | 1 | (2%) | 9 | (4%) |
| Karyomegaly | 4 (8%) | | (4%) | 1 | (270) | | (2%) |
| Mineralization | 1 (070) | ~ | (170) | 1 | (2%) | | (270) |
| Necrosis | 1 (2%) | | | 1 | (270) | | |
| Necrosis, focal | 3 (6%) | 1 | (2%) | 2 | (4%) | 2 | (4%) |
| Regeneration | 1 (2%) | • | (270) | ~ | (170) | ~ | (170) |
| Thrombosis | 1 (270) | | | | | 1 | (2%) |
| Vacuolization cytoplasmic | | 1 | (2%) | | | 1 | (270) |
| Vacuolization cytoplasmic, diffuse | | • | (270) | 1 | (2%) | 1 | (2%) |
| Oval cell, hyperplasia | 2 (4%) | 1 | (2%) | - | · · · · · · | - | |
| Serosa, fibrosis | _ (1/0) | - | · · -/ | | | 1 | (2%) |
| Mesentery | (10) | (12) | | (8) | | (7) | |
| Angiectasis | 1 (10%) | | | (-) | | (*) | |
| Hemorrhage | , , , , | | | | | 1 | (14%) |
| Infiltration cellular, lymphocyte | | 1 | (8%) | | | | • |
| Inflammation, chronic | | | (8%) | | | | |
| Fat, necrosis | 7 (70%) | 8 | (67%) | | (88%) | 5 | (71%) |
| Pancreas | (50) | (50) | | (49) | | (49) | |
| Infiltration cellular, lymphocyte | | | | 1 | (2%) | | |
| Inflammation, chronic | 1 (2%) | | (2%) | | | | |
| Acinus, atrophy | 1 (2%) | | (4%) | | | 3 | (6%) |
| Duct, cyst | 1 (2%) | | (4%) | | (2%) | | |
| Stomach, forestomach | (50) | (50) | | (49) | | (50) | |
| Cyst | | | (2%) | | (00.1) | | (00.4) |
| Hyperplasia, squamous | 1 (2%) | | (6%) | 1 | (2%) | 3 | (6%) |
| Inflammation | | 2 | (4%) | | | | |

^a Number of animals examined microscopically at the site and the number of animals with lesion

TABLE D5
Summary of the Incidence of Nonneoplastic Lesions in Female Mice in the 2-Year Inhalation Study of Cobalt Sulfate Heptahydrate

| | Chamber Control | 0.3 mg/m ³ | 1.0 mg/m ³ | 3.0 mg/m ³ |
|---|------------------------|-----------------------|-----------------------|-----------------------|
| Cardiovascular System | | | | |
| Heart | (50) | (50) | (50) | (50) |
| Mineralization | 1 (2%) | | 1 (00/) | |
| Artery, inflammation, chronic | 1 (2%) | | 1 (2%) | 1 (00/) |
| Epicardium, fibrosis | | | | 1 (2%) |
| Endocrine System | | | | |
| Adrenal cortex | (50) | (50) | (49) | (50) |
| Accessory adrenal cortical nodule | | | | 1 (2%) |
| Angiectasis | 1 (2%) | | | |
| Cyst, focal | | | 1 (2%) | |
| Degeneration, cystic, focal | . (00.1) | 1 (2%) | | 4 (00:) |
| Inflammation | 1 (2%) | | 4 (22.1) | 1 (2%) |
| Vacuolization cytoplasmic | | | 1 (2%) | 1 (2%) |
| Capsule, hyperplasia | (49) | (47) | 1 (2%) | (40) |
| Pituitary gland Angiectasis | (48) | (47) | (47) | (48) |
| | 2 (4%) | 5 (11%) | 1 (2%) | 2 (4%) |
| Pars distalis, angiectasis Pars distalis, hyperplasia | 1 (2%) 12 (25%) | 1 (2%) | 7 (15%) | 6 (13%) |
| rais distans, nyperpiasia Fhyroid gland | (50) | (49) | (49) | (49) |
| Cyst | (30) | (43) | 1 (2%) | (43) |
| Infiltration cellular, lymphocyte | | | 1 (2%) | |
| Inflammation | | | 1 (270) | 1 (2%) |
| Follicular cell, hyperplasia | 20 (40%) | 17 (35%) | 14 (29%) | 19 (39%) |
| General Body System None | | | | |
| Genital System | | | | |
| Clitoral gland | (41) | (40) | (43) | (40) |
| Cyst | 1 (2%) | (10) | (10) | (40) |
| Inflammation | 1 (2%) | 1 (3%) | | |
| Ovary | (48) | (49) | (49) | (48) |
| Angiectasis | 1 (2%) | 1 (2%) | 1 (2%) | (20) |
| Atrophy | ζ=- = / | (= / | 2 (4%) | |
| Cyst | 9 (19%) | 12 (24%) | 16 (33%) | 15 (31%) |
| Thrombosis | ` , | 1 (2%) | ` , | , , |
| Bilateral, cyst | | • • | 1 (2%) | |
| Jterus | (50) | (50) | (49) | (49) |
| Angiectasis | 1 (2%) | 1 (2%) | 1 (2%) | |
| Hydrometra | | 3 (6%) | 3 (6%) | 2 (4%) |
| Hyperplasia, cystic | 37 (74%) | 41 (82%) | 38 (78%) | 37 (76%) |
| Inflammation | | | | 2 (4%) |
| - | | 1 (90/) | | |
| Inflammation, suppurative | 4 (22.1) | 1 (2%) | 4 (22.1) | . (22.1) |
| Inflammation, suppurative Thrombosis Cervix, hemorrhage | 1 (2%) | 1 (2%) | 1 (2%) | 1 (2%) |

TABLE D5
Summary of the Incidence of Nonneoplastic Lesions in Female Mice in the 2-Year Inhalation Study of Cobalt Sulfate Heptahydrate

| | Chamber Control | 0.3 mg/m ³ | 1.0 mg/m ³ | 3.0 mg/m ³ |
|---|------------------------|-----------------------|-----------------------|-----------------------|
| Hematopoietic System | | | | |
| Bone marrow | (50) | (50) | (49) | (50) |
| Inflammation, chronic | | , , | 1 (2%) | |
| Lymph node | (3) | (6) | (3) | (4) |
| Hyperplasia, lymphoid | | 1 (17%) | | |
| Iliac, ectasia | | 4 (4 = 0.1) | 1 (33%) | |
| Renal, hyperplasia, lymphoid | (20) | 1 (17%) | (05) | (0.5) |
| Lymph node, bronchial | (30) | (34) | (27) | (35) |
| Hyperplasia, lymphoid | 1 (3%) | 2 (6%) | 2 (7%) | 3 (9%) |
| Infiltration cellular, histiocyte Lymph node, mandibular | (37) | (37) | (36) | 1 (3%) (36) |
| Hyperplasia, lymphoid | (37) | 1 (3%) | (30) | (30) |
| Lymph node, mesenteric | (46) | (45) | (46) | (44) |
| Hyperplasia, lymphoid | 1 (2%) | 5 (11%) | 2 (4%) | (11) |
| Infiltration cellular, histiocyte | 1 (2%) | 0 (1170) | 2 (170) | |
| Inflammation, chronic | 1 (2%) | | | |
| Necrosis | | 1 (2%) | | |
| Lymph node, mediastinal | (41) | (36) | (28) | (34) |
| Hemorrhage | | | | 1 (3%) |
| Hyperplasia, lymphoid | 3 (7%) | 5 (14%) | 1 (4%) | 3 (9%) |
| Spleen | (50) | (50) | (49) | (49) |
| Hematopoietic cell proliferation | 3 (6%) | 11 (22%) | 9 (18%) | 3 (6%) |
| Hyperplasia, lymphoid | 1 (2%) | 5 (10%) | 1 (2%) | 2 (4%) |
| Thymus | (41) | (44) | (41) | (41) |
| Hyperplasia, lymphoid Necrosis | 1 (2%) | 1 (2%) | 1 (2%) | |
| recrosis | | | 1 (2/0) | |
| Integumentary System | | | | |
| Mammary gland | (47) | (50) | (50) | (50) |
| Hyperplasia | 3 (6%) | 4 (8%) | 2 (4%) | (50) |
| Skin | (49) | (50) | (50) | (50) |
| Inflammation, chronic | | 1 (2%) | 1 (90/) | |
| Inflammation, suppurative Ulcer | | 1 (2%) | 1 (2%) 1 (2%) | 1 (2%) |
| Subcutaneous tissue, hemorrhage | | 1 (270) | 1 (2%) | 1 (2%) |
| Subcutaneous tissue, inflammation, chroni | c | 1 (2%) | 1 (2/0) | |
| Sussiantions assure, minimum action, on one | | 1 (270) | | |
| Musculoskeletal System | (50) | (50) | (50) | (50) |
| Bone | (50) | (50) | (50) | (50) |
| Fibrous osteodystrophy | 2 (4%) | 1 (2%) | 1 (2%) | 5 (10%) |
| Fracture Mayilla inflammation shronia | | | 1 (2%) | 1 (2%) |
| Maxilla, inflammation, chronic Skeletal muscle | | (1) | (2) | 1 (2%) (1) |
| Hemorrhage | | (1) | 1 (50%) | (1) |
| Hemorriage | | | 1 (3070) | |
| Nervous System | | | | |
| Brain | (50) | (50) | (50) | (50) |
| Hemorrhage | | | | 1 (2%) |
| Spinal cord | (1) | | | (1) |
| Degeneration | | | | 1 (100%) |

TABLE D5
Summary of the Incidence of Nonneoplastic Lesions in Female Mice in the 2-Year Inhalation Study of Cobalt Sulfate Heptahydrate

| • | Chambe | r Control | 0.3 | mg/m³ | 1.0 | mg/m³ | 3.0 | mg/m³ |
|--|--------|-----------|------|--------|-------|--------|------|--------|
| Respiratory System | | | | | | | | |
| Larynx | (50) | | (49) | | (47) | | (50) | |
| Inflammation, chronic | (, | | (-/ | | (' / | | | (2%) |
| Metaplasia, squamous | | | 45 | (92%) | 40 | (85%) | | (100%) |
| Lung | (50) | | (50) | , | (50) | ` ' | (50) | , , |
| Hemorrhage | | (4%) | | (2%) | () | | ` , | (8%) |
| Infiltration cellular, diffuse, histiocyte | | () | | () | | | | (8%) |
| Infiltration cellular, focal, histiocyte | 2 | (4%) | 5 | (10%) | 7 | (14%) | | (20%) |
| Inflammation, chronic | ~ | (170) | Ů | (1070) | | (2%) | | (2%) |
| Alveolar epithelium, hyperplasia | 2 | (4%) | 3 | (6%) | • | (270) | | (10%) |
| Bronchus, vacuolization cytoplasmic | ~ | (170) | | (12%) | 31 | (62%) | | (86%) |
| Capillary, thrombosis, diffuse | | | U | (12/0) | 01 | (0270) | | (2%) |
| Vose | (50) | | (50) | | (49) | | (48) | (270) |
| Hemorrhage | (30) | | (30) | | | (2%) | (40) | |
| Inflammation, chronic | | | | | 1 | (270) | 1 | (2%) |
| Inflammation, suppurative | | | 1 | (2%) | 5 | (10%) | | (8%) |
| | | | | (4%) | | (24%) | | (96%) |
| Olfactory epithelium, atrophy | 0 | (6%) | | | | | | (4%) |
| Olfactory epithelium, degeneration, hyaline | 3 | (0%) | 1 | (2%) | ۷ | (4%) | | |
| Olfactory epithelium, hyperplasia | | | 1 | (00/) | 1 | (00/) | 30 | (63%) |
| Olfactory epithelium, metaplasia | 0.0 | (400/) | | (2%) | | (2%) | | (000() |
| Respiratory epithelium, degeneration, hyalin | | (40%) | 16 | (32%) | 14 | (29%) | | (23%) |
| Respiratory epithelium, metaplasia, squamou | IS | | | | | | 4 | (8%) |
| Special Senses System | | | | | | | | |
| Eye | (1) | | | | | | | |
| Degeneration | | (100%) | | | | | | |
| 2 ogenerativn | | (10070) | | | | | | |
| Jrinary System | | | | | | | | |
| Kidney | (50) | | (50) | | (50) | | (50) | |
| Cyst | 1 | (2%) | | | | | | (4%) |
| Infarct | | | | | | | | (2%) |
| Infiltration cellular, mixed cell | 3 | (6%) | | (2%) | | (2%) | 3 | (6%) |
| Inflammation, chronic | | | | (2%) | | (2%) | | |
| Metaplasia, osseous | | | 1 | (2%) | 1 | (2%) | | |
| Mineralization | | | | | | | 1 | (2%) |
| Nephropathy | 5 | (10%) | 6 | (12%) | 7 | (14%) | 3 | (6%) |
| | | | | | | | 1 | (2%) |
| Pigmentation, hemosiderin | | | | | | | | |
| | (48) | | (47) | | (45) | | (46) | (2,0) |

APPENDIX E GENETIC TOXICOLOGY

| SALMONELI | A MUTAGENICITY TEST PROTOCOL | 210 |
|-----------|---|-----|
| RESULTS | | 210 |
| TABLE E1 | Mutagenicity of Cobalt Sulfate Heptahydrate in Salmonella typhimurium | 211 |

GENETIC TOXICOLOGY

SALMONELLA MUTAGENICITY TEST PROTOCOL

Testing was performed as reported by Zeiger *et al.* (1992). Cobalt sulfate heptahydrate was sent to the laboratory as a coded aliquot from Radian Corporation (Austin, TX). It was incubated with the *Salmonella typhimurium* tester strains (TA98, TA100, and TA1535) either in buffer or S9 mix (metabolic activation enzymes and cofactors from Aroclor 1254-induced male Sprague-Dawley rat or Syrian hamster liver) for 20 minutes at 37° C. Top agar supplemented with L-histidine and d-biotin was added, and the contents of the tubes were mixed and poured onto the surfaces of minimal glucose agar plates. Histidine-independent mutant colonies arising on these plates were counted following incubation for 2 days at 37° C.

Each trial consisted of triplicate plates of concurrent positive and negative controls and of five doses of cobalt sulfate heptahydrate. The high dose was limited by experimental design to $10,000~\mu g/plate$. All positive assays were repeated under the conditions that elicited the positive response.

In this assay, a positive response is defined as a reproducible, dose-related increase in histidine-independent (revertant) colonies in any one strain/activation combination. An equivocal response is defined as an increase in revertants that is not dose related, not reproducible, or not of sufficient magnitude to support a determination of mutagenicity. A negative response is obtained when no increase in revertant colonies is observed following chemical treatment. There is no minimum percentage or fold increase required for a chemical to be judged positive or weakly positive.

RESULTS

Cobalt sulfate heptahydrate (3 to 10,000 μ g/mL) was mutagenic in *S. typhimurium* strain TA100 in the absence of S9 metabolic activation, and with 5% hamster or rat liver S9; no mutagenicity was detected in strain TA98 or TA1535, with or without S9 (Zeiger *et al.*, 1992; Table E1).

TABLE E1
Mutagenicity of Cobalt Sulfate Heptahydrate in Salmonella typhimurium^a

| | | | | Revertants/ | 'plate ^b | | |
|-------------|-----------------|--|----------------------------------|-----------------|-----------------------------|------------------|--|
| Strain | Dose | S9 | | | + hamster S9 | | |
| | (µg/plate) | Trial 1 | Trial 2 | Trial 3 | 5% | 5% | |
| TA100 | 0 | 102 ± 6.4 | 113 ± 6.8 | $107~\pm~8.5$ | 117 ± 9.6 | 98 ± 6.4 | |
| | 3 | | 140 47 | 104 0.0 | | 119 ± 11.9 | |
| | 10 | | 143 ± 4.7 | 134 ± 6.8 | 110 50 | 137 ± 13.7 | |
| | 33 | 001 . 17 0 | 155 ± 1.7 | 160 ± 10.2 | 118 ± 5.6 | 162 ± 8.4 | |
| | 100 | 201 ± 15.3 | 152 ± 7.9 | 163 ± 2.2 | 175 ± 1.5 | 176 ± 14.8 | |
| | 333 | 217 ± 7.0 | 208 ± 11.7 206 ± 17.6 | 204 ± 9.4 | 188 ± 6.2 | 163 ± 1.5 | |
| | 1,000 3,333 | 204 ± 14.7 126 ± 15.3 | 200 ± 17.0 | 152 ± 9.0 | 187 ± 6.1 176 ± 7.3 | | |
| | 10,000 | 120 ± 13.3 $101 \pm 10.3^{\circ}$ | | | 170 ± 7.3 | | |
| Trial sumi | mary | Positive | Weakly Positive | Weakly Positive | Weakly Positive | Weakly Positive | |
| Positive co | ontrol | 429 ± 7.8 | 312 ± 2.9 | 290 ± 20.1 | 922 ± 44.3 | 897 ± 57.6 | |
| | | | + hamster S9 | | + ra | at S9 | |
| | | 10% | 30% | 30% | 5% | 5% | |
| TA100 | 0 | $130~\pm~15.0$ | 139 ± 11.2 | $159 \pm \ 3.9$ | 116 ± 8.7 | 117 ± 10.6 | |
| (continued | , | 404 00 | | 400 47.0 | 110 100 | 133 ± 1.5 | |
| | 33 | 134 ± 9.8 | 104 0 0 | 168 ± 15.0 | 143 ± 12.2 | 164 ± 4.7 | |
| | 100 | 156 ± 2.8 | 194 ± 9.0 | 166 ± 0.7 | 176 ± 8.0 | 188 ± 7.5 | |
| | 333 | 187 ± 2.5 | 179 ± 6.0 | 193 ± 4.0 | 189 ± 15.9 | 201 ± 1.2 | |
| | 1,000 | 159 ± 5.0 | 176 ± 3.0 | 160 ± 14.0 | 168 ± 8.2 | 143 ± 24.2 | |
| | 3,333 10,000 | 160 ± 3.1 | 188 ± 18.4 123 ± 3.8 | 161 ± 5.8 | 146 ± 9.8 | | |
| Trial sumi | mary | Equivocal | Equivocal | Negative | Weakly Positive | Weakly Positive | |
| Positive co | ontrol | 577 ± 10.9 | $46\overline{2} \pm 31.2$ | 457 ± 22.2 | 909 ± 16.2 | $1,011 \pm 25.0$ | |
| | | | + rat S9 | | | | |
| | | 10% | 30% | 30% | | | |
| TA100 | 0 | 124 ± 10.7 | 151 ± 12.3 | 131 ± 3.0 | | | |
| continued | l) 33 | $122~\pm~4.4$ | | $123~\pm~14.8$ | | | |
| | 100 | $142~\pm~5.8$ | $179~\pm~16.6$ | $144~\pm~10.7$ | | | |
| | 333 | $154~\pm~4.9$ | $223~\pm~6.9$ | $138~\pm~8.4$ | | | |
| | 1,000 | $133~\pm~5.5$ | 191 ± 0.0 | 137 ± 11.2 | | | |
| | 3,333 | $124~\pm~4.3$ | 202 ± 1.9 | 135 ± 5.3 | | | |
| | 10,000 | | $176~\pm~12.5$ | | | | |
| Trial sumi | 9 | Negative | Equivocal | Negative | | | |
| Positive co | ontrol | 556 ± 32.4 | 244 ± 6.7 | 521 ± 41.2 | | | |

TABLE E1 Mutagenicity of Cobalt Sulfate Heptahydrate in Salmonella typhimurium

| | | | | Revertants | /plate | | |
|-------------|-----------------|---|----------------|--------------------------|---|------------------------------|----------------|
| Strain | Dose | S9 | + h: | amster S9 | + rat S9 | | |
| (| µg/plate) | | | 5% | 5% | _ | |
| TA1535 | 0 | 16 ± 1.2 | 1 | 2 ± 3.3 | 11 ± 1.5 | | |
| | 3 | | 1 | 0 ± 2.6 | | | |
| | 10 | 17 ± 2.0 | | 9 ± 2.6 | 8 ± 1.3 | | |
| | 33 | 14 ± 2.3 | | 8 ± 0.3 | 10 ± 1.5 | | |
| | 100 333 | 9 ± 1.2 | | $5 \pm 0.6 \\ 4 \pm 1.2$ | $\begin{array}{c} 8 \pm 0.9 \\ 9 \pm 0.3 \end{array}$ | | |
| | 333 1,000 | 8 ± 1.7 9 ± 1.3 | | 4 ± 1.2 | $9 \pm 0.3 \\ 8 \pm 1.5$ | | |
| Γrial sumn | , | Negative | Ŋ | Vegative | Negative | | |
| Positive co | | 213 ± 24.0 | | 64 ± 4.9 | 186 ± 35.6 | | |
| | | S9 | | | + hamster | S9 | |
| | | | - | 5% | 10% | 30% | 30% |
| ГА98 | 0 | 22 ± 2.3 | | 32 ± 2.2 | 32 ± 0.6 | 32 ± 3.8 | 24 ± 1.7 |
| | 10 | | | $36~\pm~2.7$ | 28 ± 0.9 | | 20 ± 2.3 |
| | 33 | | | 31 ± 4.4 | 38 ± 2.7 | | 24 ± 1.9 |
| | 100 | 26 ± 0.5 | | 45 ± 4.1 | 39 ± 4.6 | 44 ± 4.7 | 23 ± 3.5 |
| | 333 | 25 ± 4.0 | | 40 ± 1.2 | 43 ± 0.0 | 53 ± 4.2 | 34 ± 2.6 |
| | 1,000 | 19 ± 0.6 | | 42 ± 2.8 | 48 ± 7.6 | 47 ± 7.3 | 29 ± 4.8 |
| | 3,333 10,000 | $\begin{array}{c} 16 \pm 3.4 \\ 5 \pm 2.7^{\mathrm{C}} \end{array}$ | | | | 44 ± 4.7 31 ± 3.8 | |
| Trial sumn | nary | Negative | | Negative | Negative | Equivocal | Negative |
| Positive co | | 372 ± 12.5 | | 671 ± 34.6 | 687 ± 24.7 | 328 ± 4.3 | 542 ± 38.5 |
| | | | | + rat S | 69 | | |
| | | 5% | 10% | 30% | 30% | 30% | |
| ГА98 | 0 | 36 ± 1.8 | 28 ± 1.7 | 32 ± 3.3 | 32 ± 4.2 | 34 ± 1.5 | |
| (continued) | | 33 ± 4.9 | 29 ± 2.1 | 0.0 | J 1.2 | 27 ± 1.2 | |
| | 33 | 42 ± 3.0 | 38 ± 3.8 | | | 24 ± 2.3 | |
| | 100 | 41 ± 4.7 | 45 ± 7.5 | 26 ± 1.2 | 44 ± 3.5 | 37 ± 3.5 | |
| | 333 | 55 ± 5.6 | 46 ± 4.5 | 26 ± 0.6 | 54 ± 8.5 | 37 ± 3.3 | |
| | 1,000 | 55 ± 2.9 | 33 ± 1.8 | 14 ± 0.6^{c} | 28 ± 1.5 | 34 ± 3.8 | |
| | 3,333 | | | $16 \pm 4.0^{\circ}$ | 21 ± 2.0 | | |
| | 10,000 | | | $7 \pm 2.6^{\circ}$ | 24 ± 3.7 | | |
| Гrial sumn | nary | Negative | Negative | Negative | Negative | Negative | |
| Positive co | ntrol | 742 ± 14.8 | 451 ± 12.5 | 104 ± 5.9 | 105 ± 6.5 | 208 ± 15.8 | |

a b Revertants are presented at SRI International. The detailed protocol and these data are presented in Zeiger *et al.* (1992). Revertants are presented as mean ± standard error from three plates. Slight toxicity

The positive controls in the absence of metabolic activation were sodium azide (TA100 and TA1535) and 4-nitro-o-phenylenediamine (TA98). The positive control for metabolic activation with all strains was 2-aminoanthracene.

APPENDIX F CHEMICAL CHARACTERIZATION AND GENERATION OF CHAMBER CONCENTRATIONS

| PROCUREME | NT AND CHARACTERIZATION OF COBALT SULFATE HEPTAHYDRATE | 214 |
|------------|--|-----|
| AEROSOL GI | ENERATION AND EXPOSURE SYSTEM | 214 |
| AEROSOL CO | ONCENTRATION MONITORING | 215 |
| CHAMBER A | TMOSPHERE CHARACTERIZATION | 215 |
| FIGURE F1 | Infrared Absorption Spectrum of Cobalt Sulfate Heptahydrate | 218 |
| FIGURE F2 | Schematic of the Aerosol Generation and Delivery System | 219 |
| FIGURE F3 | Schematic of the RETEC Compressed-Air-Driven Nebulizer | |
| FIGURE F4 | Inhalation Suite | 221 |
| FIGURE F5 | Schematic of the Concentration Monitoring System | 222 |
| TABLE F1 | Summary of Chamber Concentrations in the 2-Year Inhalation Studies | |
| | of Cobalt Sulfate Heptahydrate | 223 |
| TABLE F2 | Summary of Aerosol Size Measurements for the Rat Exposure Chambers | |
| | in the 2-Year Inhalation Study of Cobalt Sulfate Heptahydrate | 223 |
| TABLE F3 | Summary of Aerosol Size Measurements for the Mouse Exposure Chambers | |
| | in the 2-Year Inhalation Study of Cobalt Sulfate Heptahydrate | 224 |

CHEMICAL CHARACTERIZATION AND GENERATION OF CHAMBER CONCENTRATIONS

PROCUREMENT AND CHARACTERIZATION OF COBALT SULFATE HEPTAHYDRATE

Cobalt sulfate heptahydrate was obtained from Curtin Matheson Scientific (Kansas City, MO) in one lot (412092), which was used during the 2-year studies. Identity and purity analyses were conducted by the analytical chemistry laboratory, Midwest Research Institute (Kansas City, MO). Reports on analyses performed in support of the cobalt sulfate heptahydrate studies are on file at the National Institute of Environmental Health Sciences.

The chemical, a red, crystalline solid, was identified as cobalt sulfate heptahydrate by infrared, ultraviolet and/or visible spectroscopy. The spectra were consistent with the structure of cobalt sulfate heptahydrate. No literature references were found. The infrared spectrum is presented in Figure F1.

The purity of lot 412092 was determined by elemental analysis, Karl Fischer water analysis, and spark source mass spectroscopy. Elemental analyses for sulfur and hydrogen were in agreement with the theoretical values for cobalt sulfate heptahydrate, but values for cobalt were slightly low. Karl Fischer water analysis indicated $44.6\% \pm 0.5\%$ water. Spark source mass spectroscopy indicated 140 ppm nickel present as an impurity; all other impurities had a combined total of less than 175 ppm. The overall purity was determined to be approximately 99%.

Literature references indicate that cobalt sulfate heptahydrate is stable as a bulk chemical when stored protected from light at normal temperatures (*Merck Index*, 1989). The heptahydrate dehydrates to the hexahydrate at 41.5° C and to the monohydrate at 71° C, with no further changes expected below the decomposition temperature (708° C). Therefore, an accelerated stability study was not conducted. To ensure stability, the bulk chemical was stored in its original shipping containers, metal cans, at room temperature. Stability was monitored during the 2-year studies using elemental analysis by inductively coupled plasma/atomic emission spectroscopy, normalized against a cobalt standard (National Institute of Standards and Technology, Gaithersburg, MD); no degradation of the bulk chemical was detected.

AEROSOL GENERATION AND EXPOSURE SYSTEM

A diagram of the cobalt sulfate heptahydrate aerosol generation and delivery system is shown in Figure F2. Cobalt sulfate heptahydrate aerosol was generated and delivered from an aqueous solution by a system composed of three main components: a compressed-air-driven nebulizer, an aerosol charge neutralizer, and an aerosol distribution system.

The nebulizer (Model PN7002; RETEC Development Laboratory, Portland, OR), shown in Figure F3, consisted of two orifices of different sizes aligned on opposite sides of a small chamber. Compressed air entered the chamber through the small orifice and, on entering the larger orifice, induced a negative pressure. Cobalt sulfate heptahydrate in deionized water (approximately 400 g/L) was siphoned from the bulk reservoir to the nebulizer reservoir and then aspirated into the nebulizer chamber and expelled as a stream through the larger orifice. Shear forces broke the stream into droplets that were evaporated to leave dry particles of cobalt sulfate heptahydrate. The aerosol generation and exposure system included primary and secondary compressed-air-driven nebulizers. The mass concentration of the dry particles in the feed solution was used to determine aerosol particle size. The generator output was controlled by adjusting the compressed air pressure.

The aerosol generated by the compressed-air-driven nebulizer was passed through the aerosol charge neutralizer to remove static charge that formed on the aerosol particles during generation, reducing adhesion of the droplets to the walls of the delivery system. This neutralizer consisted of a length of plastic duct with two 10-mCi ⁶³Ni-plated foils suspended in the center of the tube. The activity of the foils was matched to the diameter of the duct to allow adequate time for the aerosol to approach Boltzmann equilibrium at the system flow rate.

A distribution line carried aerosol (20 mg/m³) to exposure chambers on both sides of the exposure room. Aerosol was siphoned from the branches of the distribution line by pneumatic pumps (one pump per exposure chamber). The flow rate in each branch of the distribution line was controlled by an Air-Vac pump (Air-Vac Engineering, Milford, CT) and monitored by a photohelic differential pressure gauge (Dwyer Instruments, Inc., Michigan City, IN) coupled to a Venturi tube. At each chamber, aerosol moving through the chamber inlet was further diluted with HEPA-filtered air to the appropriate concentration for the chamber. A diagram of the inhalation suite is shown in Figure F4. The Hazleton 2000 inhalation exposure chambers (Harford Systems Division of Lab Products, Inc., Aberdeen, MD) were designed so that uniform aerosol concentrations could be maintained throughout each chamber with the catch pans in place. The total active mixing volume of each chamber was 1.7 m³.

AEROSOL CONCENTRATION MONITORING

The chamber aerosol concentrations of cobalt sulfate heptahydrate were monitored by real-time aerosol monitors (Model RAM-1; MIE, Inc., Bedford, MA) controlled by a Hewlett-Packard HP-85B computer (Hewlett-Packard Company, Palo Alto, CA). The RAM-1s detected aerosol particles ranging from 0.1 to 20 μ m in diameter. Three RAM-1s were employed in the monitoring system (Figure F5); these monitors were exchanged with different RAM-1s when the on-line monitor performance deteriorated. Chamber aerosol concentrations were sampled at least once per hour during each exposure day. Sample lines connecting the exposure chambers to the RAM-1s were designed to minimize aerosol particle losses due to settling or impaction. Throughout the 2-year studies, the background concentrations of total suspended particles in the control chambers were less than the limit of detection. A summary of chamber concentrations is presented in Table F1.

The RAM-1 voltage output was calibrated against cobalt sulfate heptahydrate concentrations of chamber filter samples. Samples were collected on Teflon®-coated, glass-fiber filters with a calibrated flow sampler. Equations for the calibration curves contained in the HP-85B computer converted the RAM-1 voltages into exposure concentrations. Solutions of filter samples in 2% nitric acid were analyzed quantitatively for cobalt sulfate heptahydrate by inductively coupled plasma/atomic emission spectroscopy (ICP/AES). Calibration samples were collected every 2 weeks. Additional samples for monitoring the accuracy of calibration were collected daily from at least one chamber monitored by each RAM-1 and were analyzed two to three times per week. The ICP/AES was calibrated with a solution of standard cobalt diluted with nitric acid.

The stability of aerosol concentrations in the 0.3 and 3.0 mg/m 3 chambers was monitored by analyzing samples collected on Gelman A/E glass fibers using a calibrated flow sampler. X-ray diffraction analyses were performed by a Philips 3600 diffraction unit with Cu Ka radiation. Results indicated that cobalt sulfate hexahydrate was the primary species delivered to the chambers.

CHAMBER ATMOSPHERE CHARACTERIZATION

The time required for the chamber concentration to reach 90% of the target value following the beginning of exposure (T_{90}) and the time required for the chamber concentration to reach 10% of the target value following termination of the exposure (T_{10}) were determined for each exposure chamber. Without animals present, T_{90} values ranged from 9 to 11 minutes for the rat chambers and from 7 to 12 minutes for mouse

chambers; T_{10} ranged from 8 to 9 minutes for rats and mice. With animals present, T_{90} values ranged from 11 to 16 minutes for rats and from 8 to 12 minutes for mice; T_{10} ranged from 12 to 13 minutes for rats and from 11 to 12 minutes for mice. Variations in these values were considered to be due to differences in discrete sampling times, different flow rates for each chamber, fluctuations in generator output, and differing transit times for the aerosol through the delivery system. A T_{90} of 12 minutes was selected for the 2-year studies.

Aerosol size distribution was determined monthly for each exposure chamber with a Mercer-style seven-stage impactor (In-Tox Products, Albuquerque, NM). Samples were collected on glass coverslips sprayed with silicone and were analyzed for cobalt sulfate heptahydrate with ICP/AES. The relative mass on each impactor stage was analyzed by probit analysis; the mass median aerodynamic diameter for the aerosol was within the specified range of 1 to 3 μ m (Tables F2 and F3).

The uniformity of aerosol concentration in the inhalation exposure chambers was measured approximately every 3 months. Aerosol concentration was determined with the RAM-1s, with an extension tube fitted to the sampling lines to allow sampling from ports in the front and back of each chamber. Chamber concentration uniformity was acceptable throughout the studies except for measurements taken from the 0.3 mg/m^3 mouse exposure chamber during 1 month of the study; however, these measurements were within the specified 5% variability when repeated.

At the beginning of the studies and approximately every 90 days thereafter, the persistence of cobalt sulfate heptahydrate aerosol in the 3.0 mg/m^3 rat chamber with and without animals present was determined by monitoring the concentration overnight with two RAM-1s. The average time for the concentration to decrease to 1% of the target concentration was approximately 20 minutes.

Before the exposures began, a solution of cobalt sulfate heptahydrate was analyzed for purity by ICP/AES; mean concentration of cobalt sulfate heptahydrate was found to be 99% of the theoretical value. Another sample from this original solution was analyzed after approximately 10 weeks, and the concentration of cobalt sulfate heptahydrate was 103% of the theoretical value. Thus, cobalt sulfate heptahydrate in the generator reservoir solution was considered to be stable for up to 10 weeks. New formulations were prepared at approximately 8-week intervals thereafter. Because the purity information supplied by the manufacturer and determined by the analytical chemistry laboratory indicated possible sulfuric acid contamination from the manufacturing process, the pH of the cobalt sulfate heptahydrate solution in the generator reservoir was analyzed to determine the extent of contamination. The pH was approximately 4.5, compared to 6.0 for the deionized water used to prepare the solution. From the pH of 4.5, the sulfuric acid content of the solution was calculated to be 0.0004% by weight. This value corresponded to a molar concentration of 1.6×10^{-5} sulfuric acid.

The aerosol stoichiometry was determined by measuring the number of moles of cobalt, sulfate, and water associated with samples from the chambers and distribution line. Filters were obtained from the 3.0 mg/m³ rat and mouse chambers and from the distribution line. The total mass of collected aerosol was determined by ICP/AES. The mass of water on each filter was determined gravimetrically, and the masses of cobalt and sulfate on each filter were determined as the difference between the net aerosol mass and the combined masses of cobalt and sulfate. The results indicated that the average number of moles of cobalt, sulfate, and water associated with each mole of aerosol were 1.00 ± 0.00 , 1.01 ± 0.01 , and 5.9 ± 0.8 , respectively. These results show that aerosol delivered to the exposure chambers is primarily cobalt sulfate hexahydrate, which is in good agreement with results obtained by X-ray diffraction.

Samples from the occupied 0.3 and 3.0 mg/m³ rat exposure chambers, distribution line, and the generator reservoir were analyzed for ammonia by an Orion Model 512 ammonia electrode (Orion Research, Beverly, MA) with an internal reference. The electrode was calibrated against gravimetrically prepared ammonium

chloride solutions ranging from 0.1 to 100 mg ammonia per liter. Samples were collected on Teflon®-coated glass fibers with calibrated flow samplers. Filters were extracted with deionized water, and cobalt in the samples was quantified by ICP/AES. The filters were then extracted in an ionic strength adjustment buffer and ammonia in the sample was quantified with the ammonia-selective electrode. The concentration of ammonia relative to the amount of cobalt sulfate heptahydrate determined stoichiometrically from the ICP/AES cobalt measurements was approximately 0.9% by weight in the 0.3 mg/m³ exposure chamber, approximately 1.8% in the 3.0 mg/m³ chamber, and below detection limits in the distribution line and generator reservoir. The ammonia values in the exposure chambers were slightly above allowable impurity concentrations; this was attributed to the absence of cageboards during the first 8 weeks of the study. Thereafter, cageboards were used and the ammonia concentrations were expected to be significantly lower.

Due to the possibility of contamination of aerosol with carbon eroded from the organic polymers found in the components of the generation and delivery system, samples from the occupied chambers, distribution line, and reservoir were analyzed for carbon. Samples were collected from the occupied and unoccupied 0.3 and 3.0 mg/m³ mouse exposure chambers, the distribution line, and the generator reservoir on Gelman A/E glass fiber filters using calibrated flow samplers. The filters were extracted with deionized water and aliquots from the extracts were analyzed for cobalt by ICP/AES. The remainder of the extract was made acidic to remove carbonate, and the extract was analyzed for total organic carbon by a Dohrmann Carbon Analyzer System (Dohrmann Division, Xertex Corporation, Santa Clara, CA). The instrument was calibrated against gravimetric standards prepared from potassium hydrogen phthalate.

The concentrations of total organic carbon in samples from the occupied exposure chamber were 8% in the 0.3 mg/m^3 chamber and 2.1% in the 3.0 mg/m^3 chamber. Carbon concentrations in other parts of the generation and delivery system and from empty chambers before exposure began were less than 0.5%. The high levels of organic carbon detected in the occupied mouse chambers were considered to be due to the presence of animals in the chambers. To verify that possibility, the analysis was repeated with samples from the occupied 0.3 and 3.0 mg/m^3 rat exposure chambers, the distribution line, and the generator reservoir. The results (9% and 2.1% total organic carbon in the 0.3 and 3.0 mg/m^3 rat chambers, respectively) were similar to those found for the mouse exposure chamber analysis, with negligible amounts again found in the generation and delivery system components. Thus, the carbon was concluded to be derived from the animals rather than from contamination of the aerosol.

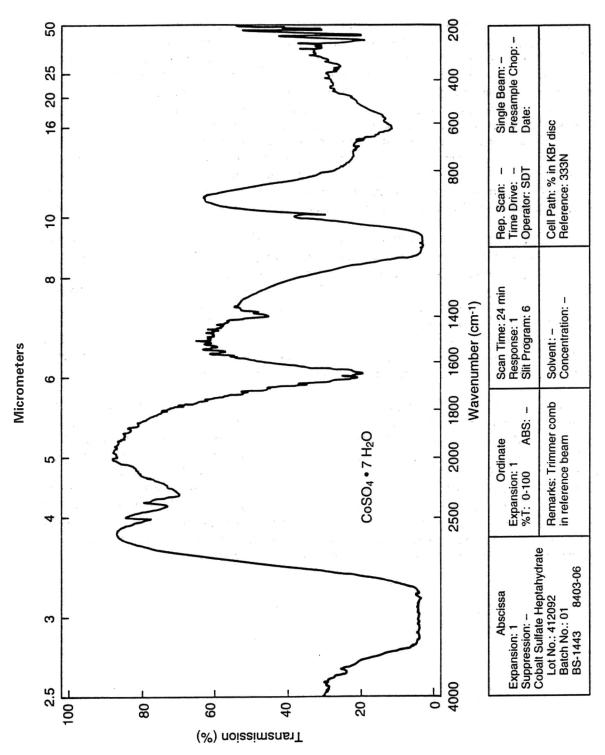

FIGURE F1
Infrared Absorption Spectrum of Cobalt Sulfate Heptahydrate

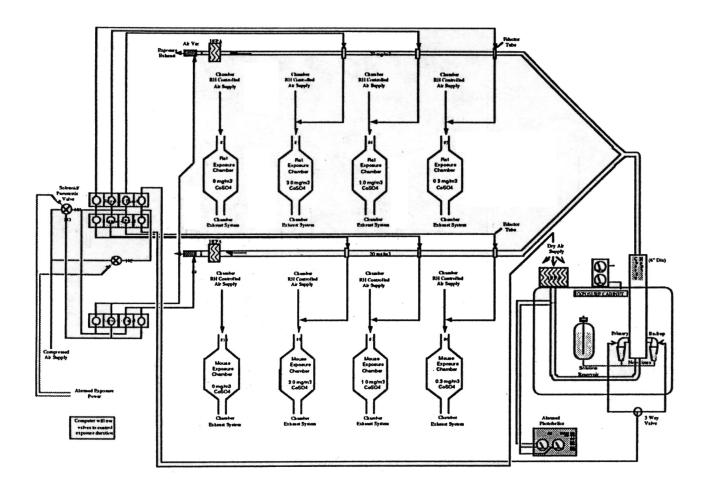

FIGURE F2 Schematic of the Aerosol Generation and Delivery System

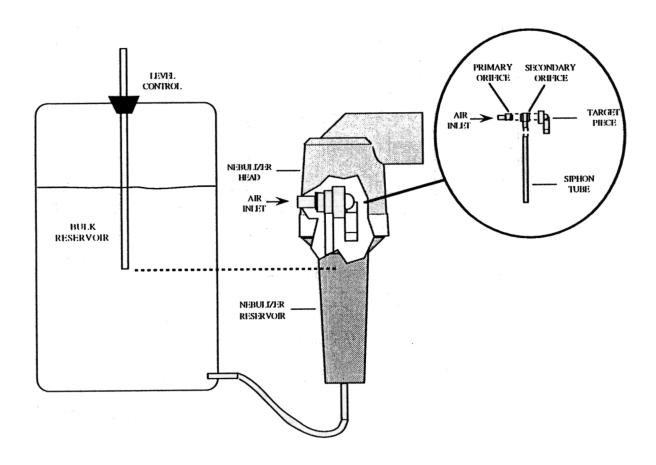

FIGURE F3
Schematic of the RETEC Compressed-Air-Driven Nebulizer

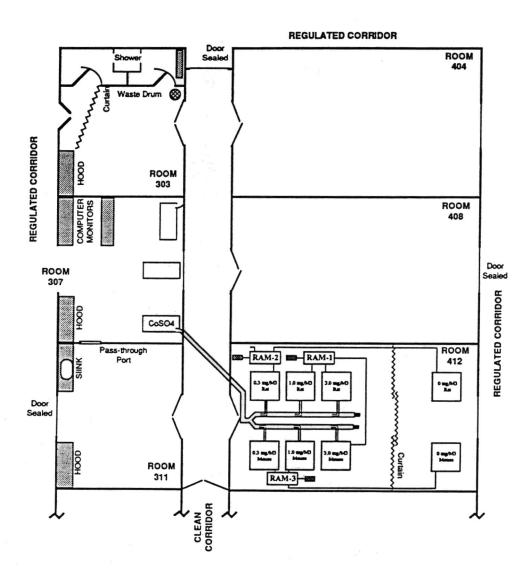

FIGURE F4
Inhalation Suite

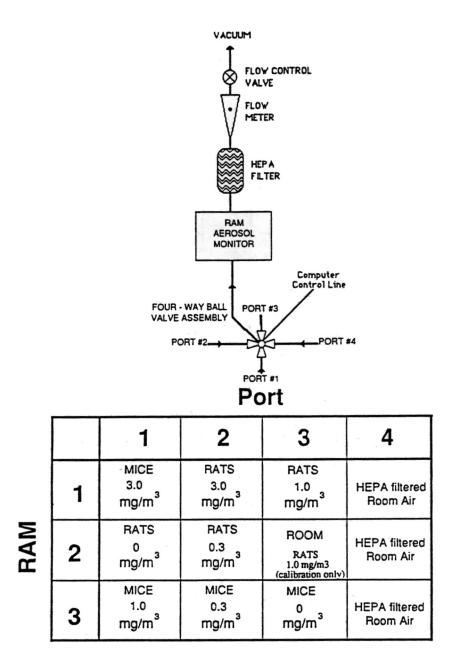

FIGURE F5
Schematic of the Concentration Monitoring System

TABLE F1
Summary of Chamber Concentrations in the 2-Year Inhalation Studies of Cobalt Sulfate Heptahydrate

| Target Concentration (mg/m³) | Total Number of Readings | Average Concentration ^a (mg/m³) | |
|------------------------------|--------------------------|--|--|
| Rat Chambers | | | |
| 0.3 1.0 | 4,574 4,574 | 0.31 ± 0.03 1.03 ± 0.10 | |
| 3.0 | 4,580 | 2.98 ± 0.20 | |
| Mouse Chambers | | | |
| 0.3 1.0 3.0 | 4,571 4,609 4,605 | $\begin{array}{c} 0.30 \pm 0.04 \\ 1.02 \pm 0.08 \\ 3.01 \pm 0.19 \end{array}$ | |

 $[^]a$ Mean \pm standard deviation

TABLE F2
Summary of Aerosol Size Measurements for the Rat Exposure Chambers in the 2-Year Inhalation Study of Cobalt Sulfate Heptahydrate

| | 0.3 m | g/m³ | 1.0 mg/ | m ³ | 3.0 mg | y /m³ |
|----------------|---|------------------------------------|---|------------------------------------|---|------------------------------------|
| Date | Mass Median Aerodynamic Diameter (µm) | Geometric Standard Deviation | Mass Median Aerodynamic Diameter (μm) | Geometric Standard Deviation | Mass Median Aerodynamic Diameter (µm) | Geometric Standard Deviation |
| September 1990 | 1.7 | 2.4 | 1.2 | 2.2 | 1.6 | 2.2 |
| October 1990 | 1.5 | 2.0 | 1.2 | 2.1 | 1.6 | 2.1 |
| November 1990 | 1.6 | 2.1 | 1.3 | 2.2 | 1.6 | 2.1 |
| December 1990 | 1.3 | 2.1 | 1.1 | 2.0 | 1.1 | 1.9 |
| January 1991 | 1.5 | 2.1 | 1.2 | 2.1 | 1.6 | 2.0 |
| February 1991 | 1.5 | 2.2 | 1.4 | 2.2 | 1.5 | 2.1 |
| March 1991 | 1.5 | 2.2 | 1.4 | 2.2 | 1.6 | 2.1 |
| April 1991 | 1.6 | 2.1 | 1.4 | 2.2 | 1.6 | 2.1 |
| Лау 1991 | 1.5 | 2.0 | 1.4 | 2.0 | 1.7 | 2.0 |
| une 1991 | 1.6 | 2.1 | 1.5 | 2.3 | 1.7 | 2.1 |
| uly 1991 | 1.6 | 2.1 | 1.3 | 2.0 | 1.6 | 2.1 |
| August 1991 | 1.5 | 2.0 | 1.4 | 1.9 | 1.7 | 1.9 |
| September 1991 | 1.5 | 2.1 | 1.4 | 1.9 | 1.6 | 2.1 |
| October 1991 | 1.5 | 2.2 | 1.5 | 2.0 | 1.7 | 2.3 |
| November 1991 | 1.5 | 2.6 | 1.6 | 2.2 | 1.8 | 2.4 |
| December 1991 | 1.3 | 2.2 | 1.5 | 2.0 | 1.7 | 2.3 |
| anuary 1992 | 1.5 | 2.1 | 1.5 | 2.2 | 1.7 | 2.2 |
| February 1992 | 1.4 | 2.3 | 1.4 | 2.3 | 1.6 | 2.3 |
| March 1992 | 1.3 | 2.3 | 1.4 | 2.3 | 1.6 | 2.3 |
| April 1992 | 1.6 | 1.9 | 1.5 | 2.3 | 1.6 | 2.3 |
| May 1992 | 1.4 | 2.2 | 1.5 | 2.4 | 1.6 | 2.3 |
| une 1992 | 1.4 | 2.2 | 1.5 | 2.1 | 1.6 | 2.2 |
| uly 1992 | 1.6 | 2.2 | 1.4 | 2.1 | 1.6 | 2.1 |
| August 1992 | 1.5 | 2.2 | 1.3 | 2.2 | 1.6 | 2.2 |
| Mean ± standa | rd | | | | | |
| leviation | 1.5 ± 0.10 | 2.2 ± 0.14 | 1.4 ± 0.12 | 2.1 ± 0.13 | 1.6 ± 0.12 | 2.2 ± 0.13 |

TABLE F3

 ${\bf Summary\ of\ Aerosol\ Size\ Measurements\ for\ the\ Mouse\ Exposure\ Chambers\ in\ the\ 2-Year\ Inhalation\ Study\ of\ Cobalt\ Sulfate\ Heptahydrate}$

| _ | 0.3 mg/m ³ | | 1.0 mg/m³ | | 3.0 mg/m ³ | |
|----------------|---|------------------------------------|---|------------------------------------|---|------------------------------------|
| Date | Mass Median Aerodynamic Diameter (μm) | Geometric Standard Deviation | Mass Median Aerodynamic Diameter (μm) | Geometric Standard Deviation | Mass Median Aerodynamic Diameter (µm) | Geometric Standard Deviation |
| September 1990 | 1.3 | 3.0 | 1.3 | 2.6 | 1.5 | 2.4 |
| October 1990 | 1.6 | 2.6 | 1.7 | 2.2 | 1.9 | 2.1 |
| November 1990 | 1.4 | 2.4 | 1.6 | 2.5 | 1.7 | 2.3 |
| December 1990 | 1.2 | 2.4 | <u>_</u> a | <u>_</u> a | 1.1 | 2.2 |
| January 1991 | 1.4 | 2.4 | 1.6 | 2.3 | 1.6 | 2.2 |
| February 1991 | 1.6 | 2.3 | 1.5 | 2.3 | 1.7 | 2.2 |
| March 1991 | 1.5 | 2.3 | 1.5 | 2.3 | 1.6 | 2.1 |
| April 1991 | 1.6 | 2.4 | 1.5 | 2.4 | 1.8 | 2.3 |
| May 1991 | 1.6 | 2.2 | 1.6 | 2.2 | 1.8 | 2.1 |
| June 1991 | 1.4 | 2.3 | 1.4 | 2.4 | 1.6 | 2.2 |
| July 1991 | 1.6 | 2.3 | 1.4 | 2.1 | 1.7 | 2.1 |
| August 1991 | 1.6 | 2.1 | 1.5 | 2.1 | 1.6 | 2.2 |
| September 1991 | 1.6 | 2.2 | 1.5 | 2.3 | 1.7 | 2.2 |
| October 1991 | 1.7 | 2.2 | 1.7 | 2.3 | 1.7 | 2.3 |
| November 1991 | 1.7 | 2.4 | 1.6 | 2.4 | 1.8 | 2.2 |
| December 1991 | 1.7 | 2.2 | 1.6 | 2.1 | 1.7 | 2.3 |
| January 1992 | 1.7 | 2.3 | 1.5 | 2.4 | 1.6 | 2.3 |
| February 1992 | 1.7 | 2.2 | 1.7 | 2.4 | 1.6 | 2.3 |
| March 1992 | 1.7 | 2.4 | 1.4 | 2.4 | 1.5 | 2.3 |
| April 1992 | 1.7 | 2.5 | 1.6 | 2.5 | 1.5 | 2.6 |
| May 1992 | 1.6 | 2.1 | 1.7 | 2.2 | 1.6 | 2.5 |
| June 1992 | 1.5 | 2.2 | 1.5 | 2.3 | 1.6 | 2.2 |
| July 1992 | 1.6 | 2.3 | 1.3 | 2.3 | 1.6 | 2.2 |
| August 1992 | 2.0 | 2.3 | 1.5 | 2.3 | 1.5 | 2.2 |
| Mean ± standaı | r d | | | | | |
| deviation | 1.6 ± 0.16 | 2.3 ± 0.19 | 1.5 ± 0.12 | 2.3 ± 0.13 | 1.6 ± 0.15 | 2.3 ± 0.12 |

^a No data available due to incomplete stage analysis

APPENDIX G INGREDIENTS, NUTRIENT COMPOSITION, AND CONTAMINANT LEVELS IN NIH-07 RAT AND MOUSE RATION

| TABLE G1 | Ingredients of NIH-07 Rat and Mouse Ration | 226 |
|----------|--|-----|
| TABLE G2 | Vitamins and Minerals in NIH-07 Rat and Mouse Ration | 226 |
| TABLE G3 | Nutrient Composition of NIH-07 Rat and Mouse Ration | 227 |
| TARLE G4 | Contaminant Levels in NIH-07 Rat and Mouse Ration | 228 |

TABLE G1 Ingredients of NIH-07 Rat and Mouse Ration^a

| $\mathbf{Ingredients}^{\mathrm{b}}$ | Percent by Weight | |
|--|-------------------|--|
| Ground #2 yellow shelled corn | 24.50 | |
| Ground hard winter wheat | 23.00 | |
| Soybean meal (49% protein) | 12.00 | |
| Fish meal (60% protein) | 10.00 | |
| Wheat middlings | 10.00 | |
| Dried skim milk | 5.00 | |
| Alfalfa meal (dehydrated, 17% protein) | 4.00 | |
| Corn gluten meal (60% protein) | 3.00 | |
| Soy oil | 2.50 | |
| Dried brewer's yeast | 2.00 | |
| Dry molasses | 1.50 | |
| Dicalcium phosphate | 1.25 | |
| Ground limestone | 0.50 | |
| Salt | 0.50 | |
| Premixes (vitamin and mineral) | 0.25 | |

TABLE G2 Vitamins and Minerals in NIH-07 Rat and Mouse Ration^a

| | Amount | Source | |
|--|--------------|---|--|
| Vitamins | | | |
| A | 5,500,000 IU | Stabilized vitamin A palmitate or acetate | |
| $egin{array}{l} 	ext{D}_3 \ 	ext{K}_3 \ 	ext{d-$lpha$-Tocopheryl acetate} \end{array}$ | 4,600,000 IU | D-activated animal sterol | |
| K_2^3 | 2.8 g | Menadione | |
| d-α-Tocopheryl acetate | 20,000 IŬ | | |
| Choline | 560.0 g | Choline chloride | |
| Folic acid | 2.2 g | | |
| Niacin | 30.0 g | | |
| d-Pantothenic acid | 18.0 g | d-Calcium pantothenate | |
| Riboflavin | 3.4 g | • | |
| Thiamine | 10.0 g | Thiamine mononitrate | |
| B ₁₂ | 4,000 μg | | |
| Pyridoxine | 1.7 g | Pyridoxine hydrochloride | |
| Biotin | 140.0 mg | d [*] Biotin | |
| Minerals | | | |
| Iron | 120.0 g | Iron sulfate | |
| Manganese | 60.0 g | Manganous oxide | |
| Zinc | 16.0 g | Zinc oxide | |
| Copper | 4.0 g | Copper sulfate | |
| Iodine | 1.4 g | Calcium iodate | |
| Cobalt | 0.4 g | Cobalt carbonate | |

 $^{^{\}rm a}$ Per ton (2,000 lb) of finished product

NCI, 1976; NIH, 1978 Ingredients were ground to pass through a U.S. Standard Screen No. 16 before being mixed.

TABLE G3 Nutrient Composition of NIH-07 Rat and Mouse Ration

| Nutrient | Mean ± Standard Deviation | Range | Number of Samples |
|-------------------------------------|---|--------------------------------|-------------------|
| Protein (% by weight) | 23.40 ± 0.56 | 22.2 - 24.3 | 25 |
| Crude fat (% by weight) | 5.31 ± 0.19 | 5.00 - 5.90 | 25 |
| Crude fiber (% by weight) | 3.36 ± 0.33 | 2.60 - 4.30 | 25 |
| Ash (% by weight) | 6.43 ± 0.20 | 6.12 - 6.81 | 25 |
| mino Acids (% of total diet) | | | |
| Arginine | 1.280 ± 0.083 | 1.110 - 1.390 | 11 |
| Cystine | 0.308 ± 0.071 | 0.181 - 0.400 | 11 |
| Glycine | 1.158 ± 0.048 | 1.060 - 1.220 | 11 |
| Histidine | 0.584 ± 0.027 | 0.531 - 0.630 | 11 |
| Isoleucine | 0.917 ± 0.033 | 0.867 - 0.965 | 11 |
| Leucine | 1.975 ± 0.051 | 1.850 - 2.040 | 11 |
| Lysine | 1.274 ± 0.049 | 1.200 - 1.370 | 11 |
| Methionine Phonylalanina | 0.437 ± 0.109 | 0.306 - 0.699 | 11 |
| Phenylalanine Threening | 0.999 ± 0.120 | 0.665 - 1.110 | 11 |
| Threonine Tryptophan | $\begin{array}{ccc} 0.904 \pm & 0.058 \\ 0.218 \pm & 0.153 \end{array}$ | 0.824 - 0.985 $0.107 - 0.671$ | 11 11 |
| Tyrosine | 0.218 ± 0.133 0.685 ± 0.094 | 0.107 - 0.071 $0.564 - 0.794$ | 11 |
| Valine | 1.086 ± 0.055 | 0.962 - 1.170 | 11 |
| Essential Fatty Acids (% of total d | iat) | | |
| Linoleic | 2.407 ± 0.227 | 1.830 - 2.570 | 10 |
| Linolenic | 0.259 ± 0.065 | 0.100 - 0.320 | 10 |
| 7itamins | | | |
| Vitamin A (IU/kg) | $6,738 \pm 1,318$ | 5,730 - 11,450 | 25 |
| Vitamin D (IU/kg) | $4,450 \pm 1,382$ | 3,000 - 6,300 | 4 |
| α-Tocopherol (ppm) | 35.43 ± 8.98 | 22.5 - 48.9 | 11 |
| Thiamine (ppm) | 17.48 ± 2.10 | 14.0 - 22.0 | 25 |
| Riboflavin (ppm) | 7.83 ± 0.923 | 6.10 - 9.00 | 11 |
| Niacin (ppm) | 99.22 ± 24.27 | 65.0 - 150.0 | 11 |
| Pantothenic acid (ppm) | 30.55 ± 3.52 | 23.0 - 34.6 | 11 |
| Pyridoxine (ppm) | 9.11 ± 2.53 | 5.60 - 14.0 | 11 |
| Folic acid (ppm) | 2.46 ± 0.63 | 1.80 - 3.70 | 11 |
| Biotin (ppm) | 0.268 ± 0.047 | 0.190 - 0.354 | 11 |
| Vitamin B ₁₂ (ppb) | 40.5 ± 19.1 | 10.6 - 65.0 | 11 |
| Choline (ppm) | $2,991 \pm 382$ | 2,300 - 3,430 | 10 |
| finerals | | | |
| Calcium (%) | 1.16 ± 0.10 | 1.00 - 1.49 | 25 |
| Phosphorus (%) | 0.92 ± 0.05 | 0.76 - 1.00 | 25 |
| Potassium (%) | 0.886 ± 0.063 | 0.772 - 0.971 | 9 |
| Chloride (%) | 0.529 ± 0.087 | 0.380 - 0.635 | 9 |
| Sodium (%) | 0.316 ± 0.033 | 0.258 - 0.371 | 11 11 |
| Magnesium (%) Sulfur (%) | 0.166 ± 0.010 | 0.148 - 0.181 | 10 |
| Iron (ppm) | $\begin{array}{c} 0.272 \pm 0.059 \\ 350.5 \pm 87.3 \end{array}$ | 0.208 - 0.420 255.0 - 523.0 | 10 |
| Manganese (ppm) | 92.48 ± 5.14 | 81.7 - 99.4 | 11 |
| Zinc (ppm) | 52.46 ± 3.14 59.33 ± 10.2 | 46.1 - 81.6 | 11 |
| Copper (ppm) | 11.81 ± 2.50 | 9.09 - 15.4 | 11 |
| Iodine (ppm) | 3.54 ± 1.19 | 1.52 - 5.83 | 10 |
| Chromium (ppm) | 1.66 ± 0.46 | 0.85 - 2.09 | 11 |
| Cobalt (ppm) | 0.76 ± 0.23 | 0.49 - 1.15 | 7 |

TABLE G4 Contaminant Levels in NIH-07 Rat and Mouse Ration^a

| | Mean ± Standard Deviation ^b | Range | Number of Samples |
|---|---|-----------------|-------------------|
| ontaminants | | | |
| Arsenic (ppm) | 0.42 ± 0.20 | 0.10 - 0.70 | 25 |
| Cadmium (ppm) | 0.13 ± 0.07 | 0.04 - 0.20 | 25 |
| Lead (ppm) | 0.35 ± 0.24 | 0.10 - 1.00 | 25 |
| Mercury (ppm) ^C | 0.02 | 0.02 - 0.03 | 25 |
| Selenium (ppm) | 0.33 ± 0.11 | 0.05 - 0.40 | 25 |
| Aflatoxins (ppm) | < 5.0 | | 25 |
| Nitrate nitrogen (ppm) _d | 8.99 ± 4.49 | 2.90 - 17.0 | 25 |
| Nitrite nitrogen (ppm) ^d | 0.15 ± 0.08 | 0.10 - 0.40 | 25 |
| BHA (ppm) ^e | 1.80 ± 1.94 | 1.00 - 10.0 | 25 |
| BHT (ppm) ^e | 1.56 ± 1.58 | 1.00 - 8.00 | 25 |
| Aerobic plate count (CFU/g) | $95,908 \pm 162,569$ | 4,100 - 710,000 | 25 |
| Coliform (MPN/g) | 3 ± 0.3 | 3 - 4 | 25 |
| Escherichia coli (MPN/g) | < 3 | 0 1 | 25 |
| Salmonella (MPN/g) | Negative | | 25 |
| Total nitrosoamines (ppb) ^f | 7.36 ± 1.75 | 4.70 - 11.40 | 25 |
| N-Nitrosodimethylamine (ppb) ^f | 5.40 ± 1.18 | 2.90 - 8.20 | 25 |
| N-Nitrosopyrrolidine (ppb) | 1.96 ± 1.05 | 1.00 - 4.30 | 25 |
| esticides (ppm) | | | |
| α-BHC | < 0.01 | | 25 |
| 3-ВНС | < 0.02 | | 25 |
| y-BHC | < 0.01 | | 25 |
| 5-BHC | < 0.01 | | 25 |
| Heptachlor | < 0.01 | | 25 |
| Aldrin | < 0.01 | | 25 |
| Heptachlor epoxide | < 0.01 | | 25 |
| DDE | < 0.01 | | 25 |
| DDD | < 0.01 | | 25 |
| DDT | < 0.01 | | 25 |
| HCB | < 0.01 | | 25 |
| Mirex | < 0.01 | | 25 |
| Methoxychlor | < 0.05 | | 25 |
| Dieldrin | < 0.01 | | 25 |
| Endrin | < 0.01 | | 25 |
| Гelodrin | < 0.01 | | 25 |
| Chlordane | < 0.05 | | 25 |
| Гохарhene | < 0.10 | | 25 |
| Estimated PCBs | < 0.20 | | 25 |
| Ronnel | < 0.01 | | 25 |
| Ethion | < 0.02 | | 25 |
| Trithion | < 0.05 | | 25 |
| Diazinon | < 0.10 | | 25 |
| Methyl parathion | < 0.02 | | 25 |
| Ethyl parathion | < 0.02 | | 25 |
| Malathion | 0.23 ± 0.23 | 0.05 - 0.97 | 25 |
| Endosulfan I | < 0.01 | | 25 |
| Endosulfan II | < 0.01 | | 25 |
| Endosulfan sulfate | < 0.03 | | 25 |

 $CFU = colony \ forming \ units; \ MPN = most \ probable \ number; \ BHC = hexachlorocyclohexane \ or \ benzene \ hexachloride \\ For \ values \ less \ than \ the \ limit \ of \ detection, \ the \ detection \ limit \ is \ given \ as \ the \ mean.$

All values except for the September, November, and December 1991 milling dates (0.03 ppm) were less than the detection limit. The detection limit is given as the mean.
Sources of contamination: alfalfa, grains, and fish meal
Sources of contamination: soy oil and fish meal
All values were corrected for percent recovery.

APPENDIX H SENTINEL ANIMAL PROGRAM

| METHODS | | 230 |
|----------------|--|-----|
| TABLE H1 | Murine Virus Antibody Determinations for Rats and Mice | |
| | in the 2-Year Studies of Cobalt Sulfate Hentahydrate | 232 |

SENTINEL ANIMAL PROGRAM

METHODS

Rodents used in the Carcinogenesis Program of the National Toxicology Program are produced in optimally clean facilities to eliminate potential pathogens that may affect study results. The Sentinel Animal Program is part of the periodic monitoring of animal health that occurs during the toxicologic evaluation of chemical compounds. Under this program, the disease state of the rodents is monitored via serology on sera from extra (sentinel) animals in the study rooms. These animals and the study animals are subject to identical environmental conditions. The sentinel animals come from the same production source and weanling groups as the animals used for the studies of chemical compounds.

Serum samples were collected from randomly selected rats and mice during the 2-year studies of cobalt sulfate heptahydrate. Blood from each animal was collected and allowed to clot, and the serum was separated. The samples were processed appropriately and sent to Microbiological Associates, Inc. (Bethesda, MD), for determination of antibody titers. The laboratory serology methods and viral agents for which testing was performed are tabulated below; the times at which blood was collected during the studies are also listed.

Method and Test

RATS

ELISA

Mycoplasma arthritidis Mycoplasma pulmonis PVM (pneumonia virus of mice) RCV/SDA (rat coronavirus/ sialodacryoadenitis virus) Sendai

Immunofluorescence Assay RCV/SDA

Hemagglutination Inhibition H-1 (Toolan's H-1 virus) KRV (Kilham rat virus)

Time of Analysis

Study termination
Study termination
6, 12, and 18 months, study termination
6, 12, and 18 months, study termination

6, 12, and 18 months, study termination 6, 12, and 18 months, study termination

6 months

6, 12, and 18 months, study termination 6, 12, and 18 months, study termination

MICE

ELISA

Ectromelia virus
EDIM (epizootic diarrhea of infant mice)
GDVII (mouse encephalomyelitis virus)
LCM (lymphocytic choriomeningitis virus)

Mouse adenoma virus-FL MHV (mouse hepatitis virus)

M. arthritidis M. pulmonis PVM

Reovirus 3 Sendai

Immunofluorescence Assay

EDIM LCM MHV Reovirus 3

Hemagglutination Inhibition

K (papovavirus)

MVM (minute virus of mice)

Polyoma virus

6, 12, and 18 months, study termination

6, 12, and 18 months, study termination Study termination

Study termination

6, 12, and 18 months, study termination

6, 12, and 18 months, study termination

6, 12, and 18 months, study termination

18 months and study termination

6 months

Study termination

18 months and study termination

6, 12, and 18 months, study termination

6, 12, and 18 months, study termination

6, 12, and 18 months, study termination

Results of serology tests are presented in Table H1.

TABLE H1
Murine Virus Antibody Determinations for Rats and Mice in the 2-Year Studies of Cobalt Sulfate Heptahydrate

| Interval | Incidence of Antibody in Sentinel Animals | Positive Serologic Reaction for | | | |
|------------------------------------|---|--|--|--|--|
| Rats | | | | | |
| 6 Months | 0/16 | None positive | | | |
| 12 Months | 0/16 | None positive | | | |
| 18 Months | 0/16 | None positive | | | |
| Study termination | 6/10 | M. arthriditis ^a | | | |
| Mice | | | | | |
| 6 Months | 0/10 | None positive | | | |
| 12 Months | 0/9 | | | | |
| 18 Months | 0/10 | | | | |
| Study termination | 3/10 | M. arthriditis | | | |
| 6 Months 12 Months 18 Months | 0/9 0/10 | None positive None positive None positive <i>M. arthriditis</i> | | | |

^a Further evaluation of samples positive for *M. arthritidis* by immunoblot and Western blot procedures indicated that the positive titers may have been due to cross reaction with antibodies of nonpathogenic *Mycoplasma* or other agents. There were no clinical findings or histopathologic changes of *M. arthritidis* infection in animals with positive titers. Accordingly, *M. arthritidis*-positive titers were considered false positives.

APPENDIX I K-RAS MUTATION FREQUENCY AND SPECTRA IN LUNG NEOPLASMS FROM B6C3F₁ MICE EXPOSED TO COBALT SULFATE HEPTAHYDRATE FOR 2 YEARS

Robert C. Sills, Jennifer Neil, H. Lily Hong, John R. Bucher, Gary A. Boorman, and Theodora R. Devereux National Institute of Environmental Health Sciences Research Triangle Park, North Carolina

| Introductio | ON | 34 |
|-------------|---|----|
| MATERIALS A | AND METHODS | 34 |
| RESULTS | 23 | 35 |
| DISCUSSION | 2: | 35 |
| REFERENCES | 2: | 37 |
| TABLE I1 | K-ras Mutations in Lung Neoplasms of B6C3F ₁ Mice | 39 |
| TABLE I2 | K-ras Mutation Profile in Lung Neoplasms of B6C3F ₁ Mice | 39 |

K-RAS MUTATION FREQUENCY AND SPECTRA IN LUNG NEOPLASMS FROM B6C3F₁ MICE EXPOSED TO COBALT SULFATE HEPTAHYDRATE FOR 2 YEARS

Introduction

Lung neoplasms occur in $B6C3F_1$ mice with a typical incidence of 20% in control males and 10% in control females by 2 years of age. Molecular analysis of lung neoplasms for genetic alterations in cancer genes such as the *ras* proto-oncogene provides additional mechanistic information to help distinguish spontaneous neoplasms from chemical-induced neoplasms. For example, chemical-induced neoplasms in mice may have a higher frequency of proto-oncogene activation, particularly by point mutations in codon 12, 13, or 61 of K-*ras* genes (Sills *et al.*, 1995). The frequency of *ras* activation in these neoplasms is often greater than that detected in neoplasms occurring in control animals (Devereux *et al.*, 1991), and there is evidence for chemical specificity in the pattern of mutations. The specific types of oncogene-activating mutations induced by a chemical carcinogen often agree with what is expected based on the DNA adducts formed by the agent (Devereux *et al.*, 1993a). Even for "nongenotoxic carcinogens," patterns of *ras* gene mutations in neoplasms can give clues about the mechanism of tumorigenesis (Devereux *et al.*, 1993b).

MATERIALS AND METHODS

Lung neoplasms: Male and female $B6C3F_1$ mice were exposed to 0, 0.3, 1.0, or 3.0 mg/m³ cobalt sulfate heptahydrate by inhalation for 6 hours per day, 5 days per week for 2 years. At necropsy, lung neoplasms were fixed in 10% neutral buffered formalin, routinely processed, embedded in paraffin, sectioned to a thickness of 5 μ m, and stained with hematoxylin and eosin. Subsequently, six unstained serial sections (10 μ m thick) were prepared from paraffin blocks containing alveolar/bronchiolar adenomas or carcinomas for isolation of DNA for polymerase chain reaction (PCR)-based assays. In order to isolate adequate amounts of DNA, lung neoplasms greater than 1 mm in diameter were identified for analysis. A total of 32 paraffin-embedded neoplasms were examined for genetic alterations in the K-ras gene. This included 26 neoplasms from cobalt sulfate heptahydrate-exposed mice and six neoplasms from control mice.

DNA isolation: The DNA isolation procedure is described in Marmur (1961) and Sills *et al.* (1995). The paraffin-embedded tissue was deparaffinized and rehydrated before digesting with proteinase K (Wright and Manos, 1990). The neoplasm tissue was digested with 10 mg/mL pronase in 1% sodium dodecyl sulfate in TNE buffer (10 mM Tris; 150 mM NaCl; and 2 mM EDTA disodium salt, pH 7.5). DNA was extracted with phenol and chloroform and precipitated with ethanol. DNA was quantified by optical density at 260 nm, and 200 ng/ μ L was used for amplification.

DNA amplification: DNA was amplified by PCR (Saiki et al., 1988; Sills et al., 1995); details of the use of nested primers are described in Devereux et al. (1991, 1993b).

Restriction fragment length polymorphic identification: For identification of K-ras mutations at codon 61, restriction fragment length polymorphism (RFLP) was used, and most of exon 2 surrounding codon 61 was amplified (Sukumuar and Barbacid, 1990). The sense primer used for amplification of exon 2 was 5'-GACATCTTAGACACAGCAGTT-3'. A restriction site for XbaI or TaqI enzyme (New England Biolaboratory, Beverly, MA) is created by the presence of an A to T or A to G mutation in the second base of codon 61. By using this technique, codon 61 CTA and CGA mutations were detected by XbaI and TaqI digestion, respectively; the normal sequence (CAA) of codon 61 is not cut by these enzymes. The reaction

was incubated at 37° C (XbaI) or 60° C (TaqI) for 2 hours. Fifteen μL of the mixture with bromophenol blue dye was loaded onto the 6% acrylamide tris-borate-EDTA (TBE) gel (8 × 8 cm × 1 mm; 15 wells) (Novex, San Diego, CA). The gel was run at 100 volts for 1 hour on the Novex gel electrophoresis unit. Gels were stained with a 5 μ g/mL solution of ethidium bromide for 20 minutes and then destained in distilled water. Ethidium bromide-stained bands were visualized using a 312 nm ultraviolet viewing box and photographed.

"Cold" single-strand conformation polymorphism analysis (SSCP): A mixture consisting of 5 μ L of PCR product (double-stranded DNA), 0.6 μ L of 1M methylmercury hydroxide, 1 μ L of 15% W/V Ficoll (molecular weight 400,000) loading buffer containing 0.25% bromophenol blue and 0.25% xylene cyanol, and 13.4 μ L of 1X TBE buffer (Novex, San Diego, CA) was prepared to yield a total volume of 20 μ L. This nonradioactive mixture was heated to 85° C for 5 minutes and then plunged into ice prior to loading the entire 20 μ L into the gel. A 20% polyacrylamide TBE gel was used for K-ras with the matching gel electrophoresis unit (Novex, San Diego, CA). The buffer chamber was filled with 1.5X TBE buffer. The gel was run at 300 volts in a 5° C cold room until a light blue marker reached the bottom of the gel. A positive control for K-ras mutations and one undenatured DNA control (without methylmercury hydroxide and no heat) were run with unknown samples. Gels were stained with a 0.5 μ g/mL solution of ethidium bromide for 20 minutes and destained in distilled water for 5 minutes. The stained bands were visualized under a UV viewing box and photographed. For identification of K-ras mutation at codon 61, RFLP was used with XbaI enzyme digestion and "cold" SSCP analysis was performed on the same 20% gel.

Direct sequencing: Direct sequencing of the amplified first and second exon of the K-*ras* gene was performed as described by Tindall and Stankowski (1989) using previously described sequencing primers (Devereux *et al.*, 1991).

RESULTS

In order to determine if the cobalt sulfate heptahydrate-induced neoplasms contained a K-ras mutation profile similar to that observed with "spontaneous" neoplasms, sample groups of six neoplasms consisting of adenomas and carcinomas from the chamber control, seven, eight, and 11 neoplasms from the 0.3 mg/m³, 1.0, and 3.0 mg/m³ dose groups, respectively, were evaluated by PCR amplification of K-ras exon 1 or K-ras exon 2 followed by RFLP for the two codon 61 mutations CTA and CGA in the B6C3F1 mouse (Table I1). SSCP was used as an alternative screening method for detection of K-ras mutations in DNA, and mutations were confirmed by direct sequencing. Mutation spectra in codons 12, 13, and 61 of the K-ras gene had some similarity to those identified in spontaneous lung neoplasms.

Of the K-*ras* mutations detected, a higher frequency (5/9, 55%) of G to T transversions was detected at the second base of codon 12 compared to 0/1 (0%) for chamber controls or 1/24 (4%) for NTP historical controls. K-*ras* codon 61 CTA or CGA mutations were not present in the cobalt sulfate heptahydrate-induced lung neoplasms. A trend toward a dose-response relationship in the frequency of K-*ras* mutations was observed in cobalt sulfate heptahydrate-induced lung neoplasms: 14% versus 38% versus 45% for the 0.3, 1.0, and 3.0 mg/m³ doses, respectively (Table I2). There were generally no differences in the mutation frequency or spectra between benign and malignant lung neoplasms (data not shown).

DISCUSSION

In examining the K-ras mutations detected in the cobalt sulfate heptahydrate study, a higher frequency (5/9, 55%) of G to T transversions was detected at codon 12 compared to 0/1 (0%) for chamber controls or 1/24 (4%) for historical controls. These findings are consistent with the work of Zeiger *et al.* (1992), in which cobalt sulfate heptahydrate showed a weakly positive response in *Salmonella typhimurium* strain TA100 in the absence of exogenous metabolic activation as well as with hamster or rat liver S9.

The higher number of G to T transversions at codon 12 is supportive evidence that cobalt sulfate heptahydrate may indirectly damage DNA by oxidative stress. GGT to GTT mutations appear to be infrequent in spontaneous lung neoplasms from B6C3F $_1$ mice (Table II). However, G to T transversions are commonly detected DNA base changes associated with active oxygen species and are consistent with 8-OH-G adducts produced during oxidative damage to DNA (Tchou *et al.*, 1991; Shigenaga and Ames, 1991; Janssen *et al.*, 1993). 8-OH-G is a suspect lesion in the formation of both spontaneous cancers and those induced by various agents such as 4-nitroquinoline oxide, ionizing radiation, KBrO $_3$, and 2-nitropropane (Floyd, 1990; Foley *et al.*, 1993). Thus, cobalt sulfate heptahydrate exposure in B6C3F $_1$ mice may have resulted in the generation of hydroxyl radicals that could have enhanced G to T transversions at the second base of codon 12. Consistent with these findings is the work of Shi *et al.* (1993), in which cobalt sulfate heptahydrate was shown to catalyze the production of oxygen-based free radicals.

The observation of similar frequencies and spectra of mutations in cobalt sulfate heptahydrate-induced alveolar/bronchiolar adenomas and carcinomas is consistent with other studies showing that K-ras activation occurs early and may be an initiating event in murine lung carcinogenesis (Sills *et al.*, 1995). If mutations in the K-ras gene occurred later, an increased frequency of K-ras mutations would be expected in carcinomas. In B6C3F₁ mice exposed to cobalt sulfate heptahydrate, specific K-ras mutations did not correlate with specific morphological patterns or sizes of lung neoplasms, a finding supported by Ohmori (1992).

REFERENCES

Devereux, T.R., Anderson, M.W., and Belinsky, S.A. (1991). Role of *ras* protooncogene activation in the formation of spontaneous and nitrosamine-induced lung tumors in the resistant C3H mouse. *Carcinogenesis* **12**. 299-303.

Devereux, T.R., Belinsky, S.A., Maronpot, R.R., White, C., Hegi, M., Patel, A.C., Foley, J.F., Greenwell, A., and Anderson, M.W. (1993a). Comparison of pulmonary O6-methylguanine DNA adduct levels and K-*ras* activation in lung tumors from resistant and susceptible mouse strains. *Mol. Carcinog.* **8**, 177-185.

Devereux, T.R., Foley, J.F., Maronpot, R.R., Kari, F., and Anderson, M.W. (1993b). Ras proto-oncogene activation in liver and lung tumors from $B6C3F_1$ mice exposed chronically to methylene chloride. *Carcinogenesis* **14**, 795-801.

Floyd, R.A. (1990). Role of oxygen free radicals in carcinogenesis and brain ischemia. *FASEB J.* **4**, 2587-2597.

Foley, J., Ton, T., Maronpot, R., Butterworth, B., and Goldsworthy, T.L. (1993). Comparison of proliferating cell nuclear antigen to tritiated thymidine as a marker of proliferating hepatocytes in rats. *Environ. Health Perspect.* **101**, 199-206.

Janssen, Y.M.W., Van Houten, B., Borm, P.J.A., and Mossman, B.T. (1993). Cell and tissue responses to oxidative damage. *Lab. Invest.* **69**, 261-274.

Marmur, J. (1961). A procedure for the isolation of deoxyribonucleic acid from micro-organisms. *J. Mol. Biol.* **3**, 208-218.

Ohmori, H. (1992). Comparison of K-ras gene mutation among simultaneously occurring multiple urethane-induced lung tumors in individual mice. *Carcinogenesis* **13**, 851-855.

Saiki, R.K., Gelfand, D.H., Stoffel, S., Scharf, S.J., Higuchi, R., Horn, G.T., Mullis, K.B., and Erlich, H.A. (1988). Primer-directed enzymatic amplification of DNA with a thermostable DNA polymerase. *Science* **239**, 487-491.

Shi, X., Dalal, N.S., and Kasprzak, K.S. (1993). Generation of free radicals from model lipid hydroperoxides and H2O2 by Co(II) in the presence of cysteinyl and histidyl chelators. *Chem. Res. Toxicol.* **6**, 277-283.

Shigenaga, M.K., and Ames, B.N. (1991). Assays for 8-hydroxy-2'-deoxyguanosine: A biomarker of in vivo oxidative DNA damage. *Free Radic. Biol. Med.* **10**, 211-216.

Sills, R.C., Hong, H.L., Greenwell, A., Herbert, R.A., Boorman, G.A., and Devereux, T.R. (1995). Increased frequency of K-ras mutations in lung neoplasms from female $B6C3F_1$ mice exposed to ozone for 24 or 30 months. *Carcinogenesis* **16**, 1623-1628.

Sukumuar, S., and Barbacid, M. (1990). Specific patterns of oncogene activation in transplacentally induced tumors. *Proc. Natl. Acad. Sci. USA* **87**, 718-722.

Tchou, J., Kasai, H., Shibutani, S., Chung, M.H., Laval, J., Grollamm, A.P., and Nishimura, S. (1991). 8-Oxogyanine (8-hydroxyguanine) DNA glycosylase and its substrate specificity. *Proc. Natl. Acad. Sci. USA* **88**, 4690-4694.

Tindall, K.R., and Stankowski, L.F., Jr. (1989). Molecular analysis of spontaneous mutations at the *gpt* locus in Chinese hamster ovary (AS52) cells. *Mutat. Res.* **220**, 241-253.

Wright, D.K., and Manos, M.M. (1990). Sample preparation from paraffin-embedded tissues. In *PCR Protocols: A Guide to Methods and Applications* (M.A. Innis, D.H. Gelfand, J.J. Sninsky, and T.J. White, Eds.), pp. 153-158. Academic Press, San Diego, CA.

Zeiger, E., Anderson, B., Haworth, S., Lawlor, T., and Mortelmans, K. (1992). Salmonella mutagenicity tests: V. Results from the testing of 311 chemicals. *Environ. Mol. Mutagen.* **19** (Suppl. 21), 2-141.

TABLE I1 K-ras Mutations in Lung Neoplasms of B6C3F₁ Mice

| | Activated | Codon 12 N=GGT | | | | | | Codon 13 N=GGC | | <u>Codon 61</u> N=CAA | | | |
|------------------------|---|-------------------|-----|---|-----|-----|-----|-------------------|-----|--------------------------|-----|-----|-----|
| Treatment | K-ras (%) | GTT | GAT | | CGT | CTT | ATT | CGC | GAC | CTA | CAT | CAC | CGA |
| Control, Historical | 24/75 (33%) | 1 | 9 | 4 | 0 | 0 | 0 | 3 | 0 | 0 | 4 | 1 | 2 |
| Control, Chamber | 1/6 (17%) | 0 | 0 | 1 | 0 | 0 | 0 | 0 | 0 | 0 | 0 | 0 | 0 |
| Cobalt Sulfate H | Heptahydrate ^a 9/26 (35%) | 5 | 2 | 1 | 0 | 0 | 0 | 1 | 0 | 0 | 0 | 0 | 0 |
| Ozone | 19/27 (70%) | 5 | 3 | 2 | 0 | 0 | 0 | 0 | 1 | 8 | 0 | 0 | 0 |
| 1,3-Butadiene | 6/9 (67%) | 0 | 0 | 0 | 0 | 0 | 0 | 6 | 0 | 0 | 0 | 0 | 0 |
| Tetranitrometha | ne 10/10 (100%) | 0 | 10 | 0 | 0 | 0 | 0 | 0 | 0 | 0 | 0 | 0 | 0 |
| Methylene Chloride | 11/54 (20%) | 1 | 1 | 1 | 0 | 0 | 0 | 1 | 0 | 1 | 1 | 4 | 1 |

^a One animal had two neoplasms of the same type and mutation (GTT) which were counted as one neoplasm. If counted as two neoplasms, the activated K-ras would be 10/27 (37%), and there would be 6 codon 12 GTT mutations.

TABLE I2
K-ras Mutation Profile in Lung Neoplasms of B6C3F₁ Mice

| Treatment Concentration (mg/m³) | | Codon 12 | | | | | | Codon 13 | Codon 61 | | | |
|---------------------------------------|--------------------------------|------------|------------|-----------|------------|-----|-----|--------------|----------|-----------|------------|-----------|
| | Activated K- <i>ras</i> (%) | GTT | GAT | | GGT CGT | CTT | ATT | N=GGC CGC | CTA | | CAA CAC | CGA |
| Chamber and 1 | Historical Co | ontrol | | | | | | | | | | |
| | 25/81 (31%) | 1 (1%) | 9 (11%) | 5 (6%) | 0 | 0 | 0 | 3 (4%) | 0 | 4 (5%) | 1 (1%) | 2 (2%) |
| Cobalt Sulfate | Heptahydrat | te | | | | | | | | | | |
| 0.3 | 1/7 (14%) | 1 (14%) | 0 | 0 | 0 | 0 | 0 | 0 | 0 | 0 | 0 | 0 |
| 1.0 | 3/8 (38%) | 2 (25%) | 0 | 0 | 0 | 0 | 0 | 1 (13%) | 0 | 0 | 0 | 0 |
| 3.0 | 5/11 (45%) | 2 (18%) | 2 (18%) | 1 (9%) | 0 | 0 | 0 | 0 | 0 | 0 | 0 | 0 |
| Total ^a | 9/26 (35%) | 5 (19%) | 2 (8%) | 1 (4%) | 0 | 0 | 0 | 1 (4%) | 0 | 0 | 0 | 0 |

^a One animal had two neoplasms of the same type and mutation (GTT) which were counted as one neoplasm. If counted as two neoplasms, the activated K-ras would be 10/27 (37%), and there would be 6 codon 12 GTT mutations.

APPENDIX J IMPACT OF HELICOBACTER HEPATICUS INFECTION IN B6C3F₁ MICE FROM 12 NTP 2-YEAR CARCINOGENESIS STUDIES

James R. Hailey¹, Joseph K. Haseman¹, John R. Bucher¹, Ann E. Radovsky¹, David E. Malarkey², Richard T. Miller², Abraham Nyska¹, and Robert R. Maronpot¹

¹National Institute of Environmental Health Sciences Research Triangle Park, North Carolina

²Department of Microbiology, Pathology, and Parasitology College of Veterinary Medicine North Carolina State University Raleigh, North Carolina

| ARSTRACT | | 242 |
|----------|---|-------------|
| | ON | 242 |
| | AND METHODS | 243 |
| | D DISCUSSION | 245 |
| | S | 252 |
| Table J1 | Incidence of <i>Helicobacter hepaticus</i> -Associated Hepatitis in Control B6C3F ₁ Mice | |
| | from Nine NTP 2-Year Studies | 256 |
| TABLE J2 | Identification of Helicobacter hepaticus with PCR-RFLP-Based Assays | |
| | in Control B6C3F ₁ Mice from 32 NTP 2-Year Studies | |
| | and Three NTP 13-Week Studies | 256 |
| TABLE J3 | Comparison of Neoplasm Incidences in Control B6C3F, Mice | |
| | from Helicobacter hepaticus-Affected and Unaffected NTP 2-Year Studies | 257 |
| TABLE J4 | Liver Neoplasm Incidences and Body Weights of Control B6C3F ₁ Mice | |
| | in Relation to Study Start Dates of Helicobacter hepaticus-Affected | |
| | and Unaffected NTP 2-Year Studies | 258 |
| TABLE J5 | Association of Liver Neoplasm Incidence | |
| | and Severity of Helicobacter hepaticus-Associated Hepatitis | |
| | in Control B6C3F ₁ Mice from Nine Affected NTP 2-Year Studies | 259 |
| Table J6 | H-ras Codon 61 AAA Mutations in Spontaneous Liver Neoplasms | |
| | in Control B6C3F ₁ Mice from Helicobacter hepaticus-Affected | |
| | and Unaffected NTP 2-Year Studies | 259 |
| TABLE J7 | Proliferating Cell Nuclear Antigen Labeling Indices in the Liver | |
| | of Control B6C3F ₁ Mice | 260 |
| TABLE J8 | Summary of Target Sites of Carcinogenicity in B6C3F ₁ Mice | |
| | from NTP 2-Year Studies with Helicobacter hepaticus-Associated Hepatitis | 26 1 |

IMPACT OF HELICOBACTER HEPATICUS INFECTION IN B6C3F₁ MICE FROM 12 NTP 2-YEAR CARCINOGENESIS STUDIES

ABSTRACT

Male and female B6C3F₁ mice from 12 NTP 2-year carcinogenesis studies were found to be infected with *Helicobacter hepaticus*. Many of the male mice from nine of these studies ("affected" studies) had an associated hepatitis. The current evaluations were performed in an attempt to determine if the data from the *H. hepaticus*-affected NTP B6C3F₁ mouse studies were compromised and unsuitable for cancer hazard identification. The incidences of neoplasms of the liver (both hepatocellular neoplasms and hemangiosarcoma), but not of other organs in control male B6C3F₁ mice, were found to be increased in affected studies compared to control males from unaffected studies. The increased incidence of hepatocellular neoplasms was observed in those males exhibiting *H. hepaticus*-associated hepatitis. Other observations further differentiated control male mice from affected and unaffected studies. H-ras codon 61 CAA-to-AAA mutations were less common in liver neoplasms in males from affected studies compared to historical and unaffected study controls. In addition, increases in cell proliferation rates and apoptosis were observed in the livers of male mice with *H. hepaticus*-associated hepatitis. These data support the hypothesis that the increased incidence of liver neoplasms is associated with *H. hepaticus* and that hepatitis may be important in the pathogenesis. Therefore, interpretation of carcinogenic effects in the liver of B6C3F₁ mice may be confounded if there is *H. hepaticus*-associated hepatitis.

Introduction

Helicobacter-Induced Diseases

Since the bacterium *H. pylori* was isolated from humans in 1983, numerous *Helicobacter* species have been identified in several laboratory and domestic animal species. Their pathogenicity varies, with some species inducing significant disease while others appear merely to colonize the gastrointestinal tract. *H. pylori* is known to cause chronic gastritis and peptic ulcers in humans (Marshall and Warren, 1984; Graham, 1989; Lee *et al.*, 1993) and, more recently, has been linked to adenocarcinoma and mucosa-associated lymphoma of the stomach (Fox *et al.*, 1989; Nomura *et al.*, 1991; Parsonnet *et al.*, 1991; Wotherspoon *et al.*, 1993). Based on epidemiological and pathology findings, the International Agency for Research on Cancer (1994) has classified *H. pylori* as a group 1 carcinogen in humans. *H. hepaticus* is associated with an increase in liver neoplasm incidences in A/JCr mice (Ward *et al.*, 1994a; Fox *et al.*, 1996).

H. hepaticus commonly colonizes the gastrointestinal tract of many strains of mice from many sources (Fox et al., 1994; Ward et al., 1994b; Shames et al., 1995). It has been shown to be pathogenic, with hepatitis highly prevalent in some strains of mice (A/JCr, BALB/cAnNCr, C3H/HeNCr, SJL/NCr, and SCID/NCr) (Ward et al., 1994b). Intestinal colonization does not necessarily result in subsequent hepatitis, and the conditions that lead to migration of the organism from the intestine to the liver have not been determined. H. hepaticus appears to reside primarily within the bile canaliculi. Male mice were reported to have a greater incidence and severity of hepatitis than female mice, and this finding occurred in NTP studies as well. The recently identified H. bilis, like H. hepaticus, colonizes the biliary tract, liver, and intestine of mice. While H. bilis has been identified in animals with chronic hepatitis, whether it caused the hepatitis is not known (Fox et al., 1995).

The pathogenesis of *H. hepaticus*-induced disease has not been fully characterized. In susceptible strains of mice, *H. hepaticus* can cause acute, focal, nonsuppurative, necrotizing hepatitis, which progresses to chronic, active hepatitis characterized by minimal necrosis, hepatocytomegaly, oval cell hyperplasia, and

cholangitis. *H. hepaticus* has been found to possess high levels of urease (Fox *et al.*, 1994). *H. hepaticus* is often isolated from the cecum and colon but is not necessarily isolated from the liver of A/JCr mice, even though these animals develop severe hepatitis. Culture supernatants from several strains of *H. hepaticus* and several other *Helicobacter* species were shown to cause cytopathic effects in a rodent hepatocyte cell line (Taylor *et al.*, 1995). Ward *et al.* (1996) suggested that autoimmunity may play a role in the progressive hepatitis and carcinogenesis in livers infected with *H. hepaticus*.

NTP Infectious Disease Surveillance

In 1993, during the histological evaluation of an NTP 2-year study, pathologists identified a constellation of liver lesions (hepatitis) in control and treated male mice that was consistent with what would later be described in mice infected with *H. hepaticus* (Ward *et al.*, 1993, 1994a; Fox *et al.*, 1994). Subsequently, pathology results from all mouse studies begun since 1984 (67 two-year studies) were reviewed for diagnoses of the characteristic hepatitis; the lesions were identified in nine studies (NTP, 1998a,b,c,d,e,f). Silver stains revealed helical bacteria consistent with *Helicobacter* present in the liver of male mice in the nine studies.

Every reasonable measure is taken to prevent the occurrence of infectious diseases during NTP 2-year carcinogenicity studies. When infections occasionally occur, care is taken to identify the causal agent and its source, measures are taken to ensure that animals in later studies will not be infected, and the potential impact on biological parameters (primarily neoplastic endpoints) important in interpretation of the study is determined. To date, animals (control and treated) from a few studies have had a mild pulmonary inflammatory response presumed to be caused by an infectious agent. In other studies, there have been utero-ovarian infections with *Klebsiella* sp. (Rao *et al.*, 1987) and fungal infections of the nasal cavity. For scientifically valid reasons, interpretation of chemical-related effects was not considered significantly compromised in any of these studies. Unlike the previous infections, *H. hepaticus* involves the liver, the major metabolic organ, and has been associated with an increase in incidences of liver neoplasms in the A/JCr mouse (Ward *et al.*, 1994a). Therefore, when the contemporary epizootic of *H. hepaticus* infection in the United States affected several NTP studies, use of the data for hazard identification was questioned. The first step was to determine the extent of the infection within NTP studies and then evaluate the impact the infection had on biological parameters important in interpretation of the carcinogenic potential of test chemicals.

MATERIALS AND METHODS

Histologic Examination

Studies in which mice were potentially infected with *H. hepaticus* were identified by reviewing the summary pathology tables for characteristic diagnoses: oval and/or biliary epithelial hyperplasia, hepatocyte enlargement (often diagnosed as karyomegaly), chronic inflammation, and regenerative hyperplasia. All 13-week and 2-year studies begun by the NTP since 1984 and for which complete pathology data were available (67 two-year studies) were examined. Eight contemporary studies in which the characteristic lesions were not identified from pathology tables were randomly selected for histologic reevaluation. Slides containing sections of hematoxylin- and eosin-stained livers from 20 to 25 control and 20 to 25 high-dose male mice from each of seven 2-year studies and one 13-week study (10 animals from each group) were reexamined microscopically for the presence of hepatitis potentially related to *H. hepaticus* infection. Hepatitis consistent with that observed with *H. hepaticus* infection was not observed in any of these studies.

Liver sections from five or more animals from each of nine 2-year studies in which hepatitis was observed were prepared using the Warthin-Starry silver stain or Steiner's modification to identify silver-positive helical bacteria.

PCR-RFLP Detection of Helicobacter DNA

Assays based on polymerase chain reaction-restriction fragment length polymorphism (PCR-RFLP) were conducted at the NIEHS (Malarkey et al., 1997) and the University of Missouri Research Animal Diagnostic and Investigative Laboratory (MU-RADIL) (Riley et al., 1996) on liver tissue from approximately 20 animals from each of 32 NTP 2-year studies (including the nine affected studies) and three NTP 13-week studies. The majority of these studies were selected because they were begun at approximately the same time (1988-1990) as the nine affected studies. Also, two earlier studies (1984-1985; mouse life-span and p-nitroaniline studies) and one later study (1993; methyleugenol) were selected. The mouse life-span study was designed to evaluate the incidences of spontaneous changes associated with age; therefore, there is no NTP Technical Report. Pathology peer review is not complete for the methyleugenol study, and the NTP Technical Report (NTP, 1998g) has not been completed. Frozen tissue was available from 22 of these studies, while only formalin-fixed tissue was available for the remaining ten 2-year studies and the three 13-week studies. Most of the assays were conducted by MU-RADIL, which used *Helicobacter* genusspecific primers; MU-RADIL used restriction endonucleases on a subset of positives to determine if the species was H. hepaticus. DNA was isolated from frozen liver samples with a QIAamp Tissue Kit (Qiagen Inc., Chatsworth, CA) according to the manufacturer's recommendations or routine phenol/chloroform extraction (Malarkey et al., 1997). DNA content and purity were determined spectrophotometrically by measuring the A_{260}/A_{280} optical density ratio. To isolate DNA from paraffin-embedded samples, five 10- μm sections were washed twice with 1 mL xylene and twice with 500 µL ethanol. Tissues were then dried within a vacuum centrifuge prior to DNA isolation as described above. Routine measures were taken to avoid contamination at every step from tissue collection to PCR amplification, and concurrently run controls without DNA were consistently negative.

Statistical Analyses

Multiple regression procedures were used to compare control neoplasm rates in the nine affected studies with the 26 unaffected contemporary studies which had no histologic evidence of *H. hepaticus*-associated liver disease. While frozen liver tissue was unavailable from 13 of these 26 studies, none showed the hepatitis indicative of *H. hepaticus* and thus were assumed to be unaffected. Potential confounding factors such as body weight, date study was begun, route of administration, and animal supplier were included as covariables in the statistical analysis.

Analysis for H-ras Codon 61 CAA-to-AAA Mutations

For analyses of formalin-fixed tissue, three to five unstained serial sections (10 µm thick) were cut from paraffin blocks containing hepatocellular adenomas or carcinomas. Paraffin-embedded tissues were deparaffinized and rehydrated prior to being digested with proteinase k overnight at 55° C to isolate DNA. Frozen tissues were digested with 10 mg/mL pronase in 1% sodium dodecyl sulfate in TNE buffer (10 mM TRIS, 150 mM NaCl, and 2 mM EDTA; pH 7.5) overnight at 37° C; DNA was isolated by phenol chloroform extraction and precipitated with ethanol (Marmur, 1961; Sills *et al.*, 1995).

Nested primers were used for amplification of exon 2 of H-*ras* by PCR. The outer primers were 5'-CCA CTA AGC CTG TTG TGT TTT GCA G-3' (forward primer) and 5'-CTG TAC TGA TGG ATG TCC TCG AAG GA-3' (reverse primer). The inner primers (second round of amplification) were 5'-GAC ATC TTA GAC ACA GCA GTT-3' (forward primer) and 5'-GGT GTT GTT GAT GGC AAA TAC-3' (reverse primer). Although the normal sequence of codon 60 is GCT, the forward PCR primer is made with a T at the penultimate 3' base to create the restriction site for Mse1.

A nonradioactive RFLP method was employed to identify CAA-to-AAA mutations in the H-ras gene at codon 61 in liver neoplasms (Lee and Drinkwater, 1995). This was based on Mse1 enzyme restriction cutting only the sequence 5'-TTAA-3'. Thus, Mse1 will detect C \rightarrow A conversion mutation at the first position of codon 61.

Analysis of PCNA and Apoptosis

Detailed methods are included in a report by Nyska *et al.* (1997). Cell proliferation was assessed in nonneoplastic areas of the liver, kidney, and lung by determining a PCNA S-phase labeling index (the percentage of cells in S phase). The identification of apoptotic cells was based on morphologic criteria (Garewal *et al.*, 1996; Goldsworthy *et al.*, 1996) and confirmed immunohistochemically by the terminal deoxynucleotidyl transferase-mediated dUTP-biotin nick end labeling (TUNEL) procedure (Gavrieli *et al.*, 1992).

RESULTS AND DISCUSSION

Identification of *H. hepaticus* Infection in NTP Studies

Determining the extent of *H. hepaticus* infection involved a three-pronged approach of histologic evaluation, silver stains, and PCR-RFLP based assays; all were necessary because of the limitations identified for each. In NTP studies, and as reported in other studies (Ward *et al.*, 1994b), there were no obvious clinical signs of infection, and the only significant histologic lesion (hepatitis) was observed in the liver, primarily in males. Therefore, summary pathology tables were reviewed to identify studies that may have been affected by *H. hepaticus*-associated hepatitis. Male mice from nine studies were identified (Table J1) as having the hepatitis. Eight of the nine studies were begun during a time span of about 6 months (July 1990 to January 1991), while the other study was begun much earlier (October 1988). The hepatitis was not observed in any 13-week studies. Use of histologic evaluation for identification of infected animals has limitations, however. It is somewhat insensitive, as *H. hepaticus* has been cultured and identified by PCR-RFLP methods within livers of animals with no histological evidence of infection (Fox *et al.*, 1998). This may be explained in part by the limited sampling (two liver sections) and the sometimes focal nature of *H. hepaticus*-associated hepatitis. Also, while in the more severely affected animals the hepatitis appears somewhat characteristic, component lesions of the hepatitis are not pathognomonic, and, when the hepatitis is subtle in 2-year old animals, it is more difficult to recognize or attribute to *H. hepaticus*.

Within affected studies, the incidences of the hepatitis in male mice varied from 16% to 78% (Table J1). While generally mild to moderate, the hepatitis varied in severity from barely detectable in some animals to extensive liver involvement and regeneration in others. Only a few females were identified as having the characteristic hepatitis (Table J1). In general, the incidences and severities of *H. hepaticus*-associated hepatitis were similar between control and treated groups. This constellation of nonneoplastic liver lesions, while not pathognomonic, was certainly suggestive of an *H. hepaticus* infection, particularly when observed in control animals. Characteristic lesions included proliferation of oval and/or biliary epithelial cells, hepatocyte enlargement (diagnosed as karyomegaly), and chronic inflammation. In many instances, areas of regenerative hyperplasia were identified within diseased liver.

Helicobacter spp. are not usually observed on routine histologic examination of hematoxylin and eosin-stained sections of liver. The methods for confirmation of infection with Helicobacter include Warthin-Starry silver stain or Steiner's modification (Garvey et al., 1985) of this stain for direct microscopic observation of the organisms in tissue; however, this can be a relatively insensitive technique when few organisms are present. In most instances, histologic differentiation between Helicobacter species is not possible. Speciation can usually be accomplished with electron microscopy, but this technique is both time consuming and labor intensive. Microbiologic culture of feces, cecal smears, and fresh or frozen liver is also possible. Currently, assays involving amplification of the DNA of the organism using PCR are the most rapid and perhaps the most sensitive methods of detection, and the use of restriction endonucleases has allowed a determination of the species present. PCR-based methods also can be used on feces, cecal contents, or liver homogenates and are most sensitive when using fresh or frozen tissue (Riley et al., 1996; Malarkey et al., 1997).

Using Warthin-Starry silver stains or Steiner's modification on the livers of five or more animals per study, helical bacteria (*Helicobacter*) were identified in animals from the nine affected studies. In some animals, helical bacteria were numerous, suggesting a heavy bacterial burden in these infected animals. However, even in these animals with abundant organisms, few to none were observed in proliferative hepatic lesions such as foci and neoplasms. Helical bacteria were not identified in approximately 25% of males with moderate hepatitis and were rarely identified in males without hepatitis or in females. The absence of identification of helical organisms by silver stains does not preclude infection, nor does the presence of organisms confirm *H. hepaticus*. Based upon current knowledge, however, the characteristic liver lesions in B6C3F₁ mice, coupled with the presence of silver-positive helical organisms, are highly suggestive of *H. hepaticus* infection.

As the NTP evaluation evolved, PCR-based assays were developed that appeared more sensitive than histologic evaluation and silver stains for identification and speciation of *Helicobacter*. Therefore, PCR-RFLP-based assays were used to confirm the presence of pathogenic *Helicobacter* (primarily *H. hepaticus*) within the nine affected studies and to determine whether there was *H. hepaticus* infection in other NTP studies. Unfortunately, none of the PCR-based assays had been specifically developed for, or proven reliable for use with, formalin-fixed tissue. Frozen tissue was available from a limited number of animals from a limited number of NTP studies, including only three of the nine affected studies. Furthermore, available frozen liver was almost always limited to tissue from a neoplasm, and, based upon results obtained with silver stains, organisms are generally not readily observed within proliferative hepatic lesions, even when organisms are abundant in adjacent liver tissue. Because the availability of frozen tissue was limited, a PCR-RFLP-based assay was developed and evaluated (Malarkey *et al.*, 1997) for use with frozen or formalin-fixed tissue.

The NIEHS and MU-RADIL laboratories conducted PCR-RFLP-based assays on 32 NTP 2-year studies and three NTP 13-week studies (data not shown); frozen tissues from 22 of the 2-year studies were available. All three bioassays in which hepatitis was identified and for which frozen tissue was available were positive for *H. hepaticus* by the PCR-RFLP-based assays (Table J2). At a third laboratory, *H. hepaticus* was also cultured from the liver tissue of animals in one of these studies (Fox *et al.*, 1998). Formalin-fixed tissues from two of the three studies were evaluated and were also positive; these tissues had been fixed in formalin for less than 48 hours. In the other six affected studies, for which only formalin-fixed tissue was available, *H. hepaticus* was identified in only 1 of 120 animals (Table J2). This decreased sensitivity was considered to be related to the prolonged formalin fixation (Malarkey *et al.*, 1997) rather than proof of an absence of *H. hepaticus*. The presence or absence of *H. hepaticus* apparently cannot be confirmed with current PCR-RFLP-based assays in liver that has been fixed in formalin for long periods (weeks or months). In the three 13-week studies with formalin-fixed tissue, only 1 of 30 animals was positive for *H. hepaticus*.

Within the three affected, PCR-RFLP-positive 2-year studies, *H. hepaticus* was often identified by PCR in frozen livers of mice that had no overt hepatitis. In fact, based upon the combined data from two studies (including PCR results from three laboratories), of 57 animals without characteristic liver lesions, 13 of 24 male mice (54%) and 17 of 33 female mice (52%) were positive for *H. hepaticus*. Furthermore, *H. hepaticus* was identified by PCR in frozen liver of several animals from three "unaffected" studies in which hepatitis typical of that associated with *H. hepaticus* was not observed (Table J2). Apparent variability occurs between various strains of mice and between individual mice from affected studies in developing hepatitis in response to *H. hepaticus* infection. One would assume that, within affected studies, most or all animals have been exposed to the organism, and even animals resistant to developing hepatitis may have organisms within the liver. This assumption is supported by the fact that animals without hepatitis are often positive with PCR-RFLP-based assays. Therefore, although alternative explanations are possible, the three PCR-RFLP-positive studies in which liver lesions are absent are assumed to be true positives. In fact, helical organisms were identified with a silver stain in one animal from one of these studies (Malarkey *et al.*, 1997). Therefore, in addition to assessing the affect of H. hepaticus in the nine affected 2-year

studies, the significance of a positive PCR-RFLP assay for *H. hepaticus* in the absence of liver lesions is also an important question.

Inconsistent Results with PCR-Based Methods

As with any technique, the PCR-RFLP-based assays have limitations even when used to assay fresh and frozen tissue. One assessment of the variability in results of PCR and serologic analyses for *Helicobacter* among three commercial laboratories revealed significant inconsistencies (Dew *et al.*, 1997). Others (J.M. Ward and J. Thigpen, personal communications) have obtained similarly inconsistent results when sending replicate samples to different laboratories. Though the number of samples evaluated by both the NIEHS and MU-RADIL laboratories was limited, there was good, but not complete, correlation of PCR-RFLP results. Also, within the affected studies, the PCR assays were not positive in some animals with liver disease. This result may be explained, in part, by the fact that the only frozen tissues available were neoplasms; as described above, neoplasms are expected to have fewer organisms.

Analysis of *H. hepaticus*-Affected and Unaffected Studies for Incidence of Common Neoplasms

To determine whether the incidences of various neoplasms were different between control groups from affected and unaffected studies, the nine affected studies were compared to 26 unaffected studies begun at relatively similar times (Table J3). There were no statistically significant differences in body weight or survival among the affected and unaffected studies. The neoplasms evaluated represent those that occurred at high enough incidences in various organs for statistically significant differences to be detected. Using multiple regression procedures, male mice in the nine affected studies were demonstrated to have a significantly (P < 0.05) increased incidence of only two neoplasm types, both of which were in the liver (hepatocellular neoplasms and hemangiosarcoma), when compared to the unaffected studies. Because of these differences, there was also a corresponding significant difference in the overall incidence of malignant neoplasms (all sites) as well as in the overall proportion of neoplasm-bearing animals. No other tissue site showed a significant difference in the incidence of neoplasms. For female mice, the slightly increased incidence of hepatocellular neoplasms observed in the affected studies was not statistically significant.

This seemingly simple analysis is complicated by several potential confounding variables. There have been coordinate, time-related increases in body weight and in the incidence of liver neoplasms in mice in NTP studies (Haseman, 1992). Table J4 presents the liver neoplasm incidences in relation to the dates the studies began and clearly shows the increases in liver neoplasm incidences and body weights (Seilkop, 1995). In assessing differences in neoplasm incidences between *H. hepaticus*-affected and unaffected studies, the most relevant comparison would be between studies begun at approximately the same time. The starts of 20 of the 26 unaffected studies were clustered near the early part of the time frame (April 1988 to June 1990), while the starts of the affected studies were clustered toward the later end, with eight of the nine studies begun between July 1990 and January 1991; incidences of liver neoplasms in these later studies are expected to be higher based on trends in body weight alone. While the slightly increased incidences of liver neoplasms observed in female control mice in the nine affected studies is likely due to clustering in time, clearly, this alone cannot account for the increased liver neoplasm incidences observed in control male mice in the affected studies (Table J3).

Ideally, unaffected studies used in the above comparison should not only be free of histologic evidence of infection with *H. hepaticus* but should be confirmed as negative by PCR assays. Thirteen of these 26 studies could not be confirmed as negative by PCR because frozen tissue was not available; however, *H. hepaticus*-associated hepatitis was not present in any of the 26 studies. Because these and other data reported to date suggest that hepatitis is associated with neoplasm development in the liver, it seems reasonable to include those 13 studies, unconfirmed by PCR, in this analysis. The majority of the 13 studies confirmed as negative by PCR were begun much earlier than the clearly affected studies, and, therefore, comparing them alone to the nine affected studies is not reasonable. Although not presented here, a number

of comparisons were made with various groupings of studies based on the degree of confidence in their infection status. Although the outcomes of the various comparisons varied somewhat, incidences of hepatocellular neoplasms and hemangiosarcomas of the liver were consistently increased in control male mice from affected studies compared to control males from unaffected studies. Significantly increased liver neoplasm incidences generally were not observed in females. Importantly, the following data corroborate the findings and association with *H. hepaticus* identified in these analyses.

Analysis of Hepatitis-Positive and Hepatitis-Negative Mice for Liver Neoplasm Incidence

Several infectious agents known to be associated with increased incidences of neoplasms cause chronic inflammation in the target tissue or organ. It is commonly hypothesized that this inflammatory process may cause or contribute to the development of neoplasms. One approach to address this was to stratify the mice from the affected studies according to the severity of hepatitis and examine liver neoplasm incidences in relation to these groupings. Thus, animals within the nine affected studies were placed into three groups: 1) animals with mild to moderate hepatitis considered related to H. hepaticus infection (+), 2) animals with minimal to mild hepatitis that may have been associated with H. hepaticus (+), and 3) animals with no hepatitis that was considered to be associated with H. hepaticus (-). Within these groupings, the incidence of liver neoplasms was significantly increased (P < 0.05) in males with mild to moderate H. hepaticus-associated hepatitis (+) when compared to animals without such hepatitis (Table J5). The neoplasm incidence in animals with minimal lesions (\pm) was also increased. The liver neoplasm incidence in males without hepatitis (58%) was similar to the incidence (54.8%) in males from the 26 unaffected studies (Table J3). This analysis clearly suggests an association of H. hepaticus-associated hepatitis with increased liver neoplasm incidences. Females showed a similar trend, albeit not significant; however, these comparisons are weak because of the low numbers of females with hepatitis.

Analysis of H-ras Oncogene Mutations in Liver Neoplasms in Mice from Affected and Unaffected Studies

Liver neoplasms commonly occur in control $B6C3F_1$ mice in 2-year studies. In the historical database of 333 male and female mice with liver neoplasms, 106 (32%) had H-ras codon 61 CAA-to-AAA mutations (Maronpot $et\ al.$, 1995). This historical control database is composed primarily of male data; however, adequate numbers of females have been assayed, and there was no significant difference in the incidences of CAA-to-AAA mutations between males and females.

In an attempt to examine further whether H. hepaticus infection had an effect on the development of hepatocellular neoplasms, neoplasms from control male mice from selected affected (NTP, 1998a,b,c) and unaffected (NTP, 1993, 1998h) studies were evaluated for H-ras codon 61 CAA-to-AAA mutations (Table J6). Only 6% (2/33) of the hepatocellular neoplasms from control males with hepatitis from three affected studies had this mutation. This percentage is significantly (P< 0.01) less than the 32% (11/34) observed in males from the two unaffected studies and less than the 32% (106/333) that occurred in historical control animals. In addition, neoplasms from males without hepatitis from the affected, PCR-positive triethanolamine study (NTP, 1998a) and the unaffected, PCR-positive methyleugenol study (NTP, 1998g) were evaluated; the incidences of mutations in those groups were 3/14 (21%) and 2/17 (12%), respectively.

Neoplasms from control female mice (none had hepatitis) from affected and unaffected studies were evaluated for the CAA-to-AAA mutation (Table J6). The mutation rate was low in both the affected studies (1/25; 4%) and the unaffected study (1/11; 9%) when compared to the 32% observed in the historical control groups.

The finding of a different H-*ras* mutation profile in neoplasms of male mice from affected studies tends to support the association of increased neoplasm incidences with *H. hepaticus*, although there is no mechanistic understanding behind this observation. In a study of *H. hepaticus*-infected A/JCr mice, *ras* mutations were

not detected in the 25 hepatocellular neoplasms analyzed using a PCR/single-strand conformation polymorphism assay (Sipowicz *et al.*, 1997). Because of the low spontaneous rate of liver neoplasms in the A/JCr mouse, there are few or no conclusive data on *ras* mutations in uninfected animals, however. Point mutations at codons 12, 13, and 61 of the Ki-, Ha- and N-*ras* genes were not identified in 45 early gastric carcinomas in humans, whether or not *H. pylori* was present (Craanen *et al.*, 1995). If the increased incidence of hepatocellular neoplasms is associated with hepatitis, as many suspect, then one would expect the neoplasms from animals without hepatitis to have a similar mutational profile as that of the historical controls. The data do not provide a clear answer, because the hepatitis-free males from the affected triethanolamine study (NTP, 1998a) and the males from the methyleugenol study (NTP, 1998g), which were positive by PCR but lacked hepatitis, had mutation frequencies between those of the unaffected controls and the hepatitis-positive mice. Furthermore, mutations in neoplasms from females, none of which had hepatitis, from two affected and one unaffected study were very low compared to the historical controls. These findings were unexpected, and their significance is not understood.

H. hepaticus-Associated Alterations in Cell Kinetics

Studies evaluating cell kinetics were completed to explore further the link between hepatitis and the increased incidence of liver neoplasms (Table J7; Nyska et al., 1997). One of the major objectives was to determine whether there were differences between PCNA labeling indices in the livers of animals with hepatitis from three affected studies, cobalt sulfate heptahydrate, chloroprene, and triethanolamine (NTP, 1998a,b,c), compared to animals without hepatitis, whether from the same three affected studies or from an unaffected study, 1-trans-delta9-tetrahydrocannabinol (NTP, 1996). Male mice with hepatitis from the three affected studies had a significantly increased (P< 0.001) labeling index, with a 24-fold increase over males from the unaffected study and a sixfold increase over males without hepatitis from the same three affected studies (Table J7). The labeling index increase in these mice was substantial and was considered biologically significant. Male mice without hepatitis from the three affected studies had a significantly greater labeling index (increased fourfold) than male mice from the unaffected study (Table J7). The significance of this finding is uncertain, as differences of a similar magnitude were observed in other comparisons. For example, the labeling index of females from the unaffected 1-trans-delta9-tetrahydrocannabinol study (Table J7; NTP, 1996) was increased fivefold over females from the PCR-positive, hepatitis-negative scopolamine hydrobromide trihydrate study (NTP, 1997). Such differences may be within the limits of normal variability for 2-year-old animals.

A second objective of the cell proliferation studies of the liver was to determine if labeling indices were increased in animals from the PCR-positive, hepatitis-negative methyleugenol (NTP, 1998g), scopolamine hydrobromide trihydrate (NTP, 1997), and mouse life-span studies compared to an unaffected PCR-negative and hepatitis-negative 1-trans-delta⁹-tetrahydrocannabinol study (NTP, 1996). The scopolamine hydrobromide trihydrate study was evaluated and included in the study by Nyska *et al.* (1997), while the methyleugenol and mouse life-span studies were completed later and are included in Table J7. The labeling indices of males from two of these three studies were almost identical to those of males from the unaffected study. However, the labeling index of males from the mouse life-span study is increased approximately fivefold over that of males from the unaffected study as well as fivefold over the labeling indices of males from the two like studies of scopolamine hydrobromide trihydrate and methyleugenol. This finding suggests that the increase observed in the mouse life-span study is not attributable to the presence of *H. hepaticus*, as two other studies also positive for *H. hepaticus* did not show a similar increase.

The cell proliferation data for the liver from NTP studies are consistent with data from a study by Fox *et al.* (1996) in which cell proliferation indices were evaluated at 8, 10, and 13 months in the A/JCr mouse, which is generally believed to be more susceptible to *H. hepaticus*-associated hepatitis than the B6C3F₁ mouse. In the study by Fox *et al.* (1996), cell proliferation rates were significantly increased at all time points in males. Some increases were observed in females in that study but did not reach statistical significance. An increased

incidence of hepatocellular neoplasms was observed only in the males. Though liver lesions were observed in females in that study, they were less severe than those in males.

In addition to the liver, cell proliferation indices (PCNA) were evaluated in the kidneys and lungs of male and female mice in affected studies versus those in unaffected studies (Nyska *et al.*, 1997). No apparent effect of *H. hepaticus* infection or the presence of hepatitis on PCNA indices was observed for the kidneys or lungs.

Apoptosis (programmed cell death) is another important parameter in evaluations of cell kinetics. The apoptotic index in the liver of male mice with hepatitis from an affected study, cobalt sulfate heptahydrate (NTP, 1998b), was significantly (P < 0.01) greater than that observed in males from the unaffected 1-transdelta⁹-tetrahydrocannabinol study and the PCR-positive, hepatitis-negative scopolamine hydrobromide trihydrate study (Nyska *et al.*, 1997). For females, there were no significant differences among the three studies.

Two 13-week studies which were begun during the same time as the nine affected studies were randomly selected for evaluation of PCNA indices. H. hepaticus was not identified in either of the studies by PCR-RFLP; however, as with all NTP 13-week studies, only tissue fixed in formalin for an unspecified period was available. Because of this, no true negative control group was available; therefore, the labeling index of these 19- to 20-week-old animals was compared to values cited in the literature (Eldridge and Goldsworthy, 1996) for 20-week-old B6C3F $_1$ mice. The labeling index in the NTP studies clearly was not increased (data not shown).

The Impact of *H. hepaticus* on the Interpretation of 2-Year Carcinogenesis Studies

Increases in the incidences of neoplasms are associated with a number of infectious agents. The chronic inflammation caused by these agents has been hypothesized to be important in the pathogenesis of the increased neoplasm incidences (e.g., gastric cancer associated with *H. pylori*). The increased incidences of liver neoplasms in male mice from the nine affected NTP studies were observed in the animals with *H. hepaticus*-associated hepatitis. Neoplasms from males with hepatitis tended to have an *H-ras* mutation profile different from that of animals from unaffected studies. Further, cell replication rates at 2 years were significantly higher in males with hepatitis compared to those in males without hepatitis. The data suggest that *H. hepaticus*-associated hepatitis is associated with the increased incidences of liver neoplasms in the male B6C3F₁ mouse. Therefore, the most important consideration in evaluating the impact of *H. hepaticus* infection on the interpretation of study results appears to be the presence or absence of significant hepatitis.

For any carcinogenicity study, data within and specific to the individual study provide the greatest basis for an accurate interpretation. However, it is prudent to consider and evaluate all data or information which may affect the interpretation. Based upon the data presented in this and other reports, general guidelines emerge that may be useful in interpreting potential chemical-associated carcinogenic effects in H. hepaticus-infected $B6C3F_1$ mice. In a study with sufficient evidence of H. hepaticus-associated hepatitis (> 10% of the animals having the characteristic hepatitis may be a reasonable guideline), interpretation of increased incidences of liver neoplasms (hepatocellular neoplasms and hemangiosarcoma) of male mice is considered to be potentially confounded.

Altered chemical uptake and metabolism, due to the intestinal load of *H. hepaticus* and to *H. hepaticus* associated liver disease, respectively, are possible reasons for considering that the male mouse response to chemical administration at sites other than the liver should also be considered confounded. Data do not currently exist that definitively answer this question. In this group of nine studies, however, there is no evidence to suggest that affected mice responded to chemical treatment in organs other than the liver in a manner different from mice in nonaffected studies. Within each study, there was excellent concordance in chemical-associated neoplasms between the male mice and the females, which had little or no hepatitis

(Table J8). Furthermore, analyses indicate that *H. hepaticus* is not associated with neoplastic responses outside the liver; incidences of neoplasms at sites other than the liver were not different between control groups from affected and unaffected studies (Table J3). Cell replication rates in two major organs (lung and kidney) also were not increased in control groups from affected studies compared to those from unaffected studies.

One of the more difficult issues to address is whether interpretation of a treatment-related increase in liver neoplasm incidences in the female mouse is confounded when *H. hepaticus*-associated hepatitis is present within the male mice in the study. Most evidence to date links hepatitis with the increased liver neoplasm incidences observed in males, and female B6C3F₁ mice in affected studies do not have significant hepatitis at 2 years. The lack of hepatitis in females, however, is based on an analysis in which only late time points were evaluated histologically. Therefore, it is conceivable that hepatitis along with increased cell proliferation could have occurred earlier and resolved by 18 months to 2 years. Data collected to date, however, suggest that *H. hepaticus*-associated hepatitis is a late-developing and persistent disease in the B6C3F₁ mouse. *H. hepaticus*-associated hepatitis has never been observed in any NTP 13-week studies, including five begun during the same 6-month time span as eight of the nine affected 2-year studies. Also, within affected 2-year studies, more males (51%) that were 18 to 24 months of age had hepatitis than those (34%) that were 12 to 18 months of age. This is consistent with a report by Ward *et al.* (1994b) that *H. hepaticus*-associated liver lesions are not observed at early time points in the B6C3F₁ mouse.

Nonetheless, within affected studies, female control mice did have a slightly elevated incidence of liver neoplasms when compared to control mice from unaffected studies, and the data derived from the H-ras mutation frequency analysis were inconclusive. The possibility that *H. hepaticus*-infected female mice from affected studies may respond differently to a liver carcinogen than mice from unaffected studies cannot be eliminated at this time. However, because within an affected study hepatitis is observed only rarely in females, until definitive data suggest otherwise, it is concluded that the interpretation of an apparent chemical-induced neoplastic effect in the liver of female mice is not confounded. To censor the few females with *H. hepaticus*-associated hepatitis from any statistical analyses of hepatocellular neoplasms would be prudent. Studies in the ostensibly more sensitive A/JCr mouse (Fox *et al.*, 1996) also showed significant increases in neoplasm incidences and cell proliferation rates in the liver of *H. hepaticus*-infected males, but not females.

Another concern is how to interpret possible chemical-related effects in a study in which the status of *H. hepaticus* infection cannot be determined by PCR-RFLP because only tissues fixed in formalin for more than 48 hours are available. While histologic evaluation is inadequate to identify infection, it appears adequate for identifying hepatitis severe enough to alter the outcome of the study. Therefore, in the absence of significant histologic evidence of *H. hepaticus*-associated hepatitis, the outcome of a 2-year study should not be considered potentially compromised.

The causality between H. hepaticus infection and neoplasia has not been proven in the $B6C3F_1$ mouse in these studies, nor has the mechanism of this association been determined; further studies are needed. However, sufficient information exists to make reasonable scientific judgments relative to the interpretation of data from the nine 2-year carcinogenicity studies in the $B6C3F_1$ mouse. Refinements to the above interpretive positions may occur if warranted by future information.

REFERENCES

Craanen, M.E., Blok, P., Top, B., Boerrigter, L., Dekker, W., Offerhaus, G.J.A., Tytgat, G.N.J., and Rodenhuis, S. (1995). Absence of ras gene mutations in early gastric carcinomas. *Gut* **37**, 758-762.

- Dew, J.A., Clifton, L.G., Sanders, B.L., and Reynolds, R.P. (1997). Comparison of results of *Helicobacter* tests performed by commercial laboratories. *Contemp. Top. (AALAS)* **36**, 60. (Abstr.)
- Eldridge, S.R., and Goldsworthy, S.M. (1996). Cell proliferation rates in common cancer target tissues of B6C3F1 mice and F344 rats: Effects of age, gender, and choice of marker. *Fundam. Appl. Toxicol.* **32**, 159-167.
- Fox, J.G., Correa, P., Taylor, N.S., Zavala, D., Fontham, E., Janney, F., Rodriquez, E., Hunter, F., and Diavolitsis, S. (1989). *Campylobacter pylori*-associated gastritis and immune response in a population at increased risk of gastric carcinoma. *Am. J. Gastroenterol.* **84**, 775-781.
- Fox, J.G., Dewhirst, F.E., Tully, J.G., Paster, B.J., Yan, L., Taylor, N.S., Collins, M.J., Jr., Gorelick, P.L., and Ward, J.M. (1994). *Helicobacter hepaticus* sp. nov., a microaerophilic bacterium isolated from livers and intestinal mucosal scrapings from mice. *J. Clin. Microbiol.* **32**, 1238-1245.
- Fox, J.G., Yan, L.L., Dewhirst, F.E., Paster, B.J., Shames, B., Murphy, J.C., Hayward, A., Belcher, J.C., and Mendes, E.N. (1995). *Helicobacter bilis* sp. nov., a novel *Helicobacter* species isolated from bile, livers, and intestines of aged, inbred mice. *J. Clin. Microbiol.* **33**, 445-454.
- Fox, J.G., Li, X., Yan, L., Cahill, R.J., Hurley, R., Lewis, R., and Murphy, J.C. (1996). Chronic proliferative hepatitis in A/JCr mice associated with persistent *Helicobacter hepaticus* infection: A model of Helicobacter-induced carcinogenesis. *Infect. Immun.* **64**, 1548-1558.
- Fox, J.G., MacGregor, J., Shen, Z., Li, X., Lewis, R., and Dangler, C.A. (1998). Role of *Helicobacter hepaticus* in confounding results of a triethanolamine carcinogenesis study in mice. *J. Clin. Microbiol.* (in press)
- Garewal, H., Bernstein, H., Bernstein, C., Sampliner, R., and Payne, C. (1996). Reduced bile acid-induced apoptosis in "normal" colorectal mucosa: A potential biological marker for cancer risk. *Cancer Res.* **56**, 1480-1483.
- Garvey, W., Fathi, A., and Bigelow, F. (1985). Modified Steiner for the demonstration of spirochetes. *J. Histotechnol.* **8**, 15-17.
- Gavrieli, Y., Sherman, Y., and Ben-Sasson, S.A. (1992). Identification of programmed cell death in situ via specific labeling of nuclear DNA fragmentation. *J. Cell Biol.* **119**, 493-501.
- Goldsworthy, T.L., Fransson-Steen, R., and Maronpot, R.R. (1996). Importance of and approaches to quantification of hepatocyte apoptosis. *Toxicol. Pathol.* **24**, 24-35.
- Graham, D.Y. (1989). Campylobacter pylori and peptic ulcer disease. Gastroenterology 96, 615-625.
- Haseman, J.K. (1992). Value of historical controls in the interpretation of rodent tumor data. *Drug Inf. J.* **26**, 191-200.
- International Agency for Research on Cancer (IARC) (1994). *IARC Monographs on the Evaluation of Carcinogenic Risks to Humans: Schistosomes, Liver Flukes and <u>Helicobacter pylori</u>, Vol. 61. IARC, Lyon, France.*
- Lee, A., Fox, J., and Hazell, S. (1993). Pathogenicity of *Helicobacter pylori:* A perspective. *Infect. Immun.* **61**, 1601-1610.

Lee, G.-H., and Drinkwater, N.R. (1995). Hepatocarcinogenesis in BXH recombinant inbred strains of mice: Analysis of diverse phenotypic effects of the hepatocarcinogen sensitivity loci. *Mol. Carcinog.* **14**, 190-197.

Malarkey, D.E., Ton, T.-V., Hailey, J.R., and Devereaux, T.R. (1997). A PCR-RFLP method for the detection of *Helicobacter hepaticus* in frozen or fixed liver from $B6C3F_1$ mice. *Toxicol. Pathol.* **25**, 606-612.

Marmur, J. (1961). A procedure for the isolation of deoxyribonucleic acid from micro-organisms. *J. Mol. Biol.* **3**, 208-218.

Maronpot, R.R., Fox, T., Malarkey, D.E., and Goldsworthy, T.L. (1995). Mutations in the *ras* proto-oncogene: Clues to etiology and molecular pathogenesis of mouse liver tumors. *Toxicology* **101**, 125-156.

Marshall, B.J., and Warren, J.R. (1984). Unidentified curved bacilli in the stomach of patients with gastritis and peptic ulceration. *Lancet* **1**, 1311-1314.

National Toxicology Program (NTP) (1993). Toxicology and Carcinogenesis Studies of Oxazepam (CAS No. 604-75-1) in Swiss Webster and B6C3F₁ Mice (Feed Studies). Technical Report Series No. 443. NIH Publication No. 93-3359. U.S. Department of Health and Human Services, Public Health Service, National Institutes of Health, Research Triangle Park, NC.

National Toxicology Program (NTP) (1996). Toxicology and Carcinogenesis Studies of 1-Trans-delta⁹-tetrahydrocannabinol (CAS No. 1972-08-3) in F344/N Rats and B6C3F₁Mice (Gavage Studies). Technical Report Series No. 446. NIH Publication No. 97-3362. U.S. Department of Health and Human Services, Public Health Service, National Institutes of Health, Research Triangle Park, NC.

National Toxicology Program (NTP) (1997). Toxicology and Carcinogenesis Studies of Scopolamine Hydrobromide Trihydrate (CAS No. 6533-68-2) in F344/N Rats and $B6C3F_1$ Mice (Gavage Studies). Technical Report Series No. 445. NIH Publication No. 97-3361. U.S. Department of Health and Human Services, Public Health Service, National Institutes of Health, Research Triangle Park, NC.

National Toxicology Program (NTP) (1998a). Toxicology and Carcinogenesis Studies of Triethanolamine (CAS No. 102-71-6) in F344/N Rats and B6C3F₁ Mice (Dermal Studies). Technical Report Series No. 449. NIH Publication No. 98-3365. U.S. Department of Health and Human Services, Public Health Service, National Institutes of Health, Research Triangle Park, NC. (in preparation)

National Toxicology Program (NTP) (1998b). Toxicology and Carcinogenesis Studies of Cobalt Sulfate Heptahydrate (CAS No. 10026-24-1) in F344/N Rats and B6C3F₁ Mice (Inhalation Studies). Technical Report Series No. 471. NIH Publication No. 98-3961. U.S. Department of Health and Human Services, Public Health Service, National Institutes of Health, Research Triangle Park, NC. (in press)

National Toxicology Program (NTP) (1998c). Toxicology and Carcinogenesis Studies of Chloroprene (CAS No. 126-99-8) in F344/N Rats and $B6C3F_1$ Mice (Inhalation Studies). Technical Report Series No. 467. NIH Publication No. 98-3957. U.S. Department of Health and Human Services, Public Health Service, National Institutes of Health, Research Triangle Park, NC. (in press)

National Toxicology Program (NTP) (1998d). Toxicology and Carcinogenesis Studies of Technical Grade Sodium Xylenesulfonate (CAS No. 1300-72-7) in F344/N Rats and B6C3F₁ Mice (Dermal Studies). Technical Report Series No. 464. NIH Publication No. 98-3380. U.S. Department of Health and Human Services, Public Health Service, National Institutes of Health, Research Triangle Park, NC. (in press)

National Toxicology Program (NTP) (1998e). Toxicology and Carcinogenesis Studies of AZT (CAS No. 30516-87-1) and AZT/ α -Interferon A/D in B6C3F₁ Mice (Gavage Studies). Technical Report Series No. 469. NIH Publication No. 98-3959. U.S. Department of Health and Human Services, Public Health Service, National Institutes of Health, Research Triangle Park, NC. (in press)

National Toxicology Program (NTP) (1998f). Toxicology and Carcinogenesis Studies of Theophylline (CAS No. 58-55-9) in F344/N Rats and B6C3F₁ Mice (Feed and Gavage Studies). Technical Report Series No. 473. NIH Publication No. 98-3963. U.S. Department of Health and Human Services, Public Health Service, National Institutes of Health, Research Triangle Park, NC. (in press)

National Toxicology Program (NTP) (1998g). Toxicology and Carcinogenesis Studies of Methyleugenol (CAS No. 93-15-2) in F344/N Rats and B6C3F₁ Mice (Gavage Studies). Technical Report Series No. 491. NIH Publication No. 98-3950. U.S. Department of Health and Human Services, Public Health Service, National Institutes of Health, Research Triangle Park, NC. (in preparation)

National Toxicology Program (NTP) (1998h). Toxicology and Carcinogenesis Studies of Diethanolamine (CAS No. 111-42-2) in F344/N Rats and $B6C3F_1$ Mice (Dermal Studies). Technical Report Series No. 478. NIH Publication No. 98-3968. U.S. Department of Health and Human Services, Public Health Service, National Institutes of Health, Research Triangle Park, NC. (in press)

Nomura, A., Stemmermann, G.N., Chyou, P., Kato, I., Perez-Perez, G.I., and Blaser, M.J. (1991). *Helicobacter pylori* infection and gastric carcinoma among Japanese Americans in Hawaii. *N. Engl. J. Med.* **325**, 1132-1136.

Nyska, A., Maronpot, R.R., Eldridge, S.R., Haseman, J.K., and Hailey, J.R. (1997). Alteration in cell kinetics in control B6C3F₁ mice infected with *Helicobacter hepaticus*. *Toxicol. Pathol.* **25**, 591-596.

Parsonnet, J., Friedman, G.D., Vandersteen, D.P., Chang, Y., Vogelman, J.H., Orentreich, N., and Sibley, R.K. (1991). *Helicobacter pylori* infection and the risk of gastric carcinoma. *N. Engl. J. Med.* **325**, 1127-1131.

Rao, G.N., Hickman, R.L., Seilkop, S.K., and Boorman, G.A. (1987). Utero-ovarian infection in aged B6C3F1 mice. *Lab. Animal Sci.* **37**, 153-158.

Riley, L.K., Franklin, C.L., Hook, R.R., Jr., and Besch-Williford, C. (1996). Identification of murine Helicobacters by PCR and restriction enzyme analyses. *J. Clin. Microbiol.* **34**, 942-946.

Seilkop, S.K. (1995). The effect of body weight on tumor incidence and carcinogenicity testing in B6C3F₁ mice and F344 rats. *Fundam. Appl. Toxicol.* **24**, 247-259.

Shames, B., Fox, J.G., Dewhirst, F., Yan, L., Shen, Z., and Taylor, N.S. (1995). Identification of widespread *Helicobacter hepaticus* infection in feces in commercial mouse colonies by culture and PCR assay. *J. Clin. Microbiol.* **33**, 2968-2972.

Sills, R.C., Hong, H.L., Greenwell, A., Herbert, R.A., Boorman, G.A., and Devereux, T.R. (1995). Increased frequency of K-*ras* mutations in lung neoplasms from female B6C3F1 mice exposed to ozone for 24 or 30 months. *Carcinogenesis* **16**, 1623-1628.

Sipowicz, M.A., Weghorst, C.M., Shio, Y.-H., Buzard, G.S., Calvert, R.J., Anver, M.R., Anderson, L.M., and Rice, J.M. (1997). Lack of *p*53 and *ras* mutations in *Helicobacter hepaticus*-induced liver tumors in A/JCr mice. *Carcinogenesis* **18**, 233-236.

Taylor, N.S., Fox, J.G., and Yan, L. (1995). In-vitro hepatotoxic factor in *Helicobacter hepaticus*, *H. pylori* and other *Helicobacter* species. *J. Med. Microbiol.* **42**, 48-52.

Ward, J.M., Anver, M.R., Haines, D.C., Tully, J.G., Jr., Collins, M.J., Jr., Gorelick, P.L., Anderson, L., Rice, J.M., and Russell, R.J. (1993). A unique hepatitis in mice associated with a helical bacterium. *Toxicol. Pathol.* **21**, 591. (Abstr.)

Ward, J.M., Fox, J.G., Anver, M.R., Haines, D.C., George, C.V., Collins, M.J., Jr., Gorelick, P.L., Nagashima, K., Gonda, M.A., Gilden, R.V., Tully, J.G., Russell, R.J., Benveniste, R.E., Paster, B.J., Dewhirst, F.E., Donovan, J.C., Anderson, L.M., and Rice, J.M. (1994a). Chronic active hepatitis and associated liver tumors in mice caused by a persistent bacterial infection with a novel *Helicobacter* species. *J. Natl. Cancer Inst.* **86**, 1222-1227.

Ward, J.M., Anver, M.R., Haines, D.C., and Benveniste, R.E. (1994b). Chronic active hepatitis in mice caused by *Helicobacter hepaticus*. *Am. J. Pathol.* **145**, 959-968.

Ward, J.M., Benveniste, R.E., Fox, C.H., Battles, J.K., Gonda, M.A., and Tully, J.G. (1996). Autoimmunity in chronic active *Helicobacter* hepatitis of mice. *Am. J. Pathol.* **148**, 509-517.

Wotherspoon, A.C., Doglioni, C., Diss, T.C., Pan, L., Moschini, A., de Boni, M., and Isaacson, P.G. (1993). Regression of primary low-grade B-cell gastric lymphoma of mucosa-associated lymphoid tissue type after eradication *of Helicobacter pylori*. *Lancet* **342**, 575-577.

TABLE J1
Incidence of *Helicobacter hepaticus*-Associated Hepatitis in Control B6C3F₁ Mice from Nine NTP 2-Year Studies^a

| | Incidence of Hepatitis (%) | | |
|------------------------------|----------------------------|---------|--|
| Study | Males | Females | |
| Sodium xylenesulfonate | 78 | 4 | |
| AZT/5,000 U α-interferon A/D | 76 | 4 | |
| Cobalt sulfate heptahydrate | 72 | 8 | |
| AZT/500 U α-interferon A/D | 66 | 0 | |
| Chloroprene | 54 | 0 | |
| Theophylline | 32 | 0 | |
| α-Interferon A/D | 22 | 4 | |
| Triethanolamine | 20 | 0 | |
| AZT | 16 | 2 | |
| Average | 48 | 2 | |

^a Includes regeneration and mild to marked (excludes minimal) chronic inflammation, karyomegaly, oval cell hyperplasia, and bile duct hyperplasia. AZT=3'-azido-3'-deoxythymidine

TABLE J2
Identification of *Helicobacter hepaticus* with PCR-RFLP-Based Assays in Control B6C3F₁ Mice from 32 NTP 2-Year Studies and Three NTP 13-Week Studies^a

| | | H. hepaticus-Positive Studies ^b | | | | |
|--------------------------------------|------------------|--|-----------------------|--|--|--|
| Type of Sample | Total Studies | Affected Studies | Unaffected Studies | | | |
| 13-Week Studies | | | | | | |
| Formalin-fixed liver | 3 | _ | 1/3 ^c | | | |
| 2-Year Studies | | | | | | |
| Frozen liver Formalin-fixed liver | 22 10 | 3/3 1/6 ^c | 3/19 0/4 | | | |

^a PCR-RFLP=polymerase chain reaction-restriction fragment length polymorphism

Number of *H. hepaticus*-positive studies/number of affected or unaffected studies. Affected studies are those in which hepatitis typical of that associated with *H. hepaticus* infection occurred in many male mice.

Only one animal in the positive study was positive for *H. hepaticus*.

TABLE J3 Comparison of Neoplasm Incidences in Control $B6C3F_1$ Mice from Helicobacter hepaticus-Affected and Unaffected NTP 2-Year Studies

| | M | Males | | males | |
|------------------------|----------------------------------|-----------------------|---------------------|-----------------------|--|
| | Affected Studies ^a | Unaffected Studies | Affected Studies | Unaffected Studies | |
| Number of studies | 9 | 26 | 9 | 26 | |
| Survival (%) | 64 | 71 | 68 | 68 | |
| 12-Month body wt (g) | 48.0 | 48.3 | 48.1 | 47.0 | |
| Neoplasm incidence (%) | | | | | |
| Liver | 71.3* | 54.8 | 50.3 | 40.5 | |
| Lung | 26.6 | 23.2 | 7.6 | 10.3 | |
| Pituitary gland | 0.4 | 0.8 | 14.7 | 14.3 | |
| Harderian gland | 5.6 | 6.1 | 6.0 | 4.9 | |
| Lymphoma | 6.9 | 6.3 | 16.2 | 15.5 | |
| Circulatory system | 9.8 | 6.0 | 5.3 | 4.7 | |
| liver only | 7.1* | 2.5 | _ | _ | |
| All benign | 61.8 | 57.2 | 59.1 | 54.6 | |
| All malignant | 61.3* | 40.9 | 50.0 | 44.2 | |
| All neoplasms | 88.0* | 77.4 | 82.7 | 75.4 | |

Significantly different ($P \le 0.05$) from the unaffected studies Affected studies are those in which hepatitis typical of that associated with *H. hepaticus* infection occurred in many male mice.

TABLE J4 Liver Neoplasm Incidences and Body Weights of Control B6C3F₁ Mice in Relation to Study Start Dates of Helicobacter hepaticus-Affected and Unaffected NTP 2-Year Studiesa

| | Liver Neoplas | m Incidence (%) | Mean Bod | y Weight (g) | |
|---------------------------------|----------------------------------|-----------------------|---------------------|-----------------------|--|
| Study Start Date | Affected Studies ^a | Unaffected Studies | Affected Studies | Unaffected Studies | |
| Male | | | | | |
| April to September 1988 | _ | 43.8 (8) ^b | _ | 46.2 (8) | |
| October 1988 | 62.0(1) | _ ` ` ` | 48.3 (1) | _ `` | |
| November 1988 to September 1989 | _ | 52.6 (7) | _ | 48.7 (7) | |
| October 1989 to June 1990 | _ | 61.2 (5) | _ | 48.9 (5) | |
| July 1990 to January 1991 | 72.5 (8) | 66.2 (4) | 48.0 (8) | 49.0 (4) | |
| February 1991 to April 1992 | _ | 68.0 (2) | _ | 52.8 (2) | |
| Average | 71.3 | 54.8 | 48.0 | 48.3 | |
| Female | | | | | |
| April to September 1988 | _ | 31.1 (8) | _ | 44.8 (8) | |
| October 1988 | 46.0 (1) | _ ` ` | 46.4 (1) | _ ` ` | |
| November 1988 to September 1989 | _ | 39.9 (7) | _ | 47.2 (7) | |
| October 1989 to June 1990 | _ | 38.6 (5) | _ | 45.9 (5) | |
| July 1990 to January 1991 | 50.9 (8) | 54.2 (4) | 48.3 (8) | 48.0 (4) | |
| February 1991 to April 1992 | _ | 58.0 (2) | _ | 55.6 (2) | |
| Average | 50.3 | 40.5 | 48.1 | 47.0 | |

Includes nine affected studies (those in which hepatitis typical of that associated with H. hepaticus infection occurred in many male mice) and 26 unaffected studies
Number of studies is given in parentheses.

TABLE J5 Association of Liver Neoplasm Incidence and Severity of *Helicobacter hepaticus*-Associated Hepatitis in Control $B6C3F_1$ Mice from Nine Affected NTP 2-Year Studies^a

| Males | |
|---------------|---|
| Maies | Females |
| 101/175 (58%) | 196/396 (49%) |
| 44/57 (77%) | 23/42 (55%) |
| 176/218 (81%) | 7/11 (64%) |
| P< 0.05 | $NS^{\mathbf{b}}$ |
| | 101/175 (58%) 44/57 (77%) 176/218 (81%) |

Affected studies are those in which hepatitis typical of that associated with *H. hepaticus* infection occurred in many male mice.

TABLE J6 H-ras Codon 61 AAA Mutations in Spontaneous Liver Neoplasms in Control B6C3F $_1$ Mice from Helicobacter hepaticus-Affected and Unaffected NTP 2-Year Studies

| Study | Affected ^a | H-ras AAA Mutations | |
|---|-----------------------|--|--|
| Male | | | |
| Cobalt sulfate heptahydrate Chloroprene Triethanolamine Oxazepam | + + + | 0/10 (0%) 1/13 (8%) 1/10 (10%) 7/18 (39%) | |
| Diethanolamine Historical control database | _ | 4/16 (25%) 106/333 (32%) | |
| Female | | | |
| Chloroprene Triethanolamine | ++ | 0/10 (0%) 1/15 (7%) | |
| Diethanolamine | _ | 1/11 (9%) | |
| Historical control database | 106/333 (32%) | | |

a +=affected; -=not affected. Affected studies are those in which hepatitis typical of that associated with H. hepaticus infection occurred in many male mice.

b NS=not significant

TABLE J7 Proliferating Cell Nuclear Antigen Labeling Indices in the Liver of Control B6C3F₁ Mice^a

| | Hepatitis | No. of Animals | PCNA Labeling Index ^b | Average PCNA Labeling Index ^c |
|---|-----------|-------------------|-------------------------------------|---|
| Male | | | | |
| Cobalt sulfate heptahydrate ^d Chloroprene ^d | + | 15 | 0.535 ± 0.129 | |
| Chloroprene ^d | + | 12 | 1.452 ± 0.386 | |
| Triethanolamine ^d | + | 9 | 1.215 ± 0.374 | 1.011 |
| Cobalt sulfate heptahydrate | _ | 7 | 0.175 ± 0.117 | |
| Chloroprene | _ | 10 | 0.296 ± 0.124 | |
| Triethanolamine | _ | 12 | 0.100 ± 0.042 | 0.186 |
| $1\hbox{-} Trans\hbox{-} delta ^9\hbox{-} tetra hydrocanna binol ^e$ | _ | 15 | 0.042 ± 0.011 | |
| Scopolamine hydrobromide trihydrate $^{\mathrm{f}}$ Methyleugenol $^{\mathrm{f}}$ | _ | 14 | 0.043 ± 0.012 | |
| Methyleugenol ^f | _ | 14 | 0.077 ± 0.020 | |
| Mouse life-span study ^f | _ | 15 | 0.217 ± 0.880 | |
| Female | | | | |
| Cobalt sulfate heptahydrate | + | 5 | 0.161 ± 0.062 | |
| Cobalt sulfate heptahydrate | _ | 17 | 0.055 ± 0.015 | |
| Chloroprene | _ | 12 | 0.154 ± 0.050 | |
| Triethanolamine | _ | 12 | 0.138 ± 0.053 | 0.108 |
| 1-Trans-delta ⁹ -tetrahydrocannabinol | _ | 13 | 0.156 ± 0.047 | |
| Scopolamine hydrobromide trihydrate | _ | 15 | 0.032 ± 0.009 | |

A portion of these data are presented in Nyska *et al.* (1997). +=hepatitis present; -=no hepatitis present Mean \pm standard error; PCNA=proliferating cell nuclear antigen Average of the mean labeling indices for animals from all three studies

Affected study (one in which hepatitis typical of that associated with *H. hepaticus* occurred in many male mice) Unaffected study (one in which the typical hepatitis did not occur in mice)

Unaffected study with no typical hepatitis, but positive for H. hepaticus by polymerase chain reaction-restriction fragment length polymorphism-based assay

TABLE J8 Summary of Target Sites of Carcinogenicity in B6C3F₁ Mice from NTP 2-Year Studies with Helicobacter hepaticus-Associated Hepatitis

| | Males | Females |
|--|---|---|
| Chloroprene | Lung Circulatory system ^a Harderian gland Forestomach Kidney | Lung Circulatory system Harderian gland Forestomach Liver Skin Mesentery Zymbal's gland Mammary gland |
| Cobalt sulfate heptahydrate ^b | Lung | Lung |
| Triethanolamine | Liver | Liver |
| AZT ^c | None | Vagina |
| Sodium xylenesulfonate | None | None |
| Theophylline | None | None |

Hemangioma and hemangiosarcoma of the liver were excluded from the analysis in males. An apparent treatment-related increase in the incidence of hemangiosarcoma of the liver was discounted in male mice because of the presence of H. hepaticus. AZT=3'-azido-3'-deoxythymidine. Includes four studies: AZT; α -interferon A/D; $AZT/500~U~\alpha$ -interferon A/D; and $AZT/5,000~U~\alpha$ -interferon A/D